

Apophysitis of the Tibial Tuberosity (Osgood-Schlatter Disease): A Review

Raju Vaishya¹, Ahmad Tariq Azizi², Amit Kumar Agarwal¹, Vipul Vijay¹

1. Department of Orthopedics, Indraprastha Apollo Hospital, New Delhi 2. Orthopaedics, Herat Regional Hospital, Herat, Afghanistan

✉ **Corresponding author:** Amit Kumar Agarwal, amitorthopgi@yahoo.co.in
Disclosures can be found in Additional Information at the end of the article

Abstract

Osgood-Schlatter disease (OSD) is a condition in which the patellar tendon insertion on the tibial tuberosity becomes inflamed. It is a well-known condition in late childhood characterized by pain and a bony prominence over the tibial tuberosity. The pain is usually exacerbated by physical activities like running, jumping, and climbing stairs. In the acute stage, the margins of the patellar tendon become blurred in radiographs due to the soft tissue swelling. After three to four months, bone fragmentation at the tibial tuberosity is viewed. In the sub-acute stage, soft tissue swelling resolves, but the bony ossicle remains. In the chronic stage, the bone fragment may fuse with the tibial tuberosity which can appear normal.

The primary goal in the treatment of OSD is the reduction of pain and swelling over the tibial tuberosity. The patient should limit physical activities until the symptoms are resolved. In some cases, the patient should restrict physical activities for several months. The presence of pain with kneeling because of an ossicle that does not respond to conservative measures is the indication for surgery. In these cases, the removal of the ossicle, surrounding bursa, and the bony prominence is the treatment of choice.

Categories: Orthopedics

Keywords: tibial tuberosity, osgood-schlatter disease, apophysitis

Introduction And Background

Osgood-Schlatter disease (OSD, also called Lannelongue's disease) is a condition in which the patellar tendon insertion on the tibial tuberosity becomes inflamed [1-2]. It is a well-known condition in late childhood characterized by pain over the tibial tuberosity along with a bony prominence. Usually, it resolves at the end stages of skeletal growth. Boys are affected more often than girls, and the age of affection is typically in the second decade of life (10 to 15 years in boys and eight to twelve years in girls) [3]. Usually, less than 25% of patients complain of pain over the tibial tuberosity. In the early stages of OSD, the patients have pain on the tibial tuberosity after physical activities, but over time, the pain becomes permanent and steady regardless of activity. In x-rays, a regular ossification (ossicle) is demonstrated over the tibial tuberosity. Treatment includes conservative and surgical options. Conservative treatment includes modifying physical activities, using ice packs, nonsteroidal anti-inflammatory drugs (NSAIDs), braces, and pads. Symptoms usually resolve after the closure of the physis without any treatment, but symptoms may remain in some cases. In almost ten percent of patients, the bone fragments do not fuse, and these patients complain of pain in front of the knee, even after slight physical activity but especially after kneeling [4-6]. This pain typically relates to the mobile and unfused bone fragments, which may require surgical excision.

Received 08/01/2016

Review began 08/25/2016

Review ended 09/02/2016

Published 09/13/2016

© Copyright 2016

Vaishya et al. This is an open access article distributed under the terms of the Creative Commons Attribution License CC-BY 3.0., which permits unrestricted use, distribution, and reproduction in any medium, provided the original author and source are credited.

How to cite this article

Vaishya R, Azizi A, Agarwal A, et al. (September 13, 2016) Apophysitis of the Tibial Tuberosity (Osgood-Schlatter Disease): A Review. Cureus 8(9): e780. DOI 10.7759/cureus.780

Review

Clinical Presentation

Pain and swelling are the primary symptoms felt in the lower aspect of the knee, around the patellar attachment to the tibial tuberosity (Figure 1) [7-8].



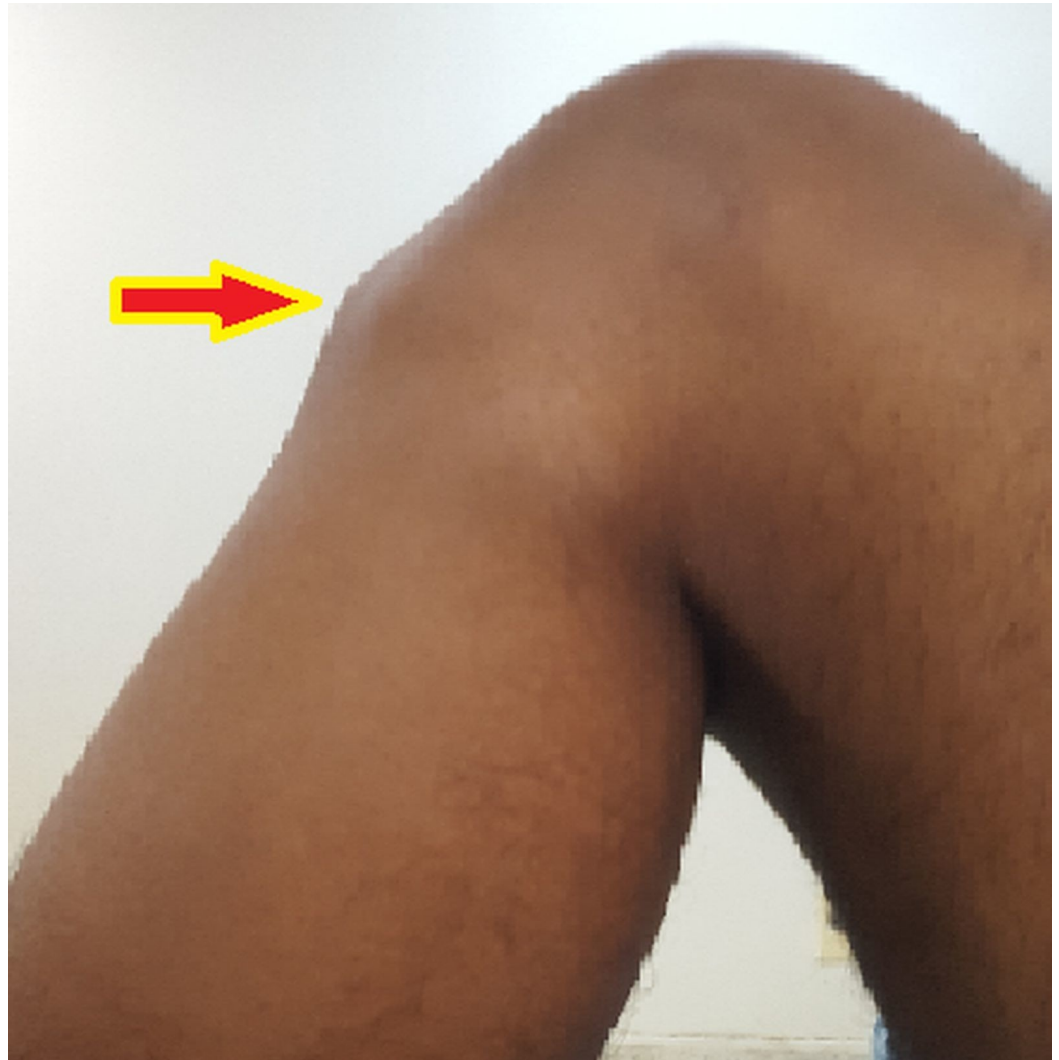

FIGURE 1: Bony prominence over the tibial tuberosity in OSD

The pain is usually exacerbated by physical activities like running, jumping, and climbing stairs. Knee extension against resistant and other sports-related activities may worsen the symptoms. In 20% to 30% of cases, both knees are affected, but symptom intensity can vary in each knee.

Investigations

In the acute stage, the margins of the patellar tendon become blurred in radiographs due to the soft tissue swelling. After three to four months, bone fragmentation at the tibial tuberosity is viewed. In the sub-acute stage, soft tissue swelling resolves, but the bone ossicle remains. In the chronic stage, the bone fragment may fuse with the tibial tuberosity which can appear normal. However, sometimes the bone fragment is displaced (Figure 2).



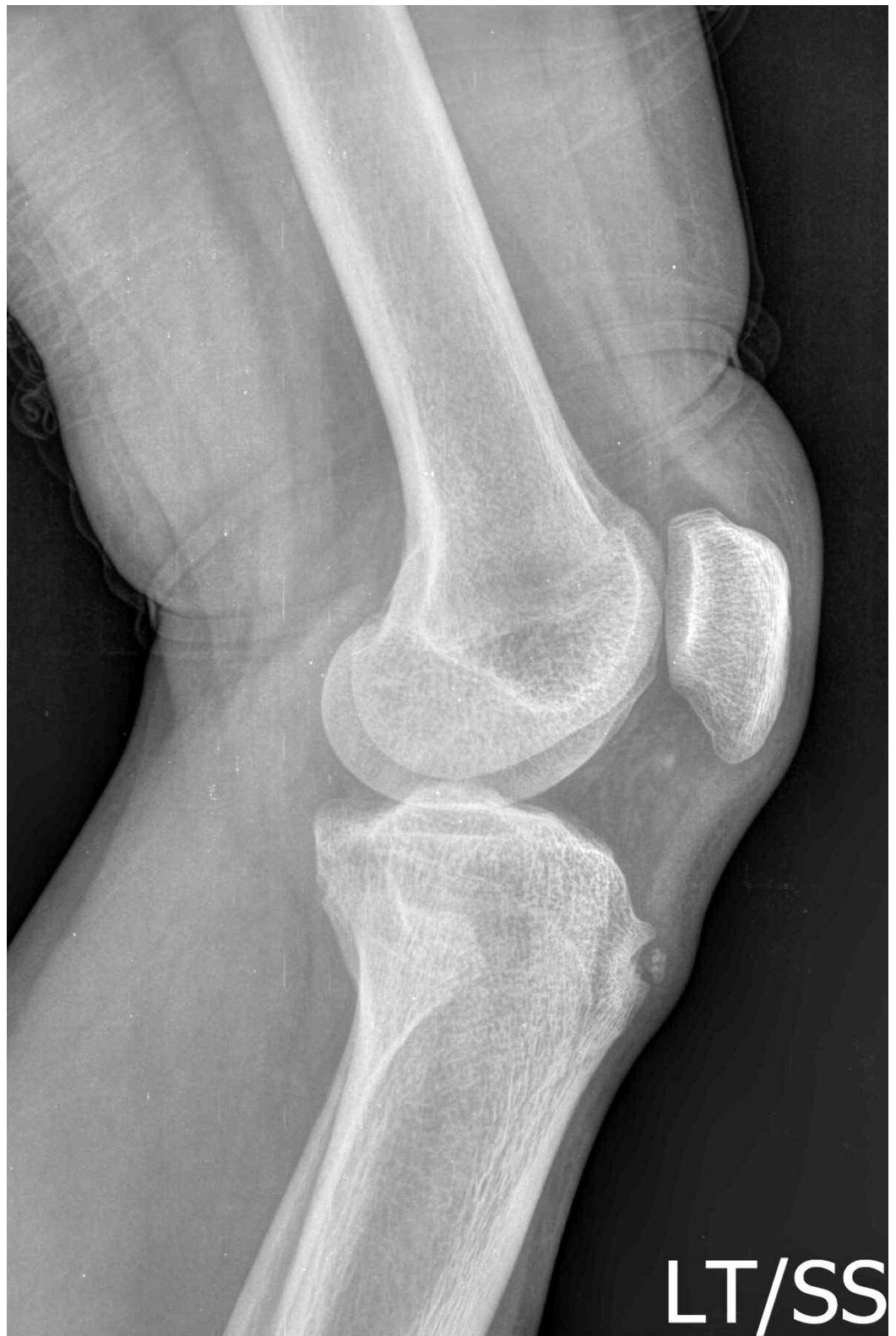

FIGURE 2: Separated ossicle and bony prominence seen in lateral radiography of knee in OSD.

Ultrasound may be useful as it determines any swelling in the soft tissue, cartilage, bursa, and tendon [9-10]. It also detects any new bone formation if present in the area. Magnetic resonance

imaging is more sensitive than ultrasound and determines soft tissue swelling in front of the tibial tuberosity, edema of the patellar tendon, infrapatellar bursitis (a deep infrapatellar bursitis is a frequent finding) [11], and bone marrow edema.

Differential diagnosis

There are some other diseases that should be considered in the differential diagnosis of OSD, such as Sinding-Larsen-Johansson syndrome, Hoffa's syndrome, soft tissue or bone tumors, patellar tendon avulsion or rupture, chondromalacia patella, patellar tendinitis, infectious apophysitis, accessory ossification centers, osteomyelitis of the proximal tibia, and tibial tubercle fracture (Table 1, Figure 3) [12].

Condition	Signs/symptoms	Investigations
Fracture of tibial tuberosity	A history of trauma is present, the onset of symptoms is sudden, and the patient is not able to extend the knee or bear weight on the knee.	An irregular line is present on x-ray without fragmentation of tibial tuberosity.
Hoffa's disease (Fat pad hypertrophy/impingement)	Tenderness in the anterior joint line lateral to the patellar tendon.	X-ray is normal in Hoffa's disease.
Sinding-Larsen and Johansson syndrome (Inferior patellar pole traction apophysitis)	Maximal tenderness is at the inferior pole of the patella, not at the tibial tubercle.	On x-ray, the tibial tuberosity is normal, and an ossicle or osteophyte in the lower pole of the patella is present.
Infrapatellar bursitis	It is difficult to differentiate infrapatellar bursitis from OSD clinically; the location of pain is at or near the attachment of the patellar tendon to the tibial tuberosity, but there may be no tenderness when palpating the tibial tuberosity.	X-ray is normal or may show a soft tissue swelling. In MRI, tibial tuberosity is normal, but it shows the fluid collection in the infrapatellar region.
Osteomyelitis	Pain may be present with activity or rest, and systemic symptoms and signs of infection are present.	In blood exam, there are increased levels of ESR, CRP, and WBC. Blood culture is positive, and soft tissue swelling periosteal reaction are seen in x-ray.
Osteochondritis dissecans of the knee	Pain is located in the anterior or anteromedial aspect of the knee. Tenderness is localized to the joint line (usually medial), with no tenderness on tibial tuberosity.	The lesion is apparent via x-ray in the lateral aspect of the medial femoral condyle. Otherwise, an MRI is needed for diagnosis.
Patellar tendonitis	It is difficult to differentiate from OSD, and may occur as a complication of OSD.	Radiographic studies are normal or may show a soft tissue swelling. Tibial tuberosity appears normal in MRI or may show increased signal in the patellar tendon.
Chondromalacia patella (runner's knee)	Pain is present in the knee region (patellofemoral pain). On examination, pain becomes apparent with pressure on patella or manipulating patella above femoral condyle [14]. A grinding or cracking feel is present during extension and flexion of the knee joint.	In the radiographic study, there may be bone damage, or signs of arthritis seen. MRI will reveal any cartilage damage.

TABLE 1: Table showing the differential diagnosis of OSD

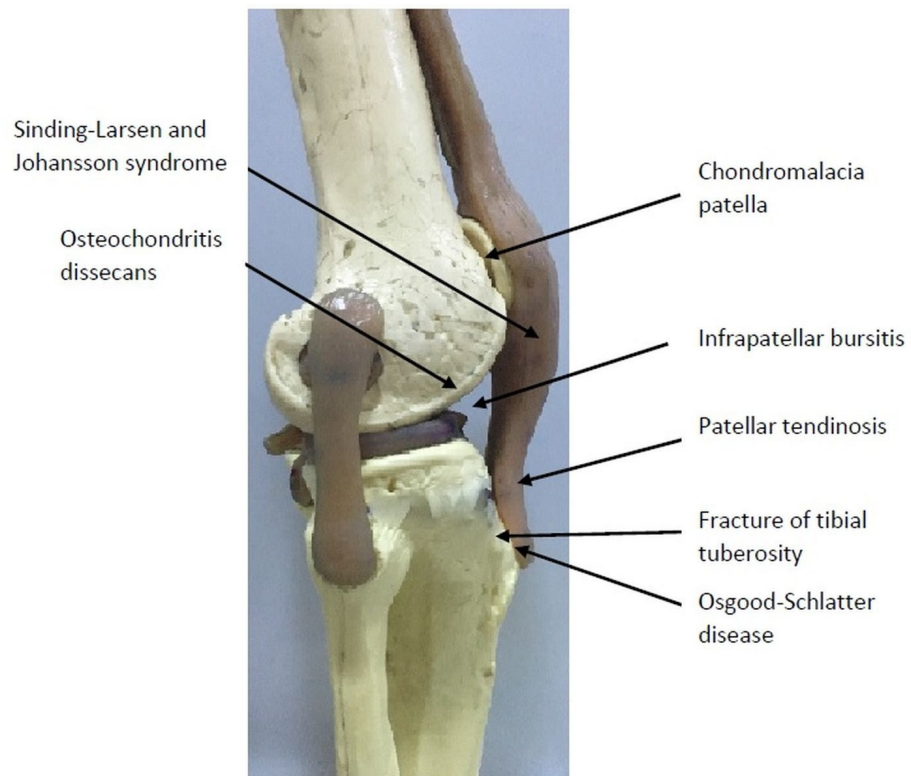

FIGURE 3: Other conditions that should be considered in differential diagnosis of OSD have been marked over the bone model

Management

The primary goal in the treatment of OSD is the reduction of pain and swelling over the tibial tuberosity. For this reason, the patient should limit physical activities until the symptoms are resolved, which can sometimes take several months. Other conservative treatments include the use of ice packs, NSAIDs like ibuprofen and naproxen (to reduce pain and swelling), protective padding, and physiotherapy.

Physiotherapy

Exercises for the improvement of the quadriceps, hamstrings, and gastrocnemius muscles are recommended. Immobilizing the knee (using a cast or brace) can reduce strain on the tibial tuberosity [13,14].

Surgery

Surgery is indicated when ossicle pain on kneeling persists despite conservative treatment measures. In these cases, removal of the ossicle, surrounding bursa, and the bony prominence is the treatment of choice [15]. For a growing child, surgery does not seem to offer any benefit. A five-year follow-up trial reviewed two groups of patients with these symptoms. One group was treated surgically by tibial sequestrectomy, and the other group was treated conservatively. No benefit was found in the first method versus the second [16]. Binazzi, et al. found that the excision of the ossicle is the standard surgical method and removal of the prominent tibial

tuberosity is optional [17].

Pihlajamäki, et al. studied the outcomes of the patients who did not respond to conservative measures and were surgically treated [18]. In a ten-year study period, they found that 93 patients (87%) participated in daily activities normally, 80 (75%) patients reached their pre-surgery level of sports activity. Forty-one patients (38%) could kneel without restriction or pain. Mild postsurgical complications were seen in six patients.

The detailed algorithm for treatment of OSD is presented in Figure 4.

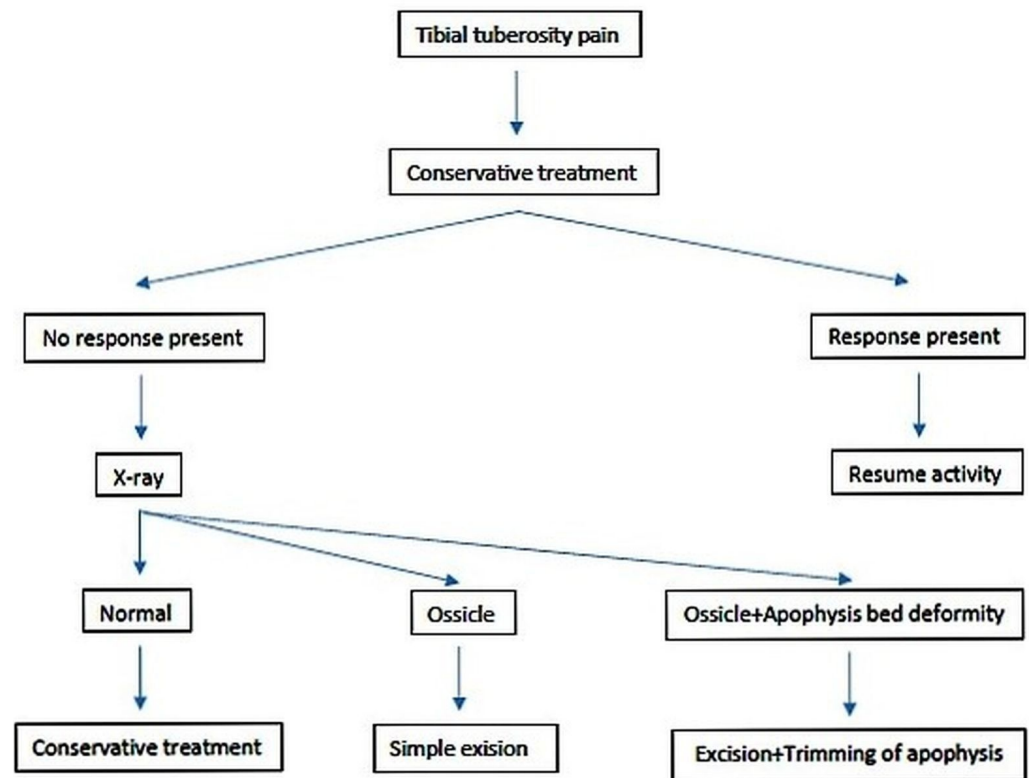

FIGURE 4: The algorithm for treatment of OSD

Rehabilitation

In this period, the focus is on muscle strengthening, gait training, and pain control to restore a functional knee.

Discussion

OSD is usually a self-limiting disease, and symptoms may resolve without any particular treatment or with simple conservative treatment, like activity restriction or immobilization in a cast for three to six weeks. Surgery is rarely indicated for OSD. Krause, et al. studied the natural history of untreated OSD. In 69 affected knees in 50 patients, they found that 76% of patients had no activity restriction, but only 60% of patients [PME1] could kneel without pain [19]. They suggested that persistent symptoms of OSD for more than two years warranted exploration. Krause, et al. noted that symptoms of OSD are resolvable in most of the cases, and, in those

cases that persist, x-rays may show a fragmentation of the tibial tuberosity. Lynch and Walsh described that among the patients they followed, just two patients had premature fusion of the tibial apophysis with conservative treatment [6].

If the symptoms persist, surgery may be indicated. One trial noted, however, that after tibial sequestrectomy (removal of the fragments), clinical results were no better than those seen with conservative treatments [20]. Bosworth recommended inserting bone pegs into the tibial tubercle; this is a simple procedure and usually, resolves the symptoms [20]. Thomson and Ferciot, et al. pointed out, however, that an indecent prominence remains after this surgery [21-22]. They recommended a longitudinal incision in the patellar tendon for the excision of the bony prominence. Longitudinal growth of the tibia was not disturbed in a series of 41 operations by Thomson, et al., 11 in the Ferciot series, and 42 in the Flowers and Bhadreshwar series [21-22,5]. The reported complications of OSD in the patients treated conservatively or surgically, include patellar subluxation, patella alta, non-fusing fragments or a premature fusion that could result in genu recurvatum. Høgh and Lund recommended delaying surgery until the apophysis has fused [23].

Conclusions

Osgood-Schlatter disease (OSD) is usually a self-limiting disease mainly seen in late childhood. The symptoms usually resolve without any specific treatment or with simple conservative treatment such as the restriction of activity or immobilization in a cast for three to six weeks. Surgery is rarely indicated for OSD. If the symptoms persist and become disabling to the patient, surgery may be indicated especially after the fusion of the apophysis. The excision of the ossicle is the common surgical method, and removal of any prominences on the tibial tuberosity is optional.

Additional Information

Disclosures

Conflicts of interest: In compliance with the ICMJE uniform disclosure form, all authors declare the following: **Payment/services info:** All authors have declared that no financial support was received from any organization for the submitted work. **Financial relationships:** All authors have declared that they have no financial relationships at present or within the previous three years with any organizations that might have an interest in the submitted work. **Other relationships:** All authors have declared that there are no other relationships or activities that could appear to have influenced the submitted work.

References

1. Grimm NL, Weiss JM, Kessler JI, et al.: Osteochondritis dissecans of the knee: pathoanatomy, epidemiology, and diagnosis. *Clin Sports Med.* 2014, 33(2):181-8. [10.1016/j.csm.2013.11.006](https://doi.org/10.1016/j.csm.2013.11.006)
2. Nowinski RJ, Mehlman CT: Hyphenated history: Osgood-Schlatter disease. *Am J Orthop (Belle Mead NJ).* 1998, 27(8):584-5.
3. Gholve PA, Scher DM, Khakharia S, et al.: Osgood Schlatter syndrome. *Curr Opin Pediatr.* 2007, 19(1):44-50.
4. Mital MA, Matza RA, Cohen J: The so-called unresolved Osgood-Schlatter lesion: a concept based on fifteen surgically treated lesions. *J Bone Joint Surg Am.* 1980, 62(5):732-9.
5. Flowers MJ, Bhadreshwar DR: Tibial tuberosity excision for symptomatic Osgood-Schlatter disease. *J Pediatr Orthop.* 1995, 15(3):292-7.
6. Lynch MC, Walsh HP: Tibia recurvatum as a complication of Osgood-Schlatter's disease: a report of two cases. *J Pediatr Orthop.* 1991, 11:543-544.
7. Atanda A, Shah SA, O'Brien K: Osteochondrosis: common causes of pain in growing bones. *American family physician.* 2011, 83(3):285-91.
8. Cakmak, S, Tekin, L, & Akarsu, S: Long-term outcome of Osgood-Schlatter disease: not always

- favorable. *Rheumatol int.* 2014, 34(1):135-6. [10.1007/s00296-012-2592-0](https://doi.org/10.1007/s00296-012-2592-0)
9. Nakase J, Aiba T, Goshima K, et al.: Relationship between the skeletal maturation of the distal attachment of the patellar tendon and physical features in preadolescent male football players. *Knee Surg Sports Traumatol Arthrosc.* 2014, 22(1):195-9. [10.1007/s00167-012-2353-3](https://doi.org/10.1007/s00167-012-2353-3)
 10. Carr JC, Hanly S, Griffin J, et al.: Sonography of the patellar tendon and adjacent structures in pediatric and adult patients. *Am J Roentgenol.* 2001, 176:1535-9. [10.2214/ajr.176.6.1761535](https://doi.org/10.2214/ajr.176.6.1761535)
 11. Rosenberg ZS, Kawelblum M, Cheung YY, et al.: Osgood-Schlatter lesion: fracture or tendinitis? Scintigraphic, CT, and MR imaging features. *Radiology.* 1992, 185(3):853-8. [10.1148/radiology.185.3.1438775](https://doi.org/10.1148/radiology.185.3.1438775)
 12. Duri ZA, Aichroth PM, Wilkins R, et al.: Patellar tendonitis and anterior knee pain. *Am J Knee Surg.* 1999, 12(2):99-108.
 13. Frank JB, Jarit GT, Bravman JT, et al.: Lower extremity injuries in the skeletally immature athlete. *J Am Acad Orthop Surg.* 2007, 15(6):356-366.
 14. Kujala UM, Kvist M, Heinonen O: Osgood-Schlatter's disease in adolescent athletes. Retrospective study of incidence and duration. *Am J Sports Med.* 1985, 13:236-241.
 15. Orava S, Malinen L, Karpakka J, et al.: Results of surgical treatment of unresolved Osgood-Schlatter lesion. *Ann Chir Gynaecol.* 2000, 89(4):298-302.
 16. Trail IA: Tibial sequestrectomy in the management of Osgood-Schlatter disease. *J Pediatr Orthop.* 1988, 8(5):554-7.
 17. Binazzi R, Felli L, Vaccari V, et al.: Surgical treatment of unresolved Osgood-Schlatter lesion. *Clin Orthop Relat Res.* 1993, 289:202-4.
 18. Pihlajamäki HK, Mattila VM, Parviainen M, et al.: Long-term outcome after surgical treatment of unresolved Osgood-Schlatter disease in young men. *J Bone Joint Surg Am.* 2009, 91(10):2350-58.
 19. Krause BL, Williams JPR, Catterall A: Natural history of Osgood-Schlatter disease. *J Pediatr Orthop.* 1990, 10:65-68.
 20. Bosworth DM: Autogenous bone pegging for epiphysitis of the tibial tubercle. *J Bone Joint Surg.* 1934, 16:829.
 21. Thomson JEM: Operative treatment of osteochondritis of the tibial tubercle. *J Bone Joint Surg.* 1956, 38:142-148.
 22. Ferciot C: Surgical management of anterior tibial epiphysis. *Clin Orthop Relat Res.* 1955, 5:204-6.
 23. Høgh J, Lund B: The sequelae of Osgood-Schlatter's disease in adults. *Int Orthop.* 1988, 12(3):213-5.