

A Review of Benign Hepatic Tumors and Their Imaging Characteristics

Stephen J. Patacsil ^{1,2}, Muhammad Noor ¹, Alexander Leyva ¹

¹. Radiology, AdventHealth Orlando, Orlando, USA ². Medicine, Florida State University College of Medicine, Orlando, USA

Corresponding author: Stephen J. Patacsil, sjp12c@med.fsu.edu

Abstract

This paper concisely reviews the benign hepatic tumors most commonly encountered by clinicians. It includes the epidemiology, pathology, and imaging characteristics of hepatic hemangiomas, focal nodular hyperplasia (FNH), and hepatic adenomas (HAs).

Categories: Pathology, Radiology, Gastroenterology

Keywords: hepatic hemangioma, focal nodular hyperplasia, hepatic tumor, hepatic adenoma

Introduction And Background

Focal hepatic lesions are frequently encountered due to their wide variety of causes and incidental discovery on cross-sectional abdominal imaging. In this paper, we discuss the three most common benign hepatic tumors, namely hepatic hemangiomas, focal nodular hyperplasia (FNH), and hepatic adenomas (HAs). Along with a pertinent past medical history and physical examination, characteristic radiologic findings can often enable clinicians to noninvasively confirm these benign tumors and prevent unnecessary further workups.

Review

Hepatic hemangioma

Hepatic hemangiomas are the most common benign tumors of the liver. In a large retrospective cross-sectional study consisting of 83,181 patients who had undergone abdominal CT and/or MRI scans, the prevalence of hepatic hemangiomas was found to be 2.5% [1]. Patients are usually middle-aged females, who are also more likely to present with symptomatic lesions.

Although often simply described as dilated vascular malformations, hepatic hemangiomas can demonstrate growth when exposed to increasing levels of estrogen and progesterone. There may be an association between the number of hepatic hemangiomas and lifelong exposure to estrogen [2]. They are typically solitary, range in size from several mm to more than 5 cm, and are found anywhere within the liver. Symptoms arise from distension of Glisson's capsule or mass effect by lesions in the left hepatic lobe. Vascular spaces within the tumor may contain thrombi and subsequently develop calcifications.

Imaging Characteristics

Although tumor calcifications can be demonstrated on plain abdominal radiographs, they are not specific for hepatic hemangiomas and therefore warrant additional imaging. Ultrasound may show a well-demarcated, homogeneous, and hyperechoic lesion with some variation (Figures 1A, 1B). Similarly, hepatic hemangiomas appear as well-demarcated, homogeneous masses on both non-contrast-enhanced CT and MRI scans. Contrast studies depict discontinuous peripheral nodular enhancement and slow centripetal filling on delayed images (Figures 2A-2D) [3].

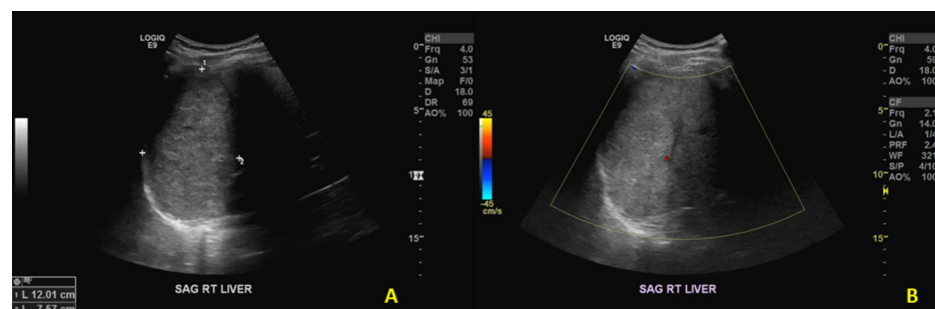

FIGURE 1: Liver ultrasound, sagittal view

Received 12/09/2019
Review began 01/18/2020
Review ended 01/27/2020
Published 01/29/2020

© Copyright 2020

Patacsil et al. This is an open access article distributed under the terms of the Creative Commons Attribution License CC-BY 3.0., which permits unrestricted use, distribution, and reproduction in any medium, provided the original author and source are credited.

How to cite this article

Patacsil S J, Noor M, Leyva A (January 29, 2020) A Review of Benign Hepatic Tumors and Their Imaging Characteristics. Cureus 12(1): e6813. DOI 10.7759/cureus.6813

A. Sagittal ultrasound image of the liver demonstrating a hyperechoic mass within the liver with increased posterior through transmission. B. Doppler evaluation of this mass reveals no significant internal flow

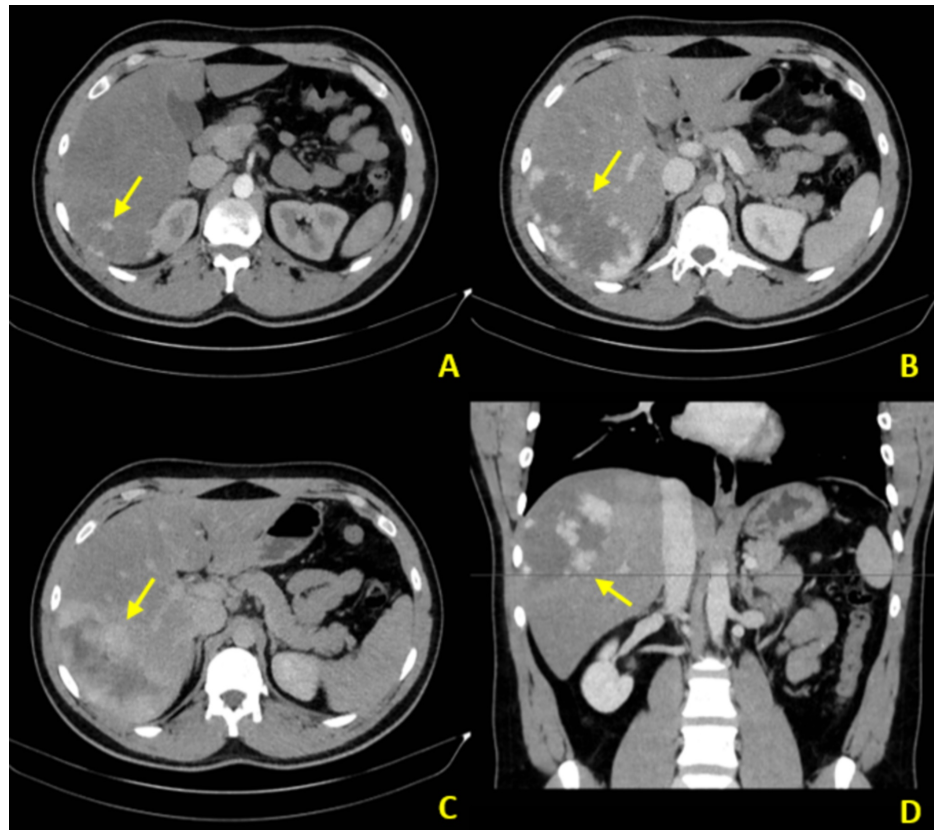

FIGURE 2: Triple-phase contrast-enhanced CT images

CT: computed tomography

A. Late arterial phase axial CT image in the same patient demonstrates discontinuous peripheral nodular enhancement (arrow) – classic for hepatic cavernous hemangiomas. B. Portal venous phase axial CT image at a more superior slice more clearly demonstrates the enhancement pattern (arrow). C. Venous phase axial CT image demonstrates slow centripetal filling (arrow). D. Portal venous phase coronal CT image provided to demonstrate location of hemangioma (arrow)

Focal nodular hyperplasia

FNH is the second most common benign tumor of the liver. The prevalence of FNH in the general population has been estimated to be approximately 3% in a necropsy study series [4]. Similar to hepatic hemangiomas, FNH has a tendency to occur in adult females, albeit asymptotically.

Although its pathogenesis is not entirely clear, FNH is thought to develop following a hemodynamic disruption within the liver parenchyma. Our understanding of FNH as a hyperplastic adaptation is supported by an increased incidence in individuals with hepatic hemangiomas and extensive portal hypertension [5]. Large FNH may manifest with a centrally located scar on gross examination. Microscopically, FNH also undergoes a bile ductular reaction at the fibrous septa.

Imaging Characteristics

FNH has variable echogenicity on ultrasound and infrequently demonstrates a stellate pattern in approximately 20% of patients [6]. CT scans of FNH feature hypodense lesions that display homogeneous arterial phase enhancement (Figure 3). Since many patients undergoing evaluation for FNH are reproductive-aged females, MRI is sometimes preferred over CT to avoid radiation exposure. Hepatobiliary MRI contrast agents, such as Eovist (Bayer AG, Leverkusen, Germany), reliably distinguish between FNH and other focal hepatic lesions since the former retain contrast in the hepatobiliary phase (Figures 4A-4D) [7].

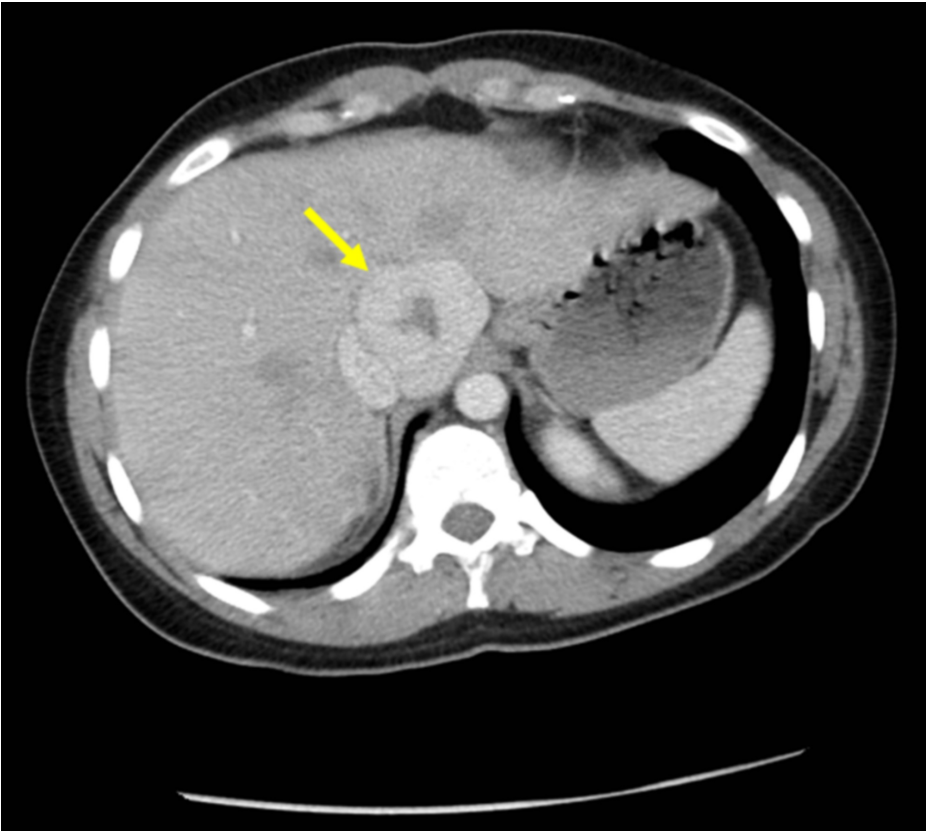

FIGURE 3: Contrast-enhanced abdominal CT

CT: computed tomography

Contrast-enhanced CT in portal venous phase demonstrates an enhancing mass with central non-enhancement. Imaging characteristics favor focal nodular hyperplasia

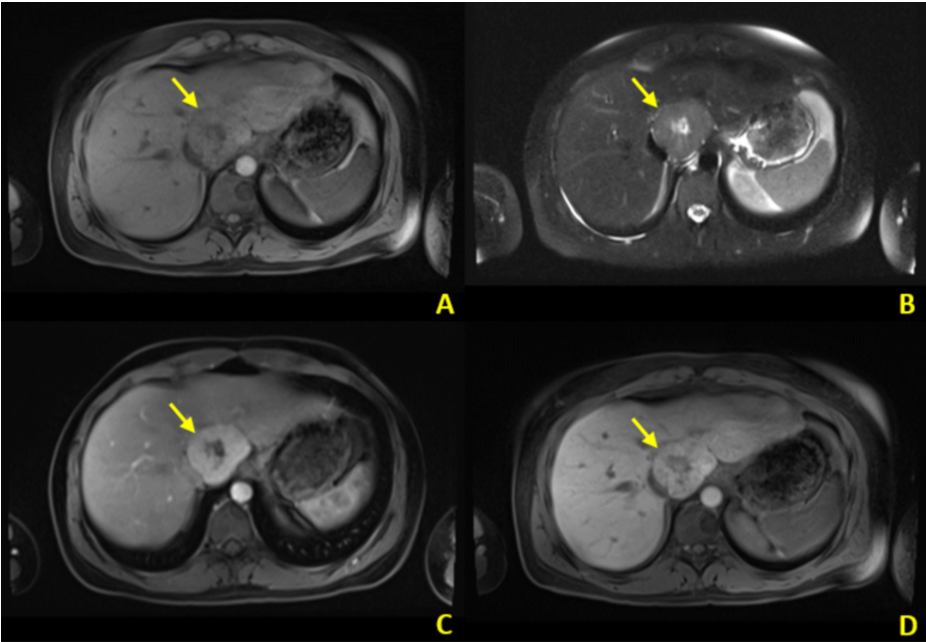

FIGURE 4: Contrast-enhanced abdominal MRI

MRI: magnetic resonance imaging

Contrast-enhanced (hepatobiliary agent) MRI of the same patient. A. T1 axial MR image demonstrates T1

isointense signal peripherally with a central focus of T1 hypointensity. B. T2 axial MRI demonstrates central T2 hyperintensity with relatively decreased signal in the periphery. C. Contrast-enhanced T1 MRI in bolus phase demonstrates peripheral enhancement of the mass. D. Contrast-enhanced T1 MR image in delayed/hepatobiliary phase demonstrates persistent contrast enhancement. Imaging characteristics favor FNH and confirm CT findings

Hepatic adenoma

HAs are the third most common benign tumors of the liver. Of the three benign hepatic tumors discussed in this paper, HAs have the poorest estimations of prevalence in the general population. The incidence of HAs in nonusers of oral contraceptives (OCs) is approximately one per million and increases nearly fourfold in female users of OCs [8]. The association of HAs with OCs is particularly strong in those who have been taking OCs for longer than 24 months. In addition to those taking long-term oral contraceptives, patients taking exogenous anabolic androgenic steroids or those with glycogen storage disease appear to have a relatively greater risk of developing HAs [9,10].

HAs histologically appeared as benign nodules of proliferating hepatocytes that may demonstrate steatosis and glycogen storage. HAs lack bile ducts and ductules, which helps to distinguish them from FNH. They ordinarily occur as solitary nodules with diameters ranging from less than 1 cm to greater than 15 cm. In a condition called hepatic adenomatosis, however, they are present in numbers greater than 10 [11].

Bleeding Risk and Malignant Transformation

Although the majority are asymptomatic, HAs do possess additional risks that need to be considered. HAs greater than 7 cm in diameter and those located directly underneath the hepatic capsule may spontaneously rupture and cause hemorrhage. Additionally, the development of hepatocellular carcinoma (HCC) in patients lacking a prior history of chronic liver disease has been documented [12].

Imaging Characteristics

On CT scan, HAs appear as well-demarcated, isointense lesions with peripheral enhancement (Figure 5). T1-weighted MRI shows hyperintense lesions due to hepatocellular steatosis and glycogen. HAs undergo early arterial phase enhancement and may take up Eovist during the portal venous phase, but they will not characteristically retain contrast during the hepatobiliary phase, which distinguishes HAs from FNH (Figures 6A-6D) [13].

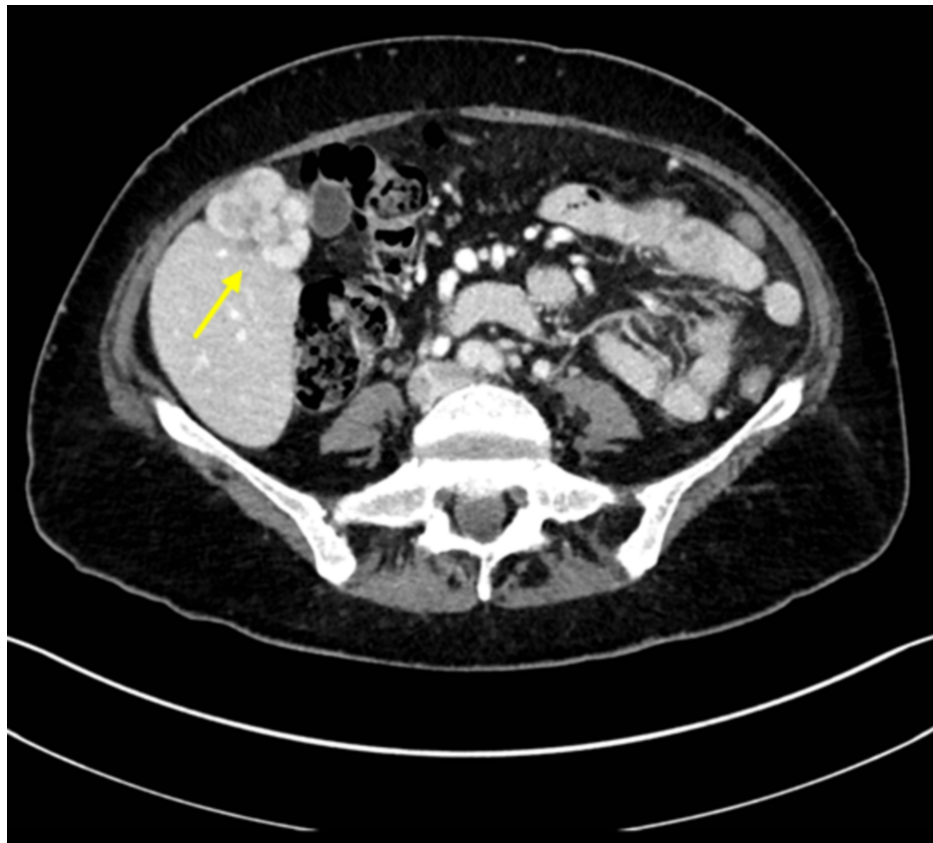

FIGURE 5: Contrast-enhanced abdominal CT

CT: computed tomography

CT image of a 38-year-old female on oral contraceptives. Portal venous phase contrast-enhanced axial CT image demonstrates a multilobulated mass with heterogeneous enhancement. This was a biopsy-proven adenoma

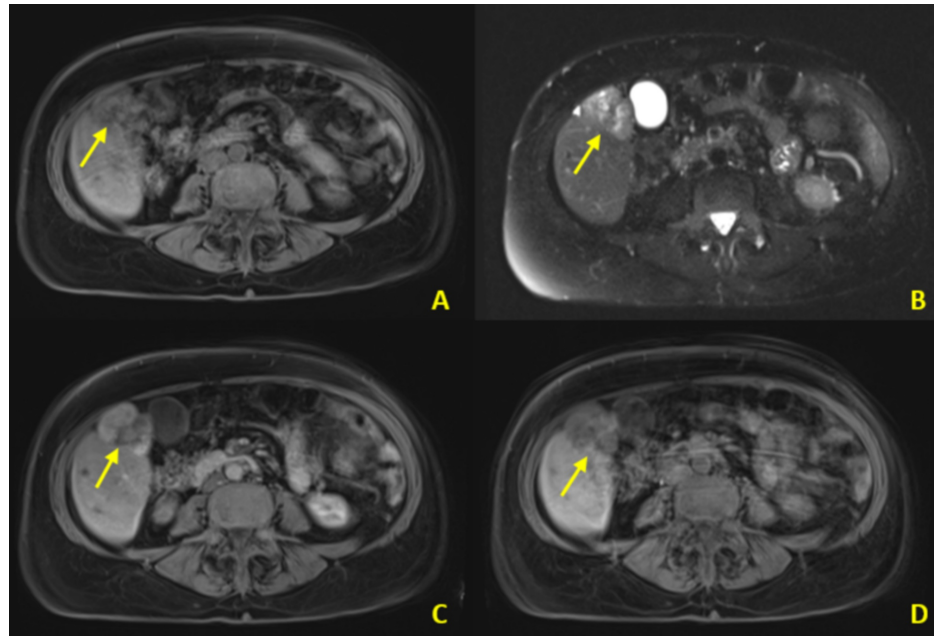**FIGURE 6: Contrast-enhanced abdominal MRI**

MRI: magnetic resonance imaging

Contrast-enhanced (hepatobiliary agent) MRI from the same patient as in Figure 5. A. The mass demonstrates T1 hypointensity (arrow). B. There are scattered regions of T2 hyperintensity within the mass. C. Contrast-enhanced T1 bolus phase demonstrates early arterial enhancement. D. Contrast-enhanced T1 hepatobiliary phase image demonstrates relative wash-out of the mass compared to surrounding hepatic parenchyma. Enhancement pattern is consistent with a benign adenoma in this young female

Management

Individual malignancy risk will help to guide management for patients with any history of liver disease. The American Association for the Study of Liver Disease (AASLD) recommends surveillance ultrasound exams for patients with cirrhosis as they are at the greatest risk for developing HCC, which can deceptively demonstrate benign radiologic findings [14]. For these patients, subthreshold lesions of less than 10 mm in diameter require short interval follow-up to determine stability. Larger HCC lesions can often be noninvasively diagnosed because they are more likely to demonstrate abnormal enhancement patterns, extracapsular extension, and vascular invasion.

Hepatic hemangiomas less than 5 cm at initial presentation typically do not require follow-up imaging, as they often remain stable. Hepatic hemangiomas that demonstrate rapid growth may require arterial embolization or radiotherapy prior to resection [15]. FNH is similarly managed and resection is only necessary for symptomatic patients or if diagnostic imaging remains uncertain.

Since the growth of HAs is strongly correlated to the use of oral contraceptives and steroids, discontinuing these agents and follow-up imaging are appropriate for confirmed lesions of less than 5 cm. HAs greater than 7 cm are particularly prone to bleeding due to hypervascularization and fragile sinusoids and will require closer monitoring.

Conclusions

Hepatic hemangiomas, FNH, and HAs are the three most common benign hepatic tumors. In practice, they are differentiated from each other based on the patient's demographics, history of oral contraceptive or

steroid use, and comorbidities such as glycogen storage disease and hepatic adenomatosis. Additionally, their characteristic radiologic findings allow clinicians to noninvasively diagnose and manage uncomplicated patients who possess no risk of malignancy. Patients with risk factors for HCC may require management as suggested in the referenced guidelines.

Additional Information

Disclosures

Conflicts of interest: In compliance with the ICMJE uniform disclosure form, all authors declare the following: **Payment/services info:** All authors have declared that no financial support was received from any organization for the submitted work. **Financial relationships:** All authors have declared that they have no financial relationships at present or within the previous three years with any organizations that might have an interest in the submitted work. **Other relationships:** All authors have declared that there are no other relationships or activities that could appear to have influenced the submitted work.

References

1. Mocchegiani F, Vincenzi P, Coletta M, et al.: Prevalence and clinical outcome of hepatic haemangioma with specific reference to the risk of rupture: a large retrospective cross-sectional study. *Dig Liver Dis.* 2016, 48:309-314. [10.1016/j.dld.2015.09.016](https://doi.org/10.1016/j.dld.2015.09.016)
2. Glinkova V, Shevah O, Boaz M, Levine A, Shirin H: Hepatic haemangiomas: possible association with female sex hormones. *Gut.* 2004, 53:1352-1355. [10.1136/gut.2003.038646](https://doi.org/10.1136/gut.2003.038646)
3. Caseiro-Alves F, Brito J, Araujo AE, et al.: Liver haemangioma: common and uncommon findings and how to improve the differential diagnosis. *Eur Radiol.* 2007, 17:1544-1554. [10.1007/s00330-006-0503-z](https://doi.org/10.1007/s00330-006-0503-z)
4. Karhunen PJ: Benign hepatic tumours and tumour like conditions in men. *J Clin Pathol.* 1986, 39:183-188. [10.1136/jcp.39.2.183](https://doi.org/10.1136/jcp.39.2.183)
5. Vilgrain V, Uzan F, Brancatelli G, Federle MP, Zappa M, Menu Y: Prevalence of hepatic hemangioma in patients with focal nodular hyperplasia: MR imaging analysis. *Radiology.* 2003, 229:75-79. [10.1148/radiol.2291021284](https://doi.org/10.1148/radiol.2291021284)
6. Di Stasi M, Caturelli E, De Sio I, Salmi A, Buscarini E, Buscarini L: Natural history of focal nodular hyperplasia of the liver: an ultrasound study. *J Clin Ultrasound.* 1996, 24:345-350. [10.1002/\(SICI\)1097-0096\(199609\)24:7<345::AID-JCU3>3.0.CO;2-B](https://doi.org/10.1002/(SICI)1097-0096(199609)24:7<345::AID-JCU3>3.0.CO;2-B)
7. Mortelé KJ, Praet M, Van Vlierberghe H, Kunnen M, Ros PR: CT and MR imaging findings in focal nodular hyperplasia of the liver: radiologic-pathologic correlation. *AJR Am J Roentgenol.* 2000, 175:687-692. [10.2214/ajr.175.3.1750687](https://doi.org/10.2214/ajr.175.3.1750687)
8. Rooks JB, Ory HW, Ishak KG, Strauss LT, Greenspan JR, Hill AP, Tyler CW Jr: Epidemiology of hepatocellular adenoma: the role of contraceptive use. *JAMA.* 1979, 242:644-648. [10.1001/jama.1979.03300070040020](https://doi.org/10.1001/jama.1979.03300070040020)
9. Labruno P, Trioche P, Duvaltier I, Chevalier P, Odièvre M: Hepatocellular adenomas in glycogen storage disease type I and III: a series of 43 patients and review of the literature. *J Pediatr Gastroenterol Nutr.* 1997, 24:276-279. [10.1097/00005176-199703000-00008](https://doi.org/10.1097/00005176-199703000-00008)
10. Socas L, Zumbado M, Pérez-Luzardo O, Ramos A, Pérez C, Hernández JR, Boada LD: Hepatocellular adenomas associated with anabolic androgenic steroid abuse in bodybuilders: a report of two cases and a review of the literature. *Br J Sports Med.* 2005, 39:e27. [10.1136/bjism.2004.013599](https://doi.org/10.1136/bjism.2004.013599)
11. Greaves WO, Bhattacharya B: Hepatic adenomatosis. *Arch Pathol Lab Med.* 2008, 132:1951-1955. [10.1043/1543-2165-132.12.1951](https://doi.org/10.1043/1543-2165-132.12.1951)
12. Cho SW, Marsh JW, Steel J, et al.: Surgical management of hepatocellular adenoma: take it or leave it? *Ann Surg Oncol.* 2008, 15:2795-2803. [10.1245/s10434-008-0090-0](https://doi.org/10.1245/s10434-008-0090-0)
13. Campos JT, Sirlin CB, Choi JY: Focal hepatic lesions in Gd-EOB-DTPA enhanced MRI: the atlas. *Insights Imaging.* 2012, 3:451-474. Accessed: January 29, 2020: <https://www.ncbi.nlm.nih.gov/pubmed/22700119>. [10.1007/s13244-012-0179-7](https://doi.org/10.1007/s13244-012-0179-7)
14. Marrero JA, Kulik LM, Sirlin CB, et al.: Diagnosis, staging, and management of hepatocellular carcinoma: 2018 practice guidance by the American Association for the Study of Liver Diseases. *Hepatology.* 2018, 68:723-750. [10.1002/hep.29913](https://doi.org/10.1002/hep.29913)
15. Firouznia K, Ghanaati H, Alavian SM, et al.: Management of liver hemangioma using trans-catheter arterial embolization. *Hepat Mon.* 2014, 14:e25788. [10.5812/hepatmon.25788](https://doi.org/10.5812/hepatmon.25788)