

# Pulmonary Manifestations in Rheumatological Diseases

Received 08/30/2022  
Review began 09/09/2022  
Review ended 09/18/2022  
Published 09/26/2022

© Copyright 2022  
Aurangabadkar et al. This is an open access article distributed under the terms of the Creative Commons Attribution License CC-BY 4.0., which permits unrestricted use, distribution, and reproduction in any medium, provided the original author and source are credited.

Gaurang M. Aurangabadkar <sup>1</sup>, Milind Y. Aurangabadkar <sup>2</sup>, Sumer S. Choudhary <sup>1</sup>, Saood N. Ali <sup>3</sup>, Shafee M. Khan <sup>1</sup>, Ulhas S. Jadhav <sup>4</sup>

1. Respiratory Medicine, Datta Meghe Medical College, Datta Meghe Institute of Medical Sciences, Nagpur, IND 2. Rheumatology, Arthritis and Rheumatism Clinic, Nagpur, IND 3. Respiratory Medicine, NKP Salve Institute of Medical Sciences, Nagpur, IND 4. Respiratory Medicine, Jawaharlal Nehru Medical College, Datta Meghe Institute of Medical Sciences, Wardha, IND

Corresponding author: Milind Y. Aurangabadkar, doctormilind@rediffmail.com

## Abstract

Pulmonary involvement complicates the various aspects of care in patients suffering from autoimmune disorders. The epidemiological data generated over the last 10 to 15 years have improved the overall understanding of the risk factors and pathophysiological mechanisms involved in pulmonary involvement in rheumatological conditions. Recent advances in genetics have provided superior insight into the pathogenesis of autoimmune diseases and the underlying pulmonary involvement. This review article provides a concise overview of the four most common rheumatological conditions associated with pulmonary involvement: systemic lupus erythematosus (SLE), dermatomyositis/polymyositis, rheumatoid arthritis (RA), and systemic sclerosis (SSc). The clinical, epidemiological, and genetic aspects of these diseases are summarized in this article with particular emphasis on the characteristic patterns of pulmonary involvement in radiological imaging and various treatment options for each of these autoimmune diseases and their lung manifestations.

**Categories:** Internal Medicine, Pulmonology, Rheumatology  
**Keywords:** pulmonary arterial hypertension, bronchiectasis, interstitial lung disease, limited systemic sclerosis, rheumatoid arthritis, dermatomyositis, systemic lupus erythematosus

## Introduction And Background

In rheumatological conditions, auto-immune mediated pulmonary damage is a relatively frequent finding. Pulmonary involvement in these patients is a major factor that influences the disease prognosis, affecting both morbidity and mortality. There is a considerable variation in the modes of lung presentation in patients affected by rheumatic diseases, with some diseases having characteristic presentation patterns concerning the lung structures involved (Table 1) [1].

RHEUMATIC DISEASE	PAH	PLEURAL	AIRWAYS	ILD
Systemic lupus erythematosus	+	+++	+	+
Myositis	+	-	-	+++
Systemic sclerosis	+++	-	-	+++
Rheumatoid arthritis	+	++	++	++

TABLE 1: Presentation patterns of pulmonary involvement in various rheumatic diseases.

(The +/- signs denote the relative prevalence of each pattern of presentation, with – being none, + being low, and +++ being high)

PAH: pulmonary arterial hypertension

ILD: Interstitial lung disease

Cited and modified from [1]

In systemic lupus erythematosus (SLE) and rheumatoid arthritis (RA), there is a broad spectrum of pulmonary involvement affecting almost all respiratory tract structures, including both upper and lower respiratory tracts. In contrast, myositis and systemic sclerosis (SSc) patients show predominantly interstitial lung disease (ILD). The earliest clues could be lung manifestations in predicting or diagnosing the risk of

developing the rheumatic disease in the future. Depending on the underlying rheumatic disease, the specific cytokines and immune cells could be different even though they share a common pathophysiological mechanism of auto-immune mediated pulmonary injury.

The most typical manifestation of rheumatic disease-associated pulmonary involvement has been found to be ILD, with usual interstitial pneumonia (UIP) being the most frequently encountered pattern [2]. The rheumatic-disease-associated ILDs (RD-ILD) are classified as per the European Respiratory Society (ERS)/American Thoracic Society (ATS) classification revised in 2013, which categorized the various idiopathic interstitial cases of pneumonia (IIPs).

Temporal and spatial heterogeneity alongside areas of the normal lung parenchyma, fibroblastic foci, inflammation of the interstitium, and honeycombing, are the histopathological hallmarks of UIP.

On high-resolution computed tomography (HRCT), the characteristic findings are peripheral reticular opacities with a basal lung predominance, traction bronchiectasis, honeycombing, and minimal or absent ground-glass opacities (GGO) [3]. The non-specific interstitial pneumonia (NSIP) pattern, in contrast to UIP, shows a fairly homogenous appearance, primarily due to inflammatory mononuclear cell infiltration along with interstitial fibrosis of differing magnitudes. The HRCT findings in the NSIP pattern are GGOs and reticular shadowing with relatively preserved lung parenchymal architecture and no honeycombing [4]. The most common types of ILD in rheumatological diseases are UIP and NSIP [5,6].

It has been demonstrated in a study by Joo et al. that UIP associated with rheumatic disease has an overall better prognosis when compared to idiopathic pulmonary fibrosis (IPF) or idiopathic UIP [7]. It would be worthwhile to look for clinical evidence of rheumatological diseases in newly diagnosed cases of IPF. The objective of this review article is to update clinicians regarding pulmonary involvement in rheumatic diseases, namely: SLE, RA, myositis, and SSc, with special reference to its epidemiology, clinical features, pathogenesis, and therapeutic options.

Review

Rheumatoid arthritis-associated pulmonary involvement

Almost all components of the pulmonary structure are potential targets for injury in patients with RA with lung involvement [1]. In more than 50% of unsegregated RA patients, HRCT studies revealed bronchiectasis and ILD as the most common pulmonary abnormalities, followed by involvement of the pleura and the pulmonary vasculature [8,9]. The majority of pulmonary diseases are first encountered in the first five years after the diagnosis of RA [10], with the earliest manifestation being airway disease [11]. ILD is associated with a poor prognosis for the patient and needs early and specific attention [12]. In the general population, the lifetime risk of ILD has been found to be 0.9%, as compared to 7.7% in patients with RA [12]. More than 50% of RA-ILD patients have UIP as the predominant histopathological pattern, as compared to other rheumatic diseases in which NSIP is by far the most frequently found pattern [6].

Most studies [13,14] identify the following risk factors for RA-ILD as given in Table 2:

RISK FACTORS FOR RA-ILD
Male sex
Elderly patients
History of tobacco smoking
Increased titers of rheumatoid factor
Elevated titers of anti-cyclic citrullinated protein antibodies [Anti- CCP antibodies]
RA severity
Duration of RA

**TABLE 2: Risk factors associated with an increased risk of developing interstitial lung disease in patients with rheumatoid arthritis**

RA: Rheumatoid arthritis

[13]

RA-associated ILD may vary clinically from relatively symptom-free to a rapid worsening of disease status. The rate of clinically significant disease progression varies according to the decline in lung function, disease extent, and, most importantly, the histopathological pattern of the ILD. The factors associated with an overall dismal prognosis were found to be a rapidly progressive decline in lung function, extensive disease, and a UIP pattern on histopathology [13,15]. The death hazard ratio in RA-ILD cases was found to be tripled as compared to those patients without the same [12]. Post-ILD diagnosis, the five-year mortality rate in patients can range from 35% to 39% [12,16].

Rheumatic-disease-associated ILD has been found to be rarely associated with an acute exacerbation (AE), which may prove to be fatal and is associated with sudden respiratory status deterioration [17], and is characterized in radiological studies by the onset of the development of new consolidations or GGOs with underlying superimposed reticular shadowing. This condition has been found to be linked to 2.5-fold increased mortality risk in subjects with RA-ILD, with about 64% of the patients dying during the initial episode of acute exacerbation [18]. The factors associated with AE in patients with RA were found to be a history of methotrexate therapy, UIP pattern, and older age at the time of diagnosis of ILD. The clinical course for non-UIP RA-associated ILD has been found to be different as compared to the UIP pattern in HRCT studies [19]. The UIP pattern was linked to a rapid decline in lung function, an increased frequency of hospitalization, and the requirement of oxygen therapy during the same [20]. The elevated mortality rate in RA-ILD patients can be partly explained by the higher prevalence of the UIP pattern.

Genetic Mechanisms Involved in RA and RA-Associated ILD

The two genetic factors that are most closely implicated in the development of RA were found to be major histocompatibility complex, class II, DR Beta 1 (HLA-DRB1) alleles, and shared epitope (SE). These alleles were demonstrated to have an elevated affinity for binding to citrullinated proteins in contrast to normal proteins [21]. The shared pathogenesis, especially concerning the immunological and genetic mechanisms of RA and RA-associated ILD, has been depicted in Figure 1.

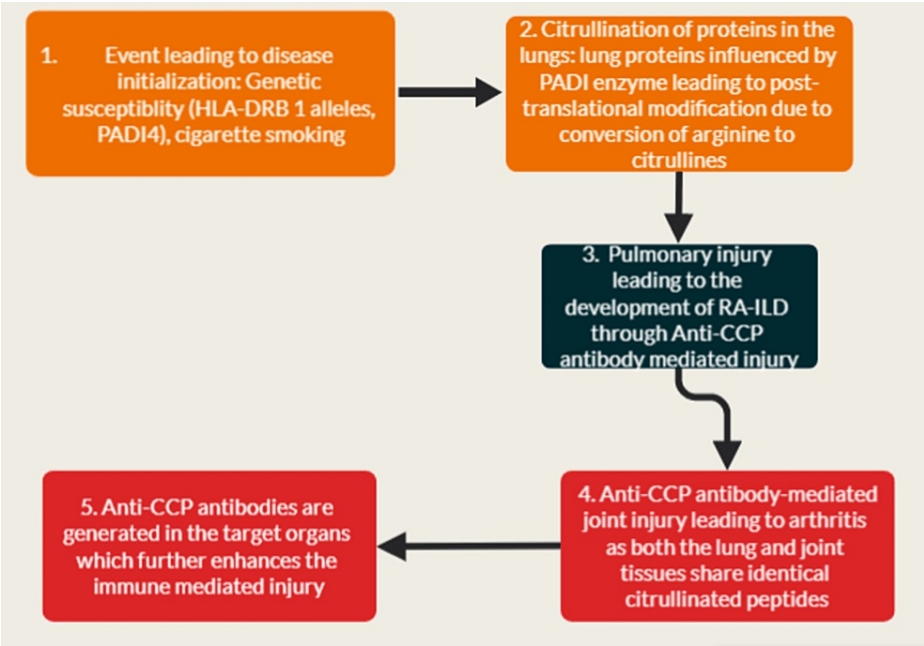

**FIGURE 1: A schematic diagram showing the common pathogenetic pathways involved in the development of both RA and RA-ILD**

PADI4: Peptidyl arginine deiminase 4

HLA DRB1: Human leukocyte antigen major histocompatibility complex, class II, DR Beta 1

RA-ILD: Rheumatoid arthritis-associated interstitial lung disease

Anti-CCP: Anti-cyclic citrullinated peptide

Image credits: Original flowchart made by Dr. Gaurang Aurangabadkar

Tobacco smoking acts as a trigger for the citrullination of protein in the pulmonary tissues [22]. The

development of anti-CCP antibody-positive RA can be attributed to the interaction between SE and smoking [23]. For both RA and RA-ILD, smoking has been recognized to be an important risk factor [14], as well as sharing two disease predictors in common, namely: anti-CCP antibodies and RA Factor. An inference from these findings can be that, particularly in smokers, RA starts in the lungs and that the associated pulmonary involvement is a sequela of the environmental and genetic interaction as shown in Figure 1. Therefore, smoking can be considered as a variable that adds insult to the injury, leading to the triggering of anti-CCP antibody production in the lung tissues (Figure 1). Table 3 summarizes the findings from various studies [24-28] that support this common pathophysiology hypothesis.

Factors that are common in the pathophysiology of RA-ILD and RA
Identical citrullinated proteins are shared in both synovial and bronchial tissues in patients with RA.
In the pre-clinical phase of RA, the presence of anti-CCPs is associated with both airway disease and ILD.
Both RA factors and anti-CCP antibodies are found to be positive in lung tissues prior to being found positive in serum.
In patients with early RA, there is a local production of anti-CCP antibodies.
In patients with RA-associated ILD, a broader epitope has been found to be spreading.

**TABLE 3: Common factors in the pathophysiology of RA and RA-ILD**

RA-ILD: Rheumatoid arthritis-associated interstitial lung disease

Anti-CCP: Anti-cyclic citrullinated peptide

[24]

In a contrasting study done in Japan [29], it was found that SE was associated with a reduced risk of RA-associated ILD. Other studies found that in the Japanese population, HLA-DRB 1\*15 and \*16 and HLA-DR2 were associated with a higher risk of developing RA-associated ILD [29,30] and UIP [31]. In the UK population, it was found that the risk of ILD in RA patients was higher with HLA-DRB1\*07 [32]. Other mutations that are shared with RA-ILD are PARN, RTEL1, and TERT, as per a whole exome sequencing study [33].

Treatment of RA-ILD

Due to the paucity of randomized placebo-controlled trials, the management of RA-associated ILD is mostly empirical. In a patient presenting with an acute exacerbation of RA-ILD, high-dose corticosteroid therapy (1 mg/kg body weight of prednisolone or equivalent dose of another corticosteroid), combination therapy with immunosuppressive drugs such as mycophenolate mofetil (MMF), azathioprine, and cyclophosphamide (CYC), may also be administered in selected patients [34].

In patients with RA-associated ILD who received MMF therapy, a reduction in the corticosteroid dosage along with a substantial improvement in the diffusion capacity of carbon monoxide [DLCO] and forced vital capacity [FVC] was noted [34]. Two studies were done to assess the effect of rituximab in refractory RA-ILD. One was a study done at a single center that described no appreciable effects [35] on the disease course, while another case series showed moderate success post-therapy with rituximab [36]. Many studies are currently ongoing to assess the role of pirfenidone in RA-ILD. It is FDA approved for IPF, working as an anti-fibrotic drug through currently poorly understood pathways. An adequate response to immunosuppressants and steroids is seen in subjects with the non-UIP pattern. The factor of utmost importance in virtually all patients with RA-ILD is an urgent cessation of smoking.

Airway Diseases Associated with Rheumatoid Arthritis

RA can affect both the upper and lower respiratory tract, with the commonest mode of upper airway presentation being cricoarytenoid arthritis, which was found in nine out of 15 patients on HRCT of the neck, but only two patients were diagnosed on laryngoscopy examination, which might suggest that it is rare to find clinically significant involvement [37]. On HRCT examination, 39% to 60% of RA patients showed some evidence of airway involvement [38,39]. The clinical presentations of these patients can be dysphonia, dysphagia, odynophagia, or hoarseness of voice. In very rare cases, there can be significant upper airway obstruction, leading to airway compromise and the need for urgent endotracheal intubation. As per existing literature [40, 41], bronchiectasis and bronchiolitis are the primary manifestations of RA in the lower respiratory tract. In patients with RA, the prevalence of bronchiectasis leading to clinical manifestations has been shown to be 2.7%, as compared to a prevalence of 0.03% in the general population [42]. Some studies

have reported findings of bronchiectasis long before clinically evident RA, while others have demonstrated bronchiectasis to be a late complication of RA [43,44]. Positive auto-antibodies and raised disease activity were found to have a higher association with bronchiectasis in patients with RA than in healthy controls [45]. Patients with RA treated with disease-modifying anti-rheumatic drugs (DMARDs) with underlying bronchiectasis are at a higher risk of infectious complications such as pneumonia. Mortality rates of more than 7.3 times as compared to the general population have been demonstrated in patients with RA with radiological findings of bronchiectasis [46]. In genetically predisposed subjects, chronic antigenic stimulation due to long-standing bacterial infection in bronchiectasis can lead to RA through immune-mediated pathways [47]. Life-long non-smoker patients with RA were found to have a higher prevalence of bronchiectasis at about 25% [48]. In patients with RA, airway pathology was found to be linked to SE [49], and this common genetic factor conferring increased risk can explain the association between RA and bronchiectasis. Small airway disease can manifest in patients with RA as obliterative or follicular bronchiolitis. Hyperplastic lymphoid cells with reactive germ cell centers within the bronchiolar walls are a characteristic histopathological finding in the follicular type of bronchiolitis [50]. The prognosis for both of these conditions has been reported to be dismal [51].

#### *Vascular Diseases in Rheumatoid Arthritis*

In patients with RA, the small to medium-sized blood vessels are primarily affected by destructive inflammatory infiltration. These changes are described pathologically as rheumatoid vasculitis. Cutaneous manifestations of vasculitis and neuropathy are more common as compared to primary pulmonary vasculitis. In patients with RA, findings of pulmonary arterial hypertension (PAH) are rarely seen.

### **Pulmonary manifestations in myositis**

The predominant pulmonary manifestation in myositis has been found to be ILD. PAH may also be encountered in these patients but is generally a sequela of ILD [52]. The respiratory and pharyngeal muscles may be affected in myositis, leading to two crucial and serious complications: hypoventilation-associated respiratory failure and pneumonia secondary to aspiration.

#### *Clinical and Epidemiological Characteristics of ILD Associated with Myositis*

In patients with myositis, ILD prevalence ranges from 23% to 65% [53,54] but has been found to be as high as 70% when anti-aminoacyl tRNA synthetase antibody syndrome is present [55]. ILD is usually found initially in combination with early myositis but can manifest prior to or after musculoskeletal and dermatological manifestations are evident [53-57]. ILD associated with myositis usually presents with three characteristic patterns based on respiratory symptoms, namely: an asymptomatic form usually with subclinical disease; chronic disease with slow symptom progression; and rapidly progressive disease with an acute presentation [57]. The most common variant is the chronic form, which presents with a dry cough and gradually progressive dyspnea of insidious onset. Asymptomatic or sub-clinical ILD is present in about 30% of patients with dermatomyositis and polymyositis [58], and this relative absence of overt symptoms stresses the need for respiratory screening for all patients with myositis, particularly anti-Jo-1 antibody-positive patients. The histopathological finding in the rapidly progressive variant is diffuse alveolar damage [DAD], and this variant is usually accompanied by constitutional symptoms such as anorexia, lethargy, malaise, and fever [53]. ILD with a rapidly progressive course is well documented in patients with amyopathic dermatomyositis who present with the typical cutaneous manifestations of dermatomyositis such as a heliotrope rash and Gottron's papules but have the absence of musculoskeletal symptoms [58,59]. These patients have an elevated mortality rate and an overall dismal prognosis with poor response in spite of aggressive therapy [53]. In all three clinical presentations, the five-year survival rates are about 70% [53]. In myositis-associated ILD, DAD and cryptogenic organizing pneumonia [COP] and DAD are frequently observed [60] in histologic patterns, in addition to UIP and NSIP [55]. Rapidly progressive ILD is also associated with anti-melanoma differentiation-associated gene 5 antibodies [anti-MDA5] [61,62].

#### *Treatment of Myositis-Associated ILD*

The first-line therapy in the management of myositis with ILD is high-dose corticosteroid therapy. When given monotherapy with corticosteroids, a response rate of about 50% has been demonstrated [57]. Augmentation therapy with immunosuppressive drugs such as MMF and cyclophosphamide has also been tried in myositis-ILD. Retrospective studies have shown the efficacy of rituximab in ILD patients [63]. Other biological therapies under evaluation for their effectiveness in myositis are abatacept, sifalimumab, and tocilizumab [64].

### **Pulmonary manifestations in systemic sclerosis (SSc)**

Systemic sclerosis is an auto-immune disorder that is characterized by vascular injury, activation of immunological pathways, and fibrosis. The hallmark of the disease is fibrotic tissue changes predominantly in the skin, which may affect other internal organs. The main pulmonary manifestations of SSc are PAH and ILD, both of which contribute to increased mortality rates of 28% and 33%, respectively [65]. There are two subsets of SSc, namely, limited, which is associated with anti-centromere antibodies, and diffuse, which is

associated with anti-topoisomerase I antibodies, both of which are associated with PAH and ILD. However, the limited subset shows a higher prevalence of PAH, while the diffuse subset shows a higher prevalence of ILD.

#### *Systemic Sclerosis-Associated ILD (SSc-ILD)*

The prevalence of ILD has been found to be 90% in SSc patients, although results vary on the basis of the imaging modality used and the demographic characteristics of the study population [66]. As compared to lung function tests, which may demonstrate high false negative rates in early stages, HRCT thorax has excellent sensitivity and specificity for the diagnosis of ILD, even in early disease stages [67]. On the basis of chest radiography alone, ILD was demonstrated in 35% of limited subset SSc patients in comparison to 53% in the diffuse subset, as per the European Scleroderma Trials and Research (EUSTAR) group [68]. Moderate to severe restrictive lung disease was seen in about 40% of SSc patients [69]. The majority of the decline in lung function is seen within the initial four to five years post-onset of non-Raynaud's clinical features, after which the decline may show an indolent course [70]. The best predictors of the risk of disease progression have been found to be extensive pulmonary fibrosis and reduced forced vital capacity (FVC) values [71,72]. The various other risk factors conferring a higher risk of disease progression were identified to be male sex, abnormal capillaroscopy pattern of the nail folds, positive anti-topoisomerase antibodies (ATA), tobacco smoking, and African ethnicity [73,74]. Multiple cross-sectional studies have demonstrated that a greater magnitude of lung function impairment is seen in patients with findings of esophageal dilation on HRCT thorax [75,76]. On pulmonary function tests (PFT), esophageal dilation was shown to have a negative correlation with DLCO and FVC readings [75]. The characteristic findings on HRCT chest in SSc-associated ILD were found to be bronchogenic lung involvement with fibrosis in a centrilobular distribution [77].

These findings, correlating the esophageal diameter and degree of lung function impairment, can provide a plausible theory of micro-aspiration leading to disease progression in SSc-associated ILD. Both gastro-esophageal reflux disease (GERD) and micro-aspiration have been implicated in the pathogenesis of IPF [78]. The commonest disease pattern in SSc-associated ILD on both HRCT and histopathology has been found to be NSIP [66], and GGOs may also be seen, and the reversal is rarely seen even after therapy [79]. A systematic review and meta-analysis for evaluating the mortality in patients of SSc demonstrated that as compared to the general population, SSc was associated with higher mortality and that 74.9% of patients survived after five years from the time of diagnosis, as compared to 62.5% patients surviving after 10 years [80].

#### *Genetic Mechanisms Involved in SSc-Associated ILD*

Large-scale genetic studies have identified major histocompatibility complex (MHC) class II as the most important susceptibility locus in patients with SSc [81]. Other genes conferring susceptibility to SSc are also implicated in increased susceptibility to other auto-immune diseases such as multiple sclerosis (MS), primary biliary cirrhosis (PBC), RA, SLE, and inflammatory bowel disease (IBD) [81]. The susceptibility genes can be classified into two types based on their functions: the first being the genes involved in inflammatory and immunological mechanisms such as apoptosis, autophagy, and clearance of DNA (PPARG, FAS, RHOB, and ATG5); and the second, being those genes that promote fibrosis and extracellular matrix (ECM) deposition. Even though there is marked fibrosis in SSc, the genes involved in immunological mechanisms are far more as compared to fibrosis genes. Rare variants involved in coding for fibrosis can be detected by whole exome sequencing, which identifies the susceptibility genes involved in ECM-mediated pathways (COL5A2, COL22A1, COL13A1, COL4A4) [82]. In patients with SSc, various studies have shown that epigenetic mechanisms such as modification of histones, DNA methylation, and non-coding RNAs are also involved in fibroblastic cells and immune cells [83,84].

#### *Management of SSc-Associated ILD*

The focus of the physician should be to treat patients with significant respiratory symptoms who have extensive or progressive disease, as patients who have an FVC of more than 80% on initial evaluation seldom show a fall in pulmonary function [85]. The main therapeutic effect of immunosuppressive and anti-inflammatory therapy in SSc-associated ILD is to stabilize pulmonary function rather than target improvements in the same. In patients with symptomatic ILD, cyclophosphamide showed some effectiveness, with a difference of 2.5% at the end of one year in the mean of the absolute FVC values as compared to the placebo group, as per the Scleroderma lung study [86]. Based on two randomized controlled trials [RCT] demonstrating the superior efficacy of cyclophosphamide over placebo in SSc-associated ILD, the European League Against Rheumatism (EULAR) 2017 guidelines recommend cyclophosphamide therapy over MMF in patients with SSc-ILD [86,87]. In patients with comorbid conditions and a history of drug toxicities, first-line therapy with MMF can be initiated. Clinical trials are underway to investigate the role of biological therapy with rituximab and tocilizumab, and early reports are promising [88,89]. Combination therapy with MMF, pirfenidone, and nintedanib needs further studies in the treatment of SSc-associated ILD.

#### *PAH Associated with Systemic Sclerosis*



The hallmarks of PAH are vasoconstriction, in-situ thrombosis, and aberrant proliferation in the pulmonary arteries. A diagnosis of PAH requires that the mean pulmonary artery pressure (mPAP) be greater than 20 mm Hg on right heart catheterization (RHC), as per the updated hemodynamic definitions [90]. Isolated PAH is the commonest form of PAH that is encountered in SSc and is considered to be a major complication associated with higher mortality rates if not diagnosed and treated early. When patients with SSc were evaluated by RHC, the prevalence of PAH ranged from 8% to 12% in patients classified as high-risk on echocardiography or with low DLCO values on lung function testing [91,92]. However, the prevalence varies across different studies due to differences in diagnostic modalities used and population demographics. The limited variant of SSc has been shown to have a higher prevalence of PAH and has been found to be present in almost 50% of patients with CREST syndrome [93]. The mean time interval between the diagnosis of SSc and the development of clinically significant PAH has been shown to be 6.3 years [94] and is therefore considered a late complication of SSc. In SSc patients who develop PAH, the prognosis has been shown to be dismal, and the main factor contributing to this elevated death rate has been shown to be a delay in diagnosis, as symptoms are mainly seen in patients with advanced disease. The factors conferring an elevated risk of developing PAH in SSc patients [95] are summarized in Table 4.

Elderly patients
Male sex
Positive anti-centromere antibodies [ACA]
Positive anti-fibrillar autoantibodies [AFA]
Digital ulcerations
CREST syndrome / Limited variant of SSc
Clinical findings of telangiectasia

**TABLE 4: Risk factors for PAH associated with systemic sclerosis**

CREST: calcinosis, Raynaud's phenomenon, esophageal dysmotility, sclerodactyly, and telangiectasia

SSc: systemic sclerosis

[95]

Other laboratory tests that are highly suggestive of PAH are an out-of-proportion reduction in DLCO values and a rise in levels of N-terminal pro-brain natriuretic peptide (NT-pro BNP) levels [96]. An echocardiogram can be used as an initial screening tool for PAH by measurement of the velocity of the tricuspid regurgitation jet (TR), and a value of TR jet velocity of more than 2.5 m/sec is considered to be a diagnostic threshold for PAH. The sensitivity of echocardiography for diagnosing PAH ranges from 40 to 90% [97].

*Treatment of SSc-PAH*

As per the American College of Rheumatology (ACR) 2013 recommendations regarding clinical monitoring and screening for PAH in rheumatological disorders, screening evaluation should be done with echocardiography, NT-pro BNP, DLCO, and PFT in all systemic sclerosis patients who have clinical features such as abnormalities in nail fold capillaries, sclerodactyly, presyncope, dyspnea on exertion, and fatigue, as well as those patients with positive auto-antibodies specific to SSc [98]. In SSc-associated ILD, the first line of therapy is calcium-channel blockers (CCB), which have a vasodilatory action on the pulmonary vasculature. In the case of rapidly progressive disease, CCBs may prove to be insufficient in controlling the deranged hemodynamics due to PAH as well as in the resolution of clinical symptoms. Phosphodiesterase-5 inhibitors (PDE-5), endothelin-1 receptor antagonists (ETRA), and systemic therapy with prostacyclin analogs have also been used in treating PAH [99]. However, other than intravenous epoprostenol, no other therapy has shown any significant survival benefits in PAH [100]. As per the SERAPHIN (Symptomatic Pulmonary Arterial Hypertension) trial, Macitentan, which is a non-selective ETRA, was shown to have efficacy in reducing the risk of PAH-associated death, with a risk reduction of 30% with a dose of 3mg and almost 50% with a dose of 10mg [101]. Further research is needed to explore the role of combination therapy in treating PAH, which targets all three components of the pathogenesis of the disease, namely: autoimmune-mediated damage, fibrotic changes, and vascular injury.

**Pulmonary manifestations of systemic lupus erythematosus (SLE)**

As seen in other rheumatic disorders, estimating the extent of pulmonary involvement in SLE also depends on the diagnostic modality used and the population demographics. The most important diagnostic

investigations are PFTs and HRCT thorax, which almost always reveal some pulmonary abnormalities even in an asymptomatic patient [102]. As seen in RA, the lung manifestations encountered in SLE can affect all the lung structure components: the airways, parenchyma, vasculature, and pleura [102].

#### *Airway Diseases in SLE*

Airway involvement is a relatively uncommon finding in SLE patients. However, when it is present, it usually involves both the upper and lower respiratory tracts. Involvement of the upper airways can lead to paralysis of the vocal cords, ulcerative lesions, and cricoarytenoid arthritis, and in rare cases, can cause necrotizing vasculitis with obstruction of the airways [103]. Coexistent bronchiectasis in patients with SLE can also be seen in imaging studies, although the clinical relevance of this finding is yet to be established [102]. Other rare airway presentations can include cryptogenic organizing pneumonia (COP) and bronchiolitis obliterans [104].

#### *Lung Parenchymal Diseases in SLE*

As compared to other connective tissue diseases, SLE patients have a lower prevalence of clinically significant ILD of up to 8% [105]. The most common ILD pattern has been found to be NSIP, while UIP has been found to be relatively uncommon [2]. In patients with progressive ILD with prominent clinical features, the management consists of immunosuppressive therapy with MMF, azathioprine, and cyclophosphamide, along with high-dose systemic corticosteroids.

#### *Vascular Diseases in SLE*

The primary manifestations of SLE in the lungs are diffuse alveolar hemorrhage (DAH) and PAH. The prevalence of PAH in patients with SLE has been demonstrated to be about 4% to 5% [106]. As per The Registry to Evaluate Early and Long-term PAH Disease Management (REVEAL registry), patients suffering from SLE with PAH had a one-year survival of about 94%, which was much better as compared to 82% in PAH associated with SSc [107]. A combination of vasodilatory drugs and immunosuppressive agents has been shown to be efficacious in the treatment of PAH in SLE patients [108]. DAH is considered to be a very rare but life-threatening manifestation of pulmonary involvement in SLE, with its estimated prevalence found to be less than 2% [109]. The mortality associated with DAH can be upwards of 50% [110]. The treatment in patients with DAH consists of high-dose systemic corticosteroids with immunosuppressive drugs along with intravenous immunoglobulins (IVIG) and plasma exchange, with studies showing a good response to rituximab therapy [111].

#### *Pleural Diseases Associated With SLE*

The commonest pleural pathology, found in almost half of all SLE patients, is pleural effusion [112]. Effusions can be both unilateral as well as bilateral. Laboratory examination of the pleural fluid in SLE-associated pleuritis is essential and usually reveals an exudative fluid with a raised total leucocyte count, predominantly lymphocytes or neutrophils, and a glucose level that can be either low or normal [113]. Further pleural fluid diagnostic testing for anti-nuclear antibodies (ANA) should be undertaken to narrow down the differential diagnosis, and an elevated ANA titer (greater than 1:160) is strongly suggestive of lupus pleuritis [114]. Pleural effusions that range from moderate to severe are usually responsive to oral corticosteroid therapy, while mild effusions show a good response to non-steroidal anti-inflammatory drugs (NSAIDs).

A rare and characteristic manifestation found in SLE patients is known as "shrinking lung syndrome". It is characterized clinically by shortness of breath, progressive reduction in lung volumes identified as an elevation of the diaphragm on chest x-ray or a restrictive pattern on PFT, and pleuritic chest pain. However, shrinking lung syndrome is a rare entity in SLE patients and is encountered in around 1% of SLE patients [115]. The various hypotheses for the pathogenesis of shrinking lung syndrome in SLE are summarized in Table 5.



Weakness of the respiratory muscles
Phrenic nerve palsy
Fibrotic changes in the diaphragm
Micro-atelectasis due to surfactant reduction
Inflammation of the pleura

**TABLE 5: Possible mechanisms involved in the pathogenesis of shrinking lung syndrome in SLE**

[115]

Treatment of shrinking lung syndrome involves the use of high-dose corticosteroid therapy, which has been demonstrated to have fairly good success rates [116]. Augmentation therapy with immunosuppressants may be considered in refractory cases, particularly rituximab [116]. Other strategies to improve diaphragmatic dysfunction are chest physiotherapy and the use of beta-adrenergic receptor agonists and theophylline.

Conclusions

The four main rheumatological disorders that affect the lungs are rheumatoid arthritis, systemic lupus erythematosus, myositis, and systemic sclerosis. Of these diseases, each demonstrates a characteristic pattern of pulmonary involvement and affects different structural components of the lung. The incidence, prevalence, response to treatment, and disease severity also vary in all these four diseases concerning the lung structures affected. The most common pulmonary involvements that are associated with increased morbidity and mortality are PAH and ILD. Early screening for the same with HRCT, PFT, and DLCO in patients with rheumatological diseases can enable early diagnosis and rapid treatment initiation, which can improve the prognosis for the patient and slow down the disease progression. A multi-disciplinary approach with a team consisting of a pulmonologist, rheumatologist, radiologist, and cardiologist is essential to tackle the various clinical manifestations of these auto-immune diseases. A good understanding of the underlying disease epidemiology and genetics can lead to the development of specific gene-targeted therapies in the future.

Additional Information

Disclosures

**Conflicts of interest:** In compliance with the ICMJE uniform disclosure form, all authors declare the following: **Payment/services info:** All authors have declared that no financial support was received from any organization for the submitted work. **Financial relationships:** All authors have declared that they have no financial relationships at present or within the previous three years with any organizations that might have an interest in the submitted work. **Other relationships:** All authors have declared that there are no other relationships or activities that could appear to have influenced the submitted work.

References

1. Fischer A, du Bois R: Interstitial lung disease in connective tissue disorders . Lancet. 2012, 380:689-98. [10.1016/S0140-6736\(12\)61079-4](#)
2. Kim EJ, Collard HR, King TE Jr: Rheumatoid arthritis-associated interstitial lung disease: the relevance of histopathologic and radiographic pattern. Chest. 2009, 136:1397-405. [10.1378/chest.09-0444](#)
3. Hodnett PA, Naidich DP: Fibrosing interstitial lung disease. A practical high-resolution computed tomography-based approach to diagnosis and management and a review of the literature. Am J Respir Crit Care Med. 2013, 188:141-9. [10.1164/rccm.201208-1544CI](#)
4. du Bois R, King TE Jr: Challenges in pulmonary fibrosis x 5: the NSIP/UIP debate . Thorax. 2007, 62:1008-12. [10.1136/thx.2004.031039](#)
5. Bouros D, Wells AU, Nicholson AG, et al.: Histopathologic subsets of fibrosing alveolitis in patients with systemic sclerosis and their relationship to outcome. Am J Respir Crit Care Med. 2002, 165:1581-6. [10.1164/rccm.2106012](#)
6. Lee HK, Kim DS, Yoo B, Seo JB, Rho JY, Colby TV, Kitaichi M: Histopathologic pattern and clinical features of rheumatoid arthritis-associated interstitial lung disease. Chest. 2005, 127:2019-27. [10.1378/chest.127.6.2019](#)
7. Park JH, Kim DS, Park IN, Jang SJ, Kitaichi M, Nicholson AG, Colby TV: Prognosis of fibrotic interstitial pneumonia: idiopathic versus collagen vascular disease-related subtypes. Am J Respir Crit Care Med. 2007, 175:705-11. [10.1164/rccm.200607-912OC](#)
8. Bilgici A, Ulusoy H, Kuru O, Celenk C, Unsal M, Danaci M: Pulmonary involvement in rheumatoid arthritis. Rheumatol Int. 2005, 25:429-35. [10.1007/s00296-004-0472-y](#)
9. Zrour SH, Touzi M, Bejjia I, et al.: Correlations between high-resolution computed tomography of the chest

- and clinical function in patients with rheumatoid arthritis: prospective study in 75 patients. *Joint Bone Spine*. 2005, 72:41-7. [10.1016/j.jbspin.2004.02.001](https://doi.org/10.1016/j.jbspin.2004.02.001)
10. Koduri G, Norton S, Young A, et al.: Interstitial lung disease has a poor prognosis in rheumatoid arthritis: results from an inception cohort. *Rheumatology (Oxford)*. 2010, 49:1483-9. [10.1093/rheumatology/keq035](https://doi.org/10.1093/rheumatology/keq035)
  11. Demoruelle MK, Weisman MH, Simonian PL, et al.: Brief report: airways abnormalities and rheumatoid arthritis-related autoantibodies in subjects without arthritis: early injury or initiating site of autoimmunity?. *Arthritis Rheum*. 2012, 64:1756-61. [10.1002/art.34344](https://doi.org/10.1002/art.34344)
  12. Bongartz T, Nannini C, Medina-Velasquez YF, et al.: Incidence and mortality of interstitial lung disease in rheumatoid arthritis: a population-based study. *Arthritis Rheum*. 2010, 62:1583-91. [10.1002/art.27405](https://doi.org/10.1002/art.27405)
  13. Kelly CA, Saravanan V, Nisar M, et al.: Rheumatoid arthritis-related interstitial lung disease: associations, prognostic factors and physiological and radiological characteristics--a large multicentre UK study. *Rheumatology (Oxford)*. 2014, 53:1676-82. [10.1093/rheumatology/keu165](https://doi.org/10.1093/rheumatology/keu165)
  14. Johnson C: Recent advances in the pathogenesis, prediction, and management of rheumatoid arthritis-associated interstitial lung disease. *Curr Opin Rheumatol*. 2017, 29:254-9. [10.1097/BOR.0000000000000380](https://doi.org/10.1097/BOR.0000000000000380)
  15. Solomon JJ, Chung JH, Cosgrove GP, et al.: Predictors of mortality in rheumatoid arthritis-associated interstitial lung disease. *Eur Respir J*. 2016, 47:588-96. [10.1183/13993003.00357-2015](https://doi.org/10.1183/13993003.00357-2015)
  16. Hyldgaard C, Hilberg O, Pedersen AB, Ulrichsen SP, Løkke A, Bendstrup E, Ellingsen T: A population-based cohort study of rheumatoid arthritis-associated interstitial lung disease: comorbidity and mortality. *Ann Rheum Dis*. 2017, 76:1700-6. [10.1136/annrheumdis-2017-211138](https://doi.org/10.1136/annrheumdis-2017-211138)
  17. Suda T, Kaida Y, Nakamura Y, et al.: Acute exacerbation of interstitial pneumonia associated with collagen vascular diseases. *Respir Med*. 2009, 103:846-53. [10.1016/j.rmed.2008.12.019](https://doi.org/10.1016/j.rmed.2008.12.019)
  18. Hozumi H, Kono M, Hasegawa H, et al.: Acute exacerbation of rheumatoid arthritis-associated interstitial lung disease: mortality and its prediction model. *Respir Res*. 2022, 23:57. [10.1186/s12931-022-01978-y](https://doi.org/10.1186/s12931-022-01978-y)
  19. Kim EJ, Elicker BM, Maldonado F, et al.: Usual interstitial pneumonia in rheumatoid arthritis-associated interstitial lung disease. *Eur Respir J*. 2010, 35:1322-8. [10.1183/09031936.00092309](https://doi.org/10.1183/09031936.00092309)
  20. Singh N, Varghese J, England BR, et al.: Impact of the pattern of interstitial lung disease on mortality in rheumatoid arthritis: a systematic literature review and meta-analysis. *Semin Arthritis Rheum*. 2019, 49:358-65. [10.1016/j.semarthrit.2019.04.005](https://doi.org/10.1016/j.semarthrit.2019.04.005)
  21. Hill JA, Southwood S, Sette A, Jevnikar AM, Bell DA, Cairns E: Cutting edge: the conversion of arginine to citrulline allows for a high-affinity peptide interaction with the rheumatoid arthritis-associated HLA-DRB1\*0401 MHC class II molecule. *J Immunol*. 2003, 171:538-41. [10.4049/jimmunol.171.2.538](https://doi.org/10.4049/jimmunol.171.2.538)
  22. Makrygiannakis D, Hermansson M, Ulfgren AK, et al.: Smoking increases peptidylarginine deiminase 2 enzyme expression in human lungs and increases citrullination in BAL cells. *Ann Rheum Dis*. 2008, 67:1488-92. [10.1136/ard.2007.075192](https://doi.org/10.1136/ard.2007.075192)
  23. Klareskog L, Stolt P, Lundberg K, et al.: A new model for an etiology of rheumatoid arthritis: smoking may trigger HLA-DR (shared epitope)-restricted immune reactions to autoantigens modified by citrullination. *Arthritis Rheum*. 2006, 54:38-46. [10.1002/art.21575](https://doi.org/10.1002/art.21575)
  24. Willis VC, Demoruelle MK, Derber LA, et al.: Sputum autoantibodies in patients with established rheumatoid arthritis and subjects at risk of future clinically apparent disease. *Arthritis Rheum*. 2013, 65:2545-54. [10.1002/art.58066](https://doi.org/10.1002/art.58066)
  25. Reynisdottir G, Karimi R, Joshua V, et al.: Structural changes and antibody enrichment in the lungs are early features of anti-citrullinated protein antibody-positive rheumatoid arthritis. *Arthritis Rheumatol*. 2014, 66:31-9. [10.1002/art.38201](https://doi.org/10.1002/art.38201)
  26. Fischer A, Solomon JJ, du Bois RM, et al.: Lung disease with anti-CCP antibodies but not rheumatoid arthritis or connective tissue disease. *Respir Med*. 2012, 106:1040-7. [10.1016/j.rmed.2012.03.006](https://doi.org/10.1016/j.rmed.2012.03.006)
  27. Ytterberg AJ, Joshua V, Reynisdottir G, et al.: Shared immunological targets in the lungs and joints of patients with rheumatoid arthritis: identification and validation. *Ann Rheum Dis*. 2015, 74:1772-7. [10.1136/annrheumdis-2013-204912](https://doi.org/10.1136/annrheumdis-2013-204912)
  28. Giles JT, Danoff SK, Sokolove J, et al.: Association of fine specificity and repertoire expansion of anticitrullinated peptide antibodies with rheumatoid arthritis associated interstitial lung disease. *Ann Rheum Dis*. 2014, 73:1487-94. [10.1136/annrheumdis-2012-203160](https://doi.org/10.1136/annrheumdis-2012-203160)
  29. Furukawa H, Oka S, Shimada K, et al.: Association of human leukocyte antigen with interstitial lung disease in rheumatoid arthritis: a protective role for shared epitope. *PLoS One*. 2012, 7:e33133. [10.1371/journal.pone.0033133](https://doi.org/10.1371/journal.pone.0033133)
  30. Migita K, Nakamura T, Koga T, Eguchi K: HLA-DRB1 alleles and rheumatoid arthritis-related pulmonary fibrosis. *J Rheumatol*. 2010, 37:205-7. [10.3899/jrheum.090303](https://doi.org/10.3899/jrheum.090303)
  31. Oka S, Furukawa H, Shimada K, et al.: Association of human leukocyte antigen alleles with chronic lung diseases in rheumatoid arthritis. *Rheumatology (Oxford)*. 2016, 55:1301-7. [10.1093/rheumatology/kew025](https://doi.org/10.1093/rheumatology/kew025)
  32. Ennis H, Gupta A, Dawson J, Lunt M, Thomson W, Herrick A: HLA-DRB1 associations with rheumatoid arthritis-related pulmonary fibrosis. *Scand J Rheumatol*. 2014, 43:75-6. [10.3109/03009742.2013.841284](https://doi.org/10.3109/03009742.2013.841284)
  33. Juge PA, Borie R, Kannengiesser C, et al.: Shared genetic predisposition in rheumatoid arthritis-interstitial lung disease and familial pulmonary fibrosis. *Eur Respir J*. 2017, 49: [10.1183/13993003.02314-2016](https://doi.org/10.1183/13993003.02314-2016)
  34. Fischer A, Brown KK, Du Bois RM, et al.: Mycophenolate mofetil improves lung function in connective tissue disease-associated interstitial lung disease. *J Rheumatol*. 2013, 40:640-6. [10.3899/jrheum.121043](https://doi.org/10.3899/jrheum.121043)
  35. Chartrand S, Swigris JJ, Peykova L, Fischer A: Rituximab for the treatment of connective tissue disease-associated interstitial lung disease. *Sarcoidosis Vasc Diffuse Lung Dis*. 2016, 32:296-304.
  36. Keir GJ, Maher TM, Ming D, et al.: Rituximab in severe, treatment-refractory interstitial lung disease. *Respirology*. 2014, 19:353-9. [10.1111/resp.12214](https://doi.org/10.1111/resp.12214)
  37. Charlin B, Brazeau-Lamontagne L, Levesque RY, Lussier A: Cricoarytenoiditis in rheumatoid arthritis: comparison of fibrolaryngoscopic and high resolution computerized tomographic findings. *J Otolaryngol*. 1985, 14:381-6.
  38. Cortet B, Flipo RM, Rémy-Jardin M, Coquerelle P, Duquesnoy B, Rémy J, Delcambre B: Use of high resolution computed tomography of the lungs in patients with rheumatoid arthritis. *Ann Rheum Dis*. 1995, 54:815-9. [10.1136/ard.54.10.815](https://doi.org/10.1136/ard.54.10.815)

39. Metafratzi ZM, Georgiadis AN, Ioannidou CV, et al.: Pulmonary involvement in patients with early rheumatoid arthritis. *Scand J Rheumatol*. 2007, 36:338-44. [10.1080/03009740701393957](https://doi.org/10.1080/03009740701393957)
40. Hayakawa H, Sato A, Imokawa S, Toyoshima M, Chida K, Iwata M: Bronchiolar disease in rheumatoid arthritis. *Am J Respir Crit Care Med*. 1996, 154:1531-6. [10.1164/ajrccm.154.5.8912776](https://doi.org/10.1164/ajrccm.154.5.8912776)
41. Wilczynska MM, Condliffe AM, McKeon DJ: Coexistence of bronchiectasis and rheumatoid arthritis: revisited. *Respir Care*. 2013, 58:694-701. [10.4187/respcare.01857](https://doi.org/10.4187/respcare.01857)
42. Allain J, Saraux A, Guedes C, Valls I, Devauchelle V, Le Goff P: Prevalence of symptomatic bronchiectasis in patients with rheumatoid arthritis. *Rev Rhum Engl Ed*. 1997, 64:531-7.
43. McMahon MJ, Swinson DR, Shettar S, et al.: Bronchiectasis and rheumatoid arthritis: a clinical study. *Ann Rheum Dis*. 1993, 52:776-9. [10.1136/ard.52.11.776](https://doi.org/10.1136/ard.52.11.776)
44. Shadick NA, Fanta CH, Weinblatt ME, O'Donnell W, Coblyn JS: Bronchiectasis. A late feature of severe rheumatoid arthritis. *Medicine (Baltimore)*. 1994, 73:161-70.
45. Perry E, Eggleton P, De Soyza A, Hutchinson D, Kelly C: Increased disease activity, severity and autoantibody positivity in rheumatoid arthritis patients with co-existent bronchiectasis. *Int J Rheum Dis*. 2017, 20:2003-11. [10.1111/1756-185X.12702](https://doi.org/10.1111/1756-185X.12702)
46. Swinson DR, Symmons D, Suresh U, Jones M, Booth J: Decreased survival in patients with co-existent rheumatoid arthritis and bronchiectasis. *Br J Rheumatol*. 1997, 36:689-91. [10.1093/rheumatology/36.6.689](https://doi.org/10.1093/rheumatology/36.6.689)
47. Quirke AM, Perry E, Cartwright A, et al.: Bronchiectasis is a model for chronic bacterial infection inducing autoimmunity in rheumatoid arthritis. *Arthritis Rheumatol*. 2015, 67:2335-42. [10.1002/art.39226](https://doi.org/10.1002/art.39226)
48. Hassan WU, Keaney NP, Holland CD, Kelly CA: High resolution computed tomography of the lung in lifelong non-smoking patients with rheumatoid arthritis. *Ann Rheum Dis*. 1995, 54:308-10. [10.1136/ard.54.4.308](https://doi.org/10.1136/ard.54.4.308)
49. Mori S, Koga Y, Sugimoto M: Different risk factors between interstitial lung disease and airway disease in rheumatoid arthritis. *Respir Med*. 2012, 106:1591-9. [10.1016/j.rmed.2012.07.006](https://doi.org/10.1016/j.rmed.2012.07.006)
50. Tansey D, Wells AU, Colby TV, et al.: Variations in histological patterns of interstitial pneumonia between connective tissue disorders and their relationship to prognosis. *Histopathology*. 2004, 44:585-96. [10.1111/j.1365-2559.2004.01896.x](https://doi.org/10.1111/j.1365-2559.2004.01896.x)
51. Devouassoux G, Cottin V, Lioté H, et al.: Characterisation of severe obliterative bronchiolitis in rheumatoid arthritis. *Eur Respir J*. 2009, 33:1053-61. [10.1183/09031936.00091608](https://doi.org/10.1183/09031936.00091608)
52. Sanges S, Yelnik CM, Sitbon O, et al.: Pulmonary arterial hypertension in idiopathic inflammatory myopathies: data from the French pulmonary hypertension registry and review of the literature. *Medicine (Baltimore)*. 2016, 95:e4911. [10.1097/MD.0000000000004911](https://doi.org/10.1097/MD.0000000000004911)
53. Marie I, Hachulla E, Chérin P, et al.: Interstitial lung disease in polymyositis and dermatomyositis. *Arthritis Rheum*. 2002, 47:614-22. [10.1002/art.10794](https://doi.org/10.1002/art.10794)
54. Fathi M, Dastmalchi M, Rasmussen E, Lundberg IE, Tornling G: Interstitial lung disease, a common manifestation of newly diagnosed polymyositis and dermatomyositis. *Ann Rheum Dis*. 2004, 63:297-301. [10.1136/ard.2003.006122](https://doi.org/10.1136/ard.2003.006122)
55. Mimori T, Nakashima R, Hosono Y: Interstitial lung disease in myositis: clinical subsets, biomarkers, and treatment. *Curr Rheumatol Rep*. 2012, 14:264-74. [10.1007/s11926-012-0246-6](https://doi.org/10.1007/s11926-012-0246-6)
56. Cottin V, Thivolet-Béjui F, Reynaud-Gaubert M, Cadranel J, Delaval P, Ternamian PJ, Cordier JF: Interstitial lung disease in amyopathic dermatomyositis, dermatomyositis and polymyositis. *Eur Respir J*. 2003, 22:245-50. [10.1183/09031936.03.00026703](https://doi.org/10.1183/09031936.03.00026703)
57. Dickey BF, Myers AR: Pulmonary disease in polymyositis/dermatomyositis. *Semin Arthritis Rheum*. 1984, 14:60-76. [10.1016/0049-0172\(84\)90010-6](https://doi.org/10.1016/0049-0172(84)90010-6)
58. Kang EH, Lee EB, Shin KC, Im CH, Chung DH, Han SK, Song YW: Interstitial lung disease in patients with polymyositis, dermatomyositis and amyopathic dermatomyositis. *Rheumatology (Oxford)*. 2005, 44:1282-6. [10.1093/rheumatology/keh723](https://doi.org/10.1093/rheumatology/keh723)
59. Euwer RL, Sontheimer RD: Amyopathic dermatomyositis [dermatomyositis sine myositis]: presentation of six new cases and review of the literature. *J Am Acad Dermatol*. 1991, 24:959-66. [10.1016/0190-9622\(91\)70153-S](https://doi.org/10.1016/0190-9622(91)70153-S)
60. Tazelaar HD, Viggiano RW, Pickersgill J, Colby TV: Interstitial lung disease in polymyositis and dermatomyositis: clinical features and prognosis as correlated with histologic findings. *Am Rev Respir Dis*. 1990, 141:727-33. [10.1164/ajrccm/141.3.727](https://doi.org/10.1164/ajrccm/141.3.727)
61. Fujikawa K, Kawakami A, Kaji K, et al.: Association of distinct clinical subsets with myositis-specific autoantibodies towards anti-155/140-kDa polypeptides, anti-140-kDa polypeptides, and anti-aminoacyl tRNA synthetases in Japanese patients with dermatomyositis: a single-centre, cross-sectional study. *Scand J Rheumatol*. 2009, 38:263-7. [10.1080/03009740802687455](https://doi.org/10.1080/03009740802687455)
62. Sato S, Hoshino K, Satoh T, Fujita T, Kawakami Y, Fujita T, Kuwana M: RNA helicase encoded by melanoma differentiation-associated gene 5 is a major autoantigen in patients with clinically amyopathic dermatomyositis: association with rapidly progressive interstitial lung disease. *Arthritis Rheum*. 2009, 60:2193-200. [10.1002/art.24621](https://doi.org/10.1002/art.24621)
63. Andersson H, Sem M, Lund MB, et al.: Long-term experience with rituximab in anti-synthetase syndrome-related interstitial lung disease. *Rheumatology (Oxford)*. 2015, 54:1420-8. [10.1093/rheumatology/kev004](https://doi.org/10.1093/rheumatology/kev004)
64. Oddis CV: Update on the pharmacological treatment of adult myositis. *J Intern Med*. 2016, 280:63-74. [10.1111/joim.12511](https://doi.org/10.1111/joim.12511)
65. Steen VD, Medsger TA: Changes in causes of death in systemic sclerosis, 1972-2002. *Ann Rheum Dis*. 2007, 66:940-4. [10.1136/ard.2006.066068](https://doi.org/10.1136/ard.2006.066068)
66. Schurawitzki H, Stiglbauer R, Graninger W, Herold C, Pölzleitner D, Burghuber OC, Tscholakoff D: Interstitial lung disease in progressive systemic sclerosis: high-resolution CT versus radiography. *Radiology*. 1990, 176:755-9. [10.1148/radiology.176.3.2389033](https://doi.org/10.1148/radiology.176.3.2389033)
67. Suliman YA, Dobrota R, Huscher D, et al.: Brief report: pulmonary function tests: high rate of false-negative results in the early detection and screening of scleroderma-related interstitial lung disease. *Arthritis Rheumatol*. 2015, 67:3256-61. [10.1002/art.39405](https://doi.org/10.1002/art.39405)
68. Walker UA, Tyndall A, Czirák L, et al.: Clinical risk assessment of organ manifestations in systemic

- sclerosis: a report from the EULAR Scleroderma Trials And Research group database. *Ann Rheum Dis*. 2007, 66:754-63. [10.1136/ard.2006.062901](https://doi.org/10.1136/ard.2006.062901)
69. Steen VD, Conte C, Owens GR, Medsger TA Jr: Severe restrictive lung disease in systemic sclerosis. *Arthritis Rheum*. 1994, 37:1283-9. [10.1002/art.1780370903](https://doi.org/10.1002/art.1780370903)
70. Plastiras SC, Karadimitrakis SP, Ziakas PD, Vlachoyiannopoulos PG, Moutsopoulos HM, Tzelepis GE: Scleroderma lung: initial forced vital capacity as predictor of pulmonary function decline. *Arthritis Rheum*. 2006, 55:598-602. [10.1002/art.22099](https://doi.org/10.1002/art.22099)
71. Goh NS, Desai SR, Veeraraghavan S, et al.: Interstitial lung disease in systemic sclerosis: a simple staging system. *Am J Respir Crit Care Med*. 2008, 177:1248-54. [10.1164/rccm.200706-877OC](https://doi.org/10.1164/rccm.200706-877OC)
72. Khanna D, Tseng CH, Farmani N, et al.: Clinical course of lung physiology in patients with scleroderma and interstitial lung disease: analysis of the Scleroderma Lung Study Placebo Group. *Arthritis Rheum*. 2011, 63:3078-85. [10.1002/art.50467](https://doi.org/10.1002/art.50467)
73. Markus IM, Meijs J, de Boer B, et al.: Predicting cardiopulmonary involvement in patients with systemic sclerosis: complementary value of nailfold videocapillaroscopy patterns and disease-specific autoantibodies. *Rheumatology (Oxford)*. 2017, 56:1081-8. [10.1093/rheumatology/kew402](https://doi.org/10.1093/rheumatology/kew402)
74. Peters-Golden M, Wise RA, Schneider P, Hochberg M, Stevens MB, Wigley F: Clinical and demographic predictors of loss of pulmonary function in systemic sclerosis. *Medicine (Baltimore)*. 1984, 63:221-31. [10.1097/00005792-198407000-00004](https://doi.org/10.1097/00005792-198407000-00004)
75. Richardson C, Agrawal R, Lee J, et al.: Esophageal dilatation and interstitial lung disease in systemic sclerosis: a cross-sectional study. *Semin Arthritis Rheum*. 2016, 46:109-14. [10.1016/j.semarthrit.2016.02.004](https://doi.org/10.1016/j.semarthrit.2016.02.004)
76. Zhang XJ, Bonner A, Hudson M, Baron M, Pope J: Association of gastroesophageal factors and worsening of forced vital capacity in systemic sclerosis. *J Rheumatol*. 2013, 40:850-8. [10.3899/jrheum.120705](https://doi.org/10.3899/jrheum.120705)
77. de Souza RB, Borges CT, Capelozzi VL, et al.: Centrilobular fibrosis: an underrecognized pattern in systemic sclerosis. *Respiration*. 2009, 77:389-97. [10.1159/000156958](https://doi.org/10.1159/000156958)
78. Johansson KA, Stråmbu I, Ravaglia C, et al.: Antacid therapy in idiopathic pulmonary fibrosis: more questions than answers?. *Lancet Respir Med*. 2017, 5:591-8. [10.1016/S2213-2600\(17\)30219-9](https://doi.org/10.1016/S2213-2600(17)30219-9)
79. Shah RM, Jimenez S, Wechsler R: Significance of ground-glass opacity on HRCT in long-term follow-up of patients with systemic sclerosis. *J Thorac Imaging*. 2007, 22:120-4. [10.1097/01.rti.0000213572.16904.40](https://doi.org/10.1097/01.rti.0000213572.16904.40)
80. Rubio-Rivas M, Royo C, Simeón CP, Corbella X, Fonollosa V: Mortality and survival in systemic sclerosis: systematic review and meta-analysis. *Semin Arthritis Rheum*. 2014, 44:208-19. [10.1016/j.semarthrit.2014.05.010](https://doi.org/10.1016/j.semarthrit.2014.05.010)
81. Ramos PS, Silver RM, Feghali-Bostwick CA: Genetics of systemic sclerosis: recent advances. *Curr Opin Rheumatol*. 2015, 27:521-9. [10.1097/BOR.0000000000000214](https://doi.org/10.1097/BOR.0000000000000214)
82. Mak AC, Tang PL, Cleveland C, et al.: Brief report: whole-exome sequencing for identification of potential causal variants for diffuse cutaneous systemic sclerosis. *Arthritis Rheumatol*. 2016, 68:2257-62. [10.1002/art.39721](https://doi.org/10.1002/art.39721)
83. Ciechomska M, van Laar JM, O'Reilly S: Emerging role of epigenetics in systemic sclerosis pathogenesis. *Genes Immun*. 2014, 15:433-9. [10.1038/gene.2014.44](https://doi.org/10.1038/gene.2014.44)
84. Broen JC, Radstake TR, Rossato M: The role of genetics and epigenetics in the pathogenesis of systemic sclerosis. *Nat Rev Rheumatol*. 2014, 10:671-81. [10.1038/nrrheum.2014.128](https://doi.org/10.1038/nrrheum.2014.128)
85. Man A, Davidyock T, Ferguson LT, Jeong M, Zhang Y, Simms RW: Changes in forced vital capacity over time in systemic sclerosis: application of group-based trajectory modelling. *Rheumatology (Oxford)*. 2015, 54:1464-71. [10.1093/rheumatology/kev016](https://doi.org/10.1093/rheumatology/kev016)
86. Tashkin DP, Elashoff R, Clements PJ, et al.: Cyclophosphamide versus placebo in scleroderma lung disease. *N Engl J Med*. 2006, 354:2655-66. [10.1056/NEJMoa055120](https://doi.org/10.1056/NEJMoa055120)
87. Hoyles RK, Ellis RW, Wellsbury J, et al.: A multicenter, prospective, randomized, double-blind, placebo-controlled trial of corticosteroids and intravenous cyclophosphamide followed by oral azathioprine for the treatment of pulmonary fibrosis in scleroderma. *Arthritis Rheum*. 2006, 54:3962-70. [10.1002/art.22204](https://doi.org/10.1002/art.22204)
88. Khanna D, Denton CP, Lin CJ, et al.: Safety and efficacy of subcutaneous tocilizumab in systemic sclerosis: results from the open-label period of a phase II randomised controlled trial (faSScinate). *Ann Rheum Dis*. 2018, 77:212-20. [10.1136/annrheumdis-2017-211682](https://doi.org/10.1136/annrheumdis-2017-211682)
89. Daoussis D, Liossis SN, Tsamandas AC, et al.: Experience with rituximab in scleroderma: results from a 1-year, proof-of-principle study. *Rheumatology (Oxford)*. 2010, 49:271-80. [10.1093/rheumatology/kep093](https://doi.org/10.1093/rheumatology/kep093)
90. Yaghi S, Novikov A, Trandafirescu T: Clinical update on pulmonary hypertension. *J Investig Med*. 2020, 68:821-7. [10.1136/jim-2020-001291](https://doi.org/10.1136/jim-2020-001291)
91. Hachulla E, Gressin V, Guillemin L, et al.: Early detection of pulmonary arterial hypertension in systemic sclerosis: a French nationwide prospective multicenter study. *Arthritis Rheum*. 2005, 52:3792-800. [10.1002/art.21433](https://doi.org/10.1002/art.21433)
92. Mukerjee D, St George D, Coleiro B, et al.: Prevalence and outcome in systemic sclerosis associated pulmonary arterial hypertension: application of a registry approach. *Ann Rheum Dis*. 2003, 62:1088-93. [10.1136/ard.62.11.1088](https://doi.org/10.1136/ard.62.11.1088)
93. Ungerer RG, Tashkin DP, Furst D, et al.: Prevalence and clinical correlates of pulmonary arterial hypertension in progressive systemic sclerosis. *Am J Med*. 1983, 75:65-74. [10.1016/0002-9343\(83\)91169-5](https://doi.org/10.1016/0002-9343(83)91169-5)
94. Hachulla E, Launay D, Mouthon L, et al.: Is pulmonary arterial hypertension really a late complication of systemic sclerosis?. *Chest*. 2009, 136:1211-9. [10.1378/chest.08-3042](https://doi.org/10.1378/chest.08-3042)
95. Solomon JJ, Olson AL, Fischer A, Bull T, Brown KK, Raghu G: Scleroderma lung disease. *Eur Respir Rev*. 2013, 22:6-19. [10.1183/09059180.00005512](https://doi.org/10.1183/09059180.00005512)
96. Thakkar V, Stevens WM, Prior D, et al.: N-terminal pro-brain natriuretic peptide in a novel screening algorithm for pulmonary arterial hypertension in systemic sclerosis: a case-control study. *Arthritis Res Ther*. 2012, 14:R143. [10.1186/ar3876](https://doi.org/10.1186/ar3876)
97. Denton CP, Cailles JB, Phillips GD, Wells AU, Black CM, Bois RM: Comparison of Doppler echocardiography and right heart catheterization to assess pulmonary hypertension in systemic sclerosis. *Br J Rheumatol*. 1997, 36:239-43. [10.1093/rheumatology/36.2.239](https://doi.org/10.1093/rheumatology/36.2.239)
98. Khanna D, Gladue H, Channick R, et al.: Recommendations for screening and detection of connective tissue

- disease-associated pulmonary arterial hypertension. *Arthritis Rheum.* 2013, 65:3194-201. [10.1002/art.38172](#)
99. McLaughlin V, Humbert M, Coghlan G, Nash P, Steen V: Pulmonary arterial hypertension: the most devastating vascular complication of systemic sclerosis. *Rheumatology (Oxford)*. 2009, 48 Suppl 3:iii25-31. [10.1093/rheumatology/kep107](#)
100. Feenstra J, Hopkins P, Trotter M, O'Brien K: Effectiveness of epoprostenol in the management of pulmonary arterial hypertension: findings of an Australian retrospective chart review. *Intern Med J.* 2020, 50:1377-84. [10.1111/imj.14668](#)
101. Pulido T, Adzerikho I, Channick RN, et al.: Macitentan and morbidity and mortality in pulmonary arterial hypertension. *N Engl J Med.* 2013, 369:809-18. [10.1056/NEJMoa1213917](#)
102. Sant SM, Doran M, Fenelon HM, Breatnach ES: Pleuropulmonary abnormalities in patients with systemic lupus erythematosus: assessment with high resolution computed tomography, chest radiography and pulmonary function tests. *Clin Exp Rheumatol.* 1997, 15:507-13.
103. Martin L, Edworthy SM, Ryan JP, Fritzler MJ: Upper airway disease in systemic lupus erythematosus: a report of 4 cases and a review of the literature. *J Rheumatol.* 1992, 19:1186-90.
104. Keane MP, Lynch JP 3rd: Pleuropulmonary manifestations of systemic lupus erythematosus. *Thorax.* 2000, 55:159-66. [10.1136/thorax.55.2.159](#)
105. Gutsche M, Rosen GD, Swigris JJ: Connective tissue disease-associated interstitial lung disease: a review. *Curr Respir Care Rep.* 2012, 1:224-32. [10.1007/s13665-012-0028-7](#)
106. Prabu A, Patel K, Yee CS, et al.: Prevalence and risk factors for pulmonary arterial hypertension in patients with lupus. *Rheumatology (Oxford)*. 2009, 48:1506-11. [10.1093/rheumatology/kep203](#)
107. Bossini-Castillo L, Campillo-Davó D, López-Isac E, et al.: An MIF promoter polymorphism is associated with susceptibility to pulmonary arterial hypertension in diffuse cutaneous systemic sclerosis. *J Rheumatol.* 2017, 44:1453-7. [10.3899/jrheum.161369](#)
108. Jais X, Launay D, Yaici A, et al.: Immunosuppressive therapy in lupus- and mixed connective tissue disease-associated pulmonary arterial hypertension: a retrospective analysis of twenty-three cases. *Arthritis Rheum.* 2008, 58:521-31. [10.1002/art.23303](#)
109. Zamora MR, Warner ML, Tuder R, Schwarz MI: Diffuse alveolar hemorrhage and systemic lupus erythematosus: clinical presentation, histology, survival, and outcome. *Medicine (Baltimore)*. 1997, 76:192-202. [10.1097/00005792-199705000-00005](#)
110. Martínez-Martínez MU, Abud-Mendoza C: Predictors of mortality in diffuse alveolar haemorrhage associated with systemic lupus erythematosus. *Lupus.* 2011, 20:568-74. [10.1177/0961203310392430](#)
111. Narshi CB, Haider S, Ford CM, Isenberg DA, Giles IP: Rituximab as early therapy for pulmonary haemorrhage in systemic lupus erythematosus. *Rheumatology (Oxford)*. 2010, 49:392-4. [10.1093/rheumatology/kep356](#)
112. Hannah JR, D'Cruz DP: Pulmonary complications of systemic lupus erythematosus. *Semin Respir Crit Care Med.* 2019, 40:227-34. [10.1055/s-0039-1685537](#)
113. Mira-Avendano IC, Abril A: Pulmonary manifestations of Sjögren syndrome, systemic lupus erythematosus, and mixed connective tissue disease. *Rheum Dis Clin North Am.* 2015, 41:263-77. [10.1016/j.rdc.2015.01.001](#)
114. Chen DY, Huang YH, Chen YM, Chen JJ, Yang TY, Chang GC, Tang KT: ANA positivity and complement level in pleural fluid are potential diagnostic markers in discriminating lupus pleuritis from pleural effusion of other aetiologies. *Lupus Sci Med.* 2021, 8:[10.1136/lupus-2021-000562](#)
115. Borrell H, Narváez J, Alegre JJ, et al.: Shrinking lung syndrome in systemic lupus erythematosus: a case series and review of the literature. *Medicine (Baltimore)*. 2016, 95:e4626. [10.1097/MD.0000000000004626](#)
116. Duron L, Cohen-Aubart F, Diot E, et al.: Shrinking lung syndrome associated with systemic lupus erythematosus: a multicenter collaborative study of 15 new cases and a review of the 155 cases in the literature focusing on treatment response and long-term outcomes. *Autoimmun Rev.* 2016, 15:994-1000. [10.1016/j.autrev.2016.07.021](#)