

Signs of Nature in Spine Radiology

MN Baig¹, Fergus Byrne², A Devitt³, J P. McCabe³

1. Orthopaedics, University Hospital Galway, Galway, IRL 2. Trauma & Orthopaedics, Galway University Hospital, Galway, IRL 3. Trauma & Orthopaedics, Galway University Hospital

✉ **Corresponding author:** MN Baig, nouman142@gmail.com

Disclosures can be found in Additional Information at the end of the article

Abstract

As medical science developed over time, we have relied on natural imagery to help us recognise and remember things. In this review article, we will be discussing some radiological signs named because of their resemblance to the occurrences in the natural world.

Categories: Radiology, Orthopedics

Keywords: spine, ivory vertebrae, scalloping vertebrae

Introduction And Background

Relating things to certain natural objects or events to remember is human nature. We have adapted to remember and recall information we can associate with our surroundings. Clinical and radiological signs are named after natural signs. In orthopaedics, many radiological findings are named for the natural phenomena of which they mimic.

Review

We will discuss radiological signs in orthopaedics whose names are based on phenomena or observations in the natural world.

Butterfly vertebrae

A butterfly vertebra is a rare congenital symmetric fusion defect in the sagittal cleft vertebrae. It is caused by persistence of the notochord during the development of normal vertebrae, usually occurring during the third to sixth week of gestation when two lateral centers of chondrification fail to fuse together [1].

It is mostly an incidental finding and rarely causes back pain. It can be easily confused with a compression fracture. There is a widening of the lateral parts of vertebrae, and a bony bridge may or may not form between two lateral fragments (Figure 1).

Received 03/15/2018
Review began 03/30/2018
Review ended 03/31/2018
Published 04/10/2018

© Copyright 2018

Baig et al. This is an open access article distributed under the terms of the Creative Commons Attribution License CC-BY 3.0., which permits unrestricted use, distribution, and reproduction in any medium, provided the original author and source are credited.

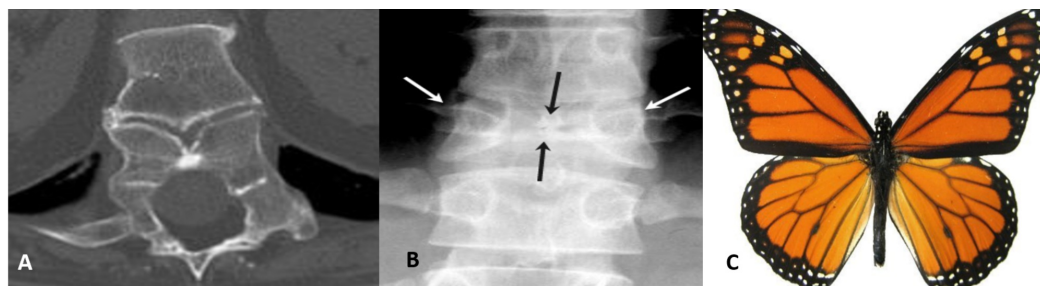

How to cite this article

Baig M, Byrne F, Devitt A, et al. (April 10, 2018) Signs of Nature in Spine Radiology. Cureus 10(4): e2456. DOI 10.7759/cureus.2456

FIGURE 1: Butterfly vertebrae

X-ray and computed tomography scan showing butterfly vertebrae.

Scottie dog sign

Scottie dog sign is present in normal lumbar spine vertebrae present in an oblique view. The posterior elements of the vertebrae form the impression of a Scottie dog. The nose of the dog is the transverse process, the eye is the pedicle, the neck is the pars interarticularis, the front leg is the inferior articular facet, and the ear is the superior articular facet [2].

The Scottie dog sign is very useful in the diagnosis of spondylosis where a pars interarticularis defect manifests itself as a defect of the neck (Figures 2-3).

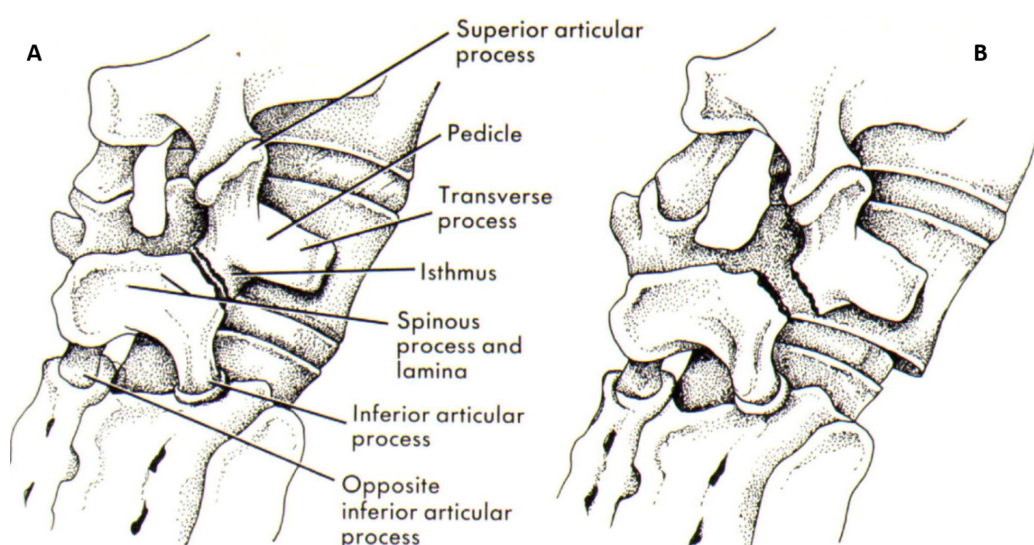**FIGURE 2: Scottie dog and pars interarticularis**

Illustration showing the resemblance to Scottie dog.

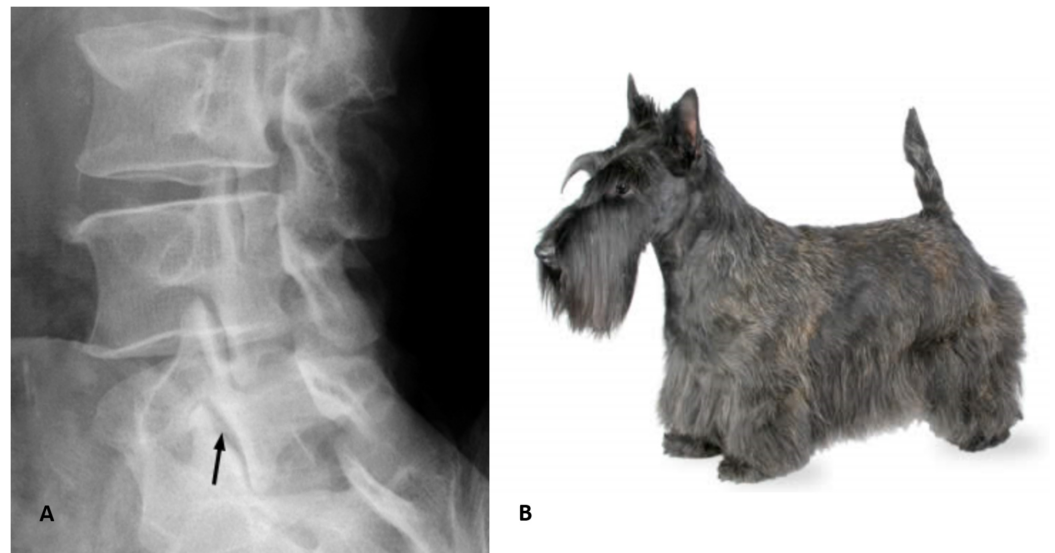

FIGURE 3: Scottie dog x-ray

Scottie dog and x-ray showing resemblance.

Bamboo sign

The bamboo spine is a term used for the x-ray image of a spine affected by ankylosing spondylitis where the spine is affected by bridging syndesmophyte and sacroiliitis. There is entheses formation between individual adjoining vertebrae. The outer fibres of the annulus fibrosis of the intervertebral discs ossify to form syndesmophytes bridges between the vertebrae. It is evident on an anteroposterior x-ray of the spine [3].

Ankylosing spondylitis is a chronic seronegative systemic autoimmune condition, characterised by HLA-B27 complex, which affects the axial spine, and can cause uveitis, iritis, heart disease, pulmonary fibrosis, and aortic abnormalities. It causes stiffness, pain in the back, and makes the patient prone to spine fractures (Figures 4-5).



FIGURE 4: Bamboo plant

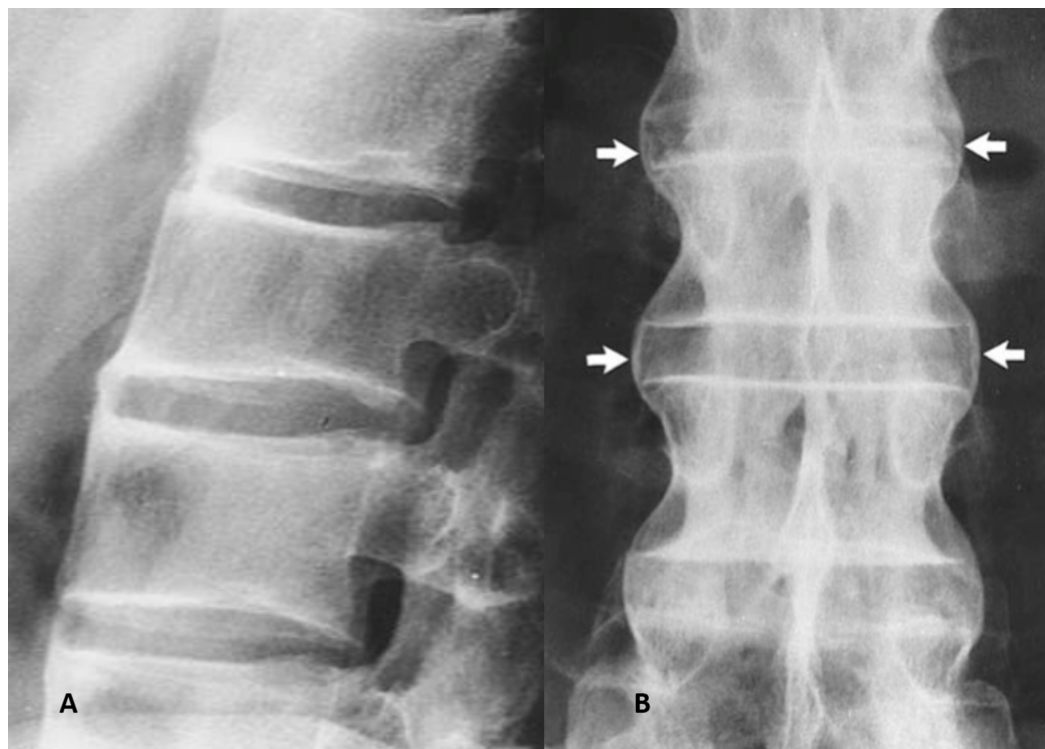

FIGURE 5: X-ray bamboo spine

Fish vertebrae

Fish vertebrae sign is the biconcave deformity of the vertebrae seen in osteopenia. The actual vertebrae of fish have depressions on their superior and inferior surfaces [4]. Clinically, fish vertebrae are seen in osteopenia or osteoporosis (Figures 6-7).



FIGURE 6: Vertebrae of a fish

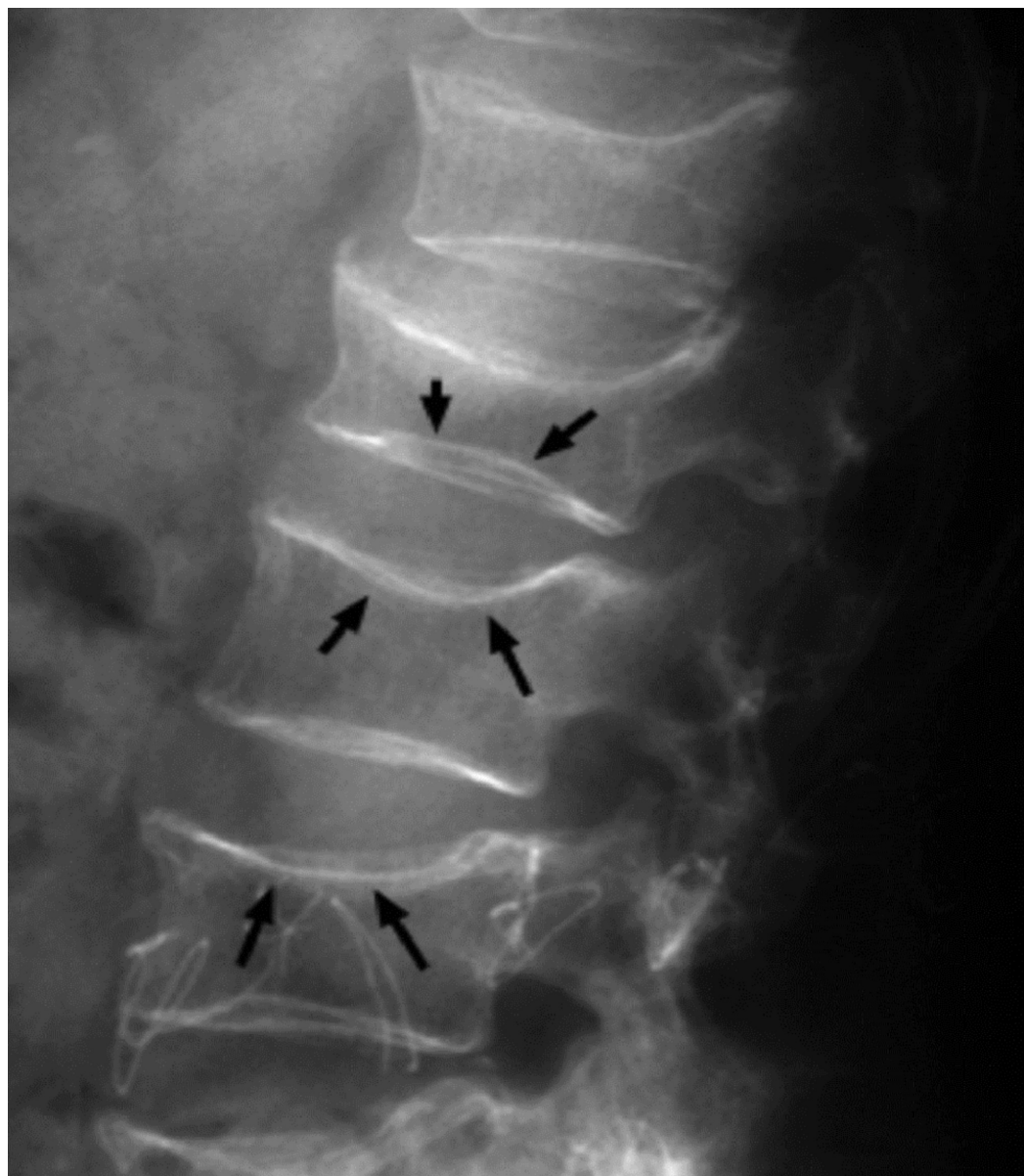

FIGURE 7: Fish vertebrae sign

Biconcave vertebral body resembling fish vertebrae.

Ivory vertebrae

Ivory vertebrae is a sign denoting diffuse and uniform increases in vertebral opacity. There is no effect on the vertebral size or its adjacent intervertebral discs. Ivory vertebrae result from infectious or metastatic disorders. The pathophysiology of ivory vertebrae is when an infectious organism gets to the vertebrae and causes an inflammatory process resulting in inflammatory cells, vascular congestion, oedema, and thrombosis. Due to the compromised blood supply to the bone marrow and periosteum, dead bone forms and appears whiter and higher in opacity on x-rays than healthy bone tissue, hence, the “ivory” appearance [5].

Ivory vertebrae is a radiographic sign associated with many conditions including lymphomas, breast cancer, prostate cancer, Paget’s disease, and osteomyelitis (Figure 8).

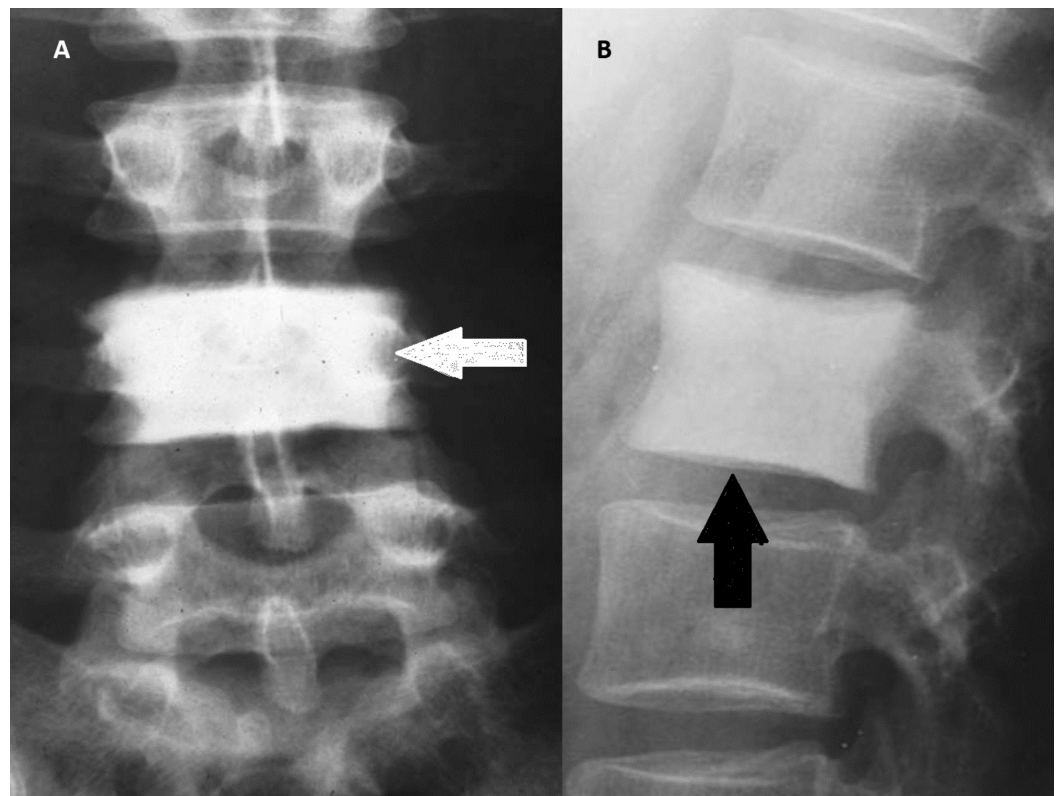

FIGURE 8: Ivory vertebrae

Arrows showing diffuse homogenous ivory vertebrae.

Winking owl

Winking owl is the name of the sign when a pedicle is not visible on anteroposterior (AP) plane x-ray of the spine. On an AP spine x-ray, the two pedicles at each vertebral level look like an owl's eyes. There is a shadow over the pedicle which makes it difficult to visualise the pedicle. The pathophysiology is from a tumour that has spread to the vertebral body that then spreads to the surrounding structures. It is also caused by spinal metastasis, tuberculosis, lymphoma or infections [6].

Looking at the winked owl appearance, the pedicle is the open eye, the pedicle which cannot be seen is the closed eye, and the spinous process looks like an owl's beak (Figure 9).

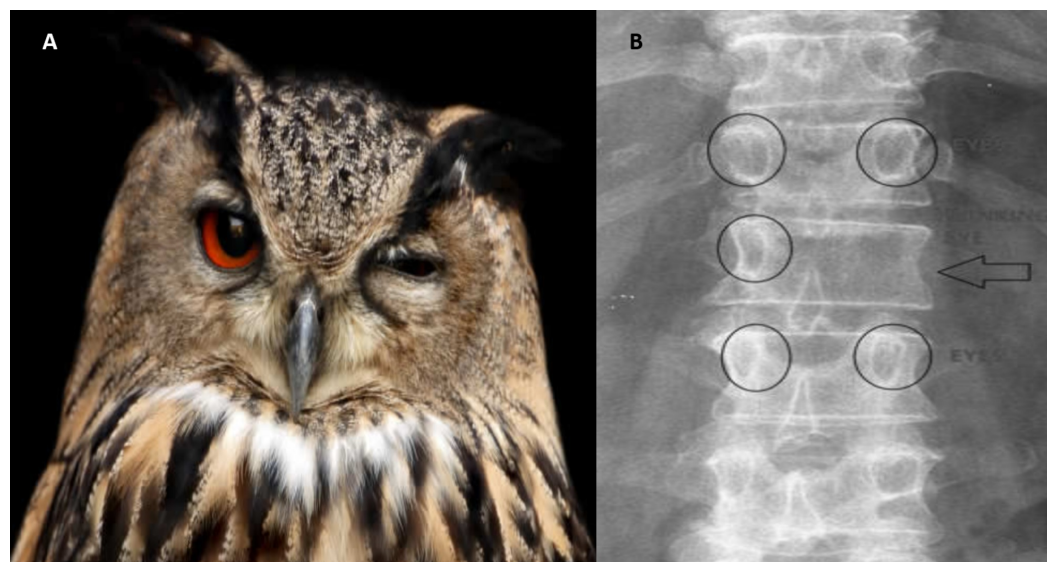

FIGURE 9: Winking owl sign

A winking owl and x-ray showing similar appearance.

Snake eye appearance

This is a magnetic resonance image (MRI) finding usually seen in cases of cervical myelopathy. The snake eye sign is seen in both T1 and T2 phase images of the cervical spine, and it is visible on axial plane MRI where the symmetric bilateral anterior horn grey matter mimics a pair of snake's eyes [7].

It is seen in cervical myopathy and amyotrophic lateral sclerosis. Cervical myopathy is a clinical syndrome characterised by spinal cord compression, hand clumsiness, and gait imbalance (Figure 10).

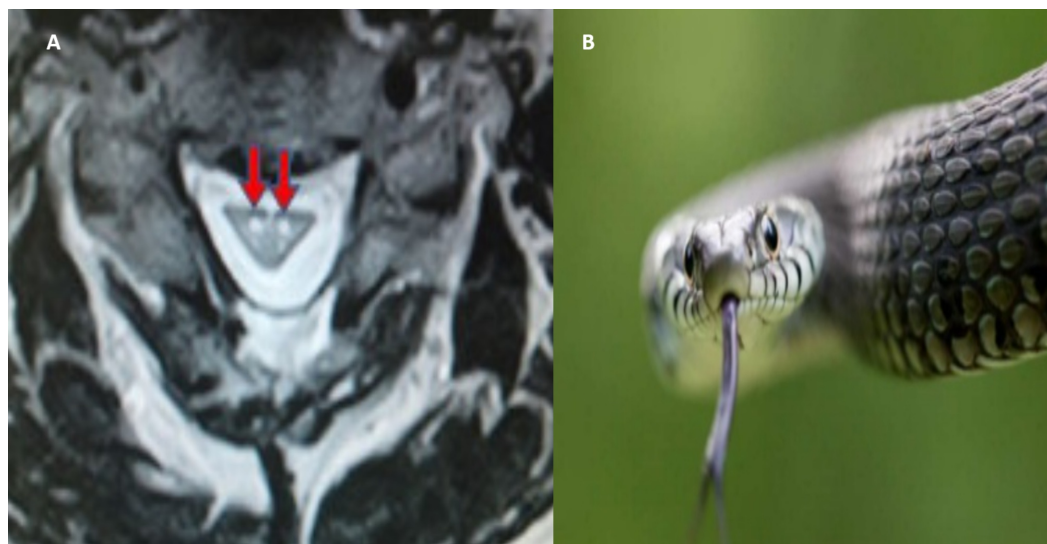

FIGURE 10: Snake eye sign

Snake and red arrows showing spinal cord appearance resembling snake eyes.

Scalloping vertebrae

In healthy vertebrae, a small degree of concavity is present in the posterior vertebral body. In certain conditions, there is increased concavity of the posterior vertebral body, which is evident on lateral x-ray images of the spine. Scalloping vertebrae can also be visible in sagittal plane computed tomography (CT) scans and MRIs. Increased intraspinal pressure due to a mass can cause exaggerated concavity [8].

This sign is associated with intraspinal mass like spinal astrocytoma, ependymoma, schwannoma, neurofibroma, and achondroplasia, among others (Figure 11).

A



B

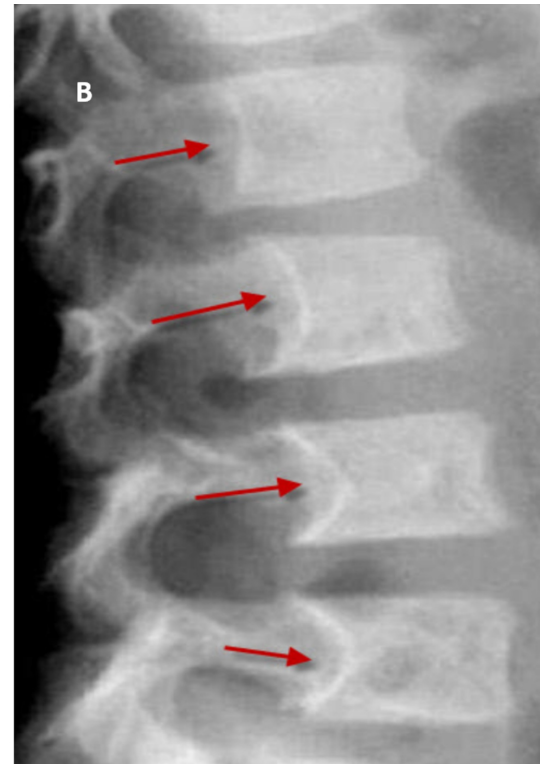

FIGURE 11: Scalloping vertebrae sign

Red arrows showing scalloping of posterior vertebral body.

Conclusions

This review illustrates the influence of natural phenomena in the naming of radiological findings in the spine. It is interesting to note the spine radiology signs inspired by nature, as they help to memorise the difficult concepts and are very helpful in explaining the findings to laymen for their better understanding since they cannot understand the difficult medical terms.

Additional Information

Disclosures

Conflicts of interest: In compliance with the ICMJE uniform disclosure form, all authors declare the following: **Payment/services info:** All authors have declared that no financial support was received from any organization for the submitted work. **Financial relationships:**

All authors have declared that they have no financial relationships at present or within the previous three years with any organizations that might have an interest in the submitted work.
Other relationships: All authors have declared that there are no other relationships or activities that could appear to have influenced the submitted work.

References

1. Hopkins RM, Abbott JH: Congenital “butterfly vertebra” associated with low back pain: a case report. *J Man Manip Ther.* 2015, 23:93-100.
2. Leone A, Cianfoni A, Cerase A, Magarelli N, Bonomo L: Lumbar spondylolysis: a review. *Skeletal Radiol.* 2011, 40:683-700. [10.1007/s00256-010-0942-0](https://doi.org/10.1007/s00256-010-0942-0)
3. Akhaddar A, Salami M: Fracture of the bamboo spine (chronic ankylosing spondylitis) after cervical injury. *Pan Afr Med J.* 2014, 17:113. [10.11604/pamj.2014.17.113.3888](https://doi.org/10.11604/pamj.2014.17.113.3888)
4. Amin OSM: Codfish vertebra sign. *BMJ Case Rep.* 2017,
5. Braun RA, Milito CFRB, Goldman SM, Fernandes EA: Ivory vertebra: imaging findings in different diagnoses. *Radiol Bras.* 2016, 49:117-21. [10.1590%2F0100-3984.2014.0103](https://doi.org/10.1590%2F0100-3984.2014.0103)
6. Ciftedemir M, Kaya M, Selcuk E, Yalniz E: Tumors of the spine. *World J Orthop.* 2016, 7:109-116. [10.5312/wjo.v7.i2.109](https://doi.org/10.5312/wjo.v7.i2.109)
7. Zhang Z, Wang H: Is the “snake-eye” MRI sign correlated to anterior spinal artery occlusion on CT angiography in cervical spondylotic myelopathy and amyotrophy?. *Eur Spine J.* 2014, 23:1541-47. [10.1007/s00586-014-3348-1](https://doi.org/10.1007/s00586-014-3348-1)
8. Wakely SL: The posterior vertebral scalloping sign. *Radiology.* 2006, 239:607-609. [10.1148/radiol.2392040224](https://doi.org/10.1148/radiol.2392040224)