

# Minimally Invasive Robotic Laser Corpus Callosotomy: A Proof of Concept

Harinder Singh<sup>1</sup>, Walid I. Essayed<sup>2</sup>, Sayantan Deb<sup>3</sup>, Caitlin Hoffman<sup>2</sup>, Theodore H. Schwartz<sup>4</sup>

1. Department of Neurosurgery, Stanford University Medical Center 2. Department of Neurosurgery, Weill Cornell Medical College, New York Presbyterian Hospital, New York 3. Medical School, Stanford University School of Medicine 4. Weill Cornell Brain and Spine Center, Weill Cornell Medical College, New York Presbyterian Hospital, New York

✉ **Corresponding author:** Harinder Singh, harman@stanford.edu

Disclosures can be found in Additional Information at the end of the article

---

---

## Abstract

### Introduction

We describe the feasibility of using minimally invasive robotic laser interstitial thermotherapy (LITT) for achieving an anterior two-thirds as well as a complete corpus callosotomy.

### Methods

Ten probe trajectories were plotted on normal magnetic resonance imaging (MRI) scans using the Brainlab Stereotactic Planning Software (Brainlab, Munich, Germany). The NeuroBlate® System (Monteris Medical, MN, USA) was used to conform the thermal burn to the corpus callosum along the trajectory of the probe. The distance of the ideal entry site from either the coronal suture and the torcula or nasion and the midline was calculated. The distance of the probe tip from the dorsal and ventral limits of the callosotomy in the sagittal plane were also calculated.

### Results

Anterior two-thirds callosotomy was possible in all patients using a posterior parieto-occipital paramedian trajectory through the non-dominant lobe. The average entry point was 3.64 cm from the midline, 10.6 cm behind the coronal suture, and 9.2 cm above the torcula. The probe tip was an average of 1.4 cm from the anterior commissure. For a total callosotomy, an additional contralaterally placed frontal probe was used to target the posterior one-third of the corpus callosum. The average entry site was 3.3 cm from the midline and 9.1 cm above the nasion. The average distance of the probe tip from the base of the splenium was 0.94 cm.

### Conclusion

The directional thermoablation capability of the NeuroBlate® system allows for targeted lesioning of the corpus callosum, to achieve a two-thirds or complete corpus callosotomy. A laser distance of < 2 cm is sufficient to reach the entire corpus callosum through one trajectory for an anterior two-thirds callosotomy and two trajectories for a complete callosotomy.

---

**Categories:** Medical Simulation, Neurology, Neurosurgery

**Keywords:** corpus callosotomy, minimally invasive, laser interstitial thermotherapy

Received 12/13/2016

Review began 12/28/2016

Review ended 01/17/2017

Published 02/10/2017

© Copyright 2017

Singh et al. This is an open access article distributed under the terms of the Creative Commons Attribution License CC-BY 3.0., which permits unrestricted use, distribution, and reproduction in any medium, provided the original author and source are credited.

#### How to cite this article

Singh H, Essayed W I, Deb S, et al. (February 10, 2017) Minimally Invasive Robotic Laser Corpus Callosotomy: A Proof of Concept. Cureus 9(2): e1021. DOI 10.7759/cureus.1021

## Introduction

Corpus callosotomy is an effective palliative surgical disconnection surgery for medically intractable non-focal epilepsy. Interrupting the interhemispheric propagation of the seizure reduces the magnitude as well as the frequency of the seizures, particularly the drop attacks [1-3]. The classic callosotomy is performed through a craniotomy located over the coronal suture and involves an interhemispheric approach, often resulting in entry into the lateral ventricle. Complications of the classic approach such as brain contusion, venous infarct, hydrocephalus, and infection can severely impede the prognosis of already disabled patients. In recent years, in order to decrease the invasiveness of such procedures, sporadic reports on minimally-invasive techniques using endoscopic-assisted procedures and gamma knife radiosurgery have been described or attempted [4-8]. In this paper, we describe the feasibility of using minimally invasive robotic laser thermotherapy for achieving an anterior two-thirds as well as a complete corpus callosotomy, thereby obviating the need for a craniotomy and approach-related complications.

## Materials And Methods

The NeuroBlate® System (Monteris Medical, MN, USA) was developed for thermoablation and coagulation of deep-seated lesions through interstitial delivery of laser power to the brain parenchyma. The delivery platform is a CO<sub>2</sub>-cooled fiber optic catheter, which is either 2.3 or 3.3 mm in diameter and can be placed into a predetermined target through either frameless or frame-based stereotactic systems. In the Monteris system, the laser can be directionally pulsed through a side-firing port to deliver controlled thermal energy, while the MRI scanner measures heat deposited in the target tissue. A robotic system rotates and withdraws or advances the laser probe to ablate a predetermined volume of tissue along the length of the probe trajectory.

Ten trajectories were plotted on normal MRI scans using the Brainlab Stereotactic Planning Software (Brainlab, Munich, Germany) (Figures 1-2). First, the volume of the callosotomy to be attained was defined on each MRI. In order to determine the optimal trajectory for achieving anterior two-thirds or complete callosotomy, we established a few guiding principles. First, the corpus callosum does not need to be ablated in the midline but can be ablated anywhere along the fiber tract before the fibers diverge, roughly 2 cm from midline on either side along the roof of the lateral ventricle. Second, the trajectory must not cross the plane of the pericallosal arteries to reduce the risk of an infarct. Third, the trajectory should not pass through the lateral ventricle to avoid creating a tract for egress of cerebrospinal fluid (CSF), although this latter principle is only a relative contraindication since passing stereotactic probes through the ventricles is considered safe. Fourth, the entry site should not be on the forehead for cosmetic purposes. Ideal trajectories for an anterior two-thirds callosotomy and a posterior one-third callosotomy were determined, and their entry sites were established relative to known landmarks, namely the sagittal and coronal sutures, the nasion, and the torcula. A single trajectory was always sufficient for an anterior two-thirds callosotomy, and two trajectories were sufficient for a complete callosotomy. Each patient case was considered for either an anterior two-thirds callosotomy using a posterior parietal approach or a complete callosotomy, combining the prior approach with a second frontal approach to reach the posterior one-third of the corpus callosum. Entry sites on opposite sides of the head were chosen to avoid collision of the two probes, so that both could be placed simultaneously to avoid having to return to the operating room to place a second probe, if intraoperative MRI is not available. Since the corpus callosum is a midline structure, either side can be chosen as an entry site. The measurements from the entry points, relative to classic superficial landmarks (nasion, coronal suture, torcula, and midline) were reported (Figure 3). The entry point of the posterior probe into the corpus callosum was measured from the genu (Figure 2). The distances between the posterior trajectory tip and the genu and the anterior trajectory tip and the splenium were also reported (Figures 1-2).

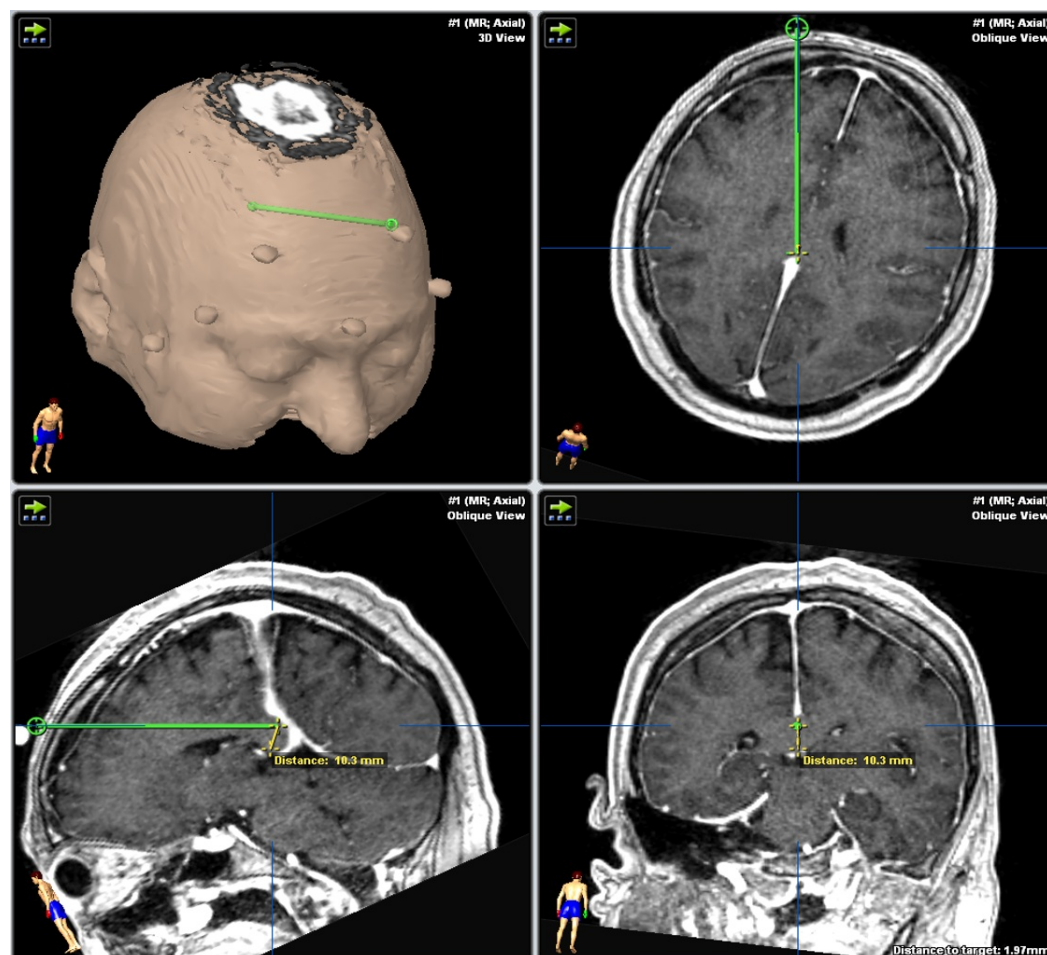

**FIGURE 1: Trajectory planning of the anterior probe on Brainlab software. The distance from the tip of the probe to the inferior boundary of the splenium is measured.**

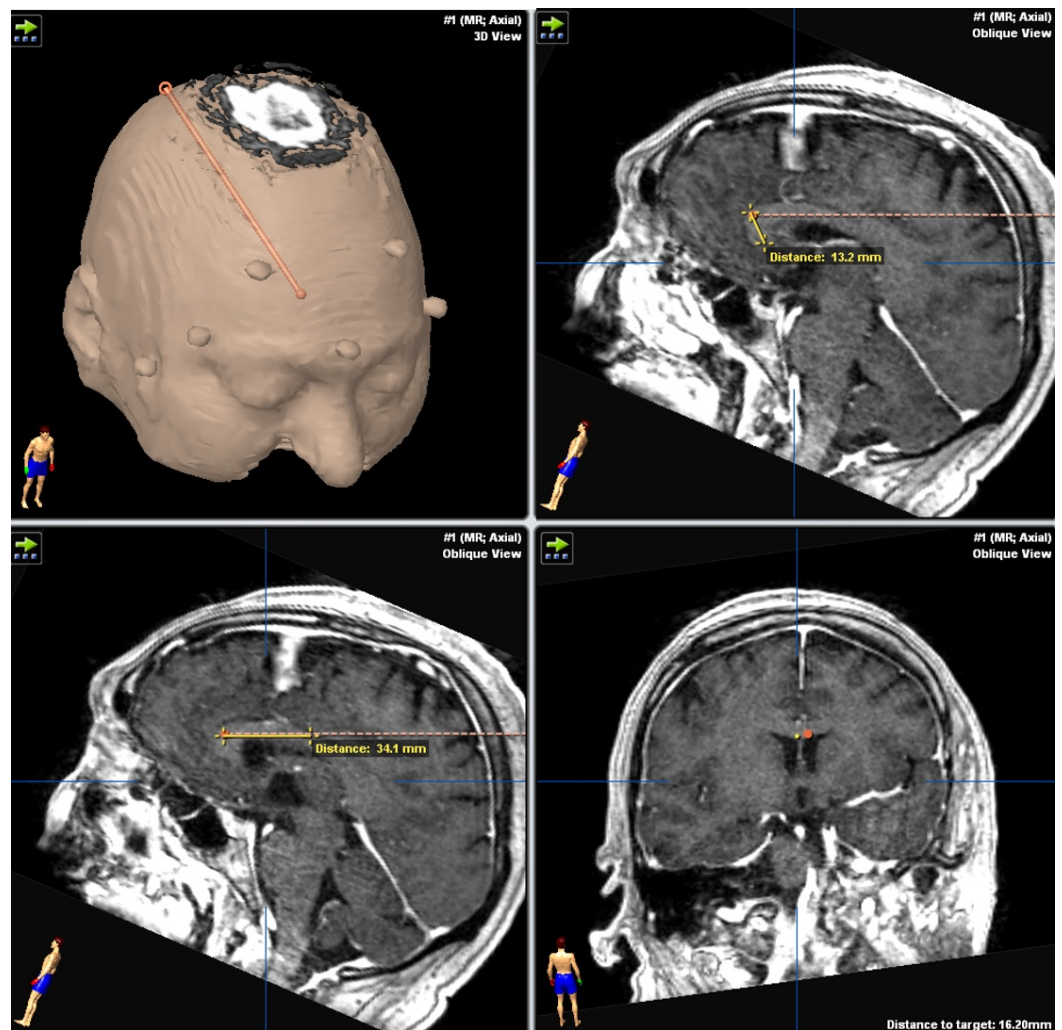

**FIGURE 2:** Trajectory planning of the posterior probe on Brainlab software. The distance of the tip of the probe to the inferior boundary of the genu is measured. Also, the distance from the genu to the entry point of the probe into the corpus callosum is measured.

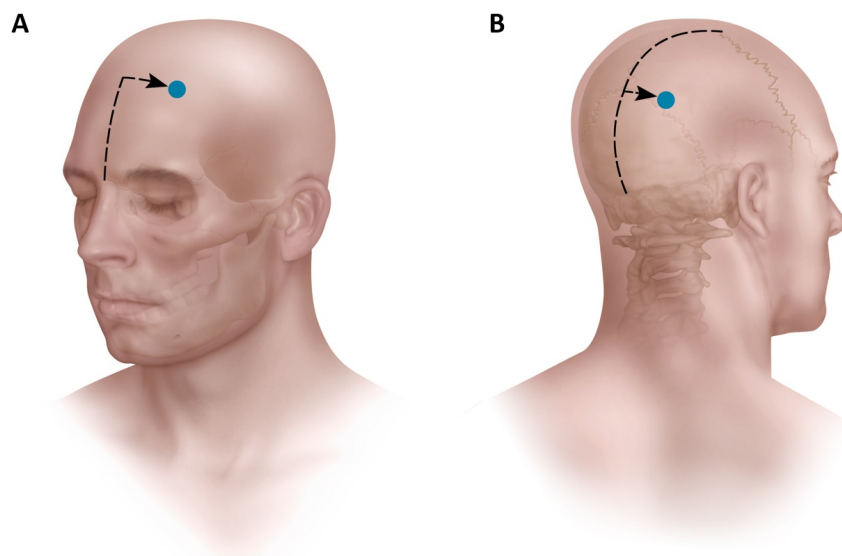

**FIGURE 3: Artist rendition showing the entry point measurements of the anterior and posterior probes on the cranium. The anterior measurements are made from the nasion and midline. The posterior measurements are made from the torcula, the coronal suture, and midline.**

## Results

Anterior two-thirds callosotomy was possible in all patients using a posterior parieto-occipital paramedian trajectory (Figures 2, 4). The average entry point on the cranium was 3.64 cm (2.9–4.2 cm) from the midline and either 10.6 cm (8.3–12.1 cm) behind the coronal suture or 9.2 cm (7.3–11.2 cm) above the torcula (Table 1, Figure 3). The average entry point of the probe into the corpus callosum was 4.09 cm (3.4–4.7 cm) behind the genu (Table 3). Thermotherapy at the genu is achieved by side-directing the laser inferiorly from the superoanterior part of the genu towards the anterior commissure. The posterior probe tip was an average of 1.4 cm (0.4–1.72 cm) from the anterior commissure (Table 3, Figure 2).

When a complete callosotomy is desired, the complementary anterior trajectory was effective in targeting the posterior one-third of the corpus callosum (Figures 1, 5). The average entry point on the cranium was 3.3 cm (2.5–4.2 cm) from the midline and 9.1 cm (7.6–10.3 cm) above the nasion (Table 2). The entry point for the frontal trajectory should be set as high as possible so that the incision is behind the hairline, but also to facilitate the side burning of the posteroinferior part of the splenium (Figure 1). The average distance between the most posterior point reached by the probe and the inferior edge of the splenium was 0.94 cm (0.62–1.32 cm) (Table 3, Figure 1). The path should also be tailored to avoid the head of the caudate nucleus. The entry point into the corpus callosum should correspond to the previous parieto-occipital trajectory entry point so as to optimize corpus callosum coverage (Figure 1).



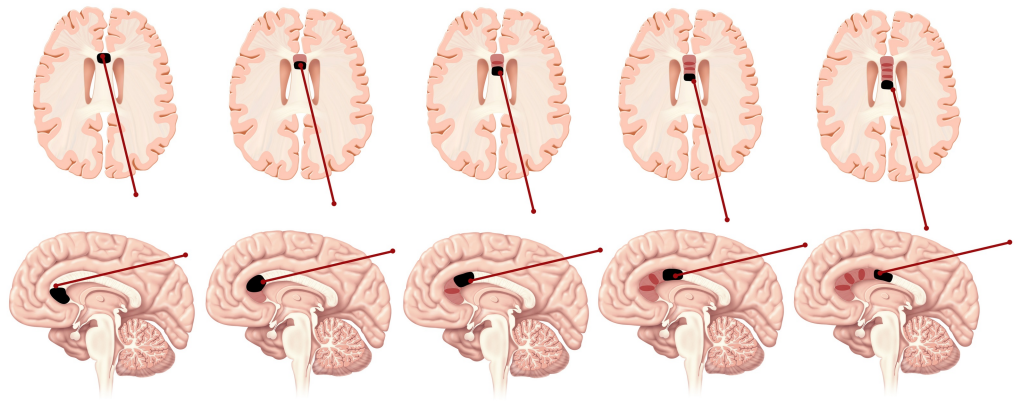

**FIGURE 4: Placement of the posterior probe along the corpus callosum for an anterior two-thirds callosotomy. The probe is slowly retracted back as multiple thermal burns are executed (with MRI guidance) to cover the desired length of the corpus callosum.**

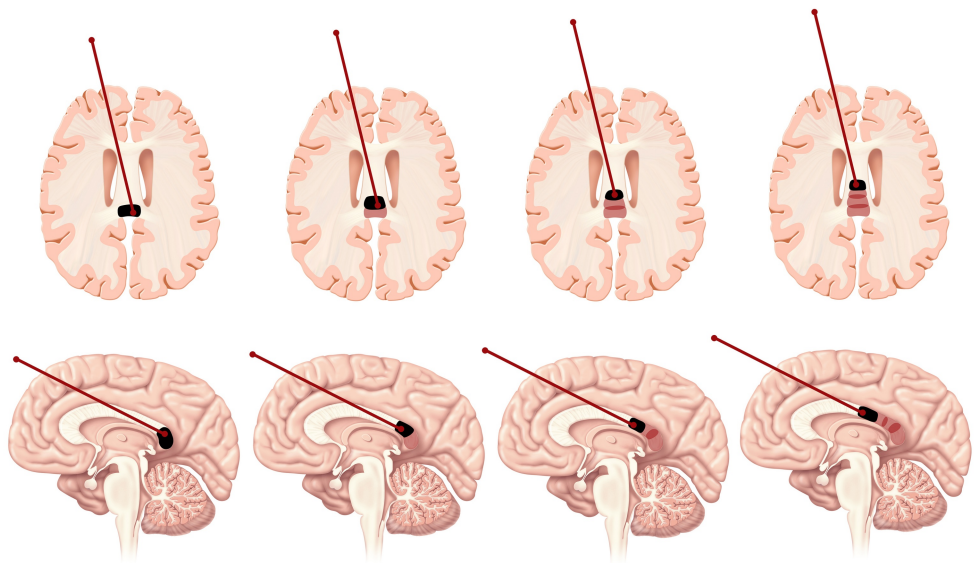

**FIGURE 5: Placement of the anterior probe along the corpus callosum for a posterior one-third callosotomy.**

	Above the Torcula	Behind the Coronal Suture	From the Midline
1	7.3	10.8	3.5
2	9.4	11	2.9
3	11.2	10.4	3.5
4	10.1	11.7	3.2
5	9.1	11.4	3.8
6	8.7	12.1	3.3
7	9.6	11.2	4.1
8	8.2	9.6	3.8
9	9.1	9.7	4.2
10	9.2	8.3	4.1
Mean	9.19	10.62	3.64

**TABLE 1: Posterior trajectory entry point measurements (in cm).**

	From the Nasion	From the Midline
1	8.2	2.9
2	10.3	2.5
3	9.8	3.1
4	8.2	3.7
5	7.6	3.9
6	9.6	4.2
7	8.8	3.5
8	9.3	4.1
9	9.3	3.2
10	9.9	2.5
Mean	9.1	3.36

**TABLE 2: Anterior trajectory entry point measurements (in cm).**

	Posterior Trajectory		Anterior Trajectory
	Distance from genu to entry of probe into CC	Distance from probe tip to genu	Distance from probe tip to splenium
1	4.25	1.49	0.62
2	4.26	1.41	0.97
3	4.21	1.39	1.05
4	3.81	1.27	0.72
5	3.70	1.61	1.19
6	4.70	1.04	0.62
7	3.41	1.32	1.03
8	4.18	1.45	0.82
9	4.62	1.63	1.11
10	3.85	1.72	1.32
Mean	4.09	1.43	0.94

**TABLE 3: Corpus callosum (CC) entry point and distal measurements from the tip of the anterior and posterior probes (in cm). See Figure 1 and Figure 2 for illustration.**

## Discussion

Corpus callosotomy is a valuable surgical treatment option for patients with medically intractable epilepsy, especially effective in patients with drop attacks and seizures that rapidly generalize. However, this procedure is still associated with multiple morbidities. Some of these are approach-related while others are intrinsically associated with callosal fiber disconnection. Mutism and motor weakness can develop as well [2, 9-10].

Vagal nerve stimulation (VNS) is an alternative to corpus callosotomy that can be used in the same group of patients with similar, albeit slightly worse, results but increased safety profile. The VNS works by decreasing the general susceptibility of the cortex to epilepsy [5, 9-10]. However, current data confirms the overall superiority of surgical corpus callosotomy to VNS for seizure control [1, 3, 5, 9-10].

The decision for a corpus callosotomy is made frequently in functionally impaired patients; thus, any surgery-associated complication can further undermine functional recovery. For the approach, the surgery usually necessitates a considerable median and paramedian craniotomy [2, 10]. Unroofing the superior sagittal sinus and dural opening can be associated with venous complications [9, 11]. Following the interhemispheric route, damage to the callosomarginal and pericallosal arteries can lead to ischemic incidents. Retraction or inadvertent injury to the cingulate gyrus and paracentral lobule can be associated with cognitive and motor complications respectively [2, 9-11].



To avoid these approach-related complications, recent minimally-invasive techniques have been reported. Tubbs, et al. first described an endoscopic callosotomy through an eyebrow incision in a cadaveric study [8]. In a subsequent cadaveric report, a frontal precoronal craniotomy was used to achieve a total endoscopic callosotomy [4]. In a recent report, Sood, et al. used the same precoronal route to successfully perform an endoscopic total callosotomy in four patients [7]. However, even if the above described technique represents a minimally invasive approach of performing a corpus callosotomy, it still necessitates a small craniotomy and a microscopic interhemispheric approach before switching to the endoscopic portion of the procedure.

Some reports describe the uses of radiosurgery to perform a partial or total callosotomy [5-6, 12]. Although the preliminary results of this minimally invasive technique are encouraging, a long latency of the effects limits the practicality in patients with severely debilitating seizures [2, 5-6, 12]. Further assessment and patient follow-up is also necessary to confirm long term results. Moreover, the long-term side-effects of ionizing radiation with such a large number of lesions required for callosotomy are unclear.

As an alternative to the above mentioned techniques, we assessed the feasibility of using minimally invasive robotic laser thermotherapy for performing a corpus callosotomy. In comparison with other available probes, the NeuroBlate® System allows a directional firing of the laser, which is appealing due to the curved shape of the corpus callosum. We found that the best-suited trajectories should be paramedian to avoid the superior sagittal sinus and its tributary veins, as well as to avoid the precuneal and cuneal sulci that project off the occipital falx. To reach the anterior two-thirds of the corpus callosum, the posterior trajectory should be directed high enough through the parieto-occipital lobe. Even if the probe trajectory transgresses functional occipital parenchyma, the small size of the probe decreases the risk for any significant visual impairment.

A parasagittal trajectory might endanger motor fibers and parenchyma, which is a risk that is also shared by microscopic callosotomy [1-2, 10-11], particularly when the disconnection is not strictly carried in the midline. However, the side-firing directional laser offered by the NeuroBlate® probe allows us to tailor the delivered heat as medial as possible across every point along the trajectory. The ability to direct the delivered laser thermotherapy can help reach curved segments of the corpus callosum such as the genu and splenium (Figures 1-2, 4-5).

The projected effects of the laser-delivered thermotherapy have only been evaluated in standard parenchyma where blood flow through surrounding vessels help in dissipating the heat. Similarly, the expected effect on the corpus callosum white matter can also be properly computed. The CSF flow in the closely related lateral ventricles also helps to dissipate the heat. The live feedback of the heat deposition from real time MRI-thermometry will help in adapting the existing model for treatment delivery.

## Conclusions

The directional thermoablation capability of the NeuroBlate® System allows for targeted lesioning of the corpus callosum, to achieve a two-thirds or complete corpus callosotomy. A laser distance of < 2 cm is sufficient to reach the entire corpus callosum through one trajectory for an anterior two-thirds callosotomy and two trajectories for a complete callosotomy. We present a proof of concept of the technique. Further clinical reports will be necessary to validate this technique as a realistic minimally-invasive alternative for corpus callosotomy.

## Additional Information

## Disclosures

**Human subjects:** All authors have confirmed that this study did not involve human participants or tissue. **Animal subjects:** All authors have confirmed that this study did not involve animal subjects or tissue. **Conflicts of interest:** In compliance with the ICMJE uniform disclosure form, all authors declare the following: **Payment/services info:** All authors have declared that no financial support was received from any organization for the submitted work. **Financial relationships:** All authors have declared that they have no financial relationships at present or within the previous three years with any organizations that might have an interest in the submitted work. **Other relationships:** All authors have declared that there are no other relationships or activities that could appear to have influenced the submitted work.

## Acknowledgements

Harminder Singh and Walid I. Essayed contributed equally to the manuscript. We thank Matthew Holt for the medical illustrations and Cindy H. Samos for manuscript editing.

## References

1. Malmgren K, Rydenhag B, Hallbook T: Reappraisal of corpus callosotomy. *Curr Opin Neurol*. 2015, 28:175–181. [10.1097/WCO.0000000000000179](https://doi.org/10.1097/WCO.0000000000000179)
2. Schaller K, Cabrilo I: Corpus callosotomy. *Acta neurochir*. 2016, 158:155–160. [10.1007/s00701-015-2619-x](https://doi.org/10.1007/s00701-015-2619-x)
3. Lancman G, Virk M, Shao H, Mazumdar M, Greenfield JP, Weinstein S, Schwartz TH: Vagus nerve stimulation vs. Corpus callosotomy in the treatment of lennox-gastaut syndrome: a meta-analysis. *Seizure*. 2013, 22:3–8. [10.1016/j.seizure.2012.09.014](https://doi.org/10.1016/j.seizure.2012.09.014)
4. Bahuleyan B, Vogel TW, Robinson S, Cohen AR: Endoscopic total corpus callosotomy: cadaveric demonstration of a new approach. *Pediatr Neurosurg*. 2011, 47:455–460. [10.1159/000338984](https://doi.org/10.1159/000338984)
5. Bodaghabadi M, Bitaraf MA, Aran S, Alikhani M, Ashrafian H, Zahiri A, Alahverdi M: Corpus callosotomy with gamma knife radiosurgery for a case of intractable generalised epilepsy. *Epileptic Disord*. 2011, 13:202–208. [10.1684/epd.2011.0436](https://doi.org/10.1684/epd.2011.0436)
6. Celis MA, Moreno-Jimenez S, Larraga-Gutierrez JM, Alonso-Vanegas MA, Garcia-Garduno OA, Martinez-Juarez IE, Fernandez-Gonzalez MC: Corpus callosotomy using conformal stereotactic radiosurgery. *Childs Nerv Syst*. 2007, 23:917–920. [10.1007/s00381-007-0356-z](https://doi.org/10.1007/s00381-007-0356-z)
7. Sood S, Marupudi NI, Asano E, Haridas A, Ham SD: Endoscopic corpus callosotomy and hemispherotomy. *J Neurosurg Pediatr*. 2015, 16:681–686. [10.3171/2015.5.PEDS1531](https://doi.org/10.3171/2015.5.PEDS1531)
8. Tubbs RS, Smyth MD, Salter G, Doughty K, Blount JP: Eyebrow incision with supraorbital trephination for endoscopic corpus callosotomy: a feasibility study. *Childs Nerv Syst*. 2004, 20:188–191. [10.1007/s00381-003-0894-y](https://doi.org/10.1007/s00381-003-0894-y)
9. Jalilian L, Limbrick DD, Steger-May K, Johnston J, Powers AK, Smyth MD: Complete versus anterior two-thirds corpus callosotomy in children: analysis of outcome. *J Neurosurg Pediatr*. 2010, 6:257–266. [10.3171/2010.5.PEDS1029](https://doi.org/10.3171/2010.5.PEDS1029)
10. Kasasbeh AS, Smyth MD, Steger-May K, Jalilian L, Bertrand M, Limbrick DD: Outcomes after anterior or complete corpus callosotomy in children. *Neurosurgery*. 2014, 74:17–28. [10.1227/NEU.0000000000000197](https://doi.org/10.1227/NEU.0000000000000197)
11. Lin JS, Lew SM, Marcuccilli CJ, Mueller WM, Matthews AE, Koop JI, Zupanc ML: Corpus callosotomy in multistage epilepsy surgery in the pediatric population. *J Neurosurg Pediatr*. 2011, 7:189–200. [10.3171/2010.11.PEDS10334](https://doi.org/10.3171/2010.11.PEDS10334)
12. Pendl G, Eder HG, Schroettner O, Leber KA: Corpus callosotomy with radiosurgery. *Neurosurgery*. 1999, 45:303–7.