

Small Cell Cancer of the Bladder and Prostate: A Retrospective Review from a Tertiary Cancer Center

Shahida Ahmed ¹, Sam Neufeld ², Tadeusz J. Krocak ³, Bashir Bashir ⁴, Naseer Ahmed ⁴, Piotr Czaykowski ⁵, Ibrahim Aljada ⁶, Rashmi Koul ⁴, Katie Galloway ⁷, Darrel E. Drachenberg ⁸

1. Radiation Oncology, CancerCare Manitoba, CancerCare Manitoba, University of Manitoba 2. Faculty of Health Sciences, College of Medicine, University of Manitoba, Canada 3. Urology, University of Manitoba, Canada 4. Radiation Oncology, CancerCare Manitoba, University of Manitoba 5. Medical Oncology, CancerCare Manitoba, University of Manitoba 6. Pathology, University of Manitoba, Canada 7. Epidemiology and Cancer Registry, CancerCare Manitoba 8. Urology, St. Boniface Hospital, University of Manitoba, Canada

Corresponding author: Shahida Ahmed, sahmed1@cancercare.mb.ca

Abstract

Background: Genitourinary small cell cancer (GUSCC) is a rare malignancy. Most of the published data on how to manage this malignancy is based on institutional experience. We undertook the current retrospective review to determine the outcome of the patients with GUSCC treated at CancerCare Manitoba, Canada over a period of 18 years.

Methods: The Manitoba Cancer Registry was used to identify patients with a confirmed pathological diagnosis of small cell cancer (SCC) of the bladder or prostate between January 1, 1995, and October 31, 2013.

Results: There were 42 patients identified, 28 bladder SCC (17 limited, 11 extensive stage) and 14 prostate SCC (one limited, 12 extensive, and one unknown stage). The median age was 70.7 years. There were 22 patients who were treated with chemotherapy and radiation, five received radiation only, four received chemo only, nine did not receive any treatment, one patient had surgery only, and one had surgery and radiation. The median and one-year overall survival for all patients was 10.7 months and 43%. The median and one-year overall survival of SCC of the bladder was 55.1 months and 71% for the limited stage and 10.1 months and 36% for the extensive stage. The median and one-year overall survival for extensive stage SCC of the prostate was 4.1 months and 17%. There was only one patient with limited stage SCC of the prostate who did not receive any treatment and died of progressive disease 11 months from diagnosis.

Conclusions: Our findings suggest that patients with limited stage SCC of the bladder can have a surprisingly good outcome with multimodality treatment. The outcome of the patients with extensive stage SCC of the bladder and prostate remains dismal and optimal therapeutic options have yet to be determined.

Received 07/14/2015

Review began 07/17/2015

Review ended 08/03/2015

Published 08/07/2015

© Copyright 2015

Ahmed et al. This is an open access article distributed under the terms of the Creative Commons Attribution License CC-BY 3.0., which permits unrestricted use, distribution, and reproduction in any medium, provided the original author and source are credited.

Categories: Radiation Oncology, Urology, Oncology

Keywords: small cell, genitourinary malignancies, chemotherapy, radiation, surgery, extrapulmonary small cell cancer

Introduction

Extrapulmonary small cell cancer (EPSCC) is a rare malignancy and was first introduced in the medical literature as a separate clinicopathological disease entity in 1930 [1-3]. Bladder and prostate are one of the most common sites of EPSCC [4-6]. The pathogenesis of genitourinary small cell carcinoma (GUSCC) is poorly understood. It has been proposed that small cell cancer (SCC) develops from the metaplasia of other high-grade tumors, such as transitional cell carcinoma. However, this fails to explain the existence of EPSCC in the absence of other malignancies. Differentiation from a common pluripotent stem cell has also been proposed, which could account for both the existence of EPSCC in the absence of other tumor types and for their tendency to be present together [7-10]. SCC of the prostate is often associated with previously treated adenocarcinoma and may represent an escape mechanism from androgen deprivation therapy [11-12].

Within the genitourinary tract, the bladder and prostate are the most frequent locations with SCC, accounting for approximately 1% of all bladder tumors and 0.2% of all prostate cancers. This represents approximately 500 and 250 cases per year in the USA [13-14]. Most of the published data about this rare malignancy is based on institutional experience, and there are no randomized trials to address the optimum management of this unique entity [2, 4, 6, 15-17]. Historically, treatment has been based on the assumption that these cancers behave similarly to small cell lung cancer (SCLC), which is more common and has well-

How to cite this article

Ahmed S, Neufeld S, Krocak T J, et al. (August 07, 2015) Small Cell Cancer of the Bladder and Prostate: A Retrospective Review from a Tertiary Cancer Center. Cureus 7(8): e296. DOI 10.7759/cureus.296

established treatment algorithms. Although small cell cancers share the same behavioral traits, EPSCC is a distinct entity with a unique natural history [14, 18]. This rare histological subtype is exceedingly aggressive and has a poor prognosis [5-6]. However, a number of studies have reported that cure is possible in patients with limited disease using surgery, chemotherapy, radiation, and various combinations of these treatment modalities [19-20].

We undertook the current retrospective review to determine the outcome of the patients with GUSCC treated at CancerCare Manitoba, Canada.

Materials And Methods

CancerCare Manitoba serves a population of approximately 1.4 million. The Manitoba Cancer Registry (MCR) was used to identify patients with a confirmed pathological diagnosis of bladder or prostate SCC between January 1, 1995 and October 31, 2013 with no radiological and pathological evidence of primary SCC of the lung. Patients diagnosed up to and including 2001 were coded using the International Classification of Diseases 9th Clinical Modification ICD-9-CM and patients diagnosed after 2001 were coded using the International Classification of Diseases 10th Revision, Canada. Both the MCR and CancerCare Manitoba patient charts were reviewed to collect data on clinical characteristics of the patients and survival. Statistical analyses were conducted using SASTM, Version 9.2 and the survival curves were created in STATA, Version 11.

The MCR has been recording staging information from 2004 onwards. The Collaborative Stage AJCC 6th edition was used to determine the stages from 2004 to 2009 while the AJCC 7th edition was used for staging from 2010 to 2013. Prior to 2004, a chart review was conducted to determine the patient stage. The Veterans Administration Lung Cancer Study Group Staging Classification was used to classify patients as having a limited or extensive stage. Patients with T1-T3, N0-N1, M0 were classified as having limited disease, whereas patients with T4 tumors or a distant metastasis were categorized as having extensive disease [21]. Response to treatment was determined according to RECIST version 1.1, and survival was calculated using the Kaplan–Meier method.

The University of Manitoba Biomedical Research Ethics Board approved this study (H 2006:001).

Results

Clinical characteristics of the patients

A total of 42 patients with GUSCC were identified with 14 involving the prostate and 28 involving the bladder. The median age at diagnosis was 70.7 years (28-92 years). There were 38 males and four females. There were 28 bladder SCC (17 limited, 11 extensive stage) and 14 prostate SCC (one limited, 12 extensive, and one unknown stage). At presentation, 24 patients had hematuria, nine had a urinary obstruction, five had lower urinary tract symptoms (frequency, dysuria), three had systemic symptoms, and one had a raised PSA (Table 1). There were 12 patients with regional lymph node involvement, nine with liver, seven with lung, seven with bone, one with brain, two with seminal vesicles, one with rectal wall, one with colon, and one with bladder (primary prostate SCC) involvement (Table 1).

Characteristics			N (%)
Sex			
	Male		38 (90)
	Female		4 (10)
Age at Diagnosis			
	Median		70.71
	Range		28 - 92
Primary Site			
	Bladder		28 (67)
	Prostate		14 (33)
Stage			
Extensive	Bladder	Prostate	23 (55) 11 12
Limited	Bladder	Prostate	18 (43) 17 1
Unknown			1 (2)
Presenting Symptoms			
Hematuria	Bladder	Prostate	24 (57) 23 1
Urinary Obstruction			9 (21)
Dysuria and or Frequency			4 (2)
Raised PSA			1 (2)
Systemic Symptoms			3 (7)
Site of Metastases			
Regional nodes			12 (29)
Liver			9 (21)
Bone			7 (17)
Lung			7 (17)
Seminal Vesicle			2 (5)
Colon			1 (2)
Brain			1 (2)
Bladder			1 (2)
Rectal Wall			1 (2)

TABLE 1: Clinical characteristics of the patients

Treatment and outcome of the patients

There were 22 patients, who were treated with chemotherapy and radiation, five received radiation only, four received chemo only, nine did not receive any treatment, one patient had surgery only, and one had surgery and radiation (Table 2).

Treatment			
Chemo + RT	22 (52)		
Surgery + RT	1 (2)		
RT Only	5 (12)		
Chemo Only	4 (10)		
Surgery Only	1 (2)		
No Treatment	9 (21)		
Outcome		Median Survival (95% CI)	1-year Overall Survival
All patients		10.7 Months (6.2, 13.5)	43%
Outcome by stage			
Limited Stage- Bladder		55.1 Months (8.2, 121.1)	71%
Extensive Stage -Bladder		10.1 Months (1.0, 14.0)	36 %
Extensive Stage-Prostate		4.1 Months (2.1, 11.1)	17%

TABLE 2: Treatment and outcome of the patients

The median and one-year overall survival for all patients was 10.7 months (95% CI 6.2, 13.5) and 43% (Table 2, Figure 1). The median and one-year overall survival of SCC of the bladder was 55.1 months (95% CI 8.2, 121.1) and 71% for limited stage and 10.1 months (95% CI 1.0, 14.0) and 36% for extensive stage (p= 0.0067). There were six patients alive at the time of this review. The median and one-year overall survival for extensive stage SCC of the prostate was 4.1 months (95% CI 2.1, 11.1) and 17% (Table 2, Figure 2). There was only one patient with limited stage SCC of the prostate; hence, further analysis was not possible. This was an 89-year-old male who died of progressive disease 11 months from diagnosis without any treatment.

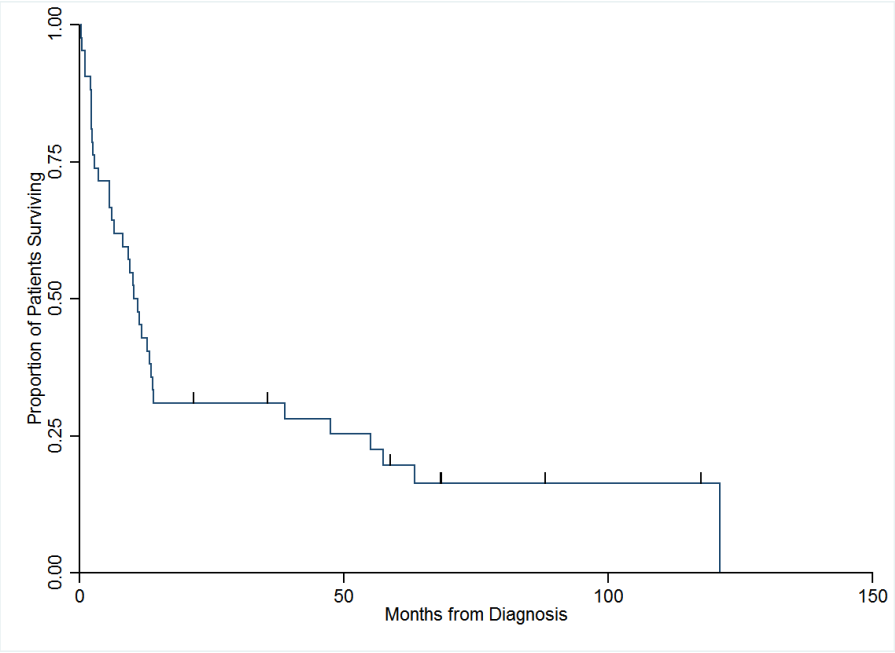

FIGURE 1: Overall survival of all the patients

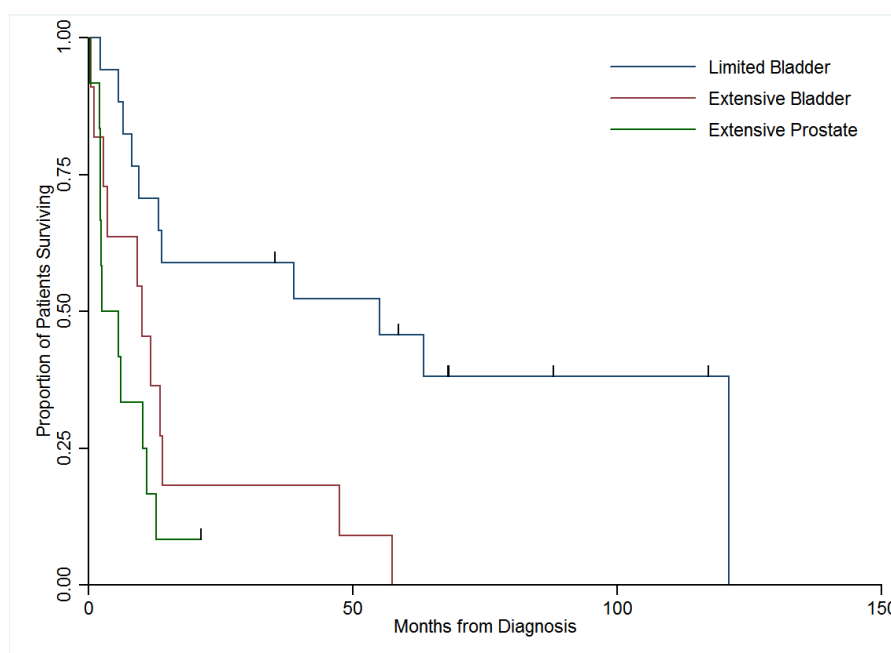

FIGURE 2: Overall survival of by stage and anatomical site

Discussion

It remains a challenge for oncologists to decide the best management for their patients with EPSCC. In the current paper, we are presenting our institutional experience for the patients treated over a period of 18 years.

In our study, there were more patients with bladder SCC than patients with prostate SCC and more patients with extensive stage disease than with limited stage (23/42 vs. 18/42). This observation is in concordance to the previously published series [22-24]. Using the SEER database, Koay, et al. described a bleak outlook for those diagnosed with GUSCC. Among the 642 patients identified, the median survival was only 11 months, which is similar to the outcome in our study for the entire cohort.

Current treatment regimes are largely based on case reports and small retrospective studies with only a small number of Phase II trials available.

In a retrospective study of 25 patients, Quek, et al. found that patients receiving systemic chemotherapy as part of multimodal therapy had improved survivals compared to those treated with cystectomy alone [25]. They also noted that the difference in prognosis for those with and without lymph node involvement failed to reach statistical significance. This supported the findings of Koay, et al., which found that patients with local lymph node involvement typically followed a similar course to those without lymph involvement when compared to those with distant metastasis [14]. Bryant, et al. evaluated 11 patients treated with systemic chemotherapy followed by radiation to the bladder. The study did not group patients based on the extent of disease. Shorter than expected survival was found when compared to other studies with survival at three years of only 24%. Despite this poor overall survival, localized response was excellent with 73% of patients achieving a complete local response. The authors concluded that chemoradiation combined with transurethral resection of the bladder tumor (TURBT) remains a viable treatment option for bladder SCC and allows for preservation of the bladder and reduced morbidity [26]. The strong local response juxtaposed with the poor overall survival highlights the critical importance of systemic control. Meijer, et al. retrospectively reviewed a group of 27 patients with limited stage (Tx-4N0-1M0) bladder SCC treated with sequential chemotherapy and radiation following TURBT. Similar to the findings of Bryant, et al., patients who had an incomplete response to chemotherapy had a median cancer-specific survival of just 22 months, while the median cancer-specific survival in those with complete response was 52 months. They concluded that response to chemotherapy was significantly correlated with survival and that bladder sparing sequential chemoradiation appears to be an acceptable option in the treatment of bladder SCC [27].

In one of the largest genitourinary SCC case series, Siefker-Radtke, et al. reviewed 46 patients who underwent radical cystectomy with curative intent; 21 of these received preoperative chemotherapy. This report included patients with Stage 3 and 4 disease without evidence of metastasis. The group treated with initial radical cystectomy had a median survival of 23 months with a five-year survival rate of 36%. Those who underwent preoperative chemotherapy achieved a five-year survival rate of 78% with surgical down-staging in 12 of 21 patients treated with cisplatin. They concluded that a combination of systemic chemotherapy and localized management is required to achieve optimal results. They further argued that

due to the risk of recurrent urothelial cell carcinoma, radical cystectomy is the preferred method of local control [28]. Siefker-Radtke, et al. followed up their 2004 study with a Phase II clinical trial. They reported surgical down-staging (\leq pT1N0M0) in 14 of 18 patients treated with four cycles of neoadjuvant chemotherapy, alternating between combinations of cisplatin and etoposide, and ifosfamide and doxorubicin. In keeping with their earlier results, the non-metastatic arm of this trial achieved an overall survival of 58 months. Within the metastatic arm, they reported a near complete response to this chemotherapeutic regimen in 8 of 12 patients. In spite of this apparent response, the relapse rate was high and the overall survival was only 13.3 months. The authors concluded that this disease is both difficult to control and to characterize based on clinical stage [29]. This study confirmed their 2004 conclusion that multimodal therapy consisting of systemic chemotherapy followed by a localized therapy is necessary for optimal results.

Another more recent study by Lynch, et al. further delineated the survival benefit associated with neoadjuvant chemotherapy. In their study of 95 patients treated surgically, they observed a stark contrast in the outcome between those treated with neoadjuvant chemotherapy with a median survival of 159.5 months and those treated with initial cystectomy with a median survival of 18.3 months. Patients who were poor surgical candidates or who refused cystectomy typically received radiation or chemo-radiation; no significant survival benefit was observed between this group and those receiving cystectomy. Authors of this study concluded that surgical management provides optimal control and chemoradiation is a useful alternative in patients unwilling or unable to undergo surgery [20]. This is by far the longest reported median survival which adds further evidence that combination therapy is most often needed to achieve a durable response. Follow-up time used in this study was relatively long and extended from 1985 to 2012.

In 2013, Morretto, et al. published the first Canadian guidelines for the treatment of small cell bladder cancer. Their recommendations varied based on disease stage, suggesting that limited disease be treated with chemotherapy in addition to either radiation therapy or radical surgery while advanced disease be treated with chemotherapy alone [30].

Prostate SCC is more likely to present with advanced disease when compared to bladder SCC. Not surprisingly, it also has a worse prognosis [31]. Tagawa, et al. recently described a link between previously treated adenocarcinoma of the prostate and the development of neuroendocrine disease not responsive to androgen deprivation therapy. Due to the advanced stage at presentation and low overall incidence, treatment data for prostate SCC is even more limited than bladder SCC. Similarly to bladder SCC, chemotherapy is an important part of multimodal treatment regimes required to achieve favorable treatment outcomes for prostate SCC [24]. Unfortunately, due to the fact that PSA values do not correlate with SCC, early detection is extremely difficult.

As evident in the published literature, EPSCC carries a high risk of systemic relapse and multimodal therapy with cisplatin and etoposide chemotherapy appears to be the most widely accepted treatment modality [24, 31-32]. Most studies recommend combination therapy centered on systemic platinum-based chemotherapy and local therapy with either radiation therapy or radical cystectomy [33-34]. The majority of patients in our study presented with extensive stage disease and, independent of their stage, were treated with chemotherapy (26/42) with or without local therapy. Further, in our patients, radiation was employed more frequently and only one patient underwent surgery.

In a large randomized trial of SCLC evaluating sequencing of cisplatin and etoposide, median survival of 20 months for the limited and 11.1 months for the extensive stage was reported [35]. Similarly in our study, limited stage SCC of the bladder had a better outcome than patients with extensive stage SCC of the bladder and prostate. Similar response to cisplatin-based chemotherapy may indicate a common biology of SCLC and EPSCC [14, 18].

In the current study, only 2% of the patients presented with brain metastasis. This is consistent with the published data indicating a lower rate of brain relapse in EPSCC as compared to SCC of the lung [2, 15-16, 24]. Prophylactic cranial radiation (PCI) is routinely used for limited stage SCC of the lung. Considering the very low rate of relapse in the brain in patients with EPSCC, PCI may not be indicated routinely [24].

Limitations of the study

This is a retrospective review with a small sample size, including only one patient with limited stage SCC of the prostate. Patients have been treated over almost two decades possibly without using a consistent staging system.

Conclusions

Genitourinary SCCs are aggressive malignancies with a high propensity to metastasize. Our findings suggest that limited stage bladder SCC patients can have a surprisingly good outcome with multimodality treatment centered around platinum-based chemotherapy. The outcome for prostate SCC and extensive stage bladder SCC remains dismal, and optimal therapeutic options have yet to be determined. Future advances in understanding the molecular oncologic pathways at work in the pathogenesis of these neuroendocrine

tumors may hold promise for targeted therapeutic approaches to improve outcomes. Authors suggest a multicenter prospective study to standardize the treatment and improve the outcome of this rare and lethal disease.

Additional Information

Disclosures

Human subjects: Consent was obtained by all participants in this study. Health Research Ethics Board, University of Manitoba issued approval H 2006:001. **Animal subjects:** All authors have confirmed that this study did not involve animal subjects or tissue. **Conflicts of interest:** In compliance with the ICMJE uniform disclosure form, all authors declare the following: **Payment/services info:** All authors have declared that no financial support was received from any organization for the submitted work. **Financial relationships:** All authors have declared that they have no financial relationships at present or within the previous three years with any organizations that might have an interest in the submitted work. **Other relationships:** All authors have declared that there are no other relationships or activities that could appear to have influenced the submitted work.

References

- Remick SC, Ruckdeschel JC: Extrapulmonary and pulmonary small-cell carcinoma: tumor biology, therapy, and outcome. *Med Pediatr Oncol*. 1992, 20:89–99. [10.1002/mpo.2950200202](#)
- Brennan SM, Gregory DL, Stillie A, Herschtal A, Mac Manus M, Ball DL: Should extrapulmonary small cell cancer be managed like small cell lung cancer?. *Cancer*. 2010, 116:888–895. [10.1002/cncr.24858](#)
- Duguid J, Kennedy A: Oat-cell tumours of mediastinal glands. *J Pathol Bacteriol*. 1930, 33:93–99. [10.1002/path.1700330109](#)
- Galanis E, Frytak S, Lloyd RV: Extrapulmonary small cell carcinoma. *Cancer*. 1997, 79:1729–1736. [10.1002/\(SICI\)1097-0142\(19970501\)79:9<1729::AID-CNCR14>3.0.CO;2-#](#)
- Wong YN, Jack RH, Mak V, Henrik M, Davies EA: The epidemiology and survival of extrapulmonary small cell carcinoma in South East England, 1970–2004. *BMC Cancer*. 2009, 9:209. [10.1186/1471-2407-9-209](#)
- Haider K, Shahid RK, Finch D, Sami A, Ahmad I, Yadav S, Alvi R, Popkin D, Ahmed S: Extrapulmonary small cell cancer: a Canadian province's experience. *Cancer*. 2006, 107:2262–2269. [10.1002/cncr.22235](#)
- Christopher ME, Seftel AD, Sorenson K, Resnick MI: Small cell carcinoma of the genitourinary tract: an immunohistochemical, electron microscopic and clinicopathological study. *J Urol*. 1991, 146:382–388.
- Sved P, Gomez P, Manoharan M, Civantos F, Soloway MS: Small cell carcinoma of the bladder. *BJU Int*. 2004, 94:12–17. [10.1111/j.1464-410X.2003.04893.x](#)
- Cheng L, Jones TD, McCarthy RP, Eble JN, Wang M, MacLennan GT, Lopez-Beltran A, Yang XJ, Koch MO, Zhang S, Pan CX, Baldrige LA: Molecular genetic evidence for a common clonal origin of urinary bladder small cell carcinoma and coexisting urothelial carcinoma. *Am J Pathol*. 2005, 166:1533–1539. [10.1016/S0002-9440\(10\)62369-3](#)
- Trias I, Algaba F, Condom E, Español I, Seguí J, Orsola I, Villavicencio H, García Del Muro X: Small cell carcinoma of the urinary bladder. Presentation of 23 cases and review of 134 published cases. *Eur Urol*. 2001, 39:85–90. [10.1159/000052417](#)
- Wang W, Epstein JI: Small cell carcinoma of the prostate. A morphologic and immunohistochemical study of 95 cases. *Am J Surg Pathol*. 2008, 32:65–71. [10.1097/PAS.0b013e318058a96b](#)
- Shuch B, Riggs SB, LaRochelle JC, Kabbavar FF, Avakian R, Pantuck AJ, Patard JJ, Belldregun AS: Neoadjuvant targeted therapy and advanced kidney cancer: observations and implications for a new treatment paradigm. *BJU Int*. 2008, 102:692–696. [10.1111/j.1464-410X.2008.07660.x](#)
- Asmis TR, Reaume MN, Dahrouge S, Malone S: Genitourinary small cell carcinoma: a retrospective review of treatment and survival patterns at The Ottawa Hospital Regional Cancer Center. *BJU Int*. 2006, 97:711–715. [10.1111/j.1464-410X.2006.06041.x](#)
- Walenkamp AM, Sonke GS, Sleijfer DT: Clinical and therapeutic aspects of extrapulmonary small cell carcinoma. *Cancer treatment reviews*. *Cancer Treat Rev*. 2009, 35:228–236. [10.1016/j.ctrv.2008.10.007](#)
- Cicin I, Karagol H, Uzunoglu S, Uygun K, Usta U, Kocak Z, Caloglu M, Saynak M, Tokatli F, Uzal C: Extrapulmonary small-cell carcinoma compared with small-cell lung carcinoma: a retrospective single-center study. *Cancer*. 2007, 110:1068–1076. [10.1002/cncr.22887](#)
- Soto DE, Eisbruch A: Limited-stage extrapulmonary small cell carcinoma: outcomes after modern chemotherapy and radiotherapy. *Cancer J*. 2007, 13:243–246. [10.1097/PPO.0b013e31813ffe7c](#)
- Lee SS, Lee JL, Ryu MH, Chang HM, Kim TW, Kim WK, Lee JS, Jang SJ, Khang SK, Kang YK: Extrapulmonary small cell carcinoma: single center experience with 61 patients. *Acta Oncol*. 2007, 46:846–851. [10.1080/02841860601071893](#)
- Bex A, Nieuwenhuijzen JA, Kerst M, Pos F, van Boven H, Meinhardt W, Horenblas S: Small cell carcinoma of bladder: a single-center prospective study of 25 cases treated in analogy to small cell lung cancer. *Urology*. 2005, 65:295–299. [10.1016/j.urology.2004.09.049](#)
- Oblon DJ, Parsons JT, Zander DS, Wajzman Z: Bladder preservation and durable complete remission of small cell carcinoma of the bladder with systemic chemotherapy and adjuvant radiation therapy. *Cancer*. 1993, 71:2581–2584. [10.1002/1097-0142\(19930415\)71:8<2581::AID-CNCR2820710824>3.0.CO;2-6](#)
- Lynch SP, Shen Y, Kamat A, Grossman HB, Shah JB, Millikan RE, Dinney CP, Siefker-Radtke A: Neoadjuvant chemotherapy in small cell urothelial cancer improves pathologic downstaging and long-term outcomes: results from a retrospective study at the MD Anderson Cancer Center. *Eur Urol*. 2013, 64:307–313. [10.1016/j.eururo.2012.04.020](#)
- Koay EJ, Teh BS, Paulino AC, Butler EB: A Surveillance, Epidemiology, and End Results analysis of small cell carcinoma of the bladder: epidemiology, prognostic variables, and treatment trends. *Cancer*. 2011, 117:5325–5333. [10.1002/cncr.26197](#)
- Mackey JR, Au HJ, Hugh J, Venner P: Genitourinary small cell carcinoma: determination of clinical and therapeutic factors associated with survival. *J Urol*. 1998, 159:1624–1629. [10.1097/00005392-199805000-](#)

00058

23. Lo Re G, Canzonieri V, Veronesi A, Dal Bo V, Barzan L, Zancanaro C, Trovò M: Extrapulmonary small cell carcinoma: a single-institution experience and review of the literature. *Ann Oncol.* 1994, 5:909–913.
24. Pervez N, El-Gehani F, Joseph K, Dechaphunkul A, Kamal M, Pertschy D, Venner P, Ghosh S, North S: Genitourinary small-cell carcinoma: a single-institution experience. *Curr Oncol.* 2013, 20:258–264. [10.3747/co.20.1338](https://doi.org/10.3747/co.20.1338)
25. Quek ML, Nichols PW, Yamzon J, Daneshmand S, Miranda G, Cai J, Groshen S, Stein JP, Skinner DG: Radical cystectomy for primary neuroendocrine tumors of the bladder: the University of Southern California experience. *J Urol.* 2005, 174:93–96. [10.1097/01.ju.0000162085.20043.1f](https://doi.org/10.1097/01.ju.0000162085.20043.1f)
26. Bryant CM, Dang LH, Stechmiller BK, Gilbert SM, Morris CG, Zlotecki RA: Treatment of small cell carcinoma of the bladder with chemotherapy and radiation after transurethral resection of a bladder tumor. *Am J Clin Oncol.* 2014, Epub ahead of print. Accessed: July 11, 2015: http://journals.lww.com/amjclinicaloncology/Abstract/publishahead/Treatment_of_Small_Cell_Carcinoma_of_the_Bladder.9f [10.1097/COC.0000000000000027](https://doi.org/10.1097/COC.0000000000000027)
27. Meijer RP, Meinhardt W, van der Poel HG, van Rhijn BW, Kerst JM, Pos FJ, Horenblas S, Bex A: Local control rate and prognosis after sequential chemoradiation for small cell carcinoma of the bladder. *Int J Urol.* 2013, 20:778–784. [10.1111/iju.12038](https://doi.org/10.1111/iju.12038)
28. Siefker-Radtke AO, Dinney CP, Abrahams NA, Moran C, Shen Y, Pisters LL, Grossman HB, Swanson DA, Millikan RE: Evidence supporting preoperative chemotherapy for small cell carcinoma of the bladder: a retrospective review of the M. D. Anderson cancer experience. *J Urol.* 2004, 172:481–484. [10.1097/01.ju.0000132413.85866.fc](https://doi.org/10.1097/01.ju.0000132413.85866.fc)
29. Siefker-Radtke AO, Kamat AM, Grossman HB, Williams DL, Qiao W, Thall PF, Dinney CP, Millikan RE: Phase II clinical trial of neoadjuvant alternating doublet chemotherapy with ifosfamide/doxorubicin and etoposide/cisplatin in small-cell urothelial cancer. *J Clin Oncol.* 2009, 27:2592–2597. [10.1200/JCO.2008.19.0256](https://doi.org/10.1200/JCO.2008.19.0256)
30. Moretto P, Wood L, Emmenegger U, Blais N, Mukherjee SD, Winquist E, Belanger EC, Macrae R, Balogh A, Cagiannos I, Kassouf W, Black P, Czaykowski P, Gingerich J, North S, Ernst S, Richter S, Sridhar S, Reaume MN, Soulieres D, Eisen A, Canil CM: Management of small cell carcinoma of the bladder: Consensus guidelines from the Canadian Association of Genitourinary Medical Oncologists (CAGMO). *Can Urol Assoc J.* 2013, 7:E44–56. [10.5489/cuaj.220](https://doi.org/10.5489/cuaj.220)
31. Chang K, Dai B, Kong YY, Qu YY, Gan HL, Gu WJ, Ye DW, Zhang HL, Zhu Y, Shi GH: Genitourinary small-cell carcinoma: 11-year treatment experience. *Asian J Androl.* 2014, 16:705–709. [10.4103/1008-682X.127811](https://doi.org/10.4103/1008-682X.127811)
32. Abbas F, Civantos F, Benedetto P, Soloway MS: Small cell carcinoma of the bladder and prostate. *Urology.* 1995, 46:617–630. [10.1016/S0090-4295\(99\)80290-8](https://doi.org/10.1016/S0090-4295(99)80290-8)
33. Pujol JL, Carestia L, Daurès JP: Is there a case for cisplatin in the treatment of small-cell lung cancer? A meta-analysis of randomized trials of a cisplatin-containing regimen versus a regimen without this alkylating agent. *Br J Cancer.* 2000, 83:8–15. [10.1054/bjoc.2000.1164](https://doi.org/10.1054/bjoc.2000.1164)
34. Masciaux C, Paesmans M, Berghmans T, Branle F, Lafitte JJ, Lemaitre F, Meert AP, Vermeylen P, Sculier JP, European Lung Cancer Working Party (ELCWP): A systematic review of the role of etoposide and cisplatin in the chemotherapy of small cell lung cancer with methodology assessment and meta-analysis. *Lung Cancer.* 2000, 30:23–36. [10.1016/S0169-5002\(00\)00127-6](https://doi.org/10.1016/S0169-5002(00)00127-6)
35. Maksymiuk AW, Jett JR, Earle JD, Su JQ, Diegert FA, Mailliard JA, Kardinal CG, Krook JE, Veeder MH, Wiesenfeld M: Sequencing and schedule effects of cisplatin plus etoposide in small-cell lung cancer: results of a North Central Cancer Treatment Group randomized clinical trial. *J Clin Oncol.* 1994, 12:70–76.