

# Intramedullary Nail and Plate Combination Technique for Peri-Implant Both-Bone Forearm Fractures

Review began 08/31/2022

Review ended 09/05/2022

Published 09/06/2022

© Copyright 2022

Jacobs et al. This is an open access article distributed under the terms of the Creative Commons Attribution License CC-BY 4.0., which permits unrestricted use, distribution, and reproduction in any medium, provided the original author and source are credited.

Robert C. Jacobs <sup>1</sup>, Michael W. Schmitz <sup>1</sup>, Marc F. Swiontkowski <sup>1</sup>

1. Department of Orthopaedic Surgery, University of Minnesota, Minneapolis, USA

**Corresponding author:** Michael W. Schmitz, schm3387@umn.edu

---

## Abstract

A 35-year-old female patient with cerebellar ataxia presented with a right periprosthetic both-bone forearm fracture after a ground-level fall. Her surgical history was significant for multiple both-bone forearm fractures treated by open reduction and internal fixation. Subsequent treatment with a combination of intramedullary nailing and plate fixation for each bone provided successful fracture union while allowing immediate return to weight-bearing and range of motion. This case report demonstrates that intramedullary nailing and plate fixation of both-bone forearm fractures provides complete protection of the radius and ulna in recurrent, peri-implant both-bone forearm fractures. This technique is a valuable treatment option in the setting of a patient at risk for recurrent injury of the forearm.

---

**Categories:** Orthopedics, Trauma

**Keywords:** both-bone forearm fractures, open reduction internal fixation, intramedullary nail, nail and plate combination, periprosthetic fractures

## Introduction

Forearm fractures are often referred to as being very common injuries, yet diaphyseal forearm fractures are much less common, with an incidence reported to be 10 times less frequent than distal radius fractures [1]. These fractures are even less common in adults, as children account for roughly four-fifths of forearm shaft fractures [2]. Both-bone diaphyseal forearm fractures often result from high-energy trauma as well as indirect trauma due to bending or torsional forces with axial loading [3]. Although both-bone forearm fractures differ from related injuries such as Galeazzi and Monteggia fractures, they often result in damage to the interosseous space causing severe instability of the forearm and hand [4]. Surgical management of these fractures is necessary and has been well documented in the literature, with the majority of cases managed operatively via open reduction and internal fixation (ORIF) [5-7]. Peri-implant fractures at the ends of forearm fixation plates have historically occurred at rates ranging between 1% and 3% [8]. Intramedullary nailing (IMN) in select patients is a viable alternative to ORIF with locking plates for the treatment of both-bone diaphyseal forearm fractures due to shorter operative time, smaller incisions, and minimal dissection at the fracture site [9,10].

In geriatric distal femur fractures, a combination nail and plate technique has been demonstrated to be effective in allowing early weight-bearing and providing quality range of motion [11]. The IMN and plate fixation technique has also been shown to be effective in treating peri-implant fractures of the femur as it provides protection and stability of the bone while allowing full weight-bearing [12,13]. However, there is a paucity of data supporting the use of this technique for diaphyseal both-bone forearm fractures. In the following case, we describe the use of the intramedullary nail and plate combination technique for both the radius and ulna in the treatment of a recurrent peri-implant both-bone forearm fracture. This novel approach allows for complete protection of both the radius and ulna alongside immediate weight-bearing with a preserved range of motion.

The patient was informed that data concerning the case would be submitted for publication, and she provided consent.

## Case Presentation

A 35-year-old female patient with a medical history significant for cerebellar ataxia presented after a ground-level fall in 2020. She sustained an isolated, right periprosthetic both-bone forearm fracture. Her surgical history was significant for a right forearm Monteggia fracture in 2009 which was treated successfully by ORIF of the right ulna using a compression plate. She subsequently sustained another right peri-implant both-bone forearm fracture in 2019 which was treated successfully with hardware removal and ORIF of the right radius and ulna using locking and compression plates. Figure 1 and Figure 2 demonstrate anteroposterior and lateral radiographs of the patient's most recent peri-implant both-bone forearm fracture showing pronounced sclerosis in the proximal metaphysis of the ulna caused by her initial fracture in 2009. Given her history of repeated falls, we decided that protecting her entire radius and ulna would

### How to cite this article

Jacobs R C, Schmitz M W, Swiontkowski M F (September 06, 2022) Intramedullary Nail and Plate Combination Technique for Peri-Implant Both-Bone Forearm Fractures. Cureus 14(9): e28828. DOI 10.7759/cureus.28828

decrease the chance of future fractures requiring surgical fixation.

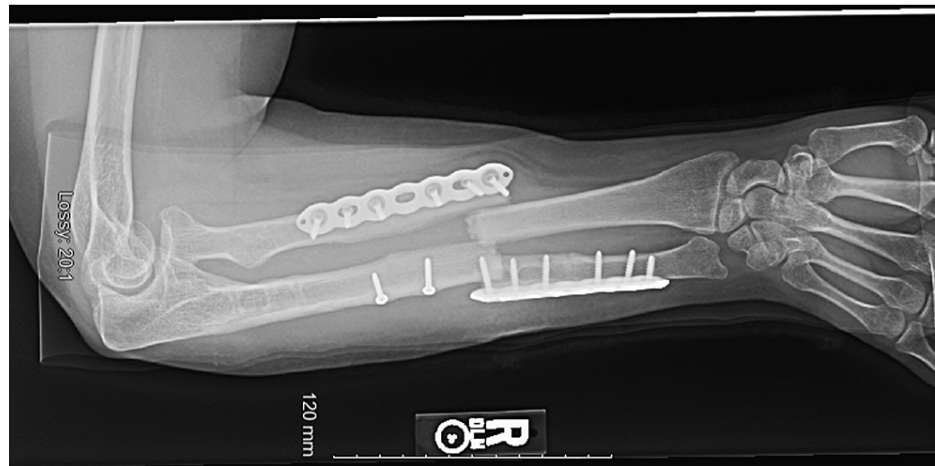

**FIGURE 1: Anteroposterior forearm radiograph at the time of the injury.**

Independent screws and sclerosis can be seen in the metaphysis and proximal diaphysis of the ulna from her first fracture.

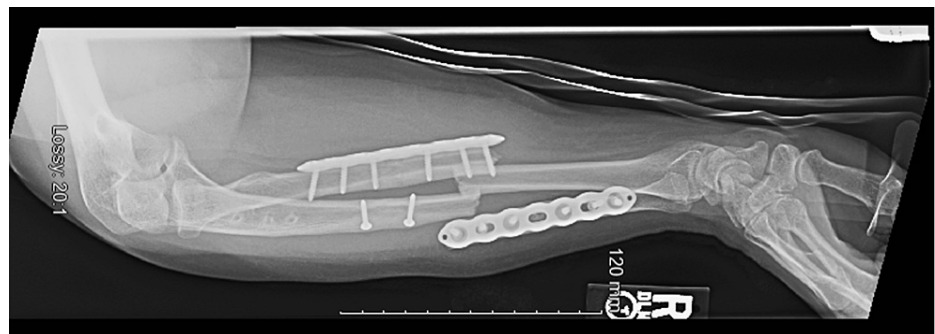

**FIGURE 2: Lateral forearm radiograph at the time of the injury.**

The patient underwent standard preoperative clearance prior to surgery. The radius was approached first through her previous volar Henry approach. The fracture site and hardware were exposed and removed. Provisional fracture reduction and fixation was achieved using a contoured 3.5 mm pediatric femur plate as this allowed for an appropriate length to be selected. Plate length was determined intraoperatively using a combination of preoperative and intraoperative radiographic measurements. The plate was then secured proximally and distally with a single eccentrically placed bicortical screw. A separate approach to the radial styloid was performed and care was taken to protect the branches of the radial sensory nerve and radial artery. A 3.0 mm flexible nail was then sized and passed retrograde to the level of the radial neck and buried within the radial styloid. The fracture reduction was confirmed, and the provisional screws were backed to unicortical. Compression of the transverse fracture was achieved through the plate using two screws immediately proximal and distal to the fracture. The unicortical screws were replaced with bicortical fixation. Lastly, the distal and proximal-most screws were placed. The incision was thoroughly irrigated and closed before addressing the ulna. The fixation process was repeated for the ulna using the previous subcutaneous ulnar incision. Again, the hardware was removed with subsequent provisional reduction and fixation using a 3.5 mm pediatric femoral plate. A 2.5 mm antegrade intramedullary flexible nail was placed through a separate incision overlying the proximal olecranon. Compression of the fracture was completed through the plate with balanced fixation across the entire plate length.

The patient was allowed immediate range of motion as tolerated with no activity restrictions. Physical therapy to assist with the range of motion and gentle strengthening was allowed at six weeks. She was referred to a movement disorder clinic as well as an occupational therapist for her cerebellar ataxia. Her fractures had completely healed within five months with a final range of motion of 0-140° elbow flexion, 70° pronation, and 80° supination. Follow-up was completed 18 months after surgery, at which point there were no signs of recurrent bony injury of the operative extremity. Figure 3 and Figure 4 show anteroposterior and lateral radiographs at the time of the final follow-up.

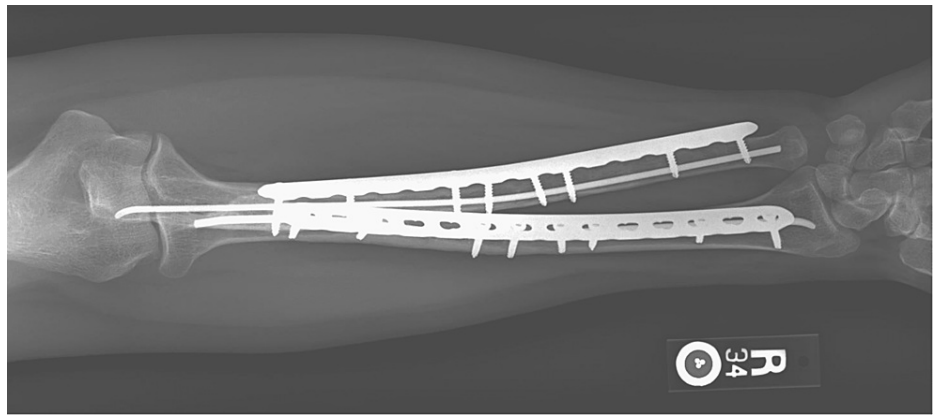

**FIGURE 3: Anteroposterior forearm radiograph at 18 months after definitive surgery.**



**FIGURE 4: Lateral forearm radiograph at 18 months after definitive surgery.**

## Discussion

Peri-implant both-bone forearm fractures are a very uncommon injury and can usually be treated with ORIF and hardware removal. Occasionally, the hardware can remain in situ and alternative approaches with overlapping fixation can be utilized. With this patient, we borrowed a fixation principle utilized in the distal femur for geriatric patients. In an effort to protect the entirety of both bones, we chose a nail and plate combination for the radius and ulna. The stiffer plates allow protection of the diaphysis while the flexible nails dissipate the stress risers into the proximal and distal metaphyses of both bones. The length of the plate is often determined intraoperatively using a combination of preoperative and intraoperative radiographic measurements. In this instance, we opted for plates that would provide coverage of the entire radial and ulnar diaphyses to decrease the patient's risk of recurrent fracture.

We intentionally undersized the flexible nail by 0.5-1.0 mm for each bone. The diameter of the nail was balanced against the desire to achieve bicortical screw fixation as often as possible. Given the patient's size and skeletal maturity, we were able to use a relatively large intramedullary nail in each bone. Screw placement occasionally required redirection around the nail, but in each instance, we were able to achieve quality bicortical fixation. We ensured quality bicortical screw fixation through a combination of tactile screw resistance during cortical penetration along with concurrent radiographic imaging to guarantee optimal implant stability.

The fractures were reduced and secured with provisional, eccentric bicortical fixation with one proximal and distal screw through the contoured plate. The screws were placed in this manner which served two purposes to help facilitate successful nail passage. First, eccentric placement allowed for easier nail passage. Second, bicortical fixation prevents fracture displacement of the transverse pattern when forceful mallet strikes are required to pass the tip of each nail past the sclerotic bone adjacent to the old screw tracts.

Each nail was sized and cut prior to passage. Care was taken to ensure that nail would span into each metaphysis when buried. Because the nails will be retained, we buried them completely within the bone to prevent back out. The paddle end of the nail tends to deflect off the sclerotic bone from the old screw tracts.

Therefore, the stiffer cut end was passed in each case after using the abrasive portion of the drill collet to grind down the metal burrs which will prevent catching.

Variations of the above technique have been used successfully in the femur and tibia [14,15]; however, we are unaware of previously published reports of its use in the forearm. We are hopeful that this technique can be used by others in the future when select circumstances are present.

## Conclusions

Our work showcases well-known orthopedic trauma surgical approaches, though they have not been described previously in combination. We adopted a patient-specific surgical technique that has previously been used successfully in the treatment of certain femur fractures. This allowed us to safely address a complex, uncommon surgical problem and provide an excellent outcome.

## Additional Information

### Disclosures

**Human subjects:** Consent was obtained or waived by all participants in this study. **Conflicts of interest:** In compliance with the ICMJE uniform disclosure form, all authors declare the following: **Payment/services info:** All authors have declared that no financial support was received from any organization for the submitted work. **Financial relationships:** All authors have declared that they have no financial relationships at present or within the previous three years with any organizations that might have an interest in the submitted work. **Other relationships:** All authors have declared that there are no other relationships or activities that could appear to have influenced the submitted work.

## References

- Jónsson B, Bengnér U, Redlund-Johnell I, Johnell O: Forearm fractures in Malmö, Sweden. Changes in the incidence occurring during the 1950s, 1980s and 1990s. *Acta Orthop Scand*. 1999, 70:129-32. [10.3109/17453679909011249](https://doi.org/10.3109/17453679909011249)
- Alffram PA, Bauer GC: Epidemiology of fractures of the forearm. A biomechanical investigation of bone strength. *J Bone Joint Surg Am*. 1962, 44-A:105-14. [10.2106/00004623-196244010-00009](https://doi.org/10.2106/00004623-196244010-00009)
- Streubel PN, Pesántez RF, Tornetta P: Diaphyseal fractures of the radius and ulna. *Rockwood and Green's Fractures in Adults*. Tornetta P, Ricci W, Court-Brown CM, McQueen MM, McKee M (ed): Lippincott Williams & Wilkins, Philadelphia, PA; 2020. 1121-75.
- Schulte LM, Meals CG, Neviasser RJ: Management of adult diaphyseal both-bone forearm fractures. *J Am Acad Orthop Surg*. 2014, 22:437-46. [10.5435/JAAOS-22-07-437](https://doi.org/10.5435/JAAOS-22-07-437)
- Chapman MW, Gordon JE, Zissimos AG: Compression-plate fixation of acute fractures of the diaphyses of the radius and ulna. *J Bone Joint Surg Am*. 1989, 71:159-69. [10.2106/00004623-198971020-00001](https://doi.org/10.2106/00004623-198971020-00001)
- Anderson LD, Sisk D, Tooms RE, Park WI 3rd: Compression-plate fixation in acute diaphyseal fractures of the radius and ulna. *J Bone Joint Surg Am*. 1975, 57:287-97. [10.2106/00004623-197557030-00001](https://doi.org/10.2106/00004623-197557030-00001)
- Droll KP, Perna P, Potter J, Harniman E, Schemitsch EH, McKee MD: Outcomes following plate fixation of fractures of both bones of the forearm in adults. *J Bone Joint Surg Am*. 2007, 89:2619-24. [10.2106/JBJS.F.01065](https://doi.org/10.2106/JBJS.F.01065)
- Della Rocca GJ, Leung KS, Pape HC: Periprosthetic fractures: epidemiology and future projections. *J Orthop Trauma*. 2011, 25 Suppl 2:S66-70. [10.1097/BOT.0b013e31821b8c28](https://doi.org/10.1097/BOT.0b013e31821b8c28)
- Fernandez FF, Egenolf M, Carsten C, Holz F, Schneider S, Wentzensen A: Unstable diaphyseal fractures of both bones of the forearm in children: plate fixation versus intramedullary nailing. *Injury*. 2005, 36:1210-6. [10.1016/j.injury.2005.03.004](https://doi.org/10.1016/j.injury.2005.03.004)
- Lee YH, Lee SK, Chung MS, Baek GH, Gong HS, Kim KH: Interlocking contoured intramedullary nail fixation for selected diaphyseal fractures of the forearm in adults. *J Bone Joint Surg Am*. 2008, 90:1891-8. [10.2106/JBJS.G.01636](https://doi.org/10.2106/JBJS.G.01636)
- Liporace FA, Yoon RS: Nail plate combination technique for native and periprosthetic distal femur fractures. *J Orthop Trauma*. 2019, 33:e64-8. [10.1097/BOT.0000000000001332](https://doi.org/10.1097/BOT.0000000000001332)
- Kanabur P, Sandilands SM, Whitmer KK, Owen TM, Coniglione FM, Shuler TE: Nail and locking plate for periprosthetic fractures. *J Orthop Trauma*. 2017, 31:e425-31. [10.1097/BOT.0000000000000939](https://doi.org/10.1097/BOT.0000000000000939)
- Hussain MS, Dailey SK, Avilucea FR: Stable fixation and immediate weight-bearing after combined retrograde intramedullary nailing and open reduction internal fixation of noncommittated distal interprosthetic femur fractures. *J Orthop Trauma*. 2018, 32:e237-40. [10.1097/BOT.0000000000001154](https://doi.org/10.1097/BOT.0000000000001154)
- Attum B, Douleh D, Whiting PS, et al.: Outcomes of distal femur nonunions treated with a combined nail/plate construct and autogenous bone grafting. *J Orthop Trauma*. 2017, 31:e301-4. [10.1097/BOT.0000000000000926](https://doi.org/10.1097/BOT.0000000000000926)
- Yoon RS, Bible J, Marcus MS, et al.: Outcomes following combined intramedullary nail and plate fixation for complex tibia fractures: a multi-centre study. *Injury*. 2015, 46:1097-101. [10.1016/j.injury.2015.03.019](https://doi.org/10.1016/j.injury.2015.03.019)