

Incidental Median Nerve Injury in the Hand by a High-Speed Drill

Georgi P. Georgiev¹

1. Orthopaedics and Traumatology, University Hospital Queen Giovanna - ISUL, Sofia, BGR

Corresponding author: Georgi P. Georgiev, georgievgp@yahoo.com

Review began 01/07/2022

Review ended 01/08/2022

Published 01/14/2022

© Copyright 2022

Georgiev. This is an open access article distributed under the terms of the Creative Commons Attribution License CC-BY 4.0., which permits unrestricted use, distribution, and reproduction in any medium, provided the original author and source are credited.

Abstract

Traumatic injuries of the peripheral nerves can be easily overlooked in the emergency department. In these cases, extensive knowledge of anatomy, a high index of suspicion and correct evaluation of neurological status could maintain the proper diagnosis.

Median nerve injury in the region of the hand is commonly due to glass material. However, extremely rare, other causes of injury, such as pieces of wood, acupuncture needle-fracture bodies, metallic foreign bodies, and migration of K-wires, have been reported. In the current report, a case of median nerve injury in a 35-year-old man treated with a high-speed drill was reported to my knowledge for the first time in the current literature. Early and correct diagnosis for nerve injury is crucial for improved functional outcomes.

Categories: Emergency Medicine, Orthopedics, Trauma

Keywords: high-speed drill, injury, hand, suture, median nerve

Introduction

Peripheral nerve injuries are still a serious problem in current medical practice. They are commonly observed after motor vehicle accidents, penetrating trauma, or falls. Direct trauma of the hand and nerve injury could have dramatic effects on patient quality of life and cause severe consequences for hand function. Therefore, initial evaluation by "front line" physicians is crucial for step-by-step approaches, including possible bone or neurovascular injury [1].

Median nerve (MN) injury in the region of the hand is commonly due to glass material [2]. However, extremely rare, other causes of injury, such as pieces of wood [3], acupuncture needle-fracture bodies [4], metallic foreign bodies [2], and migration of K-wires [5], have been reported. To date, there is a lack of reports of MN injury in the hand by a high-speed drill.

Case Presentation

Herein, we present a 35-year-old man brought to our department after trauma with a high-speed drill during installation of aluminum siding, with a complaint of a wound and lack of sensitivity of the third finger of the left hand. The used drill was 6 mm in diameter. After cleaning the wound and tetanus antitoxin injection, roentgenography of the hand was performed. The anteroposterior and oblique views did not show any bony injuries or fractures. During the physical examination, a puncture/entry wound, 7 x 5 mm in size, near the thenar eminence, localized between the two thenar creases distal to the carpal tunnel, approximately 3.5 cm distal to the distal wrist crease and approximately 2.5 cm proximal to the proximal palmar crease was observed (Figure 1a). There were no signs of reduced sensation, except in the third finger; no flexor tendons were affected. Under anesthesia block and proximal tourniquet, the patient underwent surgical exploration. The wound was extended proximally at the level of the end of the carpal tunnel and distally to the proximal palmar crease. In depth, injury to the sensory branch of the MN that passed along the center ray of the hand was detected (Figure 1b). No other damages of the MN were observed. The branch was adapted and sutured by 5/0 ethilon sutures (Figure 1c).

How to cite this article

Georgiev G P (January 14, 2022) Incidental Median Nerve Injury in the Hand by a High-Speed Drill. Cureus 14(1): e21243. DOI 10.7759/cureus.21243

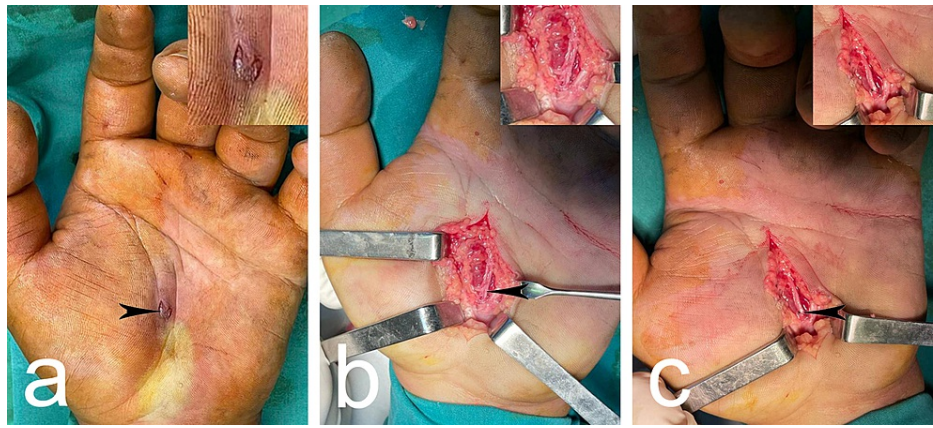

FIGURE 1: Preoperative photograph presenting the puncture/entry wound (arrowhead) (a); intraoperative photograph presenting the lesion (arrowhead) (b); intraoperative photograph after suture (arrowhead) (c).

After obtaining hemostasis with bipolar coagulation, the skin was closed with 3/0 ethilon, and a cast in slight wrist flexion was applied. A triple antibiotic intravenous treatment with ceftriaxone, amikacin and metronidazole for three days was performed, followed by oral administration of levofloxacin for five days. Medical nerve regeneration therapy with curcumin (300 mg/d), lecithin (600 mg/d), *Mangifera indica* (200 mg/d), vitamin B complex (benfotiamine - 80 mg/d, pyridoxine hydrochloride - 180 mg/d, cyanocobalamin - 500 µg/d) and acetyl-L-carnitine (1,000 mg/d) was applied for two months. The stitches were removed 14 days after surgery; the splint was removed 25 days after surgery, and physiotherapy was applied to reduce swelling and scar management. After six months, the patient showed complete resolution of impaired sensation symptoms.

Discussion

Penetrating injuries by foreign bodies in the hand are not uncommon and are usually not combined with damage to the peripheral nerve. However, there is a high level of suspicious need in wounds around the anatomical area of the nerves to eliminate the omission of the nerve lesion, especially in cases of any doubt regarding nerve injury. In all penetrating injuries, a neurological status distal to the injury should be established. In cases of the potential nerve, lesion surgery is mandatory [6,7].

After an extensive review of PubMed, only five cases of uncommon penetrated injury of the MN injury were found, but none of them were similar to the presented case. First, in 1972, El-Adwar presented a case of MN compression in a 48-year-old man due to a piece of wood falling on a heap of grass [3]. Later, Southworth and Hartwig described a case of a 77-year-old woman operated on for MN neuropathy due to a fractured acupuncture needle within the nerve [4]. Faithfull and Petchell presented a case of occult MN injury by a metallic foreign body in a 40-year-old male after an injury during work with a coldchisel and hammer [2]. Jou and Lai described a case of acute MN injury in a 29-year-old man due to migration of a K-wire after the operation due to untreated scaphoid nonunion combined with dorsal perilunate dislocation [5]. Rainer et al. presented a case of a 56-year-old woman with reduced sensitivity in the index finger after unnoticed penetrating injury of the right wrist by a piece of wood, which subsequently injured the MN [8].

The presence of different foreign bodies in the hand could be a real problem for proper diagnosis and treatment, especially in cases when a clear history of a penetrated agent is missed. Clinicians should keep in mind the possible existence of a retained foreign body in cases of persistent infection of the wound or neurological symptoms [8]. In these cases, radiography needs to be performed. Additional ultrasound, computed tomography, or magnetic resonance imaging could also help in a proper diagnosis of nerve injury or detect the correct location of the foreign body in relation to the MN [8].

Operative treatment of peripheral nerve injuries is a real challenge for surgeons [9]. For early diagnosis and treatment, it is mandatory to know the neurobiological mechanisms and anatomy. In cases of missing, delayed, or inappropriate diagnosis and treatment, a worse functional outcome will be established. The successful treatment of these injuries depends on two excessive factors: the qualification of the hand surgeon and physiotherapist [9].

Immediate nerve repair is the best treatment. The penetrating wound needs to be widely exposed; thereafter, careful nerve dissection and primary repair should be performed. Plaster immobilization for up to three weeks for digital nerve repair is recommended [9].

Conclusions

In conclusion, the reported mechanism of the injury and the affected anatomical area should attract attention to possible MN damage. The diagnosis is based on thorough anamnesis and precise neurological evaluation. The treatment includes surgical exploration with excision of the damaged tissues, detection of the nerve lesion, precise adaptation and restoration of the nerve end by end and antibiotic treatment and medical nerve regeneration therapy. Although these injuries are not life threatening, when overlooked, the consequences for the hand could be severe.

Additional Information

Disclosures

Human subjects: Consent was obtained or waived by all participants in this study. **Conflicts of interest:** In compliance with the ICMJE uniform disclosure form, all authors declare the following: **Payment/services info:** All authors have declared that no financial support was received from any organization for the submitted work. **Financial relationships:** All authors have declared that they have no financial relationships at present or within the previous three years with any organizations that might have an interest in the submitted work. **Other relationships:** All authors have declared that there are no other relationships or activities that could appear to have influenced the submitted work.

References

1. Ahmad A, Memon SF, Khan AA, Memon SA, Jalees S, Khan S, Shaukat B: Patterns of peripheral nerve and tendon injury in hand trauma patients in a tertiary care hospital of Pakistan. *Cureus*. 2021, 13:e12889. [10.7759/cureus.12889](https://doi.org/10.7759/cureus.12889)
2. Faithfull DK, Petchell JF: Occult injury of the median nerve. *J Hand Surg Br*. 1995, 20:210-1. [10.1016/s0266-7681\(05\)80052-x](https://doi.org/10.1016/s0266-7681(05)80052-x)
3. el-Adwar LI: A rare case of wrist injury: a case report . *Injury*. 1972, 3:183-4. [10.1016/0020-1383\(72\)90076-9](https://doi.org/10.1016/0020-1383(72)90076-9)
4. Southworth SR, Hartwig RH: Foreign body in the median nerve: a complication of acupuncture . *J Hand Surg Br*. 1990, 15:111-2. [10.1016/0266-7681_90_90063-A](https://doi.org/10.1016/0266-7681_90_90063-A)
5. Jou IM, Lai KA: Acute median nerve injury due to migration of a Kirschner wire . *J Hand Surg Br*. 1998, 23:112-3. [10.1016/s0266-7681\(98\)80238-6](https://doi.org/10.1016/s0266-7681(98)80238-6)
6. Guidi M, Lucchina S, Kim BS, et al.: Metallic foreign body in the ulnar nerve in the Guyon's canal and review of the literature. *Case Reports Plast Surg Hand Surg*. 2021, 8:98-101. [10.1080/23320885.2021.1939702](https://doi.org/10.1080/23320885.2021.1939702)
7. Sunderamoorthy D, Chaudhury M: An uncommon peripheral nerve injury after penetrating injury of the forearm: the importance of clinical examination. *Emerg Med J*. 2003, 20:565-6. [10.1136/emj.20.6.565](https://doi.org/10.1136/emj.20.6.565)
8. Rainer C, Schoeller T, Wechselberger G, Bauer T, Hussl H: Median nerve injury caused by missed foreign body. Case report. *Scand J Plast Reconstr Surg Hand Surg*. 2000, 34:401-3. [10.1080/028443100750059228](https://doi.org/10.1080/028443100750059228)
9. Dahlin LB, Wiberg M: Nerve injuries of the upper extremity and hand . *EFORT Open Rev*. 2017, 2:158-70. [10.1302/2058-5241.2.160071](https://doi.org/10.1302/2058-5241.2.160071)