

Review began 01/06/2022

Review ended 01/11/2022

Published 01/12/2022

© Copyright 2022

Singhania et al. This is an open access article distributed under the terms of the Creative Commons Attribution License CC-BY 4.0., which permits unrestricted use, distribution, and reproduction in any medium, provided the original author and source are credited.

# Leydig Cell Tumor-Induced Gonadotropin-Independent Precocious Puberty Progressing to Gonadotropin-Dependent Precocious Puberty Post Orchiectomy: Out of the Frying Pan Into the Fire

Pankaj Singhania<sup>1</sup>, Rana Bhattacharjee<sup>1</sup>, Partha Pratim Chakraborty<sup>2</sup>, Subhankar Chowdhury<sup>1</sup>

1. Endocrinology and Metabolism, Institute of Post Graduate Medical Education and Research, Kolkata, IND 2. Department of Endocrinology, Medical College Kolkata, Kolkata, IND

Corresponding author: Pankaj Singhania, psinghania701@gmail.com

## Abstract

Many pathologies can cause gonadotropin-independent precocious puberty (GIPP) in prepubertal boys. Leydig cell tumor is one rare cause of this presentation. Here we present a six-year-old boy with features of isosexual precocious puberty, high testosterone levels, low gonadotropin levels, and bone age advancement. Testicular USG revealed a left-sided testicular tumor. The left testis was removed surgically, and the Leydig cell tumor was confirmed on histopathology. Post orchiectomy, the boy had elevated testosterone levels with raised luteinizing hormone (LH) levels. A diagnosis of gonadotropin-dependent precocious puberty (GDPP) was made. He has been initiated on monthly gonadotropin-releasing hormone (GnRH) agonist therapy.

**Categories:** Endocrinology/Diabetes/Metabolism, Pediatrics, Oncology**Keywords:** gnrh, testosterone, ultrasonography, testis, leydig cell tumor, puberty, precocious

## Introduction

Testicular tumors account for 2-4% of cancers in children [1]. A bimodal age distribution for the incidence of testicular tumors has been observed; one peak occurs in the first two years of life, and the second occurs in young adulthood. Cryptorchidism and gonadal dysgenesis are the two most important risk factors associated with testicular tumors in children [2-3]. Prepubertal teratomas (50%) and yolk sac tumors account for most pediatric testicular tumors. Epidermoid cysts (15%) and stromal tumors (Leydig and Sertoli cell tumors) comprise the rest (10%) [4-5]. Leydig cell tumors, which account for 3-6% of testicular tumors in prepubertal boys, are the most common hormone-secreting testicular tumors [6]. As a result, the most common presentation of these tumors in boys between 5 and 10 years of age is peripheral precocious puberty [7]. These boys present with gonadotropin-independent precocious puberty (GIPP) with high androgen levels and low levels of gonadotropins. After successful surgical removal of the tumor, some may progress to gonadotropin-dependent precocious puberty (GDPP) with the reappearance of signs of puberty because of reactivation of a primed hypothalamic-pituitary-gonadal axis.

## Case Presentation

A six-year-old boy, younger of two siblings, born out of a non-consanguineous marriage, presented to our outpatient department with chief complaints of appearance of secondary sexual characteristics, phallic enlargement, and height acceleration over the last 4-6 months. In addition, the boy started developing pubic hair growth, facial hair growth, and enlargement of the penis, which progressed rapidly over the duration of the illness. There was no history of seizures, headache, episodes of unconsciousness, or any other features suggestive of raised increased intracranial pressure (ICP). There was no history of radiation exposure or childhood malignancy. There was no history of hyperpigmentation or other features suggestive of adrenal insufficiency. There was no exposure to testosterone in the past. He was born full-term by normal vaginal delivery, and his perinatal history was unremarkable. There was no history of precocity in the family and the elder sister (10 years old) had no medical issues.

On examination, the boy was healthy-looking with a height of 129 cm (+2.5 SDS, Indian Academy of Pediatrics [IAP] 2015 growth charts) and a weight of 22 Kg. His pubic hair (Figure 1A) was Tanner stage 3. The right testicular volume was 2 ml (Figure 1B), and the left testis was 6 ml (Figure 1C) by Prader orchidometer, and they were firm in consistency. The stretched penile length was 12 cm which was greater than the 95th percentile for age (median at this age is 6.0 cm, 5th-95th percentile: 4.2-7.2 cm). There was no genital hyperpigmentation.

### How to cite this article

Singhania P, Bhattacharjee R, Pratim Chakraborty P, et al. (January 12, 2022) Leydig Cell Tumor-Induced Gonadotropin-Independent Precocious Puberty Progressing to Gonadotropin-Dependent Precocious Puberty Post Orchiectomy: Out of the Frying Pan Into the Fire. Cureus 14(1): e21165. DOI 10.7759/cureus.21165

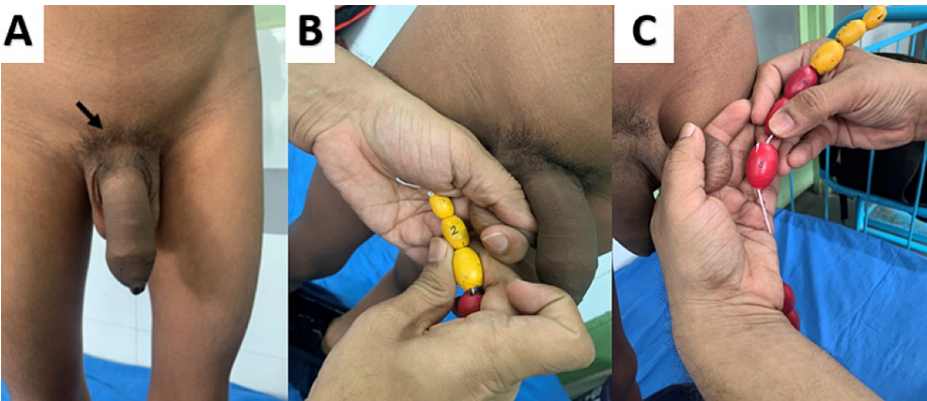

**FIGURE 1: Clinical picture showing penile enlargement and Tanner stage 3 pubic hair (A). Note the asymmetric testicular volume; right (2 ml) (B) being smaller than the left (6 ml) (C).**

The following initial investigations were obtained (Table 1).

Parameter	Value at diagnosis	4 weeks post-surgery	Reference range
Serum LH	0.1 U/L	3.7 U/L	0.3-0.6
Serum FSH	0.2 U/L	3.5 U/L	<1-3
Serum fasting testosterone	293 ng/dl	28.4 ng/dl	<20
Serum TSH	2.05 mIU/ml		0.340-6.00
Serum-free T4	1.43 ng/dl		0.8-1.9

**TABLE 1: Baseline and follow-up hormonal parameters.**

LH: Luteinizing hormone; FSH: Follicle-stimulating hormone; TSH: Thyroid-stimulating hormone; T4: Thyroxine.

Considering the asymmetrical testicular size, a USG of testes was undertaken, which showed that the left testis was enlarged (2.4\*1.2 cm) compared to the right (1.9\*0.9 cm) (Figure 2). The left testis showed a 1\*1 cm heterogeneously hyperechoic, centrally located, space-occupying lesion, with increased vascularity on Doppler study (Figure 3). Both the epididymis were normal. X-ray of the left hand showed a bone age of 12 years (Figure 4).

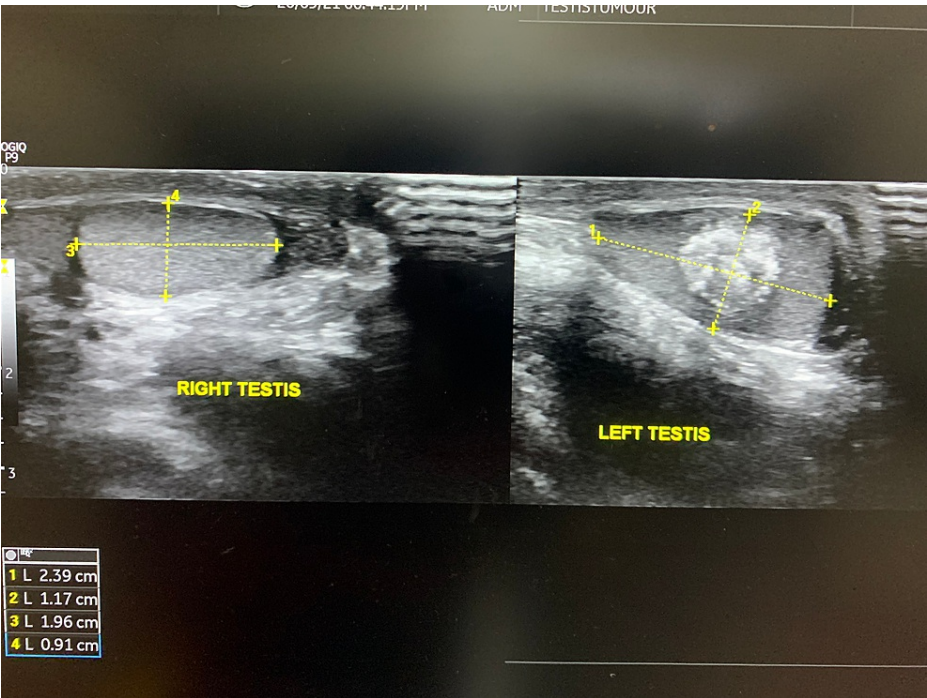

FIGURE 2: Enlarged left testes with centrally located, hyperechoic lesion with lobulated margin and normal right testes on USG.

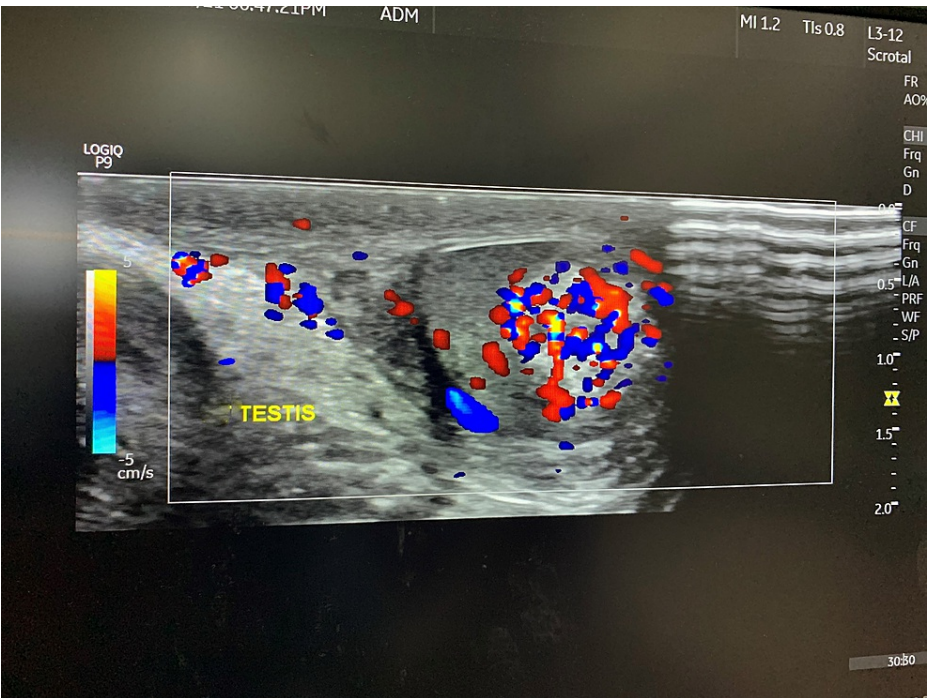

FIGURE 3: Hypervascular left testes mass on Doppler study.



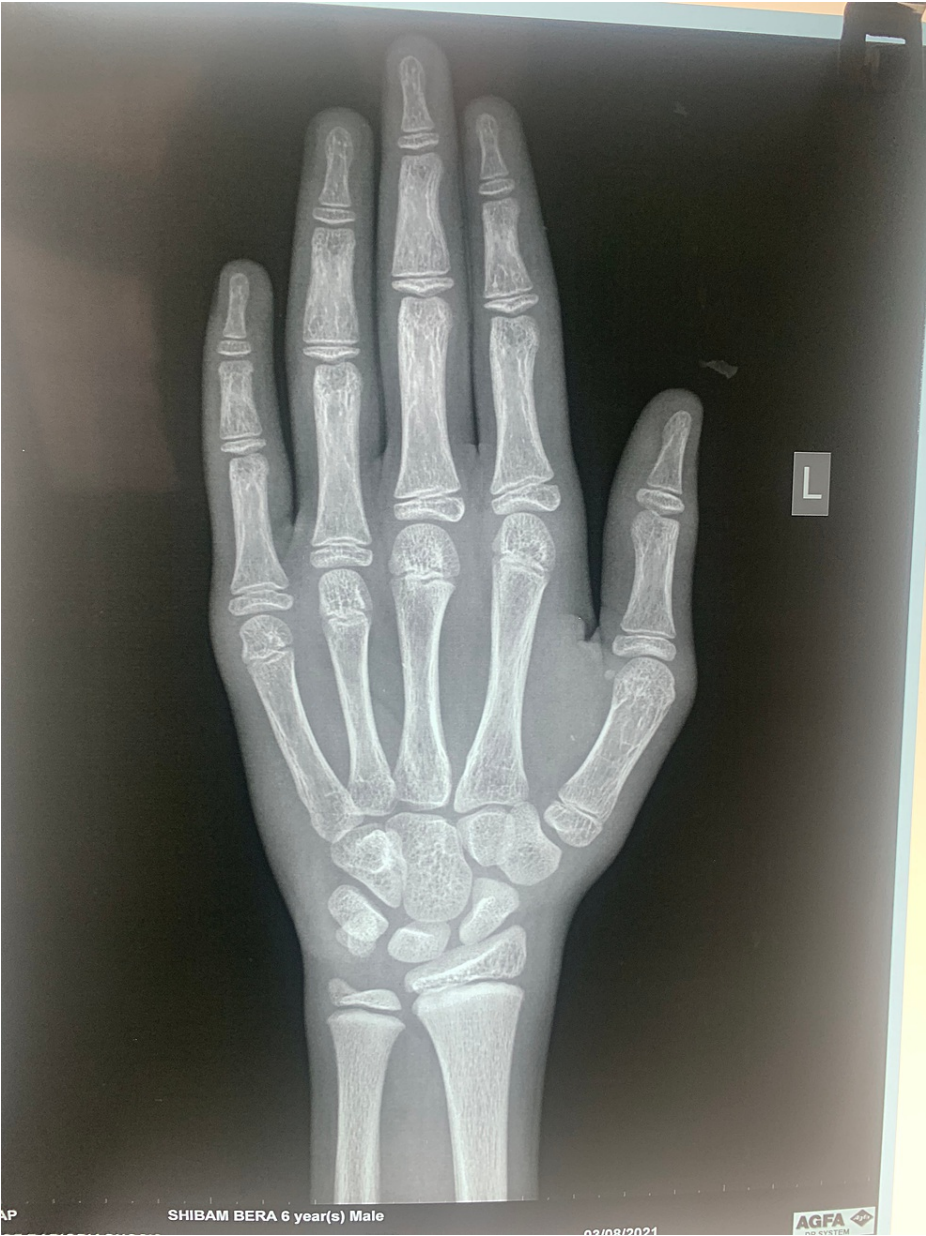

**FIGURE 4: X-ray of left hand showing bone age of 12 years by Greulich and Pyle chart.**

With a diagnosis of peripheral precocious puberty due to a hormone-secreting testicular tumor, the following investigations were further obtained (Table 2).

Parameter	Value	Reference range
Serum B-HCG	<0.6 mIU/ml	<2
Serum AFP	1.52 ng/ml	<12
Serum LDH	268 U/L	120-300

**TABLE 2: Tumor markers.**

B-HCG: Beta subunit of human chorionic gonadotropin; AFP: Alpha feto protein; LDH: Lactate dehydrogenase.

Though a diagnosis of congenital adrenal hyperplasia (CAH)-induced testicular adrenal rest tumor (TART) was less likely, to exclude CAH, baseline investigations were obtained, and a cosyntropin stimulation test was planned (Table 3).

Parameter	Baseline	60 minutes after cosyntropin	Reference
Plasma ACTH	29.4 pg/ml		<46
Serum Cortisol	4.43 mcg/dl	22.6 mcg/dl	5-25
Serum DHEAS	20.9 mcg/dl		0-44
Serum 17OHP	1.49 ng/ml	2.55 g/ml	0.03-0.9

TABLE 3: Basal and cosyntropin stimulated values.

ACTH: Adrenocorticotrophic hormone; DHEAS: Dehydroepiandrosterone sulfate; 17OHP: 17-hydroxyprogesterone.

MRI of the hypothalamic-pituitary area done prior to visiting us was normal. Based on the above findings, a final diagnosis of the testicular tumor, probably Leydig cell tumor causing GIPP, was made. The urology team performed a high inguinal orchiectomy under general anesthesia. Histopathology confirmed a diagnosis of testicular Leydig cell tumor (Figure 5A-5C).

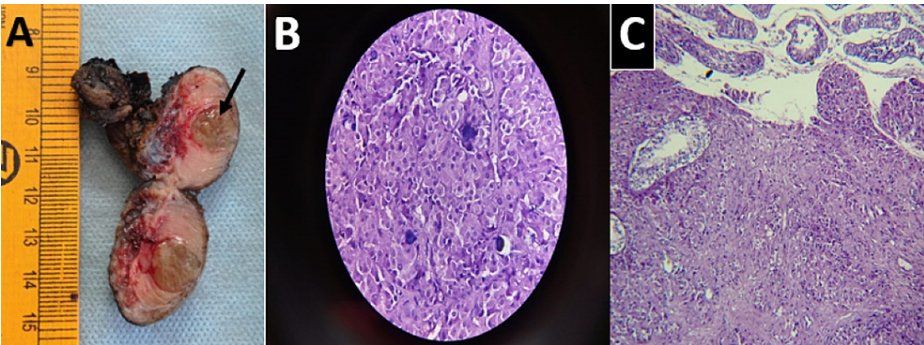

FIGURE 5: Gross cut section of the left testis (4 X 3.5 X 3 cm) containing well-circumscribed yellow-colored nodule (arrow) measuring 2 cm (A). The nodule is composed of polygonal cells with abundant granular cytoplasm, round nuclei resembling Leydig cells. Large areas of calcification, including psammomatous calcification (dark blue areas in B), are also seen. These features are suggestive of Leydig cell tumor (B: X400; C: X100).

He continued to recover well post-surgery. At four weeks follow-up, the boy had the appearance of new pubic hair on examination. His right testes increased to 4 ml (preoperatively 2 ml). He had persistently elevated testosterone level, and the luteinizing hormone (LH) level was found to be raised (Table 4). Our worst fear had come true; the boy now cured of GIPP had landed in GDPP. He was initiated on injection leuprolide 3.75 mg monthly and is being followed up for pubertal progression, growth, and development. Four months after surgery and having received three monthly leuprolide injections, his current height is 131 cm.

Discussion

Isosexual precocious puberty in boys is diagnosed by penile enlargement, the appearance of pubic hair, deepening of voice, and height acceleration before nine years of age. Precocious puberty can be of two types; central and peripheral (GIPP). Central precocious puberty is caused by premature activation of the hypothalamic-pituitary-gonadal axis. On the other hand, GIPP is caused by various causes like congenital adrenal hyperplasia, familial male-limited testotoxicosis, exposure to exogenous androgens, HCG-secreting tumor, and adrenal and testicular tumors [8-9].

Our patient presented with GIPP due to a testicular Leydig cell tumor. Leydig cell tumors in childhood are most commonly recognized when they present with precocious puberty with testicular enlargement or a testicular mass, high testosterone levels, and low gonadotropin levels. USG is the investigation of choice in such cases. It generally presents as an isolated solid, hypoechoic mass located in the periphery of the testis [10-11]. Color Doppler shows a hyper-vascular lesion [10]. Tumor markers can help exclude other causes.

Several cases of Leydig cell tumors in boys have been reported in the past [12]. Most of them had a similar presentation of penile enlargement and pubic hair growth. Scrotal USG was the primary diagnostic modality in cases where a mass was not palpable [13]. Treatment options include radical orchiectomy or a more conservative testis sparing surgery. USG and tumor markers can help us decide the modality of surgery [14]. However, long-term follow-up, including conversion to GDPP, has not been reported in most cases. It is expected that the patient will be cured of pubertal advancement post-surgery as the source of excess age-inappropriate androgen has been removed. One month after surgery, the testosterone level of our patient was above the normal prepubertal range, and the basal LH level reached the pubertal level. This is likely due to the priming effect of high circulating testosterone on the hypothalamic-pituitary-gonadal axis, which subsequently got prematurely activated because of a sudden drop of the testosterone level following the surgery [15]. There are few reported cases of central precocious puberty after the treatment of testicular Leydig cell tumors, mostly 3-6 months after orchiectomy [16-17]. In our case, the rise in gonadotropins could be detected as early as four weeks after surgery due to vigilant early follow-up.

A monthly injection of leuprolide 3.75 mg was started in our patient. The follow-up plan was to monitor the pubertal feature and the periodic serum testosterone and LH estimation.

## Conclusions

Leydig cell tumor is a rare cause of GIPP in prepubertal boys. It should be suspected in boys presenting with GIPP with or without a palpable testicular mass. Surgical excision is the treatment of choice. Post-surgery surveillance should include looking for progression to GDPP. This might occur because sex steroid directly affects the hypothalamus and can accelerate the onset of centrally mediated puberty. This becomes apparent once the testosterone levels are lowered post-surgery. This report described a case of GIPP due to a Leydig cell tumor, which converted to GDPP following removal of the tumor.

## Additional Information

### Disclosures

**Human subjects:** Consent was obtained or waived by all participants in this study. **Conflicts of interest:** In compliance with the ICMJE uniform disclosure form, all authors declare the following: **Payment/services info:** All authors have declared that no financial support was received from any organization for the submitted work. **Financial relationships:** All authors have declared that they have no financial relationships at present or within the previous three years with any organizations that might have an interest in the submitted work. **Other relationships:** All authors have declared that there are no other relationships or activities that could appear to have influenced the submitted work.

### Acknowledgements

First, we would like to acknowledge the boy and his parents for giving permission. We would also like to thank all our faculty and residents from the Department of Endocrinology, IPGMER Kolkata, and all nursing staff and ward staff who took care of the patient during his stay with us. Special thanks to Dr. Sunirmal Choudhury, Associate Professor, Department of Urology, IPGMER, Kolkata and team, for the high inguinal orchiectomy, Prof. Uttara Chatterjee, Department of Pathology, IPGMER, Kolkata and her team, for the histopathology support, and Dr. Biswajit Barkodaj, Resident, Department of Radiodiagnosis, IPGMER, Kolkata, for the ultrasonography support.

## References

1. Steliarova-Foucher E, Colombet M, Ries LAG: International incidence of childhood cancer, 2001-10: a population-based registry study. *Lancet Oncol*. 2017, 18:719-731. [10.1016/S1470-2045\(17\)30186-9](https://doi.org/10.1016/S1470-2045(17)30186-9)
2. Kusler KA, Poynter JN: International testicular cancer incidence rates in children, adolescents and young adults. *Cancer Epidemiol*. 2018, 56:106-111. [10.1016/j.canep.2018.08.002](https://doi.org/10.1016/j.canep.2018.08.002)
3. Mittal D, Agarwala S, Yadav DK, Pramanik DD, Sharma MC, Bagga D: Testicular tumors in undescended testes in children below 5 y of age. *Indian J Pediatr*. 2015, 82:549-552. [10.1007/s12098-014-1667-1](https://doi.org/10.1007/s12098-014-1667-1)
4. Romo Muñoz MI, Núñez Cerezo V, Dore Reyes M, Vilanova Sánchez A, González-Peramato P, López Pereira P, Martínez Urrutia MJ: Testicular tumours in children: Indications for testis-sparing surgery. *An Pediatr (Barc)*. 2018, 88:253-258. [10.1016/j.anpedi.2017.05.009](https://doi.org/10.1016/j.anpedi.2017.05.009)
5. Epifanio M, Baldissera M, Esteban FG, Baldisserotto M: Mature testicular teratoma in children: multifaceted tumors on ultrasound. *Urology*. 2014, 83:195-198. [10.1016/j.urology.2013.07.046](https://doi.org/10.1016/j.urology.2013.07.046)
6. Ghazi AA, Rahimi F, Ahadi MM, Sadeghi-Nejad A: Development of true precocious puberty following treatment of a Leydig cell tumor of the testis. *J Pediatr Endocrinol Metab*. 2001, 14:1679-1681. [10.1515/jpem.2001.14.9.1679](https://doi.org/10.1515/jpem.2001.14.9.1679)
7. Mameli C, Selvaggio G, Cerini C, Bulfamante G, Madia C, Ricciettoni G, Zuccotti GV: Atypical Leydig cell

- tumor in children: report of 2 cases. *Pediatrics*. 2016, 138:e20160151. [10.1542/peds.2016-0151](https://doi.org/10.1542/peds.2016-0151)
8. Eugster EA: Peripheral precocious puberty: causes and current management. *Horm Res*. 2009, 71:64-67. [10.1159/000178041](https://doi.org/10.1159/000178041)
  9. Atay Z, Yesilkaya E, Erdevi SS, et al.: The etiology and clinical features of non-CAH gonadotropin-independent precocious puberty: a multicenter study. *J Clin Endocrinol Metab*. 2016, 101:1980-1988. [10.1210/jc.2015-3500](https://doi.org/10.1210/jc.2015-3500)
  10. Maxwell F, Izard V, Ferlicot S, et al.: Colour Doppler and ultrasound characteristics of testicular Leydig cell tumours. *Br J Radiol*. 2016, 89:20160089. [10.1259/bjr.20160089](https://doi.org/10.1259/bjr.20160089)
  11. Lock G, Schröder C, Schmidt C, Anheuser P, Loening T, Dieckmann KP: Contrast-enhanced ultrasound and real-time elastography for the diagnosis of benign Leydig cell tumors of the testis - a single center report on 13 cases. *Ultraschall Med*. 2014, 35:534-539. [10.1055/s-0034-1385038](https://doi.org/10.1055/s-0034-1385038)
  12. Alagha E, Kafi SE, Shazly MA, Al-Agha A: Precocious puberty associated with testicular hormone-secreting Leydig cell tumor. *Cureus*. 2019, 11:e6441. [10.7759/cureus.6441](https://doi.org/10.7759/cureus.6441)
  13. Méndez-Gallart R, Bautista A, Estevez E, Barreiro J, Evgenieva E: Leydig cell testicular tumour presenting as isosexual precocious pseudopuberty in a 5 year-old boy with no palpable testicular mass. *Clin Pediatr Endocrinol*. 2010, 19:19-23. [10.1297/cpe.19.19](https://doi.org/10.1297/cpe.19.19)
  14. Sangüesa C, Veiga D, Llavador M, Serrano A: Testicular tumours in children: an approach to diagnosis and management with pathologic correlation. *Insights Imaging*. 2020, 11:74. [10.1186/s13244-020-00867-6](https://doi.org/10.1186/s13244-020-00867-6)
  15. Saenger P: Definition, etiology and evaluation of precocious puberty. Basow DS (ed): UpToDate, Waltham, MA; 2013.
  16. Drut R, Wludarski S, Segatelli V, de Oliveira E, Barbosa A, Matheus A, Bacchi C: Leydig cell tumor of the testis with histological and immunohistochemical features of malignancy in a 1-year-old boy with isosexual pseudoprecocity. *Int J Surg Pathol*. 2006, 14:344-348. [10.1177/1066896906292452](https://doi.org/10.1177/1066896906292452)
  17. Crisculo T, Sinisi AA, Perrone L, Graziani M, Bellastella A, Faggiano M: Isosexual precocious pseudopuberty secondary to a testosterone-secreting Leydig cell testicular tumour: true isosexual development early after surgery. *Andrologia*. 1986, 18:175-183. [10.1111/j.1439-0272.1986.tb01757.x](https://doi.org/10.1111/j.1439-0272.1986.tb01757.x)