

Acute *Salmonella typhimurium* Aneurysmal Aortitis With Bacteremia, Pneumonia, and Thoracic Aortic Dissection in an Elderly Male

Review began 01/08/2022

Review ended 01/18/2022

Published 01/19/2022

© Copyright 2022

Patil et al. This is an open access article distributed under the terms of the Creative Commons Attribution License CC-BY 4.0., which permits unrestricted use, distribution, and reproduction in any medium, provided the original author and source are credited.

Sachin Patil¹, Maggie Wieser², Cliff Chen³, Taylor B. Nelson⁴, Zach Holliday⁵, William Roland⁴

1. Infectious Diseases and Critical Care, University of Missouri, Columbia, USA 2. Internal Medicine, University of Missouri, Columbia, USA 3. Internal Medicine, University of Missouri Health Care, Columbia, USA 4. Infectious Diseases, University of Missouri, Columbia, USA 5. Department of Medicine, Division of Pulmonary and Critical Care, University of Missouri School of Medicine, Columbia, USA

Corresponding author: Sachin Patil, drssmp1@gmail.com

Abstract

Nontyphoidal *Salmonellae* (NTS) often cause self-limiting gastroenteritis in adults, known as salmonellosis. Salmonellosis has remained controlled in the United States due to intensive measures. Infrequently, these patients develop bacteremia and local or disseminated infections after salmonellosis. NTS endovascular infections are frequent in patients with immunosuppression, indwelling prosthetic vascular grafts, atherosclerotic vascular disease, or aortic aneurysms. NTS endovascular infections are uncommon in immunocompetent adults. Similarly, other focal extraintestinal infections such as pneumonia are also rare. A PubMed review of the medical literature reveals few cases in healthy adults with bacteremia, pneumonia, and acute infectious thoracic aortitis with dissection due to *Salmonella typhimurium*. We present an elderly White male with salmonellosis followed by *S. typhimurium* bacteremia with pneumonia and an acute thoracic aortic dissection three weeks later. He was treated successfully with endovascular repair and antibiotics.

Categories: Cardiac/Thoracic/Vascular Surgery, Internal Medicine, Infectious Disease**Keywords:** salmonellosis, pneumonia, bacteremia, infectious aortitis, salmonella typhimurium

Introduction

Acute infectious aortitis is an infrequent clinical entity with devastating consequences if left untreated. A mycotic aneurysm is defined as vascular aneurysmal changes due to infection. Mycotic aortic aneurysms (MAA) can involve any segment, and management is arduous with thoracic segment involvement. The incidence of MAA in the western world is 0.6-2%, whereas, in Taiwan, it is 13% [1]. Infectious causes account for a tiny fraction of aortitis, and they include *Staphylococcal* species, *Streptococcus pneumoniae*, *Salmonella* species, *Mycobacterium tuberculosis*, and *Treponema pallidum*. *Staphylococcal* species are the most common cause in developed countries. A frequent global cause a few decades back, *Salmonella* is now seen only in developing countries. Nontyphoidal *Salmonellae* (NTS) are responsible for foodborne infections and usually cause self-limited gastroenteritis (GE) called salmonellosis (a reportable condition) with a prevalence of 1.2 million cases in the United States [2]. In a fraction of patients with risk factors, salmonellosis causes bacteremia and extraintestinal infections. Bacteremia is often associated with vascular infections. Here, we describe an elderly White male presenting with an acute descending thoracic MAA with dissection after a recent history of salmonellosis followed by NTS bacteremia with pneumonia. Based on the PubMed medical literature review, *Salmonella typhimurium* MAA is uncommon in the western world, and pneumonia is a rare presentation seen in less than 10 patients [1,3,4].

Case Presentation

An 89-year-old male presented to an outside hospital with fever, chills, generalized fatigue, and mild diarrhea for a week, and yellowish productive cough and worsening dyspnea for four days. His past medical history was positive for chronic obstructive pulmonary disease (COPD), for which he was on home oxygen at two liters, hypertension, hyperlipidemia, and stage III chronic kidney disease. His home medications included an albuterol inhaler, benazepril, fish oil, aspirin, and tamsulosin. Personal history was positive for 80 packs a year of smoking and drinking six packs of beer daily for the last 15 years. At admission, he was afebrile with tachycardia (120 beats/minute), tachypnea (30 breaths/minute), normotensive, and hypoxic (oxygen saturation of 84% on room air and 98% on 3 liters nasal cannula). Clinical exam revealed an elderly male with minimal distress and bilateral lower lobe bronchial breath sounds. A portable chest X-ray revealed bibasilar infiltrates with left pleural effusion (Figure 1).

How to cite this article

Patil S, Wieser M, Chen C, et al. (January 19, 2022) Acute *Salmonella typhimurium* Aneurysmal Aortitis With Bacteremia, Pneumonia, and Thoracic Aortic Dissection in an Elderly Male. Cureus 14(1): e21431. DOI 10.7759/cureus.21431

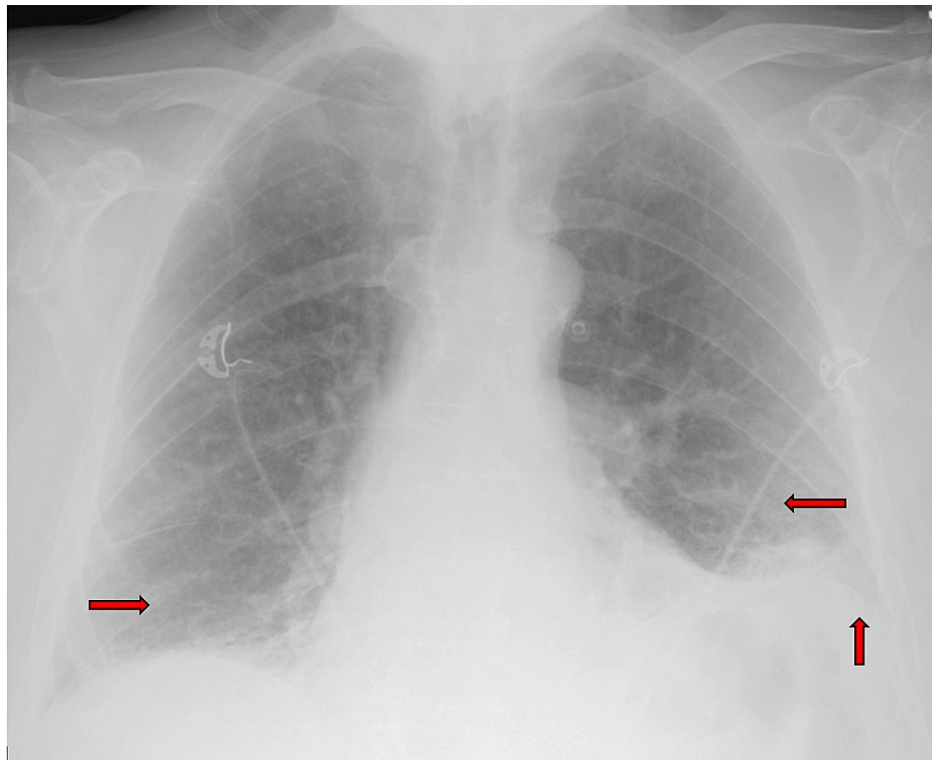

FIGURE 1: A portable chest X-ray revealed bibasilar infiltrates (horizontal red arrows) and left trace pleural effusion (vertical red arrow).

Labs were significant for leukocytosis, lactic acidosis, elevated cardiac enzymes, negative sputum culture, and positive blood culture for *Salmonella*. The transthoracic echocardiogram was unremarkable. Computed tomography (CT) scan of the chest, abdomen, and pelvis with contrast revealed bibasilar parenchymal consolidation and mild proximal small bowel dilation with no acute pulmonary embolism or aortic dissection (Figure 2).

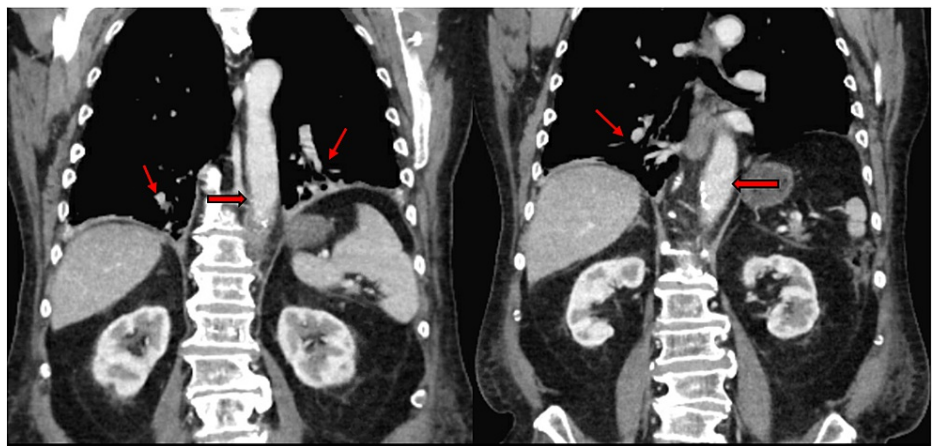

FIGURE 2: CT of the chest, abdomen, and pelvis with contrast revealed bibasilar parenchymal consolidation (oblique red arrows) and mild dilation of the proximal small bowel with no evidence of acute pulmonary embolism or aortic dissection (horizontal red arrows).

He was diagnosed with acute sepsis due to *Salmonella* bacteremia and multilobar bacterial pneumonia, myocardial demand ischemia, and acute COPD exacerbation. He was empirically treated with intravenous (IV) antibiotics ceftriaxone (1 gm/day) and azithromycin (500 mg/day). He also received intravenous

solumedrol and Duoneb for acute COPD exacerbation. The blood culture returned positive for *S. typhimurium*, which was sensitive to ampicillin, trimethoprim/sulfamethoxazole, and levofloxacin. He was discharged home on day three with a week of oral ciprofloxacin 500 mg twice a day and five days of oral prednisone (40 mg daily). He completed the prescribed course of medications.

Post antibiotic completion, he felt weak, tired, and dyspneic with cough, had chills and intermittent fever with a maximum temperature of 38.8°C during the following week, and returned to the emergency department approximately three weeks after the initial symptoms. Clinical examination was normal with stable vital signs other than hypertension of 190/80 mmHg, necessitating a nicardipine drip treatment.

Laboratory investigations were significant for an elevated creatinine and a negative test for coronavirus disease 2019 (COVID-19) (Table 1). Blood cultures obtained before antimicrobial administration revealed no growth. Chest X-ray portable revealed bibasilar infiltrates with an improvement compared to previous imaging (Figure 3).

Outside hospital laboratory results	
(1) Complete blood cell count (CBCD)	Within normal limits
(2) Complete metabolic panel (CMP)	Elevated creatinine at 1.9 mg/dL
(3) Urine analysis	Within normal limits
(4) Troponin T	Within normal limits
(5) COVID-19 nasopharyngeal PCR	Negative

TABLE 1: Outside hospital laboratory results.

COVID-19 = coronavirus disease 2019; PCR = polymerase chain reaction.

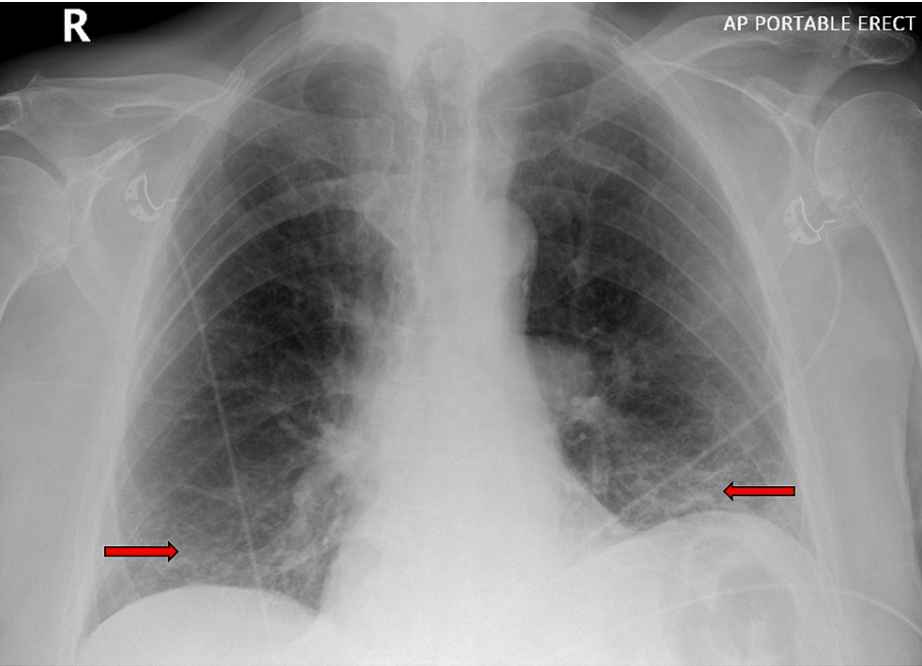

FIGURE 3: A portable chest X-ray revealed bibasilar infiltrates (horizontal red arrows) with improvement and no worsening.

CT chest with contrast compared to the one done at the earlier admission revealed improving multilobar pneumonia (Figure 4) and a new thoracic aortic aneurysm with an acute dissection involving mid to distal descending section (Figure 5). He was started on IV fluids, levofloxacin (based on prior antimicrobial susceptibilities), antihypertensives, and transferred to our institution for acute vascular surgical intervention.

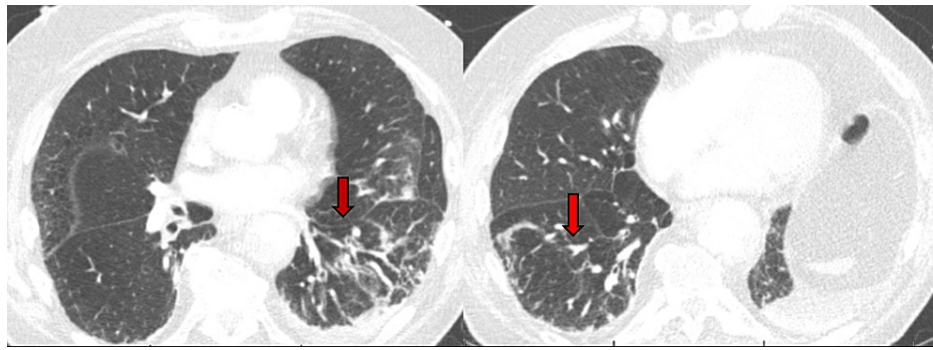

FIGURE 4: CT of the chest with contrast revealed improving multilobar pneumonia (red inverted vertical arrows).

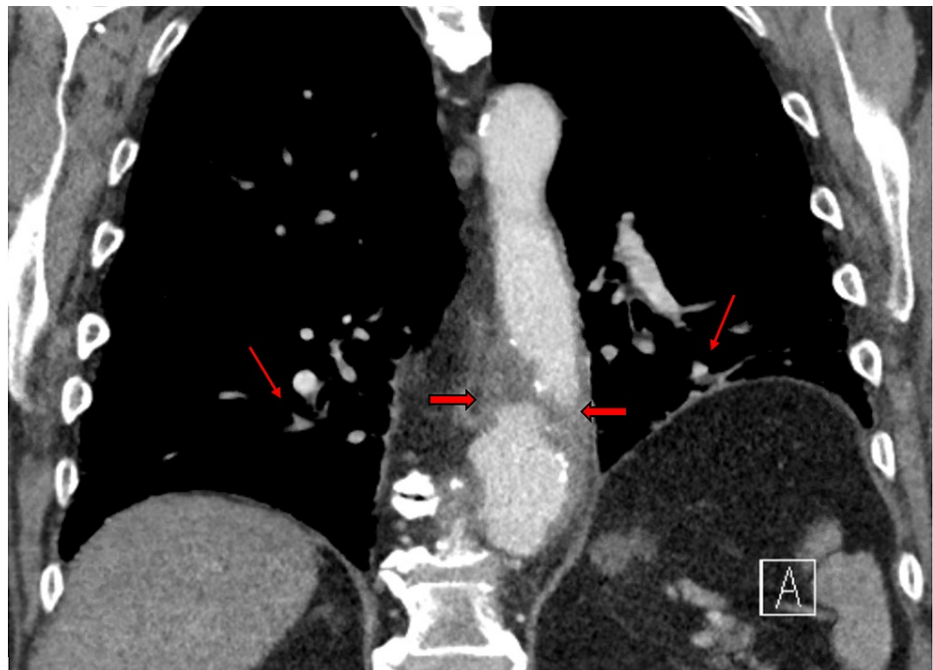

FIGURE 5: CT of the chest with contrast revealed improving multilobar pneumonia (oblique red arrows) and a new aneurysmal dilatation of the thoracic aorta with an acute dissection (horizontal red arrows).

The aorta size measured 3.9 x 4.4 cm in the transverse dimension compared to 2.9 x 3 cm previously. The aorta margins were partially ill-defined and clearly at risk for rupture.

On arrival at our institution, his vital signs were stable and clinical examination was normal. He was continued on oxygen supplementation, and IV nicardipine was changed to IV esmolol for blood pressure control.

Laboratory results were significant for elevated inflammatory markers and procalcitonin (Table 2). Repeat blood cultures were negative, and the patient continued on levofloxacin. Human immunodeficiency virus and syphilis serology were negative. Transthoracic echocardiogram was normal.

Laboratory results at our institution

(1) Complete blood cell count (CBCD)	Within normal limits
(2) Complete metabolic panel (CMP)	Within normal limits
(3) International normalized ratio (INR)	1.2
(4) Troponin I	Within normal limits
(5) Procalcitonin	Elevated at 0.46 ng/mL (0.05-0.25)
(6) Erythrocyte sedimentation rate (ESR)	Elevated at 56 mm/hour
(7) C-reactive protein (CRP)	Elevated at 29.22 mg/dL

TABLE 2: Laboratory results at our institution.

CT angiogram of the chest, abdomen, and pelvis revealed a distal descending aortic aneurysm of 7.6 cm with a proximal fusiform aspect and a moderate plaque or thrombus along the posterior aspect of the aorta and displaced intimal flap. The aneurysm measured 3.4 x 3.6 cm. Inferiorly, there was a saccular aneurysmal dilatation seen posteriorly without a well-defined posterior wall measuring 3.7 x 4.3 cm (Figure 6). Findings were indicative of a penetrating ulcer and pseudoaneurysm with an intramural hematoma. Vascular surgery recommended acute endovascular repair as clinical history was indicative of an acute descending thoracic MAA with dissection due to *S. typhimurium* (recent *S. typhimurium* bacteremia). The infectious disease (ID) team agreed with antimicrobial therapy and surgical intervention. The patient underwent ultrasound-guided thoracic endovascular aortic repair (TEVAR). The endovascular graft was placed during an active infection, and the ID team recommended six weeks of levofloxacin after TEVAR followed by chronic suppressive antimicrobial therapy. The patient followed up at the ID clinic in six weeks and was transitioned to oral quinolones for chronic suppression.

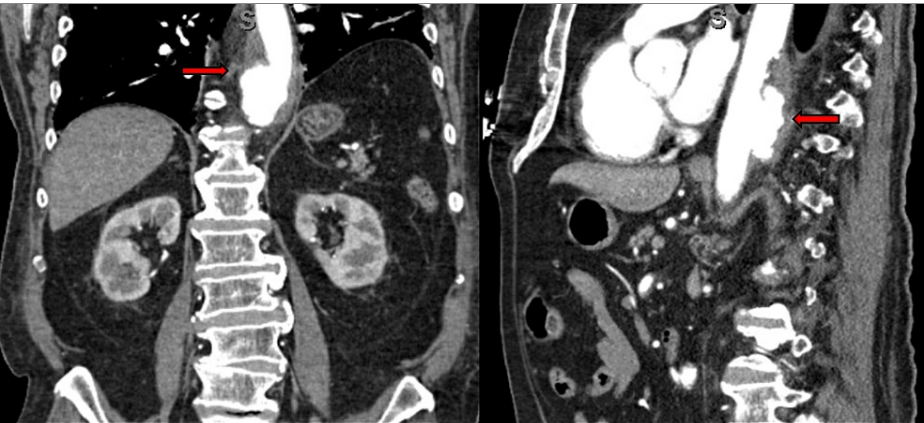

FIGURE 6: CT angiogram of the chest, abdomen, and pelvis revealed a distal descending aorta dilated aneurysm of 7.6 cm with a proximal fusiform aspect and the presence of a moderate plaque or thrombus along the posterior aspect of the aorta and displaced intimal flap (horizontal red arrows). Moderate atherosclerotic plaque with calcified and noncalcified plaque was present within the aortic arch and descending aorta.

Discussion

NTS reservoir is multiple animals, and human infection occurs due to contaminated dairy products, undercooked ground meat, eggs, and fresh produce contaminated with animal waste [2]. Bacteremia is seen in 8% of patients with NTS GE [2]. Around 5% to 10% of these patients develop localized infections, whereas 9% to 25% develop endovascular infections, especially in patients older than 50 years [2]. Preceding diarrhea is observed in 25% of patients with aortitis [5]. NTS infections induced mortality is more frequent in the high-risk population, including the newborns, elderly, long-term care residents, and immunocompromised

patients. At-risk patients include patients with diabetes mellitus, chronic liver or renal disease, sickle cell disease, malignancy, stem cell transplant, human immunodeficiency virus infection, corticosteroid, or biologic therapy [2,4]. Endovascular infection commonly involves the aorta, especially the abdominal aorta [2,4]. NTS endovascular infections are seen in patients with persistent or high-grade bacteremia. Risk factors to acquire it include atherosclerosis, aortic aneurysms, pre-existing valvular heart disease, and prosthetic vascular grafts [4]. In comparison to gram-positive organisms, *Salmonellae* are more destructive due to their invasive nature, causing aortic rupture [6]. Once infected, the bacterial growth causes diffuse suppurative or focal arteritis, disruption of the intima, and media weakening the wall with or without aneurysmal changes increasing the risk of rupture [7]. Clinical diagnosis of MAA is demanding due to nonspecific signs and symptoms and an acute to a subacute presentation with a mean symptom duration of 38 days before diagnosis [3,8]. Classic manifestations include fever, abdominal pain, pulsatile mass, and positive blood cultures [8]. Positive blood cultures are seen in 50% to 82% of patients [1,4,6]. A rupture rarely occurs without any specific signs or symptoms [8]. A transthoracic or transesophageal echocardiogram is mandatory to rule out infective endocarditis. A scoring system NTS vascular infection (NTSVI) predicts vascular infection risk in adults > 50 years with bacteremia. An NTSVI score ≥ 1 recommends obtaining a CT angiogram [9].

In suspected NTS bacteremia or endovascular infection, empirical antibiotic therapy with a third-generation cephalosporin and a fluoroquinolone should be initiated until susceptibilities are available [2]. No guidelines or randomized control trials exist to guide and determine antimicrobial duration. A recent study revealed a five-year survival rate of 71% with TEVAR comparable with survival to open MAA repair (74.9%) of the abdominal aorta [1,10]. The NTS MAA mortality rate in the 1960s was >75% and had decreased to 40% by 1984 [6]. The overall mortality from *Salmonella* aortitis is 60%, while mortality with antibacterial therapy alone is 96% and 40% with a therapeutic combination of antibiotics and surgical repair [3,11]. Finally, an ideal approach is to treat open MAA repair with antibiotics for six weeks, whereas with TEVAR, the plan is to continue the patients on chronic oral suppressive antimicrobial therapy after six weeks [2]. In our patient, the probable source of infection was poached eggs from a local farm run by his son, and the local state health department was notified. His comorbid conditions put him at risk for NTS bacteremia, which is rare [12]. Pulmonary infection with NTS is an infrequent clinical presentation seen in elderly and diabetic patients [13]. Sputum cultures have a low diagnostic yield in pneumonia and were negative in our patient (obtained after antibiotic administration) [14]. His risk factors and clinical variables increased the predictability of the blood culture in identifying the causative agent [15]. Antimicrobial therapy at the initial admission was inadequate as *Salmonella* pneumonitis is treated with antibiotics at least for two weeks as it has a high mortality of 25% to 60% [2,16]. NTSVI score was ≥ 2 in our patient, and CT imaging can miss the early disease. He was a poor surgical candidate and underwent successful endovascular intervention and antimicrobial therapy. A lack of vaccines makes the food handler's hygiene improvement important and maintaining time-temperature standards critical in controlling salmonellosis [2].

Conclusions

Blood cultures in severe community-acquired bacterial pneumonia help identify uncommon agents, and the empirical regimen and duration might not cover them. It is critical to know that NTS pneumonia antimicrobial therapy duration is longer than usual. NTSVI score can be used in the elderly with NTS bacteremia to predict the vascular infection risk. An early diagnosis and aggressive bactericidal antibiotic therapy with endovascular intervention yield the best result in high-risk patients with NTS bacteremia. Improved diagnostic imaging, timely effective antimicrobial therapy, and endovascular interventional advancements have resulted in a decline in morbidity and mortality.

Additional Information

Disclosures

Human subjects: Consent was obtained or waived by all participants in this study. **Conflicts of interest:** In compliance with the ICMJE uniform disclosure form, all authors declare the following: **Payment/services info:** All authors have declared that no financial support was received from any organization for the submitted work. **Financial relationships:** All authors have declared that they have no financial relationships at present or within the previous three years with any organizations that might have an interest in the submitted work. **Other relationships:** All authors have declared that there are no other relationships or activities that could appear to have influenced the submitted work.

References

1. Sörelus K, Wanhainen A, Wahlgren CM, et al.: Nationwide study on treatment of mycotic thoracic aortic aneurysms. *Eur J Vasc Endovasc Surg*. 2019, 57:239-46. [10.1016/j.ejvs.2018.08.052](https://doi.org/10.1016/j.ejvs.2018.08.052)
2. Pegues DA, Miller SI: *Salmonella* species. Mandell, Douglas, and Bennett's Principles and Practice of Infectious Diseases, 9th edition. Elsevier, Philadelphia, PA; 2020. 223.
3. Soravia-Dunand VA, Loo VG, Salit IE: Aortitis due to *Salmonella*: report of 10 cases and comprehensive review of the literature. *Clin Infect Dis*. 1999, 29:862-8. [10.1086/520450](https://doi.org/10.1086/520450)
4. Oskoui R, Davis WA, Gomes MN: *Salmonella* aortitis. A report of a successfully treated case with a comprehensive review of the literature. *Arch Intern Med*. 1993, 153:517-25. [10.1001/archinte.153.4.517](https://doi.org/10.1001/archinte.153.4.517)
5. Jagjivan B, Nakielnny RA: *Salmonella* aortitis and aneurysm formation: the role of CT in management. *Clin*

- Radiol. 1990, 42:55-6. [10.1016/s0009-9260\(05\)81625-3](https://doi.org/10.1016/s0009-9260(05)81625-3)
6. Oz MC, Brener BJ, Buda JA, et al.: A ten-year experience with bacterial aortitis . J Vasc Surg. 1989, 10:439-49. [10.1067/mva.1989.14207](https://doi.org/10.1067/mva.1989.14207)
 7. Trairatvorakul P, Sriphojanart S, Sathapatayavongs B: Abdominal aortic aneurysms infected with Salmonella: problems of treatment. J Vasc Surg. 1990, 12:16-9. [10.1067/mva.1990.19944](https://doi.org/10.1067/mva.1990.19944)
 8. Cook AM, Christopoulos D: Rupture of a non-aneurysmal Salmonella infected aorta . Clin Radiol. 1989, 40:605-6. [10.1016/s0009-9260\(89\)80318-6](https://doi.org/10.1016/s0009-9260(89)80318-6)
 9. Chen PL, Lee CC, Li CY, et al.: A simple scoring algorithm predicting vascular infections in adults with nontyphoid Salmonella bacteremia. Clin Infect Dis. 2012, 55:194-200. [10.1093/cid/cis381](https://doi.org/10.1093/cid/cis381)
 10. Kim HH, Kim DJ, Joo HC: Outcomes of open repair of mycotic aortic aneurysms with in situ replacement . Korean J Thorac Cardiovasc Surg. 2017, 50:430-5. [10.5090/kjtcs.2017.50.6.430](https://doi.org/10.5090/kjtcs.2017.50.6.430)
 11. Hakim S, Davila F, Amin M, Hader I, Cappell MS: Infectious aortitis: a life-threatening endovascular complication of nontyphoidal Salmonella bacteremia. Case Rep Med. 2018, 2018:6845617. [10.1155/2018/6845617](https://doi.org/10.1155/2018/6845617)
 12. Roberts FJ: Nontyphoidal, nonparatyphoidal Salmonella septicemia in adults . Eur J Clin Microbiol Infect Dis. 1993, 12:205-8. [10.1007/BF01967113](https://doi.org/10.1007/BF01967113)
 13. Knight JC, Knight M, Smith MJ: Two cases of pulmonary complications associated with a recently recognised Salmonella enteritidis phage type, 21b, affecting immunocompetent adults. Eur J Clin Microbiol Infect Dis. 2000, 19:725-6. [10.1007/s100960000351](https://doi.org/10.1007/s100960000351)
 14. García-Vázquez E, Marcos MA, Mensa J, et al.: Assessment of the usefulness of sputum culture for diagnosis of community-acquired pneumonia using the PORT predictive scoring system. Arch Intern Med. 2004, 164:1807-11. [10.1001/archinte.164.16.1807](https://doi.org/10.1001/archinte.164.16.1807)
 15. Falguera M, Trujillano J, Caro S, et al.: A prediction rule for estimating the risk of bacteremia in patients with community-acquired pneumonia. Clin Infect Dis. 2009, 49:409-16. [10.1086/600291](https://doi.org/10.1086/600291)
 16. Genzen JR, Towle DM, Kravetz JD, Campbell SM: Salmonella typhimurium pulmonary infection in an immunocompetent patient. Conn Med. 2008, 72:139-42.