

# Breast Cancer Metastases to the Gastrointestinal Tract Presenting with Anemia and Intra-abdominal Bleed

Idrees Khan<sup>1</sup>, Rehan Malik<sup>2</sup>, Amina Khan<sup>3</sup>, Salman Assad<sup>4</sup>, Mehr Zahid<sup>5</sup>, Muhammad Saad Sohail<sup>6</sup>, Faizan Yasin<sup>7</sup>, Ahmed H. Qavi<sup>8</sup>

1. Center for Healthcare Advancement & Outcomes Research, Baptist Health Medical Group 2. Internal Medicine, Mount Sinai Medical Center, Miami Beach, Florida, Miami, USA 3. Internal Medicine, Shifa Tameer E Millat University/shifa International Hospital, Islamabad, PAK 4. Internal Medicine, Marshall University School of Medicine, Huntington, USA 5. Internal Medicine, University of Lahore, Lahore, Pakistan 6. Internal Medicine, Shifa International Hospital, Islamabad, PAK 7. Department of Medicine, Shifa Tameer-e-Millat University 8. Department of Medicine, Albert Einstein College of Medicine, Montefiore Medical Center, New York, United States

✉ **Corresponding author:** Amina Khan, aminakhan4\_9@hotmail.com

Disclosures can be found in Additional Information at the end of the article

---

## Abstract

Signet ring adenocarcinoma of the breast with synchronous metastasis to the gastrointestinal (GI) tract is a rare occurrence, typically presenting with abdominal pain, dyspepsia, or GI bleed. We report a case of metastatic breast cancer presenting with a complaint of anemia. A further diagnostic evaluation revealed generalized lymphadenopathy, nodular thickening of the urinary bladder wall, bone lesions, and enlarged pancreas. Biopsies from the lymph nodes, pancreatic biopsy, and bladder nodule all revealed a signet cell carcinoma. An upper and lower GI endoscopy revealed multiple ulcerated gastric mucosal nodules and polypoid folds in the cecum and proximal ascending colon; the biopsies from these lesions were also positive for signet ring cell adenocarcinoma.

---

**Categories:** Internal Medicine, Gastroenterology, Oncology

**Keywords:** breast cancer, metastasis, case reports, gastrointestinal bleed, anemia

## Introduction

Breast cancer is the most documented malignancy in women and an important factor leading towards the morbidity and mortality in women aged 20-59 years [1]. It accounts for more than 25% of all newly diagnosed cancers in females and is responsible for 15% of the cancer-related deaths in women [1]. The metastatic disease usually develops in 75% of breast cancer patients with or without treatment of the primary malignancy. This metastatic behavior of breast cancer, once it penetrates through the gastrointestinal (GI) tract, usually involves the upper GI tract such as the stomach, small bowel, and pancreaticobiliary regions. This is a very rare form of metastasis [2]. Signet ring adenocarcinoma of the breast with synchronous metastasis to the GI tract is a rare finding presenting with abdominal pain, dyspepsia, or GI bleed. We report an occult breast cancer presenting with severe anemia and synchronous metastasis to the GI tract.

## Case Presentation

A 56-year-old woman, with a history of hypertension and hypothyroidism, presented with

Received 06/10/2017

Review began 06/22/2017

Review ended 06/26/2017

Published 07/06/2017

© Copyright 2017

Khan et al. This is an open access article distributed under the terms of the Creative Commons Attribution License CC-BY 3.0., which permits unrestricted use, distribution, and reproduction in any medium, provided the original author and source are credited.

### How to cite this article

Khan I, Malik R, Khan A, et al. (July 06, 2017) Breast Cancer Metastases to the Gastrointestinal Tract Presenting with Anemia and Intra-abdominal Bleed. Cureus 9(7): e1429. DOI 10.7759/cureus.1429

progressive weakness and was found to be severely anemic with a hemoglobin of 5.2 gm/dl, low mean corpuscular volume (MCV), and low iron saturation. A subsequent workup revealed generalized lymphadenopathy, bone lesions, enlarged pancreas, and nodular thickening of the urinary bladder wall. Biopsies from the lymph nodes, pancreatic biopsy, and bladder nodule all revealed a signet cell carcinoma. An upper and lower GI endoscopy revealed multiple ulcerated gastric mucosal nodules and polypoid folds in the cecum and proximal ascending colon; the biopsies from these lesions were also positive for signet ring cell adenocarcinoma (Figures 1-2). Deoxyribonucleic acid (DNA) microarray testing of the lymph node biopsy showed that the primary tissue of origin was consistent with the breast. The patient was started on chemotherapy, yet her condition deteriorated, and she died. An autopsy revealed a right breast cancer with extensive widespread metastases including the stomach, small intestine, and colon.

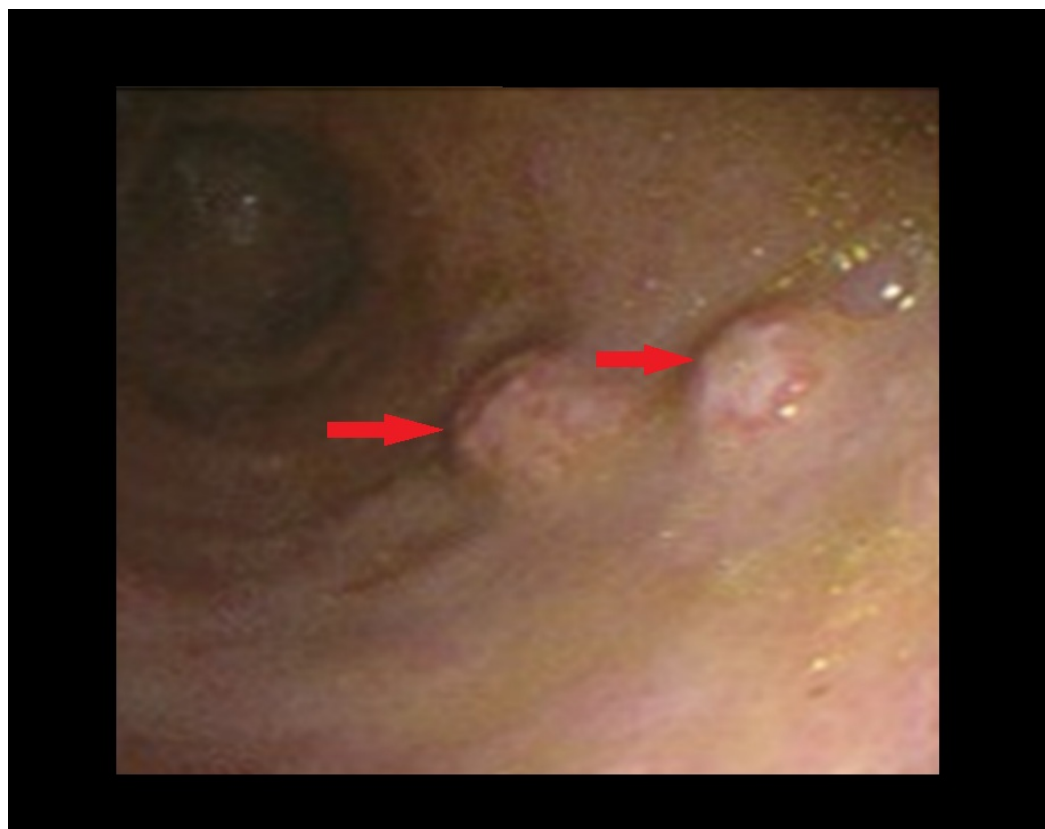

**FIGURE 1: Esophagogastroduodenoscopy (EGD)**

EGD showing ulcerated nodular lesions (red arrows).

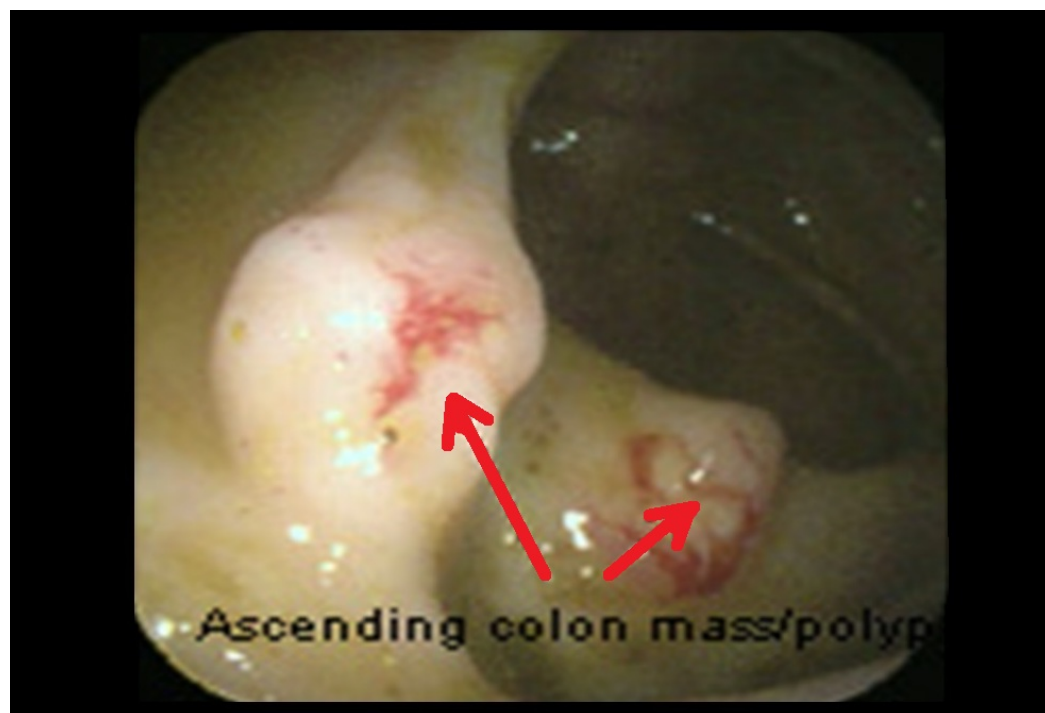

**FIGURE 2: Colonoscopy**

Colonoscopy showing ulcerated polypoid nodules (red arrows).

## Discussion

Breast cancer is the most common cancer among women, but it is only second to melanoma as the most frequent primary with metastases to the GI tract. Such metastases occur only in 4%-18% of patients, especially in lobular carcinoma [1]. The most commonly involved part is the stomach. When breast carcinoma metastasizes to the stomach, it is important to differentiate it from a primary gastric carcinoma as the treatment plan for these two malignancies are different. This can be done on the basis of clinical, endoscopic, radiological, and histopathological features [2].

Patients with GI metastasis can present with abdominal pain, nausea, vomiting, dysphagia, early satiety, weight loss, tenesmus, or gross bleed. Presentation with severe symptomatic iron deficiency anemia is very unusual and to our knowledge, has rarely been reported. The signet ring cell feature is characteristic of not only gastric but also of other GI adenocarcinoma, and this feature can add to the diagnostic dilemma in such cases [3]. The availability of DNA microarray has facilitated a distinction. The degree of anemia signals advanced disease and a long history of GI involvement.

Invasive ductal carcinoma (IDC) typically metastasizes to the lung, liver, or bone whereas Invasive lobular carcinoma (ILC) more commonly metastasizes to the GI tract and sometimes to the peritoneum and retroperitoneum [3]. This behavior has been explained by various studies, most of which state that this is due to the small size and shape of ILC cells, with E-cadherin overexpression favoring dis-cohesiveness between the cells to migrate to areas of microanatomy that are more conducive to stopping these cells [4]. The difference in metastatic behavior of ILC can be explained by the survival and growth factors provided by the ovaries and peritoneum [5]. Gastric metastasis alone, colon metastasis alone, and metastases in both locations from the breast cancer have been described, but, to our knowledge, there haven't

been too many cases with simultaneous spread to the stomach and colon presenting with severe anemia as the first manifestation of the disease [6-8].

One such case was reported by Villa Guzman, et al. where the patient presented with severe dyspeptic symptoms like nausea and epigastric pain. She underwent an esophagogastroscope that showed signs of malignancy; biopsies were taken from the suspicious gastric and colonic areas which revealed metastases from lobular carcinoma of the breast [9].

Although IDC and ILC are the more common types of breast carcinoma, there has been a case of phyllodes tumor that was reported recently. The presentation was quite similar to our case. This was a 44-year-old patient who presented with similar symptoms of anemia (hemoglobin levels of 6.7 g/dL) and subsequently, an esophagogastroduodenoscopic (EGD) evaluation was performed, which identified a large gastric mass (approximately 7 cm in diameter) with active bleeding and other related masses. In addition to that, the same study points out the importance of considering GI metastasis as the cause when any patient with breast carcinoma presents with severe anemia, followed by proper workup in order to rule out any bleeding foci. This is also important when considering chemotherapy or targeted therapy as some of these can increase the risk of bleeding [10].

## Conclusions

Signet ring adenocarcinoma of the breast with metastasis to the GI tract is a rare entity. Occult breast cancer with synchronous metastases to the stomach and intestine and severe microcytic anemia is an unusual presentation and can delay the diagnosis. Therefore, an in-time diagnosis could have led to an early treatment that would have increased the rate of survival.

## Additional Information

### Disclosures

**Human subjects:** Consent was obtained by all participants in this study. **Conflicts of interest:** In compliance with the ICMJE uniform disclosure form, all authors declare the following:

**Payment/services info:** All authors have declared that no financial support was received from any organization for the submitted work. **Financial relationships:** All authors have declared that they have no financial relationships at present or within the previous three years with any organizations that might have an interest in the submitted work. **Other relationships:** All authors have declared that there are no other relationships or activities that could appear to have influenced the submitted work.

## References

1. Ciulla A, Castronovo G, Tomasello G, Maiorana AM, Russo L, Daniele E, Genova G: Gastric metastases originating from occult breast lobular carcinoma: diagnostic and therapeutic problems. *World J Surg Oncol*. 2008, 6:78. [10.1186/1477-7819-6-78](https://doi.org/10.1186/1477-7819-6-78)
2. Jones GE, Strauss DC, Forshaw MJ, Deere H, Mahedeva U, Mason RC: Breast cancer metastasis to the stomach may mimic primary gastric cancer: report of two cases and review of literature. *World J Surg Oncol*. 2007, 5:75. [10.1186/1477-7819-5-75](https://doi.org/10.1186/1477-7819-5-75)
3. Shakoor MT, Ayub S, Mohindra R, Ayub Z, Ahad A: Unique presentations of invasive lobular breast cancer: a case series. *Int J Biomed Sci*. 2014, 10:287-293.
4. Lehr HA, Folpe A, Yaziji H, Kommoss F, Gown AM: Cytokeratin 8 immunostaining pattern and e-cadherin expression distinguish lobular from ductal breast carcinoma. *Am J Clin Pathol*. 2015, 114:190-196. [10.1309/CPUX-KWEH-7B26-YE19](https://doi.org/10.1309/CPUX-KWEH-7B26-YE19)
5. Arpino G, Bardou VJ, Clark GM, Elledge RM: Infiltrating lobular carcinoma of the breast: tumor characteristics and clinical outcome. *Breast Cancer Res*. 2004, 6:149-156. [10.1186/bcr767](https://doi.org/10.1186/bcr767)
6. Pectasides D, Psyrris A, Pliarchopoulou K, et al.: Gastric metastases originating from breast

- cancer: report of 8 cases and review of the literature. *Anticancer Res.* 2009, 29:4759–4763.
7. Signorelli C, Pomponi-Formiconi D, Nelli F, Pollera CF: Single colon metastasis from breast cancer: a clinical case report. *Tumori.* 2005, 91:424–427.
8. Malhotra A, Guturu P, Basim MS, Raju GS: A rare case of breast cancer metastasis presenting as linitis plastica of the stomach and colon. *Gastrointest Endosc.* 2009, 70:552–553. [10.1016/j.gie.2009.04.029](https://doi.org/10.1016/j.gie.2009.04.029)
9. Villa Guzmán JC, Espinosa J, Cervera R, Delgado M, Patón R, Cordero García JM: Gastric and colon metastasis from breast cancer: case report, review of the literature, and possible underlying mechanisms. *Breast Cancer (Dove Med Press).* 2016, 9:1-7. [10.2147/BCTT.S79506](https://doi.org/10.2147/BCTT.S79506)
10. Choi DII, Chi HS, Lee SH, et al.: A rare case of phyllodes tumor metastasis to the stomach presenting as anemia. *Cancer Res Treat.* 2016, 9:188. [10.4143/crt.2016.188](https://doi.org/10.4143/crt.2016.188)