

Complete Atlantooccipital Assimilation with Basilar Invagination and Atlantoaxial Subluxation Treated Non-Surgically: A Case Report

Ali J Electricwala ¹, Amita Harsule ², Vishwajeet Chavan ³, Jaffer T. Electricwala ¹

1. Department of Orthopaedics, Electricwala Hospital and Clinic 2. Radiologist, Ruby Hall Clinic, Ruby Hall Clinic, Wanworie, Pune, Maharashtra, India 3. Orthopaedics, Orthocarespecialtyclinic, Satara Road, Pune

✉ **Corresponding author:** Ali J Electricwala, ali.electricwala@gmail.com

Disclosures can be found in Additional Information at the end of the article

Abstract

Atlantooccipital assimilation is a partial or complete congenital fusion between the atlas and the base of the occiput. Most patients with atlas assimilation are asymptomatic, but some may present with neurological problems such as myelopathy. We present the case of a 37-year-old woman who presented with neck and occipital pain, episodic neck stiffness, and dizziness. Medical imaging revealed complete atlantooccipital assimilation associated with basilar invagination, atlantoaxial subluxation, and predisposing anterior spinal cord compression. The patient was treated non-operatively with medications, cervical interferential therapy, and a rigid cervical orthosis.

Categories: Orthopedics

Keywords: complete atlantooccipital assimilation, basilar invagination, atlantoaxial subluxation, predisposing anterior cord compression, treated non-surgically

Introduction

The craniovertebral junction (CVJ) comprises of the occiput, atlas, and axis [1]. Occiput anomalies consist of condylus tertius, condylar hypoplasia, basiocciput hypoplasia, and atlantooccipital assimilation. Atlantooccipital assimilation is a partial or complete congenital fusion between the atlas and the base of the occiput [2]. This occurs due to the failure of segmentation between the fourth occipital sclerotome and the first spinal sclerotome [3]. The term atlantooccipital assimilation has been used interchangeably with occipitalisation and atlantooccipital fusion. This condition may lead to chronic atlantoaxial instability or basilar invagination [4]. The symptoms may vary depending on the area of spinal cord impingement. In the anterior cord impingement, pyramidal signs and symptoms predominate. In the posterior impingement, posterior column signs and symptoms predominate. In this case, our patient presented with neck and occipital pain, radiating to both shoulders. Medical imaging revealed a complete fusion of the lateral masses of the atlas with the occipital condyles, in association with basilar invagination, atlantoaxial subluxation, and predisposing anterior spinal cord compression.

Case Presentation

A 37-year-old lady presented to our clinic with dull, aching pain in the neck and occiput since a

Received 05/12/2017

Review began 05/29/2017

Review ended 06/01/2017

Published 06/09/2017

© Copyright 2017

Electricwala et al. This is an open access article distributed under the terms of the Creative Commons Attribution License CC-BY 3.0., which permits unrestricted use, distribution, and reproduction in any medium, provided the original author and source are credited.

How to cite this article

Electricwala A, Harsule A, Chavan V, et al. (June 09, 2017) Complete Atlantooccipital Assimilation with Basilar Invagination and Atlantoaxial Subluxation Treated Non-Surgically: A Case Report . Cureus 9(6): e1327. DOI 10.7759/cureus.1327

fortnight, which began after lifting a heavy object. The pain was sudden in onset, dull-aching in character and was associated with episodic neck stiffness. The pain radiated to both shoulders. A general examination of the patient was unremarkable except for a low hairline and a short neck. There were no signs of anterior (negative Babinski and Hoffman signs) or posterior spinal cord compression (normal fine touch, proprioception, stereognosis, and vibration sense). Her cranial nerve function was normal. Her sensory and motor examinations were normal in both upper and lower extremities. Deep tendon reflexes were physiological and symmetrical. Ambulation was normal. A routine radiograph was obtained which was initially falsely interpreted as “complete absence of atlas” (Figure 1).

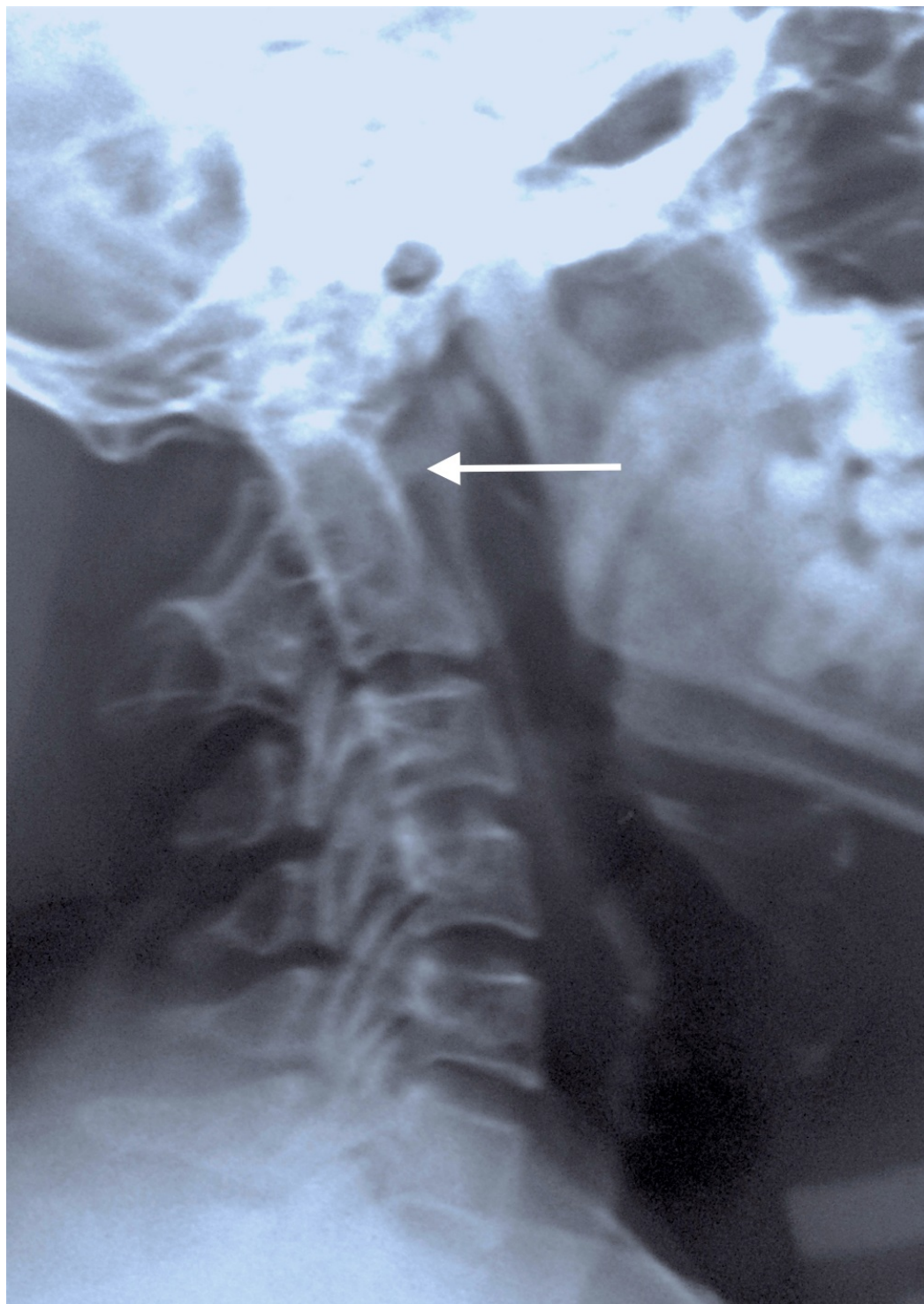

FIGURE 1: Lateral radiograph of the cervical spine falsely

interpreted as "congenital absence of atlas" (arrow)

This prompted further medical imaging. A multiplanar, multiecho magnetic resonance imaging (MRI) scan and a computed tomography (CT) scan with 3D reconstruction were performed. The imaging revealed complete atlantooccipital assimilation - complete fusion of the lateral masses of the atlas with the occipital condyles (Figures 2-4).

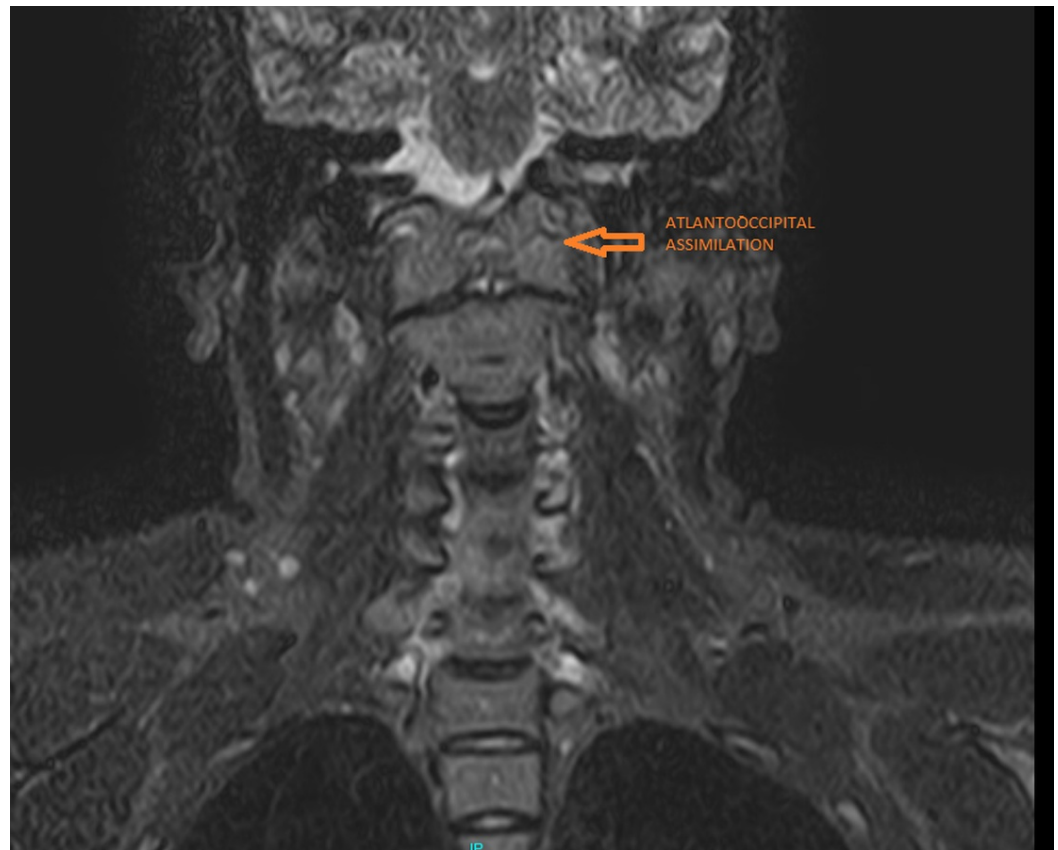

FIGURE 2: Coronal short tau inversion recovery (STIR) magnetic resonance imaging scan showing complete atlantooccipital assimilation (arrow)

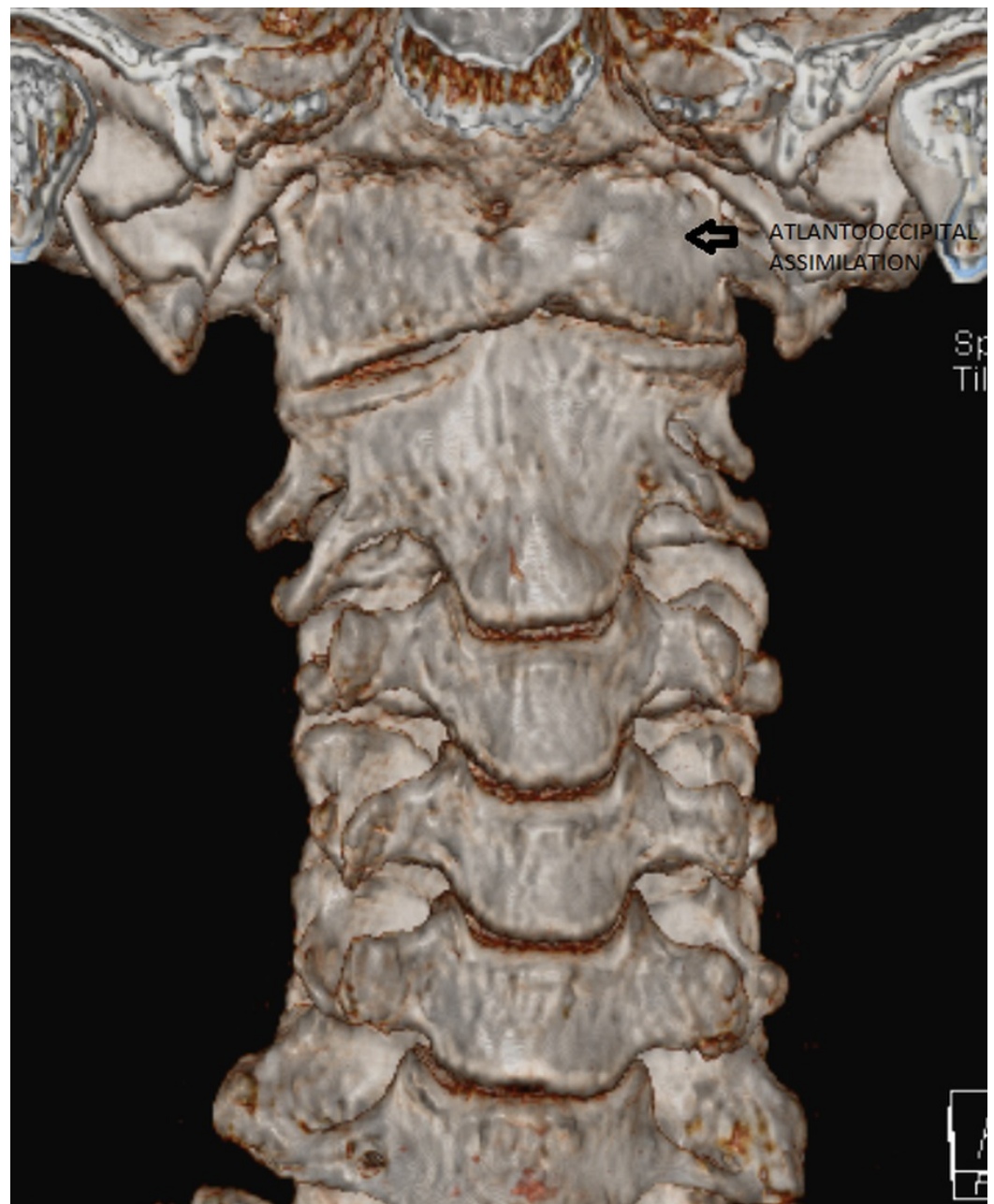

FIGURE 3: 3D computed tomography scan showing complete atlantooccipital assimilation (arrow)

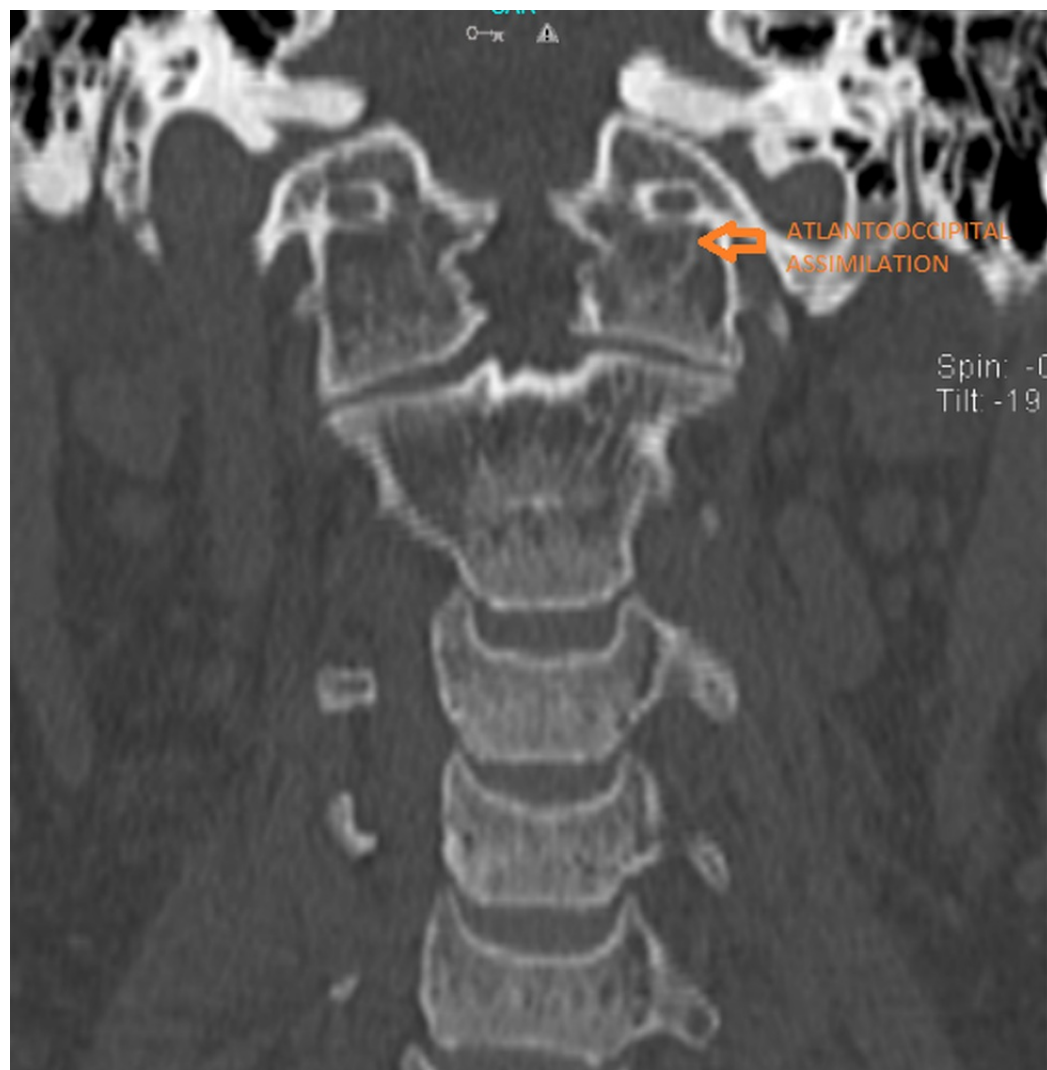

FIGURE 4: Coronal computed tomogram scan showing complete atlantooccipital assimilation (arrow)

A sagittal CT revealed an increased anterior atlanto-dens interval measuring 7 mm suggestive of atlantoaxial instability (Figure 5).

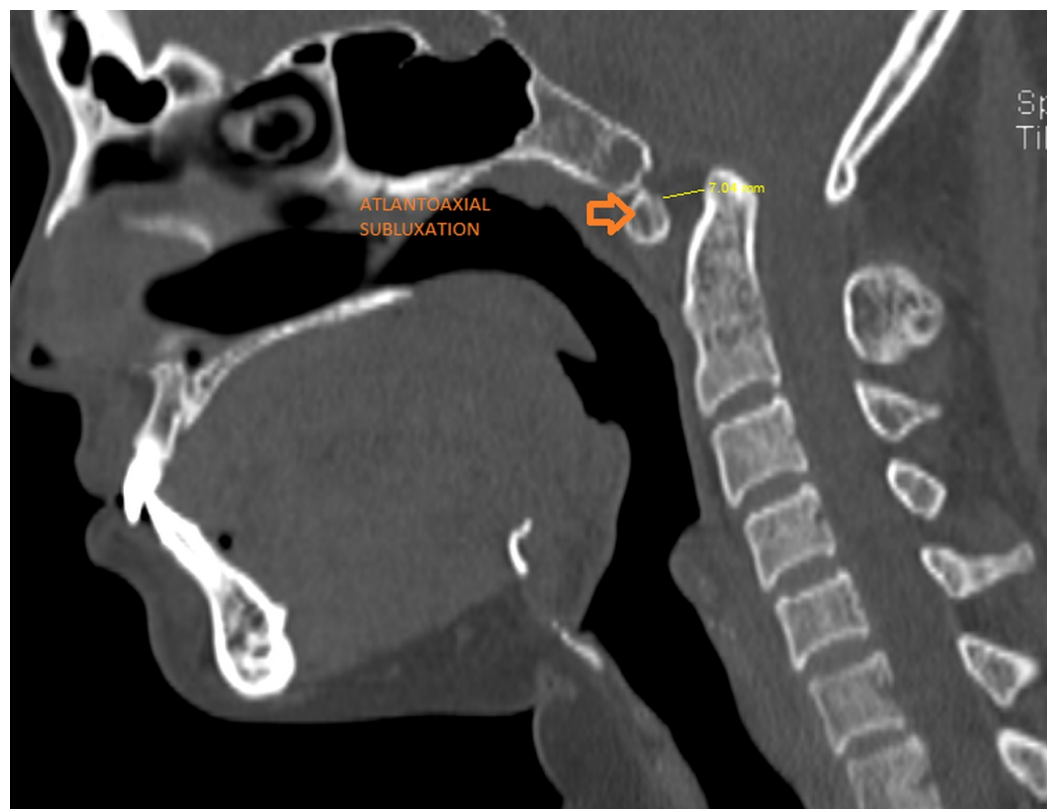

FIGURE 5: Sagittal computed tomogram showing increased atlanto-dens interval (7 mm) suggestive of atlanto-axial instability (arrow)

The odontoid process of the axis and the anterior arch of the atlas were located above the Chamberlain line, drawn between the posterior pole of the hard palate and opisthion, suggestive of basilar invagination (Figure 6).

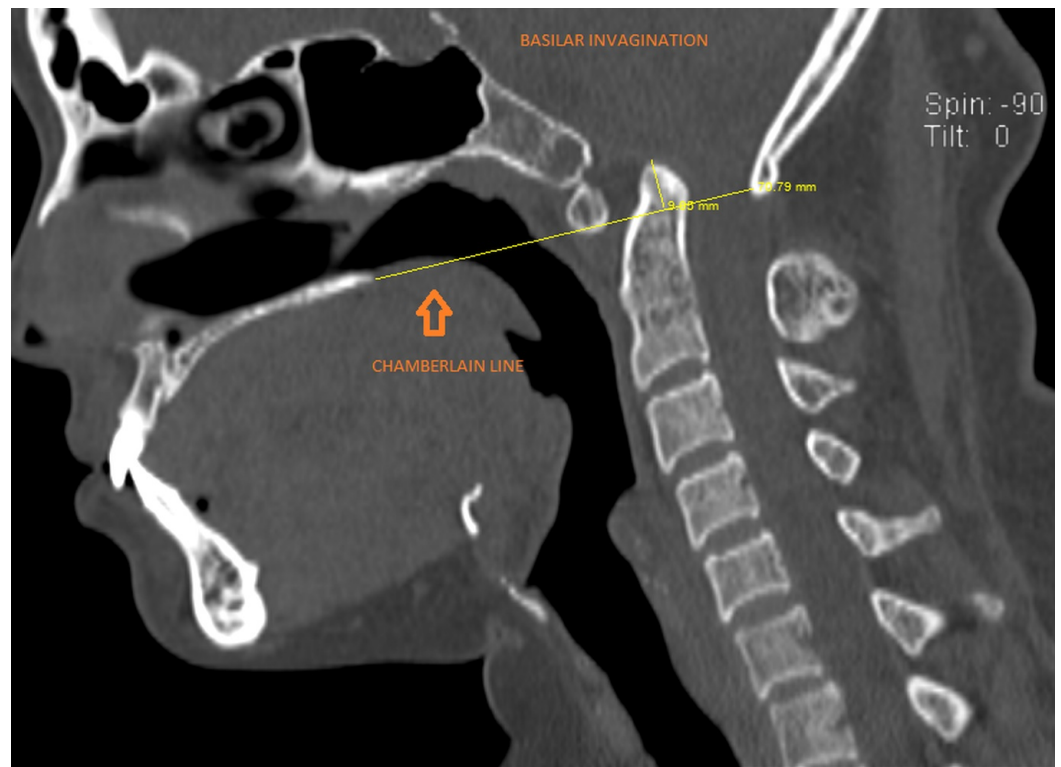

FIGURE 6: Sagittal computed tomogram showing basilar invagination (tip of the odontoid is located above the Chamberlain line)

The Welcher basal angle was normal measuring 134 degrees. There was a reduction in the craniovertebral angle (136 degrees), suggestive of predisposition to anterior spinal cord compression, which was seen as a hyperintense signal intensity in the T2 weighted sagittal and axial MRI at the cervicomedullary junction, at the lower border of the C2 vertebra (Figures 7-9).

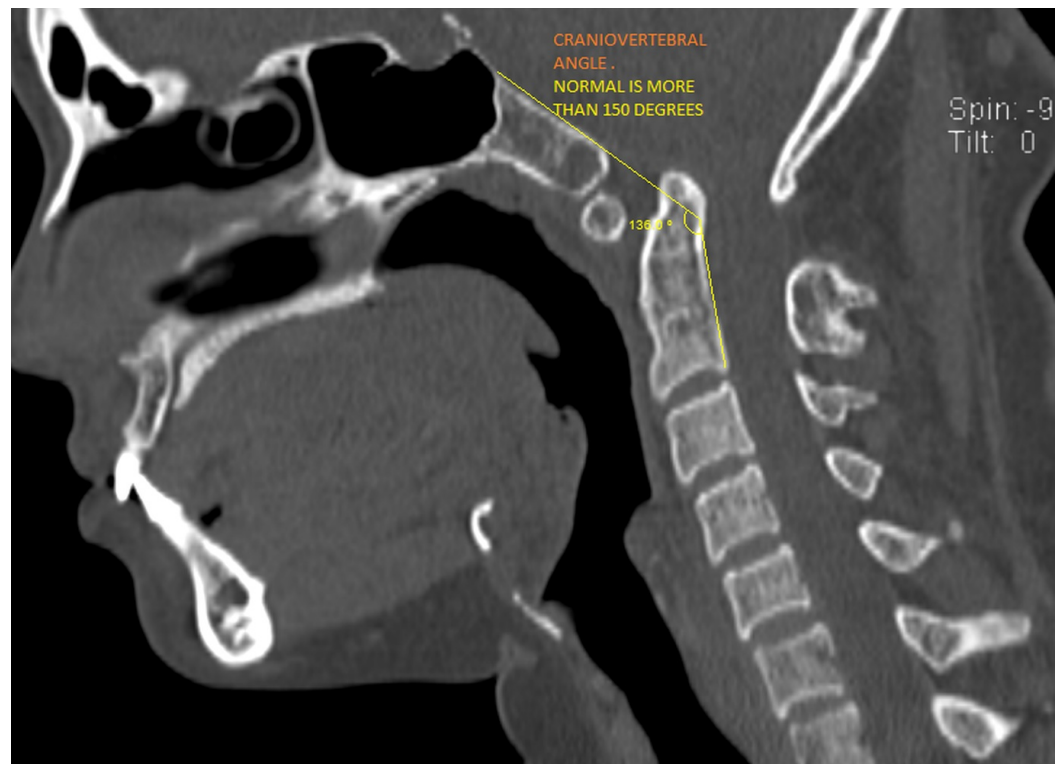

FIGURE 7: Sagittal computed tomogram showing reduced cranio-vertebral angle

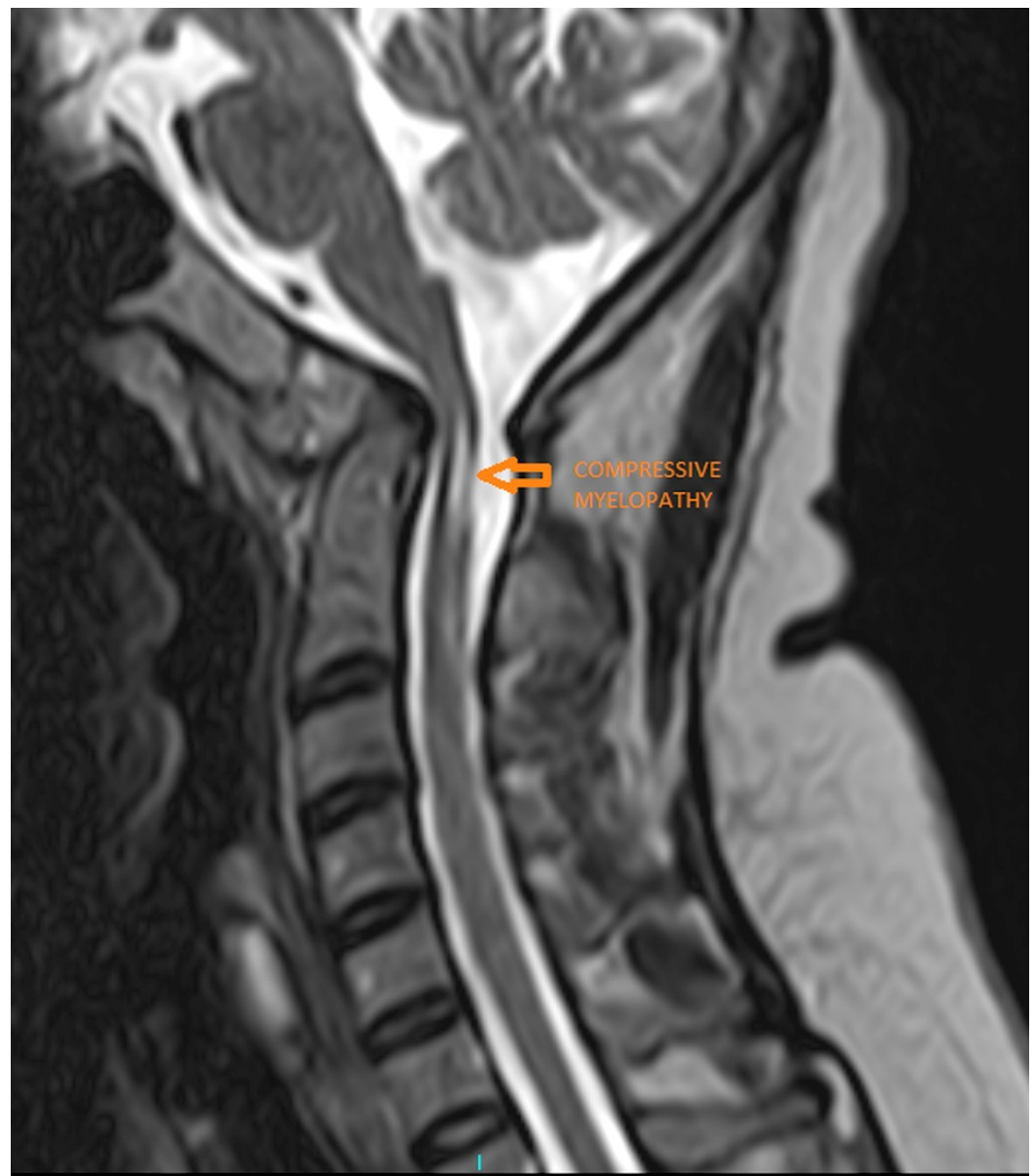

FIGURE 8: Sagittal T2-weighted magnetic resonance imaging showing compressive myelopathy

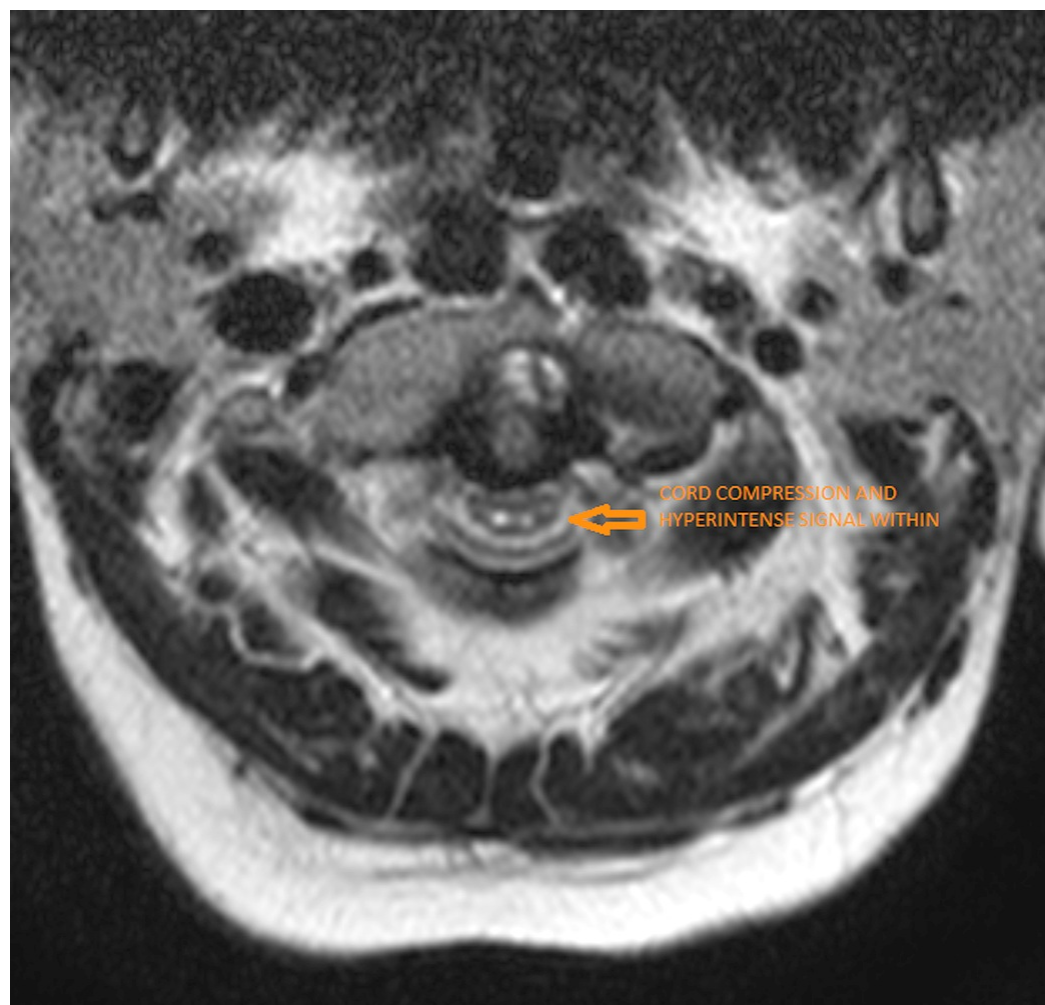

FIGURE 9: Axial T2-weighted magnetic resonance imaging showing compressive myelopathy

Since signs of cervical myelopathy and cord compression were absent, the patient was offered non-surgical management with medications, cervical interferential therapy, and a hard cervical collar, Miami- J Collar (Jerome Medical, Moorestown, New Jersey). All symptoms resolved within 10 days of treatment. At eight months follow-up, the patient continues to remain asymptomatic and uses the hard cervical collar most of the time, as advised.

Discussion

Atlas assimilation or occipitalisation is a partial or complete congenital fusion between the atlas and the occipital bone, ranging from a complete bony fusion to a bony bridge, or a fibrous band uniting one small area of the atlas to the base of the occiput [2]. The incidence of occipitalisation has been reported to be between 0.08% to 3% of the general population, affecting males and females equally [5]. Symptoms usually appear in the third and fourth decades of life. These include neck pain, headache, numbness and pain in the upper extremities, weakness, and symptoms connected to the anterior or posterior spinal cord impingement or vertebral artery compression. McRae and Barnum proposed that the shape of the odontoid is the key to the development of neurological symptoms [6]. Occipitalisation can also lead to chronic atlantoaxial instability and basilar invagination. Patients with this condition often have low hairlines, short necks, and restricted neck movements [7-8]. Since this

anomaly ranges from complete assimilation of the atlas into the occiput to a partial connection with a small fibrous band, routine radiographs are usually difficult to interpret. Tomograms, CT scans, or MRI scans may be needed to show the occipitocervical fusion [9]. Myelography can detect areas of spinal cord or medulla compression and is especially useful when a constricting fibrous band is present posteriorly. Patients presenting with minor symptoms or who become symptomatic after a minor trauma, heavy travel, or physical exertion may be treated non-surgically. If neurological symptoms occur, surgical decompression may be necessary. When radiological evidence of atlantoaxial instability is concomitantly present, surgical decompression with occipitocervical fusion has been widely recommended. However, the results of surgical intervention have been variable [10]. In this case, our patient, diagnosed with occipitalisation associated with atlantoaxial instability and basilar invagination without signs of spinal cord compression, responded very well to non-operative treatments in the form of medications, cervical interferential therapy, and a rigid cervical orthosis. The patient uses a hard cervical collar during most of the day as advised. She continues to be asymptomatic at eight months follow-up. The patient has been informed about the need for a future surgical intervention, should she develop symptoms and signs of spinal cord compression.

Conclusions

We propose that all patients with atlantooccipital assimilation (with or without radiological evidence of basilar invagination and atlantoaxial instability), who do not present with signs of cervical cord compression, must be offered an unbiased non-operative treatment plan before considering surgical intervention.

Additional Information

Disclosures

Human subjects: Consent was obtained by all participants in this study. A written informed consent was obtained from the patient for publication of this case report and accompanying images. . **Conflicts of interest:** In compliance with the ICMJE uniform disclosure form, all authors declare the following: **Payment/services info:** All authors have declared that no financial support was received from any organization for the submitted work. **Financial relationships:** All authors have declared that they have no financial relationships at present or within the previous three years with any organizations that might have an interest in the submitted work. **Other relationships:** All authors have declared that there are no other relationships or activities that could appear to have influenced the submitted work.

References

1. Smoker WR, Khanna G: Imaging the craniocervical junction. *Childs Nerv Syst.* 2008, 24:1123–45.
2. Hensinger RN: Congenital anomalies of the cervical spine. *Clin Orthop Relat Res.* 1991, 264:16–38.
3. Tsou PM, Yau A, Hodgson AR: Embryogenesis and prenatal development of congenital vertebral anomalies and their classification. *Clin Orthop Relat Res.* 1980, 152:211–31.
4. Muthukumar N, Swaminathan R, Venkatesh G, Bhanumathy SP: A morphometric analysis of the foramen magnum region as it relates to the transcondylar approach. *Acta Neurochir (Wien).* 2005, 147:889–95. [10.1007/s00701-005-0555-x](https://doi.org/10.1007/s00701-005-0555-x)
5. Martellacci S, Ben Salem D, Méjean N, Sautreaux JL, Krausé D: A case of foramen magnum syndrome caused by atlanto-occipital assimilation with intracanal fibrosis. *Surg Radiol Anat.* 2008, 30:149–52. [10.1007/s00276-007-0288-z](https://doi.org/10.1007/s00276-007-0288-z)
6. Al-Motabagani MA, Surendra M: Total occipitalization of the atlas. *Anato Sci Int.* 2006, 81:173–80. [10.1111/j.1447-073X.2006.00129.x](https://doi.org/10.1111/j.1447-073X.2006.00129.x)
7. Spillane JD, Pallis C, Jones AM: Developmental abnormalities in the region of the foramen magnum. *Brain.* 1957, 80:11–48.

8. Tubbs RS, Lancaster JR, Mortazavi MM, et al.: Morphometry of the outlet of the foramen magnum in crania with atlantooccipital fusion. *J Neurosurg Spine*. 2011, 15:55-9. [10.3171/2011.3.SPINE10828](https://doi.org/10.3171/2011.3.SPINE10828)
9. Zong R, Yin Y, Qiao G, Jin Y, Yu X: Quantitative measurements of the skull base and craniovertebral junction in congenital occipitalization of the atlas: a computed tomography-based anatomic study. *World Neurosurg*. 2017, 99:96–103. [10.1016/j.wneu.2016.11.062](https://doi.org/10.1016/j.wneu.2016.11.062)
10. Visocchi M, Mattogno PP, Signorelli F, Zhong J, Iacopino G, Barbagallo G: Complications in craniovertebral junction instrumentation: hardware removal can be associated with long-lasting stability. Personal experience. *Acta Neurochir Suppl*. 2017, 124:187–194. [10.1007/978-3-319-39546-3_29](https://doi.org/10.1007/978-3-319-39546-3_29)