

Solid Pseudopapillary Tumor of the Pancreas: An Unusual Cause of Abdominal Pain

Talal El Imad ¹, Fady G. Haddad ¹, Mayurathan Kesavan ², Liliane Deeb ², Sherif Andrawes ²

1. Department of Internal Medicine, Staten Island University Hospital 2. Department of Gastroenterology, Staten Island University Hospital

✉ **Corresponding author:** Talal El Imad, talalelimad.md@gmail.com

Disclosures can be found in Additional Information at the end of the article

Abstract

Solid-pseudopapillary neoplasm (SPN) of the pancreas is a rare tumor that accounts for less than one percent of pancreatic tumors. The diagnosis could be challenging as SPN tend to manifest with nonspecific abdominal symptoms, variable radiological features, and inconsistent morphology. The cellular origin of SPN is unclear and might involve ductal, acinar and endocrine stem cells.

We report a rare case of a 27-year-old female who presented with intermittent abdominal pain for two years, associated with a decrease in appetite. Her medical history was significant for abdominoplasty five years ago. Vital signs were stable. Physical examination revealed mild epigastric tenderness. Laboratory tests were unremarkable. Contrast computed tomography (CT) scan of the abdomen showed a 2 x 2 cm indeterminate pancreatic tail lesion. An endoscopic ultrasound (EUS) disclosed a 2.1 x 1.8 cm hypoechoic mass in the tail of the pancreas. Trans-gastric fine needle aspiration was obtained to show clusters of uniform neoplastic cells with abundant cytoplasm and oval bean-shaped nuclei. Immunohistochemical stains were positive for beta-catenin, Vimentin, CD10, CD56, cytokeratin-7 (Ck7), Cyclin D1, and negative for chromogranin, epithelial-cadherin (E cadherin) which was consistent with a pseudopapillary tumor. The patient underwent a robotic assisted en-bloc distal pancreatectomy and splenectomy. There were no intra-abdominal metastases.

SPN is a rare tumor characterized by a specific immunohistological pattern which makes it highly distinct from other pancreatic neoplasms particularly neuroendocrine tumors, acinar carcinomas, and carcinoids. It is important to differentiate SPN from other pancreatic neoplasms because it is characterized as low potential for malignancy and a favorable prognosis after resection, with a five-year survival rate approaching 85%-95%.

Received 04/29/2017

Review began 05/08/2017

Review ended 05/10/2017

Published 05/16/2017

© Copyright 2017

El Imad et al. This is an open access article distributed under the terms of the Creative Commons Attribution License CC-BY 3.0., which permits unrestricted use, distribution, and reproduction in any medium, provided the original author and source are credited.

Categories: Internal Medicine, Gastroenterology, Pathology

Keywords: pseudopapillary tumor, immunohistochemical stains, abdominal pain

Introduction

Solid-pseudopapillary neoplasm (SPN) of the pancreas also known as Frantz's tumor is an uncommon tumor that mainly occurs in females in their second to fourth decades of life [1]. It accounts for less than one percent of pancreatic tumors and typically arises from the pancreatic tail [2]. Establishing the diagnosis can be difficult owing to the non-specific clinical presentation as well as highly variable radiological and pathological features. Informed consent

How to cite this article

El imad T, Haddad F, Kesavan M, et al. (May 16, 2017) Solid Pseudopapillary Tumor of the Pancreas: An Unusual Cause of Abdominal Pain. Cureus 9(5): e1252. DOI 10.7759/cureus.1252

statement was obtained for this study.

Case Presentation

A 27-year-old female presented to our emergency department (ED) with abdominal pain. She describes a two-year history of intermittent epigastric pain, dull, none radiating and not related to food intake associated with the decrease in her appetite. Her medical history was significant for abdominoplasty five years ago in the Dominican Republic. She denies taking any medications, drinking alcohol or smoking cigarettes. The patient underwent an upper endoscopy one month prior to presentation as part of an outpatient workup of her abdominal pain that was completely normal. Upon presentation, the patient was afebrile and vital signs showed a blood pressure of 126/78, heart rate of 76. Physical examination revealed mild epigastric tenderness whereas the rest of her examinations were normal. Laboratory tests were overall unremarkable (Table 1).

	Hemoglobin Level	Leukocyte Count	Alanine Transaminase	Aspartate Transaminase	Alkaline Phosphate	Lipase	Total Bilirubin
Results	14.2 g/dl	9000/ml	34 IU/L	41 IU/L	56 IU/L	26 IU/L	0.7 mg/dl

TABLE 1: Laboratory test results

Contrast computed tomography (CT) scan of the abdomen was done in the ED and showed a 2 x 2 cm indeterminate pancreatic tail lesion (Figure 1).

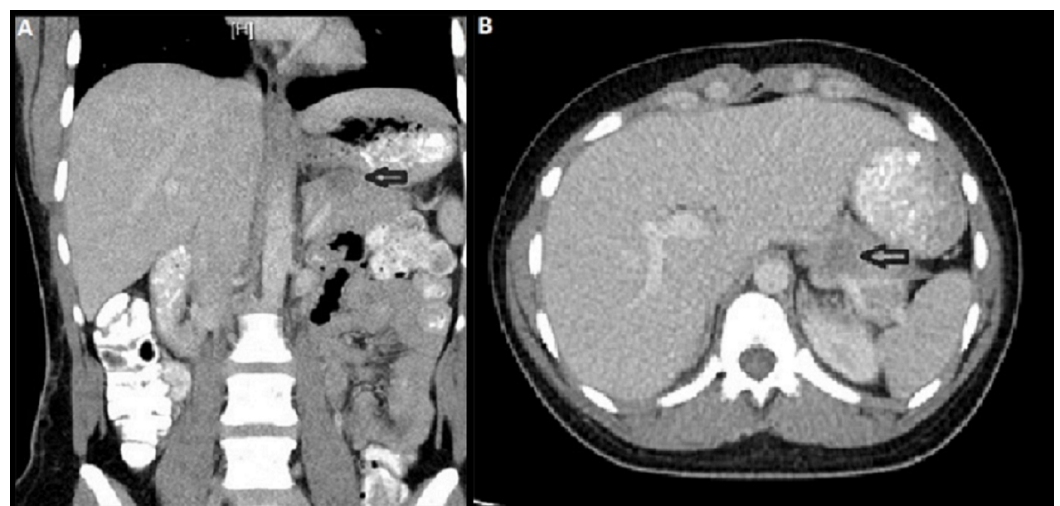

FIGURE 1: Computed tomography (CT) scan of the abdomen

(A): Coronal view of abdominal CT scan showing a 2 x 2 cm pancreatic lesion (arrow); (B): Axial view of abdominal CT scan showing the pancreatic lesion (arrow)

For further evaluation of the lesion, an endoscopic ultrasound (EUS) was performed which disclosed a 2.1 x 1.8 cm hypoechoic mass in the tail of the pancreas (Figure 2).

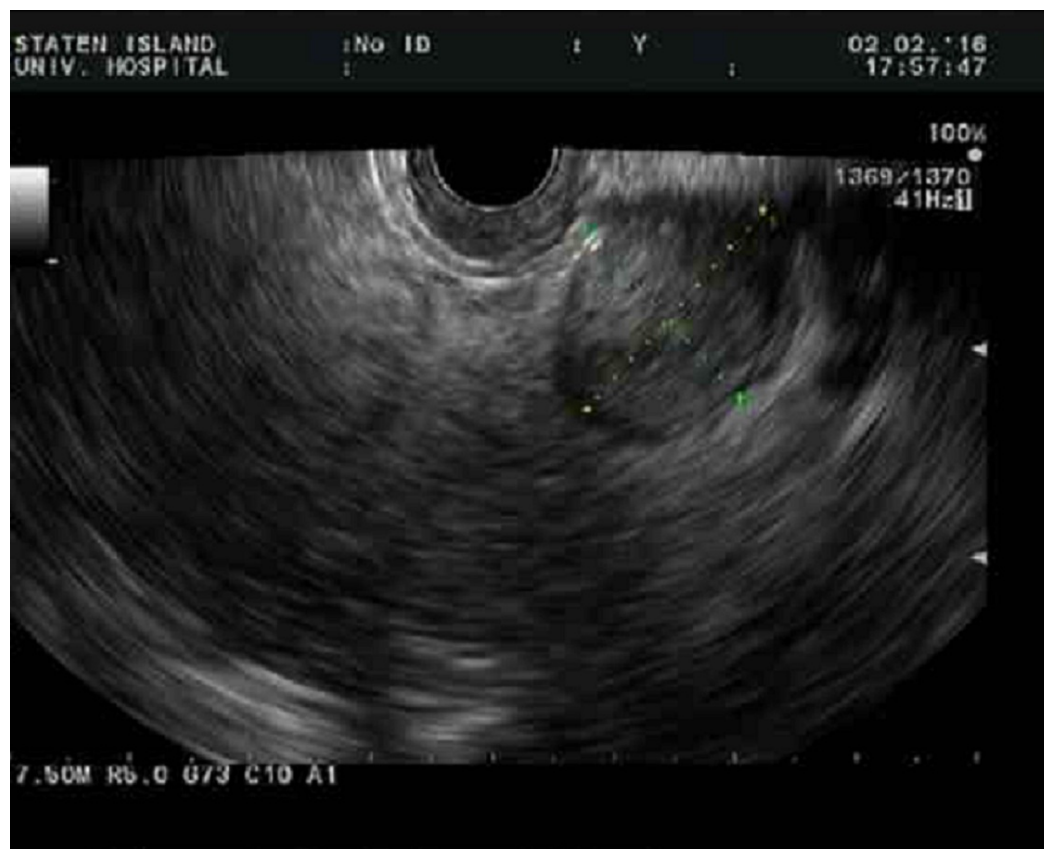

FIGURE 2: Endoscopic ultrasound

Endoscopic ultrasound image showing 2.1 x 1.8 cm hypoechoic pancreatic tail mass

Trans-gastric fine needle aspiration was obtained revealing clusters of uniform neoplastic cells with abundant cytoplasm and oval bean-shaped nuclei. Immunohistochemical stains were positive for beta-catenin, Vimentin, CD10, CD56, Ck7, Cyclin D1, and negative for chromogranin, E-Cadherin (Figure 3). These findings were consistent with a pseudopapillary tumor.

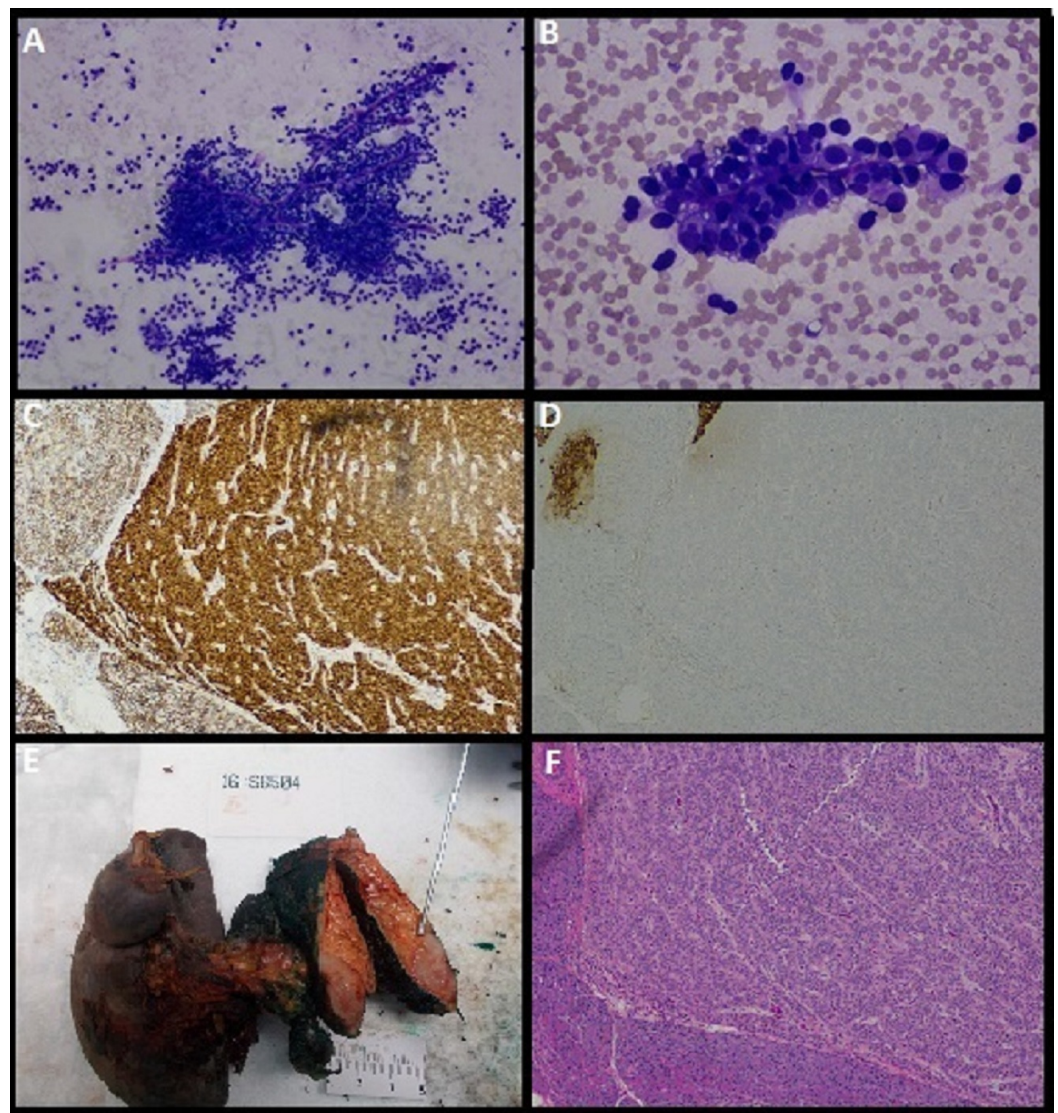

FIGURE 3: Pathology

(A and B): Cytology showing neoplastic cells containing finely vacuolated cytoplasm and oval bean shaped nuclei lining hyalinized vascular stalk; (C): Pancreatic tumor cells with positive nuclear staining for beta catenin; (D): Pancreatic tumor cells with negative staining for chromogranin; (E): Gross pathology specimen of the tumor; (F): Histology specimen showing encapsulated neoplastic cells surrounded by normal pancreatic tissue

The patient underwent a robotic assisted en-bloc distal pancreatectomy and splenectomy. There were no intra-abdominal metastases. The patient had an uneventful post-operative recovery and upon further follow-up reported being pain-free.

Discussion

Solid pseudopapillary neoplasms were first described in 1959 in a series of three cases by Frantz. Ten years later, Hamoudi, et al. reported the characteristic features of pancreatic SPNs on electron microscopy [3]. These rare tumors constitute around one to two percent of all pancreatic neoplasms [1-2], but with the advancements in imaging and procedural modalities, they are becoming increasingly reported. In one of the largest case series, Papavradimis, et al. described a tenfold increased prevalence among females with a mean age of 22 years [1].

Pancreatic SPNs tend to be slowly growing tumors and the majority of patients are asymptomatic [4]. When symptomatic, the most commonly reported complaint is the diffuse nonspecific abdominal pain [5]. Vomiting and early satiety develop later in the course of the disease with enlargement of the tumor causing a mass effect. Our patient had intermittent, vague abdominal pain with anorexia for almost two years before the tumor was detected.

The initial diagnosis of pancreatic SPNs relies mostly on imaging as there are no specific tumor markers for this entity. CT scan has a good sensitivity rate in detecting these tumors [6]. The presence of an SPN is highly suggested when certain pathognomonic features are identified on CT scan [7]: well-defined, encapsulated mass with areas of central calcification, necrosis or hemorrhage. In contrast to other pancreatic tumors, SPNs tend to have similar peripheral enhancement with the surrounding pancreatic parenchyma during both arterial and venous phases. Some experts recommend using magnetic resonance imaging (MRI) as these tumors have some characteristic properties [8] that can differentiate them from other pancreatic tumors: heterogeneous high signal intensity on T2 and an early peripheral heterogeneous enhancement on dynamic imaging.

Once the diagnosis is suggested by imaging, preoperative histological identification can be done by fine needle aspiration with up to 70% sensitivity and specificity [4-5]. The retrieved cells are usually ovoid or polygonal in shape with typical small central nuclei and abundant cytoplasm [9]. In fact, more than 90% of these tumors stain positive for Vimentin, enolase, alpha1 antitrypsin, alpha1 antichymotrypsin [10], beta-catenin and negative for E-cadherin, chromogranin, and CK19. In our case, fine needle aspiration revealed cells with abundant cytoplasm and oval bean-shaped nuclei, staining positive for beta-catenin, Vimentin, CD10, CD56, Ck7, Cyclin D1, and negative for chromogranin, E-Cadherin.

The mainstay of therapy is surgical resection. En bloc resection of the tumor with clear margins provides a high cure rate with an excellent overall survival. The presence of lymphovascular or capsular invasion, local extension, lymph node involvement and liver metastases is associated with a poor outcome. Nevertheless, the long-term survival remains high compared to adenocarcinomas with similar features and thus surgical resection is still recommended for SPNs with poor prognostic features.

The use of chemotherapy in SPNs is not well studied. Some case series suggested administering systemic chemotherapy for patients with poor prognostic features or metastatic disease but the evidence behind this recommendation is lacking. Certain reports described using gemcitabine prior to surgical resection to achieve shrinkage of the tumor size.

Conclusions

Despite the increasing number of SPNs detected incidentally by imaging, these tumors remain rare and the presentation of individual cases can be unique and challenging. Hence, it is essential to keep a high index of suspicion for this entity when treating a young female with non-specific abdominal pain and evidence of a pancreatic lesion. It is crucial to distinguish SPNs from other pancreatic tumors because these neoplasms have a high cure rate and excellent long-term survival following surgical resection even in the presence of poor prognosticators.

Additional Information

Disclosures

Human subjects: Consent was obtained by all participants in this study. Informed consent obtained. **Conflicts of interest:** In compliance with the ICMJE uniform disclosure form, all

authors declare the following: **Payment/services info:** All authors have declared that no financial support was received from any organization for the submitted work. **Financial relationships:** All authors have declared that they have no financial relationships at present or within the previous three years with any organizations that might have an interest in the submitted work. **Other relationships:** All authors have declared that there are no other relationships or activities that could appear to have influenced the submitted work.

References

1. Papavramidis T, Papavramidis S: Solid-pseudopapillary tumors of the pancreas: review of 718 patients reported in English literature. *J Am Coll Surg*. 2005, 200:965–972. [10.1016/j.jamcollsurg.2005.02.011](https://doi.org/10.1016/j.jamcollsurg.2005.02.011)
2. De Castro SM, Singhal D, Aronson DC, et al.: Management of solid-pseudopapillary neoplasms of the pancreas: a comparison with standard pancreatic neoplasms. *World J Surg*. 2007, 31:1130–1135. [10.1007/s00268-006-0214-2](https://doi.org/10.1007/s00268-006-0214-2)
3. Hamoudi AB, Misugi K, Grosfeld JL, et al.: Papillary epithelial neoplasm of pancreas in a child. Report of a case with electron microscopy. *Cancer*. 1970, 26:1126–1134. [10.1002/1097-0142\(197011\)26:5<1126::AID-CNCR2820260524>3.0.CO;2-K](https://doi.org/10.1002/1097-0142(197011)26:5<1126::AID-CNCR2820260524>3.0.CO;2-K)
4. Crawford BE: Solid and papillary epithelial neoplasm of the pancreas, diagnosis by cytology. *South Med J*. 1998, 91:973–977.
5. Reddy S, Cameron JL, Scudiere J, et al.: Surgical management of solid-pseudopapillary neoplasms of the pancreas (Franz or Hamoudi tumors): a large single-institutional series. *J Am Coll Surg*. 2009, 208:950–957. [10.1016/j.jamcollsurg.2009.01.044](https://doi.org/10.1016/j.jamcollsurg.2009.01.044)
6. Procacci C, Graziani R, Bicego E, et al.: Papillary cystic neoplasm of the pancreas: radiological findings. *Abdom Imaging*. 1995, 20:554–558. [10.1007/BF01256710](https://doi.org/10.1007/BF01256710)
7. Wang Y, Miller FH, Chen ZE: Diffusion-weighted MR imaging of solid and cystic lesions of the pancreas. *Radiographics*. 2011, 31:10.1148/rg.313105174
8. Cantisani V, Morteale KJ, Levy A, et al.: MR imaging features of solid pseudopapillary tumor of the pancreas in adult and pediatric patients. *Am J Roentgenol*. 2003, 181:395–401. [10.2214/ajr.181.2.1810395](https://doi.org/10.2214/ajr.181.2.1810395)
9. Jhala N, Siegal GP, Jhala D: Large, clear cytoplasmic vacuolation: an under-recognized cytologic clue to distinguish solid pseudopapillary neoplasms of the pancreas from pancreatic endocrine neoplasms on fine-needle aspiration. *Cancer Cytopathol*. 2008, 114:249–254. [10.1002/cncr.23595](https://doi.org/10.1002/cncr.23595)
10. Lai HW, Su CH, Li AF, et al.: Malignant solid and pseudopapillary tumor of the pancreas--clinicohistological, immunohistochemical, and flow cytometric evaluation. *Hepatogastroenterology*. 2006, 53:291–295.