

# Post-Transfusion Purpura: A Case Report of an Underdiagnosed Phenomenon

Hind Rafei <sup>1</sup>, Raza Yunus <sup>1</sup>, Samah Nassereddine <sup>1</sup>

1. Department of Internal Medicine, The George Washington University

✉ **Corresponding author:** Hind Rafei, hindrafei@gmail.com

Disclosures can be found in Additional Information at the end of the article

---

## Abstract

Post-transfusion purpura is a rare transfusion-related complication that often goes undiagnosed. It is due to alloimmunization against platelet antigens which leads to acute profound thrombocytopenia following the transfusion of any platelet-containing product (red blood cells or platelets). It is commonly seen in multiparous women. Here, we report a case of post-transfusion purpura in a 56-year-old multiparous woman who developed acute thrombocytopenia seven days following a packed red blood cell transfusion. We will discuss the clinical presentation, diagnosis, workup and treatment of this rare disease. It is important to recognize this entity separately and to include it in the differential diagnosis of acute thrombocytopenia after a recent blood transfusion. Treatment for this condition consists of intravenous immunoglobulins, corticosteroids or plasmapheresis.

---

**Categories:** Internal Medicine, Pathology, Miscellaneous

**Keywords:** post-transfusion purpura, transfusion reaction, thrombocytopenia, platelet count

## Introduction

Post-transfusion purpura (PTP) is a rare and delayed transfusion reaction that typically occurs in multiparous women. It occurs after transfusion of any platelet-containing product (red blood cells or platelets) causing acute profound thrombocytopenia [1]. It is caused by alloimmunization against platelet antigens, anti-human platelet antigen-1a (HPA-1a) being the most frequent antibody involved [2]. The diagnosis is made by clinical suspicion combined with serological findings. The presence of alloantibodies to known platelet antigens and the lack of these antigens on the patient's platelets is suggestive of PTP [3]. It is important to recognize this entity separately in order to treat appropriately. We report a case of PTP and discuss the clinical presentation, diagnosis, and management of this rare condition.

## Case Presentation

A 56-year-old multiparous woman with a past medical history of hypertension, gastroesophageal reflux disease (GERD), chronic obstructive pulmonary disease (COPD) and scoliosis presented for elective revision of the spinal hardware. On postoperative day 1, she developed atypical chest pain. A chest computed tomography scan revealed an aortic intramural hematoma with screw abutting the proximal descending thoracic aorta (Figure 1).

Received 02/12/2017

Review began 03/03/2017

Review ended 04/25/2017

Published 05/01/2017

© Copyright 2017

Rafei et al. This is an open access article distributed under the terms of the Creative Commons Attribution License CC-BY 3.0., which permits unrestricted use, distribution, and reproduction in any medium, provided the original author and source are credited.

### How to cite this article

Rafei H, Yunus R, Nassereddine S (May 01, 2017) Post-Transfusion Purpura: A Case Report of an Underdiagnosed Phenomenon. Cureus 9(5): e1207. DOI 10.7759/cureus.1207

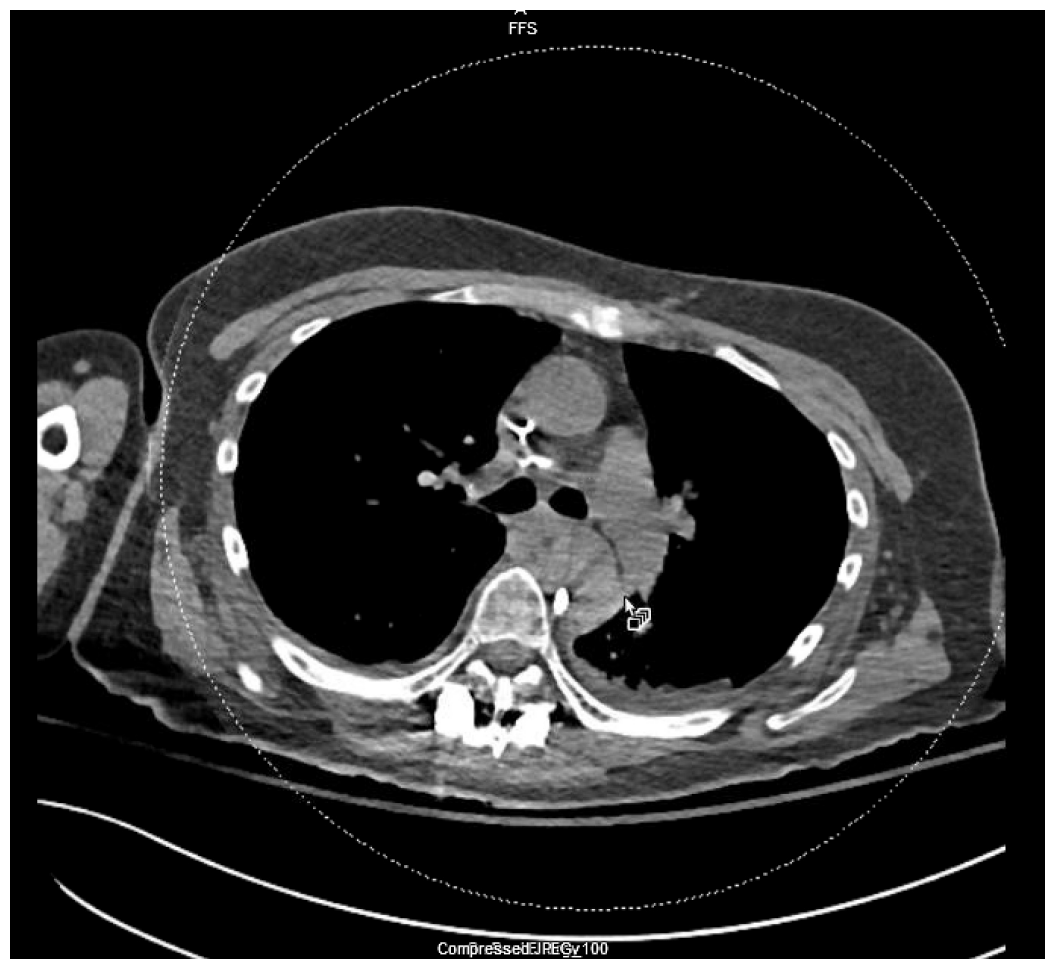

### FIGURE 1: Computed tomography (CT) scan of the chest

An aortic intramural hematoma is demonstrated with screw abutting the proximal descending thoracic aorta.

She was transferred to the intensive care unit (ICU). She underwent thoracic endovascular aortic repair (TEVAR) with aortic graft stent placement. She received 5,000 units of unfractionated heparin during this procedure and three units of packed red blood cells after the procedure. The day following the procedure, the ICU team started the patient on low-molecular-weight heparin for deep venous thrombosis prophylaxis. Seven days after the procedure, her complete blood counts showed an acute drop in platelet count from 193,000/mcL to 49,000/mcL in 24 hours. On vital signs, she had a heart rate in the 90s. She required three liters of oxygen by nasal cannula to maintain adequate oxygen saturation. On the physical exam, she had diffuse wheezes over all lung fields. Her skin exam was significant for scattered ecchymoses over her bilateral upper extremities with no petechiae. Her complete blood count revealed a platelet count of 49,000/mcL and a hemoglobin level of 9.3 gm/dL. The day prior, her platelet count was 193,000/mcL and her hemoglobin level was 10.7 gm/dL. At the time of the acute drop in the platelet count, the kidney function and electrolytes were within normal limits. Her liver function tests were significant for an elevated aspartate aminotransferase (AST) to 84 units/L and alanine aminotransferase (ALT) to 96 units/L. Coagulation studies were as follows: international normalized ratio (INR) = 1.24, prothrombin time (PT) = 15.6 seconds, partial thromboplastin time (PTT) = 36 seconds, D-dimer = 4.96 mcg/mL, and fibrinogen = 718 mg/dL. Lactate dehydrogenase (LDH) was 1158 units/L (Table 1).

| General hematology             |              |                         |
|--------------------------------|--------------|-------------------------|
| WBC                            | 7,040/mcL    | (4,500-11,000/mcL)      |
| Hemoglobin                     | 9.3 gm/dL    | (12-15.5 gm/dL)         |
| Hematocrit                     | 28.9%        | (34.9-44.5%)            |
| Platelets                      | 49,000/mcL   | (150,000-450,000/mcL)   |
| General chemistry              |              |                         |
| Sodium                         | 138 mEq/L    | (135-145 mEq/L)         |
| Potassium                      | 3.7 mEq/L    | (3.5-5 mEq/L)           |
| Chloride                       | 99 mEq/L     | (96-106 mEq/L)          |
| Bicarbonate                    | 29 mEq/L     | (23-30 mEq/L)           |
| Blood urea nitrogen            | 13 mg/dL     | (7-20 mg/dL)            |
| Creatinine                     | 0.7 mg/dL    | (0.5-1.1 mg/dL)         |
| Total bilirubin                | 0.6 mg/dL    | (0.3-1 mg/dL)           |
| Direct bilirubin               | 0.0 mg/dL    | (0.1-0.3 mg/dL)         |
| Indirect bilirubin             | 0.2 mg/dL    | (0.2-0.7 mg/dL)         |
| Alkaline phosphatase           | 115 U/L      | (44-147 U/L)            |
| Aspartate transaminase         | 84 U/L       | (10-40 U/L)             |
| Alanine transaminase           | 96 U/L       | (7-56 U/L)              |
| Lactate dehydrogenase          | 1,158 U/L    | (140-280 U/L)           |
| Coagulation                    |              |                         |
| Prothrombin time               | 15.6 seconds | (11-13.5 seconds)       |
| International normalized ratio | 1.24         | (0.8-1.1)               |
| Partial thromboplastin time    | 36 seconds   | (25-35 seconds)         |
| Fibrinogen                     | 718 mg/dL    | (150-400 mg/dL)         |
| D-dimer                        | 4.96 mcg/mL  | (less than 0.38 mcg/mL) |

**TABLE 1: Laboratory findings on day seven following thoracic endovascular aortic repair (TEVAR)**

The platelet count continued to trend down until reaching 5,000/mcL over the course of the following 48 hours (Figure 2). The hemoglobin and the other laboratory studies remained

stable.

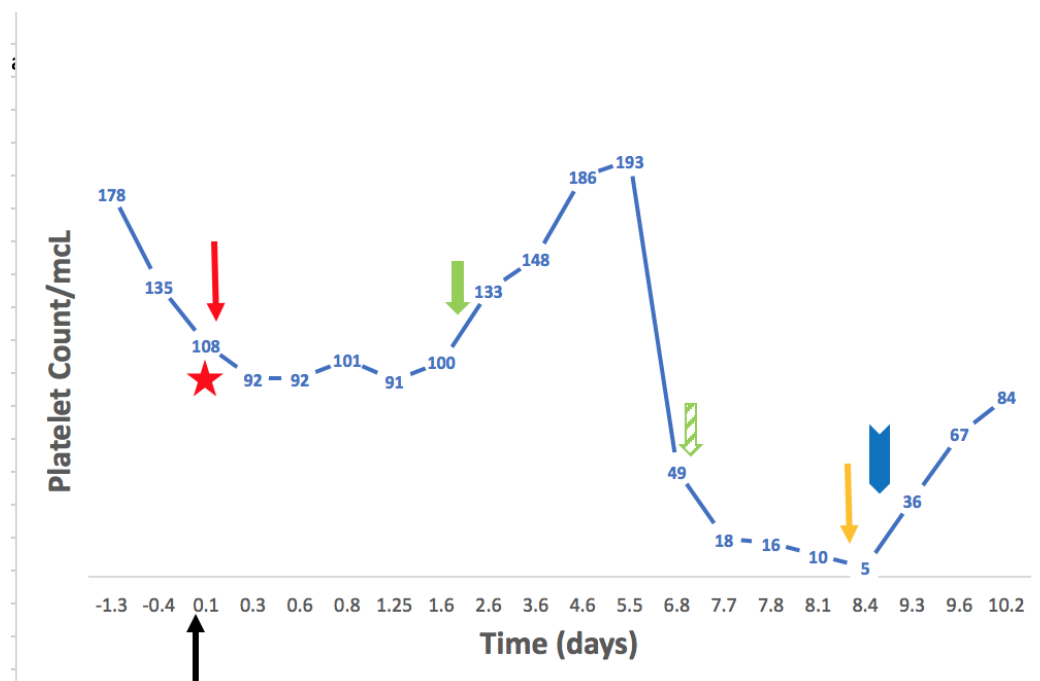

**FIGURE 2: Evolution of platelet count with time**

Time zero corresponds to the thoracic endovascular aortic repair (TEVAR) (black arrow). The star corresponds to the administration of 5,000 units of unfractionated heparin during the procedure. The red arrow corresponds to the transfusion of three units of packed red blood cells immediately after the procedure. The solid green arrow corresponds to the initiation of low-molecular-weight heparin for deep venous thrombosis prophylaxis. The dashed green arrow corresponds to the stop of low-molecular-weight heparin. The orange arrow corresponds to the transfusion of two units of platelets. The blue arrow corresponds to the initiation of intravenous immunoglobulins therapy.

The differential diagnosis included: heparin induced thrombocytopenia (HIT), PTP, disseminated intravascular coagulation (DIC), medication-induced thrombocytopenia, thrombotic thrombocytopenic purpura (TTP), and post-TEVAR thrombocytopenia. The medications were reviewed. There were no agents known to be associated with thrombocytopenia. DIC was unlikely due to the lack of other associated clinical and laboratory findings (the absence of schistocytes on peripheral smear and the absence of fibrinogen consumption). Concerning post-TEVAR thrombocytopenia, the platelet count did drop immediately after the procedure from 135,000/mcL prior to the TEVAR to a nadir of 91,000/mcL in the 24 hours following the procedure. This initial drop was thought to be associated with the procedure itself. However, the platelet count recovered again to reach 193,000/mcL in six days following the procedure. Hence, the drop seven days after was thought to be less likely due to post-TEVAR thrombocytopenia. PTP was favored due to the typical timing of the platelet transfusion and onset of thrombocytopenia, as well as the severity of thrombocytopenia. Supportive care with platelet transfusion was instituted. The patient was started on intravenous immunoglobulins (IVIg) 400 mg/Kg of body weight and anticoagulation was held. The patient improved; the platelet counts increased to 84,000/mcL in 48 hours. The treatment was continued for five days. Heparin-induced antibodies as well as serotonin-release assay (SRA) results were negative. Human platelet antigen (HPA-1a) was absent suggesting that PTP is likely the underlying etiology of thrombocytopenia. The drop in the platelet count can also be explained by a passive antibody transfer from a previously sensitized donor. However, the

timing from platelet transfusion to the onset of thrombocytopenia suggested that the patient might have developed HPA-1a antibodies when exposed to platelets carrying the HPA-1a antigen.

## Discussion

PTP was first described in 1961 by Shulman, et al. [4] as profound and acute thrombocytopenia that usually occurs five to 10 days after a blood transfusion. The incidence, as reported in the literature, varies between 1:50,000 to 1:100,000 transfusions [5]. PTP occurs because of complement fixation of platelets if they carry a specific antigen [4]. The antigen most commonly involved is HPA-1a [2]. Initially, the patient's platelets that lack this antigen, get immunized when exposed to blood products containing this antigen. When exposed to blood products containing HPA-1a positive platelets again, immune complexes form and lead to thrombocytopenia. This explains the fact that this entity is more commonly seen in multiparous women who were exposed to fetal HPA-1a positive platelets [6]. Other antigens that mediate PTP have been described. HPA-1b, HPA-3a, HPA-3b and HPA-4b antibodies have all been reported in case reports either singly or in combination as the culprit antibodies [5].

The diagnosis of PTP is based on certain serologic findings. These include the presence of circulating alloantibodies to common platelet antigens and the absence of the corresponding antigens on the patient's own platelets [3]. PTP is an immunologically-mediated phenomenon where immune complexes form leading to thrombocytopenia. The diagnosis of PTP might be challenging, especially that other immune-mediated entities leading to thrombocytopenia such as immune thrombocytopenic purpura (ITP) share similar peripheral blood smear and bone marrow aspirate and biopsy findings. A meticulous review of medications can help rule in or out drug-induced thrombocytopenia. Discontinuing a recently initiated medication that is historically associated with thrombocytopenia is essential. However, a history of blood product transfusion seven to 10 days prior to the development of thrombocytopenia should strongly suggest PTP [7]. PTP is a life-threatening condition that should be suspected early. While the serologic tests are not always readily available at the time of presentation, a high clinical suspicion should prompt immediate treatment.

Treatment of PTP includes IVIg, corticosteroids or plasmapheresis [8]. The first-line therapy is IVIg in high doses consisting of 400 to 500 mg/Kg per day usually for five days. For severe thrombocytopenia, a higher dose can be given (1 g/Kg per day) for two days. The platelet count usually starts to exceed 100,000/mcL about four days from the initiation of the treatment [9]. Platelet transfusion is generally not effective [9]. When needed, HPA-1a-negative patients should be transfused with HPA-1a-negative blood products. If not available, red blood cell washing to remove contaminating HPA-1a-positive platelets can be attempted [9]. Recurrence of PTP has been previously reported in the literature. Subsequent transfusions for patients with prior PTP should utilize an antigen-negative blood product or autologous blood [10].

## Conclusions

PTP should be on the differential diagnosis for severe thrombocytopenia that occurs about a week after blood transfusion. The typical patient is a middle-aged multiparous woman, as previous pregnancy with or without transfusion constitutes a culprit for exposure to platelet antigens. Diagnosis is confirmed by the hematological findings and platelet serologies. It is crucial to correctly identify this condition as it has a particular treatment consisting of plasmapheresis, IVIg or corticosteroids.

## Additional Information

### Disclosures

**Human subjects:** Consent was obtained by all participants in this study. **Conflicts of interest:** In compliance with the ICMJE uniform disclosure form, all authors declare the following: **Payment/services info:** All authors have declared that no financial support was received from any organization for the submitted work. **Financial relationships:** All authors have declared that they have no financial relationships at present or within the previous three years with any organizations that might have an interest in the submitted work. **Other relationships:** All authors have declared that there are no other relationships or activities that could appear to have influenced the submitted work.

## References

1. Shaz BH, Hillyer CD, Roshal M, et al.: Transfusion Medicine and Hemostasis: Clinical and Laboratory Aspects. Elsevier, Newnes; 2013.
2. Kaplan C: Post-transfusion purpura. *Transfus Altern Transfus Med.* 2002, 4:26-28. [10.1111/j.1778-428X.2002.tb00063.x](https://doi.org/10.1111/j.1778-428X.2002.tb00063.x)
3. Legler TJ, Kohler M, Mayr WR, et al.: Genotyping of the human platelet antigen systems 1 through 5 by multiplex polymerase chain reaction and ligation-based typing. *Transfusion.* 1996, 36:426–431. [10.1046/j.1537-2995.1996.36596282586.x](https://doi.org/10.1046/j.1537-2995.1996.36596282586.x)
4. Shulman NR, Aster RH, Leitner A, et al.: Immunoreactions involving platelets. V. Post-transfusion purpura due to a complement-fixing antibody against a genetically controlled platelet antigen. A proposed mechanism for thrombocytopenia and its relevance in “autoimmunity”. *J Clin Invest.* 1961, 40:1597. [10.1172/JCI104383](https://doi.org/10.1172/JCI104383)
5. Arewa OP, Nahiriak S, Clarke G: Anti-HPA-1b mediated posttransfusion purpura: a case report. *Case Rep Med.* 2013, 2013:3. [10.1155/2013/568364](https://doi.org/10.1155/2013/568364)
6. Waters AH: Post-transfusion purpura. *Blood Reviews.* 1989, 3:83–87. [10.1016/0268-960X\(89\)90002-7](https://doi.org/10.1016/0268-960X(89)90002-7)
7. Lubenow N, Eichler P, Albrecht D, et al.: Very low platelet counts in post-transfusion purpura falsely diagnosed as heparin-induced thrombocytopenia: report of four cases and review of literature. *Thromb Res.* 2000, 100:115–125. [10.1016/S0049-3848\(00\)00311-X](https://doi.org/10.1016/S0049-3848(00)00311-X)
8. Mueller-Eckhardt C, Kiefel V: High-dose IgG for post-transfusion purpura-revisited. *Blut.* 1988, 57:163–167. [10.1007/BF00319544](https://doi.org/10.1007/BF00319544)
9. Denomme G, Horwood P, Xu W, et al.: A simple and rapid competitive enzyme-linked immunosorbent assay to identify HPA-1a (PIA1)-negative donor platelet units. *Transfusion.* 1996, 36:805–808. [10.1046/j.1537-2995.1996.36996420758.x](https://doi.org/10.1046/j.1537-2995.1996.36996420758.x)
10. Godeau B, Fromont P, Bettaieb A, et al.: Relapse of posttransfusion purpura after transfusion with frozen-thawed red cells. *Transfusion.* 1991, 31:189–190. [10.1046/j.1537-2995.1991.31291142955.x](https://doi.org/10.1046/j.1537-2995.1991.31291142955.x)