

Mesenteric Lymphadenitis Due to COVID-19 in an Adult

Haris Iftikhar ¹, Mavia Najam ², Mujeeb U. Rehman ¹

1. Emergency Medicine, Hamad Medical Corporation, Doha, QAT 2. Medicine, Nishtar Medical University, Multan, PAK

Corresponding author: Haris Iftikhar, haris.ifti@gmail.com

Abstract

Coronavirus disease 2019 (COVID-19) is an infectious disease that can present with a wide range of symptoms. Abdominal pain is less common than other symptoms but is more frequent among patients with severe disease. Various abdominal imaging findings are described in the literature for children and adults with COVID-19 infection. Mesenteric lymphadenopathy is reported in pediatric patients with COVID-19 gastrointestinal infection. It is very rarely reported in the adult population.

We report a case of an adult male with multiple risk factors, who presented with severe abdominal pain and tenderness in the right inguinal fossa. He was evaluated for differential diagnosis of acute appendicitis, renal colic, diabetic ketoacidosis (DKA), and COVID-19. His investigations showed normal laboratory tests and a normal chest radiograph. His CT abdomen showed a normal appendix and multiple prominent mesenteric lymph nodes. His COVID-19 PCR was positive. He was discharged after pain relief with home isolation instructions and symptomatic management.

Our case represents an atypical clinical presentation of COVID-19 infection in many ways. His laboratory investigations were not suggestive of COVID-19. Our patient's abdominal imaging findings represent a rare association of COVID-19 with mesenteric lymphadenitis in adults. The clinical course of our patient was smooth after discharge and he did not develop any complications of COVID-19 despite multiple risk factors. Our case reminds the significance of keeping broad diagnostic differentials in the emergency department. Although mesenteric lymphadenitis is often a self-limiting condition affecting children and young adults, it is the most frequent alternative diagnosis of acute appendicitis and intussusception. Mesenteric lymphadenitis can be the sole atypical presentation of COVID-19 in adults. Atypical presentations are not uncommon due to the scarcity of data on this evolving disease.

Categories: Emergency Medicine, General Surgery, Infectious Disease

Keywords: acute appendicitis, acute abdomen, mesenteric lymphadenitis, covid- 19, sars-cov-2

Introduction

Coronavirus disease 2019 (COVID-19) is an infectious disease caused by a positive-sense single-stranded genomic RNA virus. COVID-19 may be asymptomatic or it can cause a wide range of symptoms and life-threatening sepsis [1]. Common symptoms include fever, dry cough, shortness of breath, fatigue, myalgias, nausea/vomiting or diarrhea, headache, weakness, rhinorrhea, Anosmia, and ageusia [2-3]. Abdominal pain is found at a lower rate than other symptoms but is more frequent among patients with severe disease [2]. Mesenteric lymphadenopathy on abdominal imaging is often an incidental finding and can be a benign condition due to infectious etiology. It is reported in pediatric patients with COVID-19 infection. It is very rarely reported in the adult population. It is named as Jammu and Kashmir sign (JK sign) in one case report [4]. We report a case of an adult male with multiple comorbidities, who presented with mesenteric lymphadenitis as an atypical presentation of COVID-19.

Case Presentation

A 47-year-old male with a past medical history of poorly controlled diabetes, hypertension, and hyperlipidemia presented with severe colicky right lower abdominal pain and subjective fever for two days. He denies radiation of pain, association with nausea or vomiting, change in urinary or bowel movements. He denies sore throat, runny nose, change in smell or taste, fatigue, myalgias, and shortness of breath. He works as a gardener and denies any sick contacts. His home medications include enalapril, atorvastatin, metformin, insulin aspart, and glargine.

Physical exam showed a temperature of 36.8°C, respiratory rate of 17 breaths/minute, BP of 114/77 mmHg, and saturation of 98% on room air. His abdominal examination shows a soft abdomen with tenderness in the right inguinal fossa but no rebound tenderness or signs of peritonitis. His testicular exam was normal. The rest of his systemic examination was also normal. His bedside random glucose was 23.5 mmol/l. He was evaluated for differential diagnosis of acute appendicitis, renal colic, diabetic ketoacidosis (DKA), and COVID-19. He received one liter of normal saline, six units of subcutaneous insulin regular, and one gram of

Review began 06/16/2021

Review ended 06/17/2021

Published 06/24/2021

© Copyright 2021

Iftikhar et al. This is an open access article distributed under the terms of the Creative Commons Attribution License CC-BY 4.0., which permits unrestricted use, distribution, and reproduction in any medium, provided the original author and source are credited.

How to cite this article

Iftikhar H, Najam M, Rehman M U (June 24, 2021) Mesenteric Lymphadenitis Due to COVID-19 in an Adult. Cureus 13(6): e15897. DOI 10.7759/cureus.15897

paracetamol for initial pain relief.

His investigations showed normal complete blood count, comprehensive metabolic panel, C-reactive protein, beta-hydroxybutyrate, D-dimer, ferritin, lactate dehydrogenase, lactic acid, lipase, procalcitonin, urine dipstick, and a normal chest radiograph. His CT abdomen showed a normal appendix with no peri-appendiceal fat stranding. There were multiple prominent mesenteric lymph nodes in the ileocolic region with subtle fat stranding, likely to represent mesenteric lymphadenitis (Figures 1, 2). His COVID-19 PCR (nasal and pharyngeal swab) came out to be positive. According to institutional guidelines, he was discharged after pain relief with home isolation instructions and symptomatic management. His follow-up showed he recovered completely without any complications.

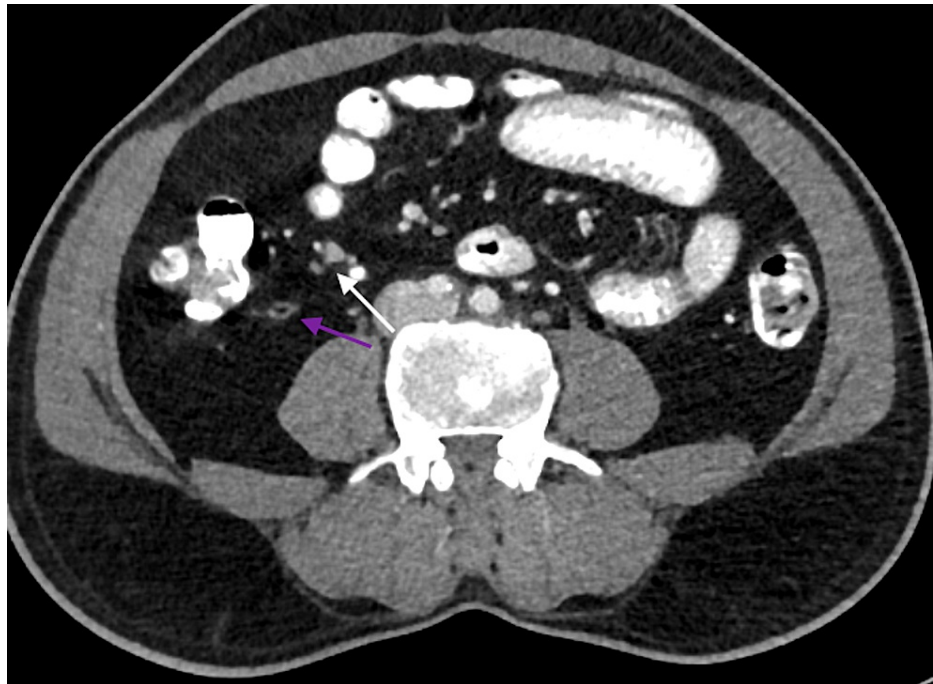

FIGURE 1: Contrast-enhanced CT abdomen axial view showing normal appendix with intraluminal air (purple arrow). The white arrow shows enlarged mesenteric lymph nodes.

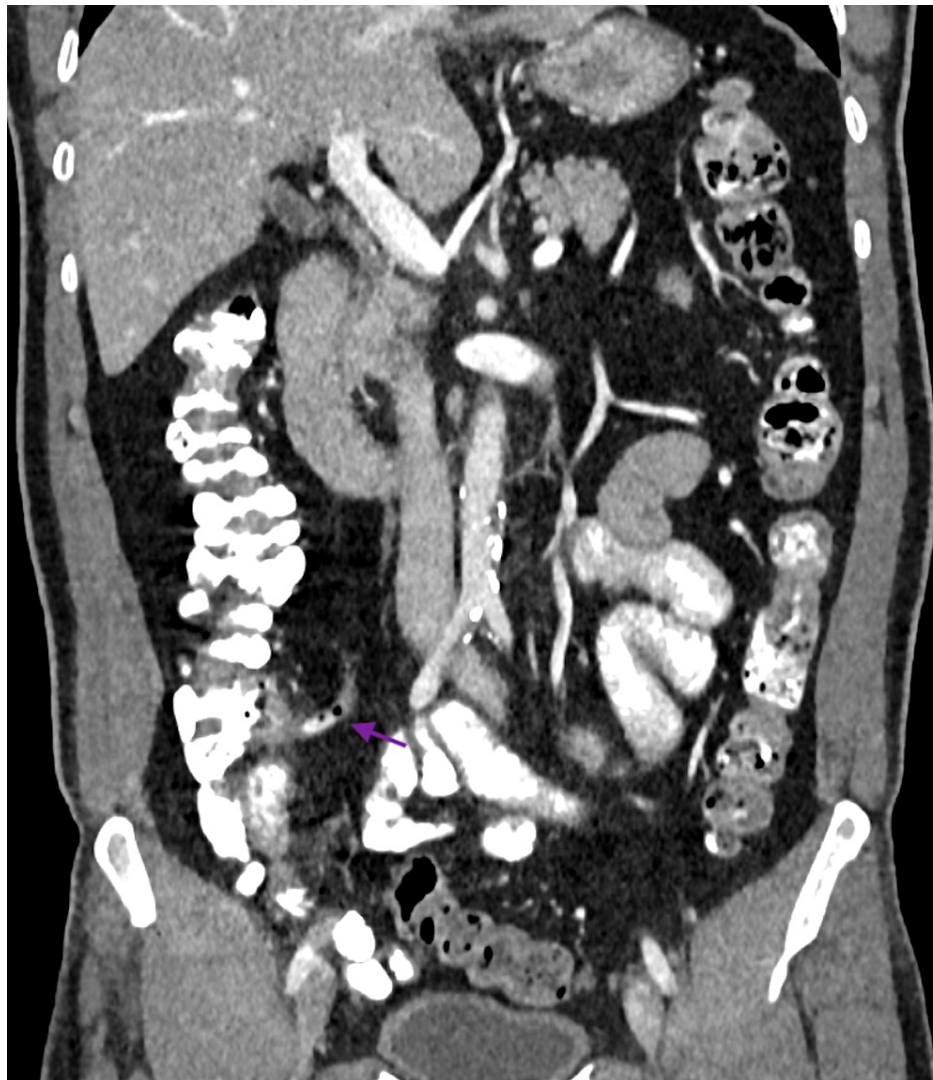

FIGURE 2: Coronal section of contrast-enhanced CT abdomen showing normal appendix (purple arrow) with intraluminal air and contrast.

Discussion

Atypical presentations are possible in COVID-19. Common atypical presentations include asymptomatic patients, CT imaging-negative, and re-detectable positive patients [5]. In one retrospective study in elderly patients with COVID-19, the most common atypical presentations were falls, decreased mobility or generalized weakness, and delirium [6]. Our case represents an atypical and unique clinical presentation of COVID-19 infection in many ways. His laboratory investigations were not suggestive of COVID-19. Common laboratory abnormalities in COVID-19 include lymphopenia, elevated inflammatory markers (e.g., erythrocyte sedimentation rate, C-reactive protein, ferritin, tumor necrosis factor- α , IL-1, IL-6), and abnormal coagulation parameters (e.g., prolonged prothrombin time, thrombocytopenia, elevated D-dimer, low fibrinogen) [7]. Our patient's abdominal imaging findings represent a rare association of COVID-19 with mesenteric lymphadenitis in adults. In literature, abdominal ultrasonography in critically ill children with COVID-19 can show mesenteric lymphadenopathy, hepatomegaly, nephromegaly, gallbladder wall edema, ascites, and intestinal inflammation. CT showed fluid-filled small bowel loops, mural thickening of the terminal ileum, diffuse lymphadenopathy, and moderate ascites [8]. The abdominal imaging in adults with COVID-19 showed enteritis or mesenteric ischemia. Patients with mild infectious colitis/enteritis may have bowel wall thickening, mesenteric fat stranding, or a small amount of ascites. Some patients present with small bowel obstruction and pancreatitis [9]. The clinical course of our patient was smooth after discharge and he did not develop any complications of COVID-19 despite multiple risk factors. Common complications reported in the literature include pneumonia, acute respiratory distress syndrome, acute liver injury, cardiac injury, including troponin elevation, acute heart failure, dysrhythmias, and myocarditis; venous and arterial thromboembolic events, acute kidney injury, neurologic manifestations, and shock [1].

Our case reminds the significance of keeping broad diagnostic differentials in the emergency department. In

this COVID era, emergency physicians should keep themselves up-to-date with the possible atypical presentations of this evolving disease. Although mesenteric lymphadenitis is often a self-limiting condition affecting children and young adults, it is the most frequent alternative diagnosis of acute appendicitis and intussusception. Abdominal pain in this condition usually disappears in 2-3 weeks. Supportive care with hydration and pain relief is the mainstay of treatment. Patients can be discharged home after explaining the diagnosis and reassurance [10].

Conclusions

Mesenteric lymphadenitis, a benign self-limiting condition in children, can be the sole atypical presentation of COVID-19 in adults. Atypical presentations are not uncommon due to the scarcity of data on this evolving disease. Emergency physicians should keep broad differential diagnoses so that appropriate investigations can be done.

Additional Information

Disclosures

Human subjects: Consent was obtained or waived by all participants in this study. **Conflicts of interest:** In compliance with the ICMJE uniform disclosure form, all authors declare the following: **Payment/services info:** All authors have declared that no financial support was received from any organization for the submitted work. **Financial relationships:** All authors have declared that they have no financial relationships at present or within the previous three years with any organizations that might have an interest in the submitted work. **Other relationships:** All authors have declared that there are no other relationships or activities that could appear to have influenced the submitted work.

Acknowledgements

We thank Dr. Usman Nabi for providing support in selecting the CT scan images of the patient.

References

1. Wiersinga WJ, Rhodes A, Cheng AC, Peacock SJ, Prescott HC: Pathophysiology, transmission, diagnosis, and treatment of coronavirus disease 2019 (COVID-19): a review. *JAMA*. 2020, 324:782-793. [10.1001/jama.2020.12839](https://doi.org/10.1001/jama.2020.12839)
2. Mao R, Qiu Y, He JS, et al.: Manifestations and prognosis of gastrointestinal and liver involvement in patients with COVID-19: a systematic review and meta-analysis. *Lancet Gastroenterol Hepatol*. 2020, 5:667-678. [10.1016/S2468-1253\(20\)30126-6](https://doi.org/10.1016/S2468-1253(20)30126-6)
3. Spinato G, Fabbris C, Polesel J, Cazzador D, Borsetto D, Hopkins C, Boscolo-Rizzo P: Alterations in smell or taste in mildly symptomatic outpatients with SARS-CoV-2 infection. *JAMA*. 2020, 323:2089-2090. [10.1001/jama.2020.6771](https://doi.org/10.1001/jama.2020.6771)
4. Noda S, Ma J, Romberg EK, Hernandez RE, Ferguson MR: Severe COVID-19 initially presenting as mesenteric adenopathy. *Pediatr Radiol*. 2021, 51:140-143. [10.1007/s00247-020-04789-9](https://doi.org/10.1007/s00247-020-04789-9)
5. Yang Z, Chen X, Huang R, et al.: Atypical presentations of coronavirus disease 2019 (COVID-19) from onset to readmission. *BMC Infect Dis*. 2021, 21:127. [10.1186/s12879-020-05751-8](https://doi.org/10.1186/s12879-020-05751-8)
6. Gan JM, Kho J, Akhunbay-Fudge M, et al.: Atypical presentation of COVID-19 in hospitalised older adults. *Ir J Med Sci*. 2021, 190:469-474. [10.1007/s11845-020-02372-7](https://doi.org/10.1007/s11845-020-02372-7)
7. Levi M, Thachil J, Iba T, Levy JH: Coagulation abnormalities and thrombosis in patients with COVID-19. *Lancet Haematol*. 2020, 7:438-440. [10.1016/S2352-3026\(20\)30145-9](https://doi.org/10.1016/S2352-3026(20)30145-9)
8. Blumfield E, Levin TL, Kurian J, Lee EY, Liszewski MC: Imaging findings in multisystem inflammatory syndrome in children (MIS-C) associated with coronavirus disease (COVID-19). *AJR Am J Roentgenol*. 2021, 216:507-517. [10.2214/AJR.20.24032](https://doi.org/10.2214/AJR.20.24032)
9. Capaccione KM, Yang H, West E, et al.: Pathophysiology and imaging findings of COVID-19 infection: an organ-system based review. *Acad Radiol*. 2021, 28:595-607. [10.1016/j.acra.2021.01.022](https://doi.org/10.1016/j.acra.2021.01.022)
10. Helbling R, Conficconi E, Wyttenbach M, et al.: Acute nonspecific mesenteric lymphadenitis: more than "no need for surgery". *Biomed Res Int*. 2017, 2017:9784565. [10.1155/2017/9784565](https://doi.org/10.1155/2017/9784565)