

Signet Cell in the Brain: A Case Report of Leptomeningeal Carcinomatosis as the Presenting Feature of Gastric Signet Cell Cancer

Saeed Ali ¹, Muhammad Talha Khan ², Evgeny A. Idrisov ³, Aadil Maqsood ⁴, Asad Ur Rahman ⁵, Khalid Abusaada ⁶

1. Internal Medicine, Florida Hospital-Orlando, Orlando, USA 2. Internal Medicine, Khyber Medical College 3. Internal Medicine Residency, Florida Hospital-Orlando 4. Internal Medicine Residency, Florida Hospital Orlando, Orlando, USA 5. Gastroenterology, Cleveland Clinic Florida, Weston, USA 6. Graduate Medical Education, Florida Hospital-Orlando

✉ **Corresponding author:** Saeed Ali, dr.saeedali90@gmail.com

Disclosures can be found in Additional Information at the end of the article

Abstract

Malignant infiltration of pia and arachnoid mater, referred to as leptomeningeal carcinomatosis (LMC), is a rare complication of gastric carcinoma. The most common underlying malignancy in patients with LMC are leukemia, breast cancer, lymphoma, and lung cancer.

We report a case of gastric adenocarcinoma that presented with LMC in the absence of overt gastrointestinal signs or symptoms. A 56-year-old Hispanic woman presented to the hospital with a three-week history of intermittent headaches and visual blurring. An initial brain imaging showed infarction in the distribution of right posterior inferior cerebellar artery (PICA) along with communicating hydrocephalus. She underwent ventriculoperitoneal (VP) shunt placement with improvement in her symptoms. Two months later she presented again with deterioration in her mental status. Imaging studies and cerebrospinal fluid (CSF) analysis confirmed the diagnosis of LMC. Further studies determined the primary tumor to be signet ring cell gastric adenocarcinoma. However, she did not have any preceding gastrointestinal symptoms. In light of the poor prognosis, the patient's family proceeded with comfort care measures.

Our case portrays a rare presentation of gastric adenocarcinoma with LMC without other distant organ metastatic involvement. It also illustrates the occult nature of gastric carcinoma and signifies the importance of neurologic assessment of patients, with or at risk of gastric carcinoma. It also raises a theoretical concern for VP shunt as a potential conduit of malignant cells from the abdomen to the central nervous system, which may serve as an important substrate for future research.

Received 12/13/2016
Review began 02/22/2017
Review ended 03/02/2017
Published 03/07/2017

© Copyright 2017

Ali et al. This is an open access article distributed under the terms of the Creative Commons Attribution License CC-BY 3.0., which permits unrestricted use, distribution, and reproduction in any medium, provided the original author and source are credited.

Categories: Internal Medicine, Gastroenterology, Oncology

Keywords: leptomeningeal carcinomatosis, signet ring cell cancer

Introduction

Malignant infiltration of pia and arachnoid mater, also known as leptomeningeal carcinomatosis (LMC), is a serious complication of certain malignancies. It is characterized by

How to cite this article

Ali S, Khan M, Idrisov E A, et al. (March 07, 2017) Signet Cell in the Brain: A Case Report of Leptomeningeal Carcinomatosis as the Presenting Feature of Gastric Signet Cell Cancer. Cureus 9(3): e1085. DOI 10.7759/cureus.1085

the diffuse spread of cancerous cells to leptomeninges via cerebrospinal fluid [1]. An autopsy study done by Grossman and Krabak revealed that up to five to eight percent of cancer patients may have LMC [2]. A significant proportion of these patients had asymptomatic microscopic disease, and therefore clinical diagnosis was reported in only two to four percent of patients. LMC is frequently detected in patients with leukemia, breast cancer, lymphoma, and lung cancer [2]. However, its incidence is only 0.14–0.24% among all gastric cancers [3]. LMC in gastric cancer can present as part of the initial clinical presentation or during late metastatic disease [1].

We present a case of gastric signet ring adenocarcinoma that was diagnosed as a result of workup for LMC. Informed consent was obtained from the patient for this study.

Case Presentation

A 56-year-old obese Hispanic woman presented to the hospital with a three-week history of intermittent headaches and visual loss. Her past medical history was significant for migraine headache and hypothyroidism.

Upon arrival, her vital signs were blood pressure (BP) of 136/85 mmHg, pulse of 85/minute, and respiratory rate of 15/minute. A complete physical examination including a thorough neurological examination did not show any focal cranial or peripheral neurologic deficit.

Initial laboratory studies revealed hemoglobin of 12.8 g/dL, white cell count of $12 \times 10^3/\mu\text{L}$, and normal levels of serum electrolytes, urea, and creatinine. Magnetic resonance imaging (MRI) and magnetic resonance angiography (MRA) of the brain without contrast were done to rule out acute stroke, and they did not show any acute infarction or hemorrhage. On the second day of admission, she developed sudden deterioration in mental status with confusion, drowsiness, left lateral gaze palsy, and generalized stiffness. This prompted repeat MRI brain with and without contrast that showed infarction in the distribution of right posterior inferior cerebellar artery (PICA) along with communicating hydrocephalus. She was intubated and underwent lateral ventriculostomy placement to relieve the increased intracranial pressure. Cerebrospinal fluid (CSF) analysis was negative for infection while cytology was negative for atypical cells. She subsequently underwent ventriculoperitoneal (VP) shunt placement and was discharged to a rehabilitation facility after she showed clinical improvement.

Two months later, the patient presented again with worsening confusion, headache, nausea, and vomiting. An MRI of the brain with and without contrast revealed supratentorial and infratentorial leptomeningeal enhancement as seen in Figures 1-2. This finding raised concern for metastatic seeding of the meninges from a distant primary site of malignancy.

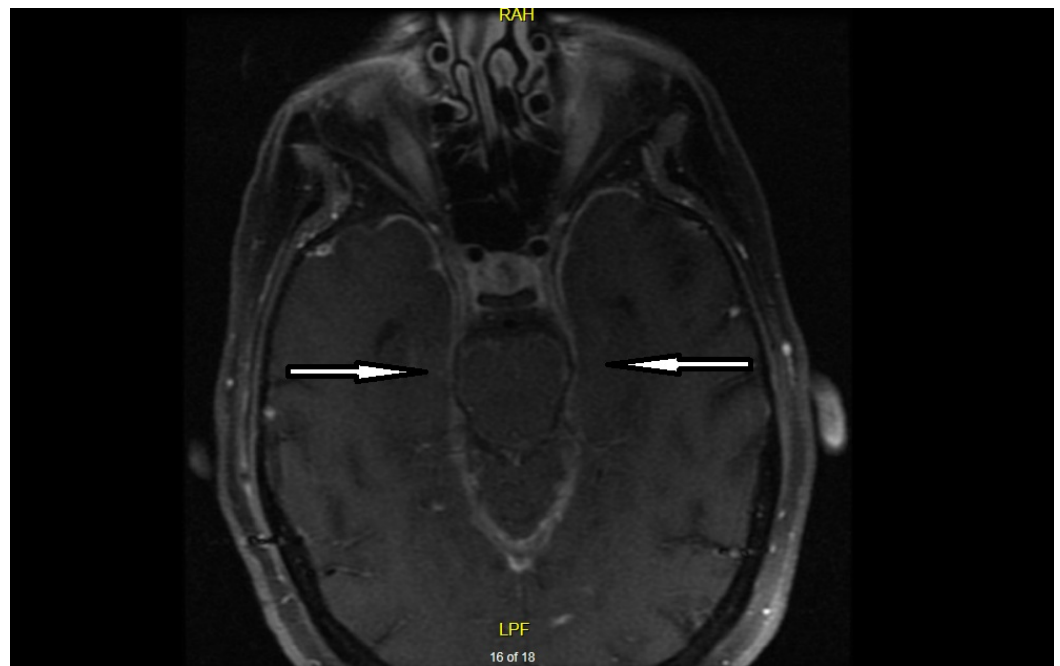

FIGURE 1: MRI of the brain with contrast showing widespread leptomeningeal enhancement (arrows) raising suspicion for leptomeningeal carcinomatosis.

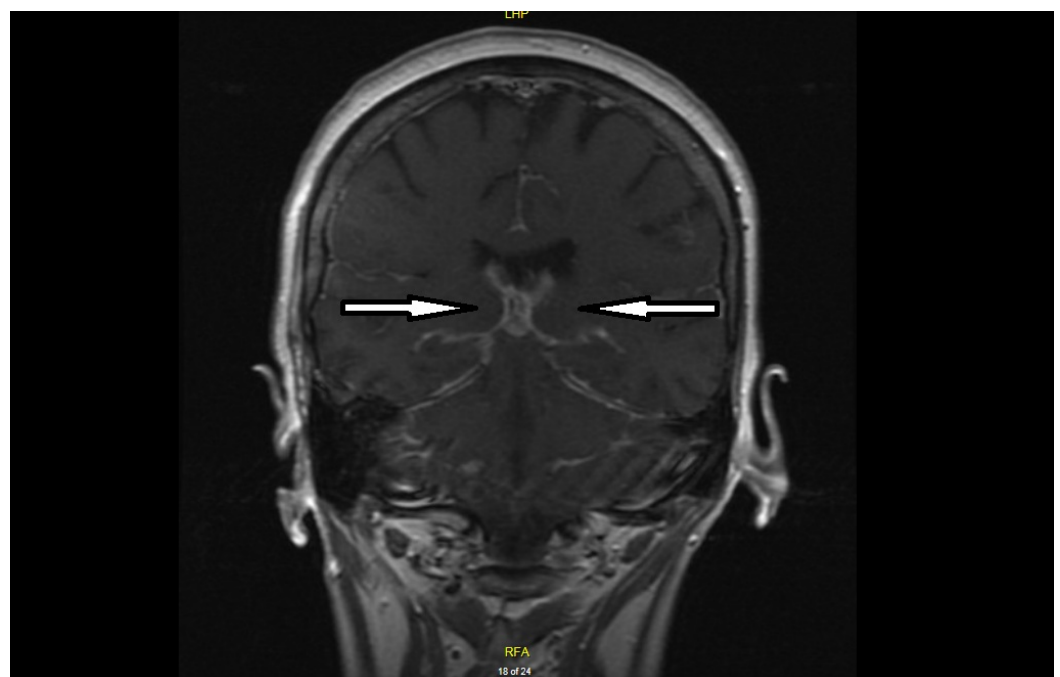

FIGURE 2: MRI of the brain with contrast (coronal section) showing widespread leptomeningeal enhancement (arrows) raising suspicion for leptomeningeal carcinomatosis.

The CSF analysis this time was significant for elevated protein (143 mg/dl), 4500 red blood cells,

and 21 nucleated cells. The CSF cultures were negative for any bacterial or viral infection. The CSF cytology revealed atypical cells concerning for malignancy (Figure 3).

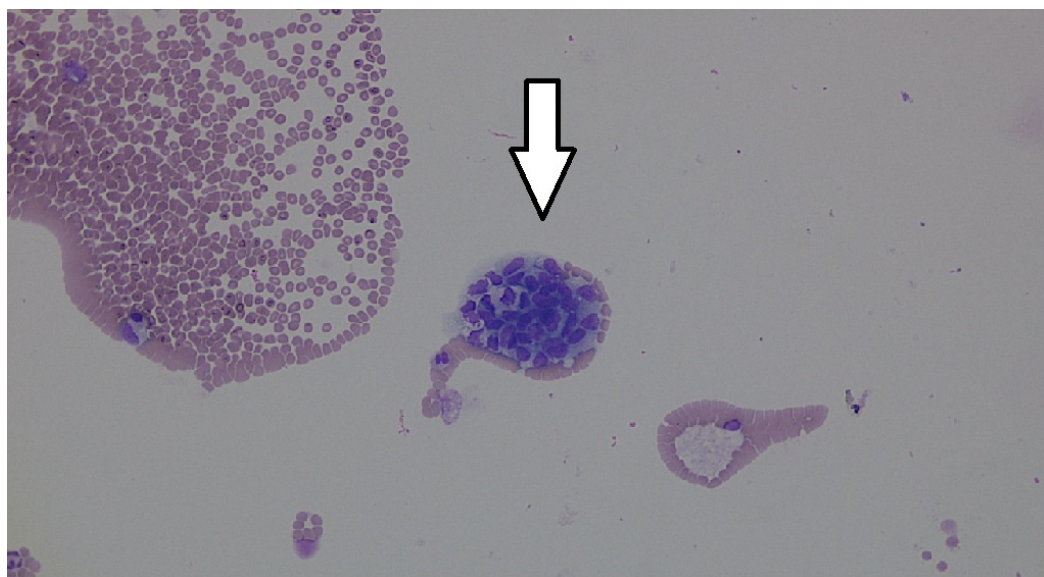

FIGURE 3: Clusters of atypical cells seen in CSF cytology.

An MRI of the cervical, thoracic, and lumbar spine with contrast showed leptomeningeal enhancement that further increased the suspicion for metastatic seeding. The patient did not have any chronic cough, shortness of breath, vaginal bleeding, abdominal pain, or chronic diarrhea that would suggest an obvious focus for underlying malignancy. Computed tomography (CT) imagings of the chest, abdomen, and pelvis with contrast were performed. The CT abdomen showed a thickened gastric lining with surrounding enhancement of the omentum. Based on the CT finding, an upper gastrointestinal (GI) endoscopic examination was done, that revealed a 15 mm pyloric ulcer with raised edges as seen in Figure 4. An endoscopic ultrasound showed diffuse thickening of the gastric wall with an 8 mm lymph node in the gastrohepatic ligament.

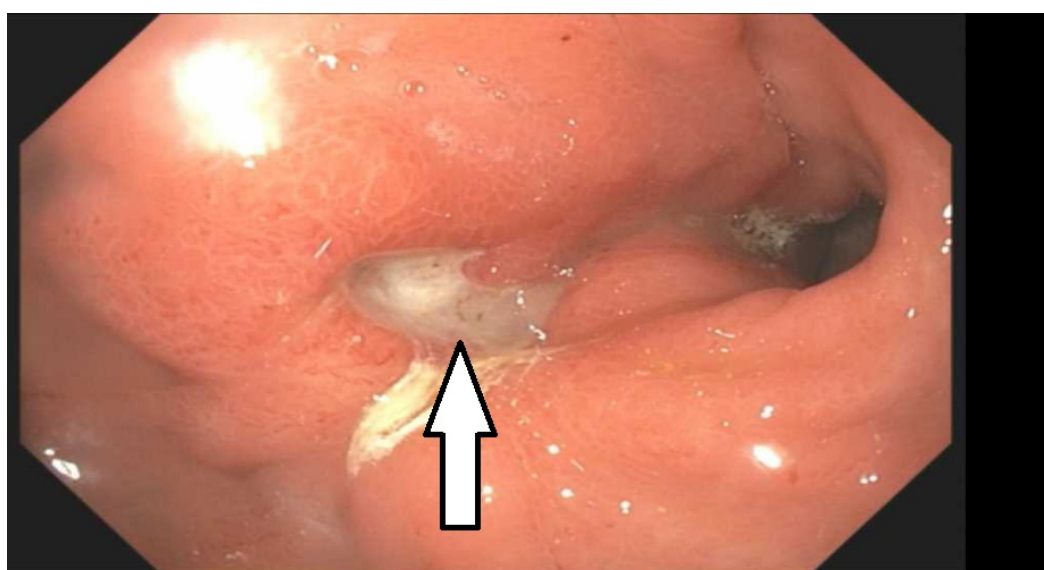

FIGURE 4: Endoscopic appearance of gastric ulcer (arrow).

A biopsy of the ulcer was suggestive of signet ring adenocarcinoma of the stomach (Figure 5).

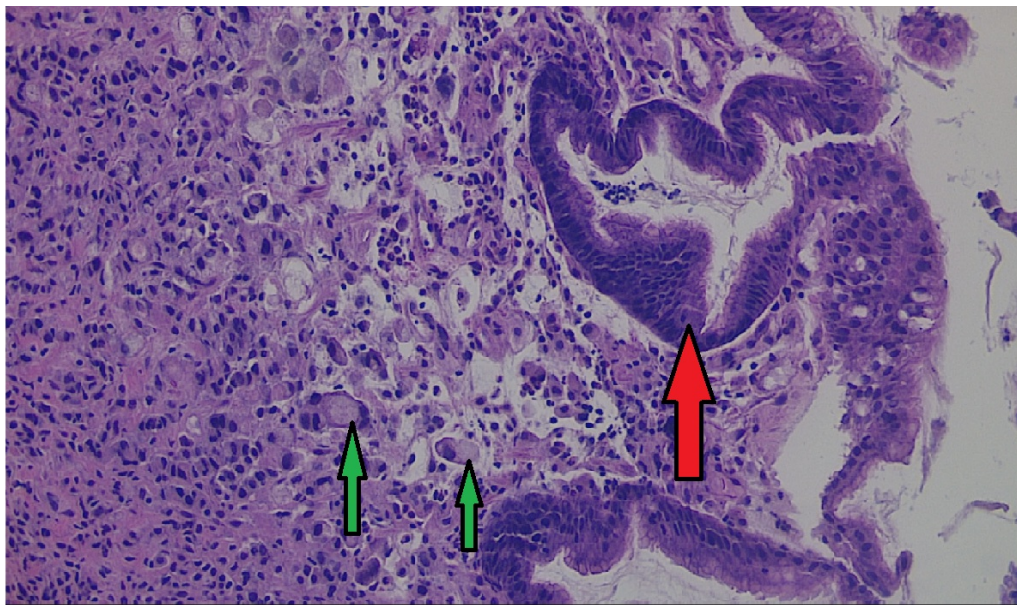

FIGURE 5: H&E staining showing normal gastric surface epithelium (red arrow). In some cells (green arrows) there are large mucin vacuoles in cytoplasm displacing nuclei and creating the characteristic signet ring appearance.

H&E = hematoxylin and eosin.

Given the diffuse leptomeningeal spread and extensive intra-abdominal involvement of the tumor, the overall prognosis was poor. The patient's family opted for palliative and comfort measures only, and the patient was discharged home with hospice care.

Discussion

The overall incidence of LMC for all cancers is reported to be two to four percent but is documented in up to eight percent from autopsy series [2]. Its incidence secondary to gastric carcinoma is approximately 0.14–0.24% [2–3].

LMC is frequently detected in patients with leukemia, breast cancer, lymphoma, and lung cancer. LMC secondary to gastric carcinoma is a very rare complication and in most cases, the histopathological type is signet ring cell carcinoma [4]. LMC usually develops in advanced gastric cancer where it has already metastasized widely to multiple organs including liver, lungs, and bone. The time lapse between diagnosing gastric cancer and development of neurological symptoms suggestive of LMC is approximately 12 months [4]. However, our patient's neurologic symptoms suggestive of the diagnosis of LMC predated the diagnosis of gastric carcinoma.

The mechanism of spread of tumor cells to the leptomeninges is not clear. It is suggested that they can spread via arterial circulation, retrograde flow via Batson's venous plexus, via perineural spaces, perivascular spaces, or lymphatics, and direct infiltration [5]. An intriguing

fact in our patient was the placement of a VP shunt two months prior to the diagnosis of LMC. Whether the shunt could have been a route of spread of malignant cells from the peritoneum to the ventricular lining in the brain remains a question. It was also interesting that the patient did not have any substantial visceral spread of gastric cancer.

LMC can infiltrate cranial and/or spinal nerves, or it also can directly invade the brain or spinal cord leading to obstructive hydrocephalus and multiple neurological deficits. Thus, presentations can be diverse, and include nausea, vomiting, headache, diabetes insipidus, altered mental status, diplopia, facial numbness, hearing loss, loss of visual acuity, weakness of limbs, bowel or bladder dysfunction and a variety of other neurological deficits [4]. Our patient presented with confusion, headache, nausea, and vomiting.

Imaging studies are important for the diagnosis of LMC. The gadolinium-enhanced T1 sequences detect meningeal enhancement on MRI-brain that is characteristic of leptomeningeal disease; however, it is not a specific finding. Infectious and inflammatory conditions may show similar contrast enhancement. The sensitivity of contrast-enhanced MRI brain is reported to be between 65%–75% [6].

The gold standard test to diagnose LMC is CSF cytology. However, multiple samples may need to be obtained to increase its diagnostic yield. The sensitivity of the first CSF sampling is 54%. It increases to 91% with repeated sampling [1]. In our case, the second sample of CSF for cytology was diagnostic. Since the likelihood of detecting malignant cells increases in repeated samplings, one should not hesitate to repeat the test if the initial CSF analysis is negative and the clinical suspicion for LMC is high.

Treatment options in patients with LMC include steroids, radiotherapy, and intrathecal (IT) chemotherapy. The goal of the treatment is to improve neurological status and prolongation of survival. High dose steroids and radiotherapy provide symptomatic relief. There is a paucity of data for the duration of treatment for symptomatic relief. Chemotherapeutic agents for intrathecal chemotherapy include methotrexate (MTX), cytarabine (Ara-C), and thiopeta [1]. The median survival of LMC is around four to six months despite systemic or IT chemotherapy. Similarly, whether intrathecal CSF chemotherapy offers any advantage over systemic treatment has not been proven in randomized trials [3].

In a prospective study, Bokstein, et al. randomized patients with leptomeningeal disease to either radiotherapy, IT chemotherapy and systemic chemotherapy, or radiotherapy and systemic chemotherapy. The study showed that addition of IT chemotherapy did not improve overall survival whereas it increased early treatment-related complications [7].

The efficacy of single agent MTX versus combination MTX/Ara-C in IT chemotherapy has been studied by Kim, et al. They demonstrated improvement in cytology-negative conversion and median overall survival in the combination arm as compared to the MTX arm (38.5% vs. 13.8%, $P = 0.03$) and (18.6 weeks vs. 10.4 weeks, $P = 0.02$) [8]. In the annual American Society of Clinical Oncology meeting in 2009, Oh, et al. presented their data from a retrospective study demonstrating that cytology-negative conversion following IT chemotherapy predicted significantly prolonged survival [9].

Given the poor prognosis, palliative care is important. So far, there is a lack of evidence from randomized trials or observational studies to demonstrate superiority of intrathecal (IT) treatment compared to best palliative care.

Conclusions

Gastric adenocarcinoma is a rare cause of leptomeningeal carcinomatosis. It is even rare to have LMC as a presenting feature of gastric cancer, without any significant abdominal symptoms and spread to other organs. Our case presentation is unique due to the recent placement of a VP shunt in the patient. This would serve as a new avenue of research to evaluate a novel potential route of cancer spread from the visceral organs to the central nervous system. Our case also embodies the occult nature of gastric cancer, and the need to thoroughly assess the neurological status of the patient with or at risk for gastric cancer.

Additional Information

Disclosures

Human subjects: Consent was obtained by all participants in this study. **Conflicts of interest:** In compliance with the ICMJE uniform disclosure form, all authors declare the following:

Payment/services info: All authors have declared that no financial support was received from any organization for the submitted work. **Financial relationships:** All authors have declared that they have no financial relationships at present or within the previous three years with any organizations that might have an interest in the submitted work. **Other relationships:** All authors have declared that there are no other relationships or activities that could appear to have influenced the submitted work.

References

1. Rizvi S, Fateh S, Abbi KK, et al.: Leptomeningeal carcinomatosis as the only manifestation of disease in recurrent gastroesophageal cancers. *Gastrointest Cancer Res.* 2011, 4:68–71.
2. Grossman SA, Krabak MJ: Leptomeningeal carcinomatosis. *Cancer Treat Rev.* 1999, 25:103–119. [10.1053/ctrv.1999.0119](https://doi.org/10.1053/ctrv.1999.0119)
3. Guo J-W, Zhang X-T, Chen X-S, et al.: Leptomeningeal carcinomatosis as the initial manifestation of gastric adenocarcinoma: a case report. *World J Gastroenterol.* 2014, 20:2120–2126. [10.3748/WJG.v20.i8.2120](https://doi.org/10.3748/WJG.v20.i8.2120)
4. Bulut G, Erden A, Karaca B, et al.: Leptomeningeal carcinomatosis of gastric adenocarcinoma. *Turk J Gastroenterol.* 2011, 22:195–8. [10.4318/tjg.2011.0191](https://doi.org/10.4318/tjg.2011.0191)
5. Lee J-L, Kang Y-K, Kim T-W, et al.: Leptomeningeal carcinomatosis in gastric cancer. *J Neurooncol.* 2004, 66:167–74.
6. Lisenko Y, Kumar AJ, Yao J, et al.: Leptomeningeal carcinomatosis originating from gastric cancer: report of eight cases and review of the literature. *Am J Clin Oncol.* 2003, 26:165–70.
7. Bokstein F, Lossos A, Siegal T: Leptomeningeal metastases from solid tumors : a comparison of two prospective series treated with and without intra-cerebrospinal fluid chemotherapy. *Cancer.* 1998, 82:1756–63. [10.1002/\(SICI\)1097-0142\(19980501\)82:9<1764::AID-CNCR24>3.0.CO;2-1](https://doi.org/10.1002/(SICI)1097-0142(19980501)82:9<1764::AID-CNCR24>3.0.CO;2-1)
8. Kim D-Y, Lee K-W, Yun T, et al.: Comparison of intrathecal chemotherapy for leptomeningeal carcinomatosis of a solid tumor: methotrexate alone versus methotrexate in combination with cytosine arabinoside and hydrocortisone. *Jpn J Clin Oncol.* 2003, 33:608–12. [10.1093/jjco/hyg118](https://doi.org/10.1093/jjco/hyg118)
9. Oh S, Kim S, Kwon H, et al.: Leptomeningeal carcinomatosis of gastric cancer: multicenter retrospective analysis of 54 cases. *J Clin Oncol.* 2009, 27:e15658-e15658.