

Novel Coronavirus (COVID-19) Infection-Attributed Acute Pancreatitis: A Case Report and Literature Review

Rohit Chandra ¹, Nicholas J. Lazar ¹, Seth Goldman ¹, Zaid Imam ², Ramy Mansour ³

1. Internal Medicine, Beaumont Health, Royal Oak, USA 2. Gastroenterology, Beaumont Medical Center, Royal Oak, USA 3. Gastroenterology, Endoscopic Solutions PC, Clarkston, USA

Corresponding author: Rohit Chandra, rohitchandra2.0@gmail.com

Abstract

Novel coronavirus (COVID-19) has spread widely across the world inducing a global health crisis. Predominant signs of infection involve respiratory symptoms such as cough and dyspnea. Investigation into COVID-19 infection-associated gastrointestinal symptoms remains fluid. COVID-19-induced acute pancreatitis has been recorded from greater than 20 countries at this time. Herein, we submit a case of COVID-19-attributed acute pancreatitis, as well as a comprehensive assessment of previously reported cases of COVID-19-attributed acute pancreatitis.

Categories: Gastroenterology, Infectious Disease, Public Health

Keywords: acute pancreatitis, covid-19, viral pancreatitis, atlanta classification, sars-cov-2

Introduction

Gastrointestinal manifestations of the novel coronavirus (SARS-CoV-2) are common with 53% of patients presenting with coronavirus infections (COVID-19) complaining of at least one gastrointestinal complaint, and 35% of patients presenting with mild elevations of aminotransferases and hyperbilirubinemia [1]. Data on pancreatic involvement in patients with COVID-19 is limited. A small cohort of 71 patients reported hyperlipasemia in nine patients and no cases of acute pancreatitis (AP). The hyperlipasemia in this cohort was attributed to subclinical pancreatic involvement or non-pancreatic hyperlipasemia [2]. We hereby report a case of COVID-19-attributed acute pancreatitis encountered on a review of hospitalized 1305 patients with COVID-19 and summarize the clinical presentation and outcomes of 26 other reported cases in the literature [3-25].

Case Presentation

A 53-year-old African American male presented in March 2020 with one week of progressively worsening shortness of breath and mild confusion. He also reported generalized abdominal pain for three days. His medical history included hypertension, benign prostatic hyperplasia, hyperlipidemia and bronchial asthma. His medications were triamterene, amlodipine, tamsulosin, atorvastatin and inhaled fluticasone. He had no known history of diabetes mellitus or pancreatitis. He denied alcohol or tobacco use. He appeared with Kussmaul breathing, a respiratory rate of 40 breaths/minute, and an initial oxygen saturation of 99% on 3 liters of oxygen by nasal cannula.

Initial laboratory workup summarized in Table 1 demonstrated neutrophilic leukocytosis, severe hyperglycemia, high anion-gap metabolic acidosis, hyperlipasemia to 1200 U/L and acute kidney injury. Liver aminotransferases, and serum bilirubin were normal. A serum alcohol level was undetectable. These findings confirmed the diagnosis of severe diabetic ketoacidosis. A chest X-ray demonstrated bibasilar patchy infiltrates and a SARS-CoV-2 reverse transcriptase polymerase chain reaction (RT-PCR) was positive on a nasopharyngeal swab. The patient was intubated for respiratory failure in the setting of severe metabolic acidosis. High resolution computed tomography (CT) of the chest showed diffuse bibasilar atelectasis and patchy infiltrative changes (Figure 1). CT of the abdomen and pelvis demonstrated acute pancreatitis affecting the head and tail of the pancreas with no peripancreatic fluid collections or necrosis (Balthazar Grade C), with a normal gallbladder and biliary tract. Specifically, imaging showed peripancreatic fatty infiltrative changes that is seen about the head and tail of the pancreas (Figure 2). Aggressive fluid resuscitation, and intravenous insulin infusion were initiated. The patient received plaquenil, vitamin C, and zinc for five days when ventilated allowing for extubation after receiving a total of 13 days of mechanical ventilation. Renal replacement therapy with continuous veno-venous hemodialysis was required for 20 days with subsequent renal recovery. Inflammatory markers were tested at admission and peaked on day 6 of admission and subsequently downtrended during admission. He subsequently recovered and was discharged after 30 days of hospitalization to a rehabilitation facility. On follow-up four months from hospitalization, he is doing well having recovered completely with no residual renal impairment, respiratory failure, and remains on insulin for diabetes.

Review began 05/14/2021

Review ended 06/06/2021

Published 06/17/2021

© Copyright 2021

Chandra et al. This is an open access article distributed under the terms of the Creative Commons Attribution License CC-BY 4.0., which permits unrestricted use, distribution, and reproduction in any medium, provided the original author and source are credited.

How to cite this article

Chandra R, Lazar N J, Goldman S, et al. (June 17, 2021) Novel Coronavirus (COVID-19) Infection-Attributed Acute Pancreatitis: A Case Report and Literature Review. Cureus 13(6): e15725. DOI 10.7759/cureus.15725

| Laboratory Test | Value | Lab normal | Units |
|------------------------------------|--------------|-----------------|-----------------------|
| A. Complete Blood Count | | | |
| Total White blood cell count | 20,300 | 3,500-10,100 | Cells/mm ³ |
| Neutrophil count | 16,100 | 1,600-7,200 | Cells/mm ³ |
| Lymphocyte Count | 1,400 | 1,100-4,000 | Cells/mm ³ |
| Platelet Count | 237,000 | 150,000-400,000 | Cells/mm ³ |
| Serum hemoglobin | 15.5 | 13.5-17.0 | g/dL |
| B. Serum chemistries | | | |
| Albumin | 3.7 | 3.5-5.1 | g/dL |
| Sodium | 132 | 135-145 | mEq/L |
| Potassium | 5.9 | 3.5-5.2 | mEq/L |
| Chloride | 99 | 98-111 | mEq/L |
| Bicarbonate | 7 | 20-29 | mEq/L |
| Serum glucose | 1291 | 60-99 | mg/dL |
| Blood urea nitrogen | 89 | 7-25 | mg/dL |
| Creatinine | 5.44 | 0.60-1.30 | mg/dL |
| Lactic acid | 10.4 | 0.5-2.0 | mg/dL |
| Beta hydroxybutyric acid | 11.92 | 0.02-0.27 | mmol/L |
| Aspartate aminotransferase (AST) | 26 | <35 | U/L |
| Alanine aminotransferase (ALT) | 29 | 9-47 | U/L |
| Total bilirubin | 0.3 | 0.3-1.2 | mg/dL |
| Alcohol level | Undetectable | <10 | mg/dL |
| Lipase level | 1200 | 0-60 | U/L |
| Triglyceride level | 677 | 0-149 | mg/dL |
| C. Arterial blood gas | | | |
| Arterial pH | 7.11 | - | - |
| Serum pCO ₂ | 11 | - | mmHg |
| Serum pO ₂ | 109 | - | mmHg |
| D. Urine drug screen | | | |
| | Negative | - | - |
| E. C-reactive protein (CRP) | | | |
| | 51.2 | | |

TABLE 1: Summary of laboratory values on initial presentation

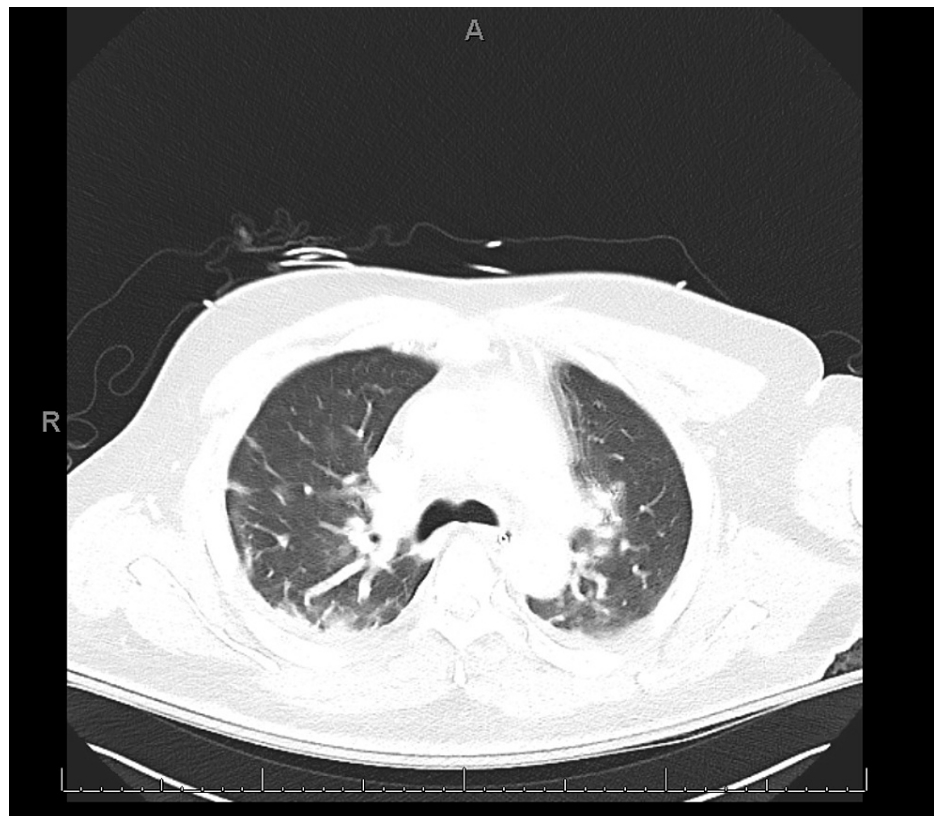

FIGURE 1: Computed tomography of chest

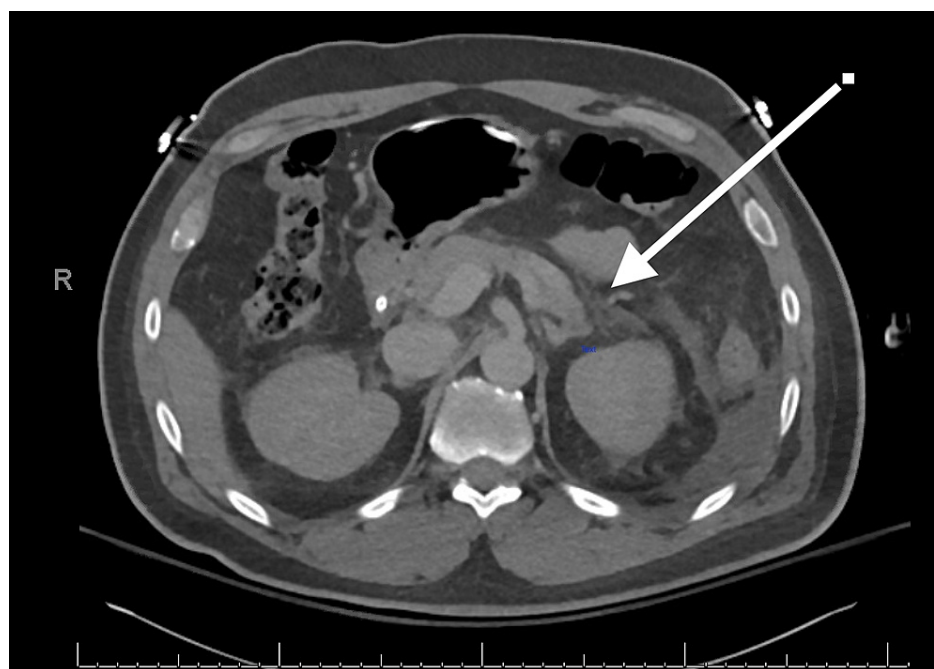

FIGURE 2: Computed tomography of the abdomen

Discussion

The novel coronavirus infection has been diagnosed in 95 million people and over 2 million deaths have been publicly recorded, and while its respiratory symptoms predominate clinical presentations, much has yet to be elucidated about its gastrointestinal complications including acute pancreatitis (AP). Initial cases of COVID-19-attributed AP were reported as early as June 2020 by Miao et al. [25]. Viral affinity to the

pancreatic ACE-2 receptors and their activation have been proposed as a possible pathophysiological mechanism for COVID-19-attributed AP [2,26]. Other mechanisms including direct intra-acinar cellular replication similar to that resulting from hepatitis viruses are also possible [27].

Virus-attributed AP has been defined as the occurrence of AP as defined by the Revised Atlanta Classification (RAC), a temporal association with the implicated viral infection, and an exclusion of common etiologies of AP (biliary, alcohol, medication-induced, and metabolic causes) [27]. This definition is met by our reported case attributing AP to COVID-19. Organ failures (pulmonary and renal failure) occurring during the patient's admission appear more related to the severity of his diabetic ketoacidosis and acute respiratory distress syndrome (ARDS) resultant from the critical COVID-19 infection rather than the severity of his interstitial acute pancreatitis episode. Credence needs to be given to whether the reported patient could have developed AP secondary to diabetic ketoacidosis given prior reports on the association [28]. However, these associated cases typically exhibit severe hypertriglyceridemia greater than 1000 mg/dL or some degree of alcohol use, not seen in the reported patient [28-30].

To better discern the relationship between AP and COVID-19, we performed a review of PubMed and EMBASE databases for any published cases of COVID-19-attributed AP in adults since December 2019 as defined by their reporting authors. We then analyzed these cases to identify whether they met the definition of virus-attributed AP by Imam et al., in addition to the patients' clinical characteristics and outcomes [27].

A total of 26 cases were identified from 15 different countries with a median presenting age of 49.6 years [3-26]. Individual case characteristics are summarized in Table 2. Of published reports, all cases were temporally associated with COVID-19 infections and all cases met RAC definitions for AP diagnosis. Attempting to exclude other etiologies of acute pancreatitis, all but one case excluded alcohol use as an etiology, only 21 (80.8%) patients had radiologic studies to exclude cholelithiasis, 15 (58%) cases reported on evaluation for hypercalcemia, 19 (73%) cases on excluding hypertriglyceridemia, and 16 (62%) excluded drug-induced acute pancreatitis. This unfortunately introduces bias in published literature on the topic. An evaluation of the methodological quality of the case reports utilizing the Murad tool is summarized in Table 3.

| Author Name | Age (YRS)/Sex | Necrosis | Severity | Outcome | F/U | EtOH | Gallbladder Disease | Hypercalcemia | Medication Use | HyperTG |
|---------------------------|---------------|----------|-----------------|-----------|-----|------|---------------------|---------------|----------------|---------|
| Aloysius et al. [3] | 36/F | N | Severe | Recovery | 14 | N | N | - | N | N |
| Kataria et al. [4] | 49/F | N | Severe | Recovery | 7 | N | N | N | N | N |
| Mazrouei et al. [15] | 24/M | N | Mild | Recovery | 3 | N | N | - | N | - |
| Anand et al. [19] | 59/F | N | Mild | Recovery | 7 | N | Cholecystectomy | - | N | N |
| Kumaran et al. [20] | 67/F | Y | Severe | Recovery | 10 | N | N | N | N | N |
| Meireles et al. [21] | 36/F | N | Mild | Recovery | 3 | N | N | N | N | N |
| Cheung et al. [22] | 38/M | N | Mild | Recovery | 0 | N | N | N | N | N |
| Hadi et al. (1) [23] | 47/F | N | Severe | Recovery | 0 | N | N | - | - | N |
| Hadi et al. (2) [23] | 68/F | N | Severe | Recovery | 22 | N | - | N | - | N |
| Hadi et al. (3) [23] | 71/M | N | Severe | Death | 0 | N | - | - | - | - |
| Rabice et al. [24] | 36/F | N | Moderate Severe | Recovery | 9 | N | N | N | N | N |
| Brikman et al. [5] | 61/M | N | Mild | Recovery | 2 | N | N | N | N | N |
| Bokhari and Mahmood [6] | 32/M | N | Mild | Recovery | 3 | N | N | N | - | N |
| Gonzalo-Voltas et al. [7] | 76/F | N | Mild | Recovery | 5 | N | N | - | - | N |
| Gadiparthi et al. [8] | 40/M | N | Severe | Recovery | 6 | N | N | - | - | Y |
| Karimzadeh et al. [9] | 65/F | N | Mild | Recovery | 18 | N | - | - | - | - |
| Wang et al. (1) [18] | 42/M | N | Severe | Mortality | 10 | N | N | N | N | N |
| Wang et al. (2) [18] | 35/M | N | Mild | Recovery | 18 | - | N | N | N | N |
| Lakshmanan and Malik [10] | 68/M | N | Mild | Recovery | 7 | N | N | N | N | N |
| Kurihara et al. [11] | 55/M | N | Severe | Recovery | 26 | N | N | N | N | N |
| Dietrich et al. [12] | 72/M | N | Mild | Recovery | 59 | N | N | - | - | - |
| Alves et al. [13] | 56/F | N | Severe | Recovery | 35 | N | N | N | - | N |
| Patnaik et al. [14] | 29/M | N | Mild | Recovery | 29 | N | N | - | - | N |
| Purayil et al. [16] | 58/M | N | Mild | Recovery | 4 | N | N | - | N | - |
| Miao et al. [25] | 26/F | N | Mild | Recovery | 7 | N | - | N | N | N |
| Kandasamy [17] | 45/F | N | Mild | Recovery | 7 | N | N | N | N | - |

TABLE 2: Individual cases of COVID-19-attributed acute pancreatitis published in the literature
HyperTG: Hypertriglyceridemia

| Author Name | N | Year | Q1 ⁽¹⁾ | | Q2 ⁽²⁾ | | Q3 ⁽³⁾ | | Q4 ⁽⁴⁾ | | Q5 ⁽⁵⁾ | | Risk of Bias |
|---------------------------|---|------|-------------------|---|-------------------|---|-------------------|---|-------------------|---|-------------------|---|--------------|
| | | | Y | N | Y | N | Y | N | Y | N | Y | N | |
| Aloysius et al. [3] | 1 | 2020 | Y | | Y | | Y | | Y | | Y | | Low |
| Kataria et al. [4] | 1 | 2020 | Y | | Y | | Y | | Y | | Y | | Low |
| Mazrouei et al. [15] | 1 | 2020 | Y | | Y | | Y | | Y | | Y | | Low |
| Anand et al. [19] | 1 | 2020 | Y | | Y | | Y | | Y | | Y | | Low |
| Kumaran et al. [20] | 1 | 2020 | Y | | Y | | Y | | Y | | Y | | Low |
| Meireles et al. [21] | 1 | 2020 | Y | | Y | | Y | | Y | | Y | | Low |
| Cheung et al. [22] | 1 | 2020 | Y | | Y | | Y | | Y | | Y | | Low |
| Hadi et al. [23] | 3 | 2020 | Y | | Y | | | N | Y | | Y | | Moderate |
| Rabice et al. [24] | 1 | 2020 | Y | | Y | | Y | | Y | | Y | | Low |
| Brikman et al. [5] | 1 | 2020 | Y | | Y | | Y | | Y | | Y | | Low |
| Bokhari and Mahmood [6] | 1 | 2020 | Y | | Y | | Y | | Y | | Y | | Low |
| Gonzalo-Voltas et al. [7] | 1 | 2020 | Y | | Y | | Y | | Y | | Y | | Low |
| Gadiparthi et al. [8] | 1 | 2020 | Y | | Y | | | N | Y | | Y | | Moderate |
| Karimzadeh et al. [9] | 1 | 2020 | Y | | Y | | | N | Y | | Y | | Moderate |
| Wang et al. [18] | 2 | 2020 | Y | | Y | | Y | | Y | | Y | | Low |
| Lakshmanan and Malik [10] | 1 | 2020 | Y | | Y | | Y | | Y | | Y | | Low |
| Kurihara et al. [11] | 1 | 2020 | Y | | Y | | Y | | Y | | Y | | Low |
| Dietrich et al. [12] | 1 | 2020 | Y | | Y | | | N | Y | | Y | | Moderate |
| Alves et al. [13] | 1 | 2020 | Y | | Y | | Y | | Y | | Y | | Low |
| Patnaik et al. [14] | 1 | 2020 | Y | | Y | | Y | | Y | | Y | | Low |
| Purayil et al. [16] | 1 | 2020 | Y | | Y | | Y | | Y | | Y | | Low |
| Miao et al. [25] | 1 | 2020 | Y | | Y | | Y | | Y | | Y | | Low |
| Kandasamy [17] | 1 | 2020 | Y | | Y | | Y | | Y | | Y | | Low |

TABLE 3: Methodological quality assessment for included publications using the Murad tool

(1) Did the patient(s) represent the whole case(s) of the medical center?

(2) Was the diagnosis correctly made?

(3) Were other important diagnoses excluded?

(4) Were all important data cited in the report?

(5) Was the outcome correctly ascertained?

* Meeting all five criteria renders the publication at low risk of bias, meeting four criteria at moderate risk of bias, and meeting three criteria at high risk of bias.

In terms of outcomes, mean length of follow-up was 11 ± 13 days and only one case of necrotizing pancreatitis was reported. Mortality occurred in two patients attributed to respiratory failure in both cases [18,23], while the remainder of patients survived their admission. Severity classification by RAC definitions was performed, identifying 10 (38.4%) cases of severe AP, one (3.8%) case of moderately severe AP, and 15 (57.7%) cases of mild AP. It is worthy to note given the high prevalence of organ failures in critical COVID-19 infections, these severity definitions are likely skewed by the severity of the primary

infection (COVID-19) rather than the AP episode. Prior reports on hepatitis A and E-associated AP identified that outcomes were largely dependent on the occurrence of acute liver failure rather than the severity of the AP episode, suggesting the role of pancreatic involvement as a bystander organ [31,32]. This likely can be extrapolated in the setting of COVID-19-attributed AP as well.

Conclusions

With the ongoing COVID-19 pandemic, patients are presenting at emergency departments with a litany of different complaints. COVID-19-associated AP is infrequent and its role in affecting patient outcomes is unclear. Further investigation is needed to elucidate whether pancreatic involvement affects patient outcomes, and how best to manage these patients as aggressive resuscitation in patients with critical COVID-19 may worsen concurrent pulmonary pathology.

Additional Information

Disclosures

Human subjects: Consent was obtained or waived by all participants in this study. **Conflicts of interest:** In compliance with the ICMJE uniform disclosure form, all authors declare the following: **Payment/services info:** All authors have declared that no financial support was received from any organization for the submitted work. **Financial relationships:** All authors have declared that they have no financial relationships at present or within the previous three years with any organizations that might have an interest in the submitted work. **Other relationships:** All authors have declared that there are no other relationships or activities that could appear to have influenced the submitted work.

References

1. Elmunzer BJ, Spitzer RL, Foster LD, et al.: Digestive manifestations in patients hospitalized with coronavirus disease 2019 (PREPRINT). *Clin Gastroenterol Hepatol*. 2020, [10.1016/j.cgh.2020.09.041](https://doi.org/10.1016/j.cgh.2020.09.041)
2. McNabb-Baltar J, Jin DX, Grover AS, et al.: Lipase elevation in patients with COVID-19. *Am J Gastroenterol*. 2020, 115:1286-1288. [10.14309/ajg.0000000000000732](https://doi.org/10.14309/ajg.0000000000000732)
3. Aloysius MM, Thatti A, Gupta A, Sharma N, Bansal P, Goyal H: COVID-19 presenting as acute pancreatitis. *Pancreatol*. 2020, 20:1026-1027. [10.1016/j.pan.2020.05.003](https://doi.org/10.1016/j.pan.2020.05.003)
4. Kataria S, Sharif A, Ur Rehman A, Ahmed Z, Hanan A: COVID-19 induced acute pancreatitis: a case report and literature review. *Cureus*. 2020, 12:e9169. [10.7759/cureus.9169](https://doi.org/10.7759/cureus.9169)
5. Brikman S, Denysova V, Menzal H, Dori G: Acute pancreatitis in a 61-year-old man with COVID-19. *CMAJ*. 2020, 192:858-859. [10.1503/cmaj.201029](https://doi.org/10.1503/cmaj.201029)
6. Bokhari SMMA, Mahmood F: Case report: Novel coronavirus-A potential cause of acute pancreatitis? . *Am J Trop Med Hyg*. 2020, 103:1154-1155. [10.4269/ajtmh.20-0568](https://doi.org/10.4269/ajtmh.20-0568)
7. Gonzalo-Voltas A, Fernández-Pérez-Torres CU, Baena-Díez JM: Acute pancreatitis in a patient with COVID-19 infection (Article in English, Spanish). *Med Clin (Barc)*. 2020, 155:183-184. [10.1016/j.medcli.2020.05.027](https://doi.org/10.1016/j.medcli.2020.05.027)
8. Gadiparthi C, Bassi M, Yegneswaran B, Ho S, Pitchumoni CS: Hyperglycemia, hypertriglyceridemia, and acute pancreatitis in COVID-19 infection: clinical implications. *Pancreas*. 2020, 49:62-63. [10.1097/MPA.0000000000001595](https://doi.org/10.1097/MPA.0000000000001595)
9. Karimzadeh S, Manzuri A, Ebrahimi M, Huy NT: COVID-19 presenting as acute pancreatitis: lessons from a patient in Iran. *Pancreatol*. 2020, 20:1024-1025. [10.1016/j.pan.2020.06.003](https://doi.org/10.1016/j.pan.2020.06.003)
10. Lakshmanan S, Malik A: Acute pancreatitis in mild COVID-19 infection. *Cureus*. 2020, 12:e9886. [10.7759/cureus.9886](https://doi.org/10.7759/cureus.9886)
11. Kurihara Y, Maruhashi T, Wada T, Osada M, Oi M, Yamaoka K, Asari Y: Pancreatitis in a patient with severe coronavirus disease pneumonia treated with veno-venous extracorporeal membrane oxygenation. *Intern Med*. 2020, 59:2903-2906. [10.2169/internalmedicine.5912-20](https://doi.org/10.2169/internalmedicine.5912-20)
12. Dietrich CG, Hübner D, Marx G, Bickenbach J, Bootsvelde A: Primary presentation of COVID-19 solely with gastrointestinal symptoms: a problem for the containment of the disease. *Eur J Gastroenterol Hepatol*. 2020, 32:1475-1478. [10.1097/MEG.0000000000001922](https://doi.org/10.1097/MEG.0000000000001922)
13. Alves AM, Yamamoto EY, Marzinotto MAN, Teixeira ACS, Carrilho FJ: SARS-CoV-2 leading to acute pancreatitis: an unusual presentation. *Braz J Infect Dis*. 2020, 24:561-564. [10.1016/j.bjid.2020.08.011](https://doi.org/10.1016/j.bjid.2020.08.011)
14. Patnaik RNK, Gogia A, Kakar A: Acute pancreatic injury induced by COVID-19. *IDCases*. 2020, 22:e00959. [10.1016/j.idcr.2020.e00959](https://doi.org/10.1016/j.idcr.2020.e00959)
15. Mazrouei SSA, Saeed GA, Al Helali AA: COVID-19-associated acute pancreatitis: a rare cause of acute abdomen. *Radiol Case Rep*. 2020, 15:1601-1603. [10.1016/j.radcr.2020.06.019](https://doi.org/10.1016/j.radcr.2020.06.019)
16. Purayil N, Sirajudeen J, Va N, Mathew J: COVID-19 presenting as acute abdominal pain: a case report. *Cureus*. 2020, 12:e9659. [10.7759/cureus.9659](https://doi.org/10.7759/cureus.9659)
17. Kandasamy S: An unusual presentation of COVID-19: acute pancreatitis. *Ann Hepatobiliary Pancreat Surg*. 2020, 24:539-541. [10.14701/ahbps.2020.24.4.539](https://doi.org/10.14701/ahbps.2020.24.4.539)
18. Wang K, Luo J, Tan F, et al.: Acute pancreatitis as the initial manifestation in 2 cases of COVID-19 in Wuhan, China. *Open Forum Infect Dis*. 2020, 7:ofaa324. [10.1093/ofid/ofaa324](https://doi.org/10.1093/ofid/ofaa324)
19. Anand ER, Major C, Pickering O, Nelson M: Acute pancreatitis in a COVID-19 patient. *Br J Surg*. 2020, 107:e182. [10.1002/bjs.11657](https://doi.org/10.1002/bjs.11657)
20. Kumaran NK, Karmakar BK, Taylor OM: Coronavirus disease-19 (COVID-19) associated with acute necrotising pancreatitis (ANP). *BMJ Case Rep*. 2020, 13:e237903. [10.1136/bcr-2020-237903](https://doi.org/10.1136/bcr-2020-237903)
21. Meireles PA, Bessa F, Gaspar P, Parreira I, Silva VD, Mota C, Alvoeiro L: Acalculous acute pancreatitis in a COVID-19 patient. *Eur J Case Rep Intern Med*. 2020, 7:001710. [10.12890/2020_001710](https://doi.org/10.12890/2020_001710)
22. Cheung S, Fuentes AD, Fetterman AD: Recurrent acute pancreatitis in a patient with COVID-19 infection.

- Am J Case Rep. 2020, 21:e927076. [10.12659/AJCR.927076](#)
23. Hadi A, Werge M, Kristiansen KT, Pedersen UG, Karstensen JG, Novovic S, Gluud LL: Coronavirus disease-19 (COVID-19) associated with severe acute pancreatitis: case report on three family members. *Pancreatol.* 2020, 20:665-667. [10.1016/j.pan.2020.04.021](#)
 24. Rabice SR, Altshuler PC, Bovet C, Sullivan C, Gagnon AJ: COVID-19 infection presenting as pancreatitis in a pregnant woman: a case report. *Case Rep Women's Health.* 2020, 27:e00228. [10.1016/j.crwh.2020.e00228](#)
 25. Miao Y, Lidove O, Mauhin W: First case of acute pancreatitis related to SARS-CoV-2 infection. *Br J Surg.* 2020, 107:e270. [10.1002/bjs.11741](#)
 26. Wang F, Wang H, Fan J, Zhang Y, Wang H, Zhao Q: Pancreatic injury patterns in patients with coronavirus disease 19 pneumonia. *Gastroenterology.* 2020, 159:367-370. [10.1053/j.gastro.2020.03.055](#)
 27. Imam Z, Simons-Linares CR, Chahal P: Infectious causes of acute pancreatitis: a systematic review. *Pancreatol.* 2020, 20:1312-1322. [10.1016/j.pan.2020.08.018](#)
 28. Nair S, Yadav D, Pitchumoni CS: Association of diabetic ketoacidosis and acute pancreatitis: observations in 100 consecutive episodes of DKA. *Am J Gastroenterol.* 2000, 95:2795-2800. [10.1111/j.1572-0241.2000.03188.x](#)
 29. Seth A, Rajpal S, Saigal T, et al.: Diabetic ketoacidosis-induced hypertriglyceridemic acute pancreatitis treated with plasmapheresis-recipe for biochemical disaster management. *Clin Med Insights Gastroenterol.* 2014, 7:51-53. [10.4137/CGast.S18557](#)
 30. Kumar P, Sakwariya A, Sultania AR, Dabas R: Hypertriglyceridemia-induced acute pancreatitis with diabetic ketoacidosis: a rare presentation of type 1 diabetes mellitus. *J Lab Physicians.* 2017, 9:329-331. [10.4103/JLP.JLP_53_17](#)
 31. Haffar S, Bazerbachi F, Garg S, Lake JR, Freeman ML: Frequency and prognosis of acute pancreatitis associated with acute hepatitis E: a systematic review. *Pancreatol.* 2015, 15:321-326. [10.1016/j.pan.2015.05.460](#)
 32. Haffar S, Bazerbachi F, Prokop L, Watt KD, Murad MH, Chari ST: Frequency and prognosis of acute pancreatitis associated with fulminant or non-fulminant acute hepatitis A: a systematic review. *Pancreatol.* 2017, 17:166-175. [10.1016/j.pan.2017.02.008](#)