

# Eyelid *Dirofilaria* During COVID-19 Pandemic: A Telemedicine Diagnosis

Sahil Agrawal<sup>1</sup>, Sujeeth Modaboyina<sup>1</sup>, Nimmy Raj<sup>1</sup>, Deepsekhar Das<sup>1</sup>, Mandeep S. Bajaj<sup>1</sup>

<sup>1</sup>. Ophthalmology, All India Institute of Medical Sciences, New Delhi, IND

**Corresponding author:** Deepsekhar Das, doc.deep.das@gmail.com

---

## Abstract

Telemedicine is an important tool improving the delivery of health care services for diagnosis, treatment and prevention of diseases. A 22-year-old female consulted over video teleconsultation for a swelling in the left upper eyelid, which also moved at certain times for eight days. The video revealed a vermiform swelling on her left upper eyelid with occasional movements. A provisional diagnosis of subcutaneous eyelid *Dirofilaria* infection was made, and with the help of a surgeon practising locally, it was removed in total. The worm was 40 mm in length and had a slender white body, identified as a sexually immature female *Dirofilaria repens*. Herein, we share this exciting experience of diagnosing subcutaneous eyelid dirofilariasis at a telemedicine video conference.

---

**Categories:** Ophthalmology, Infectious Disease, Public Health

**Keywords:** eyelid mass, telemedicine, dirofilaria, parasite infection, subcutaneous dirofilaria

## Introduction

Amidst the pandemic, telemedicine has become an essential and reliable platform for screening patients and reducing exposure to COVID-19. Herein, we share an exciting experience of diagnosing a subcutaneous eyelid dirofilariasis through a telemedicine video conference for a patient located 2,700 kilometres across the nation.

## Case Presentation

A 22-year-old female consulted us by telemedicine during the COVID-19 pandemic lockdown; her primary complaint was a swelling in her left upper eyelid that she had noticed the previous day. She mentioned that the swelling also moved at certain times. She sent a picture and a video during the telemedicine conference, documenting the same (Figure [1a](#), Video [1](#)).

Review began 05/24/2021

Review ended 06/03/2021

Published 06/08/2021

© Copyright 2021

Agrawal et al. This is an open access article distributed under the terms of the Creative Commons Attribution License CC-BY 4.0., which permits unrestricted use, distribution, and reproduction in any medium, provided the original author and source are credited.

### How to cite this article

Agrawal S, Modaboyina S, Raj N, et al. (June 08, 2021) Eyelid *Dirofilaria* During COVID-19 Pandemic: A Telemedicine Diagnosis. Cureus 13(6): e15525. DOI 10.7759/cureus.15525

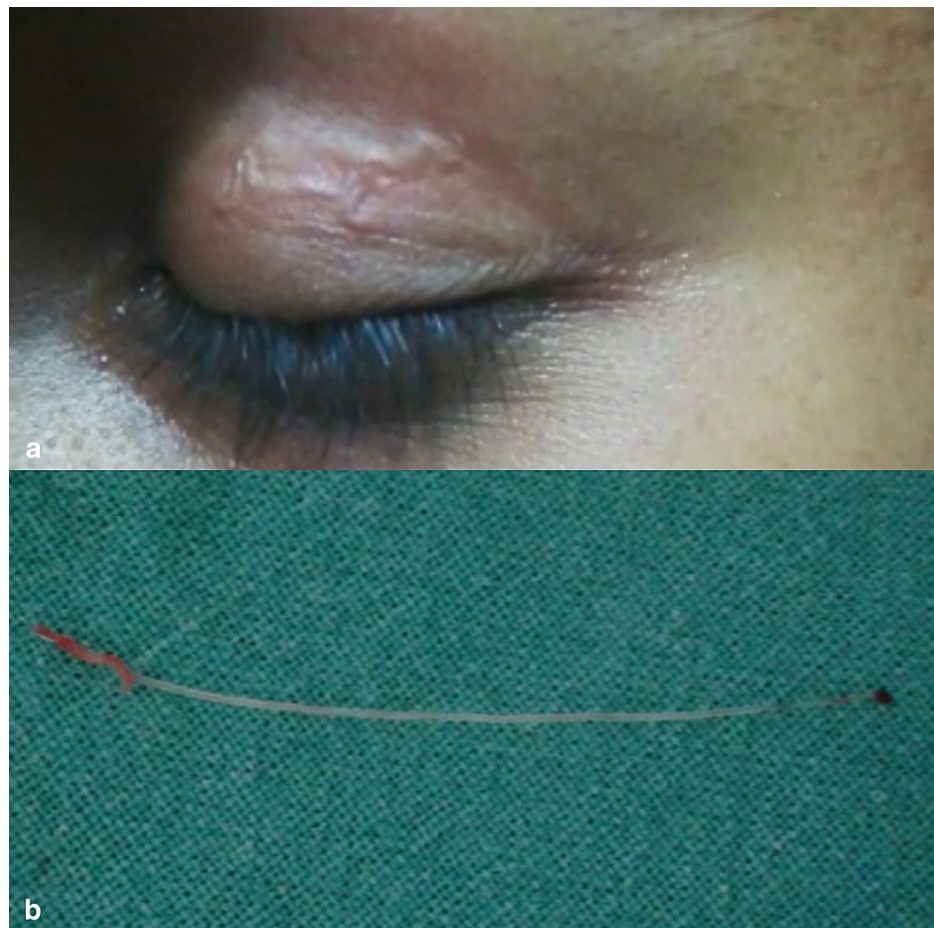

**FIGURE 1: (a) Clinical picture showing a vermiform swelling in the upper lid. (b) Clinical picture of the surgically removed nematode.**

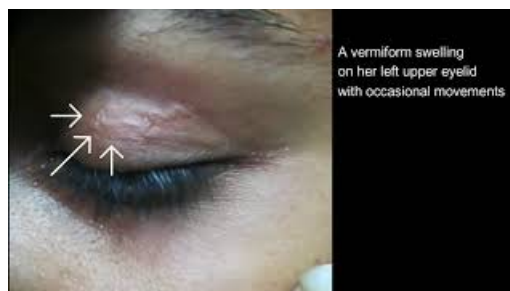

**VIDEO 1: Smartphone video sent by the patient showing a vermiform swelling in the upper lid with occasional movement.**

View video here: <https://youtu.be/OWm0YCN6Kb4>

The video revealed a vermiform swelling on her left upper eyelid with occasional movements. The patient had no other ocular or systemic symptoms. A provisional diagnosis of subcutaneous eyelid *Dirofilaria* infection was made. She was asked to visit the hospital for the removal of the parasite and systemic evaluation. Meanwhile, her complete haemogram was within normal limits.

On reporting to the hospital, the patient was examined thoroughly for any other site with similar lesions, but none was found. On ophthalmological examination, except for the eyelid swelling, her eyes were otherwise normal. An examination of the patient's stool did not reveal any parasite ova or cysts, and peripheral blood did not show eosinophilia. The worm was surgically removed from the eyelid using forceps.

The worm was 40 mm in length and had a slender white body (Figure 1b). It was identified to be a sexually immature female *Dirofilaria repens* by the microbiology department.

## Discussion

Dirofilariasis is usually seen in wild animals. Various species of *Dirofilaria*, including *D. immitis*, *D. repens*, *D. striata*, *D. tenuis*, *D. Ursi*, and *D. spectans*, have been reported to cause incidental infections in humans [1]. The *Aedes*, *Armigeres*, *Culex*, *Anopheles*, and *Mansonia* species of mosquitoes are involved in the transmission of this parasite [1]. Although this zoonosis is endemic in Mediterranean countries, there are reports from Africa, Asia, America, and Australia as well [2].

*Dirofilaria* and *Nochitella* are two subgeneras of the genus *Dirofilaria*. Nematodes belonging to the subgenus *Dirofilaria* have cuticles that are smooth and usually affect the pulmonary arteries. The nematodes of the *Nochitella* subgenus have longitudinal cuticular ridges and are located in subcutaneous tissues [3]. *D. repens* belongs to the subgenus *Nochitella*. There are multiple reports of it affecting the subcutaneous spaces of the forearm, axilla, and breast [1,4]. Ocular infection is rare; however, subconjunctival, eyelid, orbital, and even intraocular cases have been reported [3].

Surgical removal is the treatment of choice, and diagnosis is confirmed by histopathological examination [1,2]. In rare cases, blood eosinophilia or an elevated serum immunoglobulin E (IgE) level may be noted, which limits the use of eosinophilic counts and serum IgE level in screening for dirofilariasis in suspected individuals. A deoxyribonucleic acid (DNA) extraction along with a pan-filarial polymerase chain reaction (PCR) can be used to confirm the diagnosis of *D. repens* [1,2].

The patient on retrospectively enquiring stated that she worked as a farmer and was quite disturbed mentally with the unsightly appearance of the lesion. She was quite relieved after the surgery. This case highlights the importance of telemedicine, which can be used as a safe screening tool for detecting diseases and determining whether a patient needs to visit the hospital.

## Conclusions

Ocular dirofilariasis has increased in recent years with climatic change mainly in warm and moist areas. *D. repens* is responsible for ocular dirofilariasis and the only appropriate management is the removal of the parasite. Adequate measures like mosquito control in such regions should be performed to prevent such incidences. This case highlights the importance of telemedicine, which can be used as a safe screening tool for detecting diseases and determining whether the patient needs to visit the hospital.

## Additional Information

### Disclosures

**Human subjects:** Consent was obtained or waived by all participants in this study. **Conflicts of interest:** In compliance with the ICMJE uniform disclosure form, all authors declare the following: **Payment/services info:** All authors have declared that no financial support was received from any organization for the submitted work. **Financial relationships:** All authors have declared that they have no financial relationships at present or within the previous three years with any organizations that might have an interest in the submitted work. **Other relationships:** All authors have declared that there are no other relationships or activities that could appear to have influenced the submitted work.

### Acknowledgements

Both Sahil Agrawal MD and Sujeeth Modaboyina MD have equal contribution towards authorship.

## References

1. Yaranal PJ, Priyadarshini MM, Purushotham B: Human subcutaneous dirofilariasis of forearm an unusual presentation. *Indian J Dermatol*. 2015, 60:103. [10.4103/0019-5154.147849](#)
2. Kalogeropoulos CD, Stefaniotou MI, Gorgoli KE, Papadopoulou CV, Pappa CN, Paschidis CA: Ocular dirofilariasis: a case series of 8 patients. *Middle East Afr J Ophthalmol*. 2014, 21:312-6. [10.4103/0974-9233.142267](#)
3. Joseph E, Matthai A, Abraham LK, Thomas S: Subcutaneous human dirofilariasis. *J Parasit Dis*. 2011, 35:140-3. [10.1007/s12639-011-0039-2](#)
4. Maltezos ES, Sivridis EL, Giatromanolaki AN, Simopoulos CE: Human subcutaneous dirofilariasis: a report of three cases manifesting as breast or axillary nodules. *Scott Med J*. 2002, 47:86-8. [10.1177/003693300204700404](#)