

A Unique Presentation of Pulmonary Vein Thrombosis in a Patient With Rapidly Progressive Metastatic Pelvic Myxofibrosarcoma

Review began 05/11/2021
Review ended 08/29/2022
Published 09/07/2022

© Copyright 2022

Leonhardt et al. This is an open access article distributed under the terms of the Creative Commons Attribution License CC-BY 4.0., which permits unrestricted use, distribution, and reproduction in any medium, provided the original author and source are credited.

Lex P. Leonhardt¹, Aamir Pervez¹, Wesley Tang¹, Marvin Amen¹

¹. Internal Medicine Residency, Kettering Medical Center, Dayton, USA

Corresponding author: Lex P. Leonhardt, lex.leonhardt@ketteringhealth.org

Abstract

Pulmonary vein thrombosis (PVT) is an uncommon but often lethal disease with non-specific manifestations. Herein, we present a case of an elderly woman with a past medical history significant for limited-stage pelvic myxofibrosarcoma (MFS), who was admitted with subacute weakness and worsening dyspnea. Over the course of hospitalization, CT angiography was performed, which demonstrated a filling defect in the inferior left pulmonary vein consistent with PVT, in addition to evidence of widespread metastatic disease. The patient was offered therapeutic anticoagulation, but given the extent of her metastasis, the patient opted to transition to comfort care and pursued hospice care. This case serves as a unique presentation of a rare disease process associated with widespread metastatic MFS, illustrating the need for early recognition and treatment.

Categories: Internal Medicine, Oncology, Pulmonology

Keywords: myxofibrosarcoma, metastatic, pulmonary vein thrombosis, anticoagulation, dyspnea, elderly, pulmonary critical care

Introduction

Pulmonary vein thrombosis (PVT) is an uncommon but potentially lethal disease associated with a broad spectrum of conditions ranging from primary malignancy to radiofrequency ablation. This condition poses diagnostic challenges to clinicians due to non-specific presentations and the occasional need for multimodal imaging strategies for definitive diagnosis [1]. While previous case reports of PVT secondary to sarcoma, namely osteosarcoma and liposarcoma, have previously been published, herein we present a unique case of PVT secondary to high-grade, rapidly progressive, metastatic pelvic myxofibrosarcoma (MFS) in an elderly patient.

Case Presentation

A 71-year-old female with a past medical history significant for pelvic MFS status-post surgical debulking, hypertension, chronic obstructive pulmonary disease, and hypothyroidism presented to the emergency department complaining of a three-week history of generalized weakness and acutely worsening dyspnea.

Two months prior to presentation, the patient was acutely diagnosed with high-grade MFS limited to the pelvis, for which she underwent resection of soft tissue sarcoma of the pelvis with subsequent pedicled transverse rectus abdominis myocutaneous flap to repair the right hip defect (Figure 1). Surgical pathology at the time of diagnosis exhibited high-grade spindle and pleomorphic sarcoma, FNCLCC (Fédération Nationale des Centres de Lutte Contre le Cancer) grade 3, measuring 14.8 x 10.5 x 9.3 cm with invasion into the skeletal muscle, dermis, and lymphovascular supply. Surgical margins were negative with no invasion into the deep fascia/dermis. CT imaging of the chest performed prior to operative resection of the tumor did not demonstrate suspicious pulmonary nodules or lymphadenopathy. Radiation oncology recommendation was to proceed with a five-week course of radiation therapy post-operatively; however, radiation therapy was not completed in the immediate post-operative period to allow for adequate wound healing. The patient followed up with medical oncology service, which recommended surveillance imaging every three to six months and supportive care only given the poor performance status.

How to cite this article

Leonhardt L P, Pervez A, Tang W, et al. (September 07, 2022) A Unique Presentation of Pulmonary Vein Thrombosis in a Patient With Rapidly Progressive Metastatic Pelvic Myxofibrosarcoma. Cureus 14(9): e28887. DOI 10.7759/cureus.28887

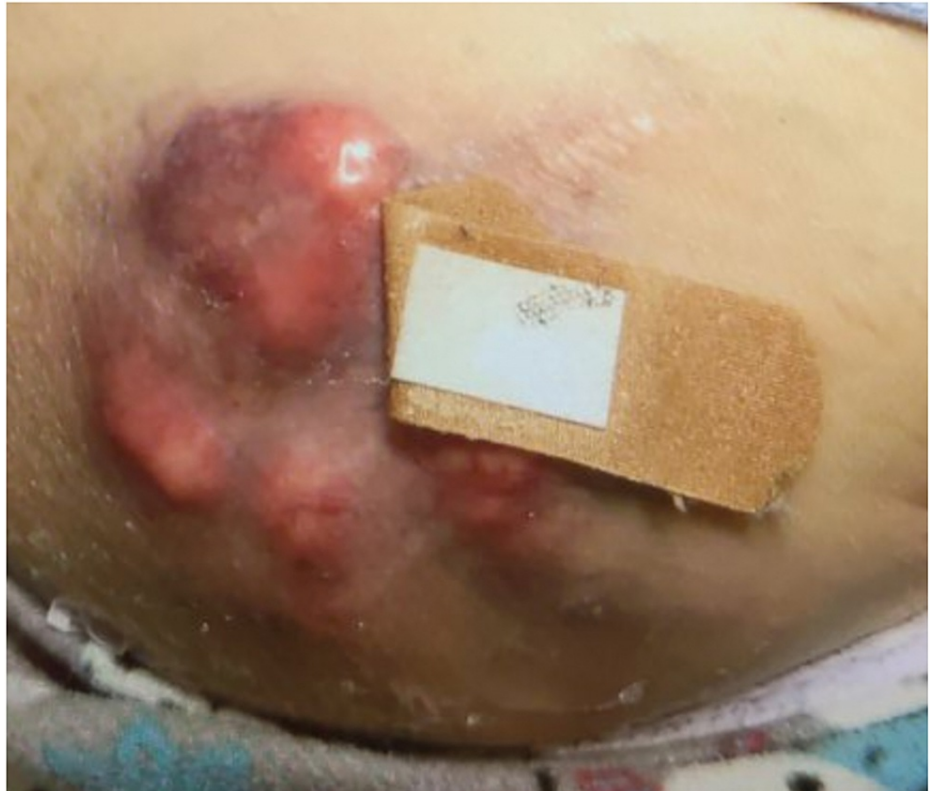

FIGURE 1: Right hip fungating mass prior to resection

The patient then presented to the Emergency Department with vital signs notable for tachycardia with a heart rate of 107 bpm, hypertension with blood pressure of 150/72, and a new oxygen requirement of 4 L via nasal cannula. Physical examination was notable for decreased breath sounds bilaterally with mild bibasilar crackles, 1+ pitting edema bilaterally, and no notable calf tenderness.

Initial serologic evaluation demonstrated mild leukocytosis (WBC 11.3 K/uL), thrombocytosis (platelets 466 K/uL), and negative SARS-CoV-2 PCR. EKG demonstrated sinus tachycardia. Chest X-ray displayed multiple nodular-like opacities in bilateral lungs (Figure 2). CT angiography indicated a filling defect in the inferior left pulmonary vein consistent with PVT with redemonstration of bilateral lung masses, with the largest measuring 9.8 cm (Figure 3). Contrasted CT of the abdomen/pelvis demonstrated large soft tissue masses anterior to the right pelvis and right hip, measuring 9.3 cm and 3.8, cm respectively. The patient was started on full-dose anticoagulation with intravenous unfractionated heparin. Given the widespread metastasis and poor performance status, the patient was discharged with hospice care the following morning after extensive discussion with medical oncology.

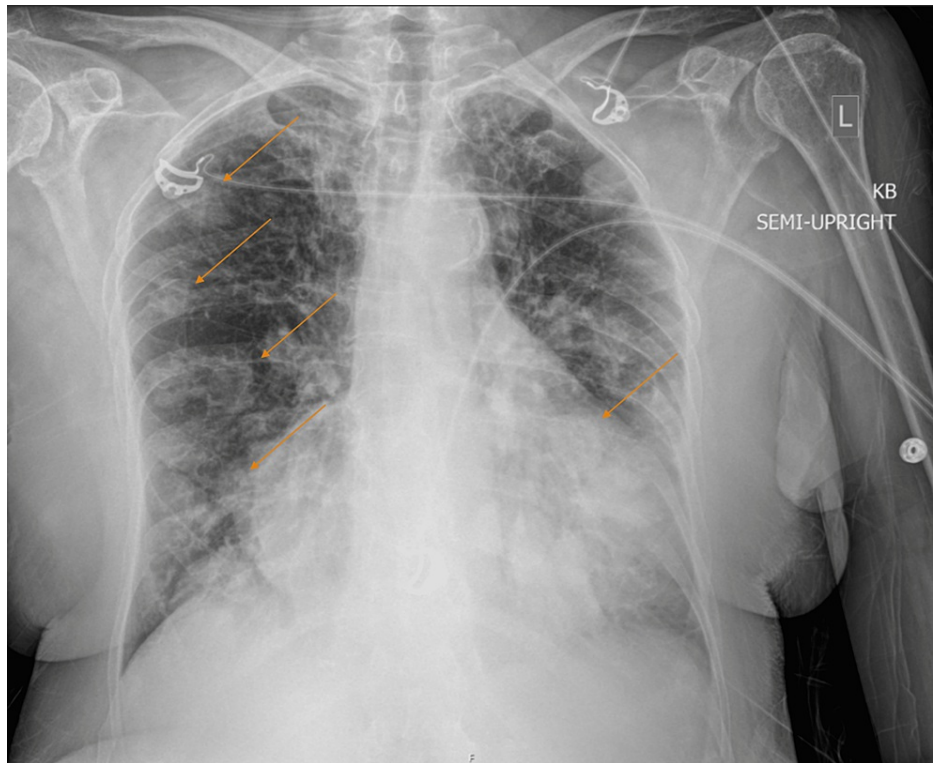

FIGURE 2: Multiple diffuse pulmonary masses bilaterally, consistent with metastatic disease

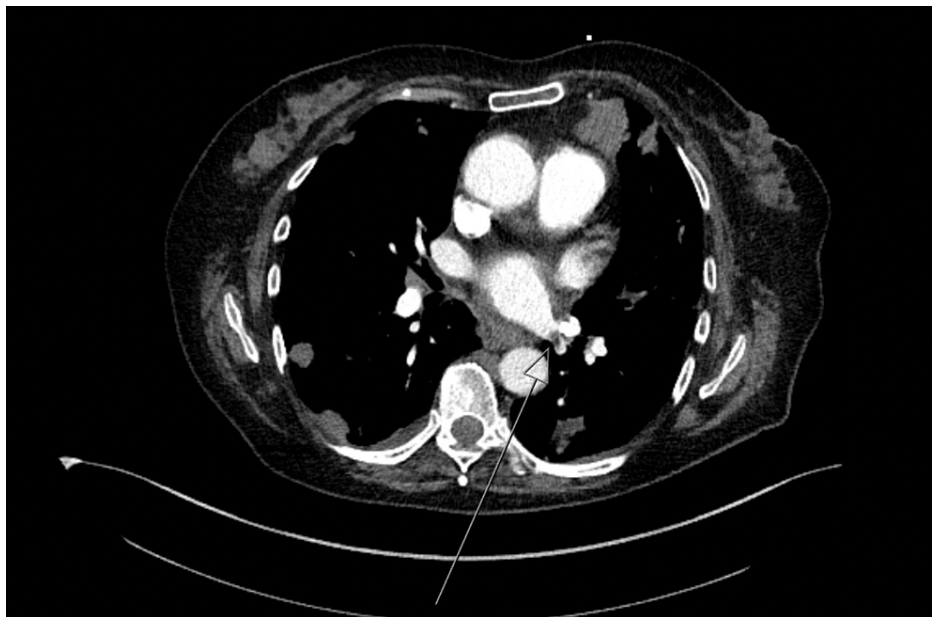

FIGURE 3: Filling defect in the inferior left pulmonary vein consistent with pulmonary vein thrombosis

Discussion

PVT is a rare but potentially life-threatening condition with unclear incidence, as much of the literature stems from case reports [1-6]. In the published literature, PVT has most commonly been associated as a known complication of pulmonary lobectomy, lung transplant, radiofrequency ablation, and extracorporeal membrane oxygenation (ECMO), with rare reported cases of primary and secondary lung tumors. Other infrequent cases have been attributed to blunt chest trauma, sickle cell disease, and congenital narrowing of

the pulmonary veins [7]. In regard to primary lung neoplasms, there are reports of PVT associated with bronchogenic carcinoma and small cell lung cancer, although current literature is limited [7]. While PVT has been associated with metastatic follicular thyroid carcinoma, renal cell carcinoma, small intestine mantle cell lymphoma, osteosarcoma, and liposarcoma in rare case reports, there is a lack of understanding regarding pathophysiology and mechanism of thrombosis in the pulmonary veins, with only proposed theories of potential extrinsic compression, endothelial disruption, hypercoagulability of malignancy, or direct tumor extension into the venous system [2]. Furthermore, there are no clear diagnostic criteria, gold standard imaging modality of choice, or therapeutic recommendation for the diagnosis and management of PVT in malignancy [3-7]. With this said, our case report of metastatic MFS as a cause of PVT provides another unique data point to the large disparity in current literature, with the hope that compilation of case reports can eventually lead to standard diagnostic and therapeutic recommendations.

Sarcoma is a neoplastic process that encompasses a broad spectrum of disease, generally accounting for less than 1% of all adult malignancies [8]. Liposarcoma and leiomyosarcoma are the most common, with MFS occurring in 20% of patients with sarcoma [9]. These tumors are generally slow-growing but have a high predisposition for local and distant recurrence, with increased propensity for lung metastases [10]. Unlike other sarcomas, MFS exhibits an infiltrative border that tends to extend into distant surrounding tissue via fascial planes, leading to microscopic tumor deposition highly prone to recurrence [11]. Interestingly, of the case reports of PVT caused by metastatic malignancy, the proportion of sarcoma cases (osteosarcoma, liposarcoma) seems to be oddly high in comparison with other types of malignancy with tendency for lung metastases. This raises the question of a predilection for PVT in sarcomatous malignancy, potentially related to the invasive nature or other characteristics that have yet to be described. Our case adds yet another type of sarcoma with distant metastasis to the current literature, which should raise questions for further research in this area.

PVT is a rare disease process, with overall incidence likely underestimated. Diagnosis poses a challenge, with multiple modalities such as CT angiogram, transthoracic echocardiogram (TTE), transesophageal echocardiogram (TEE), ventilation-perfusion (VQ) imaging, and bronchoscopy offering some clinical benefit depending on the location of the thrombus and clinical presentation [12]. As previously discussed, there is no diagnostic gold standard due to lack of data and rarity of PVT in malignancy. In our case, CT angiography effectively demonstrated multiple lung metastases as well as PVT, supporting this imaging modality in the diagnosis of PVT in malignancy. This is potentially advantageous over VQ imaging and TTE/TEE, as CT readily identifies parenchymal abnormalities potentially contributing to PVT. Given the limited data, there is no defined standard therapy regimen; however, it has been theorized that anticoagulant therapy with treatment of the underlying cause for PVT should be pursued for optimal therapy. Previous case reports have identified complications of cerebrovascular accident, right ventricular failure, pulmonary edema, allograft failure, and pulmonary infarction in patients with untreated or late presentation of PVT [2]. Again, a compilation of case reports is required to develop standard therapeutic recommendations.

Conclusions

PVT in malignancy is a rare and life-threatening disease process only described in case reports without standard diagnostic or therapeutic recommendations given the lack of current data. Our case reinforces the need for further investigation into establishing a reliable diagnostic imaging modality, supporting the use of CT angiography in cases of known malignancy given the ability to identify parenchymal lesions that may be contributing to PVT. Furthermore, our case raises the question of a potential connection between different variants of sarcoma and PVT given an abnormally high ratio of case reports of sarcomatous malignancy and PVT. Finally, our case provides another unique data point to the large disparity in current literature, with the hope that compilation of case reports can eventually lead to standard diagnostic and therapeutic recommendations.

Additional Information

Disclosures

Human subjects: Consent was obtained or waived by all participants in this study. **Conflicts of interest:** In compliance with the ICMJE uniform disclosure form, all authors declare the following: **Payment/services info:** All authors have declared that no financial support was received from any organization for the submitted work. **Financial relationships:** All authors have declared that they have no financial relationships at present or within the previous three years with any organizations that might have an interest in the submitted work. **Other relationships:** All authors have declared that there are no other relationships or activities that could appear to have influenced the submitted work.

References

1. Nnodum BN, Manjunath M, Kumar A, Makdisi T: Spontaneous idiopathic pulmonary vein thrombosis successfully treated with Warfarin: a case report and review of the literature. *Respir Med Case Rep.* 2019, 26:296-8. [10.1016/j.rmcr.2019.02.020](https://doi.org/10.1016/j.rmcr.2019.02.020)
2. Barreiro TJ, Kollipara VK, Gemmel DJ: Idiopathic pulmonary vein thrombosis?. *Respirol Case Rep.* 2018, 6:e00277. [10.1002/rcr2.277](https://doi.org/10.1002/rcr2.277)

3. Nelson E, Klein JS: Pulmonary infarction resulting from metastatic osteogenic sarcoma with pulmonary venous tumor thrombus. *AJR Am J Roentgenol*. 2000, 174:531-3. [10.2214/ajr.174.2.1740531](https://doi.org/10.2214/ajr.174.2.1740531)
4. Mavromati M, Gerber A, John G: Pulmonary vein thrombosis associated with metastatic follicular thyroid carcinoma: a case report and review. *Case Rep Pulmonol*. 2018, 2018:6096704. [10.1155/2018/6096704](https://doi.org/10.1155/2018/6096704)
5. Stein PD, Denier JE, Goodman LR, Matta F, Hughes MJ: Pulmonary vein thrombosis in patients with medical risk factors. *Radiol Case Rep*. 2018, 13:1170-3. [10.1016/j.radcr.2018.07.031](https://doi.org/10.1016/j.radcr.2018.07.031)
6. Tamizifar B, Zadeh MR, Foroghi E: Pulmonary vein thrombosis after metastatic liposarcoma . *Med Arh*. 2012, 66:68-9. [10.5455/medarh.2012.66.68-69](https://doi.org/10.5455/medarh.2012.66.68-69)
7. Chaaya G, Vishnubhotla P: Pulmonary vein thrombosis: a recent systematic review . *Cureus*. 2017, 9:e993. [10.7759/cureus.993](https://doi.org/10.7759/cureus.993)
8. Look Hong NJ, Hornicek FJ, Raskin KA, et al.: Prognostic factors and outcomes of patients with myxofibrosarcoma. *Ann Surg Oncol*. 2013, 20:80-6. [10.1245/s10434-012-2572-3](https://doi.org/10.1245/s10434-012-2572-3)
9. Brennan MF, Antonescu CR, Moraco N, Singer S: Lessons learned from the study of 10,000 patients with soft tissue sarcoma. *Ann Surg*. 2014, 260:416-21; discussion 421-2. [10.1097/SLA.0000000000000869](https://doi.org/10.1097/SLA.0000000000000869)
10. Mentzel T, Calonje E, Wadden C, Camplejohn RS, Beham A, Smith MA, Fletcher CD: Myxofibrosarcoma. Clinicopathologic analysis of 75 cases with emphasis on the low-grade variant. *Am J Surg Pathol*. 1996, 20:391-405. [10.1097/00000478-199604000-00001](https://doi.org/10.1097/00000478-199604000-00001)
11. Lefkowitz RA, Landa J, Hwang S, Zabor EC, Moskowitz CS, Agaram NP, Panicek DM: Myxofibrosarcoma: prevalence and diagnostic value of the "tail sign" on magnetic resonance imaging. *Skeletal Radiol*. 2013, 42:809-18. [10.1007/s00256-012-1563-6](https://doi.org/10.1007/s00256-012-1563-6)
12. Kim NH, Roldan CA, Shively BK: Pulmonary vein thrombosis. *Chest*. 1993, 104:624-6. [10.1378/chest.104.2.624](https://doi.org/10.1378/chest.104.2.624)