

A Case of Koch's Spine Treated with Modified Transpedicular Vertebral Curettage and Posterior Fixation: A Novel Technique

Paresh Golwala¹, Chirag Kapoor¹, Malkesh Shah¹, Aditya Merh¹, Ankur Kansagra¹

1. Orthopaedics, Sumandeep Vidyapeeth, Vadodara, Gujarat

✉ **Corresponding author:** Chirag Kapoor, drchirag_kapoor@yahoo.com

Disclosures can be found in Additional Information at the end of the article

Abstract

Tuberculosis (TB) is a chronic granulomatous infection caused by acid-fast mycobacterium tuberculosis bacilli. Spinal involvement occurs in less than one percent of TB. Spinal TB (Pott's disease) accounts for 50% of skeletal TB. Though it most commonly affects the thoracolumbar junction, it can occur at any level of the spine. Early diagnosis and treatment is mandatory in order to avoid neurological complications and spinal deformity. We report a case of a young female with tuberculosis of D12-L1 who was treated with posterior decompression using a modified transpedicular approach and posterior instrumentation with a successful outcome.

Categories: Infectious Disease, Epidemiology/Public Health, Orthopedics

Keywords: spinal tuberculosis, transpedicular, decompression

Introduction

Tuberculosis (TB) is a chronic granulomatous infection, and spinal involvement is a destructive form of TB [1-2]. Spinal TB (Pott's disease) accounts for 50% of skeletal TB and is more common in children and young adults [3]. It most commonly affects the thoracolumbar junction [4]. Spinal TB is also known to have neurological complications in about 10%–43% of the cases [5]. Early diagnosis and treatment is mandatory in order to avoid neurological complications and spinal deformity.

With the use of modern antitubercular drugs and rest and mobilization with suitable orthosis, biological control of the disease can be achieved along with a better quality of life as well as improved function of the joint involved. Surgery is indicated if the diagnosis is uncertain, an extensively spread lesion with or without abscess, a potentially unstable spine with or without neurological deficit which should be stabilized and for refractory disease in an adult and in children when kyphosis is likely to progress with growth [6].

We report a case of a young female with tuberculosis of the spine who was treated with a different technique of modified transpedicular vertebral curettage with a successful outcome.

Case Presentation

A 25-year-old female presented with an eight-month history of low back pain radiating to the left lower limb. The pain was associated with an evening rise of temperature and loss of appetite. She was not able to stand or walk for the past 15 days. She had a history of night pains

Received 11/17/2016

Review began 11/24/2016

Review ended 11/25/2016

Published 12/06/2016

© Copyright 2016

Golwala et al. This is an open access article distributed under the terms of the Creative Commons Attribution License CC-BY 3.0., which permits unrestricted use, distribution, and reproduction in any medium, provided the original author and source are credited.

How to cite this article

Golwala P, Kapoor C, Shah M, et al. (December 06, 2016) A Case of Koch's Spine Treated with Modified Transpedicular Vertebral Curettage and Posterior Fixation: A Novel Technique. Cureus 8(12): e915. DOI 10.7759/cureus.915

as well. There were no associated comorbidities present like diabetes mellitus and no history of immunosuppressant drugs. She had a history of BCG vaccination after birth.

On examination, tenderness was present over the D12 and L1 regions as well as over the left paraspinal area. There was gibbus formation over D12-L1 spinous processes. The left paraspinal area had fullness from D10 to the sacral level. The neurological examination showed it to be Frankel grade C.

Blood investigations were done, which showed an increase in the total WBC count with raised lymphocytes and ESR. Plain radiographs of the dorso-lumbar-sacral spine were obtained, which showed a lesion involving the D12 and L1 vertebral bodies (Figure 1). There was decrease in the intervertebral disc space and wedging of L1 vertebrae with a kyphotic deformity, which suggested tuberculosis.

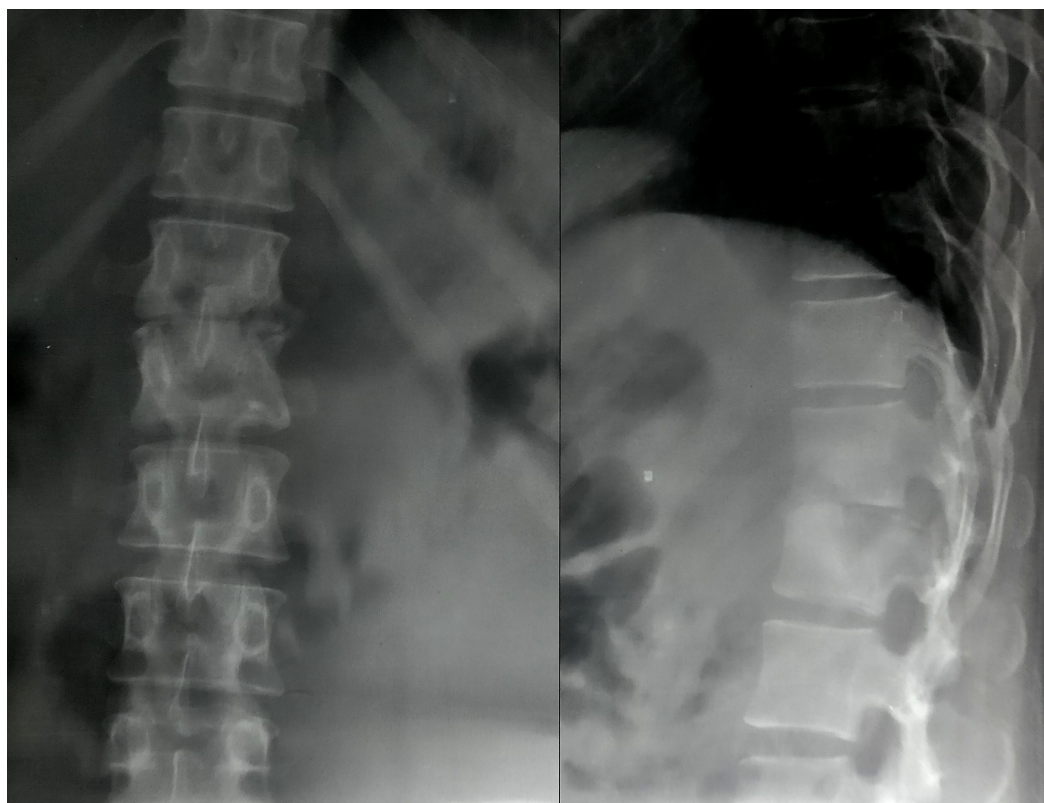

FIGURE 1: Pre-op radiograph of dorso-lumbar spine (antero-posterior and lateral views)

Shows lesion at D12 and L1 vertebrae with kyphotic deformity and destruction of disc space.

An ultrasonography (USG) of the abdomen and pelvis showed a well-defined collection of free floating internal debris in the left lumbar paraspinal region measuring 14 cm x 4.5 cm. A magnetic resonance imaging (MRI) of the dorso-lumbar spine showed a lesion over D12-L1 vertebral bodies with erosion of the disc along with cord and exiting nerve root compression, more on the left side. There was a large collection of fluid on the left iliopsoas region measuring 20.3 cm x 9.2 cm (Figure 2). All these features confirmed the diagnosis of tuberculosis.

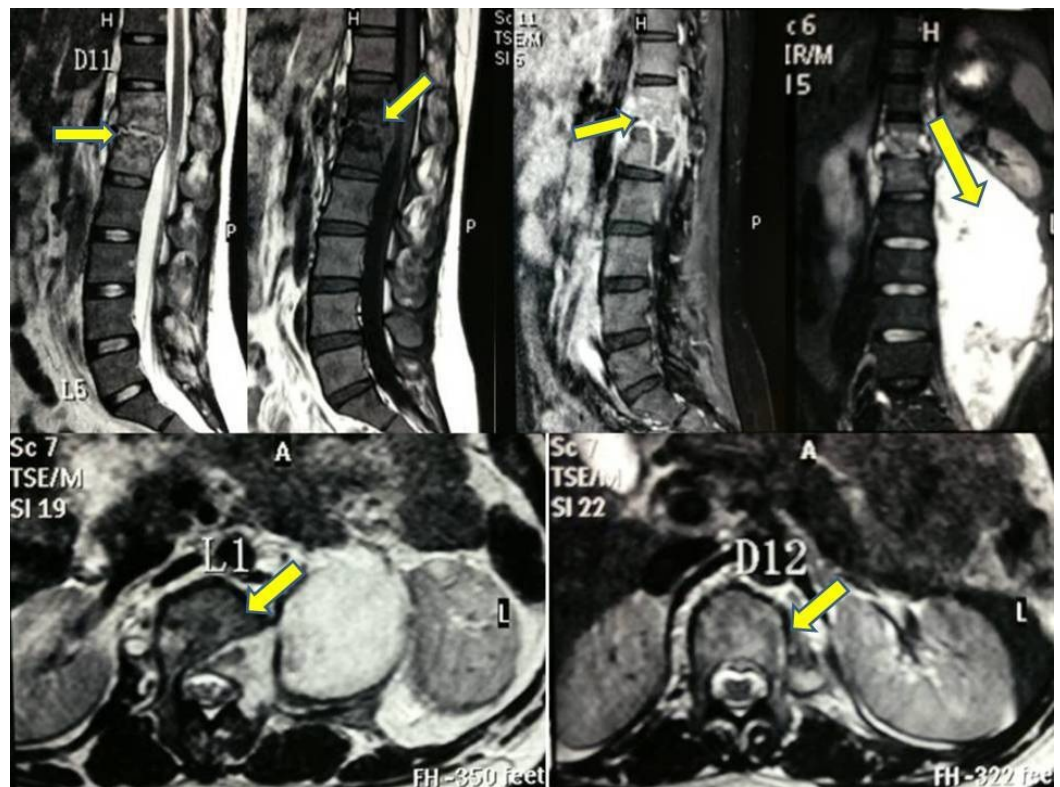

FIGURE 2: MRI spine (sagittal, coronal and axial cuts)

Shows altered marrow signal intensity, hyperintense on T2 and hypointense on T1. There is also a large collection of fluid on the left side iliopsoas region measuring 20.3 cm x 9.2 cm.

Antitubercular drugs (AKT) (isoniazid, rifampicin, ethambutol, pyrazinamide and alternate day streptomycin (IM injection) were given for two weeks, and then the patient was submitted for surgery after obtaining a written informed consent.

A new technique was adopted in which the posterior approach was taken and the D12 and L1 vertebral pedicles were identified and entry was made through the pedicles into the diseased body. The tracts were dilated with sequential screw taps of size 3.5 mm, 4.5 mm, 5.5 mm, and 6.5mm. Curettes were then inserted in the tract created through the pedicles of D12 and L1 into the respective vertebral bodies to remove the diseased tissue and necrotic debris and thus help in debridement and decompression (Figure 3).



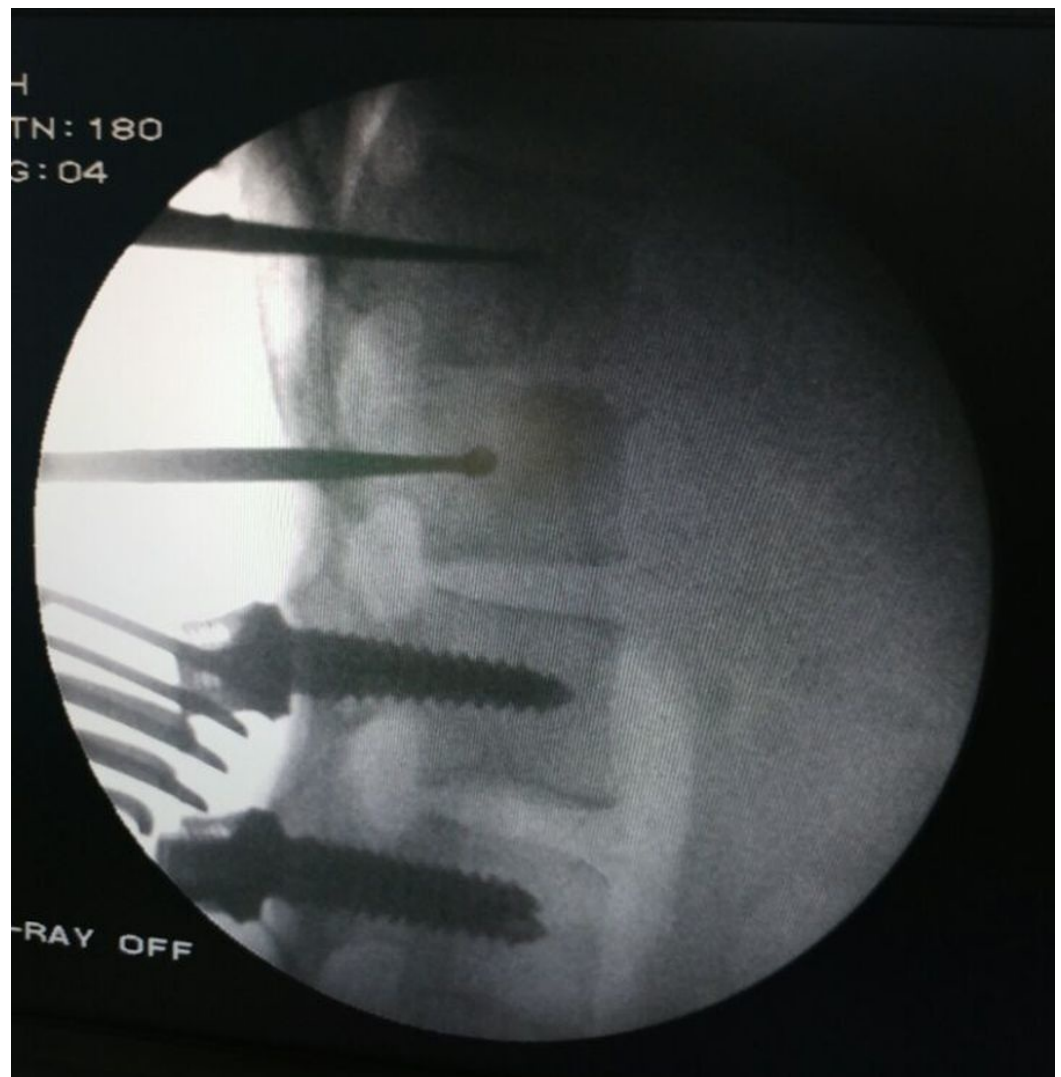

FIGURE 3: Intra-op IITV image

Shows fixation with pedicle screws and transpedicular curettage of the body of L1 vertebra with a curette to remove the tubercular material. IITV - image intensifier television.

Pus started oozing out through the tracts in the pedicles, which suggested that it was multidrug resistant (MDR) TB. As the collection was more on left side, we did transversectomy of L1 vertebra on the left side and about 900 ml of pus was drained out from the iliopsoas abscess (Figure 4). The pus was sent for culture and sensitivity and the caseous material was sent for biopsy, which confirmed it to be tuberculous material.

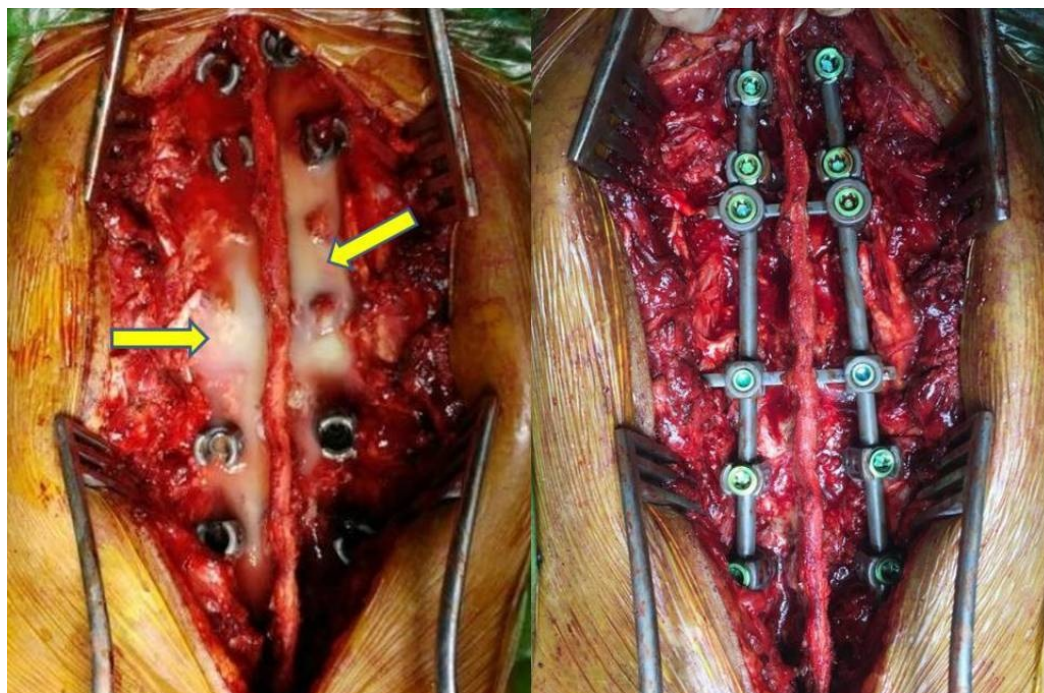

FIGURE 4: Intra-op clinical picture

Shows pus coming out through the tract created after transpedicular curettage and decompression, which was drained out totally (left). Posterior fixation with titanium screws done at two levels above and two levels below the affected vertebrae (right).

After this, posterior fixation was done using titanium pedicle screws in D10-11 and L2-3 vertebrae, interconnected with two rods and two interlinks (Figure 5). This helped in correction of the kyphotic deformity and stabilization of the spine.

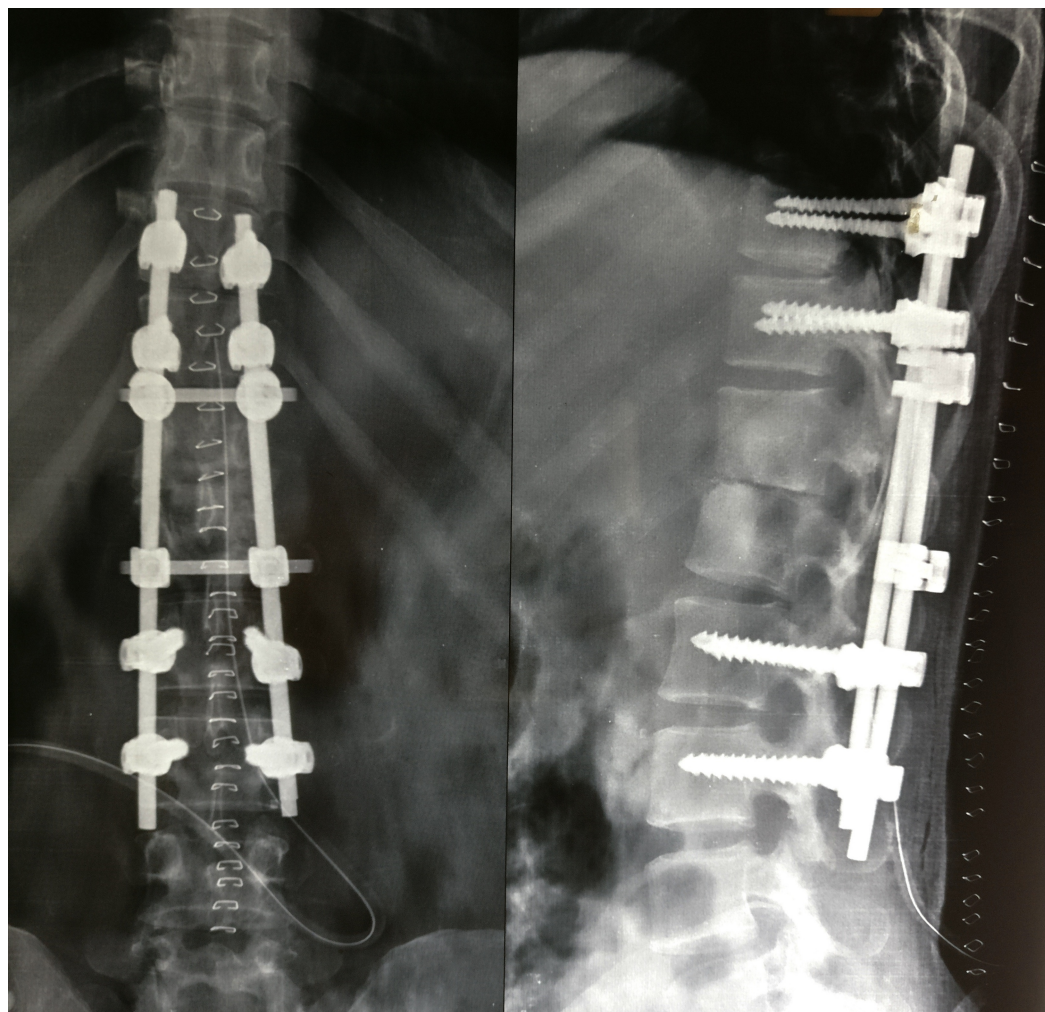

FIGURE 5: Post-op radiograph of dorso-lumbar spine (antero-posterior and lateral views)

Posterior fixation with pedicle screws and rods with two interlinks showing correction of kyphotic deformity.

Postoperatively, she was kept on bedrest for 15 days and then ambulation was started with ASH (anterior spinal hyperextension) brace for three months. The neurology improved to Frankel grade E by two months. The antitubercular drugs were continued for one year. At final follow-up at 22 months, clinical and radiological features were noted, which showed complete healing and fusion of D12-L1 vertebrae with maintenance of correction on radiographs with no pain and no neurological deficit (Figure 6).

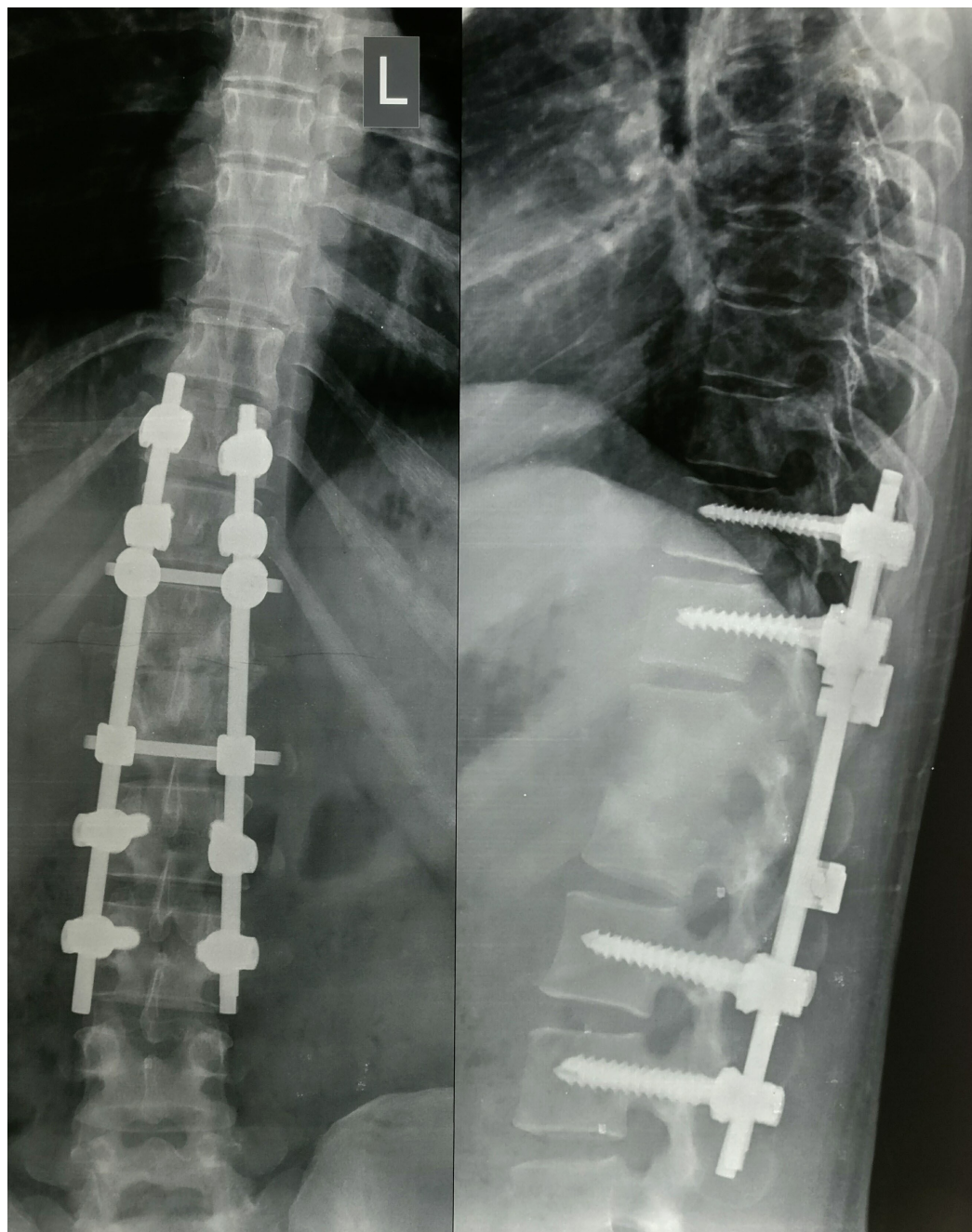

FIGURE 6: Follow-up radiograph at 22 months

Shows fusion of the affected vertebrae and healing of the lesion with sclerotic bone with maintenance of the correction.

Discussion

Tuberculosis of the spine is a challenging disease to treat because of the prolonged time of conservative treatment and the technical difficulties of surgical intervention. Patients treated conservatively show an increase in deformity of about 15 degrees. Pan-vertebral lesions, therapeutically refractory disease, severe kyphosis, a developing neurological deficit, lack of improvement or deterioration are indications for surgery, which was also seen in our case [7].

An ideal approach should be one that can provide easy access for complete removal of diseased

tissue, not aggravate instability, aid in correction of deformity along with stabilization and fusion, and cause minimal morbidity (blood loss, iatrogenic complications). Traditionally, the anterior approach has been preferred throughout the spine to achieve the above mentioned goals because it offers direct access to the diseased vertebral bodies for debridement and instrumentation. However, the anterior approach has the limitation of being technically very difficult and with a risk of injury to viscera, vascular, and neural structures [8].

Alternatively, a number of posterior approaches have been used to access the anterior vertebral column. These include the transpedicular approach with pedicle subtraction osteotomy, costotransversectomy and antero-lateral decompression [9]. Advantages of the single posterior approach include single staged surgery, avoidance of thoracotomy and a faster recovery period.

We have modified the above described procedures and devised a modified transpedicular approach without pedicle subtraction osteotomy in which through the tract created in the pedicle, the entire vertebral body is curetted out and posterior stabilization is done using instrumentation. We utilize the pedicle as a channel for entry anteriorly into the vertebral body, either unilaterally or bilaterally through the conventional pedicle screw site keeping the lateral pedicle wall intact. Our hypothesis is that once the vertebral body is curetted out, there is hematoma formation in the space created, which gets organised over a period of time into new bone, which leads to fusion as well.

The advantage of this approach is that it preserves the laminae as well as the pedicle, the removal of which can produce instability. This procedure causes less morbidity and significant improvement in pain. It is simple and safe, providing adequate exposure for drainage of paraspinal abscesses as well by doing transversectomy, if required along with the correction of kyphosis. The transpedicular curettage also obviates the need for fusion as the column is left intact.

Conclusions

We have used a middle-path approach to treat this condition surgically without the associated comorbidities of the anterior approach. It is a reliable and safe technique to achieve anterior decompression of the spinal canal and posterior stabilization through a single approach and with fewer complications.

Additional Information

Disclosures

Human subjects: Consent was obtained by all participants in this study. **Conflicts of interest:** In compliance with the ICMJE uniform disclosure form, all authors declare the following: **Payment/services info:** All authors have declared that no financial support was received from any organization for the submitted work. **Financial relationships:** All authors have declared that they have no financial relationships at present or within the previous three years with any organizations that might have an interest in the submitted work. **Other relationships:** All authors have declared that there are no other relationships or activities that could appear to have influenced the submitted work.

References

1. Rezai AR, Lee M, Cooper PR, et al.: Modern management of spinal tuberculosis . *Neurosurgery*. 1995, 36:87–97.
2. Turgut M: Spinal tuberculosis (Pott's disease): its clinical presentation, surgical management, and outcome. A survey study on 694 patients. *Neurosurg Rev*. 2001, 24:8–13.
3. Garg RK, Somvanshi DS: Spinal tuberculosis: a review. *J Spinal Cord Med*. 2011, 34:440–454.

[10.1179/2045772311Y.0000000023](https://doi.org/10.1179/2045772311Y.0000000023)

4. Jain AK, Dhammi IK, Jain S, Kumar J: Simultaneously anterior decompression and posterior instrumentation by extrapleural retroperitoneal approach in thoracolumbar lesions. *Indian J Orthop*. 2010, 44:409–416. [10.4103/0019-5413.69315](https://doi.org/10.4103/0019-5413.69315)
5. Sai Kiran NA, Vaishya S, Kale SS, et al.: Surgical results in patients with tuberculosis of the spine and severe lower-extremity motor deficits: a retrospective study of 48 patients. *J Neurosurg Spine*. 2007, 6:320–326. [10.3171/spi.2007.6.4.6](https://doi.org/10.3171/spi.2007.6.4.6)
6. Chacko AG, Moorthy RK, Chandy MJ: The transpedicular approach in the management of thoracic spine tuberculosis: a short-term follow up study. *Spine*. 2004, 29:363–367.
7. Jain AK: Tuberculosis of spine: research evidence to treatment guidelines. *Indian J Orthop*. 2016, 50:3–9. [10.4103/0019-5413.173518](https://doi.org/10.4103/0019-5413.173518)
8. Faciszewski T, Winter RB, Lonstein JE, et al.: The surgical and medical perioperative complications of anterior spinal fusion surgery in the thoracic and lumbar spine in adults: a review of 1223 procedures. *Spine*. 1995, 20:1592–1599.
9. Klimo Jr P, Dailey AT, Fessler RG: Posterior surgical approaches and outcomes in metastatic spine-disease. *Neurosurg Clin N Am*. 2004, 15:425–35. [10.1016/j.nec.2004.04.006](https://doi.org/10.1016/j.nec.2004.04.006)