

Acute Necrotizing Encephalopathy Associated With SARS-CoV-2 Exposure in a Pediatric Patient

Claudia Lazarte-Rantes^{1, 2}, Julissa Guevara-Castañón³, Lelia Romero⁴, Daniel Guillén-Pinto⁵

1. Pediatric Radiology, Instituto Nacional de Salud del Niño San Borja, Lima, PER 2. Pediatric Radiology, Resocentro, Lima, PER 3. Pediatric Neurology, Hospital III "José Cayetano Heredia", Piura, PER 4. Radiology, Resocentro, Lima, PER 5. Pediatric Neurology, Hospital Cayetano Heredia, Universidad Peruana Cayetano Heredia, Lima, PER

Corresponding author: Claudia Lazarte-Rantes, claudiaisabellazarte@hotmail.com

Abstract

We present the case of a nine-month-old male child with three days of fever, irritability, left focal seizure, and febrile focal status epilepticus. He had no history of previous comorbidities. A lumbar puncture was performed, which showed cerebrospinal fluid (CSF) leukocytosis; protein and glucose were normal, and the polymerase chain reaction (PCR) panel for 14 pathogens in CSF was negative. Immunoglobulin G (IgG) qualitative and quantitative tests were positive for coronavirus disease 2019 (COVID-19) upon arrival. An MRI performed one week after the initial onset showed findings suggestive of acute necrotizing encephalopathy (ANE). The patient required mechanical ventilation. However, his symptoms did not improve and follow-up imaging two weeks later showed progression of the disease with hemorrhagic changes. To our knowledge, this is the first reported case of ANE associated with severe acute respiratory syndrome coronavirus 2 (SARS-CoV-2) infection in a pediatric patient.

Categories: Neurology, Pediatrics, Radiology

Keywords: acute necrotizing encephalitis, child, covid-19, sars cov-2

Introduction

The most common viral pathogens associated with respiratory infections in humans are influenza, human metapneumovirus, respiratory syncytial virus, and coronavirus [1]. The invasion of viral respiratory pathogens into the central nervous system (CNS) requires some degree of neurotropism [2]. For acute neurologic diseases, the neuropathogenesis of coronavirus disease 2019 (COVID-19) has been described as associated with cases of encephalitis, Guillain-Barré syndrome (GBS), acute disseminated encephalomyelitis (ADEM), acute flaccid myelitis, acute cerebrovascular disease, and necrotizing encephalopathy during infection, as well as symptomatic manifestation with headache, anosmia/hyposmia, ageusia, vision loss, neuralgic pain, myalgia, insomnia, dizziness, and status epilepticus [3,4].

It is believed that severe acute respiratory syndrome coronavirus 2 (SARS-CoV-2) enters into human cells by binding to angiotensin-converting enzyme receptors, and hence the cells expressing this receptor are the most vulnerable to injury [5]. Among them, glial cells and neurons, as well as endothelial and arterial smooth muscle cells in the brain, are prone to neurotropic damage. Mechanisms of entry can be through hematogenous dissemination via endothelial cells or via the cribriform plate and olfactory bulb [6]. However, CNS involvement can also be due to a "cytokine storm" similar to hemophagocytic lymphohistiocytosis with consequent sepsis and multiorgan failure [7].

COVID-19 infection is known to principally affect the respiratory system, with adults being more vulnerable than children, and its neurotropic characteristics have been frequently reported. However, in our case, the ANE was thought to be an autoimmune mechanism as immunoglobulin G (IgG) was positive and polymerase chain reaction (PCR) for COVID-19 was negative, which was in line with other cases reported in patients with encephalitis [8].

Case Presentation

We present the case of a nine-month-old male child, who had been born by cesarean section due to macrosomia with a head circumference at p50, with normal motor development. He was brought to the emergency room with three days of fever of 38 °C and irritability. On the third day of the disease onset, he presented a left clonic focal seizure lasting 30 seconds with a rectal temperature of 38.5 °C. Seven hours later, he presented two left clonic focal seizures lasting one minute. He was admitted to the emergency room with a rectal temperature of 39.5 °C, head circumference at p50, no skin lesions, and episodes of irritability and drowsiness, global hypotonia, hyperreflexia, and no meningeal signs; photomotor reflex was present and no cranial nerves abnormalities were observed. The laboratory results showed leukocytosis with neutrophilia and positive qualitative and quantitative IgG for COVID-19.

On the fourth day of the disease onset, he presented stupor, fever of 40 °C, left focal febrile seizure lasting

Review began 03/19/2021

Review ended 04/15/2021

Published 05/13/2021

© Copyright 2021

Lazarte-Rantes et al. This is an open access article distributed under the terms of the Creative Commons Attribution License CC-BY 4.0., which permits unrestricted use, distribution, and reproduction in any medium, provided the original author and source are credited.

How to cite this article

Lazarte-Rantes C, Guevara-Castañón J, Romero L, et al. (May 13, 2021) Acute Necrotizing Encephalopathy Associated With SARS-CoV-2 Exposure in a Pediatric Patient. Cureus 13(5): e15018. DOI 10.7759/cureus.15018

more than five minutes, leading to febrile focal status epilepticus. The management of epileptic state was started, and it was controlled with 7 mcg/kg/minute of midazolam infusion, intubation, and ventilatory support. Cerebrospinal fluid (CSF) analysis showed mild leukocytosis; protein and glucose were normal and the PCR panel for 14 pathogens in CSF were negative (Table 1).

Variables	Results
Color	Cristal rock
Leukocytes	8 cells/mm ³
Protein	27 mg/dl
Glucose	82 mg/dl
Red blood cells	0
Gram stain	Negative
Chinese ink	Negative
Ziehl-Neelsen staining	Negative
Culture	Negative
Escherichia coli	Not detected
Haemophilus influenzae type B	Not detected
Listeria monocytogenes	Not detected
Neisseria meningitidis	Not detected
Streptococcus agalactiae	Not detected
Streptococcus pneumoniae	Not detected
Cytomegalovirus (CMV)	Not detected
Enterovirus	Not detected
Herpes simplex virus 1	Not detected
Herpes simplex virus 2	Not detected
Human herpesvirus 6	Not detected
Parechovirus	Not detected
Varicella-zoster virus	Not detected
Cryptococcus neoformans/gattii	Not detected

TABLE 1: CSF analysis of the patient

CSF: cerebrospinal fluid

On the sixth day of the disease onset, his seizures were in control and mechanical ventilation was stopped. At the follow-up, he presented clinical signs of autonomic dysfunction. He persisted with the compromise of the sensorium, necessitating the initiation of treatment with immunoglobulins 4 gr/day for five days. At 72 hours after the beginning of treatment, a slight improvement was observed in the neurological exam, and the patient became hemodynamically stable.

As in other tests carried out in patients with COVID-19, our patient had an increase in D-dimer and lactic dehydrogenase but with a normal value of ferritin and normal dosage of vitamin D. Dosage quantitative IgG COVID-19 showed a cut-off index (COI) of 62.5 [method: time-resolved immunofluorometric assay (TR-IFMA)]. RT-PCR for SARS-CoV-2 detection in nasopharyngeal swab was negative. PCR for influenza detection was also negative (Table 2).

Test	Value	Units	Referential values
Total and fractionated protein	8.56	g/dL	6.1-7.9
Albumin	5.1	g/dL	3.5-4.8
Globulin	3.39	g/dL	2.6-3.1
Lactic dehydrogenase	307	U/L	135-225
D-dimer	1.57	µg/ml	0.06-0.70
Ferritin	139.50	ng/ml	20-200
Vitamin D (25-hydroxyvitamin D)	115.60	ng/ml	20-160
T.qualitative COVID-19	IgG (+)		
Dosage quantitative IgM COVID-19	0	COI	≥1
Dosage quantitative IgG COVID-19	62.5	COI	≥1
SARS-coronavirus RT-PCR (respiratory)	Negative		
PCR influenza	Negative		

TABLE 2: Laboratory test results of the patient

COVID-19: coronavirus disease 2019; IgM: immunoglobulin M; IgG: immunoglobulin G; SARS: severe acute respiratory syndrome; RT-PCR: reverse transcription-polymerase chain reaction; COI: cut-off index

A brain MRI was performed on the 15th day of the disease onset, which showed areas of necrosis at the thalami and at the cortico-subcortical junction in the parietal and occipital lobes with no contrast enhancement (Figure 1). Areas of restricted diffusion were seen on the posterior limb of the internal capsule, the posterior body of the corpus callosum and corona radiata, as well as at the cortico-subcortical junction of occipital lobes (Figure 2). A follow-up brain MRI two weeks later showed loss of parenchyma on previously affected areas as well as a blooming artifact on susceptibility-weighted images, suggestive of hemorrhagic changes that were very discreet on initial images (Figures 1, 2).

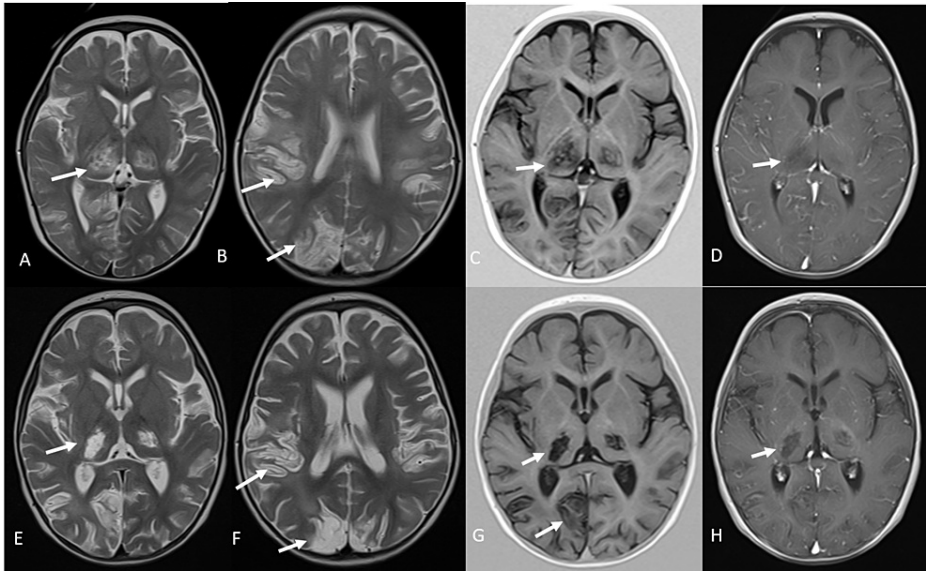

FIGURE 1: First and second brain MRI

Axial T2-weighted images (A and B) and the axial T1-inversion recovery image (C) show necrosis of both the thalamus and at the cortico-subcortical junction of both parietal and occipital lobes with a lack of contrast enhancement (D). Images E-H show the evolution of the previous findings two weeks later with the loss of parenchyma

MRI: magnetic resonance imaging

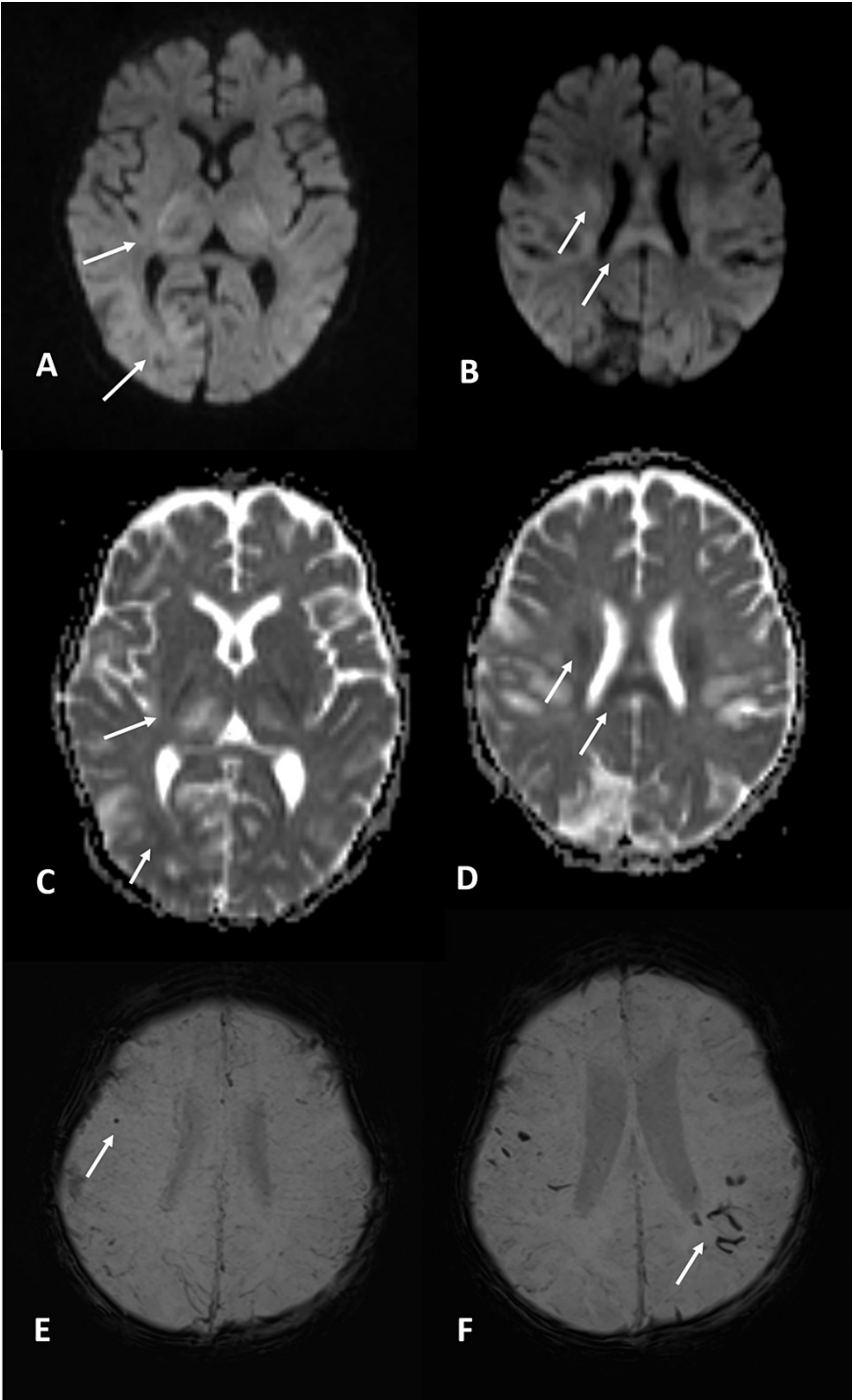

FIGURE 2: MRI – diffusion and SWI

Diffusion (A, B) and ADC map (C, D) at the initial exam show restriction in the posterior limb of the internal capsule, cortico-subcortical junction of the occipital lobes (A and C), the posterior body of the corpus callosum, and corona radiate (B and D). A little dot of hemorrhage was visualized in the frontal lobe at the initial exam as a blooming artifact in the susceptibility-weighted image (E). In the follow-up exam, more hemorrhagic changes were visualized in the parietal lobes (F)

MRI: magnetic resonance imaging; SWI: susceptibility-weighted imaging; ADC: apparent diffusion coefficient

The patient was discharged awake with few episodes of irritability; he had quadriparesis, axial hypotonia, appendicular hypertonia, and global hyperreflexia. He had not achieved head and trunk motor control by the time of discharge.

Discussion

ANE associated with COVID-19 has been reported in very few cases among the adult population [4,9,10]. Although some pediatric cases have been reported with acute encephalopathy, edema, and acute ischemic stroke associated with coronavirus disease [11-14], to our knowledge, this is the first reported case of a child with positive IgG of SARS-CoV-2 and ANE.

Although most recent theories on the physiopathology of ANE suggest an immune-mediated or metabolic cause, it has been frequently associated with viral agents such as influenza A, mycoplasma, or herpes simplex virus [13,15]. The clinical onset is rapid and progressive with a poor prognosis, and neurological symptoms are non-specific, but most frequently involve seizures and impaired consciousness as in our case.

MR features consist of multiple T2-hyperintense symmetrical lesions most frequently found in the thalami as well as putamina, periventricular white matter, cerebellum, and brain stem tegmentum. Hemorrhage and cavitation may also be present. The extent of lesions on MRI has been found to correlate to a worse prognosis, particularly when the brain stem is involved, as well as the presence of hemorrhage or tissue loss, such as in our case. Most frequent MR findings on pediatric patients with neurological manifestations of COVID-19 include signal changes in the splenium consisting of T2-hyperintense lesions with or without restricted diffusion, most likely secondary to multisystem inflammatory syndrome [8]. Involvement of the genu and centrum semiovale has also been described. Among the differential diagnosis of multiple symmetric T2-hyperintense lesions with thalamic involvement are toxic encephalopathy, hemolytic uremic syndrome, and hemorrhagic shock [15,16].

We observed elevated levels of lactate dehydrogenase and D-dimer; previous studies involving infections caused by COVID-19 have routinely reported the elevation of these clinical markers [17]. Zhou et al. reported that an elevated D-dimer (>1 ug/L) at admission is a risk factor for death in adult patients with COVID-19 [18]. Typical abnormal laboratory findings were also reported, such as elevated D-dimer, in a cohort of pediatric patients with COVID-19. Also, an elevated D-dimer level was more frequent in infants (zero to one year in age) than in the other age groups, and this may suggest that infants might be more seriously affected by COVID-19 than older children [19].

The limitation of this report is that we could not obtain positive PCR for SARS-CoV-2 at the initial stage of the disease in the patient. However, due to the clinical manifestations and MRI findings, we postulate that this case represents an association between ANE and SARS-CoV-2 exposure due to autoimmune-mediated mechanisms similar to other case reports in adults. Likewise, there was an epidemiological antecedent of two relatives who shared the same physical environment with the infant, and they were also found to be positive for IgM and IgG in the qualitative test for COVID-19.

Conclusions

ANE associated with SARS-CoV-2 due to autoimmune-mediated mechanisms has been described in the adult population. Children could also be at risk of developing this disease following COVID-19 infection. Pediatricians need to be aware of this association in pediatric patients with COVID-19 presenting to the emergency room with neurologic symptoms and clinical worsening. This new case adds to the new body of evidence related to CNS involvement in SARS-CoV-2, and further studies are required to gain more insight into this.

Additional Information

Disclosures

Human subjects: Consent was obtained or waived by all participants in this study. **Conflicts of interest:** In compliance with the ICMJE uniform disclosure form, all authors declare the following: **Payment/services info:** All authors have declared that no financial support was received from any organization for the submitted work. **Financial relationships:** All authors have declared that they have no financial relationships at present or within the previous three years with any organizations that might have an interest in the submitted work. **Other relationships:** All authors have declared that there are no other relationships or activities that could appear to have influenced the submitted work.

References

- Desforges M, Le Coupanec A, Dubeau P, Bourgouin A, Lajoie L, Dubé M, Talbot PJ: Human coronaviruses and other respiratory viruses: underestimated opportunistic pathogens of the central nervous system?. *Viruses*. 2019, 12:14. [10.3390/v12010014](#)
- Saad M, Omrani AS, Baig K, et al.: Clinical aspects and outcomes of 70 patients with Middle East respiratory syndrome coronavirus infection: a single-center experience in Saudi Arabia. *Int J Infect Dis*. 2014, 29:301-6. [10.1016/j.ijid.2014.09.003](#)
- Wu F, Zhao S, Yu B, et al.: A new coronavirus associated with human respiratory disease in China. *Nature*. 2020, 579:265-9. [10.1038/s41586-020-2008-3](#)
- Poyiadji N, Shahin G, Noujaim D, Stone M, Patel S, Griffith B: COVID-19-associated acute hemorrhagic necrotizing encephalopathy: imaging features. *Radiology*. 2020, 296:E119-20. [10.1148/radiol.2020201187](#)
- Zhou Z, Kang H, Li S, Zhao X: Understanding the neurotropic characteristics of SARS-CoV-2: from

- neurological manifestations of COVID-19 to potential neurotropic mechanisms. *J Neurol*. 2020, 267:2179-84. [10.1007/s00415-020-09929-7](https://doi.org/10.1007/s00415-020-09929-7)
6. Baig AM, Khaleeq A, Ali U, Syeda H: Evidence of the COVID-19 virus targeting the CNS: tissue distribution, host-virus interaction, and proposed neurotropic mechanisms. *ACS Chem Neurosci*. 2020, 11:995-8. [10.1021/acscchemneuro.0c00122](https://doi.org/10.1021/acscchemneuro.0c00122)
 7. Mehta P, McAuley DF, Brown M, Sanchez E, Tattersall RS, Manson JJ: COVID-19: consider cytokine storm syndromes and immunosuppression. *Lancet*. 2020, 395:1033-4. [10.1016/S0140-6736\(20\)30628-0](https://doi.org/10.1016/S0140-6736(20)30628-0)
 8. Abdel-Mannan O, Eyre M, Löbel U, et al.: Neurologic and radiographic findings associated with COVID-19 infection in children. *JAMA Neurol*. 2020, 77:1-6. [10.1001/jamaneurol.2020.2687](https://doi.org/10.1001/jamaneurol.2020.2687)
 9. Delamarre L, Gollion C, Grouteau G, et al.: COVID-19-associated acute necrotising encephalopathy successfully treated with steroids and polyvalent immunoglobulin with unusual IgG targeting the cerebral fibre network. *J Neurol Neurosurg Psychiatry*. 2020, 91:1004-6. [10.1136/jnnp-2020-323678](https://doi.org/10.1136/jnnp-2020-323678)
 10. Ghosh R, Dubey S, Finsterer J, Chatterjee S, Ray BK: SARS-CoV-2-associated acute hemorrhagic, necrotizing encephalitis (AHNE) presenting with cognitive impairment in a 44-year-old woman without comorbidities: a case report. *Am J Case Rep*. 2020, 21:e925641. [10.12659/AJCR.925641](https://doi.org/10.12659/AJCR.925641)
 11. Kinikar A, Kulkarni R, Rajput U, Karyakarte R: Acute encephalopathy in a child with COVID-19 infection. *Pediatr Infect Dis*. 2020, 2:62-3. [10.5005/jp-journals-10081-1244](https://doi.org/10.5005/jp-journals-10081-1244)
 12. Kim MG, Stein AA, Overby P, et al.: Fatal cerebral edema in a child with COVID-19. *Pediatr Neurol*. 2021, 114:77-8. [10.1016/j.pediatrneurol.2020.10.005](https://doi.org/10.1016/j.pediatrneurol.2020.10.005)
 13. McAbee GN, Brosgol Y, Pavlakis S, Agha R, Gaffoor M: Encephalitis associated with COVID-19 infection in an 11-year-old child. *Pediatr Neurol*. 2020, 109:94. [10.1016/j.pediatrneurol.2020.04.013](https://doi.org/10.1016/j.pediatrneurol.2020.04.013)
 14. Shen MY, Dugue R, Maldonado-Soto AR, Thakur KT, Zyskind I, Vargas WS: Acute ischemic stroke in a pediatric patient with known exposure to COVID-19 and positive serology. *Pediatr Neurol*. 2021, 116:39-40. [10.1016/j.pediatrneurol.2020.12.003](https://doi.org/10.1016/j.pediatrneurol.2020.12.003)
 15. Wong AM, Simon EM, Zimmerman RA, Wang HS, Toh CH, Ng SH: Acute necrotizing encephalopathy of childhood: correlation of MR findings and clinical outcome. *AJNR Am J Neuroradiol*. 2006, 27:1919-23.
 16. Yagishita A, Nakano I, Ushioda T, Otsuki N, Hasegawa A: Acute encephalopathy with bilateral thalamotegmental involvement in infants and children: imaging and pathology findings. *AJNR Am J Neuroradiol*. 1995, 16:439-47.
 17. Badal S, Thapa Bajgain K, Badal S, Thapa R, Bajgain BB, Santana MJ: Prevalence, clinical characteristics, and outcomes of pediatric COVID-19: A systematic review and meta-analysis. *J Clin Virol*. 2021, 135:104715. [10.1016/j.jcv.2020.104715](https://doi.org/10.1016/j.jcv.2020.104715)
 18. Zhou F, Yu T, Du R, et al.: Clinical course and risk factors for mortality of adult inpatients with COVID-19 in Wuhan, China: a retrospective cohort study. *Lancet*. 2020, 395:1054-62. [10.1016/S0140-6736\(20\)30566-3](https://doi.org/10.1016/S0140-6736(20)30566-3)
 19. Yasuhara J, Kuno T, Takagi H, Sumitomo N: Clinical characteristics of COVID-19 in children: a systematic review. *Pediatr Pulmonol*. 2020, 55:2565-7. [10.1002/ppul.24991](https://doi.org/10.1002/ppul.24991)