

Unusual Manifestation of Superior Mesenteric Artery Syndrome in a Female Patient: A Case Presentation

Christian Fisahn¹, Marc Moisi², Randle Umeh³, Scott Sylvester⁴, Prasanthi Maddali², Susan J. Tubbs⁵, Rod J. Oskouian⁶, Marios Loukas⁷, R. Shane Tubbs²

1. Orthopedic Surgery, Swedish Neuroscience Institute 2. Neurosurgery, Seattle Science Foundation 3. Department of Anatomical Sciences, St. George's University School of Medicine, Grenada, West Indies 4. Anatomy, St. George's University 5. Anatomy, Seattle Science Foundation 6. Neurosurgery, Complex Spine, Swedish Neuroscience Institute 7. Department of Anatomical Sciences, St. George's University School of Medicine, Grenada, West Indies

✉ **Corresponding author:** Christian Fisahn, christian.fisahn@swedish.org

Disclosures can be found in Additional Information at the end of the article

Abstract

Superior mesenteric artery (SMA) syndrome is a rare clinical entity. We report a female patient presenting with abdominopelvic pain and diagnosed with superior mesenteric artery syndrome. Direct venography revealed a large ovarian varix that was treated with hysterectomy and unilateral oophorectomy. SMA syndrome can have many presentations often with small bowel obstruction. Obstruction of only the ovarian vein with resultant ovarian varix is an unusual presentation.

Categories: Cardiac/Thoracic/Vascular Surgery, Obstetrics/Gynecology, General Surgery

Keywords: superior mesenteric artery syndrome, pelvis, nutcracker syndrome, pelvic congestion syndrome, superior mesenteric artery

Introduction

Superior mesenteric artery (SMA) syndrome is a rare clinical entity that results from vascular compression of the third portion of the duodenum between the angle of the abdominal aorta and the SMA [1]. The syndrome was first described in 1842 by the Austrian professor Carl von Rokitsky, who observed the compression of the third part of the duodenum over the lumbar spine [1-2]. However, the first comprehensive series of 75 patients with SMA syndrome was not published until 1927 by Wilke [1-2]. His name ultimately became a common eponym for superior mesenteric artery syndrome.

The incidence of SMA syndrome in the general population is 0.013-3.0% with a mortality rate of 33% [1, 3-4]. The incidence is higher in young female patients who have had significant weight loss. Other potential causes are surgeries for spinal deformities, a higher than normal insertion of the ligament of Treitz, as well as conditions that lead to a loss of retroperitoneal fat [3-4]. We present an exceptionally rare form of SMA syndrome, which presents with the obstruction of only the ovarian vein with resultant ovarian varix as an unusual presentation. Informed consent was obtained from the patient for this study.

Case Presentation

A previously healthy 36-year-old female patient with one previous healthy birth presented with

Received 09/15/2016

Review began 09/19/2016

Review ended 09/20/2016

Published 09/22/2016

© Copyright 2016

Fisahn et al. This is an open access article distributed under the terms of the Creative Commons Attribution License CC-BY 3.0., which permits unrestricted use, distribution, and reproduction in any medium, provided the original author and source are credited.

How to cite this article

Fisahn C, Moisi M, Umeh R, et al. (September 22, 2016) Unusual Manifestation of Superior Mesenteric Artery Syndrome in a Female Patient: A Case Presentation. Cureus 8(9): e800. DOI 10.7759/cureus.800

poorly localized abdominopelvic pain lateralized to the left side but vague in nature. The pain was described as being worse in the supine position and after eating. There was no history of hematuria, proteinuria, or bowel obstruction. A physical examination failed to reveal any tenderness to palpation. The peripheral pulses were normal. The radiographs of the abdominopelvic region were normal so was the computed tomography (CT) scan demonstrated in Figure 1.

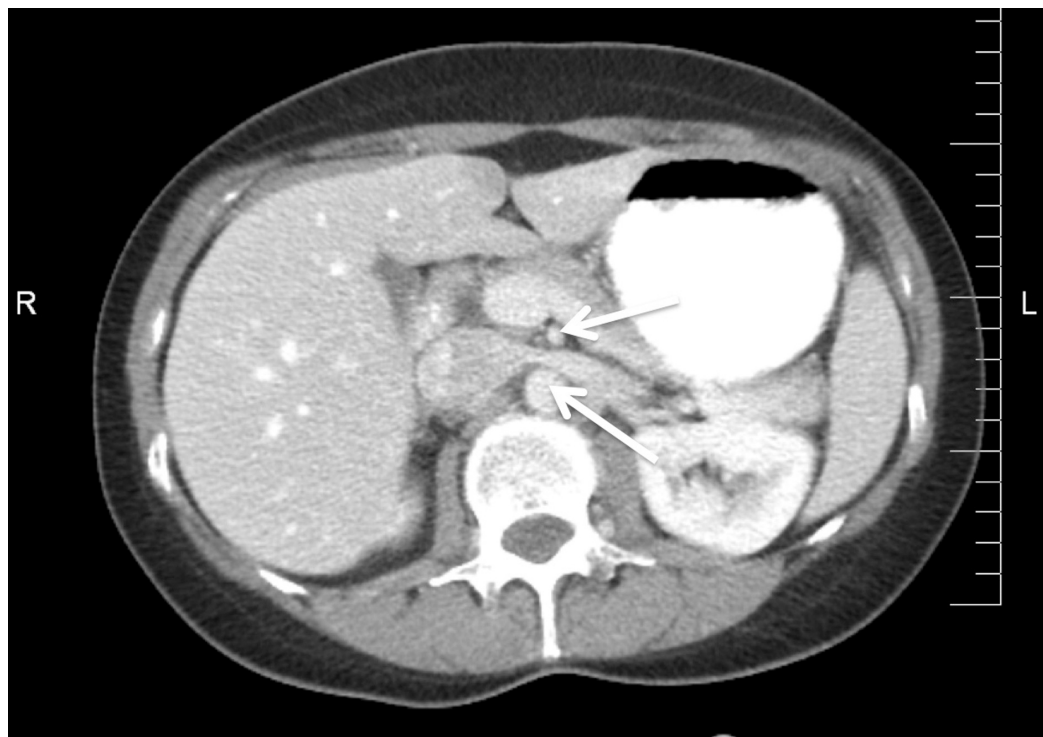

FIGURE 1: Axial CT of the abdomen

Relationship of the superior mesenteric artery (upper arrow) and aorta (lower arrow)

However, direct uterine injection venography revealed a very large ovarian varix with no proximal flow into the left ovarian vein shown in Figure 2. The diagnosis of SMA syndrome was made and hysterectomy with left side oophorectomy was performed. At the six-month follow-up, the patient's symptoms had completely resolved.

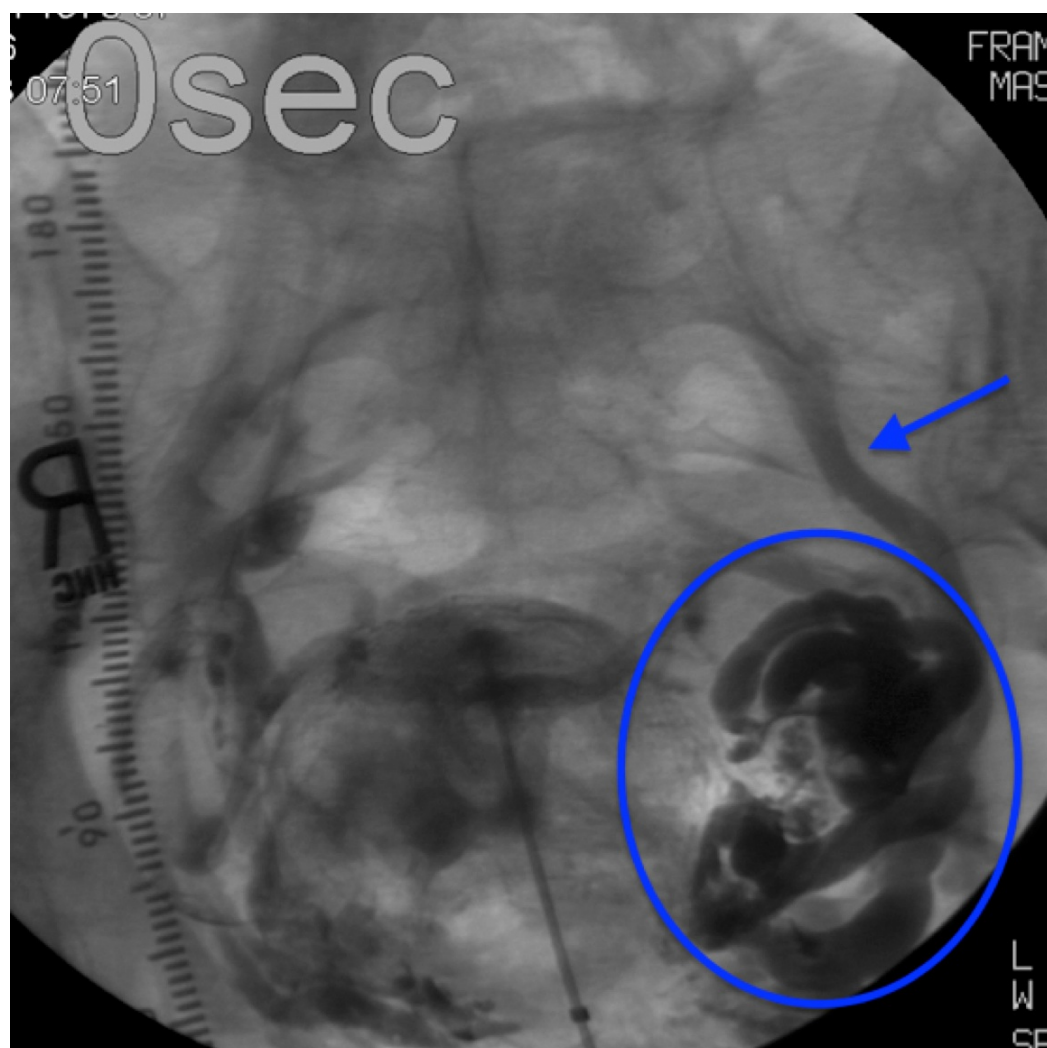

FIGURE 2: Intrauterine venography

Enlarged left ovarian vein (arrow) and huge ovarian varix (within circle)

Discussion

The SMA usually originates at the level of the L1 vertebra, behind the neck of the pancreas and leaves the aorta at an acute angle [1]. The normal angle that the SMA takes off from the abdominal aorta is at 45 degrees but ranges from 38–56 degrees [2, 5-6], and when the angle becomes hyperacute, ranging from 6–25 degrees as in SMA syndrome [2], it may cause luminal obstruction of the duodenum. The angle between the SMA and the duodenum is maintained by fat and lymphatic tissues, and certain conditions (anorexia nervosa, malabsorption, hypercatabolic states after surgery/burns, congenitally low origin of the SMA) may predispose an individual to SMA syndrome [5-7].

It is the loss of the retroperitoneal fat padding that leads to the acute angulation seen in SMA syndrome [4]. In the adult population, symptoms may not first appear until the angle between the SMA and the aorta falls below 20 degrees, and it is believed to be lower for pediatric patients [3]. The symptoms of SMA syndrome occur secondary to the duodenal obstruction that can present with early satiety, epigastric pain, possibly severe post-prandial pain/fullness, nausea and vomiting that may be bilious, anorexia, eructation, reflux, and 'food fear' leading to malnutrition, weight loss, and poor weight gain [6-7]. Conservative treatment for SMA

syndrome mainly consists of weight gain achieved orally or parenterally to reconstitute the mesenteric fat pad [3]. Failure of non-invasive conservative therapy is followed by surgical therapy with duodenojejunostomy being the preferred current treatment [3].

A rare clinical entity that arises as a result of a hyperacute angle between the aorta and the SMA is the nutcracker syndrome in which the left renal vein (LRV) is compressed between the abdominal aorta and the SMA as it crosses the aorta to enter the inferior vena cava (IVC), leading to renal and pelvic congestion [8]. The symptoms of LRV outflow obstruction include hematuria and/or proteinuria due to the rupture of thin-walled varices within the renal collecting system and flank and abdominal pain [9–10]. In addition, symptoms can arise from the secondary obstruction of veins that drain into the LRV, most notably the testicular vein in males and the ovarian and pelvic veins in females.

In males, obstructed outflow of the testicular vein can lead to painful dilatation of the pampiniform venous plexus, a condition known as varicocele [9]. This may occur due to obstructed flow at any point along the venous drainage system, but is commonly due to obstruction of the LRV between the SMA and the aorta as it crosses the aorta to enter the IVC. In women, obstructed LRV outflow can lead to secondary obstruction of veins and subsequent varices with a range of symptoms. The patients may be asymptomatic with incidental pelvic varicosities found on imaging of the pelvis, or they may have symptoms including any of the following: dyspareunia, dysuria, dysmenorrhea, and chronic pelvic pain [8, 10]. The presence of many of the preceding symptoms is often referred to as pelvic congestion syndrome [8].

In our review, the authors describe a female patient with SMA syndrome and huge, symptomatic left ovarian and parauterine varices. These varices were treated with hysterectomy and oophorectomy with vein ligation and resulted in the subsequent resolution of the patient's symptoms. One very interesting note is that the patient's LRV was not affected as is commonly seen in the nutcracker syndrome.

Conclusions

SMA syndrome can have many presentations often with small bowel obstruction. However, obstruction of the ovarian vein with resultant ovarian varix as the only presentation is unusual.

Additional Information

Disclosures

Human subjects: Consent was obtained by all participants in this study. No IRB necessary for Case Report at our institution. **Conflicts of interest:** In compliance with the ICMJE uniform disclosure form, all authors declare the following: **Payment/services info:** All authors have declared that no financial support was received from any organization for the submitted work. **Financial relationships:** All authors have declared that they have no financial relationships at present or within the previous three years with any organizations that might have an interest in the submitted work. **Other relationships:** All authors have declared that there are no other relationships or activities that could appear to have influenced the submitted work.

References

1. Welsch T, Büchler MW, Kienle P: Recalling superior mesenteric artery syndrome. *Dig Surg*. 2007, 24:149–156. [10.1159/000102097](https://doi.org/10.1159/000102097)
2. Lee TH, Lee JS, Jo Y, Park KS, Cheon JH, Kim YS, Jang JY, Kang YW: Superior mesenteric artery syndrome: where do we stand today?. *J Gastrointest Surg*. 2012, 16:2203–2211. [10.1007/s11605-012-2049-5](https://doi.org/10.1007/s11605-012-2049-5)
3. Zaraket V, Deeb L: Wilke's syndrome or superior mesenteric artery syndrome: fact or fantasy .

- Case Rep Gastroenterol. 2015, 9:194–199. [10.1159/000431307](https://doi.org/10.1159/000431307)
4. Capitano S, Donatelli G, Boccoli G: Superior mesenteric artery syndrome—believe in it! Report of a Case. Case Rep Surg. 2012, 2012:282646. [10.1155/2012/282646](https://doi.org/10.1155/2012/282646)
 5. Arthurs OJ, Mehta U, Set PA: Nutcracker and SMA syndromes: what is the normal SMA angle in children?. Eur J Radiol. 2012, 81:854–861. [10.1016/j.ejrad.2012.04.010](https://doi.org/10.1016/j.ejrad.2012.04.010)
 6. Fong JK, Poh AC, Tan AG, Taneja R: Imaging findings and clinical features of abdominal vascular compression syndromes. Am J Roentgenol. 2014, 203:29–36. [10.2214/AJR.13.11598](https://doi.org/10.2214/AJR.13.11598)
 7. Gebhart T: Superior mesenteric artery syndrome. Gastroenterol Nurs. 2015, 38:189–193. [10.1097/SGA.0000000000000107](https://doi.org/10.1097/SGA.0000000000000107)
 8. Inal M, Karadeniz Biligili MY, Sahin S: Nutcracker syndrome accompanying pelvic congestion syndrome; color doppler sonography and multislice CT findings: a case report. Iran J Radiol. 2014, 11:11075. [10.5812/iranradiol.11075](https://doi.org/10.5812/iranradiol.11075)
 9. Gulleroglu K, Gulleroglu B, Baskin: Nutcracker syndrome. World J Nephrol. 2014, 3:277–281. [10.5527/wjn.v3.i4.277](https://doi.org/10.5527/wjn.v3.i4.277)
 10. Kurlinsky AK, Rooke TW: Nutcracker phenomenon and nutcracker syndrome. Mayo Clin Proc. 2010, 85:552–559. [10.4065/mcp.2009.0586](https://doi.org/10.4065/mcp.2009.0586)