

# Travel Trouble With Legionella in the Era of COVID-19: A Case Report

Khandakar M. Hussain<sup>1</sup>, Md Didar Ul Alam<sup>1</sup>, Nuzhat T. Ahmad<sup>2</sup>

1. Internal Medicine, Conemaugh Memorial Medical Center, Johnstown, USA 2. Internal Medicine, Sylhet MAG Osmani Medical College, Sylhet, BGD

**Corresponding author:** Khandakar M. Hussain, raih7362@gmail.com

---

---

## Abstract

A 56-year-old male was admitted to the hospital with severe sepsis secondary to pneumonia. His presentation was challenging and confusing due to the accompanying coronavirus disease 2019 (COVID-19) infection attributed to his travel history and diagnosed via radiological findings. He received dexamethasone with ceftriaxone and azithromycin. Despite the fact he was on appropriate antibiotics, his condition worsened, and he was eventually diagnosed with Legionella pneumonia, which was thought to be resistant to macrolides. His condition improved significantly when antibiotics were switched to levofloxacin. It is important to keep in mind other causes of community-acquired pneumonia (CAP) during the ongoing COVID-19 era. What makes this case unique is that it presented a confusing scenario due to the patient's concurrent COVID-19 infection and his failure to improve with the administration of azithromycin.

---

**Categories:** Internal Medicine, Infectious Disease, Pulmonology

**Keywords:** legionella pneumophila, macrolide resistant legionella, covid 19 overlap syndrome

## Introduction

Legionella bacteria are aerobic, gram-negative, and intracellular pathogens that are major causes of community-acquired and nosocomial pneumonia. Legionnaires' disease accounts for approximately 1-10% of cases of community-acquired pneumonia (CAP) [1-2]. In this report, we present a unique case of severe sepsis secondary to macrolide-resistant Legionella pneumonia that was confused with coronavirus disease 2019 (COVID-19). Signs and symptoms of severe COVID-19 infection and Legionnaires' disease can be similar and may be indistinguishable from each other initially [3]. Failure to identify severe Legionella infection early in the course of the disease may lead to significant mortality and morbidity.

## Case Presentation

A 56-year-old male with a past medical history of hypertension and asthma presented to the emergency room with complaints of fever, shortness of breath, and diarrhea for five days. His symptoms had initially started with just fever, and over the course of several days, he had also developed shortness of breath with a productive cough and diarrhea. The patient was a frequent traveler and had been staying in a motel for a few days before the symptoms started. Chest X-ray showed bilateral lung infiltrates. He was in need of 2-L oxygen by nasal cannula on admission. Influenza A, B, and COVID-19 polymerase chain reaction (PCR) testing were negative on admission. Considering his travel history, which made him susceptible to COVID-19 infection, he was started on dexamethasone. He was also given Rocephin and azithromycin.

Initial blood work showed sodium of 131 mmol/L, creatinine of 1.8 mg/dL, blood urea nitrogen (BUN) of 25 mg/dL, mild liver function abnormality with an alanine transaminase level of 88 u/L and aspartate transaminase level of 95 u/L, and a white blood cell count of 15 thousand/uL. The patient was diagnosed with sepsis secondary to multifocal pneumonia. After the admission, his condition started to deteriorate. He became more hypoxic; blood cultures were negative, but he was persistently febrile. Antibiotics were then switched to cefepime and vancomycin, but azithromycin was continued. The patient's condition deteriorated even further on day two, and he was on 15-L oxygen by high-flow nasal cannula. A CT chest was performed (Figure 1), which showed extensively scattered alveolar infiltrates with air bronchograms throughout both lung fields involving all pulmonary lobes. Taking into account his travel history, COVID-19 PCR testing was done again on day two and day three, which also came back negative. On day three, the Legionella urine test came back positive. The patient was given azithromycin for four days, but his oxygen requirement remained high without significant clinical improvement. Blood cultures remained negative. At that time, it was determined that this could be a case of macrolide-resistant Legionella; his antibiotics were then switched to levofloxacin. Within 24 hours after the antibiotics were switched, his condition improved dramatically. He was eventually discharged on levofloxacin on room air.

Review began 02/10/2021

Review ended 02/23/2021

Published 03/01/2021

© Copyright 2021

Hussain et al. This is an open access article distributed under the terms of the Creative Commons Attribution License CC-BY 4.0., which permits unrestricted use, distribution, and reproduction in any medium, provided the original author and source are credited.

### How to cite this article

Hussain K M, Alam M, Ahmad N T (March 01, 2021) Travel Trouble With Legionella in the Era of COVID-19: A Case Report. Cureus 13(3): e13632. DOI 10.7759/cureus.13632

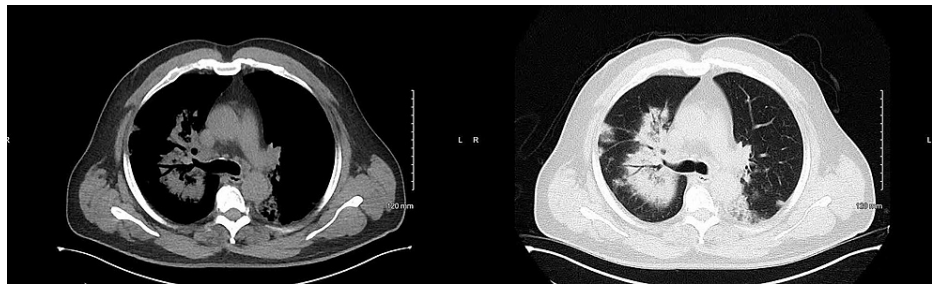

**FIGURE 1: CT chest showing extensive bilateral alveolar infiltrates**

CT: computed tomography

## Discussion

At least 26 other *Legionella* species are pathogenic in humans. *Legionella longbeachae* (*L. longbeachae*) is the second most common cause of human diseases. Signs and symptoms of severe COVID-19 infection and Legionnaires' disease can be similar and may be indistinguishable from each other [3]. *L. micdadei*, *L. bozemanii*, *L. feeleyi*, *L. anisa*, and *L. dumoffii* are also established human pathogens [4-5]. Legionnaires' disease ranges from mild to severe. In a case series of 214 hospitalized patients with Legionnaires' disease, 47% had moderate/severe pneumonia (Pneumonia Severity Index IV to V), and 18% required intensive care unit (ICU) admission [6]. In another study, up to 44% of patients were reported to require ICU admission, and the associated mortality was approximately 1-10% [7]. Older age is strongly associated with Legionnaires' disease. In most cohort studies, more than 75% of the patients with Legionnaires' disease are over 50 years old [8]. Legionellae are environmental organisms found in water and soil. *Legionella* bacteria are typically transmitted to humans via inhalation of aerosols, derived from water or soil [9-10]. Pneumonia caused by *Legionella* is clinically and radiographically similar to other forms of pneumonia. They mostly present with the symptoms of fever, cough, and shortness of breath. Symptoms typically emerge 2-10 days after the exposure to contaminated water or soil. Fever and fatigue often precede the onset of cough. Rales and/or other signs of consolidation can be present on physical examination. Radiographic findings are varied and nonspecific; however, the most common findings are patchy unilobar infiltrates, which can progress to consolidations [11-12].

The index of suspicion for *Legionella* infection should be particularly high during known outbreaks, which are often associated with contamination of water supplies in large facilities such as hospitals, hotels, or apartment buildings. Other epidemiologic factors that should heighten suspicion for *Legionella* infection include known or potential exposure to a contaminated water source (e.g., hot tubs, birthing pools, fountains) and exposure to soil or potting mix in areas where the incidence of *L. longbeachae* is high. Immunocompromised patients and severe CAP patients requiring hospitalization should be tested for *Legionella* [13-14]. PCR on a lower respiratory tract sample (e.g., sputum or bronchoalveolar lavage specimen) has high diagnostic accuracy and detects all *Legionella* species and serogroups. If PCR is not available or if sputum cannot be obtained, urine antigen testing is an acceptable alternative, especially in regions such as the United States where the prevalence of *L. pneumophila* serogroup 1 is high. The main advantages of the urinary antigen test are its rapid turnaround time and high specificity. The sensitivity of urine antigen tests ranges from approximately 70 to 80%, and the specificity approaches 100% in patients with Legionnaires' disease caused by *L. pneumophila* serotype 1 [15,16,17]. Levofloxacin and azithromycin are the preferred agents for the treatment of Legionnaires' disease because these agents are bactericidal, achieve high intracellular concentrations, penetrate lung tissue, and are active against all *Legionella* species that cause human infection. There are no randomized trials that have directly evaluated the efficacy and side effects of anti-*Legionella* antibiotics. However, cohort studies have not found much difference in mortality rates when comparing levofloxacin with azithromycin [18,19].

## Conclusions

During the era of COVID-19 infection, it is critically important to rule out other common causes of pneumonia that might have similar presentations. Gathering travel information of such patients is of vital importance. Early diagnosis is crucial as these patients can deteriorate quickly and end up being critically ill. Our patient was getting appropriate treatment with azithromycin. It seems that the *Legionella* species was resistant to macrolide, as the patient's condition improved dramatically within 24 hours of treatment with levofloxacin. Although there are no randomized data about the efficacy of the two most commonly used antibiotics for *Legionella* pneumonia, it is important to change the antibiotics if adequate clinical response is not achieved. Our patient improved clinically on levofloxacin. However, there are no randomized trials that have directly evaluated the efficacy of anti-*Legionella* antibiotics.

## Additional Information

## Disclosures

**Human subjects:** Consent was obtained or waived by all participants in this study. **Conflicts of interest:** In compliance with the ICMJE uniform disclosure form, all authors declare the following: **Payment/services info:** All authors have declared that no financial support was received from any organization for the submitted work. **Financial relationships:** All authors have declared that they have no financial relationships at present or within the previous three years with any organizations that might have an interest in the submitted work. **Other relationships:** All authors have declared that there are no other relationships or activities that could appear to have influenced the submitted work.

## References

1. Marchello C, Dale AP, Thai TN, Han DS, Ebell MH: Prevalence of atypical pathogens in patients with cough and community-acquired pneumonia: a meta-analysis. *Ann Fam Med*. 2016, 14:552-66. [10.1370/afm.1993](#)
2. Murdoch DR, Chambers ST: Atypical pneumonia--time to breathe new life into a useful term? . *Lancet Infect Dis*. 2009, 9:512-9. [10.1016/S1473-3099\(09\)70148-3](#)
3. Chen N, Zhou M, Dong X, et al.: Epidemiological and clinical characteristics of 99 cases of 2019 novel coronavirus pneumonia in Wuhan, China: a descriptive study. *Lancet*. 2020, 395:507-13. [10.1016/S0140-6736\(20\)30211-7](#)
4. Yu VL, Plouffe JF, Pastoris MC, et al.: Distribution of Legionella species and serogroups isolated by culture in patients with sporadic community-acquired legionellosis: an international collaborative survey. *J Infect Dis*. 2002, 186:127-8. [10.1086/341087](#)
5. Zhang Q, Zhou H, Chen R, et al.: Legionnaires' disease caused by Legionella pneumophila serogroups 5 and 10, China. *Emerg Infect Dis*. 2014, 20:1242-3. [10.3201/eid2007.131343](#)
6. Viasus D, Di Yacovo S, Garcia-Vidal C, et al.: Community-acquired Legionella pneumophila pneumonia: a single-center experience with 214 hospitalized sporadic cases over 15 years. *Medicine (Baltimore)*. 2013, 92:51-60. [10.1097/MD.0b013e31827f6104](#)
7. Isenman HL, Chambers ST, Pithie AD, et al.: Legionnaires' disease caused by Legionella longbeachae: clinical features and outcomes of 107 cases from an endemic area. *Respirology*. 2016, 21:1292-9. [10.1111/resp.12808](#)
8. Marston BJ, Lipman HB, Breiman RF: Surveillance for Legionnaires' disease. Risk factors for morbidity and mortality. *Arch Intern Med*. 1994, 154:2417-22.
9. Eisenreich W, Heuner K: The life stage-specific pathometabolism of Legionella pneumophila . *FEBS Lett*. 2016, 590:5868-86. [10.1002/1873-3468.12326](#)
10. Kenagy E, Priest PC, Cameron CM, et al.: Risk factors for Legionella longbeachae Legionnaires' disease, New Zealand. *Emerg Infect Dis*. 2017, 23:1148-54. [10.3201/eid2307.161429](#)
11. Poirier R, Rodrigue J, Villeneuve J, Lacasse Y: Early radiographic and tomographic manifestations of Legionnaires' disease. *Can Assoc Radiol J*. 2017, 68:328-33. [10.1016/j.carj.2016.10.005](#)
12. Tan MJ, Tan JS, Hamor RH, File TM Jr, Breiman RF: The radiologic manifestations of Legionnaire's disease. The Ohio Community-Based Pneumonia Incidence Study Group. *Chest*. 2000, 117:398-403. [10.1378/chest.117.2.398](#)
13. Lim WS, Baudouin SV, George RC, et al.: BTS guidelines for the management of community acquired pneumonia in adults: update 2009. *Thorax*. 2009, 64:1-55. [10.1136/thx.2009.121434](#)
14. National Institute for Health and Care Excellence. Pneumonia in adults: diagnosis and management . (2019). Accessed: March 1, 2021: <https://pubmed.ncbi.nlm.nih.gov/31940163/>.
15. Peci A, Winter AL, Gubbay JB: Evaluation and comparison of multiple test methods, including real-time PCR, for Legionella detection in clinical specimens. *Front Public Health*. 2016, 4:175. [10.3389/fpubh.2016.00175](#)
16. Diederer BM: Legionella spp. and Legionnaires' disease . *J Infect*. 2008, 56:1-12. [10.1016/j.jinf.2007.09.010](#)
17. Shimada T, Noguchi Y, Jackson JL, et al.: Systematic review and metaanalysis: urinary antigen tests for Legionellosis. *Chest*. 2009, 136:1576-85. [10.1378/chest.08-2602](#)
18. Cecchini J, Tuffet S, Sonnevile R, et al.: Antimicrobial strategy for severe community-acquired legionnaires' disease: a multicentre retrospective observational study. *J Antimicrob Chemother*. 2017, 72:1502-9. [10.1093/jac/dkx007](#)
19. Garcia-Vidal C, Sanchez-Rodriguez I, Simonetti AF, et al.: Levofloxacin versus azithromycin for treating legionella pneumonia: a propensity score analysis. *Clin Microbiol Infect*. 2017, 23:653-8. [10.1016/j.cmi.2017.02.030](#)