

# Retracted: Noteworthy Neurological Manifestations Associated With COVID-19 Infection

Received 06/26/2020  
Review began 06/28/2020  
Review ended 06/28/2020  
Published 07/03/2020  
Retracted 03/05/2021

© Copyright 2020

Elkhouly et al. This is an open access article distributed under the terms of the Creative Commons Attribution License CC-BY 4.0., which permits unrestricted use, distribution, and reproduction in any medium, provided the original author and source are credited.

Ahmed Elkhouly<sup>1</sup>, Adam C. Kaplan<sup>2</sup>

<sup>1</sup>. Internal Medicine, St. Francis Medical Center, Trenton, USA <sup>2</sup>. Internal Medicine, St. Francis Medical Center, Seton Hall University-Hackensack Meridian School of Medicine, Trenton, USA

**Corresponding author:** Ahmed Elkhouly, ahmed.elkhouly@stfrancismedical.org

## This article has been retracted.

Retraction date: March 05, 2021. Cite this retraction as Elkhouly A, Kaplan A C (March 05, 2021) Retraction: Noteworthy Neurological Manifestations Associated With COVID-19 Infection. Cureus 13(3): r26. doi:10.7759/cureus.r26.

This article has been retracted based on the discovery that the submitting author, Dr. Ahmed Elkhouly, invited his wife to serve as a peer reviewer without properly disclosing this relationship. As this fraudulent peer review was completed and taken into consideration when determining whether to publish this article, Cureus has no choice but to retract this article due to this author misconduct and falsification of peer review.

An additional four articles submitted by Dr. Elkhouly have been retracted for the same reason. Cureus greatly regrets that these fraudulent peer reviews were not identified prior to publication. Dr. Elkhouly's residency program has been notified as is consistent with COPE guidelines.

---

## Abstract

March 11, 2020, marked the start of the coronavirus disease 2019 (COVID-19) pandemic. COVID-19, caused by severe acute respiratory syndrome coronavirus 2 (SARS-CoV-2), was being reported as severe respiratory illness. However, since the recognition of this novel virus, there has been a constant realization that it may present or manifest in a multitude of ways. At first, the typical signs and symptoms were what one would expect from a respiratory virus: cough, shortness of breath, and fever. However, as the disease became more prevalent, neurologic symptoms were reported such as headaches, hypogeusia, and hyposmia. This case report aims to add to the growing body of neurologic manifestations by presenting two cases, Bell's palsy and Guillain-Barre Syndrome. Each case involves flaccid paralysis as the primary presentation.

---

**Categories:** Internal Medicine, Neurology, Infectious Disease

**Keywords:** bell's palsy, covid-19, guillain-barre syndrome

## Introduction

Severe acute respiratory syndrome coronavirus 2 (SARS CoV-2) is a newly discovered beta coronavirus that presents with a multitude of different symptoms and signs. The most described presentation is when the virus infects the cells using the angiotensin-converting enzyme 2 (ACE2) receptor [1], leading to respiratory compromise of varying degrees. However, the clinical picture of coronavirus disease 2019 (COVID-19) infection varies widely and SARS-CoV-2 has been implicated in a number of different signs and symptoms that were found to cause widespread systemic infections, of which respiratory complications similar to SARS-CoV were most recognizable. Nervous system manifestations, including dizziness, headache, hypogeusia, hyposmia, muscle damage, ischemic, and hemorrhage stroke, were also commonly reported [1].

In this report, we present two cases of under-reported neurological complications of the novel coronavirus: Bell's palsy and Guillain-Barré syndrome (GBS).

## Case Presentation

### Case report 1

A 48-year-old female with a past medical history of diabetes mellitus presented with complaints of fever, chills, headaches, fatigue, myalgia, and weakness of one-week duration. She did not have any other contributory past medical, surgical, social, or family history. On physical examination, she was in mild distress secondary to her myalgias. Vital signs showed a temperature of 36.6°C, blood pressure of 175/105 mmHg, pulse of 80 beats per minute, respiratory rate of 18/min, and pulse oxymetry at 100% on room air. Pulmonary, cardiac, and abdominal exams were unremarkable on admission. Notably, the neurologic exam

was also unremarkable on admission.

The patients' initial labs revealed a positive SARS-CoV-2 polymerase chain reaction (PCR), sodium of 129 mmol/L (normal range: 135-145 mmol/L), potassium of 3.4 mmol/L (normal range: 3.4-4.7 mmol/L), glucose of 337 mg/dL (normal range: 70-99 mg/dL), and calcium of 9.3 mg/dL (normal range: 8.6-10.2 mg/dL). Other labs showed C-reactive protein (CRP) of 0.14 mg/dL, D-dimer of 0.67, creatinine kinase of 28, and hemoglobin A1C of 10.9 %. The patients' chest x-ray was unremarkable but computed tomography of the chest did reveal ground-glass opacities in the upper and lower bilateral lung fields consistent with a COVID-19 presentation (Figure 1).

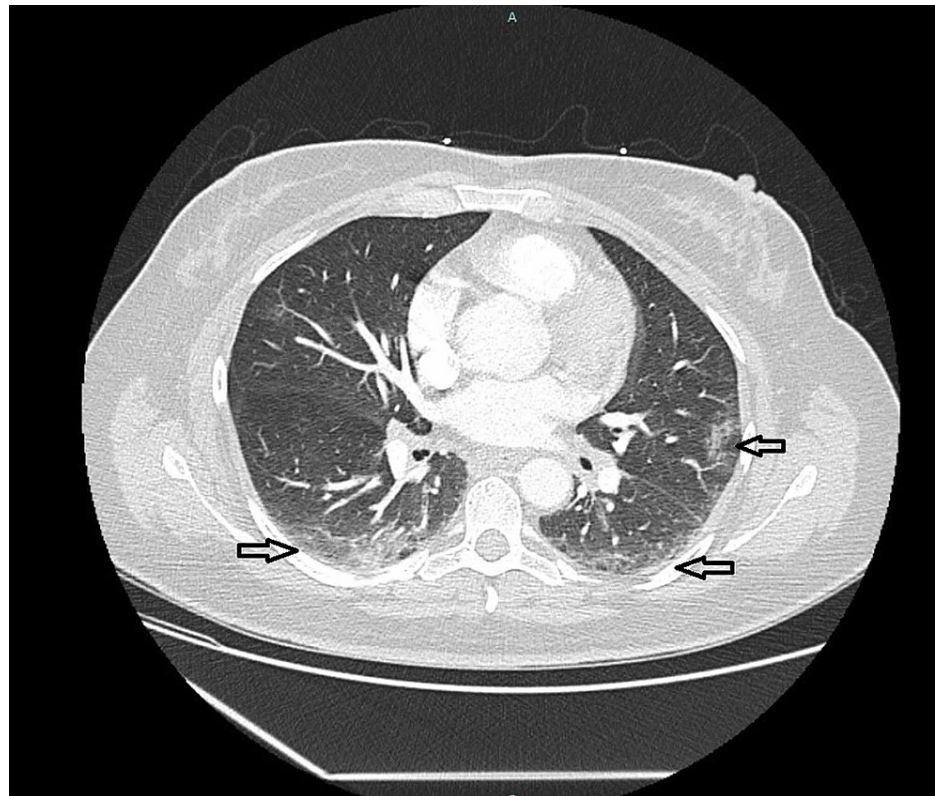

**FIGURE 1: CT scan of the chest with contrast showing bilateral ground-glass opacities consistent with COVID-19 infection**

CT: computed tomography

The patient was placed on observation status secondary to her SARS CoV-2 infection. Her hyperglycemia, hyponatremia, and elevated blood pressure resolved on follow-up. On day two, the patient had a complaint of "dry eye" on the left. Examination of the face revealed asymmetric forehead folds, inability to raise the left eyebrow, and left facial droop. There was no bilateral component. The remainder of the neurologic exam was within normal limits. Therefore, a diagnosis of Bell's palsy was made and the patient was started on empiric steroids (prednisone 20 mg daily x five days), valacyclovir (1 gm TID x seven days), and doxycycline (100 mg BID). The doxycycline was discontinued once the Lyme disease titers returned negative and the patient finished her course of empiric valacyclovir and steroids. Upon discharge, there was a marked improvement in her facial asymmetry.

## Case report 2

A 75-year-old male presented with a two-month duration of progressive worsening of quadriparesis that he noticed after being treated for SARS-CoV-2 infection at another facility. The patient's past medical history was most notable for a back injury 10 years ago that made him dependent on a wheelchair for most activities, but he was able to ambulate short distances with assistance. In addition, he had hypertension, asthma, and hyperlipidemia that were well-controlled. His past surgical, social, and family histories were noncontributory. On physical exam, vitals revealed a temperature of 37.0 C, blood pressure of 128/76 mmHg, pulse of 87 beats per minute, respiratory rate of 22, and pulse oximetry of 100% on room air. The patient was in no acute distress but his neurological examination was remarkable for the motor weakness of the proximal and distal muscles of all four limbs, which was more pronounced than his historical findings. The weakness was associated with hyporeflexia of the brachial and patellar locations. He had preserved

sensation, an equivocal Babinski reflex, and no clonus was elicited. The patient's cranial nerves, pulmonary, cardiac, and abdominal exam were within normal limits.

The patient tested positive for SARS-CoV-2 by reverse transcription-polymerase chain reaction (RT-PCR), and the rest of his metabolic panel and complete blood count was unremarkable. The patient underwent CT of the cervical spine, which did not reveal findings that explained the weakness in his bilateral upper and lower extremities. Thus, the patient underwent a lumbar puncture due to suspicion of Guillen-Barre Syndrome. The resulting cerebrospinal fluid (CSF) revealed a normal white count but an albuminocytologic dissociation. This finding, in conjunction with his physical exam, qualified him for Level 3, the highest level, on the Brighton criteria of diagnostic certainty for Guillen-Barre Syndrome and, therefore, treatment was started.

The patient completed a course of intravenous steroids, 1 gm of solumedrol intravenous x five days, and intravenous immunoglobulin (IVIG) at 30 grams per day x five days. The patient maintained independent respiratory integrity, and his muscle function improved in concert with physical therapy and treatment. The patient was discharged in a stable condition, with continued physical therapy and outpatient follow-up.

## Discussion

These two cases, Guillain-Barre Syndrome and Bell's palsy, add to the growing number of neurologic sequelae associated with COVID-19, and recognition of their presence may play a role in understanding the respiratory failure associated with SARS-CoV-2 and future therapeutic options.

Bell's palsy, the final diagnosis of case one, is the most common cranial nerve paralysis, accounting for about two-thirds of all causes of unilateral facial paralysis [2-3]. The typical presentation is well-documented and is distinguished from central causes of paralysis, such as stroke, due to the involvement of the forehead. The exact pathophysiology of Bell's palsy is still being elucidated but a leading hypothesis is that of an autoimmune nature similar to the pathogenesis of GBS [4-5]. Support for this hypothesis goes back to a paper published in 1975 by Abramsky et al. that showed lymphocytic stimulation by the P1L protein, the same response seen in lymphocytes isolated in patients with GBS [6]. Liston and Kleid further supported this hypothesis by the histologic changes they described: infiltration of the nerve by small round inflammatory cells and breakdown of the myelin sheaths [7].

Our second case was a prototypical presentation of Guillain-Barre Syndrome. This entity is an acute immune-mediated polyradiculoneuropathy directed at the peripheral nerves due to molecular mimicry [8]. This process occurs when a foreign antigen, with a similar structure to self-antigens, causes the sensitization of the immune system that then directs the response at a similar self-antigen. In the case of Guillain-Barre Syndrome, this affects the myelin sheath and nerve conduction becomes impaired. As seen in our patient, the typical manifestations are progressive, ascending, symmetric, flaccid paralysis of the limbs, along with a decrease or absence of deep tendon reflexes [9].

The similarities between these two entities have led some to believe that they are two ends of the same disease spectrum. Despite their likeness, their treatment algorithms are different. Bell's palsy is focused on decreasing acute inflammation of the facial nerve using steroids [10-11]. Antivirals and antibiotics can augment the steroids if a specific causative agent is suspected such as herpes virus or Lyme disease. Conversely, Guillain-Barre is treated by either IVIG or plasma exchange therapy to aid in immunosuppression, as the proposed mechanism is autoimmune-mediated inflammatory neuritis.

Reviewing our cases revealed a number of questions that may have implications not only for disease recognition but future therapeutics in the fight against COVID-19. We agree with others that Bell's palsy and Guillain-Barre Syndrome are conditions driven by an auto-immune mechanism, molecular mimicry. SARS-CoV-2 may be another virus with similar antigens to our own, leading to molecular mimicry, resulting in these demyelinating neuronal processes. This may explain why there is evidence, albeit of low quality, that the use of IVIG and steroids has a role in the treatment of COVID-19 [12-13], the disease, by immunosuppression and the slowing or stopping of the demyelinating process. Furthermore, COVID-19 does cause a pneumonic process that in and of itself can lead to acute respiratory distress syndrome (ARDS) for which mechanical ventilation, paralytics, sedatives, and steroids are the mainstays of treatment. These interventions may inhibit our ability to recognize progressive muscle weakness or hyporeflexia that occurs in GBS over the course of days to weeks. The under-recognition could lead to a delay in appropriate treatment and the prolonged ventilator-dependent respiratory courses we are observing in patients with COVID-19 disease.

While Guillain-Barre Syndrome and Bell's palsy are well-recognized entities, there are still many questions that remain unanswered with regards to their pathophysiology and treatment. However, more importantly, the recognition of these entities in an already sick population, such as those with COVID-19, is of utmost importance to ensure the best patient outcomes. We believe that further research should be performed to clarify the association, correlation, or causation of COVID-19 and demyelinating neuropathies, establish the prevalence of these demyelinating neuropathies in the COVID-19 patient population, and be aware that

these conditions, particularly Guillain-Barre Syndrome, can occur in conjunction with direct lung injury and may play a role in refractory respiratory failure observed in patients with COVID-19.

## Conclusions

COVID-19 infection can present with different neurological manifestations; Bell's palsy and Guillain-Barre Syndrome are becoming more recognized worldwide. A detailed neurological examination on initial presentation and on follow-up is crucial to identify any potential neurological condition, as timely diagnosis and prompt treatment will prevent the consequences of these progressive neurological diseases, some of which are life-threatening.

## Additional Information

### Disclosures

**Human subjects:** Consent was obtained or waived by all participants in this study. **Conflicts of interest:** In compliance with the ICMJE uniform disclosure form, all authors declare the following: **Payment/services info:** All authors have declared that no financial support was received from any organization for the submitted work. **Financial relationships:** All authors have declared that they have no financial relationships at present or within the previous three years with any organizations that might have an interest in the submitted work. **Other relationships:** All authors have declared that there are no other relationships or activities that could appear to have influenced the submitted work.

## References

1. Zhao Y, Zhao Z, Wang Y, Zhou Y, Ma Y, Zuo W: Single-cell RNA expression profiling of ACE2, the putative receptor of Wuhan 2019-nCoV. 2020, published online. 2020. bioRxiv, [Epub ahead of print]:[10.1101/2020.01.26.919985](https://doi.org/10.1101/2020.01.26.919985)
2. Peitersen E: Bell's palsy: the spontaneous course of 2500 peripheral facial nerve palsies of different etiologies. *Acta Otolaryngol Suppl.* 2002, 7:4-30.
3. Greco A, Gallo A, Fusconi M, Marinelli C, Macri GF, de Vincentiis M: Bell's palsy and autoimmunity. *Autoimmun Rev.* 2012, 12:323-328. [10.1016/j.autrev.2012.05.008](https://doi.org/10.1016/j.autrev.2012.05.008)
4. Charous DI, Saxe BI: The Landry Guillain Barré syndrome. Report of an unusual case, with a comment on Bell's palsy. *N Engl J Med.* 1962, 267:1334-1338. [10.1056/NEJM196212272672602](https://doi.org/10.1056/NEJM196212272672602)
5. Abramsky O, Webb C, Teitelbaum D, Arnon R: Cell-mediated immunity to neural antigens in idiopathic polyneuritis and myeloradiculitis. Clinical-immunological classification of the nervous system autoimmune demyelinating disorders. *Neurology.* 1975, 25:1154-1159. [10.1212/wnl.25.12.1154](https://doi.org/10.1212/wnl.25.12.1154)
6. Abramsky O, Webb C, Teitelbaum D, Arnon R: Cellular immune response to peripheral nerve basic protein in idiopathic facial paralysis (Bell's palsy). *J Neurol Sci.* 1975, 26:13-20. [10.1016/0022-510x\(75\)90109-4](https://doi.org/10.1016/0022-510x(75)90109-4)
7. Liston SL, Kleid MS: Histopathology of Bell's palsy. *Laryngoscope.* 1989, 99:23-26. [10.1288/00005537-198901000-00006](https://doi.org/10.1288/00005537-198901000-00006)
8. Yuki N, Tagawa Y, Handa S: Autoantibodies to peripheral nerve glycosphingolipids SPG, SLPG, and SGPG in Guillain-Barré syndrome and chronic inflammatory demyelinating polyneuropathy. *J Neuroimmunol.* 1996, 70:1-6. [10.1016/s0165-5728\(96\)00042-2](https://doi.org/10.1016/s0165-5728(96)00042-2)
9. Sejvar JJ, Baughman AL, Wise M, Morgan OW: Population incidence of Guillain-Barré syndrome: a systematic review and meta-analysis. *Neuroepidemiology.* 2011, 36:123-133. [10.1159/000324710](https://doi.org/10.1159/000324710)
10. Grogan PM, Gronseth GS: Practice parameter: steroids, acyclovir, and surgery for Bell's palsy (an evidence-based review): report of the Quality Standards Subcommittee of the American Academy of Neurology. *Neurology.* 2001, 56:830-836. [10.1212/wnl.56.7.830](https://doi.org/10.1212/wnl.56.7.830)
11. Sullivan FM, Swan IR, Donnan PT, et al.: Early treatment with prednisolone or acyclovir in Bell's palsy. *Neuroepidemiology.* 2007, 36:123-133. [10.1056/NEJMoa072006](https://doi.org/10.1056/NEJMoa072006)
12. Galeotti C, Kaveri SV, Bayry J: IVIG-mediated effector functions in autoimmune and inflammatory diseases. *Neurology.* 2001, 56:830-836. [10.1093/intimm/dxx039](https://doi.org/10.1093/intimm/dxx039)
13. De Ranieri D, Fenny NS: Intravenous immunoglobulin in the treatment of primary immunodeficiency diseases. *Pediatr Ann.* 2017, 46:e8-e12. [10.3928/19382359-20161213-03](https://doi.org/10.3928/19382359-20161213-03)