

Bilateral Blindness Following Chemoradiation for Locally Advanced Oropharyngeal Carcinoma

K. Liang Zeng¹, Sara Kuruvilla², Michael Sanatani², Alexander V. Louie³

1. Faculty of Medicine, University of Toronto, Toronto, Canada 2. Medical Oncology, Schulich School of Medicine & Dentistry, London Regional Cancer Program, Western University, London, Ontario, CA 3. Department of Radiation Oncology, London Regional Cancer Program, Western University, London, Ontario, CA

✉ **Corresponding author:** Alexander V. Louie, dr.alexlouie@gmail.com

Disclosures can be found in Additional Information at the end of the article

Abstract

Wernicke's encephalopathy is a life-threatening neurologic complication of thiamine deficiency. Though the presentation of symptoms can vary widely, the classical triad is founded on ophthalmoplegia, alteration of mental status, and gait disturbance. We describe a case of Wernicke's encephalopathy in an oncology patient shortly after concurrent 5-fluorouracil, carboplatin, and radiotherapy for locally advanced oropharyngeal cancer, presenting as complete bilateral blindness, ataxia, nystagmus, and confusion. Thiamine was given based on clinical suspicion and rapid improvement of clinical findings occurred. An MRI performed later supported the diagnosis of Wernicke's encephalopathy. A multifactorial etiology of thiamine deficiency from nutritional deficits and neurotoxic effects of chemotherapy are hypothesized.

Categories: Radiation Oncology, Oncology

Keywords: wernicke's encephalopathy, thiamine, blindness

Introduction

Central neurotoxic side-effects are a rare consequence of chemotherapy; however, they are more prevalent in patients treated with methotrexate, cytarabine, and ifosfamide [1]. These toxicities can range from minor cognitive deficits to encephalopathy, to progressive dementia, and even coma.

Wernicke's encephalopathy is a well-described neurologic complication of thiamine (vitamin B1) deficiency. Although most commonly seen in the setting of chronic alcoholism, alternate mechanisms can include poor nutrition, poor absorption, reduced dietary intake, or increased metabolic requirement, as is the case in certain systemic illnesses [2]. Wernicke's encephalopathy is characterized as an acute syndrome of ataxia, ophthalmoplegia, and confusion, and emergent treatment is warranted to prevent long-term neurologic consequences and even death.

5-Fluorouracil (5-FU) inhibits DNA synthesis via inhibition of thymidylate synthase by the metabolite 5-fluoro-2-deoxyuridine-5-phosphate. It is commonly used in the treatment of malignancies arising from the breast, rectum, and colon. Common sequelae from treatment with 5-FU include suppression of bone marrow resulting in leukopenia and symptoms due to disruption of the gastrointestinal epithelium (i.e., nausea, vomiting, diarrhea, and anorexia).

Received 09/30/2015

Review began 10/01/2015

Review ended 10/11/2015

Published 10/15/2015

© Copyright 2015

Zeng et al. This is an open access article distributed under the terms of the Creative Commons Attribution License CC-BY 3.0., which permits unrestricted use, distribution, and reproduction in any medium, provided the original author and source are credited.

How to cite this article

Zeng K, Kuruvilla S, Sanatani M, et al. (October 15, 2015) Bilateral Blindness Following Chemoradiation for Locally Advanced Oropharyngeal Carcinoma. Cureus 7(10): e352. DOI 10.7759/cureus.352

Neurotoxic side-effects and, in particular, central neurotoxic side-effects are rare [3].

Carboplatin is a platinum-based chemotherapeutic that acts by crosslinking DNA and thereby inhibiting DNA repair and/or synthesis. Commonly used in head and neck cancers, it can also lead to myelosuppression and gastrointestinal side-effects. Central neurotoxicity is exceedingly rare, although long-term peripheral neuropathies have been reported [4].

Case Presentation

A recently treated 55-year-old oncology patient was admitted to our hospital for severe malnutrition and 44 kg weight loss (36% of body weight) over six weeks.

Forty days prior, he had completed a course of concurrent radiotherapy (70 Gy in 35 fractions) and 5-fluorouracil and carboplatin for squamous cell carcinoma of the tonsil. High-dose cisplatin is recognized as the standard systemic treatment regimen administered concurrently with radiation for this indication; however, this alternate regimen as per Calais, et al. was selected due to significant patient aversion to potential hearing deficits [5]. Prior to the start of chemotherapy and radiotherapy, full-mouth tooth extraction took place due to poor dentition.

The first cycle of concurrent chemoradiotherapy was tolerated well with no adverse events. Towards the end of his therapy, he struggled with Grade 2 (NCI CTCAE v4) odynophagia, requiring supplementation with a fluid diet and dietary consultation. He had documented weight loss from 122 kg to 101 kg while on treatment. He continued to receive dietary support, fluid supports, and non-oral analgesia upon completion of his treatment.

In the period between completion of concurrent chemoradiotherapy and presentation to hospital, he was on disability leave and recovering at home. In retrospect, he stated that he continued having difficulty with swallowing and nausea/vomiting. He resisted the idea of having a feeding tube inserted and did not seek medical attention until urged to by family and health-care workers.

As part of his initial assessment, it was difficult to obtain a clear timeline of events and it became apparent that his clinical condition extended beyond malnutrition. He began to develop gradual visual deficits over three to four days that progressed to complete bilateral blindness.

Physical examination revealed normal vitals, disorientation, confusion, and truncal ataxia. He was unable to perceive light or motion and did not blink to threat. Extraocular eye movements were restricted to both right and left gaze, and there was evidence of changing nystagmus with all directions of gaze. Funduscopic examination revealed normal posterior segments bilaterally. Neurological examination was otherwise unremarkable. His presenting weight was 78 kg (a 36% weight loss from initial presentation prior to treatment). There was no family history of vasculitides, congenital visual disorders, or neurologic disorders. He drank alcohol occasionally.

Initial laboratory investigations demonstrated normal complete blood count and differential. Albumin was 32 g/L (normal: 35-50 g/L). Liver enzymes and renal function tests were normal. Initial folate and vitamin B12 were also normal. Toxicology did not identify any illicit substance use.

Based on the clinical findings and history, a diagnosis of Wernicke's encephalopathy was made and thiamine was given based on clinical suspicion. He was treated with 100 mg thiamine IV daily for five days and titrated to a maximum dose of 250 mg IV daily. Symptomatic improvement with thiamine was rapid, with visual acuity improvement to 20/200 OU in three

days. An MRI performed three days later demonstrated signal abnormalities at the periventricular region of the third ventricle and medial thalami bilaterally (Figure 1), adding further support to the diagnosis.

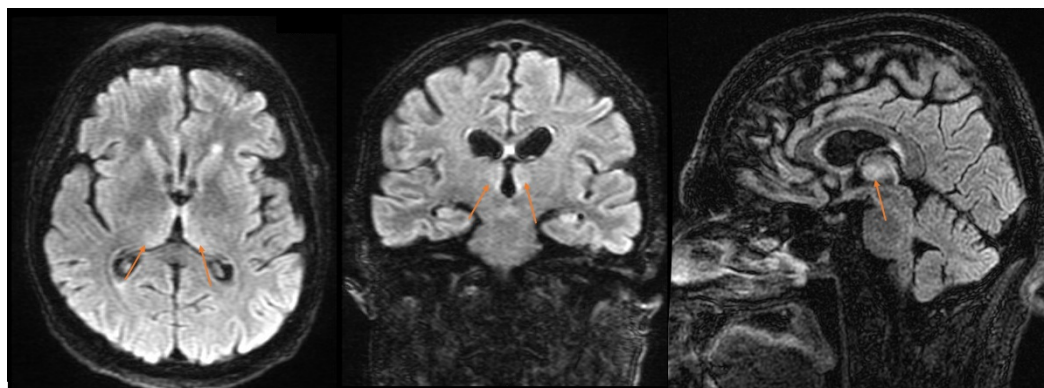

FIGURE 1: MRI head: axial, coronal, and sagittal FLAIR sequences, demonstrating periventricular hyperintensities at the medial thalami bilaterally, consistent with Wernicke's encephalopathy.

Orange arrows identifying areas of abnormality.

Cognition and ataxia improved slowly during the hospital stay. After consultation with our dietician service, nutritional supplementation via percutaneous gastrostomy tube was instituted after initial hesitation by the patient. His weight increased to 86.6 kg three weeks after admission. Prior to repatriation to his home hospital, visual acuity improved to 20/70 OU. Evidence of persistent neurologic deficits was still present at the time.

Discussion

We present a case of a 55-year-old man treated recently with concurrent chemotherapy and radiotherapy for locally advanced oropharyngeal carcinoma, presenting with bilateral blindness, ataxia, confusion, and nystagmus. Based on the history, clinical findings, and imaging, a diagnosis of Wernicke's encephalopathy was made. Rapid neurologic improvements were seen with thiamine supplementation. Nutritional intake is challenging for patients receiving combined chemoradiotherapy, and this case demonstrates an extreme case of Wernicke's encephalopathy as a result of treatment.

Central neurotoxic side-effects from 5-FU are rare, and even rarer from carboplatin. Pirzada, et al. and Yeh and Cheng report an approximately 5% rate of neurotoxicity and encephalopathy from 5-FU [3, 6]. Though Wernicke's encephalopathy has previously been reported in patients receiving 5-FU, presentation with a profound visual impairment has not previously been reported [7-11].

The pathophysiology of Wernicke's encephalopathy is based on the role of thiamine and its function as a cofactor for enzymes in the brain. Impaired activity of enzymes dependent on thiamine (especially alpha-ketoglutarate dehydrogenase complex – α -KGDG) can ultimately lead to neuronal necrosis and irreversible structural lesions in the brain, via a combination of changes in the levels of amino acid production, astrocyte edema, and focal acidosis [2].

Thiamine stores are depleted within 18 days in the body. These changes can initially be reversible by restoring thiamine levels, but neurologic deficits may become permanent once permanent lesions have developed.

Patients presenting with Wernicke's can manifest a wide range of symptoms. It is difficult to diagnose at subclinical levels of thiamine deficiency as nonspecific symptoms such as fatigue, irritability, and headaches may be present. The classical symptoms of Wernicke's encephalopathy of mental status change, motor issues, and ophthalmoplegia are a result of involvement in the thalamic and/or mammillary bodies [12]. Though primarily a clinical diagnosis, MRI plays a role in supporting this diagnosis. MRI has a specificity of 93% and typically demonstrates symmetrically increased T2 signals in the periventricular regions of the thalamus, periaqueductal region, hypothalamus, mammary bodies, and floor of the fourth ventricle [13].

There are two mechanisms which may have contributed to our patient developing thiamine deficiency and subsequently Wernicke's encephalopathy: (1) nutritional deficiency and (2) as a result of the 5-FU administration itself. Certainly, the significant weight reduction (36% of original body weight lost) and hypoalbuminemia support poor intake during this time period, suggestive of nutritional thiamine deficiency. Additionally, it has been postulated that 5-FU can interfere with thiamine bioavailability. Encephalopathy alone can result from interference with the Krebs cycle by fluoroacetate, a product of 5-FU catabolism, leading to a high ammonia state [14]. Through a second mechanism, 5-FU has been recognized to decrease the formation of thiamine pyrophosphate, the active form of thiamine [3, 15]. Rapid thiamine supplementation has been shown to reverse thiamine deficiency caused by 5-FU administration alone. It is possible that nutritional thiamine deficiency was compounded by 5-FU neurotoxic and blockage of thiamine-phosphate effects, leading to our patient's presentation. Delineating between the two contributors is difficult, if not impossible.

The rapid response to thiamine supplementation alone and visual symptom improvement is in keeping with what has been reported previously. Cho, et al. describe a similar case, where a patient receiving concurrent chemotherapy (5-FU) and radiation for head and neck cancer, presented with Wernicke's encephalopathy in the setting of deficient nutritional intake shortly after treatment [10]. The patient's mental state improved after several hours, and further improvements in nystagmus and dizziness gradually improved over the next few days.

Though there is clinical and radiographical support of Wernicke's encephalopathy, biochemical evidence was, unfortunately, unavailable to us. Serum thiamine concentration has previously been measured in patients with presumptive Wernicke's encephalopathy. However, its use clinically is limited by lack of specificity and technical factors [2]. In one similar case report, the thiamine concentration was actually greater than the upper limit of normal [7]. Newer methods, including high-performance liquid chromatography, may be more consistent in reflecting thiamine levels [16]. These assays are not standard in current clinical practice.

Management of patients receiving combined chemoradiation for head and neck malignancies is complicated by high rates of comorbidities, high risks of psychosocial distress, and sequelae to highly toxic therapies. With improved outcomes, these patients experience complex survivorship issues and often require multidisciplinary teams during treatment and during the years after treatment to address potential co-morbidities [17]. Dedicated teams that recognize such potential issues may play an important role for these patients.

Conclusions

Our case demonstrates an extreme example of Wernicke's encephalopathy that was caused by a

severe nutritional deficiency (36% weight loss over two months) accentuated by prior exposure to 5-FU. Initial supplementation was difficult due to the patient refusal of a feeding tube several times early in treatment as well as during his recent admission. Care of patients after curative treatment for head and neck cancers is complicated by the high frequency of comorbid diseases, psychosocial distress, and sequelae of the treatment itself. Long-term specialized care is likely needed for patients after treatment of head and neck cancers for surveillance, follow-up, and management of chronic morbidity from treatment. Multidisciplinary care including a medical oncologist, radiation oncologist and dietician are important in addressing potential nutritional deficiencies during and after treatment to prevent serious complications.

Additional Information

Disclosures

Human subjects: Consent was obtained by all participants in this study. **Conflicts of interest:** In compliance with the ICMJE uniform disclosure form, all authors declare the following:

Payment/services info: All authors have declared that no financial support was received from any organization for the submitted work. **Financial relationships:** All authors have declared that they have no financial relationships at present or within the previous three years with any organizations that might have an interest in the submitted work. **Other relationships:** All authors have declared that there are no other relationships or activities that could appear to have influenced the submitted work.

References

1. Verstaappen CCP, Heimans JJ, Hoekman K, Postma DT: Neurotoxic complications of chemotherapy in patients with cancer: clinical signs and optimal management. *Drugs*. 2003, 63:1549–63. [10.2165/00003495-200363150-00003](#)
2. Sechi G, Serra A: Wernicke's encephalopathy new clinical settings and recent advances in diagnosis and management. *Lancet Neurol*. 2007, 6:442–55. [10.1016/S1474-4422\(07\)70104-7](#)
3. Pirzada NA, Ali II, Dafer RM: Fluorouracil-induced neurotoxicity. *Ann Pharmacother*. 2000, 34:35–8. [10.1345/aph.18425](#)
4. Pignata S, De Placido S, Biamonte R, Scambia G, Di Vagno G, Colucci G, Febbraro A, Marinaccio M, Lombardi AV, Manzione L, Cartenì G, Nardi M, Danese S, Valerio MR, de Matteis A, Massidda B, Gasparini G, Di Maio M, Pisano C, Perrone F: Residual neurotoxicity in ovarian cancer patients in clinical remission after first-line chemotherapy with carboplatin and paclitaxel: the Multicenter Italian Trial in Ovarian cancer (MITO-4) retrospective study. *BMC Cancer*. 2006, 6:5. [10.1186/1471-2407-6-5](#)
5. Calais G, Alfonsi M, Bardet E, Sire C, Germain T, Bergerot P, Rhein B, Tortochaux J, Oudinot P, Bertrand P: Randomized trial of radiation therapy versus concomitant chemotherapy and radiation therapy for advanced-stage oropharynx carcinoma. *J Natl Cancer Inst*. 1999, 91:2081–86. [10.1093/jnci/91.24.2081](#)
6. Yeh KH, Cheng AL: High-dose 5-fluorouracil infusional therapy is associated with hyperammonaemia, lactic acidosis and encephalopathy. *Br J Cancer*. 1997, 75:464–65. [10.1038/bjc.1997.79](#)
7. Cho IJ, Chang HJ, Lee KE, Won HS, Choi MY, Nam EM, Mun YC, Lee SN, Seong CM: A case of Wernicke's encephalopathy following fluorouracil-based chemotherapy. *J Korean Med Sci*. 2009, 24:747–50. [10.3346/jkms.2009.24.4.747](#)
8. Kawabe M, Noguchi K, Kishimoto H, Urade M: Wernicke's encephalopathy after chemoradiotherapy for tongue cancer: report of a case. *Oral Sci Int*. 2013, 10:100–1. [10.1016/S1348-8643\(13\)00007-4](#)
9. Kwon KA, Kwon HC, Kim MC, Kim SH, Oh SY, Lee S, Kim HJ: A case of 5-fluorouracil induced encephalopathy. *Cancer Res Treat*. 2010, 42:118–20. [10.4143/crt.2010.42.2.118](#)
10. Cho KP, Lee JS, Seong JS, Woo YM, Cho YJ, Jeong BJ, Sohn JH, Kim SJ: Two cases of Wernicke's encephalopathy that developed during total parenteral nutrition in colon cancer patients treated with 5-fluorouracil-based chemotherapy (Article in Korean). *Korean J Gastroenterol*. 2014, 64:158–63. [10.4166/kjg.2014.64.3.158](#)

11. Kondo K, Fujiwara M, Murase M, Kodera Y, Akiyama S, Ito K, Takagi H: Severe acute metabolic acidosis and Wernicke's encephalopathy following chemotherapy with 5-fluorouracil and cisplatin: case report and review of the literature. *Jpn J Clin Oncol*. 1996, 26:234–36. [10.1093/oxfordjournals.jjco.a023220](https://doi.org/10.1093/oxfordjournals.jjco.a023220)
12. Harper CG, Giles M, Finlay-Jones R: Clinical signs in the Wernicke-Korsakoff complex: a retrospective analysis of 131 cases diagnosed at necropsy. *J Neurol Neurosurg Psychiatry*. 1986, 49:341–45. [10.1136/jnnp.49.4.341](https://doi.org/10.1136/jnnp.49.4.341)
13. Chung SP, Kim SW, Yoo IS, Lim YS, Lee G: Magnetic resonance imaging as a diagnostic adjunct to Wernicke encephalopathy in the ED. *Am J Emerg Med*. 2003, 21:497–502. [10.1016/s0735-6757\(03\)00094-9](https://doi.org/10.1016/s0735-6757(03)00094-9)
14. Koenig H, Patel A: Biochemical basis for fluorouracil neurotoxicity. *Arch Neurol*. 1970, 23:155–60. [10.1001/archneur.1970.00480260061008](https://doi.org/10.1001/archneur.1970.00480260061008)
15. McCandless DW: Epilogue: Future prospects. *Thiamine Deficiency and Associated Clinical Disorders*. Humana Press, New York, USA; 2009. 151–60. [10.1007/978-1-60761-311-4](https://doi.org/10.1007/978-1-60761-311-4)
16. Mancinelli R, Ceccanti M, Guiducci MS, Sasso GF, Sebastiani G, Attilia ML, Allen JP: Simultaneous liquid chromatographic assessment of thiamine, thiamine monophosphate and thiamine diphosphate in human erythrocytes: a study on alcoholics. *J Chromatogr B Analyt Technol Biomed Life Sci*. 2003, 789:355–63. [10.1016/s1570-0232\(03\)00139-9](https://doi.org/10.1016/s1570-0232(03)00139-9)
17. Ringash J: Facing head and neck cancer deaths head on: Lessons for survival . *Cancer*. 2014, 120:1446–49. [10.1002/cncr.28585](https://doi.org/10.1002/cncr.28585)