

# Spontaneous Resolution of Radiotherapy-induced Craniopharyngioma Cyst

Mario Teo<sup>1</sup>, Fiona Cowie<sup>2</sup>, Paul Fivey<sup>3</sup>, Jerome St.George<sup>3</sup>

1. School of Medicine, Stanford University Medical Center 2. Department of Paediatric Oncology, Royal Hospital for Sick Children, Glasgow, UK 3. Department of Neurosurgery, Institute of Neurological Science, Glasgow, UK

**Corresponding author:** Mario Teo, marioteo@yahoo.com

## Abstract

Craniopharyngioma cyst enlargement after surgery and radiation therapy is often presumed to represent a treatment failure, instigating further management strategies. We present an eight-year-old girl with a small intrasellar residuum post-resection who then developed cystic enlargement post-radiotherapy. With close surveillance, the cyst spontaneously resolved.

**Categories:** Pediatrics, Radiation Oncology, Neurosurgery

**Keywords:** craniopharyngioma cyst, radiotherapy, spontaneous resolution

## Introduction

Craniopharyngioma cyst enlargement after surgery and radiation therapy is often presumed to represent a treatment failure, instigating further management strategies in the form of cyst aspiration, repeat surgery, instillation of cytotoxic agents, or further radiotherapy [1-6]. We present an eight-year-old girl with a small intrasellar residuum post-resection who then developed cystic enlargement post-radiotherapy.

Informed consent from her parents was obtained for treatment and publication. Details that might disclose the identity of the subject under study were omitted.

## Case Presentation

An eight-year-old girl presented with a one-year history of progressive headache and visual loss. MRI showed a large partly cystic, partly solid craniopharyngioma (Figure 1). A craniotomy and subtotal resection were performed with only an intrasellar residuum apparent on postoperative imaging (Figure 2). Her visual function improved and she subsequently received a six-week course of radiotherapy. Several weeks following that treatment, she complained of non-disabling recurrent dull headache, with no deterioration of her visual function. Repeat MRI showed a recurrent cyst (Figure 3). She was kept under close clinical, radiological and ophthalmological surveillance and nine months later, MRI revealed that the craniopharyngioma cyst had spontaneously resolved, leaving only the previously observed sellar residuum (Figure 4).

Received 05/08/2015  
Review began 05/14/2015  
Review ended 05/23/2015  
Published 05/28/2015

© Copyright 2015

Teo et al. This is an open access article distributed under the terms of the Creative Commons Attribution License CC-BY 3.0., which permits unrestricted use, distribution, and reproduction in any medium, provided the original author and source are credited.

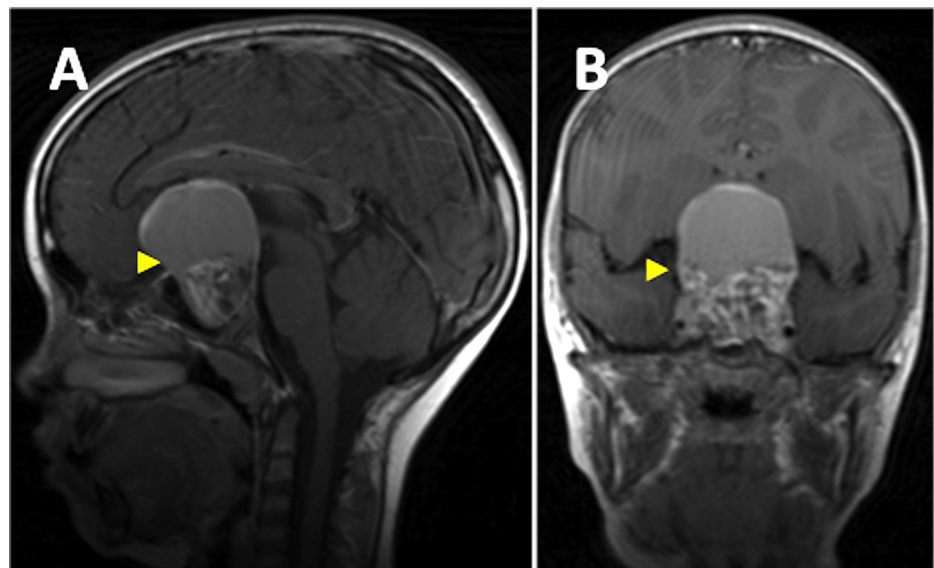

**FIGURE 1: T1-weighted MRI brain with contrast (sagittal view [panel A],**

### How to cite this article

Teo M, Cowie F, Fivey P, et al. (May 28, 2015) Spontaneous Resolution of Radiotherapy-induced Craniopharyngioma Cyst. Cureus 7(5): e272. DOI 10.7759/cureus.272

coronal view [panel B])

Shows a large partly cystic, partly solid craniopharyngioma (arrowhead) with suprasellar extension elevating the optic chiasm, third ventricle, and causing sellar expansion.

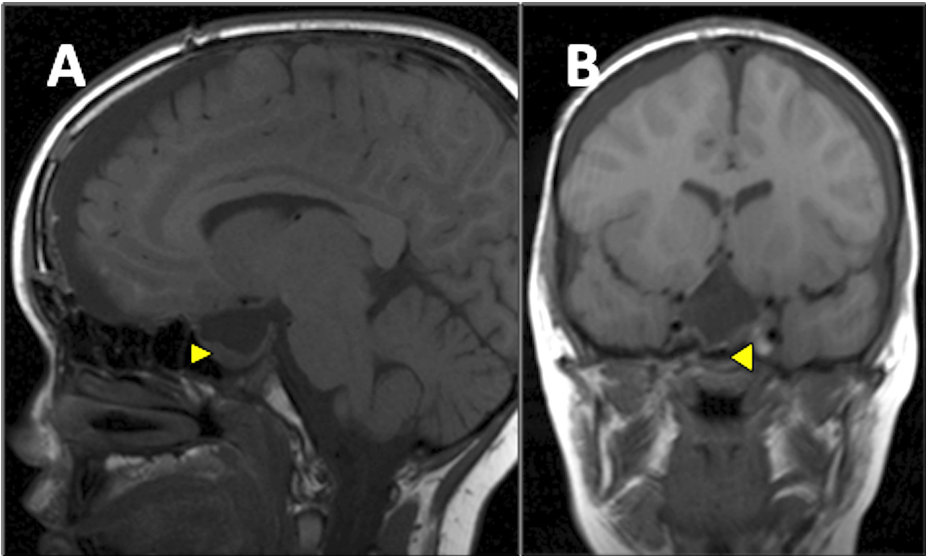

**FIGURE 2: Postoperative T1-weighted MRI brain (sagittal view [panel A], coronal view [panel B])**

Shows subtotal resection of the craniopharyngioma with only a small intrasellar residuum (arrowhead).

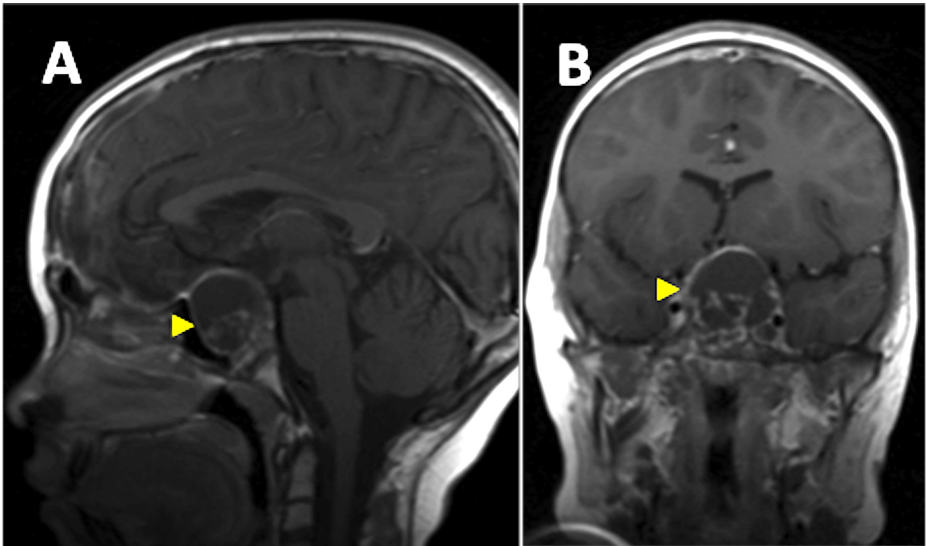

**FIGURE 3: T1-weighted MRI brain with contrast (sagittal view [panel A], coronal view [panel B])**

MRI performed post-radiotherapy when patient complained of recurrent dull headache, showing a recurrent cyst (arrowhead) with elevation and distortion of the third ventricle.

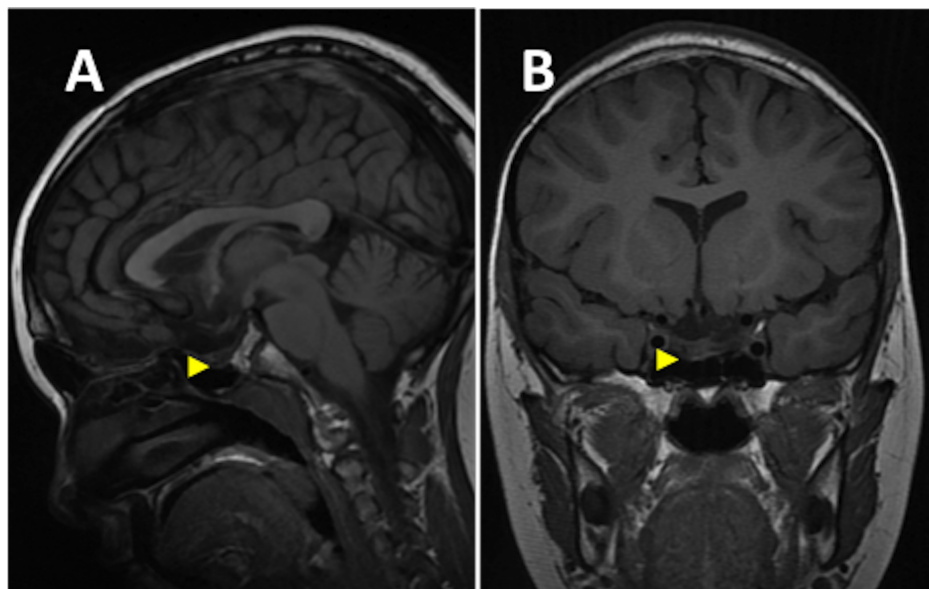

**FIGURE 4: At 9 months post radiotherapy, T1-weighted FLAIR MRI brain (sagittal view [panel A], coronal view [panel B])**

Shows resolution of the craniopharyngioma cyst leaving only the previously observed intrasellar residuum (arrowhead).

No tumour progression was noted at her seven year follow-up.

## Discussion

Craniopharyngiomas are benign slow-growing tumours located in the sellar and parasellar region and thought to originate from Rathke's pouch [7-8].

Patients who demonstrate cyst enlargement after surgery and radiation therapy are often presumed to represent treatment failures [1-6]. Therapeutic approaches in various centers include repeat cyst aspirations, surgical re-excision, and installation of cytotoxic agents, such as bleomycin [1, 6, 9-10]. However, each intervention carries an associated morbidity. Surgical re-excision entails a higher risk of morbidity compared to the initial surgery [10]. Repeated cyst aspiration can be complicated by chemical meningitis. Further radiation increased the risk of optic neuropathy, brain necrosis, and slight long-term risk of malignancy [11-12]. In order to minimise the risk of treatment sequelae in the pediatric population, administration of radiotherapy with precision and conformality is important [12-14]. Although photon radiotherapy is regularly used to treat pediatric tumors, for complex volumes or volumes close to critical structures like the optic apparatus, protons provide better conformality [15]; therefore, it has been used in patients with craniopharyngioma.

A recent USA study included 24 pediatric patients with biopsy-proven craniopharyngioma who were treated with proton radiotherapy [6]. At the initial diagnosis, four patients had undergone gross total resection, 16 underwent subtotal resection, and four patients had cyst drainage with biopsy. Of the 17 children who underwent repeat imaging during radiotherapy, six required intervention because of changes in the cyst dimensions. Four patients (24%) had cyst growth beyond the original treatment fields, requiring enlargement of the treatment plan. One patient's treatment field was reduced after a decrease in cyst size. Cyst drainage was performed in another patient to avoid enlargement of the treatment fields. With a median follow-up of 40.5 months, eight patients developed cystic recurrence and underwent repeat resection; two underwent surgical excision three times.

However, in another more rare phenomenon, as highlighted in this case, cysts may develop post-radiotherapy and, without intervention, subsequently decrease in size. Constine, et al. [1] also made a similar observation in 1980s, when four of 11 patients with craniopharyngioma treated with surgery followed by radiation therapy demonstrated post-irradiation enlargement of a cystic component. In three patients, the subsequent decrease in size of the cysts was observed without surgical intervention, and size stabilization was observed in another one patient.

This observation might result from delayed radiation-induced damage to the craniopharyngioma cells, thus allowing cyst formation to continue transiently. A similar phenomenon has been previously observed in

cystic vestibular schwannoma post-Gamma Knife radiosurgery, where the cystic component can undergo transient expansion followed by sustained regression [16]. Spontaneous rupture of the craniopharyngioma cyst might also explain the shrinkage. Such an event has been previously reported to cause episodes of aseptic meningitis [17]; however, it is unlikely that the child had a spontaneous rupture of the cyst (as she did not have aseptic meningitis) to explain its spontaneous resolution.

Most series denote recurrence as either a return of symptoms or radiographic changes consistent with tumour or cyst growth. In these series, the mean interval to such recurrence is 2.5 to 4.6 years [5, 18-19], but at times has been noted to occur in the early months after irradiation, as in our case. Therefore, if such event occurs in the first few months after therapy and is unaccompanied by clinical deterioration, observation alone should be considered.

## Conclusions

This is an important and educational observation because craniopharyngioma cyst enlargement after surgery and radiation therapy is often presumed to represent a treatment failure, instigating further management strategies. We present an eight-year-old girl with a small intrasellar residuum post-resection who then developed cystic enlargement post-radiotherapy. With close surveillance, the cyst spontaneously resolved, thereby avoiding any further intervention that might have an associated morbidity.

## Additional Information

### Disclosures

**Human subjects:** Consent was obtained by all participants in this study. **Conflicts of interest:** In compliance with the ICMJE uniform disclosure form, all authors declare the following: **Payment/services info:** All authors have declared that no financial support was received from any organization for the submitted work. **Financial relationships:** All authors have declared that they have no financial relationships at present or within the previous three years with any organizations that might have an interest in the submitted work. **Other relationships:** All authors have declared that there are no other relationships or activities that could appear to have influenced the submitted work.

### Acknowledgements

The authors report no conflict of interest. The authors alone are responsible for the content and writing of the paper.

## References

1. Constine LS, Randall SH, Rubin P, McDonald J: Craniopharyngiomas: fluctuation in cyst size following surgery and radiation therapy. *Neurosurgery*. 1989, 24:53–59. [10.1227/00006123-198901000-00008](https://doi.org/10.1227/00006123-198901000-00008)
2. Hoffman HJ, Hendrick EB, Hymphreys RP, Buncic JR, Armstrong DL, Jenkin RDT: Management of craniopharyngioma in children. *J Neurosurg*. 1977, 47:218–277. [10.3171/jns.1977.47.2.0218](https://doi.org/10.3171/jns.1977.47.2.0218)
3. Kobayashi T, Kagayama N, Ohara K: Internal irradiation for cystic craniopharyngioma. *J Neurosurg*. 1981, 55:896–903. [10.3171/jns.1981.55.6.0896](https://doi.org/10.3171/jns.1981.55.6.0896)
4. Liubinas SV, Munshey AS, Kaye AH: Management of recurrent craniopharyngioma. *J Clin Neurosci*. 2011, 18:451–457. [10.1016/j.jocn.2010.10.004](https://doi.org/10.1016/j.jocn.2010.10.004)
5. Sung DI, Chang CH, Harisiadis L, Carmel PW: Treatment results of craniopharyngiomas. *Cancer*. 1981, 47:847–852. [10.1002/1097-0142\(19810301\)47:5<847::AID-CNCR2820470505>3.0.CO;2-W](https://doi.org/10.1002/1097-0142(19810301)47:5<847::AID-CNCR2820470505>3.0.CO;2-W)
6. Winkfield KM, Linsenmeier C, Yock TI, Grant PE, Yeap BY, Butler WE, Tarbell NJ: Surveillance of craniopharyngioma cyst growth in children treated with proton radiotherapy. *Int J Radiat Oncol Biol Phys*. 2009, 73:716–21. [10.1016/j.ijrobp.2008.05.010](https://doi.org/10.1016/j.ijrobp.2008.05.010)
7. Clark AJ, Cage TA, Aranda D, Parsa AT, Sun PP, Auguste KI, Gupta N: A systematic review of the results of surgery and radiotherapy on tumor control for pediatric craniopharyngioma. *Childs Nerv Syst*. 2013, 29:231–238. [10.1007/s00381-012-1926-2](https://doi.org/10.1007/s00381-012-1926-2)
8. Vinchon M, Dhellemmes P: Craniopharyngiomas in children: recurrence, reoperation and outcome. *Childs Nerv Syst*. 2008, 24:211–217. [10.1007/s00381-007-0456-9](https://doi.org/10.1007/s00381-007-0456-9)
9. Hasegawa T, Kondziolka D, Hadjipanayis CG, Lunsford LD: Management of cystic craniopharyngiomas with phosphorus-32 intracavitary irradiation. *Neurosurg*. 2004, 54:813–20. [10.1227/01.NEU.0000114262.30035.AF](https://doi.org/10.1227/01.NEU.0000114262.30035.AF)
10. Kalapurakal JA, Goldman S, Hsieh YC, Tomita T, Marymont MH: Clinical outcome in children with recurrent craniopharyngioma after primary surgery. *Cancer J*. 2000, 6:388–93.
11. Minniti G, Esposito V, Amichetti M, Enrici RM: The role of fractionated radiotherapy and radiosurgery in the management of patients with craniopharyngioma. *Neurosurg Rev*. 2009, 32:125–32. [10.1007/s10143-009-0186-4](https://doi.org/10.1007/s10143-009-0186-4)
12. Tarbell NJ, Barnes P, Scott RM, Goumnerova L, Pomeroy SL, Black PM, Sallan SE, Billett A, LaVally B, Helmus A: Advances in radiation therapy for craniopharyngiomas. *Pediatr Neurosurg*. 1994, 21:101–107. [10.1159/000120870](https://doi.org/10.1159/000120870)
13. Luu QT, Loredano LN, Archambeau JO, Yonemoto LT, Slater JM, Slater JD: Fractionated proton radiation treatment for pediatric craniopharyngioma: Preliminary report. *Cancer J*. 2006, 12:155–159.
14. Yock TI, Tarbell NJ: Technology insight: Proton beam radiotherapy for treatment in pediatric brain tumors. *Nat Clin Pract Oncol*. 2004, 1:97–103. [10.1038/ncpuro0055](https://doi.org/10.1038/ncpuro0055)
15. Baumert BG, Lomax AJ, Miltchev V, et al: A comparison of dose distributions of proton and photon beams in

- stereotactic conformal radiotherapy of brain lesions. *Int J Radiat Oncol Biol Phys.* 2001, 49:1439–1449. [10.1016/S0360-3016\(00\)01422-X](https://doi.org/10.1016/S0360-3016(00)01422-X)
16. Nakamura H, Jokura H, Takahashi K, Boku N, Akabane A, Yoshimoto T: Serial follow-up MR imaging after gamma knife stereotactic radiosurgery for vestibular schwannoma. *AJNR Am J Neuroradiol.* 2000, 21:1540–1546.
  17. Patrick BS, Smith RR, Bailey TO: Aseptic meningitis due to spontaneous rupture of craniopharyngioma cyst. Case report. *J Neurosurg.* 1974, 41:387–390. [10.3171/jns.1974.41.3.0387](https://doi.org/10.3171/jns.1974.41.3.0387)
  18. Klimo P Jr, Venable GT, Boop FA, Merchant TE: Recurrent craniopharyngioma after conformal radiation in children and the burden of treatment. *J Neurosurg Pediatr.* 2015, 15:499–505. [10.3171/2014.10.PEDS14384](https://doi.org/10.3171/2014.10.PEDS14384)
  19. Shapiro K, Till K, Grant DN: Craniopharyngiomas in childhood: A rational approach to treatment . *J Neurosurg.* 1979, 50:617–623. [10.3171/jns.1979.50.5.0617](https://doi.org/10.3171/jns.1979.50.5.0617)