

Hepatic Artery Thrombosis: A Rare Complication of Microwave Ablation in Hepatocellular Carcinoma

Amreet K. Aujla¹, Leon D. Averbukh¹, Guneetinder Gill², Colin Swales³

1. Internal Medicine, University of Connecticut Health Center, Farmington, USA 2. Internal Medicine, Baba Farid University of Health and Sciences, Dayanand Medical Hospital and College, Ludhiana, IND 3. Gastroenterology, University of Connecticut, Hartford, USA

Corresponding author: Leon D. Averbukh, laverbuk@gmail.com

Abstract

Microwave ablation (MWA) has become a popular therapeutic technique in hepatocellular carcinoma (HCC) alongside cryoablation, radiofrequency ablation, and liver resection/transplantation in patients with limited tumor burden. Generally well tolerated, and not as invasive as surgery, the technique results in low mortality and complication rates. We report the exceedingly rare complication of hepatic artery thrombosis with subsequent fatal ischemia of the left hepatic lobe in a 64-year-old female with cirrhosis and HCC who underwent MWA.

Categories: Pathology, Gastroenterology, Oncology

Keywords: hepatocellular carcinoma, microwave ablation, portal vein thrombosis

Introduction

Microwave ablation (MWA) has become a popular therapeutic technique alongside cryoablation and radiofrequency ablation in patients with limited tumor burden hepatocellular carcinoma (HCC). The non-surgical technique benefits from good patient tolerability and low rates of serious complications. We describe the case of a 64-year-old female with compensated cirrhosis and HCC who, after receiving MWA to liver segment IV, experienced a very rare and fatal complication: left lobar hepatic ischemia secondary to hepatic artery thrombosis.

Case Presentation

A 64-year-old female presented to the hospital with the chief complaint of right upper quadrant pain, multiple episodes of non-bilious emesis, and anorexia since undergoing a computer tomography (CT)-guided microwave ablation of an HCC tumor in liver segment IV the day before. The patient's past medical history was significant for untreated hepatitis C, compensated liver cirrhosis, and HCC stage IA diagnosed in 2017 with a single lesion measuring 1.5 x 2.0 cm in diameter. At the time of presentation, the patient was hypotensive to 81/52 mmHg and tachycardia to 118 beats per minute. Physical examination was significant for scleral icterus, abdominal distension, right upper quadrant tenderness and hypoactive bowel sounds. Laboratory studies demonstrated an aspartate aminotransferase of 2,467 U/L, an alanine aminotransferase of 688 U/L, an alkaline phosphatase of 355 U/L, a total bilirubin of 4.5 mg/dL, and an international normalized ratio of 1.1. CT angiogram of the abdomen revealed thrombosis of left branch of the hepatic artery with hepatic infarct (Figure 1). Upon hospitalization, the patient experienced hypoxic respiratory failure, hepatic encephalopathy, transfusion dependent anemia, and hepatorenal syndrome. Her Model for End-Stage Liver Disease-Na scores during admission escalated from 11 to 49 precluding emergent liver transplant and regrettably, the patient expired from multi-organ failure.

Received 01/20/2020
Review began 01/22/2020
Review ended 01/25/2020
Published 01/29/2020

© Copyright 2020

Aujla et al. This is an open access article distributed under the terms of the Creative Commons Attribution License CC-BY 3.0., which permits unrestricted use, distribution, and reproduction in any medium, provided the original author and source are credited.

How to cite this article

Aujla A K, Averbukh L D, Gill G, et al. (January 29, 2020) Hepatic Artery Thrombosis: A Rare Complication of Microwave Ablation in Hepatocellular Carcinoma . Cureus 12(1): e6811. DOI 10.7759/cureus.6811

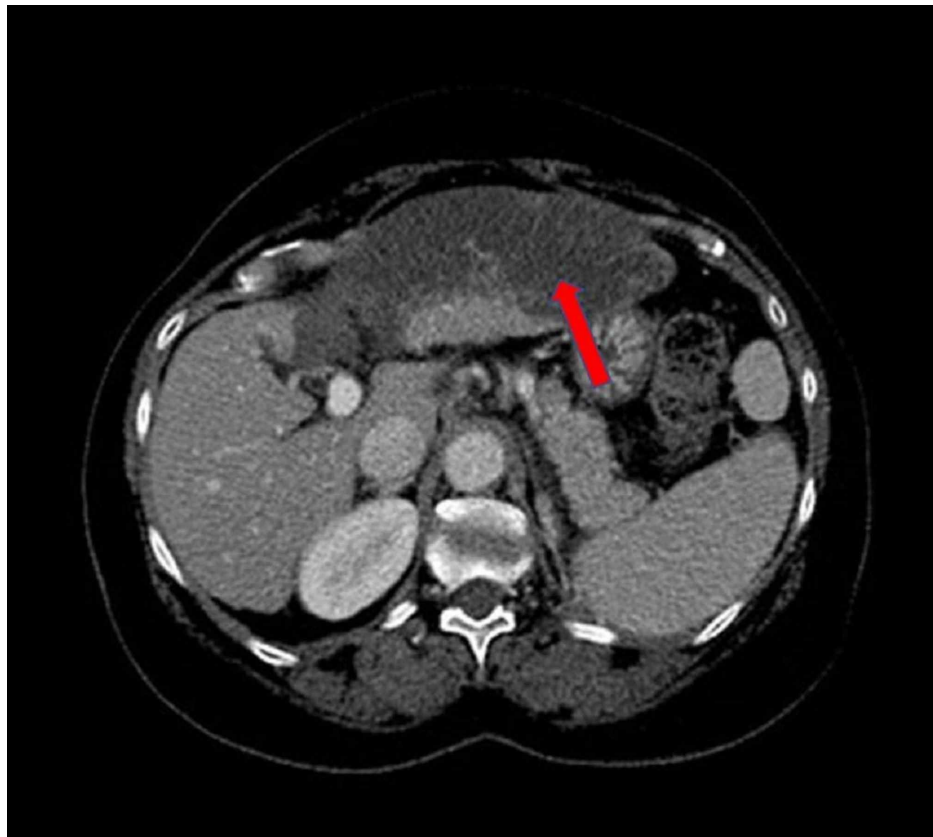

FIGURE 1: CT angiogram of the abdomen revealing thrombosis of the left branch of the hepatic artery with hepatic infarct (red arrow).

Discussion

MWA has become a popular therapeutic technique in isolated HCC alongside cryoablation, radiofrequency ablation, and liver resection/ transplantation [1]. MWA uses electromagnetic waves between 300 MHz and 300 GHz to produce tissue heating via oscillations of polar molecules that in turn cause frictional heating. Ultimately, this heating process causes tissue necrosis within solid tumors. MWA has a low mortality rate of 0% to 0.4% and a major complication rate of 2.6% to 4.6% [2]. The technique is indicated for curative purposes in patients who meet the Milan criteria (one tumor nodule less than 5 cm or three tumor nodules less than 3 cm, no portal vein cancerous thrombus, and no extrahepatic spread of disease) [3]. Major complications and causes of death associated with MWA include intraperitoneal bleeding, portal vein thrombosis, intrahepatic hematomas, bile leak, biloma, bile duct injury, liver dysfunction, liver abscess, intestinal perforation, diaphragmatic hernia, hemothorax, intractable pleural effusion, and tumor implantation [4]. On review of literature, the incidence of ischemic injury in MWA is less than 1% [5]. A multi-center study which evaluated for complications of MWA for liver tumors in a cohort of 736 patients showed only one patient who experienced hepatic infarction during the procedure, with successful subsequent medical management [6]. Importantly, there was no correlation found between incidence of major complications post MWA and the time of exposure, the presence of chronic liver disease, tumor type, site, or size [5]. The only other reported case in literature of hepatic ischemia was the result of emergent post MWA vessel embolization due to hepatic hemorrhage in the setting of antenna malposition [7].

Although our patient met the Milan criteria for liver transplantation in the setting of HCC and cirrhosis with a single tumor lesion of 1.5 x 2.0 cm, she chose to undergo MWA due to its minimal invasiveness, excellent tolerability and safety profile, proven efficacy in local disease control, virtually unlimited repeatability, and cost-effectiveness [5]. Unfortunately, MWA of her lesion in hepatic segment IV caused thrombosis of the segment's arterial feeder vessel, the left branch of the hepatic artery, and resulted in left lobar liver ischemia. While thrombosis of the portal vein is a known complication of MWA, the hepatic arteries are generally spared due to a combination of their large diameter (over 3 mm) and high flow state [8].

This work has been presented as a poster at the Annual Scientific Meeting of the American College of Gastroenterology, Philadelphia, PA, October 7, 2018 (Aujla AK, Shah N, Sharma T, Swales C. P0647-Hepatic Artery Thrombosis: A Rare Complication of Microwave Ablation in Hepatocellular Carcinoma, <https://eventscribe.com/2018/ACG/ajaxcalls/PosterInfo.asp?>

Conclusions

Although MWA is generally regarded as a safe procedure, it is important to not only know and understand its common complications, but also the potentially life threatening hepatic segment dependent ones. While post procedural thrombosis of the portal vein and narrow lumen, low flow hepatic vessels has been well documented with MWA therapy, on very rare occasions, larger, high flow vessels such as the hepatic arteries may also become involved with catastrophic consequences.

Additional Information

Disclosures

Human subjects: Consent was obtained by all participants in this study. **Conflicts of interest:** In compliance with the ICMJE uniform disclosure form, all authors declare the following: **Payment/services info:** All authors have declared that no financial support was received from any organization for the submitted work. **Financial relationships:** All authors have declared that they have no financial relationships at present or within the previous three years with any organizations that might have an interest in the submitted work. **Other relationships:** All authors have declared that there are no other relationships or activities that could appear to have influenced the submitted work.

References

1. Dupuy DE, Zagoria RJ, Akerley W, Mayo-Smith WW, Kavanagh PV, Safran H: Percutaneous radiofrequency ablation of malignancies in the lung. *AJR Am J Roentgenol*. 2000, 174:57-59. [10.2214/ajr.174.1.1740057](#)
2. Poggi G, Tosoratti N, Montagna B, Picchi C: Microwave ablation of hepatocellular carcinoma . *World J Hepatol*. 2015, 7:2578-2589. [10.4254/wjh.v7.i25.2578](#)
3. Liang P, Yu J, Lu MD, et al.: Practice guidelines for ultrasound-guided percutaneous microwave ablation for hepatic malignancy. *World J Gastroenterol*. 2013, 19:5430-5438. [10.3748/wjg.v19.i33.5430](#)
4. Kim KR, Thomas S: Complications of image-guided thermal ablation of liver and kidney neoplasms . *Semin Intervent Radiol*. 2014, 31:138-148. [10.1055/s-0034-1373789](#)
5. Livraghi T, Meloni F, Solbiati L, Zanusi G: Complications of microwave ablation for liver tumors: results of a multicenter study. *Cardiovasc Intervent Radiol*. 2012, 35:868-874. [10.1007/s00270-011-0241-8](#)
6. Kong WT, Zhang WW, Qiu YD: Major complications after radiofrequency ablation for liver tumors: analysis of 255 patients. *World J Gastroenterol*. 2009, 5:2651-2656. [10.3748/wjg.15.2651](#)
7. Meloni MF, Chiang J, Laeseke PF, et al.: Microwave ablation in primary and secondary liver tumours: technical and clinical approaches. *Int J Hyperthermia*. 2017, 33:15-24. [10.1080/02656736.2016.1209694](#)
8. Liang P, Wang Y, Yu XL, Dong B: Malignant liver tumors: treatment with percutaneous microwave ablation —complications among cohort of 1136 patients. *Radiology*. 2009, 251:933-940. [10.1148/radiol.2513081740](#)