

Cerebellar Glioblastoma: A Literature Review and Case Analysis

Review began 01/30/2024
Review ended 02/25/2024
Published 02/28/2024

© Copyright 2024

Tarev et al. This is an open access article distributed under the terms of the Creative Commons Attribution License CC-BY 4.0., which permits unrestricted use, distribution, and reproduction in any medium, provided the original author and source are credited.

Ivan Tarev¹, Asen Cekov¹

1. Department of Neurosurgery, Acibadem City Clinic Tokuda Hospital, Sofia, BGR

Corresponding author: Ivan Tarev, tarevmd@gmail.com

Abstract

Glioblastoma multiforme is one of the most common primary intracranial tumors with a particularly aggressive behavior. It usually develops in the cerebral hemispheres, with infratentorial localization being extremely rare. If located in the posterior cranial fossa, glioblastoma most often presents with symptoms of increased intracranial pressure and impaired cerebellar function. In this article, we present a case of small-cell glioblastoma, which is a rare histological variant of this type of high-grade glioma, situated in the cerebellum. A 31-year-old woman was admitted to the neurosurgery department with severe headache, impaired balance, and weakness in the right arm. Magnetic resonance imaging of the brain showed evidence of a lesion with solid and cystic components in the right cerebellar hemisphere. The latter was surgically removed and the histological examination determined the diagnosis of cerebellar small-cell glioblastoma. The treatment of this patient included a combined approach, i.e., radiotherapy and chemotherapy with temozolomide after surgery. Follow-up for a period of more than two years was done and the patient showed no significant clinical symptoms. There was no evidence of recurrence on follow-up imaging studies.

Categories: Neurosurgery, Oncology

Keywords: small-cell glioblastoma, survival, chemotherapy, radiotherapy, surgery, posterior cranial fossa

Introduction

Glioblastoma is one of the most common primary malignant tumors of the central nervous system, accounting for about 50% of all primary intracranial tumors [1]. It usually affects patients in their fifth or sixth decade of life [2]. It originates simultaneously from the glial cells of the brain, growing infiltratively and spreading diffusely in the direction of white matter fibers. Primary cerebellar glioblastoma accounts for about 1% of all glioblastomas according to most studies [2,3], with the small-cell variant making the case even rarer [4]. Some studies report a poorer prognosis in patients with primary infratentorial glioblastomas, with a median survival of three to seven months [5], while others have reported a similar survival to supratentorial glioblastomas [6]. The mean age of onset of infratentorial glioblastoma is 50.3 years [7,8], which is lower than that of supratentorial glioblastoma. In addition, cerebellar glioblastoma is extremely rare in the elderly [9]. It is characterized by symptoms of increased intracranial pressure and cerebellar dysfunction.

Case Presentation

A 31-year-old woman was admitted to the neurosurgery clinic due to severe headache and neck pain persisting for the past month, accompanied by impaired balance and gait instability which emerged in the last week. Periodic episodes of vertigo and weakness in the right arm were reported. The neurological examination showed moderately lively reflexes, more pronounced on the right, Babinski +/- on the right, and the presence of symptoms of cerebellar dysfunction, namely, ataxia, dysmetria, and dysdiadochokinesia. Magnetic resonance imaging (MRI) revealed the presence of a well-defined polylobulated formation in the right cerebellar hemisphere, with axial dimensions of 51 × 48 mm (Figure 1). The lesion consisted of a solid component with hypointense characteristics compared to the cerebral white matter on T1-weighted imaging sequences and of higher signal on T2-weighted imaging sequences, along with a fluid component of high signal on T2-weighted imaging located between the solid components. After administration of intravenous (IV) contrast material, the solid part of the formation increased its heterointensity. The finding had a significant mass effect on the surrounding structures: it displaced the midline up to 15 mm contralaterally; compressed the IV ventricle, causing moderate obstructive hydrocephalus; compressed the adjacent brainstem at the level of the pons and mesencephalon; and caused initial wedging of the cerebellar tonsils.

How to cite this article

Tarev I, Cekov A (February 28, 2024) Cerebellar Glioblastoma: A Literature Review and Case Analysis. Cureus 16(2): e55135. DOI 10.7759/cureus.55135

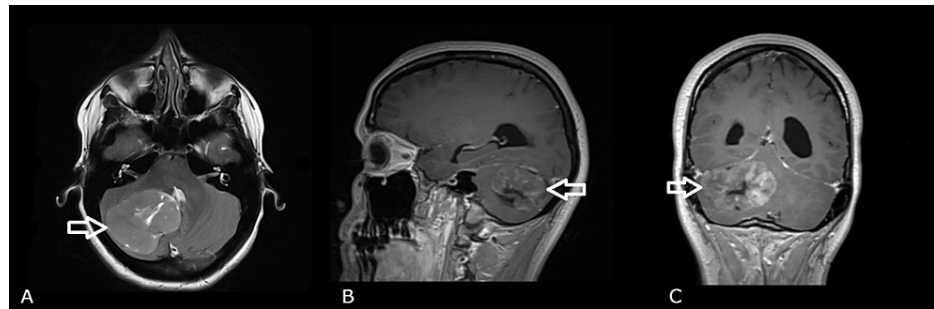

FIGURE 1: Preoperative magnetic resonance imaging showing a lesion (white arrow) in the right cerebellar hemisphere with axial dimensions of 51 x 48 mm (A: axial; B: sagittal; C: coronal).

The operative intervention was performed with the patient in the left lateral position on the operating table. A paramedian suboccipital skin incision was made and a right suboccipital craniectomy was performed. Intraoperatively, using ultrasound, we found a profusely bleeding tumor with indistinct borders to the surrounding normal brain tissue. The latter was composed of solid and cystic components and underwent radical resection with part of the surrounding cerebellar parenchyma. Material for histological verification was preserved. On the first postoperative day, a computed tomography (CT) scan of the brain was performed, which showed total extirpation of the lesion and the presence of minimal gas inclusions and hemorrhagic foci in the area of the previous tumor (Figure 2). The patient experienced a smooth postoperative period, without complications, and was discharged on the fifth postoperative day with significant improvement in neurological symptoms.

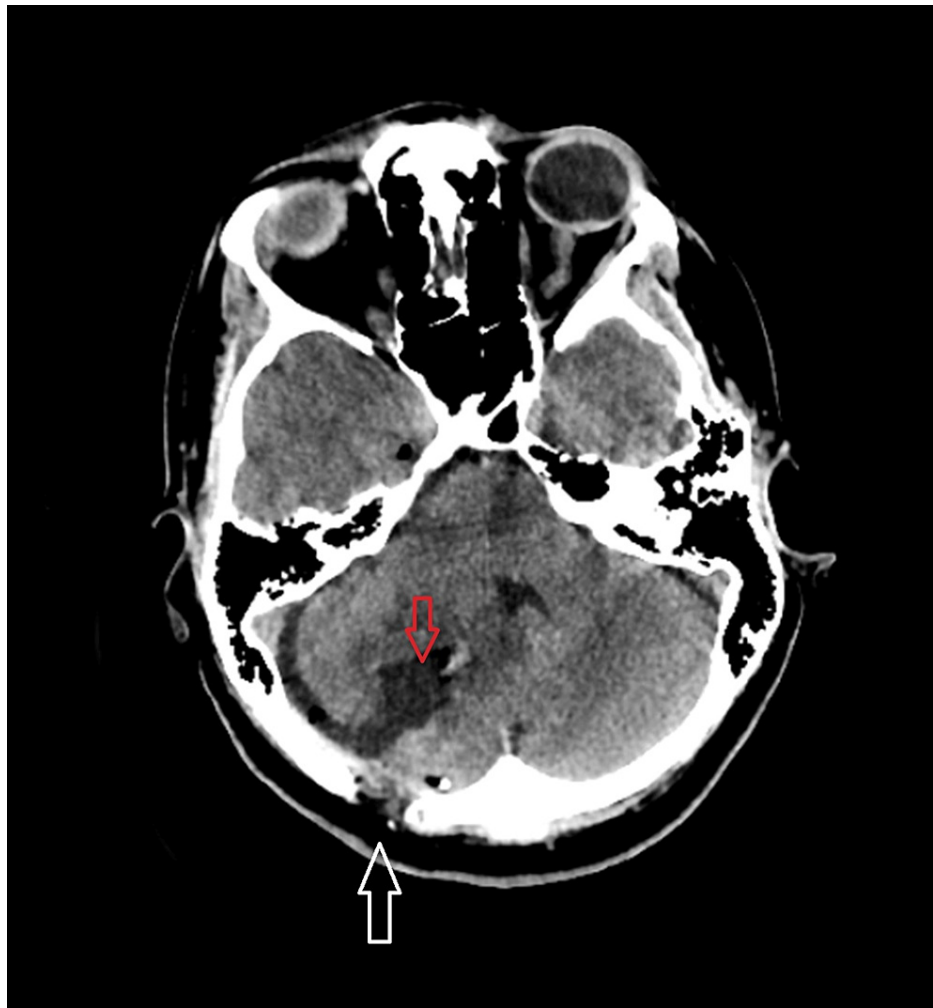

FIGURE 2: Postoperative computed tomography scan a day after the surgery showing a part of the craniectomy (white arrow) and the area of a visibly totally extirpated tumor (red arrow).

The histological examination showed massive infiltration of a malignant, hypercellular tumor, composed of monomorphic, small, round cells, with scant cytoplasm and large, atypical, hyperchromic nuclei, showing modest atypia (Figures 3, 4). Immunohistochemistry showed a slightly positive glial fibrillary acidic protein (GFAP) reaction in a large proportion of tumor cells and a weakly intense, positive synaptophysin reaction in a smaller proportion (Figures 5, 6). Ki67 demonstrated a high proliferation index of about 70% of tumor cells (Figure 7). CD56 showed a positive reaction. The diagnosis of small-cell glioblastoma in the posterior cranial fossa was established.

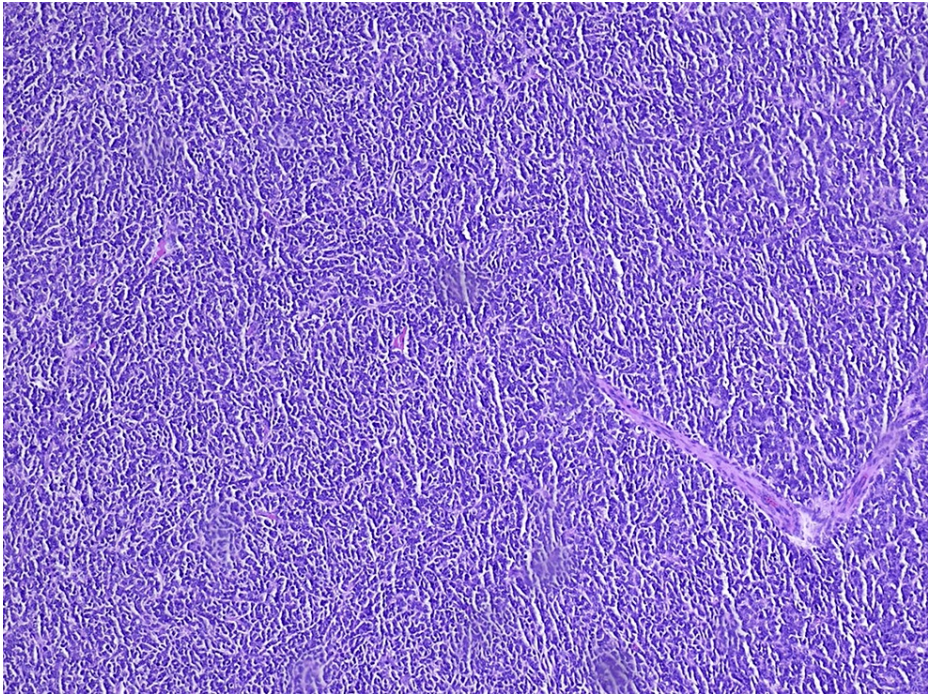

FIGURE 3: Highly monomorphic cell population characterized by small, round to slightly elongated, densely packed cells with mildly hyperchromatic nuclei, high nuclear:cytoplasmic ratio, and modest atypia (hematoxylin and eosin staining).

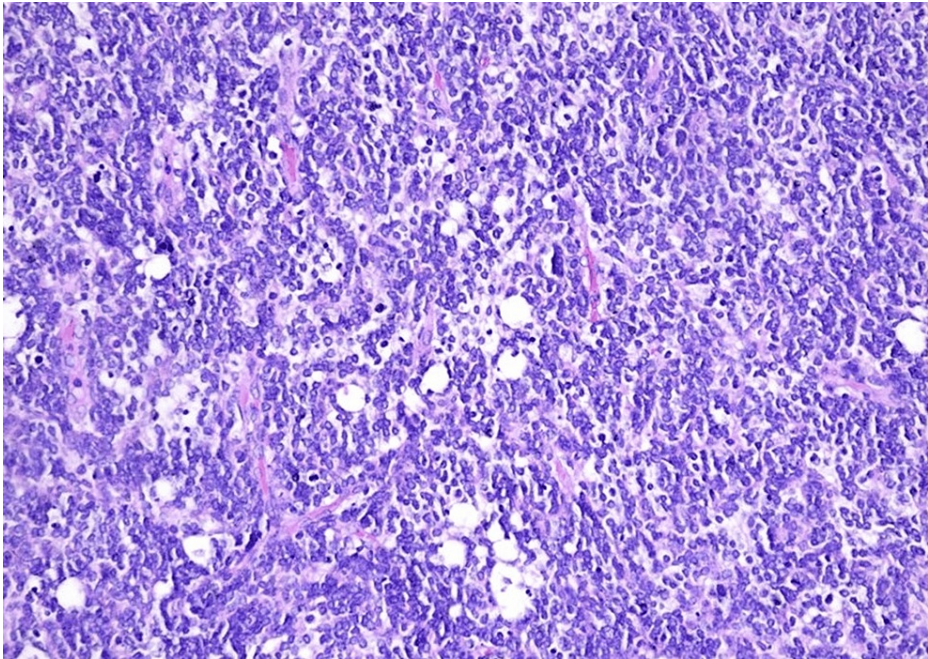

FIGURE 4: Highly monomorphic cell population characterized by small, round to slightly elongated, densely packed cells with mildly hyperchromatic nuclei, high nuclear:cytoplasmic ratio, and modest atypia (hematoxylin and eosin staining).

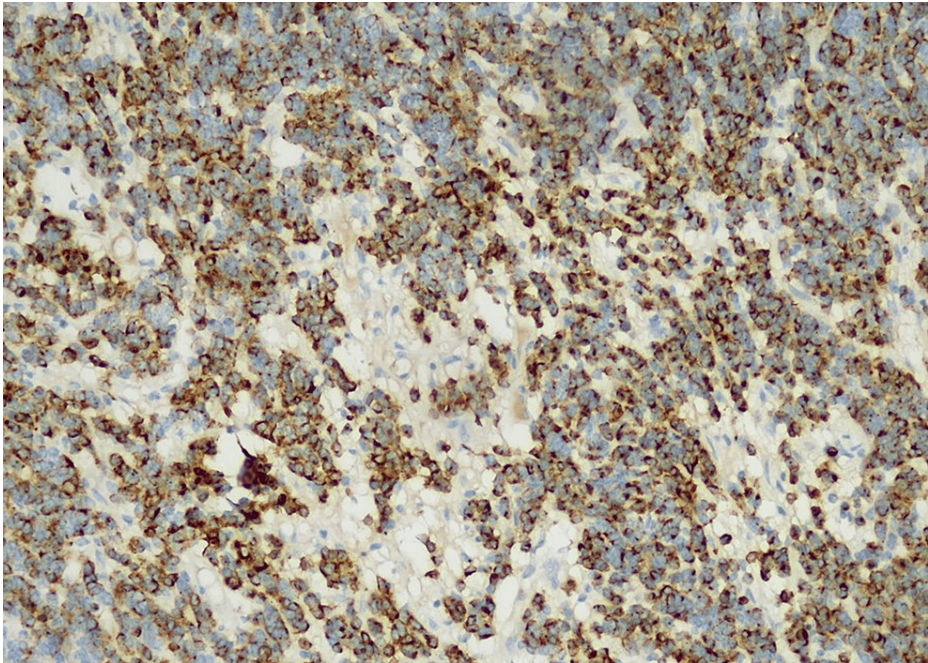

FIGURE 5: Glial fibrillary acidic protein immunoreactivity highlights delicate processes.

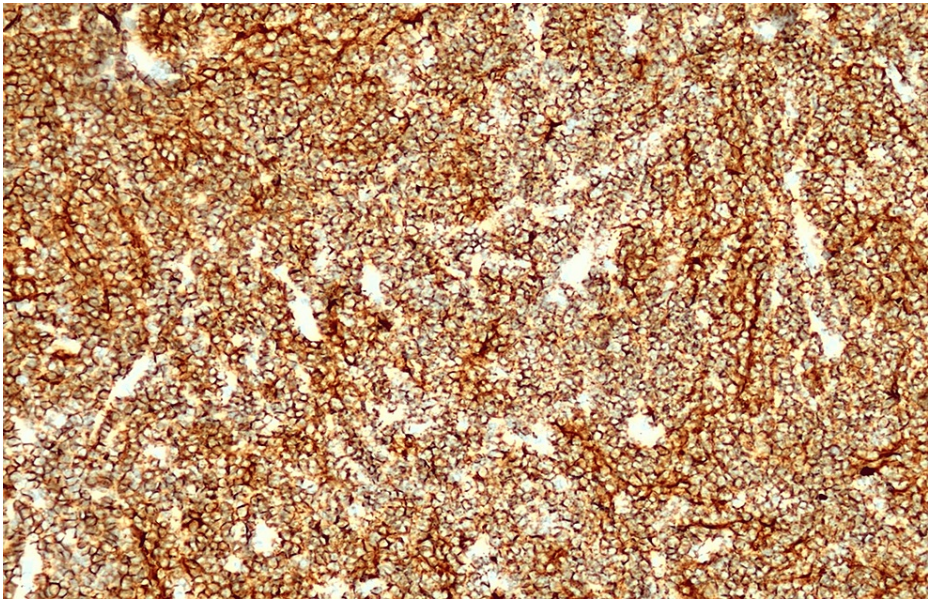

FIGURE 6: CD56 immunoreactivity.

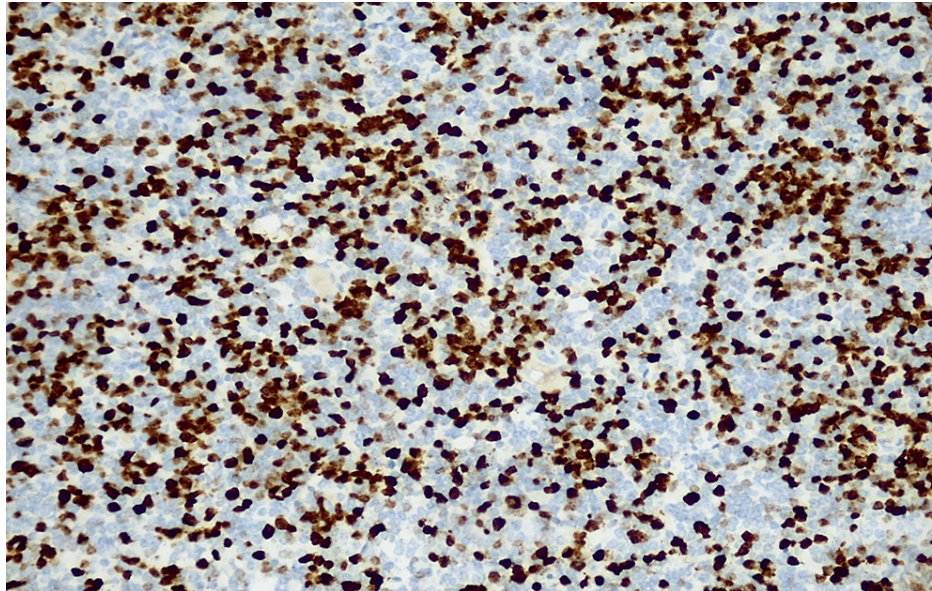

FIGURE 7: Ki67 demonstrates a high proliferation index of about 70% of tumor cells.

After the histological confirmation of the diagnosis, the patient's treatment proceeded with radiotherapy and chemotherapy with temozolomide. The course of combined radiation-chemotherapy was started 32 days after surgery and the patient received a total dose of 54 Gray along with 75 mg/m² temozolomide daily. Initially, the craniospinal axis and central nervous were irradiated in 17 fractions of 1.8 Gray for a total of 30.6 Gray. A boost dose was then administered to the cerebellum in 13 fractions of 1.8 Gray for a total of 23.4 Gray. The patient showed good tolerance to radiation exposure and did not show symptoms of an acute radiation reaction.

The treatment regimen proceeded with six cycles of chemotherapy, comprising five days of temozolomide at a dosage of 150 mg/m², followed by a hiatus on the 28th day before repeating the cycle. The dosage was not increased to 200 mg/m² due to challenging tolerance and the onset of borderline thrombocytopenia.

On regular follow-ups of the patient's condition at check-ups for more than two years, the patient had no significant clinical signs and no neurological symptoms, preserving a normal and active lifestyle. We conducted follow-up MRI and CT examinations every three to four months following the intervention, revealing no signs of recurrence of the lesion (Figures 8, 9).

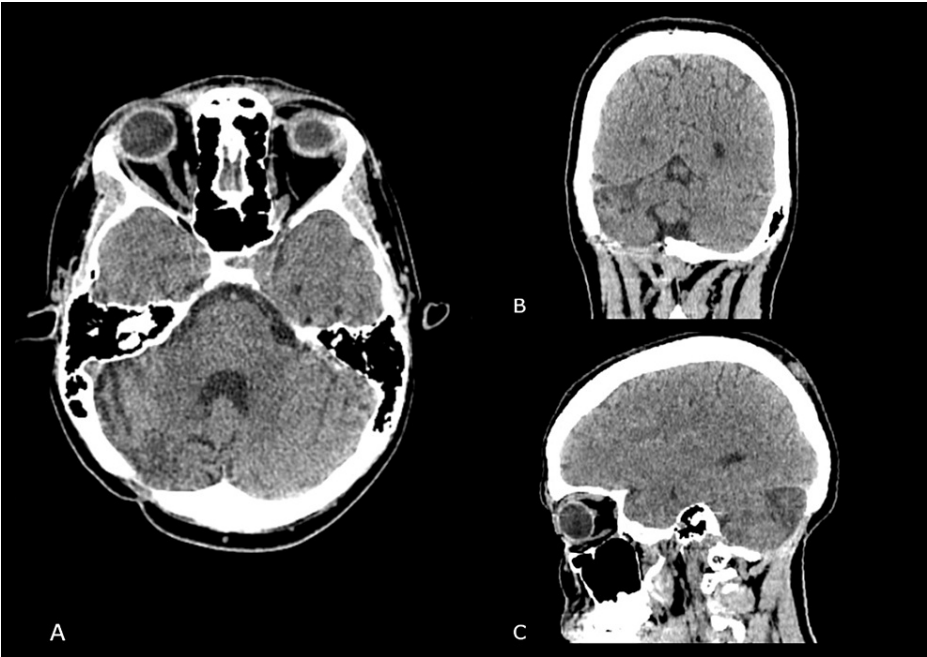

FIGURE 8: Follow-up computed tomography scan one year after surgery (A: axial; B: coronal; C: sagittal).

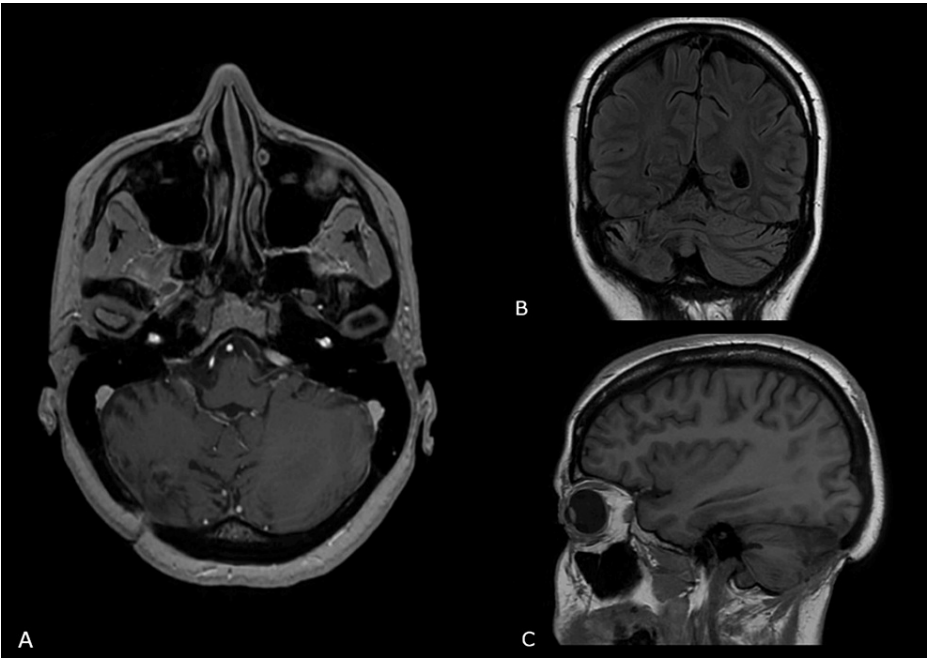

FIGURE 9: Follow-up magnetic resonance imaging two years after surgery (A: axial; B: coronal; C: sagittal).

Discussion

Glioblastoma is one of the most common primary malignant intracranial tumors. It occurs in people of different ages, but the peak incidence is in the sixth decade of life [1,10]. Its infratentorial localization is extremely rare, accounting for fewer than 1% of all glioblastomas [1,2]. Usually, the clinical picture is characterized by symptoms of increased intracranial pressure, such as headache, nausea, and vomiting. Patients often report vertigo, impaired balance, and neck pain [11,12]. Quantitative changes in consciousness are possible ranging from obnubilation to a comatose state with the development of severe acute hydrocephalus.

The diagnosis of cerebellar glioblastoma is rarely assumed preoperatively, although there are certain radiographic features suggesting it. The most common suspicions in terms of differential diagnosis are metastatic tumors and anaplastic astrocytoma, as well as medulloblastoma in younger people. On contrast-enhanced CT, glioblastoma usually appears as a solid tumor with central hypodense areas suggestive of necrosis. Peritumoral edema in glioblastomas is less than that in cerebellar metastases [10]. On MRI, cerebellar glioblastoma presents as a heterointense mass composed of solid and cystic components. Choline levels on MRI spectroscopy in the perilesional areas are high in glial tumors [13]. Relative cerebral blood volumes in the peritumoral regions, calculated by perfusion-weighted MRI, are significantly higher in gliomas than in metastatic lesions [2]. Cerebellar abscess and infarction should also be excluded. On CT scan, cerebellar abscess appears hypodense with surrounding edema and contrast ring enhancement, while infarction is hyperdense in acute stages and then becomes hypodense in subacute/chronic stages.

Small-cell glioblastoma is a rare histopathological variant of the classic glioblastoma multiforme. According to literature data, it represents about 11% of the total number of glioblastomas [3,14]. It is composed of small, round neoplastic cells with minimal atypicality and high cell density, exhibiting high mitotic activity and nuclear/cytoplasmic ratio. Radiologically, it does not differ significantly from classic glioblastoma. Multifocality in this variant is more common. It is possible to have varying degrees of necrosis and microvascular proliferation, and these features are not essential for the diagnosis as in classic glioblastoma multiforme. The definitive diagnosis of small-cell glioblastoma is provided by histopathological examination, in addition to which it may be necessary to perform an immunohistochemical examination to exclude other differential diagnoses.

Immunohistochemical staining patterns may detect positivity for GFAP, a marker indicating astrocytic differentiation, although to a lesser degree compared to conventional glioblastoma. Positive staining for synaptophysin is often observed, indicating neuroendocrine differentiation, a characteristic feature of small-cell glioblastoma. Positive neuron-specific enolase staining further supports the neuroendocrine differentiation of tumor cells in small-cell glioblastoma. Small-cell glioblastoma typically exhibits high Ki-67/MIB-1 staining due to its elevated proliferative activity, aiding in tumor grading and predicting aggressiveness. Aberrant P53 staining patterns may indicate p53 gene mutations, commonly seen in glioblastomas.

In terms of molecular alterations, classical glioblastomas often harbor mutations in genes such as the epidermal growth factor receptor and phosphatase and tensin homolog. However, small-cell glioblastoma may present a distinct mutational landscape. Small-cell glioblastoma is typically categorized as IDH-wildtype, indicating the absence of mutations in isocitrate dehydrogenase 1 or 2 genes. Conversely, IDH mutations, commonly found in lower-grade gliomas and some classical glioblastomas, are infrequently observed in small-cell glioblastoma.

Considering the malignant nature of high-grade glial tumors, the gold standard in surgical treatment is to perform a large total resection of the formation, which often, due to infiltrative span and growth, is not feasible. Suboccipital craniectomy is the most common surgical procedure used to approach these tumors. Radiotherapy is a well-established adjuvant method of treatment [15]. Some studies recommend local irradiation of limited fields involving the posterior cranial fossa, the brainstem, and the upper cervical segment of the myelon [16]. Others support the thesis of postoperative irradiation of the entire brain and craniospinal axis [5]. Temozolomide chemotherapy after surgical resection has been shown to improve overall survival.

Cerebellar and supratentorial glioblastoma have similar biological behavior [17]. Overall survival rates vary strongly according to different publications and reports. Median survival is significantly shorter in elderly patients compared to younger ones [18]. According to Weber et al., median survival is about 10 months [8]. The presence of brainstem infiltration by the tumor is a poor prognostic factor.

Conclusions

As primary infratentorial glioblastoma is rare, its pathogenesis is still not well understood. The small-cell variant makes the case even rarer. Definitive diagnosis is determined by taking a biopsy and histological examination. Its treatment consists of surgical resection, if possible total, followed by radiotherapy and chemotherapy. An important prognostic factor in cerebellar glioblastoma is the presence of brainstem infiltration. Despite the radicality of the treatment applied, the average survival duration is short.

Additional Information

Author Contributions

All authors have reviewed the final version to be published and agreed to be accountable for all aspects of the work.

Concept and design: Ivan Tarev, Asen Cekov

Acquisition, analysis, or interpretation of data: Ivan Tarev, Asen Cekov

Drafting of the manuscript: Ivan Tarev

Critical review of the manuscript for important intellectual content: Ivan Tarev, Asen Cekov

Supervision: Ivan Tarev, Asen Cekov

Disclosures

Human subjects: Consent was obtained or waived by all participants in this study. **Conflicts of interest:** In compliance with the ICMJE uniform disclosure form, all authors declare the following: **Payment/services info:** All authors have declared that no financial support was received from any organization for the submitted work. **Financial relationships:** All authors have declared that they have no financial relationships at present or within the previous three years with any organizations that might have an interest in the submitted work. **Other relationships:** All authors have declared that there are no other relationships or activities that could appear to have influenced the submitted work.

References

- Sciacero P, Girelli GF, Cante D, et al.: Cerebellar glioblastoma multiforme in an adult woman. *Tumori*. 2014, 100:e74-8. [10.1700/1578.17236](#)
- Hur H, Jung S, Jung TY, Kim IY: Cerebellar glioblastoma multiforme in an adult. *J Korean Neurosurg Soc*. 2008, 43:194-7. [10.3340/jkns.2008.43.4.194](#)
- Gopalakrishnan CV, Dhakoji A, Nair S, Menon G, Neelima R: A retrospective study of primary cerebellar glioblastoma multiforme in adults. *J Clin Neurosci*. 2012, 19:1684-8. [10.1016/j.jocn.2011.12.035](#)
- Kalogerak A, Tamiolakis D, Zoi I, Karvela-Kalogeraki I, Karvelas-Kalogerakis M, Segredakis J, Datseri G: FNA Cytology in pediatric small cell glioblastoma. *Acta Biomed*. 2018, 89:265-8. [10.23750/abm.v89i2.5436](#)
- Levine SA, McKeever PE, Greenberg HS: Primary cerebellar glioblastoma multiforme. *J Neurooncol*. 1987, 5:231-6. [10.1007/BF00151226](#)
- Salazar OM: Primary malignant cerebellar astrocytomas in children: a signal for postoperative craniospinal irradiation. *Int J Radiat Oncol Biol Phys*. 1981, 7:1661-5. [10.1016/0360-3016\(81\)90189-9](#)
- Special report of Brain Tumor Registry of Japan (1969-1990). *Neurol Med Chir (Tokyo)*. 1999, 39:59-107. [10.2176/nmc.39.59](#)
- Weber DC, Miller RC, Villà S, et al.: Outcome and prognostic factors in cerebellar glioblastoma multiforme in adults: a retrospective study from the Rare Cancer Network. *Int J Radiat Oncol Biol Phys*. 2006, 66:179-86. [10.1016/j.ijrobp.2006.04.035](#)
- Tamaki T, Eguchi T, Sakamoto M, Teramoto A: Glioblastoma multiforme of the cerebellum in an elderly man. *J Chin Med Assoc*. 2004, 67:301-4.
- Occhiogrosso M, Spada A, Merlicco G, Vailati G, De Benedictis G: Malignant cerebellar astrocytoma. Report of five cases. *J Neurosurg Sci*. 1985, 29:43-50.
- Hegedüs K, Molnár P: Primary cerebellar glioblastoma multiforme with an unusually long survival. Case report. *J Neurosurg*. 1983, 58:589-92. [10.3171/jns.1983.58.4.0589](#)
- Aun RA, Stavale JN, Silva Junior D: [Glioblastoma multiforme of the cerebellum. Report of a case]. *Arq Neuropsiquiatr*. 1981, 39:350-4. [10.1590/s0004-282x1981000300013](#)
- Law M, Cha S, Knopp EA, Johnson G, Arnett J, Litt AW: High-grade gliomas and solitary metastases: differentiation by using perfusion and proton spectroscopic MR imaging. *Radiology*. 2002, 222:715-21. [10.1148/radiol.2223010558](#)
- Perry A, Aldape KD, George DH, Burger PC: Small cell astrocytoma: an aggressive variant that is clinicopathologically and genetically distinct from anaplastic oligodendroglioma. *Cancer*. 2004, 101:2318-26. [10.1002/cncr.20625](#)
- Kulkarni AV, Becker LE, Jay V, Armstrong DC, Drake JM: Primary cerebellar glioblastomas multiforme in children. Report of four cases. *J Neurosurg*. 1999, 90:546-50. [10.3171/jns.1999.90.3.0546](#)
- Chamberlain MC, Silver P, Levin VA: Poorly differentiated gliomas of the cerebellum. A study of 18 patients. *Cancer*. 1990, 65:337-40. [10.1002/1097-0142\(19900115\)65:2<337::aid-cncr2820650226>3.0.co;2-p](#)
- Luccarelli G: Glioblastoma multiforme of the cerebellum: description of three cases. *Acta Neurochir (Wien)*. 1980, 53:107-16. [10.1007/BF02074526](#)
- Okada M, Miyake K, Tamiya T: Glioblastoma treatment in the elderly. *Neurol Med Chir (Tokyo)*. 2017, 57:667-76. [10.2176/nmc.ra.2017-0009](#)