

# Tropical Sprue: A Rare Cause of Malabsorption Syndrome

Catarina Costa <sup>1</sup>, Francisca Bartilotti Matos <sup>2</sup>, Diogo Carvalho Sá <sup>3</sup>, João Neves Maia <sup>1</sup>

Review began 01/28/2024

Review ended 02/05/2024

Published 02/06/2024

© Copyright 2024

Costa et al. This is an open access article distributed under the terms of the Creative Commons Attribution License CC-BY 4.0., which permits unrestricted use, distribution, and reproduction in any medium, provided the original author and source are credited.

1. Department of Internal Medicine, Centro Hospitalar Universitário de Santo António, Porto, PRT 2. Department of Infectious Diseases, Centro Hospitalar de Vila Nova de Gaia/Espinho, Vila Nova de Gaia, PRT 3. Department of Pathology, Centro Hospitalar Universitário de Santo António, Porto, PRT

**Corresponding author:** Catarina Costa, 7catarinacosta@gmail.com

## Abstract

Chronic diarrhea is a common disorder in tropical regions, affecting residents, visitors, and even expatriates. It may stem from a myriad of infectious, inflammatory, and even malignant causes. In patients in whom no etiology has been found, tropical sprue (TS) is an important diagnosis to consider. We report the case of a 60-year-old man originally from Guatemala, presenting with chronic diarrhea and megaloblastic anemia due to severe vitamin B12 deficiency. Biopsies of the small bowel revealed partial villous atrophy and inflammatory infiltrate with the participation of eosinophils. The diagnosis of TS was established after exclusion of other causes of malabsorption syndrome. This is a disease of unknown etiology with complex and multifactorial pathophysiology, with an important component of intestinal dysbiosis. Antibiotics and vitamin supplementation are the pillars of therapy. Awareness of this disorder is essential in preventing delayed diagnosis and subsequent morbidity.

**Categories:** Gastroenterology, Internal Medicine, Infectious Disease

**Keywords:** small intestinal bacterial overgrowth, vitamin b12 deficiency, malabsorption syndrome, chronic diarrhea, tropical sprue

## Introduction

Tropical sprue (TS) is a rare and acquired cause of malabsorption syndrome, endemic to tropical regions like Southeast Asia (notably India) and Central America [1,2]. Its etiology is unknown and is characterized by chronic diarrhea, multiple nutritional deficiencies, and mucosal abnormalities in the small bowel [3]. The incidence of this disease has decreased dramatically over the past few decades, which has been attributed to improvements in sanitation, greater food and water hygiene, and prevalent use of antibiotics [1,3]. We present a case of sporadic TS, made all the more relevant in the current context of globalization with facilitated movement of people from endemic to non-endemic regions.

## Case Presentation

A 60-year-old man presented to the emergency department with a six-month history of steatorrhea, asthenia, anorexia, nausea, and significant unintentional weight loss (25% of usual body weight). He also reported occasional episodes of small painful mouth ulcers. The patient was originally from Guatemala and had immigrated to Portugal two months before presentation. He lived in an urban area with adequate sanitation in both countries, only consumed bottled water, and denied contact with animals, recent antibiotic use, and consumption of unpasteurized or raw foods.

At presentation, the patient was emaciated but had no signs of acute distress or any other physical examination abnormalities. Laboratory tests were remarkable for macrocytic anemia, marked anisocytosis and hypersegmented neutrophils on the peripheral blood smear, vitamin D and E deficiency, and levels of vitamin B12 that were below the threshold of detection. There was no peripheral eosinophilia and a human immunodeficiency virus serology was negative. These and other laboratory data can be found in Table 1.

### How to cite this article

Costa C, Bartilotti Matos F, Carvalho Sá D, et al. (February 06, 2024) Tropical Sprue: A Rare Cause of Malabsorption Syndrome. Cureus 16(2): e53748. DOI 10.7759/cureus.53748

Variable	On Admission	Reference Range
White-cell count (/μL)	6840	4000-11000
Hemoglobin (g/dL)	8.9	13-17
Mean Corpuscular Volume (fL)	111.8	83-101
Platelets (/μL)	142000	150000-40000
Erythrocyte Sedimentation Rate (mm)	45	0-12
C Reactive Protein (mg/L)	<0.6	0-5
Albumin (g/dL)	4.65	3.5-5
Vitamin B12 (pg/mL)	<100	191-663
Folic Acid (ng/mL)	3.9	3.9-26.8
Vitamin A (μmol/L)	1.36	1.05-2.45
Vitamin D (nmol/L)	29	50-150
Vitamin E (μmol/L)	10.2	12-42
Ferritin (ng/mL)	484	12.8-454
Transferrin Saturation (%)	40	15-45
International Normalized Ratio	1.7	-

TABLE 1: Laboratory data on admission

These findings suggested a picture of malabsorption syndrome, so the patient was admitted for further testing. He was started on vitamin supplementation with symptom improvement. Computed tomography of the chest, abdomen, and pelvis was unrevealing. Antibodies for pernicious anemia and celiac disease were negative and stool elastase levels were normal. Microbiological examination of the stool was negative for ova and parasites and only found commensal flora. The patient underwent upper endoscopy and colonoscopy, which described a granite appearance in the duodenum (Figure 1), with no other morphologic changes.

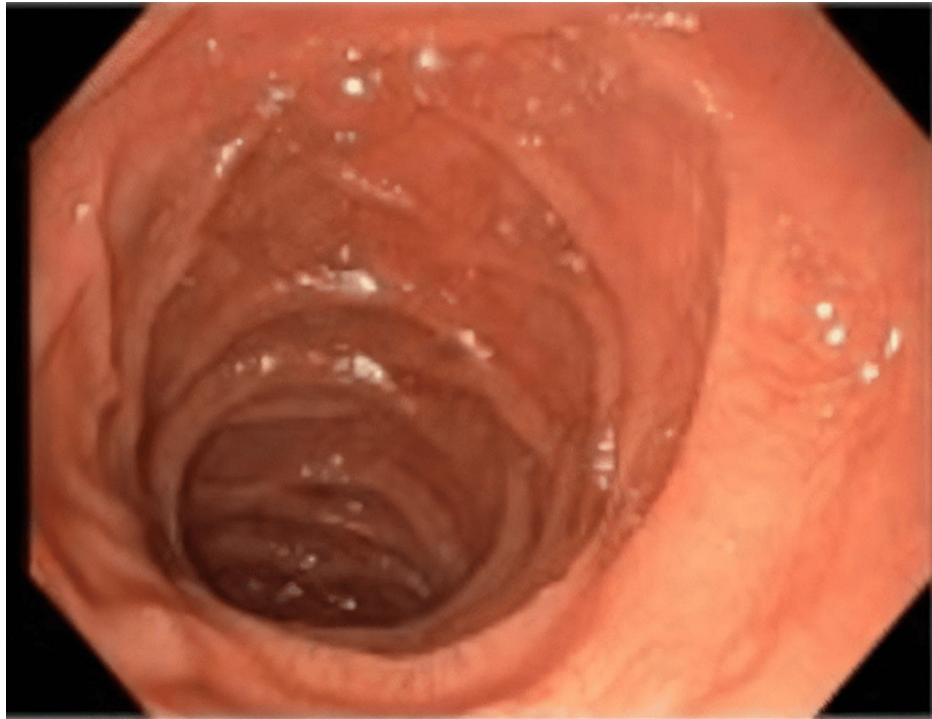

**FIGURE 1: Endoscopic appearance of the second portion of the duodenum**

The pathology report of the biopsies done during the endoscopic studies eventually revealed villous atrophy, lymphoplasmacytic infiltrate of the lamina propria with participation of eosinophils and intraepithelial lymphocytosis in the duodenum and terminal ileum (Figure 2). A polymerase chain reaction test for *Tropheryma whipplei* in the duodenal tissue was negative.

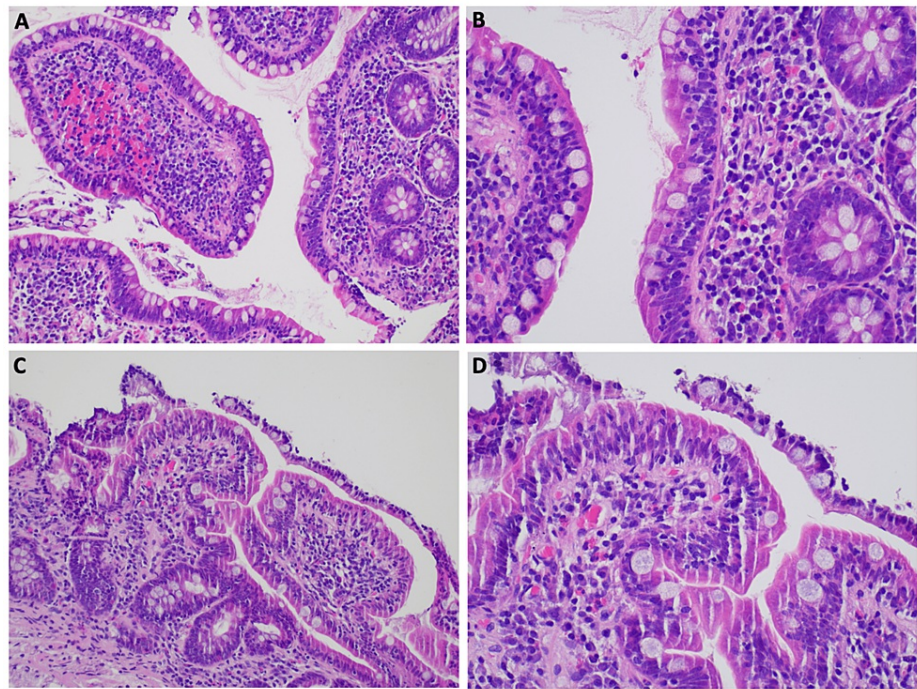

**FIGURE 2: Ileum (A and B, H&E 200x and H&E 400x) and duodenum (C and D, H&E 200x and H&E 400x) biopsies showing mild villous blunting and an inflammatory infiltrate of lymphocytes, plasma cells, and eosinophils in the lamina propria. There are an increased number of intraepithelial lymphocytes**

After extensive exclusion of other causes of malabsorption syndrome, the combination of the prominent megaloblastic anemia, the histopathologic changes with negative microbiology tests, and the epidemiological context were consistent with a diagnosis of TS. The patient was started on a three-month course of doxycycline with complete clinical remission, resolution of the anemia, and normalization of the vitamin deficits.

## Discussion

TS is a disorder of elusive etiology. While there is evidence of a probable infectious cause behind the development of TS, extensive research has not been able to consistently link a specific microbiological agent to the disease [4,5]. Regardless, intestinal dysbiosis seems to play a central role in the pathophysiology of TS [4,5]. This mechanism is traduced by bacterial colonization and overgrowth [5], enterotoxin production [1], neuro-hormonal dysregulation, and an abnormal host immune response causing chronic inflammation [5]. The resulting enterocyte damage triggers malabsorption of various nutrients, especially carbohydrates, lipids, lipid-soluble proteins, folic acid, and vitamin B12 [5], as highlighted by this case report. The increase of intra-luminal fat in the small bowel leads to a prolongation of the gut transit time, which contributes to intestinal stasis and perpetuation of bacterial overgrowth.

This explains the clinical manifestations of TS, which include chronic diarrhea (often steatorrhea), bloating and abdominal pain, anorexia, and weight loss [1]. Fever is uncommon [4]. Other manifestations will vary depending on the vitamin deficiencies at play. In this case, megaloblastic anemia due to vitamin B12 deficiency was one of the key features.

The main pathological small bowel changes are partial villous atrophy, increased crypt depth, and increased inflammatory cell population of the lamina propria that may include eosinophils and elevated intraepithelial lymphocyte counts [1]. This eosinophil-rich infiltrate is less commonly reported but was also found in this case.

The challenge of diagnosing TS resides in its clinical similarities when compared to other malabsorption syndromes, namely celiac disease or specific infectious causes [4]. It is therefore unsurprising that TS is a diagnosis of exclusion that requires rule out of a causal infectious agent.

While spontaneous recovery might be possible in mild forms of the disease, most patients will need

pharmacological treatment to ensure full clinical resolution [1].

Given the presumed role of bacterial overgrowth in pathophysiology, the cornerstone of treatment is antibiotic therapy with tetracycline or doxycycline for 3 to 6 months, along with vitamin supplementation [1,3]. This patient achieved a complete clinical response, even though the histologic changes were not reevaluated. Prognosis is usually good in TS since recovery is usually complete and permanent in expatriates [1]. In patients that remain in endemic regions, relapses can occur in approximately 50% of cases [3].

## Conclusions

Clinicians in non-endemic areas should be alert to exotic causes of malabsorption syndrome, especially in patients with appropriate epidemiological context and after exclusion of more common disorders, since it leads to appropriate treatment and better prognosis.

## Additional Information

### Author Contributions

All authors have reviewed the final version to be published and agreed to be accountable for all aspects of the work.

**Concept and design:** Catarina Costa, Francisca Bartilotti Matos, João Neves Maia

**Acquisition, analysis, or interpretation of data:** Catarina Costa, Francisca Bartilotti Matos, Diogo Carvalho Sá

**Drafting of the manuscript:** Catarina Costa, Francisca Bartilotti Matos

**Critical review of the manuscript for important intellectual content:** Francisca Bartilotti Matos, João Neves Maia, Diogo Carvalho Sá

**Supervision:** João Neves Maia

### Disclosures

**Human subjects:** Consent was obtained or waived by all participants in this study. **Conflicts of interest:** In compliance with the ICMJE uniform disclosure form, all authors declare the following: **Payment/services info:** All authors have declared that no financial support was received from any organization for the submitted work. **Financial relationships:** All authors have declared that they have no financial relationships at present or within the previous three years with any organizations that might have an interest in the submitted work. **Other relationships:** All authors have declared that there are no other relationships or activities that could appear to have influenced the submitted work.

## References

1. Nath SK: Tropical sprue. Curr Gastroenterol Rep. 2005, 7:343-9. [10.1007/s11894-005-0002-4](https://doi.org/10.1007/s11894-005-0002-4)
2. Westergaard H: Tropical sprue. Curr Treat Options Gastroenterol. 2004, 7:7-11. [10.1007/s11938-004-0020-6](https://doi.org/10.1007/s11938-004-0020-6)
3. Ramakrishna BS, Venkataraman S, Mukhopadhyaya A: Tropical malabsorption. Postgrad Med J. 2006, 82:779-87. [10.1136/pgmj.2006.048579](https://doi.org/10.1136/pgmj.2006.048579)
4. Lim ML: A perspective on tropical sprue. Curr Gastroenterol Rep. 2001, 3:322-7. [10.1007/s11894-001-0055-y](https://doi.org/10.1007/s11894-001-0055-y)
5. Ghoshal UC, Srivastava D, Verma A, Ghoshal U: Tropical sprue in 2014: the new face of an old disease. Curr Gastroenterol Rep. 2014, 16:391. [10.1007/s11894-014-0391-3](https://doi.org/10.1007/s11894-014-0391-3)