

Pectoralis Major Tendon Rupture in an Occupational Medicine Setting: A Case Report

Rasha Saeed ¹, Scott E. Hardy ², Alya Khan ³

Review began 02/27/2024

Review ended 03/01/2024

Published 03/05/2024

© Copyright 2024

Saeed et al. This is an open access article distributed under the terms of the Creative Commons Attribution License CC-BY 4.0., which permits unrestricted use, distribution, and reproduction in any medium, provided the original author and source are credited.

1. Occupational Medicine, University of California, Irvine, Irvine, USA 2. Medicine/Occupational Medicine/Medical Toxicology, University of California, Irvine Medical Center, Irvine, USA 3. Medicine/Occupational and Environmental Medicine, University of California, Irvine, Irvine, USA

Corresponding author: Rasha Saeed, rashasalam2005@yahoo.com

Abstract

Pectoralis major (PM) rupture is a rare injury, commonly misdiagnosed, that affects mostly young male athletes aged 20–40 years. This type of injury is typically associated with weight lifting, especially bench pressing. In an occupational medicine setting, it is extremely rare and not much reported in the literature. We present the case of a 30-year-old trauma technician male who presented with right shoulder and chest pain following a popping sensation while pushing in full momentum a patient on a gurney accidentally set on break mode. PM rupture was suspected clinically. Magnetic resonance imaging confirmed the diagnosis and revealed a complete rupture of the sternal head of PM. Surgical reconstruction was performed to restore the anatomy and functionality of the shoulder girdle.

Categories: Emergency Medicine, Orthopedics, Occupational Health

Keywords: non-cardiac chest pain, work-related injury, occupational injuries, pectoralis major rupture, pectoralis majors injury

Introduction

The pectoralis major (PM), a fan-shaped multi-pennate muscle, is the largest muscle of the anterior chest and has a clavicular head originating from the medial clavicle and a sternocostal head originating from the sternum. Both heads are inserted at the proximal humerus. The primary functions are flexion, adduction, and internal rotation of the humerus [1]. Injuries of this muscle are rare and occur in individuals involved in recreational and physical activities [2]. A high degree of clinical suspicion is needed to avoid a misdiagnosis of this rare injury. We present the case of a 30-year-old trauma technician at a level-one trauma center who suffered an injury while working.

Case Presentation

A 30-year-old right-hand dominant male, working as a trauma technician in a level I trauma center, presented with sudden right shoulder and chest pain and a “pop” sensation after pushing with extended arms in full momentum a patient weighing around 90 kg on a gurney with the brake engaged. The pain was described as a sharp, tearing sensation, rated 6/10 when the injury occurred. He denied a history of smoking, or being on any medication including anabolic steroids, and had no family history of a similar injury.

On physical examination, a right anterior-medial upper arm bruise was noticed, as well as right upper chest wall deformity with loss of lateral margin of the PM muscle, with dropped nipple sign associated with significant pain on resisted arm adduction and modest pain with passive arm abduction. Weakness in adduction and internal rotation of the shoulder was also noted and recorded. Neurovascular examination was intact (Figure 1).

How to cite this article

Saeed R, Hardy S E, Khan A (March 05, 2024) Pectoralis Major Tendon Rupture in an Occupational Medicine Setting: A Case Report. Cureus 16(3): e55569. DOI 10.7759/cureus.55569

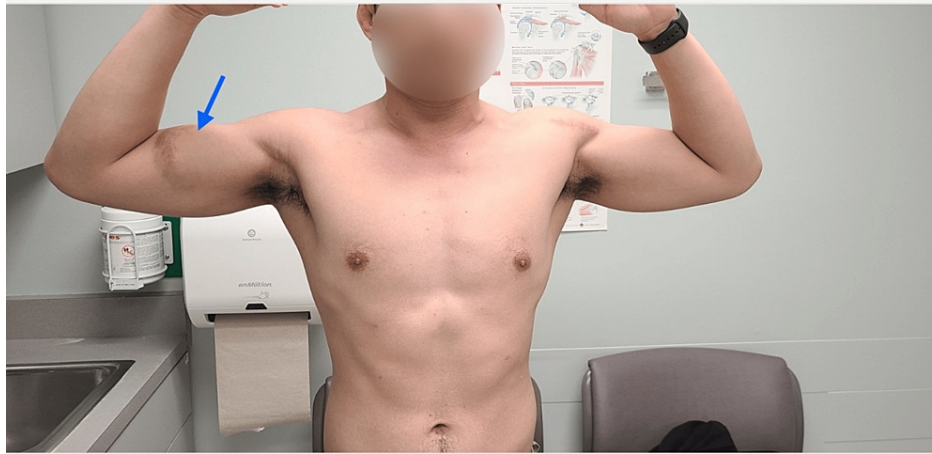

FIGURE 1: Preoperative physical examination is remarkable for right upper limb ecchymosis and the right chest edema, secondary to the ruptured pectoralis major.

An X-ray of the right shoulder was performed to rule out proximal humerus fracture and shoulder dislocation, which was found to be normal (Figure 2).

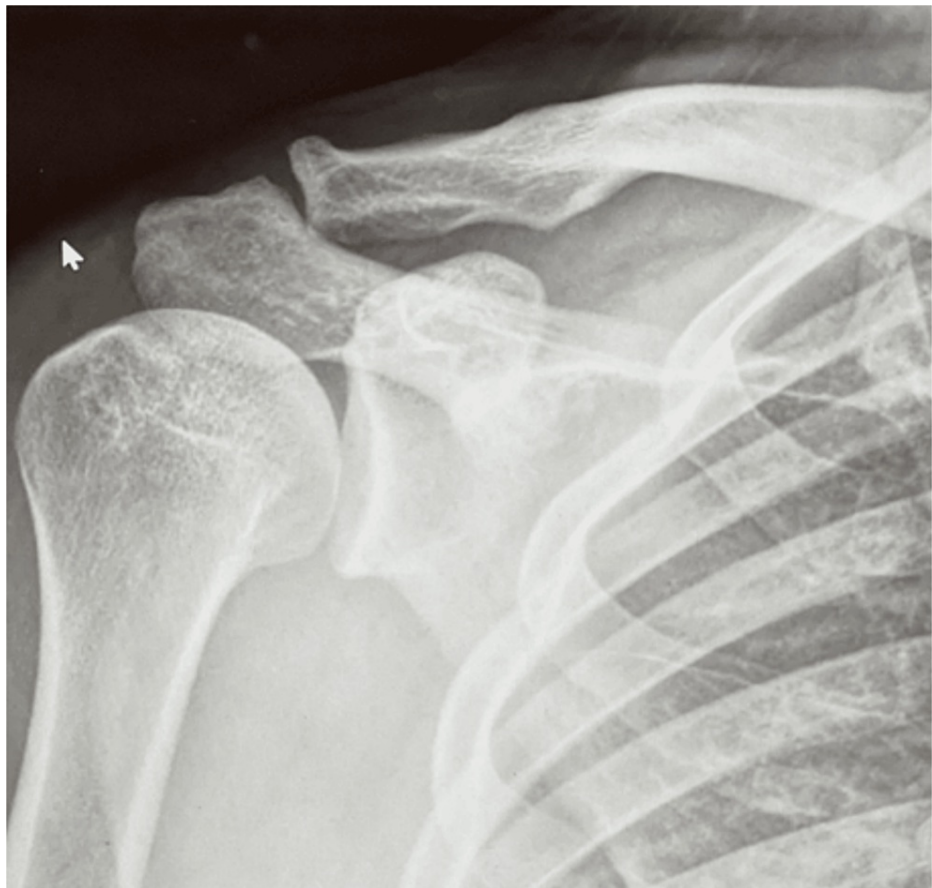

FIGURE 2: Right shoulder X-ray.

No fracture or dislocation is noticed.

An urgent magnetic resonance imaging (MRI) scan without contrast revealed the full thickness of sternal PM rupture. PM muscle retraction was also evident. No biceps tendon or rotator cuff tear was noted, and no fracture was noticed (Figure 3).

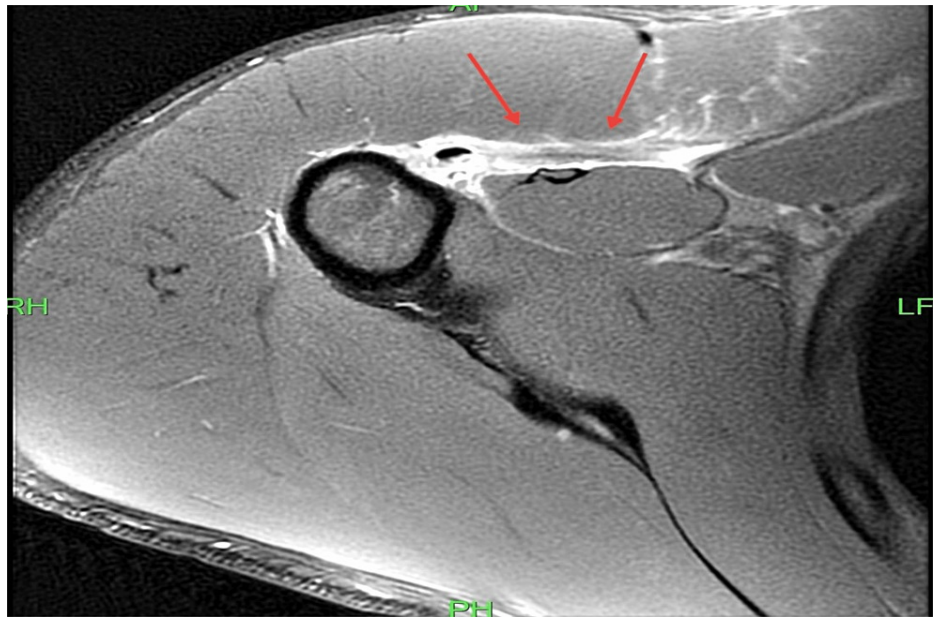

FIGURE 3: Right shoulder magnetic resonance imaging.

Pectoralis major sternal head tendon rupture with fluid collection (red arrow).

RH: right head; LF: left foot; PH: posterior head

Surgical repair of the PM tendon was performed. Taking into consideration that this heavy laborer needed to return to his occupation, surgical management was performed at nine weeks post-injury. Intraoperatively, a retracted torn sternal head was noted, approximately 5 cm away from the anatomic attachment. Postoperatively, the shoulder was stabilized with a sling for four weeks, followed by physical therapy rehabilitation in two phases, passive range of motion for six weeks, followed by active muscle strengthening for six weeks (Figure 4).

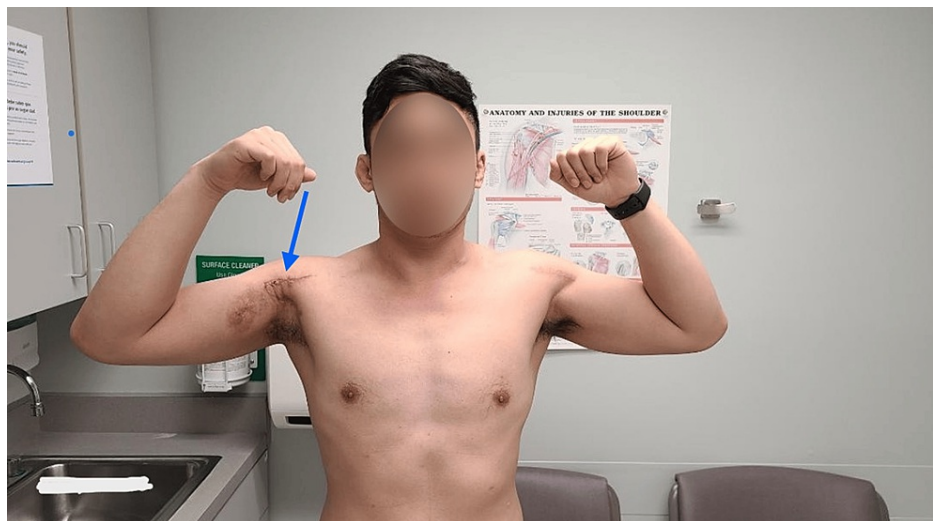

FIGURE 4: Right incision scar eight weeks postoperatively (blue arrow).

Discussion

PM rupture is a rare injury that was first described by Patisser in 1822 [3]. It is more common in males 20-40 years of age. It occurs mainly in sports such as weight lifting, specifically in bench pressing, contact sports, and gymnastics [4]. Altercation and seatbelt blunt trauma have also been reported [5]. PM rupture in occupational settings is less common and can occur due to heavy labor, falls, and direct trauma. Anabolic steroids and levofloxacin fluoroquinolone antibiotics increase the risk of PM tendon rupture [6,7].

Anatomy/physiology

PM muscle is the largest muscle of the anterior chest. It is fan-shaped and consists of two segments, clavicular and sternal heads, that join together and attach to the intertubercular sulcus of the humerus. It is innervated by lateral pectoral (C5-C7) and medial pectoral nerves (C8-T1), which stem from the brachial plexus. PM function is flexion, adduction, and internal rotation of the arm. It causes flexion of the extended arm (clavicular head) and extension of the flexed arm (sternal head) [8]. In most cases, PM rupture occurs when a force is applied to the PM muscle while in eccentric contraction.

Differential diagnosis

Proximal humerus fracture, shoulder dislocation, biceps long tendon tear, rotator cuff tendon tear, and medial pectoral nerve entrapment need to be considered in similar presentations of PM injury [9].

Imaging

X-ray has a limited role in detecting PM injury. It helps in detecting bone avulsion and shoulder dislocation. Ultrasound has proven to be an effective and relatively inexpensive way to identify and even locate a PM rupture. It has been recommended as a means of avoiding delay in surgery when PM rupture is suspected. MRI, on the other hand, is the modality of choice in most cases of suspected PM tendon rupture. It also helps in the treatment of choice when the tear is partial versus complete and acute versus chronic. T2-weighted axial imaging seems to be most effective, especially in the acute and subacute settings, with T1-weighted imaging helpful in the case of chronic rupture [10].

Treatment

Surgical repair is preferred to restore function in acute injuries and in patients with highly physically demanding jobs in addition to cosmetic purposes. Non-surgical treatment, which includes physical therapy and pain management, can be reserved for elderly, low-demand, and less active patients with medical comorbidities, as well as patient preferences [11]. Surgical treatment, preferably performed within the first eight weeks after the injury, has a significantly better outcome than conservative treatment or delayed repair [12,13].

Conclusions

PM rupture is an uncommon sport-related injury and a rare work-related injury encountered in occupational medicine practice. Regardless of the cause, early recognition and surgical anatomic repair yield the best outcomes. Surgical repair within eight weeks from the injury followed by physical therapy provides optimal outcomes for workers with PM rupture to return to their pre-injury occupational activities.

Additional Information

Author Contributions

All authors have reviewed the final version to be published and agreed to be accountable for all aspects of the work.

Concept and design: Rasha Saeed, Scott E. Hardy, Alya Khan

Acquisition, analysis, or interpretation of data: Rasha Saeed, Scott E. Hardy, Alya Khan

Drafting of the manuscript: Rasha Saeed, Scott E. Hardy, Alya Khan

Critical review of the manuscript for important intellectual content: Rasha Saeed, Scott E. Hardy, Alya Khan

Supervision: Rasha Saeed, Scott E. Hardy, Alya Khan

Disclosures

Human subjects: Consent was obtained or waived by all participants in this study. **Conflicts of interest:** In compliance with the ICMJE uniform disclosure form, all authors declare the following: **Payment/services info:** All authors have declared that no financial support was received from any organization for the submitted work. **Financial relationships:** All authors have declared that they have no financial relationships at present or within the previous three years with any organizations that might have an interest in the submitted work. **Other relationships:** All authors have declared that there are no other relationships or activities that could appear to have influenced the submitted work.

Acknowledgements

We would like to thank Dr. Navid Ghalambor (Orthopedic Surgeon).

References

1. Qylafi K, Alkhalfan Y: Pectoralis major rupture: a case report. *Cureus*. 2022, 14:e29512. [10.7759/cureus.29512](https://doi.org/10.7759/cureus.29512)
2. da Silva LG, Ferrer RM, de Souza JR Jr, Gracitelli ME, Secchi LL: Rehabilitation after surgical treatment of pectoralis major rupture in a CrossFit® practitioner: a case report. *Int J Sports Phys Ther*. 2022, 17:724-31. [10.26603/001c.35720](https://doi.org/10.26603/001c.35720)
3. Pedrazzini A, Banchi M, Bertoni N, et al.: Pectoralis major tendon rupture in a weight lifter: a rare case . *Acta Biomed*. 2017, 88:86-90. [10.23750/abm.v88i1.6177](https://doi.org/10.23750/abm.v88i1.6177)
4. Vaughan A, Luthringer T, Abboud J: Traumatic anterior shoulder dislocation with concomitant pectoralis rupture and Bankart lesion. *JSES Rev Rep Tech*. 2023, 3:88-93. [10.1016/j.xrrt.2022.09.002](https://doi.org/10.1016/j.xrrt.2022.09.002)
5. Provencher MT, Handfield K, Boniquit NT, Reiff SN, Sekiya JK, Romeo AA: Injuries to the pectoralis major muscle: diagnosis and management. *Am J Sports Med*. 2010, 38:1693-705. [10.1177/0363546509348051](https://doi.org/10.1177/0363546509348051)
6. Stefanou N, Karamanis N, Bompou E, Vasdeki D, Mellos T, Dailiana ZH: Pectoralis major rupture in body builders: a case series including anabolic steroid use. *BMC Musculoskelet Disord*. 2023, 24:264. [10.1186/s12891-023-06382-1](https://doi.org/10.1186/s12891-023-06382-1)
7. Baik S, Lau J, Huser V, McDonald CJ: Association between tendon ruptures and use of fluoroquinolone, and other oral antibiotics: a 10-year retrospective study of 1 million US senior Medicare beneficiaries. *BMJ Open*. 2020, 10:e034844. [10.1136/bmjopen-2019-034844](https://doi.org/10.1136/bmjopen-2019-034844)
8. Godoy IR, Rodrigues TC, Skaf AY, de Castro Pochini A, Yamada AF: Bilateral pectoralis major MRI in weightlifters: findings of the non-injured side versus age-matched asymptomatic athletes. *Skeletal Radiol*. 2022, 51:1829-36. [10.1007/s00256-022-04031-7](https://doi.org/10.1007/s00256-022-04031-7)
9. Saragaglia D, Barthomeuf C, Banihachemi JJ: Deciphering acute shoulder trauma with normal initial X-ray: contributions of ultrasonography and MRI. *Orthop Traumatol Surg Res*. 2021, 107:102965. [10.1016/j.otsr.2021.102965](https://doi.org/10.1016/j.otsr.2021.102965)
10. Kowalczyk M, Elmaraghy A: Pectoralis major rupture: evaluation and management. *J Am Acad Orthop Surg*. 2022, 30:e617-27. [10.5435/JAAOS-D-21-00541](https://doi.org/10.5435/JAAOS-D-21-00541)
11. Bak K, Cameron EA, Henderson IJ: Rupture of the pectoralis major: a meta-analysis of 112 cases . *Knee Surg Sports Traumatol Arthrosc*. 2000, 8:113-9. [10.1007/s001670050197](https://doi.org/10.1007/s001670050197)
12. Kircher J, Ziskoven C, Patzer T, Zaps D, Bittersohl B, Krauspe R: Surgical and nonsurgical treatment of total rupture of the pectoralis major muscle in athletes: update and critical appraisal. *Open Access J Sports Med*. 2010, 1:201-5. [10.2147/OAJSM.S9066](https://doi.org/10.2147/OAJSM.S9066)
13. Abbas MJ, Buckley P, Shah S, Okoroha KR: Simultaneous repair of bilateral pectoralis major tendons: a case report. *World J Orthop*. 2021, 12:802-10. [10.5312/wjo.v12.i10.802](https://doi.org/10.5312/wjo.v12.i10.802)