

Delayed Presentation of Pityriasis Rubra Pilaris in a Patient on Treatment With Ponatinib

Marissa M. Yaldo ¹, Hailey Olds ², Meredith Hengy ¹, Meena Moossavi ²

Review began 01/02/2024

Review ended 01/09/2024

Published 01/12/2024

© Copyright 2024

Yaldo et al. This is an open access article distributed under the terms of the Creative Commons Attribution License CC-BY 4.0., which permits unrestricted use, distribution, and reproduction in any medium, provided the original author and source are credited.

1. School of Medicine, Wayne State University, Detroit, USA 2. Department of Dermatology, Wayne State University School of Medicine, Detroit, USA

Corresponding author: Marissa M. Yaldo, hk8160@wayne.edu

Abstract

Pityriasis rubra pilaris (PRP) is a rare dermatologic condition whose etiology is largely unknown. However, some medications, including ponatinib, have been implicated. Our case features an 80-year-old patient who developed PRP after two-and-a-half years of ponatinib use. We present this case due to the rare presentation of ponatinib-induced PRP as well as its significantly delayed presentation.

Categories: Dermatology

Keywords: delayed presentation, adverse drug reactions, pityriasis rubra pilaris, ponatinib, chronic myeloid leukemia

Introduction

Pityriasis rubra pilaris (PRP) is a rare condition that causes inflammation, scaling, and thickening of the skin [1]. The etiology of PRP is largely unknown. Some cases are known to be familial, following mainly an autosomal dominant inheritance pattern with a gain of function mutation in the CARD14 gene. However, the majority of PRP cases are sporadic and have been associated with infections, UV exposure, trauma, and autoimmune conditions such as myositis and celiac disease. In rare cases, medications such as imatinib and ponatinib have been implicated [1]. There have been 12 reported cases of ponatinib-induced PRP to date, and here we present the thirteenth case with a significantly delayed presentation [2,3].

Case Presentation

An 80-year-old patient presented with a one-month history of a rash on his bilateral upper and lower extremities. He denied pruritus, pain, and tenderness. He also denied any trigger and noted the rash was resolving at the time of his visit. The only attempted treatment was ammonium lactate cream. He denied any new personal care products or medications. Of note, the patient was actively being treated for chronic myeloid leukemia (CML) with ponatinib, which was started about two-and-a-half years prior. Prior to this, his CML was treated with dasatinib, bosutinib, and hydroxyurea. Physical exam revealed well-defined, red-orange plaques on the bilateral upper and lower extremities (Figure 1) with an overlying scale around the elbows (Figure 2) as well as post-inflammatory cutis laxa. There was also involvement of the back and abdomen. Islands of sparing were present. His palms, chest, scalp, and nails were largely uninvolved.

How to cite this article

Yaldo M M, Olds H, Hengy M, et al. (January 12, 2024) Delayed Presentation of Pityriasis Rubra Pilaris in a Patient on Treatment With Ponatinib. Cureus 16(1): e52155. DOI 10.7759/cureus.52155



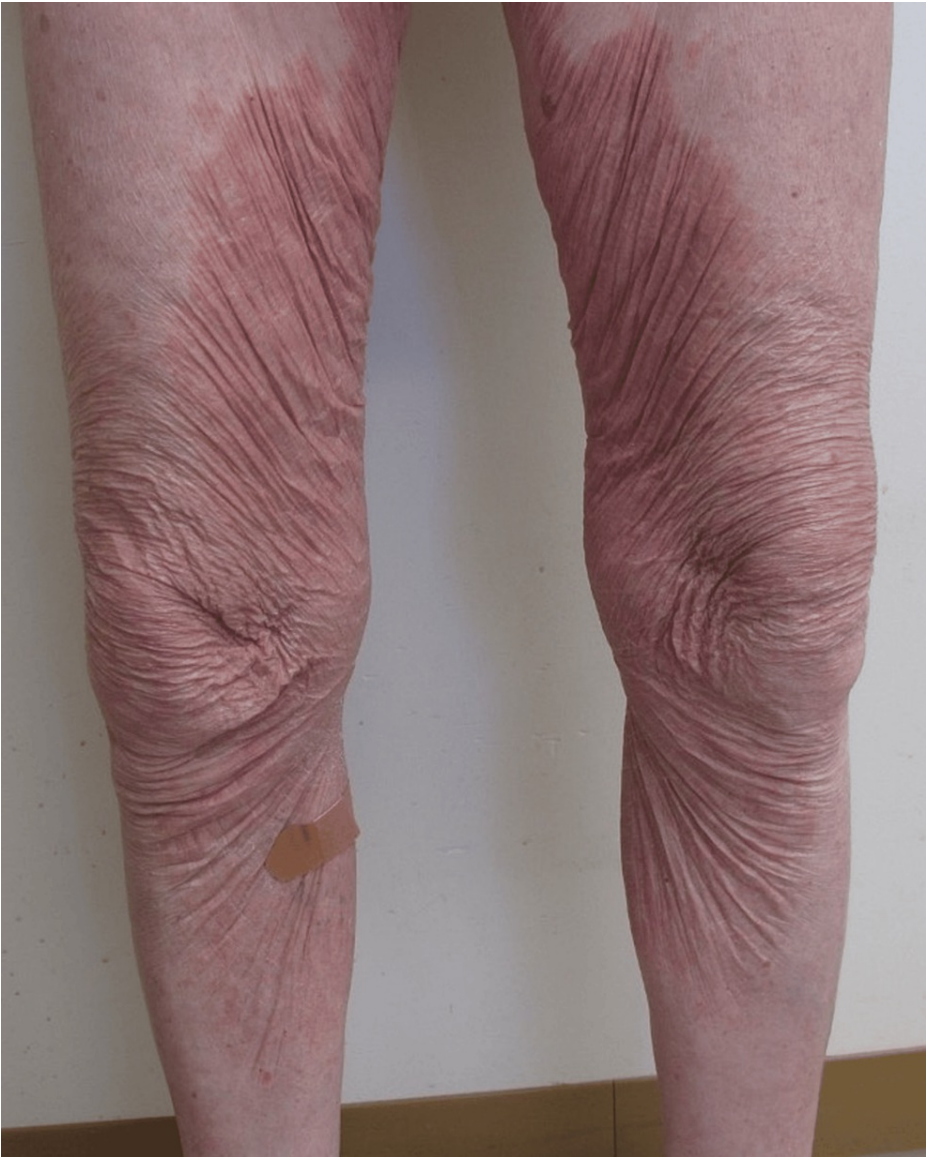

FIGURE 1: Appearance of red-orange, well-defined plaques of bilateral lower extremities as well as significant postinflammatory cutis laxa of the skin



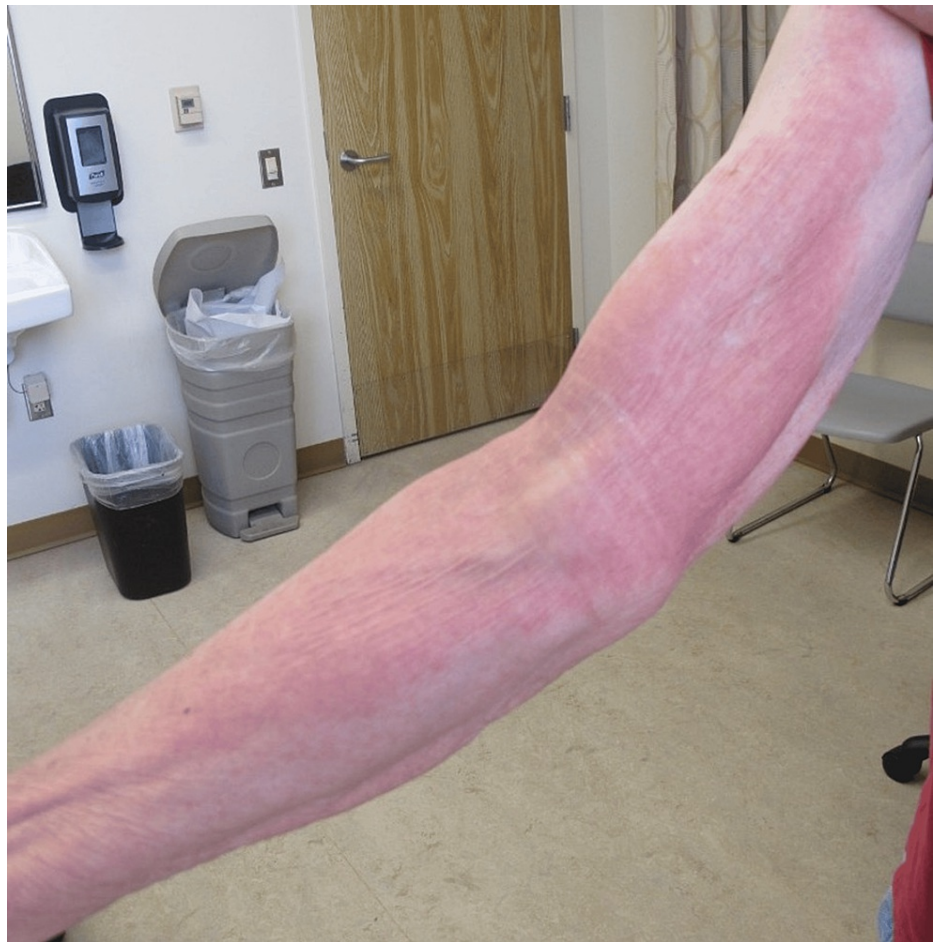

FIGURE 2: Appearance of well-defined erythematous coalescing plaques on the right upper extremity.

A punch biopsy was obtained from the forearm and lower leg. Histopathological findings revealed irregular acanthosis (arrow 1), alternating parakeratosis (arrow 2) with orthokeratosis (arrow 3) vertically and horizontally, follicular plugging (arrow 4), and scant lymphocytic infiltrate (arrow 5), as can be seen in Figure 3. With these findings, as well as a careful drug history, a diagnosis of PRP was made. Differential diagnoses included drug-induced erythema, morbilliform eruption, atopic dermatitis, and psoriasis. However, these were excluded given the histopathologic correlation and drug history. Though the rash was asymptomatic, the patient wanted to treat its appearance. Therefore, triamcinolone 0.1% ointment twice daily was initiated. Ponatinib was continued for his CML treatment. The patient's rash slowly improved after a few months of topical steroid therapy.

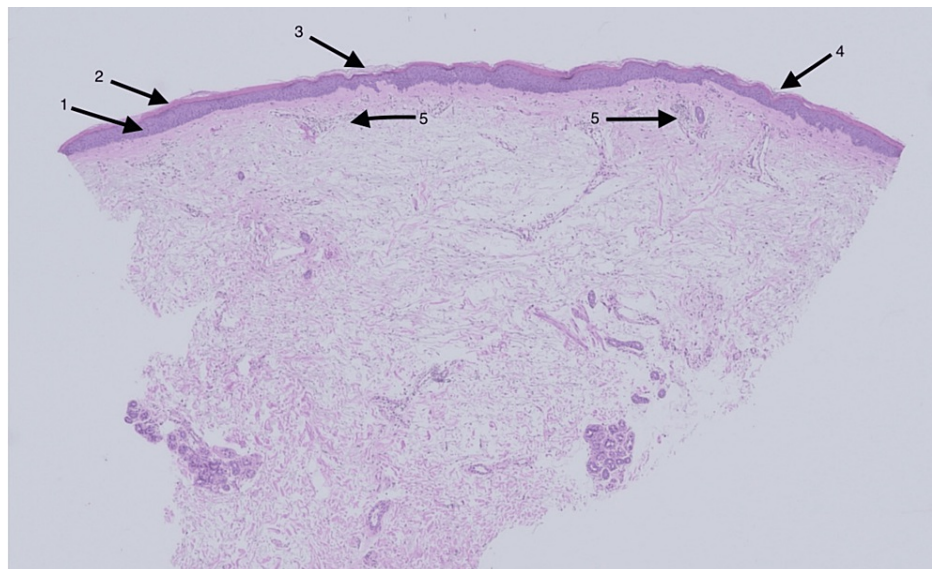

FIGURE 3: Punch biopsy stained with hematoxylin-eosin at 4x magnification, demonstrating alternating parakeratosis and orthokeratosis vertically and horizontally, acanthosis, follicular plugging, and scant perivascular lymphohistiocytic infiltrate

Arrow 1: irregular acanthosis; Arrow 2: alternating parakeratosis; Arrow 3: orthokeratosis (arrow 3); Arrow 4: follicular plugging; Arrow 5: scant lymphocytic infiltrate

Discussion

Ponatinib is an oral tyrosine kinase inhibitor that blocks BCR-ABL1 to treat refractory CML or Philadelphia chromosome-positive acute lymphoblastic leukemia (Ph(+) ALL) [4]. Ponatinib can also block the activity of other kinases such as fibroblast growth factor, platelet-derived growth factor, vascular endothelial growth factor, KIT, FMS like tyrosine kinase 3, and SRC families. Further, ponatinib's diverse spectrum of targets may inadvertently involve the skin [5] and, accordingly, a common side effect of treatment is a rash. According to the phase 2 Ponatinib Ph(+) ALL and CML Evaluation (PACE) trial, 47% of CML patients treated with ponatinib developed a rash [4]. Rashes caused by tyrosine-kinase inhibitors have been described as maculopapular, lichenoid, psoriasiform, and dyschromic [6]. Rarely, a PRP-like eruption occurs, and underlying conditions, such as hepatitis C infection, type I diabetes, and malignancies, may put individuals at an increased risk for the development of PRP [7]. The mean onset time of the PRP-like reaction from starting ponatinib is five weeks, but here, we present a unique case of delayed presentation that began about two-and-a-half years after initiating ponatinib [6].

Several studies indicate a delay in the correct diagnosis of PRP, so it is highly important to understand its presentation in order to make a timely diagnosis and initiate proper treatment [8,9]. In adults, there are two main subtypes of PRP: type I, which is characterized by classic red-orange plaques with islands of sparing, perifollicular keratotic papules, and palmoplantar keratoderma, and type II, which is characterized by areas of eczematous dermatitis, scale on the legs, and keratoderma with a coarse scale [1]. Most cases of ponatinib-induced PRP are classified as type II, and, accordingly, our patient's presentation is more consistent with type II [10]. In most cases of tyrosine kinase inhibitor-induced PRP, there is an absence of the classic palmoplantar keratoderma, which aligns with this patient's presentation [6]. Of note, there are additional subtypes of PRP, including type III, type IV, and type V, which all primarily occur in children [11]. The latest addition to the categorization of PRP is type VI, which is related to human immunodeficiency virus infection and is associated with a poor prognosis [12].

Symptoms such as pruritus and pain as well as skin appearance can be treated with topical steroids or retinoids, and most patients are able to continue ponatinib therapy for the necessary treatment of their leukemia. Oral corticosteroids, retinoids, and biologics have also been successfully used for more generalized cases [1]. Interleukin-23, interleukin-17, and tumor necrosis factor inhibitors have demonstrated superior efficacy in rash clearance [8]. However, overall time to resolution is variable [1]. Traditionally, complete resolution may take anywhere from two to three years [13], but recent studies demonstrate persistence well beyond this timeframe [9].

Conclusions

Due to the varied etiology of PRP, it is important to gather a detailed medical history when making the diagnosis. Pertinent medical history should include a history of trauma, recent or chronic infections, family history, and personal history of autoimmune conditions. A detailed medication reconciliation should also be performed, paying special attention to drugs such as imatinib and ponatinib. Clinicians should consider the possibility of PRP in patients who are taking ponatinib, even if it has been several months or years since initiating the drug. A biopsy may be useful to confirm the diagnosis. Finally, ponatinib and imatinib are usually essential components of leukemia treatment regimens and should not be discontinued, as most cases of PRP do not cause significant morbidity and mortality.

Additional Information

Author Contributions

All authors have reviewed the final version to be published and agreed to be accountable for all aspects of the work.

Concept and design: Marissa M. Yaldo, Hailey Olds, Meredith Hengy, Meena Moossavi

Acquisition, analysis, or interpretation of data: Marissa M. Yaldo, Hailey Olds, Meredith Hengy, Meena Moossavi

Drafting of the manuscript: Marissa M. Yaldo, Hailey Olds, Meredith Hengy, Meena Moossavi

Critical review of the manuscript for important intellectual content: Marissa M. Yaldo, Hailey Olds, Meredith Hengy, Meena Moossavi

Supervision: Hailey Olds, Meena Moossavi

Disclosures

Human subjects: Consent was obtained or waived by all participants in this study. **Conflicts of interest:** In compliance with the ICMJE uniform disclosure form, all authors declare the following: **Payment/services info:** All authors have declared that no financial support was received from any organization for the submitted work. **Financial relationships:** All authors have declared that they have no financial relationships at present or within the previous three years with any organizations that might have an interest in the submitted work. **Other relationships:** All authors have declared that there are no other relationships or activities that could appear to have influenced the submitted work.

References

1. Wood GS, Reizner GT: Other papulosquamous disorders. *Dermatology*. 4th Edn. Cerroni L (ed): Elsevier Health Sciences, Amsterdam, Netherlands; 2018. 161-74.
2. Weber I, Gloss C, Castillo B, Smith E: Ponatinib-associated cutaneous eruptions—a case series and review of clinicopathologic findings. *Am J Dermatopathol*. 2023, 45:64-8. [10.1097/DAD.0000000000002344](https://doi.org/10.1097/DAD.0000000000002344)
3. Krygier J, Leemans G, Forsyth R, de Becker A, Gutermuth J, Grosber M: A new case of pityriasis rubra pilaris-like eruption associated with ponatinib, a tyrosine kinase inhibitor [Article in French]. *Ann Dermatol Venereol*. 2018, 145:665-70. [10.1016/j.annder.2018.04.009](https://doi.org/10.1016/j.annder.2018.04.009)
4. Cortes JE, Kim DW, Pinilla-Ibarz J, et al.: Ponatinib efficacy and safety in Philadelphia chromosome-positive leukemia: final 5-year results of the phase 2 PACE trial. *Blood*. 2018, 132:393-404. [10.1182/blood-2016-09-739086](https://doi.org/10.1182/blood-2016-09-739086)
5. Eber AE, Rosen A, Oberlin KE, Giubellino A, Romanelli P: Ichthyosiform pityriasis rubra pilaris-like eruption secondary to ponatinib therapy: case report and literature review. *Drug Saf Case Rep*. 2017, 4:19. [10.1007/s40800-017-0055-y](https://doi.org/10.1007/s40800-017-0055-y)
6. Mongereau M, Hillion B, Fouillard L, Boivin JF, Gaudron S: Pityriasis rubra pilaris-like reaction induced by a tyrosine kinase inhibitor, the ponatinib. *Am J Dermatopathol*. 2021, 43:394-5. [10.1097/DAD.0000000000001822](https://doi.org/10.1097/DAD.0000000000001822)
7. Mufti A, Lytvyn Y, Maliyar K, Sachdeva M, Yeung J: Drugs associated with development of pityriasis rubra pilaris: a systematic review. *J Am Acad Dermatol*. 2021, 84:1071-81. [10.1016/j.jaad.2020.07.052](https://doi.org/10.1016/j.jaad.2020.07.052)
8. Ji-Xu A, Lei DK, Maloney NJ, Worswick S: Clinical course, diagnostic patterns, and treatment outcomes in patients with pityriasis rubra pilaris. *J Am Acad Dermatol*. 2022, 87:1450-1. [10.1016/j.jaad.2022.07.039](https://doi.org/10.1016/j.jaad.2022.07.039)
9. Ross NA, Chung HJ, Li Q, Andrews JP, Keller MS, Uitto J: Epidemiologic, clinicopathologic, diagnostic, and management challenges of pityriasis rubra pilaris. A case series of 100 patients. *JAMA Dermatol*. 2016, 152:670-5. [10.1001/jamadermatol.2016.0091](https://doi.org/10.1001/jamadermatol.2016.0091)
10. Kamat D, Chatterjee D, Mahajan R: Ponatinib-induced atypical pityriasis rubra pilaris-like rash. *Indian J Dermatol Venereol Leprol*. 2020, 86:688-90. [10.4103/ijdv.IJDVL_918_19](https://doi.org/10.4103/ijdv.IJDVL_918_19)
11. Klein A, Landthaler M, Karrer S: Pityriasis rubra pilaris: a review of diagnosis and treatment. *Am J Clin Dermatol*. 2010, 11:157-70. [10.2165/11530070-000000000-00000](https://doi.org/10.2165/11530070-000000000-00000)
12. Miralles ES, Núñez M, De Las Heras ME, Pérez B, Moreno R, Ledo A: Pityriasis rubra pilaris and human immunodeficiency virus infection. *Br J Dermatol*. 1995, 133:990-3. [10.1111/j.1365-2133.1995.tb06939.x](https://doi.org/10.1111/j.1365-2133.1995.tb06939.x)
13. Griffiths WA: Pityriasis rubra pilaris. *Clin Exp Dermatol*. 1980, 5:105-12. [10.1111/j.1365-2230.1980.tb01676.x](https://doi.org/10.1111/j.1365-2230.1980.tb01676.x)