

# Endoscopic Mucosal Resection of Pancreatic Rest Presenting as a Sub-epithelial Nodule in the Gastric Antrum

Review began 12/02/2023

Review ended 12/13/2023

Published 12/18/2023

© Copyright 2023

Bahirwani et al. This is an open access article distributed under the terms of the Creative Commons Attribution License CC-BY 4.0., which permits unrestricted use, distribution, and reproduction in any medium, provided the original author and source are credited.

Janak Bahirwani <sup>1</sup>, Rodrigo Duarte-Chavez <sup>1</sup>, Lisa Stoll <sup>2</sup>, Ayaz Matin <sup>1</sup>

<sup>1</sup>. Gastroenterology, St. Luke's University Health Network, Bethlehem, USA <sup>2</sup>. Pathology, St. Luke's University Health Network, Bethlehem, USA

**Corresponding author:** Janak Bahirwani, janaktb@gmail.com

## Abstract

Pancreatic rest/ectopic pancreas is a rare condition. An 82-year-old male presented with abdominal pain and was found to have an antral nodule on esophagogastroduodenoscopy (EGD). An endoscopic ultrasound (EUS) was done and the nodule was resected. Histology showed ectopic pancreatic tissue with pancreatic intraepithelial neoplasia, PanIN-1 (low-grade dysplasia). This case highlights the importance of considering pancreatic rest as a differential in patients who present with a gastric sub-epithelial lesion and the associated finding of PanIN-1 highlights the importance of resecting such heterogeneous appearing lesions given the potential risk of progressing to pancreatic ductal adenocarcinoma (PDA).

**Categories:** Gastroenterology, Internal Medicine

**Keywords:** endoscopic ultrasound, pancreatic neoplasia, endoscopic mucosal resection, gastric nodule, pancreatic rest

## Introduction

Pancreatic rest, also known as heterotopic, ectopic, or aberrant pancreas, is the presence of ectopic pancreatic tissue outside the pancreatic parenchyma with a vascular and nerve supply separate from the normal pancreas. It can occur in all ages and has a prevalence of 0.55-13.7% in autopsies [1]. It is believed to arise during rotation of the foregut, when fragments of the pancreas become separated from the main body and are deposited at ectopic sites. It is predominantly found in the stomach, duodenum, and jejunum but case reports have described it being present in the esophagus, ileum, Meckel's diverticulum, gallbladder, liver, and omentum as well [2]. On endoscopic ultrasound (EUS), pancreatic rest appears hypoechoic (or has mixed echogenicity) and usually arises from the second, third, or fourth layer (muscularis mucosa, submucosa, and muscularis propria, respectively) [3]. This case report was previously presented as an abstract at the American College of Gastroenterology, San Antonio, Texas, October 25-30, 2019, and the Pennsylvania Society of Gastroenterology, Pocono Manor, PA, October 11-13, 2019.

## Case Presentation

An 82-year-old male with a past medical history of hypertension, gastroesophageal reflux disease, and coronary artery disease presented to the gastroenterology clinic with episodic abdominal pain that did not improve despite being on proton pump inhibitor (PPI) therapy. The pain was located in the epigastrium. He denied any symptoms of melena, weight loss, nausea/vomiting, or constipation/diarrhea. Physical examination revealed a soft, non-distended abdomen and mid-epigastric tenderness. Labs showed a normal complete blood count and comprehensive metabolic panel. His last esophagogastroduodenoscopy (EGD) was performed two years ago, and he was found to have an antral nodule. A repeat EGD was done and showed a sub-epithelial nodule in the gastric antrum measuring 7-8 mm that was unchanged from before (Figure 1a). The nodule was mobile. The patient was then scheduled for an EUS, which showed an intramural sub-epithelial lesion in the antrum arising from the muscularis mucosa (Figure 2). The lesion was hypoechoic but had some heterogeneous areas. It measured approximately 8 mm × 3 mm. No high-risk features were present. Given the heterogeneous appearance and patient's symptoms, the area was resected using a Cook-Duette Multiband EMR (endoscopic mucosal resection) kit. Post resection, three clips were applied. The EUS also incidentally revealed a cystic dilation of the pancreatic duct in the head of the pancreas measuring 5 mm. This was likely a main duct intra-papillary mucinous neoplasm. Results from the resection sample demonstrated the presence of pancreatic acini and ductal cells suggestive of pancreatic rest with focal low-grade PanIN (PanIN-1) and clear margins as well as reactive gastropathy with focal intestinal metaplasia (Figure 3 and Figure 4). He continued PPI therapy with the resolution of abdominal pain. A repeat EGD was done in one year that showed scarring in the area of the previous EMR and no evidence of recurrent nodules (Figure 1b).

### How to cite this article

Bahirwani J, Duarte-Chavez R, Stoll L, et al. (December 18, 2023) Endoscopic Mucosal Resection of Pancreatic Rest Presenting as a Sub-epithelial Nodule in the Gastric Antrum. Cureus 15(12): e50713. DOI 10.7759/cureus.50713

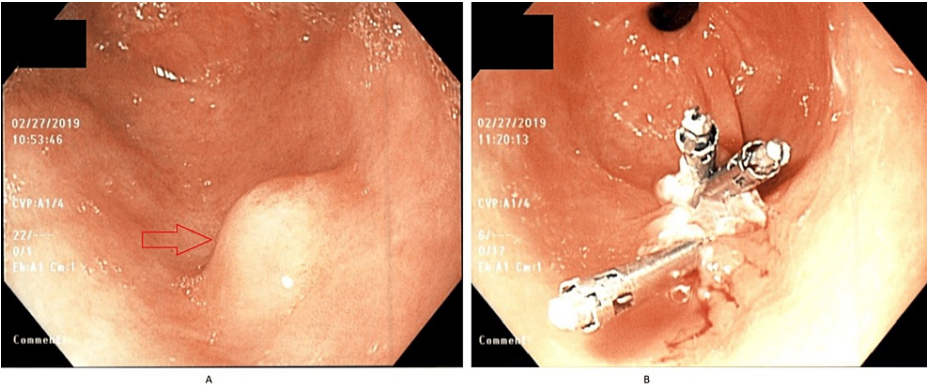

**FIGURE 1: (a) EGD showing sub-epithelial lesion in the antrum (red arrow). (b) Follow-up EGD showing scarring in the area of EMR resection**

EGD, esophagogastroduodenoscopy; EMR, endoscopic mucosal resection

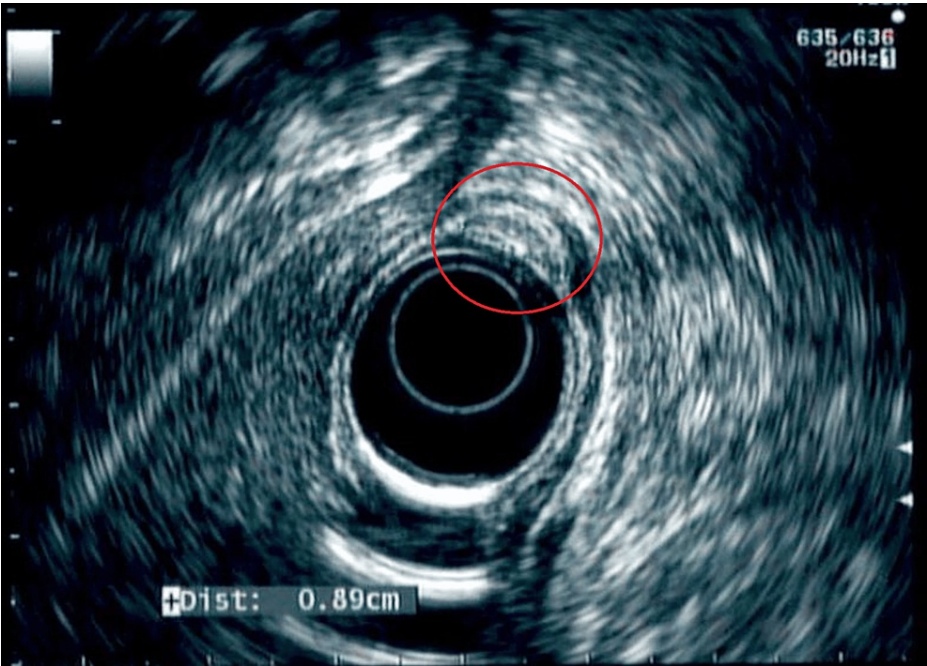

**FIGURE 2: EUS showing nodule arising from muscularis mucosa, hypoechoic with heterogeneous areas (red circle)**

EUS, endoscopic ultrasound

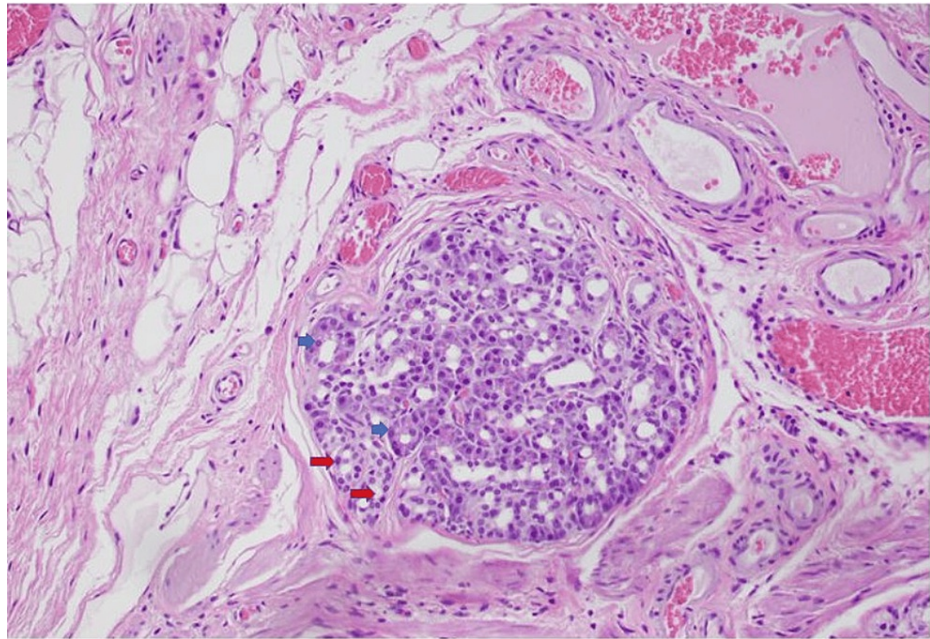

**FIGURE 3: Pancreatic heterotopia within stomach wall (center) with surrounding muscularis layer. The pancreatic heterotopia shows the pancreatic acini (blue arrow) with associated duct (red arrow)**

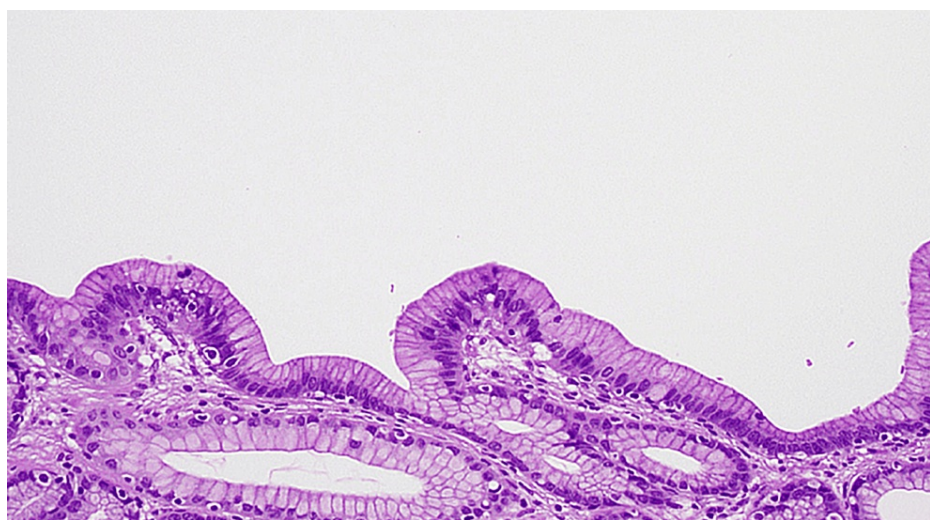

**FIGURE 4: PanIN-1 with apical mucin**

PanIN-1, low-grade pancreatic intraepithelial neoplasia

## Discussion

It is important to consider pancreatic rest as a differential for an intramural gastric sub-epithelial lesion. An EUS is an important modality to characterize gastric sub-epithelial lesions. It can determine the echogenicity, the layer of origin, and give us tissue for sampling. The differential diagnosis of the most common intramural gastric sub-epithelial lesions is listed in the flow chart below (Figure 5). These are categorized based on their findings on EUS.



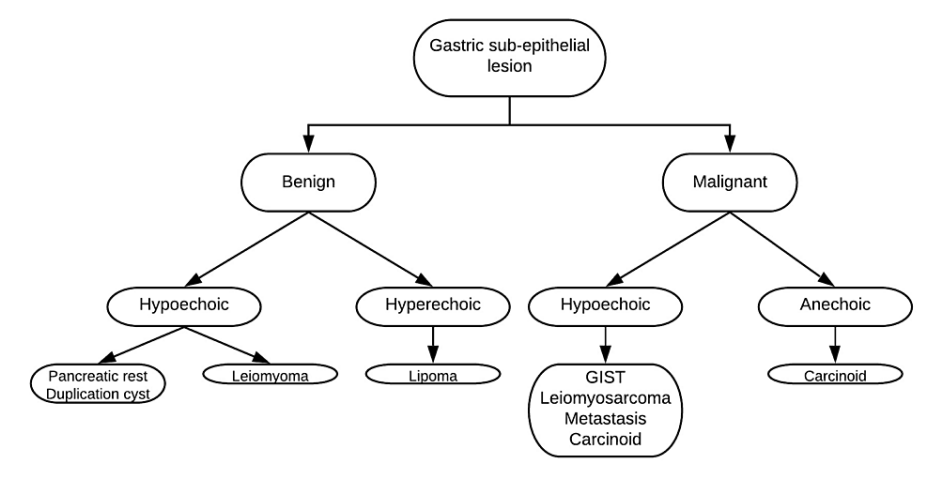

**FIGURE 5: Classification of gastric sub-epithelial nodule**

This figure is a creation by the authors.

Malignant features of an intramural lesion on EUS are a size greater than 3 cm, echogenic foci greater than 3 mm, cystic areas within the lesion, irregular borders, and the presence of lymph nodes [4]. Our patient’s lesion was predominantly hypoechoic but had some heterogeneous appearance and was arising from the muscularis mucosa. The presence of acini within the ectopic pancreatic tissue is known to give it a heterogeneous appearance. Even though our patient did not have any of these malignant features, given the heterogeneous appearance of the nodule and given his abdominal pain, a decision was made to resect the lesion using an EMR kit. EMR has shown to be superior compared to EUS with fine needle aspiration (FNA) in terms of diagnostic yield for gastric sub-epithelial lesions [5].

Pancreatic rest can be located virtually anywhere within the gastrointestinal tract, though they are more commonly found in the stomach. Specifically, they are most commonly located in the distal stomach along the greater curvature of the antrum. Although usually asymptomatic, the most commonly reported symptom is epigastric abdominal pain, occurring in as many as 75% of symptomatic cases. Reported complications of pancreatic rest in the stomach include acute or chronic pancreatitis, necrosis, pseudocyst, gastric outlet obstruction, and rarely carcinoma [6-8].

An important finding in our patient’s histology was the presence of PanIN-1. PanIN-1 is the presence of low-grade dysplasia that can progress to PanIN-3, high-grade dysplasia. Ultimately, there is a risk of development of pancreatic ductal adenocarcinoma (PDA) [9]. It is interesting to note that the genetic abnormalities found in PDA are also found in PanIN. These include mutations in K-ras, overexpression of cyclin D, accumulation of p53, and loss of expression of p16 [10]. This means that patients with pancreatic rest are at a higher risk of developing PDA in the ectopic tissue as well as in their native pancreas. Even though we resected our patient’s lesion, it is important to monitor him for the development of PDA in the future.

Conclusions

The case report highlights the importance of considering pancreatic rest as a potential differential diagnosis for a gastric sub-epithelial lesion, particularly when patients present with abdominal pain. Resection of nodules with heterogeneous appearances should be considered, as demonstrated in this case, where seemingly benign nodules unexpectedly revealed pancreatic intraepithelial neoplasia. The case contributes to our understanding of pancreatic rest and the identification of PanIN-1 within ectopic pancreatic tissue emphasizes the need for long-term surveillance despite complete resection.

Additional Information

Author Contributions

All authors have reviewed the final version to be published and agreed to be accountable for all aspects of the work.

Concept and design: Janak Bahirwani, Ayaz Matin

Acquisition, analysis, or interpretation of data: Janak Bahirwani, Lisa Stoll, Rodrigo Duarte-Chavez

**Drafting of the manuscript:** Janak Bahirwani, Lisa Stoll, Ayaz Matin, Rodrigo Duarte-Chavez

**Critical review of the manuscript for important intellectual content:** Janak Bahirwani

**Supervision:** Lisa Stoll, Ayaz Matin, Rodrigo Duarte-Chavez

## Disclosures

**Human subjects:** Consent was obtained or waived by all participants in this study. **Conflicts of interest:** In compliance with the ICMJE uniform disclosure form, all authors declare the following: **Payment/services info:** All authors have declared that no financial support was received from any organization for the submitted work. **Financial relationships:** All authors have declared that they have no financial relationships at present or within the previous three years with any organizations that might have an interest in the submitted work. **Other relationships:** All authors have declared that there are no other relationships or activities that could appear to have influenced the submitted work.

## References

1. Masoodi I, Al-Lehibi A, Almohaimeed K, Hussain S: Pancreatic rest - an unusual cause of dyspepsia: a case report with literature review. *Saudi J Med Med Sci.* 2016, 4:225-8. [10.4103/1658-631X.188261](#)
2. Bromberg SH, Camilo Neto C, Borges AF, Franco MI, França LC, Yamaguchi N: Pancreatic heterotopias: clinicopathological analysis of 18 patients. *Rev Col Bras Cir.* 2010, 37:413-9. [10.1590/s0100-69912010000600007](#)
3. Humphris JL, Jones DB: Subepithelial mass lesions in the upper gastrointestinal tract. *J Gastroenterol Hepatol.* 2008, 23:556-66. [10.1111/j.1440-1746.2007.05232.x](#)
4. Pih GY, Kim DH: Endoscopic ultrasound-guided fine needle aspiration and biopsy in gastrointestinal subepithelial tumors. *Clin Endosc.* 2019, 52:314-20. [10.5946/ce.2019.100](#)
5. Salah W, Faigel DO: When to puncture, when not to puncture: submucosal tumors. *Endosc Ultrasound.* 2014, 3:98-108. [10.4103/2303-9027.131038](#)
6. Alavinejad P, Sina AH, Dehnavi D, Nayeibi M: Esophageal ulcer due to ectopic pancreatic tissue: a case report. *Middle East J Dig Dis.* 2020, 12:45-7. [10.15171/mejdd.2020.163](#)
7. Wawrzynski J, Leon L, Shah SA, Adrain A, Goldstein LJ, Feller E: Gastric heterotopic pancreas presenting as abdominal pain with acute and chronic pancreatitis in the resected specimen. *Case Rep Gastrointest Med.* 2019, 2019:2021712. [10.1155/2019/2021712](#)
8. Iwahashi S, Nishi M, Yoshimoto T, et al.: A case of gastric heterotopic pancreas with gastroduodenal invagination. *Surg Case Rep.* 2019, 5:110. [10.1186/s40792-019-0669-7](#)
9. Jun SY, Son D, Kim MJ, et al.: Heterotopic pancreas of the gastrointestinal tract and associated precursor and cancerous lesions: systematic pathologic studies of 165 cases. *Am J Surg Pathol.* 2017, 41:833-48. [10.1097/PAS.0000000000000850](#)
10. Zhang L, Sanderson SO, Lloyd RV, Smyrk TC: Pancreatic intraepithelial neoplasia in heterotopic pancreas: evidence for the progression model of pancreatic ductal adenocarcinoma. *Am J Surg Pathol.* 2007, 31:1191-5. [10.1097/PAS.0b013e31806841e1](#)