

# Calciophylaxis After Kidney Transplant

Michael P. Ryan<sup>1</sup>, Lindy S. Ross<sup>1</sup>

1. Dermatology, University of Texas Medical Branch, Galveston, USA

✉ **Corresponding author:** Michael P. Ryan, mikeryan395@gmail.com

Disclosures can be found in Additional Information at the end of the article

---

## Abstract

Calciophylaxis is an uncommon disease that presents with painful ulceration and necrosis of the skin secondary to small vessel calcification and microvascular occlusion. Calciophylaxis carries a poor prognosis as the nonhealing wounds provide a port of entry for pathogens, predisposing these patients to infection and sepsis. Ulcers caused by calciophylaxis are most commonly seen in patients with end-stage renal disease (ESRD) but can also present in patients with normal electrolytes and kidney function. We report a case of a 42-year-old woman with a 10-year history of ESRD who developed rapidly progressing calciophylaxis in her legs and hand, starting three months after successful kidney transplantation. The relationship between kidney transplantation and calciophylaxis remains unclear. There are a handful of cases in which calciophylaxis has been treated by successful kidney transplant, however, other cases have been reported in which calciophylaxis developed after kidney transplantation.

---

**Categories:** Dermatology, Nephrology, Transplantation

**Keywords:** calciophylaxis, kidney transplant, dermatology, wound, renal disease, end stage renal disease, ulceration, ulcer

## Introduction

Calciophylaxis, also known as calcific uremic arteriolopathy, is a rare disease consisting of painful, nonhealing cutaneous ulcers, and is most frequently seen in patients with end-stage renal disease (ESRD). In calciophylaxis, calcium deposits within the tunica media of small arterioles, and subsequent thrombosis of these vessels leads to tissue necrosis. The calcification of arterioles can be caused by dysregulation of calcium, phosphate, or parathyroid hormone, which are often abnormal in patients with kidney disease [1]. Calcification alone typically is not enough to create an ulcer; a thrombotic event is often necessary for skin necrosis and ulcer formation. Up to 38% and 43% of patients have been found to be protein C and protein S deficient, respectively [2], and up to 86% of biopsies of calciophylaxis show evidence of thrombosis of dermal arterioles [3].

Despite the predominance of cases in patients with ESRD, calciophylaxis can also be found in patients with normal renal function and normal levels of calcium and phosphate. These cases are often referred to as nonuremic calciophylaxis, a heterogeneous category with several associations. One review found the most common causes of nonuremic calciophylaxis to be hyperparathyroidism (28%), malignancy (22%), alcoholic liver disease (17%), and connective tissue diseases (11%) [2]. The lesions in both nonuremic and uremic calciophylaxis tend to be indistinguishable from each other, initially presenting as tender subcutaneous plaques that progress into nonhealing ulcers with overlying black eschar. Skin changes often begin with a livedo reticularis pattern that can progress to livedo racemosa, and ultimately retiform purpura [1]. Calciophylaxis carries a poor prognosis as the nonhealing ulcers provide an opportunity for secondary infection and sepsis. Mortality rates are high with less than half of

Received 05/06/2019

Review began 05/07/2019

Review ended 05/11/2019

Published 05/17/2019

© Copyright 2019

Ryan et al. This is an open access article distributed under the terms of the Creative Commons Attribution License CC-BY 3.0., which permits unrestricted use, distribution, and reproduction in any medium, provided the original author and source are credited.

### How to cite this article

Ryan M P, Ross L S (May 17, 2019) Calciophylaxis After Kidney Transplant. Cureus 11(5): e4695. DOI 10.7759/cureus.4695

patients surviving past one year [1, 3].

The rarity of calciphylaxis as well as the variability in presentation makes calciphylaxis a challenging disease to study. Estimates of prevalence in dialysis patients have ranged as high as 5%, however, true prevalence is difficult to estimate [1]. Even amongst experts in this area, there are significant disagreements on many aspects of diagnosis and management [4]. Many treatments for calciphylaxis have been proposed, and while no blinded randomized studies have taken place for any treatments, sodium thiosulfate either by injection or intravenous administration is one of the most commonly utilized treatments along with stringent wound care regimens [1].

## Case Presentation

A 42-year-old African American female presented to dermatology clinic for evaluation of a nonhealing painful sore on her left calf (Figure 1). The patient had a history of hypertension, stroke, obesity, seizures, anemia, substance abuse, gout, pheochromocytoma, and ESRD requiring dialysis for the past 10 years. Three months prior, she had received a cadaveric donor kidney and had stable graft function since (creatinine 1-1.5). Before transplantation, her creatinine and phosphorus had risen to 11.5 and 9.0, respectively. Immunosuppressive therapy consisted of prednisone, sirolimus, tacrolimus, and mycophenolate.

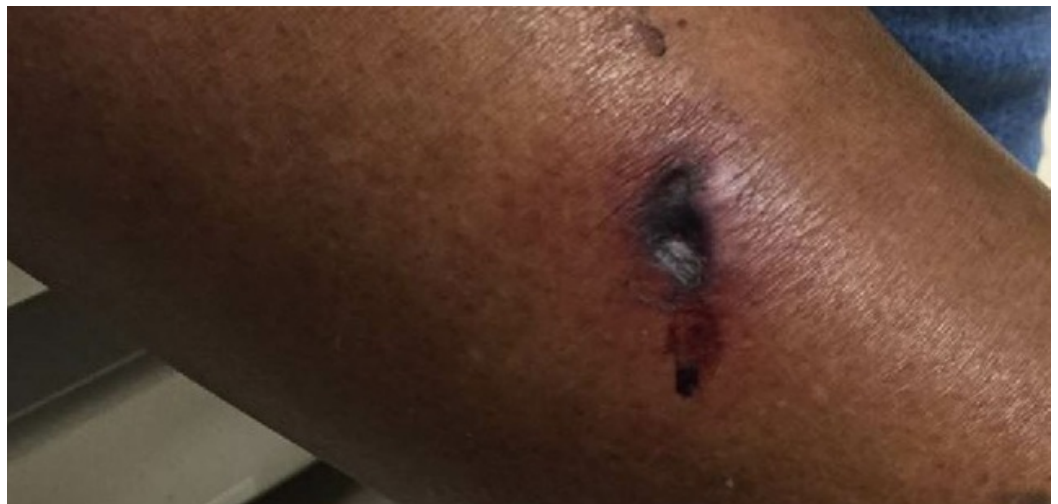

**FIGURE 1: Initial ulcer on patient's left calf at the time of office visit.**

Physical examination revealed a violaceous to black retiform plaque that was painful with palpation. The lesion was biopsied with a 4 mm punch in office, however, before the results were available, the patient presented to the emergency room and was admitted to the hospital due to uncontrollable lower extremity pain from the ulcer. Despite initial biopsies that were suggestive of nodular vasculitis or erythema nodosum, there was strong clinical suspicion of calciphylaxis at both the clinic visit and the hospitalization, so treatment with sodium thiosulfate was started, and collagenase ointment was used for wound care.

Over the next three months, the patient's ulcer progressed (Figure 2) and additional ulcers appeared on her hand and both feet. She was hospitalized repeatedly for her ulcers and on her first re-hospitalization, another skin biopsy was performed which showed vascular calcification and congestion in the dermal and subcuticular vessels which was consistent with calciphylaxis

(Figure 3). The patient sporadically utilized the wound care clinic and received intermittent sodium thiosulfate injections over the course of a year before self-discontinuing. At that time, all other wounds had healed and only the ulcer on her left lower leg remained, which closed six months later.

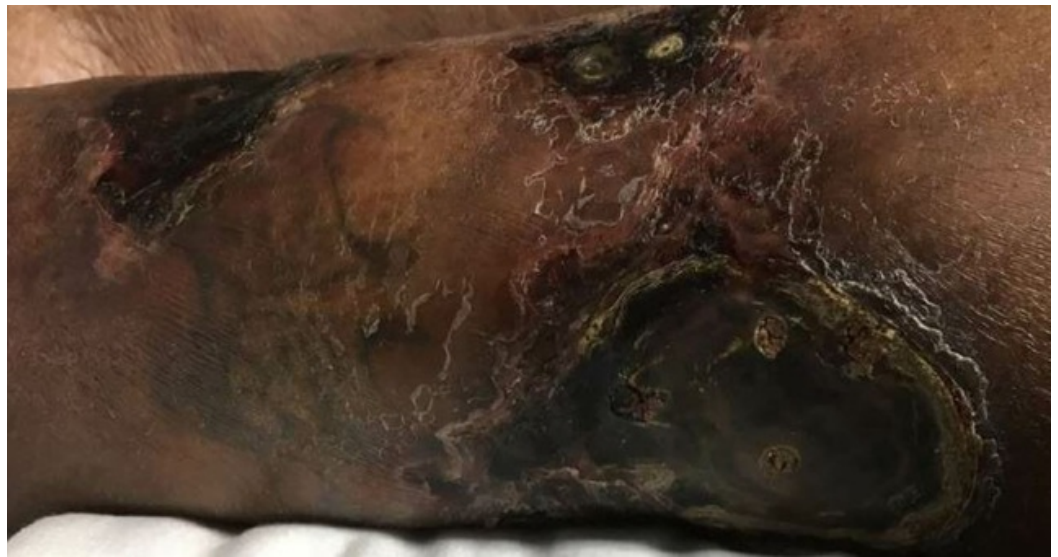

**FIGURE 2: Patient's left calf three months after initial clinic visit.**

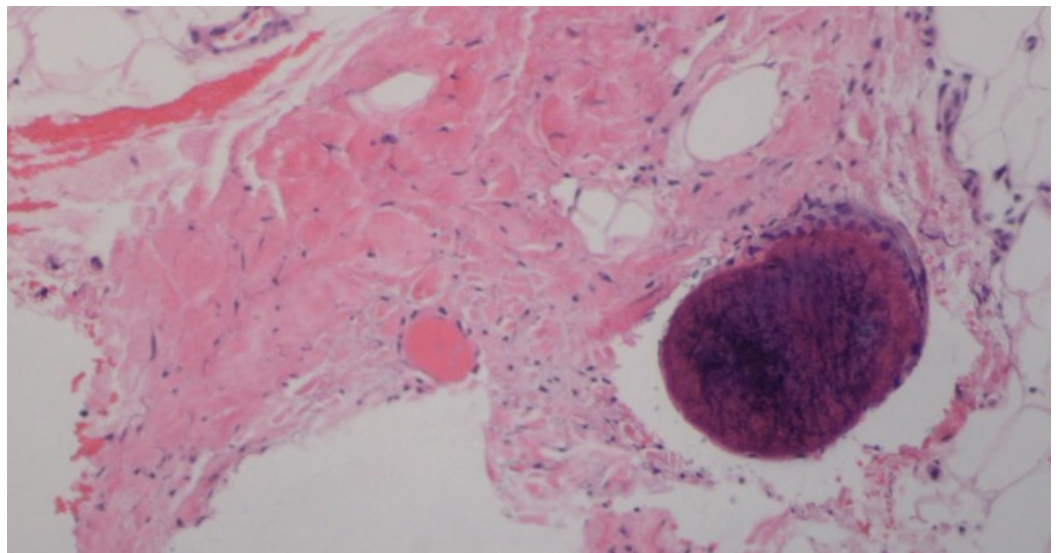

**FIGURE 3: Vascular congestion in the dermis and subcutis with focal calcification (H&E 100x).**

## Discussion

Cutaneous ulcers can have numerous underlying etiologies and many ulcerative diseases can

appear clinically similar to calciphylaxis. A careful history is important in differentiating calciphylaxis from ulcers caused by conditions such as warfarin skin necrosis, venous stasis dermatitis, antiphospholipid antibody syndrome, cryoglobulinemia, purpura fulminans, peripheral artery disease, heparin skin necrosis, vasculitis, or trauma [1]. Calciphylaxis should be on the differential for any patient with comorbid ESRD, but diagnosing cases of nonuremic calciphylaxis can be much more challenging and it is important to recognize that it can also occur in patients without electrolyte abnormalities.

Kidney transplantation should theoretically improve or treat ulcers in patients with renal disease as the new kidney acts to restore the mineral balance [1], however, cases such as this one exist in which calciphylaxis arises after kidney transplant. A recent review found 17 cases of calciphylaxis developing after kidney transplant and five cases developing after simultaneous liver-kidney transplant. For the patients who received kidney transplants, 85.7% had ESRD or chronic kidney disease (CKD) at the time of calciphylaxis onset, and the median time to onset was 67 months after transplantation [5]. This case is unique in that the onset of calciphylaxis occurred just six months after transplantation despite the patient having proper graft function.

One potential link between transplantation and calciphylaxis could be the use of systemic corticosteroids in transplant patients. Two articles found that corticosteroid use was present as a predisposing factor in 61% [2] and 80% [3] of patients with nonuremic calciphylaxis. Another explanation for calciphylaxis in transplant patients could be graft failure or loss of function over time, as evidenced by the high proportion of patients with CKD or ESRD at the time of onset. Despite reports of calciphylaxis following kidney transplant, there have been five cases in which patients with calciphylaxis were cured after undergoing renal transplant. These include a case series [6], a case report [7], and an abstract (Abstract: Ullah A, Roy-Chaudhury P, Mogilishetty G, Steve Woodle E, Govil A. Resolution of Calciphylaxis after Successful Kidney Transplantation. NKF Spring Clinical Meetings; 2009).

## Conclusions

This case is unique in that calciphylaxis developed after kidney transplantation despite good graft function. The association between calciphylaxis and ESRD is well known and calciphylaxis should be on the differential for ulcers in patients with ESRD. Calciphylaxis can also present in patients with normal renal function and electrolyte levels and recognizing calciphylaxis in these nonuremic patients can be challenging. The reason for occurrence after transplantation is not completely understood. We recommend that dermatologists keep calciphylaxis in mind when evaluating patients with painful, nonhealing ulcers, even in patients without underlying renal abnormalities.

## Additional Information

### Disclosures

**Human subjects:** Consent was obtained by all participants in this study. **Conflicts of interest:** In compliance with the ICMJE uniform disclosure form, all authors declare the following: **Payment/services info:** All authors have declared that no financial support was received from any organization for the submitted work. **Financial relationships:** All authors have declared that they have no financial relationships at present or within the previous three years with any organizations that might have an interest in the submitted work. **Other relationships:** All authors have declared that there are no other relationships or activities that could appear to have influenced the submitted work.

## References

1. Jeong HS, Dominguez AR: Calciphylaxis: controversies in pathogenesis, diagnosis and treatment. *Am J Med Sci*. 2016, 351:217-227. [10.1016/j.amjms.2015.11.015](https://doi.org/10.1016/j.amjms.2015.11.015)
2. Nigwekar SU, Wolf M, Sterns RH, Hix JK: Calciphylaxis from nonuremic causes: a systematic review. *Clin J Am Soc Nephrol*. 2008, 3:1139-1143. [10.2215/CJN.00530108](https://doi.org/10.2215/CJN.00530108)
3. Weenig RH, Sewell LD, Davis MDP, McCarthy JT, Pittelkow MR: Calciphylaxis: natural history, risk factor analysis, and outcome. *J Am Acad Dermatol*. 2007, 56:569-579. [10.1016/j.jaad.2006.08.065](https://doi.org/10.1016/j.jaad.2006.08.065)
4. Brandenburg VM, Evenepoel P, Floege J, et al.: Lack of evidence does not justify neglect: how can we address unmet medical needs in calciphylaxis?. *Nephrol Dial Transplant*. 2016, 31:1211-1219. [10.1093/ndt/gfw025](https://doi.org/10.1093/ndt/gfw025)
5. Couri T, Stier M, Mikolajczyk A, Aronsohn A: Calciphylaxis in end stage liver and renal disease patients before and after transplant. *Clin Transplant*. 2018 Apr, 30:13272. [10.1111/ctr.13272](https://doi.org/10.1111/ctr.13272)
6. Nordheim E, Dahle DO, Syse IM, Åsberg A, Reisæter AV, Hartmann A: Resolution of calciphylaxis after urgent kidney transplantation in 3 patients with end-stage kidney failure. *Transplant Direct*. 2016, 2:113. [10.1097/TXD.0000000000000627](https://doi.org/10.1097/TXD.0000000000000627)
7. Bhat S, Hegde S, Bellovich K, El-Ghoroury M: Complete resolution of calciphylaxis after kidney transplantation. *Am J Kidney Dis*. 2013, 62:132-134. [10.1053/j.ajkd.2012.12.029](https://doi.org/10.1053/j.ajkd.2012.12.029)