

Methicillin-resistant *Staphylococcus Aureus* Colitis Secondary to Complicated Acute Diverticulitis: A Rare Case Report

Everett Rogers ¹, Allison Dooley ², Samantha Vu ³, Furqan Haq ⁴, Spiros Ferderigos ²

1. Internal Medicine, Nova Southeastern University's Dr. Kiran C. Patel College of Osteopathic Medicine, Davie, USA 2. Internal Medicine, Largo Medical Center, Largo, USA 3. Psychiatry, Largo Medical Center, Largo, USA 4. Internal Medicine, Oak Hill Hospital, Tampa, USA

Corresponding author: Everett Rogers, everettrogers07@gmail.com

Abstract

A 33-year-old obese female with a recent diagnosis of acute diverticulitis (AD) was admitted to the hospital for severe abdominal pain, intractable nausea and vomiting, and diarrhea two days following oral antibiotic treatment for AD. Stool cultures collected upon her readmission were negative for *Clostridium difficile* (C. difficile) antigen and toxins A and B, but were notable for methicillin-resistant *Staphylococcus aureus* (MRSA). She was started on intravenous (IV) piperacillin/tazobactam, IV vancomycin, and an oral liquid vancomycin solution, which resulted in rapid resolution of her symptoms. Unfortunately, her symptoms recurred two weeks later and she eventually underwent laparoscopic low anterior resection (LAR) of her colon for continued diverticulitis. This resulted in complete and continued resolution of her symptoms.

Categories: Internal Medicine, Gastroenterology, Infectious Disease

Keywords: mrsa colitis, diverticulitis, *clostridium difficile*

Introduction

Prior to the implication of toxin-producing clostridia as the main etiologic agent of antibiotic-associated colitis in 1978, *Staphylococcus aureus* (S. aureus) was widely believed to play a major role in the pathogenesis of this disease [1]. Today, S. aureus is rarely, if ever, included in a physician's differential diagnosis as the causative agent of antibiotic-associated colitis, which may therefore lead to it being widely underdiagnosed. Although *Clostridium difficile* (C. difficile) is the most common cause of antibiotic-associated diarrhea, it only accounts for 15%-25% of cases [2]. Here we present an unusual case of complicated methicillin-resistant *Staphylococcus aureus* (MRSA) colitis possibly resulting from antibiotic treatment in the setting of diverticulitis.

Case Presentation

A 33-year-old obese female with a past medical history of uterine cancer status-post hysterectomy and chemotherapy, mild beta thalassemia, and who works as a nurse at the local county jail, was admitted to the hospital complaining of severe abdominal pain and intractable nausea, vomiting, and diarrhea for the past five days. Ten days prior, she had been admitted to the hospital for severe sepsis secondary to acute diverticulitis (AD), which was confirmed with computed tomography (CT) of the abdomen. During the same admission, she was found to have impaired fasting blood glucose and non-alcoholic fatty liver disease. After proper treatment leading to resolution of her symptoms, she was subsequently discharged and instructed to finish the eight-day course of metronidazole and ciprofloxacin that had been started, and to follow up with gastroenterology for colonoscopy and evaluation of diverticulitis.

On examination during her return admission, the patient was afebrile with a temperature of 99.3 °F, heart rate of 103 beats per minute, respiratory rate of 18 breaths per minute, and blood pressure of 150/88 mmHg. She also had diffuse abdominal tenderness. Labs revealed a white blood cell count of 14.2 k/uL and a qualitative stool lactoferrin test was positive. Repeat CT abdomen and pelvis showed mild diverticulitis of the mid and distal descending colon, unchanged since her last visit (Figure 1). Stool cultures were negative for *Salmonella*, *Shigella*, *Aeromonas*, or *Plesiomonas*. However, a predominance of MRSA was cultured. Studies for C. difficile antigen and toxins A and B were negative. Fecal occult blood test was positive.

Received 04/17/2019

Review began 04/26/2019

Review ended 06/20/2019

Published 06/27/2019

© Copyright 2019

Rogers et al. This is an open access article distributed under the terms of the Creative Commons Attribution License CC-BY 3.0., which permits unrestricted use, distribution, and reproduction in any medium, provided the original author and source are credited.

How to cite this article

Rogers E, Dooley A, Vu S, et al. (June 27, 2019) Methicillin-resistant *Staphylococcus Aureus* Colitis Secondary to Complicated Acute Diverticulitis: A Rare Case Report. Cureus 11(6): e5013. DOI 10.7759/cureus.5013

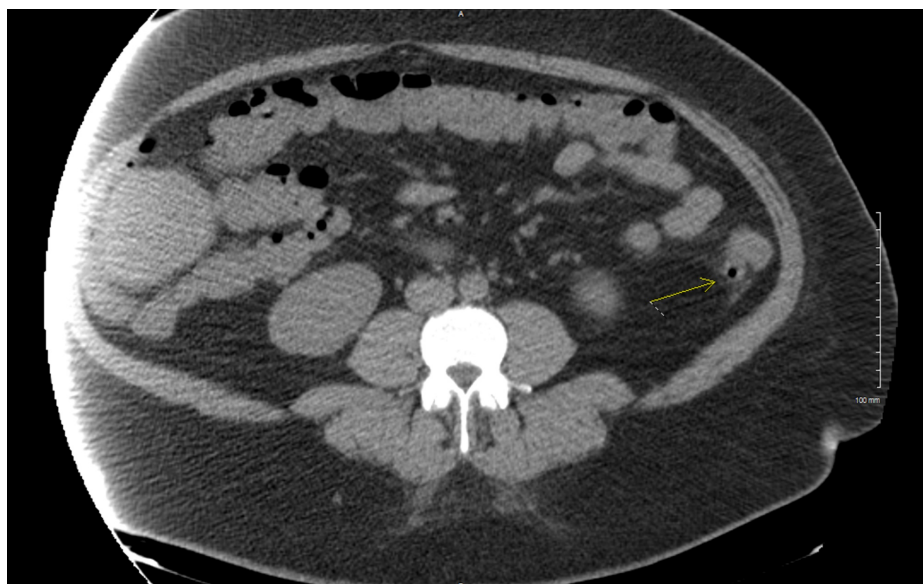

FIGURE 1: Computed tomography (CT) scan showing diverticula (yellow arrow) in the descending colon with fat stranding

There was initial debate as to whether or not the MRSA in the stool culture was a true infection or just colonization. However, after a review of current literature, and discussion with two infectious disease specialists and a gastroenterologist, the patient was started on a 14-day course of intravenous (IV) piperacillin/tazobactam, IV vancomycin, and an oral liquid vancomycin solution. Antiemetics and analgesics were administered concurrently, and the patient experienced a rapid resolution of her symptoms with normalization of her infectious laboratory markers.

At the end of the 14 days of treatment, her abdominal pain returned and she presented once again to the hospital. Repeat CT scan of the abdomen during this visit was consistent with unresolved diverticulitis. Gastroenterology and general surgery were consulted, and stool cultures were repeated which no longer grew any pathologic organisms, including MRSA. After consultation with general surgery, a decision was made to proceed with a low anterior resection (LAR). Post-operatively, the pathology of the resected colon showed numerous diverticula with lymphoid aggregates and chronic inflammation. She recovered well post-operatively and was discharged home on post-op day six without any further need for antibiotic therapy. She returned to the emergency room (ER) 16 days later with abdominal wound dehiscence and dark brown drainage from the abdomen, which grew MRSA on wound cultures. The patient was discharged from the ER to follow up with surgery outpatient.

Discussion

Before the seminal paper written by Bartlett et al. in 1978 that implicated *C. difficile* as the main etiologic agent of antibiotic-associated diarrhea, *S. aureus* was generally believed to play a major pathophysiologic role in the development of the disease [1]. While *C. difficile* has since gained near-universal recognition as the cause of antibiotic-associated diarrhea, enterotoxin-producing strains of *S. aureus* should not be entirely dismissed as a possible culprit in certain cases [3-5].

In a study by Gravet et al., *S. aureus* was isolated as the predominate or only isolate from a cohort of 60 hospital patients, 90% of whom had diarrhea, and 98% of whom had received antibiotics within the last month [3]. Another study conducted by Boyce and Havill found that of 3,590 stool screenings performed at one university hospital, 321 (8.9%) yielded MRSA. Of those positive for MRSA, 13 were negative for *C. difficile* and met the criteria for antibiotic-associated diarrhea due to enterotoxin-producing MRSA, which included ruling out other bacterial enteric pathogens, ova and parasites, and viruses [5]. These studies emphasize the importance of keeping enterotoxin-producing MRSA species on one's clinical differential when attempting to determine the cause, and treatment, of *C. difficile*-negative antibiotic-associated colitis.

Furthermore, the predominant growth of MRSA in stool cultures is not typically flagged as an abnormal result, and could therefore have been easily overlooked in this case. This raises a question of the incidence of MRSA-predominant stool culture growth, as it may often be overlooked as a "normal" result. This fact is especially poignant considering that *C. difficile* is the culprit in only 15%-25% of cases of antibiotic-associated diarrhea [2].

This case illustrates a rare occurrence of diverticulitis which was complicated by antibiotic-associated MRSA colitis. A small handful of case reports have been published over the past few years of patients suffering from symptomatic colitis in whom stool cultures resulted in heavy growth of MRSA following a treatment course of antibiotics [4,6-10]. Our patient's case differs from prior case reports in that rather than just colitis, our patient had severe refractory diverticulitis which initially improved with standard diverticulitis treatment. However, it recurred after a full antibiotic course of ciprofloxacin and metronidazole. Stool cultures predominantly grew MRSA, which is outside the coverage of these antibiotics.

Considering the patient's symptomatic improvement during a course of metronidazole and ciprofloxacin, the negative *C. difficile* toxin assay, and the predominance of MRSA on stool culture, it is reasonable to consider that this was a case of diverticulitis complicated by antibiotic-associated mid-distal colitis due to enterotoxin-producing MRSA. In conjunction with the results of our literature review, this case supports the need for a paradigm shift in our clinical understanding and treatment of antibiotic-associated colitis in the future. Enterotoxin-producing MRSA strains as a cause of antibiotic-associated colitis is a real and likely growing problem, and should therefore be kept on the clinician's list of differential diagnoses when managing the care of these patients [3-10].

Conclusions

Antibiotic-associated colitis is a relatively common occurrence. Although it is usually due to overgrowth of *C. difficile*, a review of current literature demonstrates that MRSA is likely an under-reported cause. MRSA should be considered as a possible etiology if stool antigen assays for more common causes of antibiotic-associated bacteria, including *C. difficile*, are negative, while cultures grow a predominance of MRSA. Suspicion should also be raised if a patient belongs to a high-risk demographic, like healthcare workers, as was the case with this patient.

Additional Information

Disclosures

Human subjects: Consent was obtained by all participants in this study. **Conflicts of interest:** In compliance with the ICMJE uniform disclosure form, all authors declare the following: **Payment/services info:** All authors have declared that no financial support was received from any organization for the submitted work. **Financial relationships:** All authors have declared that they have no financial relationships at present or within the previous three years with any organizations that might have an interest in the submitted work. **Other relationships:** All authors have declared that there are no other relationships or activities that could appear to have influenced the submitted work.

References

1. Bartlett JG, Chang TW, Gurwith M, Gorbach SL, Onderdonk AB: Antibiotic-associated pseudomembranous colitis due to toxin-producing clostridia. *N Engl J Med*. 1978, 298:531-4. [10.1056/nejm197803092981003](#)
2. Bartlett JG: Antibiotic-associated diarrhea. *Clin Infect Dis*. 1992, 15:573-81. [10.1093/clind/15.4.573](#)
3. Gravet A, Rondeau M, Harf-Monteil C, Grunenberger F, Monteil H, Scheftel JM, Prévost G: Predominant staphylococcus aureus isolated from antibiotic-associated diarrhea is clinically relevant and produces enterotoxin A and the bicomponent toxin LukE-LukD. *J Clin Microbiol*. 1999, 37:4012-9.
4. Bergevin M, Marion A, Farber D, Golding GR, Lévesque S: Severe MRSA enterocolitis caused by a strain harboring enterotoxins D, G, and I. *Emerg Infect Dis*. 2017, 23:865-867. [10.3201/eid2305.161644](#)
5. Boyce JM, Havill NL: Nosocomial antibiotic-associated diarrhea associated with enterotoxin-producing strains of methicillin-resistant staphylococcus aureus. *Am J Gastroenterol*. 2005, 100:1828-34.
6. Scott, RE, Hayden, RL: A rare case of acute colitis caused by methicillin-resistant staphylococcus aureus. *Consultant*. 2017, 57:700-701.
7. Kalakonda A, Garg S, Tandon S, Vinayak R, Dutta S: A rare case of infectious colitis. *Gastroenterol Rep*. 2016, 4:328-330. [10.1093/gastro/gov016](#)
8. Pressly KB, Hill E, Shah KJ: Pseudomembranous colitis secondary to methicillin-resistant staphylococcus aureus (MRSA). *BMJ Case Rep*. 2016, [10.1136/bcr-2016-215225](#)
9. Mansoor M, Kaushik VY, Aslam MB: Colonic MRSA complicating ulcerative colitis. *Internet Journal of Gastroenterology*. 2010, 10:2.
10. Lo TS, Borchardt SM: Antibiotic-associated diarrhea due to methicillin-resistant staphylococcus aureus. *Diagn Microbiol Infect Dis*. 2009, 63:388-9. [10.1016/j.diagmicrobio.2008.12.007](#)