

Anterograde Gastroduodenal Intussusception: A Rare but Lethal Complication of Percutaneous Endoscopic Gastrostomy Tube Placement

Mohammad Alomari ¹, Ahmed Alomari ², Asif Hitawala ³, Shrouq Khazaaleh ¹, Laith A. Al Momani ⁴

1. Internal Medicine, Cleveland Clinic Foundation, Cleveland, USA 2. Internal Medicine, The Hashemite University, Al-Zarqa, JOR 3. Internal Medicine, Cleveland Clinic - Fairview Hospital, Cleveland, USA 4. Internal Medicine, East Tennessee State University, Johnson City, USA

✉ **Corresponding author:** Mohammad Alomari, alomarm@ccf.org

Disclosures can be found in Additional Information at the end of the article

Abstract

Percutaneous endoscopic gastrostomy (PEG) tube placement is one of the methods of providing enteral nutrition support and is often used in critically ill patients. There are several complications of PEG tube placement, including intussusception. Jejunojejunal and retrograde jejunoduodenogastric intussusception are well-documented complications of PEG tube placement. Here we describe the case of a 25-year-old female who was diagnosed with anterograde gastroduodenal intussusception with the PEG tube acting as a lead point. Our case is unique as, to the best of our knowledge, there are no documented cases of PEG tube-related anterograde gastroduodenal intussusception. The reported patient was found to have extensive gastric pneumatosis and portal venous gas concerning for acute ischemia. Such cases warrant immediate surgical intervention. However, in our case, the patient's family opted for comfort care measures.

Categories: Gastroenterology

Keywords: peg, complications of peg, adult intussusception, gastric outlet obstruction

Introduction

Anterograde gastroduodenal intussusception is the rarest form of adult intussusception accounting for less than 10% of all intussusception cases in adults [1]. This rare presentation has been documented to be caused by pedunculated polyps [2], Menetrier's disease [3], hamartomas [4], gastrointestinal stromal tumors [5], and other gastric tumors. It is thought that luminal lesions act as a lead point for the anterograde prolapse of the gastric wall into the proximal duodenum [6].

Percutaneous endoscopic gastrostomy (PEG) tube is the modality of choice for providing enteral access to patients who require long-term enteral support. Although generally considered safe, PEG tube placement can be associated with many potential complications, including, but not limited to, intestinal trauma, hepato-splenic injury and gastro-colocutaneous fistula [7]. Moreover, gastroduodenal intussusception may rarely occur with associated substantial morbidity and mortality [8].

Although no formal consensus for the management of gastroduodenal intussusception does

Received 03/25/2019

Review began 03/27/2019

Review ended 03/27/2019

Published 03/30/2019

© Copyright 2019

Alomari et al. This is an open access article distributed under the terms of the Creative Commons Attribution License CC-BY 3.0., which permits unrestricted use, distribution, and reproduction in any medium, provided the original author and source are credited.

How to cite this article

Alomari M, Alomari A, Hitawala A, et al. (March 30, 2019) Anterograde Gastroduodenal Intussusception: A Rare but Lethal Complication of Percutaneous Endoscopic Gastrostomy Tube Placement. Cureus 11(3): e4347. DOI 10.7759/cureus.4347

exist, it is widely accepted that removal of the lesion acting as a lead point and subsequent resection of the necrotic bowel are the mainstay of treatment [6]. We herein present a rare but life-threatening complication from indwelling PEG tube. Our findings emphasize the importance of early clinical diagnosis in order to guide timely management.

Case Presentation

A 25-year-old female was hospitalized with generalized abdominal pain, low-grade fever, rigors, lethargy, and vomiting. Her medical history was significant for Down syndrome and Moya Moya disease complicated by multiple strokes and intracranial hemorrhage requiring an external ventricular drain and subsequent PEG tube placement for enteral support one month prior to presentation.

Vital signs on admission showed sinus tachycardia at 130 bpm, a temperature of 101 F and blood pressure of 110/65 mmHg. Abdominal examination revealed a distended, diffusely tender abdomen with evidence of bloody brownish exudate at the ostomy site. Pertinent laboratory studies included: elevated white blood cell count of $21 \times 10^3 /\mu\text{L}$ (normal 4 to $11 \times 10^3 /\mu\text{L}$), hemoglobin of 9 gm/dL- which was relatively decreased from a previous value of 12 gm/dL (normal 11.5-15.5 gm/dL), metabolic acidosis with pH of 7.25 (normal 7.35-7.45) and elevated serum lactate of 7.27 mmol/L (normal 0.5-1 mmol/L).

The patient was transferred to the medical intensive care unit for suspected sepsis and was resuscitated with intravenous normal saline and broad-spectrum antibiotics. A few hours later, she started to have coffee ground emesis with a subsequent drop in her blood pressure.

The abdominal plain radiograph showed a dilated stomach. This was followed up by an abdominal computed tomography (CT) scan with intravenous contrast demonstrating a dilated distal esophagus and stomach with extensive stomach wall pneumatosis and portal venous gas concerning for acute ischemia, the PEG tube was displaced into the proximal duodenum (Figure 1a-1b) with its tip at the point of caliber change (Figure 2a-2b). Distal to the PEG tube tip, the third duodenum and the remaining small bowel were collapsed. There was no evidence of pneumoperitoneum.

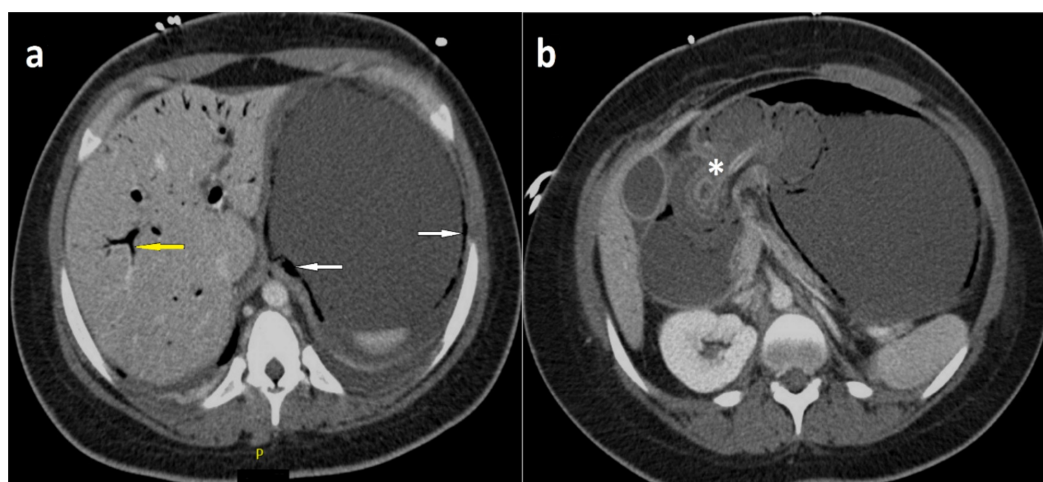

FIGURE 1: Axial plane computed tomography of the abdomen and pelvis (with contrast) at two different levels (T12: a and L1: b) showing percutaneous endoscopic gastrostomy tube displacement into the proximal duodenum (asterisk) with

evidence of portal vein gas (yellow arrow) and pneumatosis (white arrows).

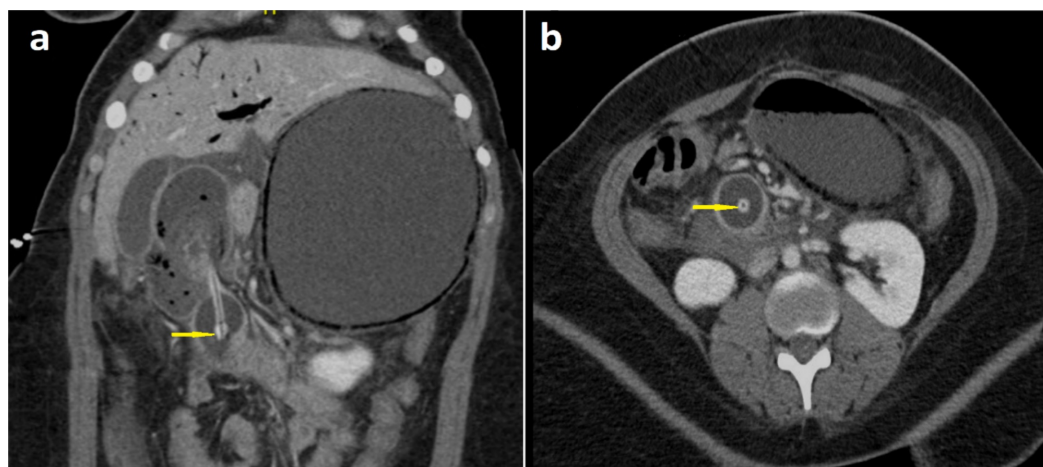

FIGURE 2: Coronal and axial plane computed tomography (a and b, respectively) of the abdomen and pelvis (with contrast) showing percutaneous endoscopic gastrostomy tube tip acting as a lead point at the point of caliber change (yellow arrows).

The patient was diagnosed with iatrogenic antegrade gastroduodenal intussusception with the PEG tube acting as a lead point with complicating small bowel necrosis. Family members were counseled regarding the need for immediate surgical intervention. However, the patient's family opted for comfort care measures. No surgical intervention was done and the patient was transferred under hospice care.

Discussion

Since endoscopic insertion of a gastrostomy tube was first introduced in 1980 by Gauderer et al. [9], it has increasingly become the method of choice to obtain long-term gastric access. Approximately 10% of the institutionalized elderly depend on PEG tubes for feeding [10], with an annual estimate of 100,000 to 125,000 PEG tubes being placed in the United States [11]. To date, little attention has been paid towards PEG tube-related gastric outlet obstruction as a serious but preventable complication.

Previous case reports described retrograde jejunogastric intussusception causing small bowel obstruction due to PEG tubes, as the tube can migrate forward into the jejunum and act as the lead point [8]. Although the underlying mechanism of intussusception is not entirely understood, it has been hypothesized that if the external bolster on the gastrostomy tube was not properly fixed, it might allow for the tube to migrate away from the abdominal wall and to slide forward through the gastrostomy tract into the duodenum aided by the propelling forces of normal peristalsis. Further peristalsis then telescopes the stomach antrum into the duodenum, thus setting the stage for an antegrade intussusception [12]. Hence, during placement of the PEG tube, it is important that the positioning disc is secured to the skin and the tube be secured to the positioning disc. If the gastrostomy tube is not anchored appropriately, there is a risk of migration, intussusception, and necrosis of the small bowel [8]. In our case, it is believed that the PEG tube may not have been anchored securely enough,

giving rise to this complication.

There are a few case reports of PEG tube related intussusception. Pelosof et al. [13] reported a case of retrograde jejuno gastric intussusception due to PEG tube where the PEG tube was put in place without any external fixation device. Wu TH et al. [14] published a case report with jejunojejunal intussusception following jejunostomy in which they mention possible mechanisms of intussusception as retrograde peristalsis of jejunum during vomiting and injecting force produced by tube feeding with pump infusion on the jejunostomy tube, which acts as a stent. To the best of our knowledge, our case is the first reported case in the adult population describing PEG tube related antero grade gastroduodenal intussusception where the feeding tube acted as the lead point.

CT is a useful and reliable investigation in making a preoperative diagnosis, especially in giving anatomic details of the intussusceptum, intussusciens, and the adjacent organs [15]. The characteristic features include an inhomogeneous “target” or “sausage”- shaped soft- tissue mass with a layering effect: mesenteric vessels within the bowel lumen are also typical. A CT scan may define the location, the nature of the mass, its relationship to surrounding tissues, and additionally, it may aid with staging suspected malignancies that might have caused the intussusception [6]. In our case, the CT scan clearly demonstrated the displaced PEG tube in addition to signs of acute ischemia and collapse of the small bowel distal to the PEG tube.

Successful management of intussusception depends on early diagnosis, adequate resuscitation, and prompt reduction. Due to a significant risk of associated malignancy, radiologic decompression is not addressed preoperatively in adults [16]. Therefore, 70%-90% of adult cases of intussusception require definite treatment, of which surgical resection is, most often, the treatment of choice [6]. In our case, urgent surgical intervention was warranted due to associated necrosis and ischemia of the small bowel. Unfortunately, our patient had significant comorbidities in addition to having a late presentation with complications. After a detailed discussion, the family opted against any surgical or curative intervention and chose to transfer the patient to hospice care.

Conclusions

Although PEG tube-related mechanical complications are not uncommon, presentation in the form of gastroduodenal intussusception is exceptionally rare. This diagnosis should always be entertained in a patient with acute gastric outlet obstruction and unexplained clinical deterioration. Ensuring proper fixation of the PEG tube to prevent distal migration may help avoid this complication. The treatment in adults usually requires surgical intervention with resection of the involved bowel segment.

Additional Information

Disclosures

Human subjects: Consent was obtained by all participants in this study. **Conflicts of interest:** In compliance with the ICMJE uniform disclosure form, all authors declare the following:

Payment/services info: All authors have declared that no financial support was received from any organization for the submitted work. **Financial relationships:** All authors have declared that they have no financial relationships at present or within the previous three years with any organizations that might have an interest in the submitted work. **Other relationships:** All authors have declared that there are no other relationships or activities that could appear to have influenced the submitted work.

References

1. Stubenbord WT, Thorbjarnarson B: Intussusception in adults. *Ann Surg.* 1970, 172:306-310.
2. Jetha Z, Lisi M: Prolapsed fundic gastric polyp causing gastroduodenal intussusception and acute pancreatitis. *J Surg Case Rep.* 2018, 2018:139. [10.1093/jscr/rjy139](https://doi.org/10.1093/jscr/rjy139)
3. Hayatbakhsh Abbasi MM, Moqaddam SD, Javadi A, Safavi M: A rare presentation of Ménétrier's disease as gastroduodenal intussusception. *Middle East J Dig Dis.* 2013, 5:52-55.
4. Petersen JM, Felger TS, Goldstein JD: Gastroduodenal intussusception secondary to a giant Brunner gland hamartoma. *Gastroenterol Hepatol (N Y).* 2008, 4:471-473.
5. Rittenhouse DW, Lim P-W, Shirley LA, Chojnacki KA: Gastroduodenal intussusception of a gastrointestinal stromal tumor (GIST): case report and review of the literature. *Surg Laparosc Endosc Percutan Tech.* 2013, 23:70-73. [10.1097/SLE.0b013e31826d72d4](https://doi.org/10.1097/SLE.0b013e31826d72d4)
6. Marinis A, Yiallourou A, Samanides L, Dafnios N, Anastasopoulos G, Vassiliou I, Theodosopoulos T: Intussusception of the bowel in adults: a review. *World J Gastroenterol.* 2009, 15:407-411. [10.3748/WJG.15.407](https://doi.org/10.3748/WJG.15.407)
7. Schrag SP, Sharma R, Jaik NP, et al.: Complications related to percutaneous endoscopic gastrostomy (PEG) tubes. A comprehensive clinical review. *J Gastrointest Liver Dis.* 2007, 16:407-418.
8. Govednik C, Cover J, Regner JL: Preventing retrograde jejuno-duodenogastric intussusception as a complication of a long-term indwelling gastrostomy tube. *Proc (Bayl Univ Med Cent).* 2015, 28:34-37.
9. Gauderer MW, Ponsky JL, Izant RJ: Gastrostomy without laparotomy: a percutaneous endoscopic technique. *J Pediatr Surg.* 1980, 15:872-875.
10. Mitchell SL, Tetroe JM: Survival after percutaneous endoscopic gastrostomy placement in older persons. *J Gerontol A Biol Sci Med Sci.* 2000, 55:735-739.
11. Duszak R, Mabry MR: National trends in gastrointestinal access procedures: an analysis of Medicare services provided by radiologists and other specialists. *J Vasc Interv Radiol.* 2003, 14:1031-1036.
12. Akashi T, Takahashi S, Yodoe K, et al.: Gastric outlet obstruction caused by gastrostomy tube balloon in 3 cases. *Nihon Shokakibyo Gakkai Zasshi.* 2012, 109:600-605.
13. Pelosof L, Ringold D, Kuo E, Bhalla S, Whinney R, Zuckerman GR: Retrograde jejuno-gastric intussusception caused by a migrated gastrostomy tube. *Endoscopy.* 2007, 39:262-263. [10.1055/s-2007-966579](https://doi.org/10.1055/s-2007-966579)
14. Wu T-H, Lin C-W, Yin W-Y: Jejunojejunal intussusception following jejunostomy. *J Formos Med Assoc.* 2006, 105:355-358. [10.1016/S0929-6646\(09\)60129-7](https://doi.org/10.1016/S0929-6646(09)60129-7)
15. Al-Radaideh AM, Omari HZ, Bani-Hani KE: Adult intussusception: a 14-year retrospective study of clinical assessment and computed tomography diagnosis. *Acta Gastroenterol Belg.* 2018, 81:367-372.
16. Nagorney DM, Sarr MG, McIlrath DC: Surgical management of intussusception in the adult. *Ann Surg.* 1981, 193:230-236.