

Ollier Disease: A Case Report and Review of Treatment Options

Review began 08/10/2023

Review ended 08/17/2023

Published 08/20/2023

© Copyright 2023

Kramer et al. This is an open access article distributed under the terms of the Creative Commons Attribution License CC-BY 4.0., which permits unrestricted use, distribution, and reproduction in any medium, provided the original author and source are credited.

Hunter D. Kramer¹, Michael J. Valentine¹, Nicholas Pettinelli¹, James Kim¹, Robert C. Kramer²

1. College of Medicine, Kansas City University, Kansas City, USA 2. Hand Surgery, Beaumont Bone & Joint Institute, Beaumont, USA

Corresponding author: Hunter D. Kramer, hunterkramer97@gmail.com

Abstract

Ollier disease is a rare skeletal dysplasia characterized by the formation of multiple enchondromas (enchondromatosis), typically in the long bones of the extremities. These tumors are benign but can become complicated by the development of pathologic fractures, limb deformity, and malignant transformation to chondrosarcoma. Ollier disease has a highly variable presentation and is associated with a range of presenting findings; however, the most common presentation is a pathologic fracture. Surgical options include curettage and grafting of the enchondromas and, when displaced, fracture reduction and fixation. Of note, these fractures will heal without surgery. Regardless, all patients must be routinely monitored with yearly radiographs in order to detect malignant transformation as early as possible.

In this report, we describe the case of an 11-year-old female who presented to her physician with pain and swelling of her right ring and small fingers after playing in a swimming pool with no obvious mechanism of trauma. A routine, plain radiographic evaluation of her hand revealed the presence of multiple enchondromatosis. We hope to use this case to highlight the surgical management options for young patients with Ollier disease and discuss circumstances in which surgical management may not be indicated.

Categories: Pediatric Surgery, General Surgery, Orthopedics

Keywords: bone cancer surgery, lytic bone lesion, pathologic fracture, multiple enchondromatosis, ollier disease, hand enchondromas

Introduction

Ollier disease is a rare congenital skeletal disorder that typically affects children under the age of 10. It is characterized by the development of multiple enchondromas in the medullary cavity of the long bones of the hands, the tibia, and, less commonly, in the pelvis. Still, they can occur elsewhere in the appendicular skeleton [1-3]. Enchondromas are benign tumors but can transform into malignant chondrosarcomas in roughly 40% of patients.

The distribution of lesions in enchondromatosis is widely variable but commonly presents predominantly on one side of the body [1]. Of interest, one multicenter study reported an atypical subset of Ollier disease in which enchondroma distribution occurred along a single nerve or single ray [4]. The distribution of lesions may be useful in determining the prognosis. Another international multicenter study reported the progression of Ollier disease into chondrosarcoma, elucidating the likelihood of lesion recurrence and the need for preventative management. Patients with more widespread enchondromatosis that involves the extremities and pelvis were approximately three times more likely to experience malignant transformation compared to patients with predominantly eccentric lesions [5].

Due to this variability in location, this disease may require surgical intervention. However, surgical management of metaphyseal enchondromatosis introduces a higher risk of physeal injury, resulting in premature physeal arrest. In these cases, with a stable or nondisplaced fracture pattern, non-surgical options are often explored so as not to interfere with normal skeletal growth.

Male and female children under the age of 10 are more likely to be affected, albeit with a prevalence rate of one in 100,000 [1-2]. While the underlying cause of Ollier disease is unknown, current literature postulates that the etiology of Ollier disease is related to a gain-of-function mutation in the isocitrate dehydrogenases one and two (IDH1 and IDH2). This mutation is sporadic and not heritable [6].

A differential diagnosis may include Maffucci syndrome and Multiple Hereditary Exostoses (MHE). Maffucci's syndrome is another cause of enchondromatosis but can be differentiated from Ollier disease by the presence of hemangiomas. Multiple Hereditary Exostosis is an autosomal dominant condition characterized by the development of numerous osteochondromas. In contrast to the enchondromas that are characteristic of Ollier disease, osteochondromas tend to grow at the bone surface in an exophytic pattern [5,7].

How to cite this article

Kramer H D, Valentine M J, Pettinelli N, et al. (August 20, 2023) Ollier Disease: A Case Report and Review of Treatment Options. Cureus 15(8): e43815. DOI 10.7759/cureus.43815

Case Presentation

A healthy, active 11-year-old female presented to an outpatient clinic with pain and swelling of the right ring finger that began five days prior to the initial evaluation. Pain onset occurred while playing with her friends in a swimming pool. Physical examination demonstrated swelling and focal tenderness to palpation at the base of the right ring finger with faint dorsal ecchymosis and no obvious deformity. There was no observed rotational malalignment. The active range of motion was limited by pain. Radiographs of the finger revealed a non-displaced fracture of the fourth proximal phalanx, secondary to a benign-appearing mid-diaphyseal enchondroma. Additionally, radiographs revealed mid-diaphyseal enchondromatosis in the fifth proximal phalanx and the fourth and fifth metacarpals (Figures 1, 2).



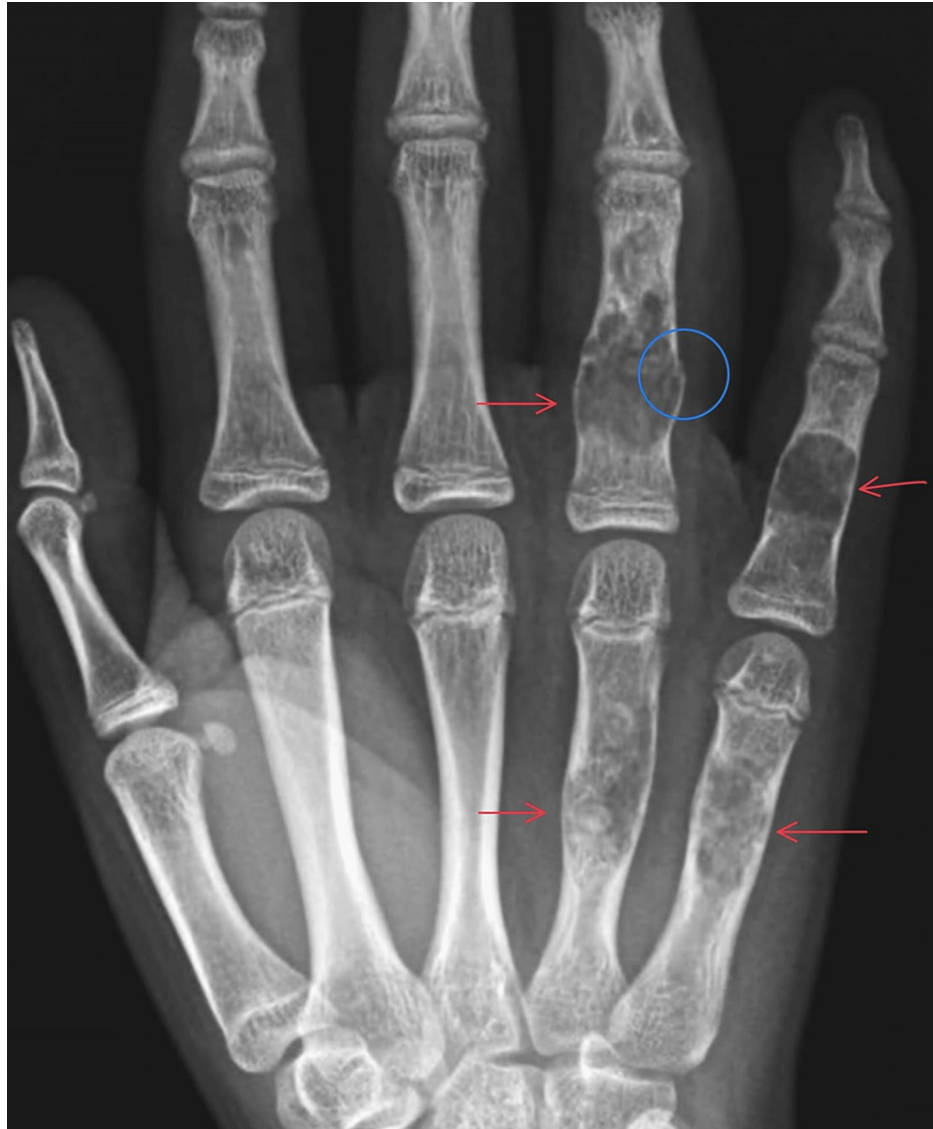

FIGURE 1: PA view of the right hand

Enchondromas (red arrows) are visible in the fourth and fifth proximal phalanges and in the distal to mid-diaphysis of the right fourth and fifth metacarpals. The lesions are circumscribed, expansile, lytic bone lesions with a narrow zone of transition. There is an associated nondisplaced fracture (blue circle) through the dorsal cortex of the fourth proximal phalanx. There is no associated dislocation or osseous erosion, and the joint spaces are preserved.



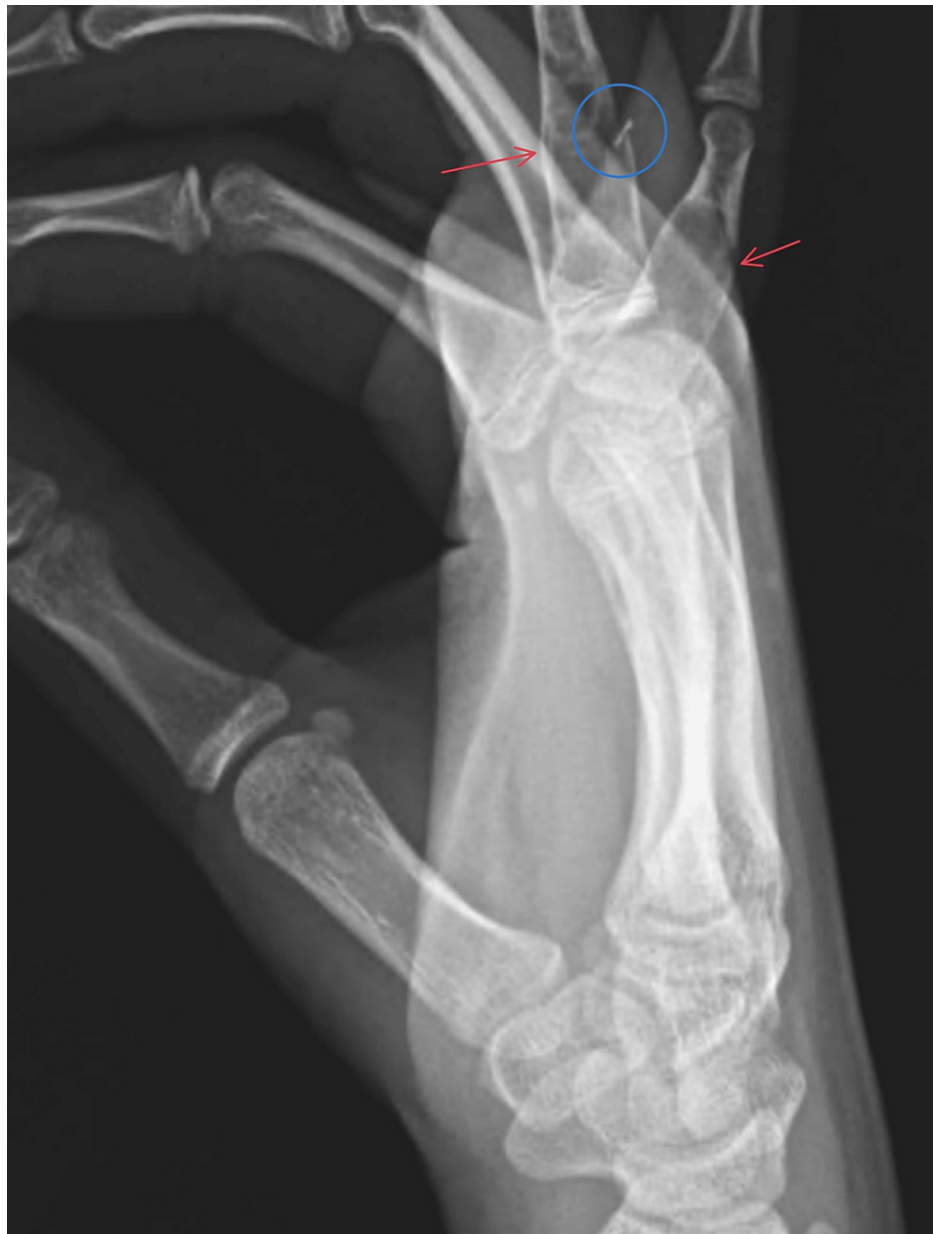

FIGURE 2: Lateral view of the right hand

The lateral view provides a clearer view of the pathologic fracture of the fourth proximal phalanx (blue circle) however, the lesions in the metacarpals are less visible.

The fracture, being nondisplaced, did not require urgent surgical management and was predicted to heal on its own. Additional radiographic surveys demonstrated no additional sites of pathology. The fracture was immobilized and set for healing. The patient will be followed with plans for eventual corticoplasty and grafting at developmental signs of skeletal maturity.

Discussion

Physical examination and radiographic findings are paramount in the evaluation and diagnosis of Ollier disease. Physical examination findings are often nonspecific but can reveal the presence of painful nodules, deformity, swelling, and a limb length discrepancy. In addition to a thorough musculoskeletal physical exam, radiographs are necessary to elucidate the presence of multiple enchondromas, which appear as lytic bone lesions in the medullary cavity. Symptomatic sequelae are most commonly the result of pathological progression.

Current literature reports symptoms that may include bone pain, palpable nodules of the extremities, unequal limb lengths, and pathological fractures [1,8]. Therefore, the presentation of this disorder can vary broadly. While this is a rare disease, clinicians should include Ollier disease as part of their differential

diagnosis in children who present with seemingly out-of-place fractures from non-traumatic etiology, such as playing in a swimming pool.

While not required, a biopsy may be obtained for a definitive diagnosis. In cases where a biopsy is obtained, the microscopic features of the lesions will be consistent with those of mature hyaline cartilage. Enchondromas comprise hypocellular, mature hyaline cartilage with a lobular pattern and small chondrocytes [9]. However, in this case, the clinical manifestations and the radiographs were sufficient to make the diagnosis.

Unfortunately, the literature reports an absence of effective drug therapy for Ollier disease, leaving surgical intervention as the primary option for the management of complications [1]. Consequently, due to the variety of manifestations of Ollier disease, many routes must be considered when developing a treatment plan. The primary surgical techniques utilized in this disease are corticoplasty, bone grafting, internal fixation, intramedullary nailing, external fixation, and, rarely, amputation.

Surgical intervention is primarily considered in cases of pathological fractures and tumor-induced limb deformities. The selection of the surgical technique depends on fracture stability or displacement. Corticoplasty involves the creation of a stable cortical window through which tumors can be curettaged and grafted. This procedure has demonstrated good results with a low rate of complications; however, premature closure of the growth plates and enchondroma recurrence have occurred [10-11].

Patients with limb deformities from Ollier disease have been successfully treated [12]. Surgical intervention includes bone lengthening, with reports of success from utilizing the Ilizarov external fixation technique [13-14]. In addition to the Ilizarov technique, intramedullary nailing has also been successfully utilized to treat the deformities and limb length discrepancies seen in Ollier disease. In contrast to the Ilizarov method, this technique relies on internal fixation. The elastic, stable intramedullary nail system and the flexible intramedullary nail technique are both techniques that have been successfully utilized. Of note, the literature reports that a combined technique that employs both the Ilizarov technique and flexible intramedullary nailing has been used to improve results and reduce complications [11]. In patients with a significant degree of deformity or extensive tumor expansion, amputation must also be considered as a means to maximize survival.

In a long-term follow-up study of multiple enchondromas in the hands of 12 children, Kadar et al. conclude that pediatric populations with Ollier disease of the hand have low malignancy rates with a good prognosis [15]. They reported that the most common complication was lesion recurrence at a rate of 33% (four out of 12) and specifically 18% (seven out of 38) of the lesions, with the possibility of phalangeal growth arrest.

In this case, an 11-year-old female presented with finger pain after playing in the swimming pool, having sustained no apparent trauma. This story prompted further work. Radiographic imaging revealed a nondisplaced pathologic fracture and the incidental discovery of diaphyseal enchondromatosis involving the ring and small fingers of her dominant hand. There was no evidence of hemangiomas, confirming Ollier's diagnosis.

Considering her fracture was stable, surgery was not immediately indicated. The fracture was immobilized, with follow-up until healing. Additional work-up confirmed a disease limited to her right hand. She will be followed closely with planned curettage and grafting at, or near, skeletal maturity in hopes of preventing malignant transformation.

Conclusions

Ollier disease is extremely rare. Its presentation is highly variable and can range from an incidental finding to pathological fractures to limb length discrepancies. This variability can make the diagnosis hard to catch. Additionally, clinical management is complicated and must be determined based on multiple factors. Correction of deformity and prevention of malignancy are the primary goals of surgery in this disease. Surgical treatment involves curettage, bone grafting and, in the most severe cases, may require limb-lengthening procedures or amputation. Conservative management must also be considered.

Additional Information

Disclosures

Human subjects: Consent was obtained or waived by all participants in this study. **Conflicts of interest:** In compliance with the ICMJE uniform disclosure form, all authors declare the following: **Payment/services info:** All authors have declared that no financial support was received from any organization for the submitted work. **Financial relationships:** All authors have declared that they have no financial relationships at present or within the previous three years with any organizations that might have an interest in the submitted work. **Other relationships:** Robert Kramer (senior author) is the father of Hunter Kramer (corresponding author). This relationship has in no way effected the content of this manuscript.

There was no financial compensation from either party to participate in this project. .

References

1. Silve C, Jüppner H: Ollier disease. *Orphanet J Rare Dis.* 2006, 1:37. [10.1186/1750-1172-1-37](https://doi.org/10.1186/1750-1172-1-37)
2. Wang JP, Xu ZY, Bao ZQ, et al.: Ollier disease: two case reports and a review of the literature. . *Am J Transl Res.* 2018;3818-3826. [10\(11\): 3818-382s](https://doi.org/10.1111/3818-382s)
3. Markevičiūtė V, Markevičiūtė MŠ, Stravinskas M: Ollier Disease: A Case Series and Literature Review . *Acta Med Litu.* 2021;181-188. [10.15388](https://doi.org/10.15388)
4. Muffly BT, O'Shaughnessy MA, Fazal FZ, Riley SA, Shah AS, Cornwall R, Burke CS: Rare Presentation of Pediatric Multiple Enchondromatosis Limited to Single Ray or Single Nerve Distribution in the Hand: A Multicenter Case Series. *J Pediatr Orthop.* 2022, 42:e788-92. [10.1097/BPO.0000000000002189](https://doi.org/10.1097/BPO.0000000000002189)
5. Verdegaal SH, Bovée JV, Pansuriya TC, et al.: Incidence, predictive factors, and prognosis of chondrosarcoma in patients with Ollier disease and Maffucci syndrome: an international multicenter study of 161 patients. *Oncologist.* 2011, 16:1771-9. [10.1634/theoncologist.2011-0200](https://doi.org/10.1634/theoncologist.2011-0200)
6. Pansuriya TC, van Eijk R, d'Adamo P, et al.: Somatic mosaic IDH1 and IDH2 mutations are associated with enchondroma and spindle cell hemangioma in Ollier disease and Maffucci syndrome. *Nat Genet.* 2011, 43:1256-61. [10.1038/ng.1004](https://doi.org/10.1038/ng.1004)
7. D'Arienzo A, Andreani L, Sacchetti F, Colangeli S, Capanna R: Hereditary Multiple Exostoses: Current Insights. *Orthop Res Rev.* 2019, 11:199-211. [10.2147/ORR.S183979](https://doi.org/10.2147/ORR.S183979)
8. Atalay İB, Yılmaz S, Şimşek MA, Ekşioğlu MF, Güngör BŞ: Chondrosarcomas of the phalanges of the hand . *Eklemler Hastalıkları Cerrahisi.* 2018, 29:34-9. [10.5606/ehc.2018.58876](https://doi.org/10.5606/ehc.2018.58876)
9. Shariat Torbaghan S, Ashouri M, Jalayer Naderi N, Baherini N: Histopathologic Differentiation between Enchondroma and Well-differentiated Chondrosarcoma: Evaluating the Efficacy of Diagnostic Histologic Structures. *J Dent Res Dent Clin Dent Prospects.* 2011, 5:98-101. [10.5681/joddd.2011.022](https://doi.org/10.5681/joddd.2011.022)
10. Klein C, Delcourt T, Salon A, Finidori G, Glorion C, Pannier S: Surgical Treatment of Enchondromas of the Hand During Childhood in Ollier Disease. *J Hand Surg Am.* 2018, 43:946.e1-5. [10.1016/j.jhsa.2018.02.010](https://doi.org/10.1016/j.jhsa.2018.02.010)
11. Popkov D, Lascombes P, Journeau P, Popkov A: Current approaches to flexible intramedullary nailing for bone lengthening in children. *J Child Orthop.* 2016, 10:499-509. [10.1007/s11832-016-0781-1](https://doi.org/10.1007/s11832-016-0781-1)
12. Wu C, Huang Y, Huang P, Mo Y, Wang D, Ning B: New bone formation accelerates during lower limb lengthening and deformity correction in children with Ollier's disease. *J Orthop Traumatol.* 2023, 24:39. [10.1186/s10195-023-00717-3](https://doi.org/10.1186/s10195-023-00717-3)
13. Angelini A, Baracco R, Dolci A, Vigo M, Mavrogenis AF, Ruggieri P: Limb lengthening for deformities in Ollier's disease: a systematic review. *Eur J Orthop Surg Traumatol.* 2020, 30:1325-32. [10.1007/s00590-020-02692-5](https://doi.org/10.1007/s00590-020-02692-5)
14. Kadar A, Kleinstern G, Morsy M, Soreide E, Moran SL: Multiple Enchondromas of the Hand in Children: Long-Term Follow-Up of Mean 15.4 Years. *J Pediatr Orthop.* 2018, 38:543-8. [10.1097/BPO.0000000000000869](https://doi.org/10.1097/BPO.0000000000000869)
15. Kim E, Miyake J, Kataoka T, Oka K, Moritomo H, Murase T: Corticoplasty for improved appearance of hands with Ollier disease. *J Hand Surg Am.* 2012, 37:2294-9. [10.1016/j.jhsa.2012.08.006](https://doi.org/10.1016/j.jhsa.2012.08.006)