

# Eosinophilic Variant of Granulomatosis With Polyangiitis

Rui L. Fernandes <sup>1</sup>, Mariana F. Ornelas <sup>2</sup>, Ana C. Henriques <sup>1</sup>, Maria I. Correia <sup>1</sup>, Teresa Faria <sup>1</sup>

Review began 06/25/2023

Review ended 07/07/2023

Published 07/10/2023

© Copyright 2023

Fernandes et al. This is an open access article distributed under the terms of the Creative Commons Attribution License CC-BY 4.0., which permits unrestricted use, distribution, and reproduction in any medium, provided the original author and source are credited.

1. Internal Medicine, Hospital Central do Funchal - Serviço de Saúde da Região Autónoma da Madeira, Entidade Pública Empresarial da Região Autónoma da Madeira (SESARAM, EPERAM), Funchal, PRT 2. Endocrinology, Diabetes and Metabolism, Hospital Central do Funchal - Serviço de Saúde da Região Autónoma da Madeira, Entidade Pública Empresarial da Região Autónoma da Madeira (SESARAM, EPERAM), Funchal, PRT

**Corresponding author:** Rui L. Fernandes, fernandesrui@edu.ulisboa.pt

---

## Abstract

Granulomatosis with polyangiitis (GPA) is a multisystemic necrotizing vasculitis with a special tropism to the respiratory tract and the kidneys. Although uncommon, GPA may be associated with hypereosinophilia and limited organ involvement. In these cases, American College of Rheumatology/European League Against Rheumatism (ACR/EULAR) classification criteria may be insufficient to establish the diagnosis. We described a limited form of GPA, hypereosinophilia, and predominant skin involvement.

---

**Categories:** Internal Medicine, Rheumatology

**Keywords:** autoimmune-associated vasculitis, erythroderma, eosinophilic granulomatosis with polyangiitis, granulomatosis with polyangiitis, hypereosinophilia

## Introduction

Granulomatosis with polyangiitis (GPA), formerly known as Wegener granulomatosis, is a systemic vasculitis that preferentially involves medium and small-sized arteries, venules, and arterioles [1]. The histological features described in GPA consist of granulomatous inflammation around blood vessels and necrotizing vasculitis. Clinically, GPA is characterized by granulomatous inflammation of the upper and lower respiratory tract and pauci-immune glomerulonephritis. Although mild eosinophilia has been reported, significant eosinophilia is unusual with few cases reported in the literature [2]. In this circumstance, it can be challenging to distinguish GPA from eosinophilic granulomatosis with polyangiitis (EGPA) (formerly known as Churg-Strauss Syndrome) [3,4]. We present a rare case of GPA with peripheral and tissue hypereosinophilia and a skin-predominant involvement. This case report was previously presented as a meeting abstract at the 20th European Congress of Internal Medicine, 9-11 June 2022.

## Case Presentation

A 71-year-old male was admitted for a progressive pruritic erythroderma, arthritis of large joints, hoarseness, fatigue, and weight loss (Figure 1). In addition, he had a 10-year history of hypereosinophilia of undetermined significance (HEus). There was no history of fever, sinusitis, asthma, or atopy.

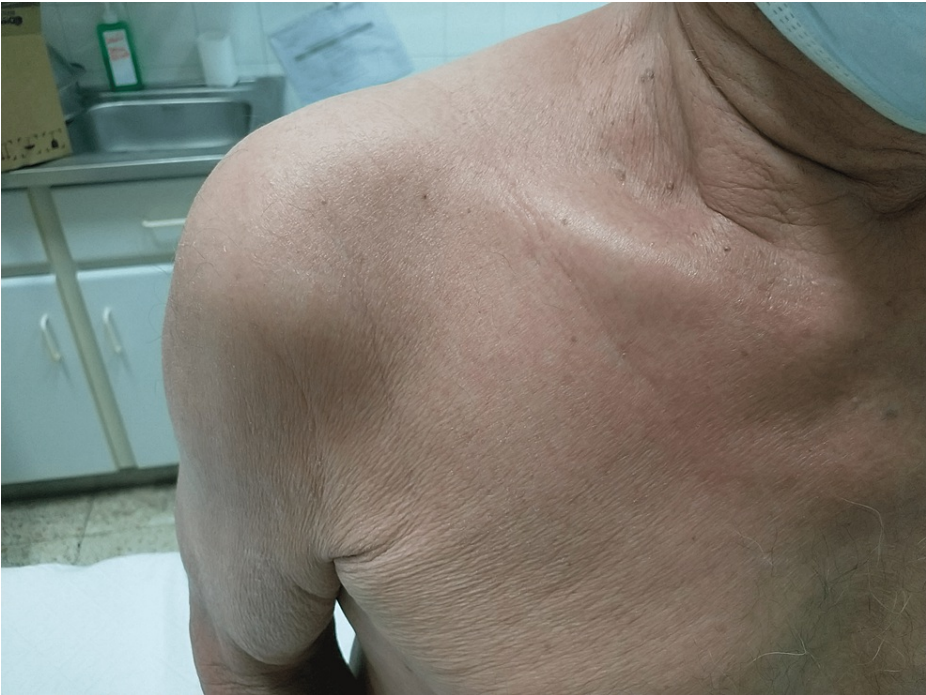

**FIGURE 1: At physical examination, skin involvement was predominant. The skin was flushed, thick, and itchy.**

His laboratory data at the emergency department showed a total white blood cell count of  $21.6 \times 10^3/\mu\text{L}$  with  $12.6 \times 10^3/\mu\text{L}$  eosinophils (58.2%). Reactive C-protein was 52.57 mg/L. Liver and renal function was normal, and urinary sediment did not show major alterations. Radiographs of chest, knees, and ankles were unremarkable. To clarify this hypereosinophilia, a broader blood study with auto-immunity and parasite infection screening was done. Immunoserology revealed positive c-anti-neutrophil cytoplasm antibodies (c-ANCA) and anti-proteinase 3 (anti-PR3) antibody was 31.4 U/L. Anti-nuclear antibodies and rheumatoid factor were negative. Immunoglobulin E was elevated ( $> 5000 \text{ kU/L}$ ) (Table 1). Stool microscopy identified rare *Strongyloides stercoralis* eggs. Blood cultures were negative.

Auto-immunity	Admission
Ac. ANCA, result	Positive
Ac. ANCA, title	1/40
Ac. ANCA, pattern	c-ANCA
c-ANCA	31.4 U/L
p-ANCA	0.3 U/L
Ac. Anti-CCP	0.3
IgE total	>5000 kU/L

**TABLE 1: Results of auto-immunity at admission**

ANCA: Anti-neutrophil cytoplasmic antibody

Computed tomography (CT) scans of chest and abdomen revealed multiple granulomas in left and right lung apices (Figure 2). Laryngoscopy was performed and showed left vocal cord palsy, in probable relation with recurrent laryngeal nerve compression by lung granuloma. Skin biopsy was compatible with angiocentric dermatitis with surrounding tissue hypereosinophilia. Later, the cranial magnetic resonance did not show any nasal or paranasal sinus mucosa alteration. Cardiac ultrasound was unremarkable.

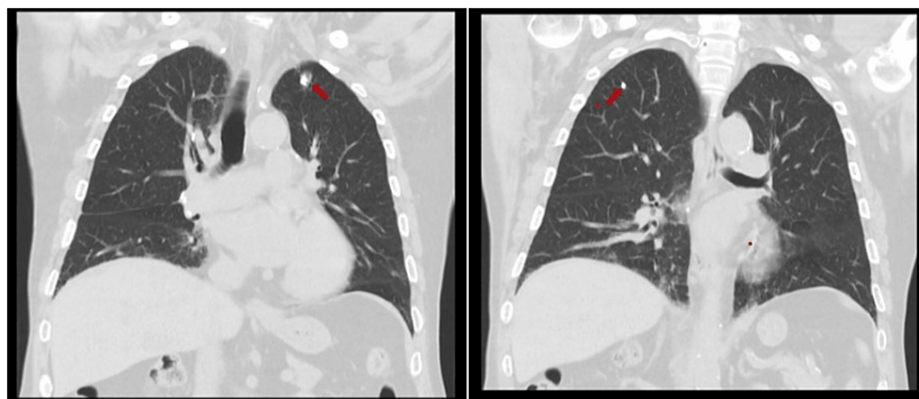

**FIGURE 2: Chest CT. Red arrows show some of the granulomas. CT scan reassessment after beginning steroids did not show modifications.**

Due to the suspicion of ANCA-associated vasculitis (AAV), the patient was started on prednisolone 1 mg/kg/day after deworming with one single dose of ivermectin. Deworming was complete and was not associated with any clinical or laboratory improvement. After starting prednisolone, there was a quick normalization of eosinophilia, as well as an improvement in constitutional symptoms and reduction of redness and pruritus of the skin. After two years of follow-up, the patient is 2.5mg prednisolone-dependent.

## Discussion

In the present case report, the patient had peripheral hypereosinophilia for several years without clinical repercussions, also known as HEus. More recently, he developed a pruritic erythema and concurrently, aggravated hypereosinophilia and hyper-IgE. The immunoserology profile and histology results are highly suggestive of AAV with tissue hypereosinophilia. In this clinical scenario, EGPA and the eosinophilic variant of GPA emerge as the main diagnoses.

These diagnoses are two distinct entities within the spectrum of eosinophilic vasculitis. While they share certain clinical and pathological features, they also exhibit significant differences. EGPA is characterized by asthma, eosinophilia, and systemic vasculitis. It typically affects multiple organ systems, including the lungs, skin, heart, gastrointestinal tract, and peripheral nerves. EGPA is often associated with allergic rhinitis, sinusitis, and nasal polyposis. Diagnostic criteria for EGPA include asthma, eosinophilia, systemic vasculitis, and histopathological evidence of eosinophilic inflammation. EGPA is commonly identified by the presence of anti-myeloperoxidase (anti-MPO) ANCA [5].

On the other hand, GPA is a necrotizing granulomatous vasculitis that primarily affects small- to medium-sized vessels. It predominantly involves the upper and lower respiratory tract and kidneys, resulting in sinusitis, pulmonary nodules, and glomerulonephritis. GPA is highly associated with the presence of anti-proteinase 3 (PR3) ANCA [6].

The eosinophilic variant of GPA represents a subtype of GPA characterized by prominent eosinophilic infiltration in affected organs. This subtype was described for the first time in 1988 [7]. Since then, a few case reports have been describing atypical presentations of GPA with preferential organ involvement [8-10]. According to the French Vasculitis Study Group, hypereosinophilia can be detected in about one-quarter of GPA patients at diagnosis [11]. This subset of patients appears to have a higher disease activity at diagnosis and more skin and neurological involvement.

In this case report, we suspect that we are dealing with an eosinophilic variant of GPA with a predominant involvement of the skin. Our hypothesis is supported by the absence of obstructive airway disease typically observed in EGPA and the presence of anti-proteinase 3 (PR3) ANCA, which is highly specific to GPA but rarely seen in EGPA (Figure 3).

Granulomatosis with Polyangiitis (GPA)	Eosinophilic Granulomatosis with Polyangiitis (EGPA)
Clinical Criteria	
<ul style="list-style-type: none"> <li>- Nasal involvement: blood discharge, ulcers, crusting, congestion, blockage, or septal defect/perforation <b>(+3)</b></li> <li>- Cartilaginous involvement (inflammation of ear or nose cartilage, hoarse voice or stridor, endobronchial involvement, or saddle nose deformity) <b>(+2)</b></li> <li>- Conductive or sensorineural hearing loss <b>(+1)</b></li> </ul>	<ul style="list-style-type: none"> <li>- Obstructive airway disease <b>(+3)</b></li> <li>- Nasal polyps <b>(+3)</b></li> <li>- Mononeuritis multiplex <b>(+1)</b></li> </ul>
Laboratory, imaging, and biopsy criteria	
<ul style="list-style-type: none"> <li>- Positive test for c-ANCA or anti-PR3 <b>(+5)</b></li> <li>- Pulmonary nodules, mass, or cavitation on chest imaging <b>(+2)</b></li> <li>- Granuloma, extravascular granulomatous inflammation, or giant cells on biopsy <b>(+2)</b></li> <li>- Inflammation, consolidation, or effusion of the nasal/paranasal sinuses, or mastoiditis on imaging <b>(+1)</b></li> <li>- Pauci-immune glomerulonephritis on biopsy <b>(+1)</b></li> <li>- Positive test for perinuclear antineutrophil cytoplasmic antibodies (p-ANCA) <b>(-1)</b></li> <li>- Blood eosinophil count <math>\geq 1 \times 10^9/L</math> <b>(-4)</b></li> </ul>	<ul style="list-style-type: none"> <li>- Blood eosinophil count <math>\geq 1 \times 10^9/L</math> <b>(+5)</b></li> <li>- Extravascular eosinophilic-predominant inflammation on biopsy <b>(+2)</b></li> <li>- Positive test for c-ANCA or anti-PR3 <b>(-3)</b></li> <li>- Hematuria <b>(-1)</b></li> </ul>

**FIGURE 3: The 2022 American College of Rheumatology (ACR)/European League Against Rheumatism (EULAR) classification criteria to GPA and EGPA. A score  $\geq 6$  is needed for classification of EGPA and  $\geq 5$  for GPA.**

ANCA: Anti-neutrophil cytoplasmic antibody

Other hypotheses, like asthma and allergic bronchopulmonary aspergillosis, are implausible. The patient has no personal or family history of atopy. On the other hand, it has no clinical manifestations or CT scan changes compatible with ABPA. Lastly, although infrequent, elevated levels of IgE have been described in GPA and parasite eradication did not change IgE levels [12].

Furthermore, different classification criteria and scoring systems are employed to aid in diagnosis, assess disease severity, and guide treatment decisions. One of the most established is the “Revised 2011 Five Factor Score (FFS)”, which is a primarily prognostic tool based on factors such as age > 65 years, cardiac symptoms, gastrointestinal involvement, renal insufficiency, and absence of ear-nose-throat (ENT) manifestations [13]. Our patient has a score of 2 points (age > 65 years and absence of ENT manifestations) which is considered to have a poor prognosis and necessitates the need for a more aggressive immunosuppression [14].

In this particular case, the decision to initiate remission induction therapy solely with corticosteroids was primarily based on the patient's clinical stability. Due to the favorable response observed, it was deemed appropriate to continue with this treatment strategy. Presently, the patient is receiving a dose of 2.5mg of prednisolone. Previous attempts to discontinue the medication resulted in a subsequent rise in eosinophil levels, prompting the decision not to suspend it again. In summary, EGPA and the eosinophilic variant of GPA represent distinct subsets within the spectrum of eosinophilic vasculitis. A comprehensive evaluation, including clinical, serological, and histopathological findings, is crucial for accurate diagnosis and appropriate management of these conditions.

### Conclusions

In conclusion, GPA is a vasculitis with a special tropism to the lungs and kidneys and rarely associated with hypereosinophilia. However, the clinician should be aware of a subset of GPA with hypereosinophilia, sharing aspects with EGPA, and limited organ involvement. In our clinical case, the patient has a predominant cutaneous vasculitis with peripheral and tissue hypereosinophilia, and the diagnosis of GPA was supported by histology and immunoserology patterns.

### Additional Information

#### Disclosures

**Human subjects:** Consent was obtained or waived by all participants in this study. **Conflicts of interest:** In compliance with the ICMJE uniform disclosure form, all authors declare the following: **Payment/services info:** All authors have declared that no financial support was received from any organization for the submitted work. **Financial relationships:** All authors have declared that they have no financial relationships at present or within the previous three years with any organizations that might have an interest in the submitted work. **Other relationships:** All authors have declared that there are no other

relationships or activities that could appear to have influenced the submitted work.

## References

1. Jennette JC, Falk RJ, Bacon PA, et al.: 2012 revised International Chapel Hill Consensus Conference Nomenclature of Vasculitides. *Arthritis Rheum.* 2013, 65:1-11. [10.1002/art.37715](https://doi.org/10.1002/art.37715)
2. Shoda H, Kanda H, Tanaka R, Komagata Y, Misaki Y, Yamamoto K: Wegener's granulomatosis with eosinophilia. *Intern Med.* 2005, 44:750-3. [10.2169/internalmedicine.44.750](https://doi.org/10.2169/internalmedicine.44.750)
3. Quan MV, Frankel SK, Maleki-Fischbach M, Tan LD: A rare case report of polyangiitis overlap syndrome: granulomatosis with polyangiitis and eosinophilic granulomatosis with polyangiitis. *BMC Pulm Med.* 2018, 18:181. [10.1186/s12890-018-0733-2](https://doi.org/10.1186/s12890-018-0733-2)
4. Kamali S, Kasapoglu E, Aktürk F, et al.: Eosinophilia and hyperimmunoglobulinemia E as the presenting manifestations of Wegener's granulomatosis. *Clin Rheumatol.* 2003, 22:333-5. [10.1007/s10067-003-0725-2](https://doi.org/10.1007/s10067-003-0725-2)
5. Grayson PC, Ponte C, Suppiah R, et al.: 2022 American College of Rheumatology/European Alliance of Associations for Rheumatology Classification Criteria for eosinophilic granulomatosis with polyangiitis. *Ann Rheum Dis.* 2022, 81:309-14. [10.1136/annrheumdis-2021-221794](https://doi.org/10.1136/annrheumdis-2021-221794)
6. Robson JC, Grayson PC, Ponte C, et al.: College of Rheumatology/European Alliance of Associations for Rheumatology Classification Criteria for Granulomatosis With Polyangiitis. *Arthritis Rheumatol.* 2022, 74:393-9.
7. Yousem SA, Lombard CM: The eosinophilic variant of Wegener's granulomatosis. *Hum Pathol.* 1988, 19:682-8. [10.1016/s0046-8177\(88\)80174-6](https://doi.org/10.1016/s0046-8177(88)80174-6)
8. Andrada-Elena M, Ioana TT, Mihaela FM, Irina-Elena C, Andrei TI, Florian B: Wegener's granulomatosis with orbital involvement: case report and literature review. *Rom J Ophthalmol.* 2021, 65:93-7. [10.22336/rjo.2021.19](https://doi.org/10.22336/rjo.2021.19)
9. Al-Hakami H, Al-Arfaj AS, Al-Sohaibani M, Khalil NA: An eosinophilic variant granulomatosis with polyangiitis involving the dura, bilateral orbits, and mastoids. *Saudi Med J.* 2016, 37:690-3. [10.15537/Smj.2016.6.14718](https://doi.org/10.15537/Smj.2016.6.14718)
10. Zheng Z, Ding J, Li X, Wu Z: Gastric presentation (vasculitis) mimics a gastric cancer as initial symptom in granulomatosis with polyangiitis: a case report and review of the literature. *Rheumatol Int.* 2015, 35:1925-9. [10.1007/s00296-015-3334-x](https://doi.org/10.1007/s00296-015-3334-x)
11. Iudici M, Puéchal X, Pagnoux C, et al.: Significance of eosinophilia in granulomatosis with polyangiitis: data from the French Vasculitis Study Group Registry. *Rheumatology (Oxford).* 2022, 61:1211-6. [10.1093/rheumatology/keab495](https://doi.org/10.1093/rheumatology/keab495)
12. Conn DL, Gleich GJ, DeRemee RA, McDonald TJ: Raised serum immunoglobulin E in Wegener's granulomatosis. *Ann Rheum Dis.* 1976, 35:377-80. [10.1136/ard.35.4.377](https://doi.org/10.1136/ard.35.4.377)
13. Guillevin L, Pagnoux C, Seror R, Mahr A, Mouthon L, Toumelin PL: The Five-Factor Score revisited: assessment of prognoses of systemic necrotizing vasculitides based on the French Vasculitis Study Group (FVSG) cohort. *Medicine (Baltimore).* 2011, 90:19-27. [10.1097/MD.0b013e318205a4c6](https://doi.org/10.1097/MD.0b013e318205a4c6)
14. Terrier B, Darbon R, Durel CA, et al.: French recommendations for the management of systemic necrotizing vasculitides (polyarteritis nodosa and ANCA-associated vasculitides). *Orphanet J Rare Dis.* 2020, 15:351. [10.1186/s13023-020-01621-3](https://doi.org/10.1186/s13023-020-01621-3)