

Sciatica Caused by Perineural Spread of Prostate Cancer

Review began 04/02/2023

Review ended 04/21/2023

Published 04/24/2023

© Copyright 2023

Katsumi et al. This is an open access article distributed under the terms of the Creative Commons Attribution License CC-BY 4.0., which permits unrestricted use, distribution, and reproduction in any medium, provided the original author and source are credited.

Shunsuke Katsumi ¹, Shigeru Soshi ¹, Takayoshi Kajiwara ¹, Mitsuru Saito ¹

1. Department of Orthopedic Surgery, The Jikei University School of Medicine, Tokyo, JPN

Corresponding author: Shunsuke Katsumi, shnsktsm@gmail.com

Abstract

An 81-year-old man with a history of prostate cancer developed sciatica and underwent L4/5 laminectomy followed by L5/S1 transforaminal lumbar interbody fusion. Postoperatively, pain improved temporarily, then deteriorated. Tumor resection was performed after enhanced magnetic resonance imaging showed a mass distal to the left greater sciatic foramen. Histopathological examination showed the perineural spread of prostate cancer to the sciatic nerve. Developments in diagnostic imaging have revealed that prostate cancer can undergo perineural spread. Imaging studies are essential when sciatica is diagnosed in patients with a history of prostate cancer.

Categories: Orthopedics

Keywords: sciatica, prostate cancer, perineural spread, sciatic nerve, metastasis, spine surgery, degenerative lumbar disease

Introduction

Prostate cancer is the most common tumor in elderly men [1]. Prostate cancer usually metastasizes to the bones and lymph nodes or invades directly into the surrounding tissue. However, prostate cancer can, on rare occasions, metastasize into the pelvic plexus or sciatic nerve. In such cases, cancer progression does not occur by hematogenous metastasis, lymphatic metastasis, or direct invasion but rather spreads via the perineurium [2]. This report describes a rare case of sciatica due to the perineural spread of prostate cancer to the pelvic plexus. The patient, in this case, underwent multiple operations because of the difficulty of differentiating the pathology from degenerative lumbar disease.

Case Presentation

An 81-year-old man had undergone total prostatectomy and endocrine therapy for prostate cancer 16 years earlier, with no recurrence observed until this presentation. The only other relevant medical history was hypertension. His chief complaint was left sciatica, and stenosis of the L4/5 spinal canal was diagnosed. Decompression surgery was then performed in another hospital. Left leg pain remained postoperatively, and the patient visited our hospital. Although the results of motor and sensory examinations were normal, he experienced difficulty walking due to intermittent claudication and severe pain in the left buttock and posterior thigh. Straight leg raising tests showed negative results bilaterally. Patellar and Achilles tendon reflexes were normal. Blood biochemical tests showed a mildly elevated prostate-specific antigen (PSA) level of 10.93 ng/ml but no other abnormalities. Magnetic resonance imaging (MRI) did not show any spinal canal stenosis, including at the previous surgery site at L4/5. However, foraminal stenosis was observed at the left L5/S1 level. A left L5 nerve root block was performed, confirming referred pain and providing pain relief (numerical rating score: from 10 before block to 5 after block). Based on these findings, we diagnosed L5/S1 foraminal stenosis and performed decompression surgery with transforaminal lumbar interbody fusion (Figures 1, 2).

How to cite this article

Katsumi S, Soshi S, Kajiwara T, et al. (April 24, 2023) Sciatica Caused by Perineural Spread of Prostate Cancer. Cureus 15(4): e38057. DOI 10.7759/cureus.38057

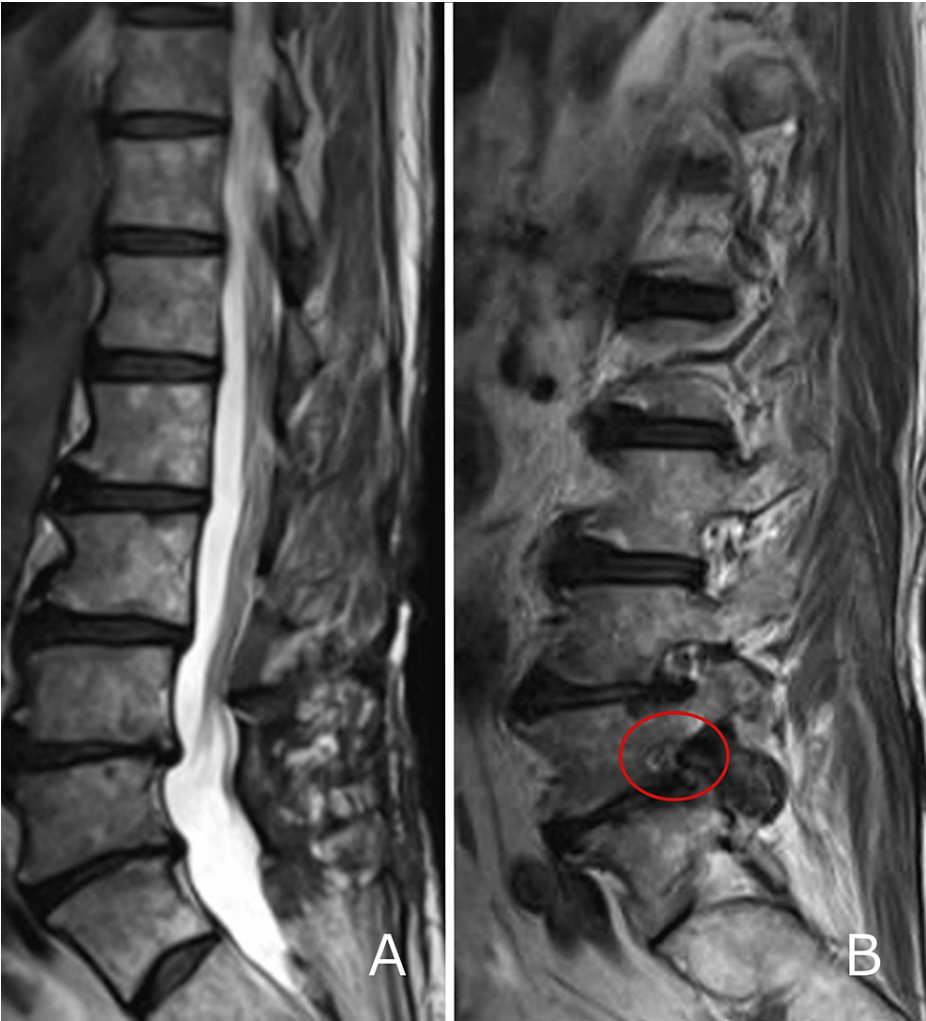

FIGURE 1: Preoperative T2-weighted magnetic resonance imaging

(A) No stenosis of the spinal canal is evident. (B) Stenosis is apparent at the left L5/S1 foramen.

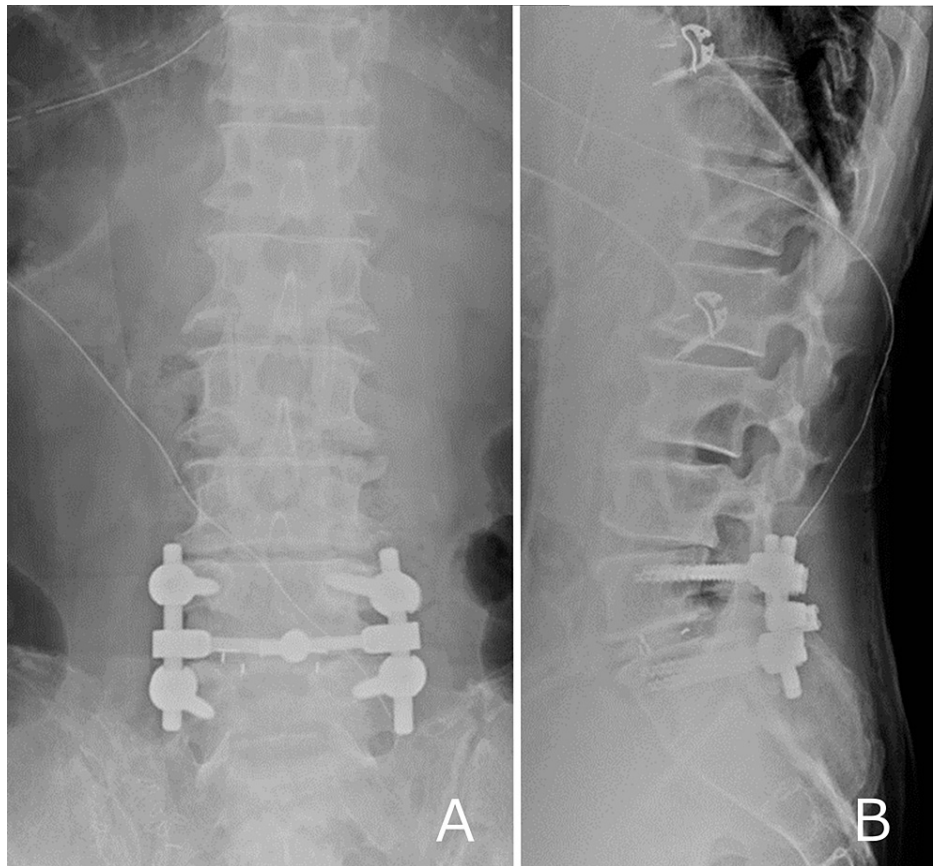

FIGURE 2: Postoperative X-ray images

After L5/S1 transforaminal lumbar interbody fusion. (A) Anteroposterior view. (B) Lateral view.

Intraoperative findings showed severe stenosis at the L5/S1 intervertebral foramen but mild stenosis at the L5/S1 disc level. Postoperatively, left buttock pain improved temporarily before deteriorating within a few weeks. Tenderness was identified at the Valleix points in the sciatic notch and posterior thigh. The postoperative status of the lumbar spine was examined, with no obvious findings on MRI. A pathology other than a lumbar lesion was therefore suspected, and the pelvis was explored on MRI. Enhanced MRI revealed a mass showing homogeneous contrast with indistinct borders distal to the left greater sciatic foramen (Figure 3).

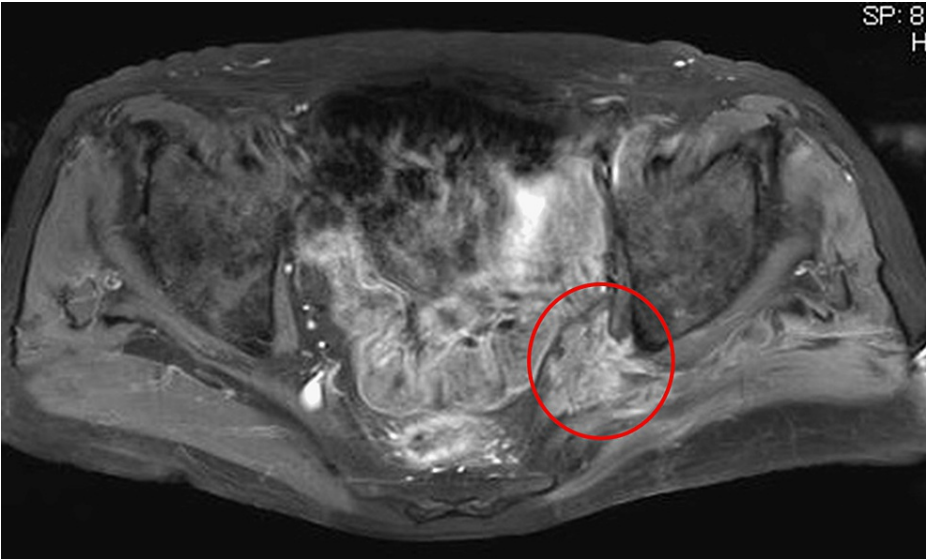

FIGURE 3: Pelvic enhanced magnetic resonance imaging

Enhanced magnetic resonance imaging (MRI) shows a mass with indistinct borders and homogeneous contrast in the region of the left greater sciatic foramen.

On suspicion that the sciatic nerve pain was attributable to a tumor, tissue around the sciatic nerve was resected along with part of the sciatic nerve. The pain improved immediately after this surgery (Figure 4).

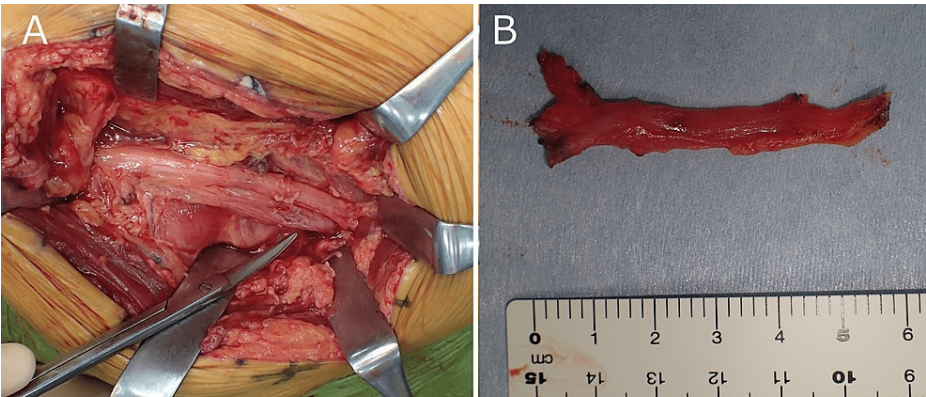

FIGURE 4: Intraoperative images

(A) Intraoperative photograph. (B) A resected specimen of the perineural sciatic nerve at the site shows contrast enhancement on magnetic resonance imaging (MRI).

Histopathological examination revealed that the tumor was concentrated around the perineurium, with some tumors also present in the endoneurium. Immunostaining showed positive results for PSA. On the other hand, no tumor was identified in the epineurium, leading to the diagnosis of the perineural spread of prostate cancer (Figure 5).

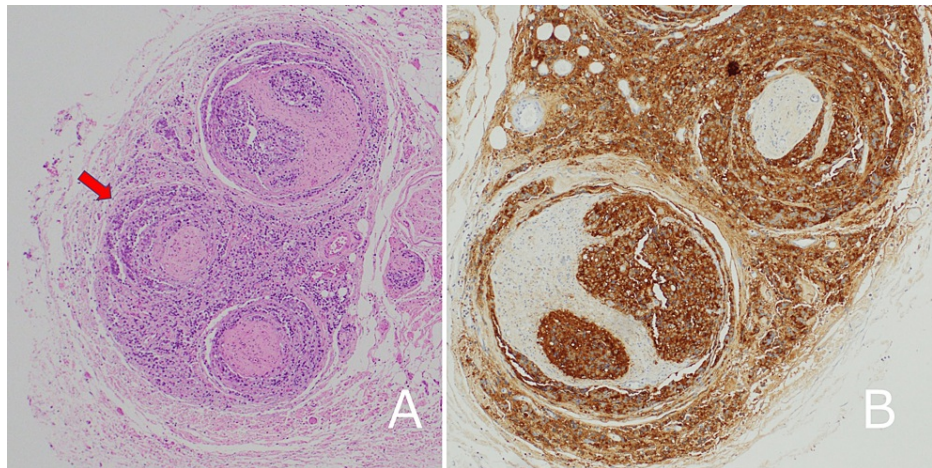

FIGURE 5: Histopathological images of the resected specimen.

(A) The tumor is confined to the perineurium (arrow). Hematoxylin and eosin staining (HE); 40× magnification. (B) Positive immunohistochemical staining for prostate-specific antigen in tumor cells; 100× magnification.

As of one year postoperatively, the patient had experienced no recurrence of pain.

Discussion

In Japanese men, morbidity rates for prostate cancer exceeded those for gastric cancer in 2018 and seem likely to keep increasing [1]. In addition, because of the good five-year survival rate, the number of patients with prostate cancer is steadily increasing [3]. Moreover, considering that bone metastasis is very common among those patients, orthopedic treatment is quite important.

Most cases of sciatica are due to lumbar disease, such as spinal canal stenosis, disc herniation [4], or intraspinal tumors (schwannoma, meningioma) [5]. On the other hand, a few cases involve tumors in the retroperitoneal space (rectal cancer, gynecological and prostatic malignancies, urinary bladder carcinoma, retroperitoneal sarcoma), trauma, infection, gynecological disease, or pisiform muscle syndrome [6,7]. When performing spinal surgery, all of these possibilities must be considered, and a precise diagnosis must be made. Among women, endometriosis, ovarian cysts, and pregnancy can cause sciatica [8]. Osteoporotic vertebral fractures and fragility fractures of the sacrum can also cause sciatica. We should pay attention to occult fractures of the sacrum in elderly individuals [9] because an obvious history of trauma is often lacking. Infections such as spondylodiscitis and abscesses in the iliopsoas muscle, pelvic cavity, or gluteal muscle [10] should be suspected when fever or a worsening inflammatory response is present.

Prostate cancer is known to metastasize via the lymphatic system to pelvic or abdominal lymph nodes or hematogenous to the bone. Invasion of the lumbosacral plexus by prostate cancer is usually attributed to direct invasion of the plexus, either by the prostate cancer itself or by metastases adjacent to the plexus. In the present case, direct invasion of the epineurium, the outermost portion of the peripheral nerves, would have been suspected. However, in 2006, Ladha et al. reported the first case in which prostate cancer invasion was confined to the endoneurium of the lumbosacral plexus with no evidence of pelvic or extraprostatic invasion [2]. This suggested a different pattern of invasion from previous reports. In 2010, Hébert-Blouin et al. retrospectively evaluated MRI findings from patients diagnosed with lumbosacral plexus disorders due to prostate cancer and reported the histological findings after a biopsy of the sciatic nerve showed perineural spread from the pelvic plexus to the lumbosacral plexus and the sciatic or sacral spinal nerves [11]. Malignant melanoma of the head and neck has been reported to show retrograde spread along the cutaneous nerves and invasion of the central intracranial nerves [12]. We, therefore, supposed that retrograde perineural spread along the nerves innervating the prostate (S2-4) could occur in the same manner as a perineural spread. In 2013, Babu et al. reported that high-resolution MRI and positron emission tomography CT (PET-CT) with intrarectal coils are useful for diagnosing perineural spread [13]. In an MRI of the lumbar spine, fat-suppressed 3-dimensional coronal imaging might be useful to reveal the lesion not only in foraminal portions but also at extra-foraminal portions, although abnormal findings in those regions can be difficult to identify on axial images. We recommend both pelvic MRI and PET-CT for patients who have undergone previous treatment for prostate cancer, particularly in patients who show severe sciatica.

Similar to previous reports, the current case showed MRI findings consistent with enhancement along the sciatic nerve, pathological evidence of metastasis localized to the endoneurium, and sciatica. A literature search identified eight cases of perineural spread due to prostate cancer [14]. Among the patients, seven had unilateral sciatica, while one had bilateral sciatica. Additionally, six of the eight patients showed muscle weakness, and seven displayed sensory disturbances. Precise mechanisms underlying sciatic nerve pain due

to the perineural spread of prostate cancer have taken a long time to clarify (meantime, 9.3 years; range, 3 months to 18 years). Compared to sciatica caused by lumbar degenerative disease, sciatic nerve pain due to the perineural spread of prostate cancer may be more severe. Although patients with lumbar degenerative disease and the current patient with prostate cancer presented with sciatica, it is difficult to distinguish between the two diseases based on the effect of nerve root blocks, as both types of pain can be reduced by such blocks. The most notable feature of the current case was that a long period elapsed between the diagnosis of prostate cancer and the onset of the first symptoms, with sciatic nerve pain occurring 15 years after the prostate cancer diagnosis. The treatment histories and disease durations of patients with perineural spread were diverse. Regardless of the treatment of prostate cancer, we believe that all prostate cancer patients who develop sciatica should have an MRI or PET-CT. Spine and orthopedic surgeons should be aware of the possibility of this condition and should not overlook it.

Conclusions

We have described a case of sciatica caused by the perineural spread of prostate cancer. With the development of diagnostic imaging modalities such as MRI and PET-CT, perineural spread from prostate cancer has become evident as a possibility. We, as orthopedic surgeons, must keep this condition in mind and perform imaging studies when diagnosing sciatica in a patient with a history of prostate cancer.

Additional Information

Disclosures

Human subjects: Consent was obtained or waived by all participants in this study. **Conflicts of interest:** In compliance with the ICMJE uniform disclosure form, all authors declare the following: **Payment/services info:** All authors have declared that no financial support was received from any organization for the submitted work. **Financial relationships:** All authors have declared that they have no financial relationships at present or within the previous three years with any organizations that might have an interest in the submitted work. **Other relationships:** All authors have declared that there are no other relationships or activities that could appear to have influenced the submitted work.

References

- Katanoda K, Hori M, Saito E, et al.: Updated trends in cancer in Japan: incidence in 1985-2015 and mortality in 1958-2018-A sign of decrease in cancer incidence. *J Epidemiol.* 2021, 31:426-50. [10.2188/jea.JE20200416](#)
- Ladha SS, Spinner RJ, Suarez GA, Amrami KK, Dyck PJ: Neoplastic lumbosacral radiculoplexopathy in prostate cancer by direct perineural spread: an unusual entity. *Muscle Nerve.* 2006, 34:659-65. [10.1002/mus.20597](#)
- Matsuda T, Ajiki W, Marugame T, Ioka A, Tsukuma H, Sobue T: Population-based survival of cancer patients diagnosed between 1993 and 1999 in Japan: a chronological and international comparative study. *Jpn J Clin Oncol.* 2011, 41:40-51. [10.1093/jco/hyq167](#)
- Ailianou A, Fitsiori A, Syrogiannopoulou A, et al.: Review of the principal extra spinal pathologies causing sciatica and new MRI approaches. *Br J Radiol.* 2012, 85:672-81. [10.1259/bjr/84443179](#)
- Savva E, Vargas MI, Beaulieu JY, Truffert A, Burkhardt K, Lobrinus JA, Burkhardt PR: Giant plexiform neurofibroma in neurofibromatosis type 1. *Arch Neurol.* 2010, 67:356-7. [10.1001/archneurol.2009.338](#)
- Jensen RK, Kongsted A, Kjaer P, Koes B: Diagnosis and treatment of sciatica. *BMJ.* 2019, 367:l6273. [10.1136/bmj.l6273](#)
- Robinson DR: Piriformis syndrome in relation to sciatic pain. *Am J Surg.* 1947, 73:355-8. [10.1016/0002-9610\(47\)90345-0](#)
- Yoshimoto M, Kawaguchi S, Takebayashi T, et al.: Diagnostic features of sciatica without lumbar nerve root compression. *J Spinal Disord Tech.* 2009, 22:328-33. [10.1097/BSD.0b013e31817dc46d](#)
- Tamaki Y, Nagamachi A, Inoue K, et al.: Incidence and clinical features of sacral insufficiency fracture in the emergency department. *Am J Emerg Med.* 2017, 35:1314-6. [10.1016/j.ajem.2017.03.037](#)
- Shields DW, Robinson PG: Iliopsoas abscess masquerading as 'sciatica'. *BMJ Case Rep.* 2012, 2012:10.1136/bcr-2012-007419
- Hébert-Blouin MN, Amrami KK, Myers RP, Hanna AS, Spinner RJ: Adenocarcinoma of the prostate involving the lumbosacral plexus: MRI evidence to support direct perineural spread. *Acta Neurochir (Wien).* 2010, 152:1567-76. [10.1007/s00701-010-0682-x](#)
- Chang PC, Fischbein NJ, McCalmont TH, et al.: Perineural spread of malignant melanoma of the head and neck: clinical and imaging features. *AJNR Am J Neuroradiol.* 2004, 25:5-11.
- Babu MA, Spinner RJ, Dyck PJ, Amrami KK, Nathan MA, Kawashima A, Howe BM: Recurrent prostatic adenocarcinoma with perineural spread to the lumbosacral plexus and sciatic nerve: comparing high resolution MRI with torso and endorectal coils and F-18 FDG and C-11 choline PET/CT. *Abdom Imaging.* 2013, 38:1155-60. [10.1007/s00261-013-9991-x](#)
- Capek S, Howe BM, Amrami KK, Spinner RJ: Perineural spread of pelvic malignancies to the lumbosacral plexus and beyond: clinical and imaging patterns. *Neurosurg Focus.* 2015, 39:E14. [10.3171/2015.7.FOCUS15209](#)