

# Thrombotic Thrombocytopenic Purpura Associated with Dermatomyositis

Zohra R. Malik <sup>1</sup>, Amir Shahbaz <sup>2</sup>, Kashif Aziz <sup>3</sup>, Zareen Razaq <sup>4</sup>, Muhammad Umair <sup>5</sup>, Issac Sachmechi <sup>2</sup>

1. Internal Medicine, Icahn School of Medicine at Mount Sinai/Queens Hospital Center, New York City, USA 2. Internal Medicine, Icahn School of Medicine at Mount Sinai/Queens Hospital Center, New York, USA 3. Internal Medicine, Icahn School of Medicine at Mount Sinai Queens Hospital Center, New York, USA 4. Internal Medicine, Postgraduate Trainee, Ghurki Trust Hospital, Lahore Medical & Dental College, Lahore, PAK 5. Internal Medicine, Icahn School of Medicine at Mount Sinai Queen Hospital Center, West Hempstead, USA

**Corresponding author:** Zohra R. Malik, zohrarazaq@gmail.com

---

## Abstract

Dermatomyositis and thrombotic thrombocytopenic purpura (TTP) are both rare diseases. TTP is a blood abnormality in which blood clots form in blood vessels leading to fatal outcomes. Dermatomyositis is an inflammatory myopathy which causes a distinctive skin rash and muscle weakness. We are hereby presenting the case of a 27-year-old female who presented with characteristic skin findings on the face pathognomic of dermatomyositis and further investigation revealed that she had underlying TTP.

---

**Categories:** Dermatology, Emergency Medicine, Internal Medicine

**Keywords:** dermatomyositis, thrombotic thrombocytopenic purpura (ttp), plasmapheresis

## Introduction

Dermatomyositis is an idiopathic inflammatory myopathy that is characterized by the features of proximal skeletal muscle weakness and by evidence of muscle inflammation [1]. Dermatomyositis is associated with a variety of characteristic skin manifestations [2]. Thrombotic thrombocytopenic purpura (TTP) is a thrombotic microangiopathy caused by the severely reduced activity of the von Willebrand factor-cleaving protease ADAMTS13. It is characterized by small-vessel platelet-rich thrombi that cause thrombocytopenia and microangiopathic hemolytic anemia (MAHA). Some patients may have neurologic abnormalities, mild renal insufficiency, and low-grade fever. Most cases of TTP are acquired, caused by autoantibody inhibition of ADAMTS13 activity. Hereditary TTP, caused by ADAMTS13 gene-mutations, is much less common [3].

## Case Presentation

A 27-year-old female with no past medical or surgical history was admitted with complaints of fever, altered consciousness and hypotension. She reported a rash on the face that has been there for the last one year which did not respond to topical treatment with steroids. She did not have any history of contact with sick people and had not traveled recently. Physical examination revealed typical physical signs of dermatomyositis i.e. heliotrope rash as shown in Figure 1.

Received 08/13/2018  
Review began 08/14/2018  
Review ended 08/16/2018  
Published 08/20/2018

© Copyright 2018

Malik et al. This is an open access article distributed under the terms of the Creative Commons Attribution License CC-BY 3.0., which permits unrestricted use, distribution, and reproduction in any medium, provided the original author and source are credited.

### How to cite this article

Malik Z R, Shahbaz A, Aziz K, et al. (August 20, 2018) Thrombotic Thrombocytopenic Purpura Associated with Dermatomyositis. Cureus 10(8): e3161. DOI 10.7759/cureus.3161



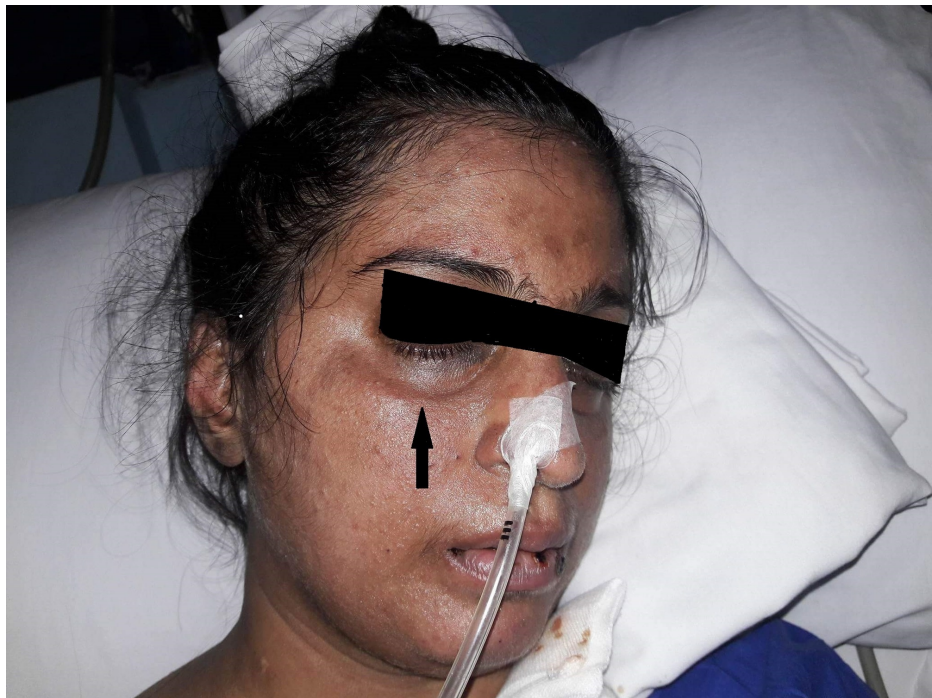

**FIGURE 1: Heliotrope Rash**

Lab work up showed hemoglobin concentration 8.5 g/dl (normal = 12.3-15.5 g/dl), hematocrit 0.28 (normal 0.35-0.44), red blood cells  $3.30 \times 10^{12}/L$  (normal  $4.2-5.2 \times 10^{12}/L$ , platelet count 40,000/ul (normal = 150,000-450,000/ul), lactate dehydrogenase (LDH) 814 IU/L (normal < 200 IU/L), total bilirubin was 2.2mg/dl (normal = 0.1-1.2mg/dl), prothrombin time (PT) 16 sec (normal = 12-14 sec), activated partial thromboplastin time (aPTT) 38 sec (normal < 35 sec), blood urea nitrogen (BUN) 42 mg/dL (normal 7-20 mg/dl), creatinine 3.5 mg/dL (normal 0.5-1.1 mg/dl). Spinal tap, urinalysis and blood cultures were negative, ruling out any infectious etiology of presentation. A diagnosis of TTP was made owing to presence of fever, altered state of consciousness, renal failure, anemia and thrombocytopenia. Antinuclear antibody (ANA) and anti Jo were positive consistent with autoimmune etiology of dermatomyositis. Patient was treated with plasmapheresis and her condition improved.

## Discussion

The diagnosis of TTP in our case was made based on clinical and laboratory findings of fever, hemolytic anemia, thrombocytopenia, neurological symptoms and renal failure. Although TTP usually occurs without other underlying diseases, some cases have been reported in association with a variety of conditions such as pregnancy, infections, toxins and autoimmune disorders [4]. In order to diagnose TTP in the acute phase of the disease, it is not essential to assay ADAMTS13 [5]. After having ruled out other thrombotic microangiopathies, patients can still be appropriately diagnosed with TTP without the ADAMTS13 assay. There is no effective therapy for TTP, but plasma therapy (plasma exchange, plasmapheresis or infusion), alone or combined with other forms of therapy, can dramatically improve the prognosis of patients with TTP, although the mechanism by which the therapy works is not well understood [6]. The decision to implement plasma therapy (infusion in patients with an inherited disease, exchange in acquired disease) does not warrant the availability of ADAMTS13 values in real time [5]. Other forms of therapy are corticosteroids, antiplatelet agents, high doses of immunoglobulin and vincristine [7-10]. A splenectomy is a treatment option of last resort [11]. As per our patient, there seems to be an association between dermatomyositis and TTP. In the review of the literature, we found only three cases of dermatomyositis complicated by TTP [12-14]. Early diagnosis and prompt treatment with plasmapheresis may improve the outcome of TTP patients with dermatomyositis [6]. Physicians should keep in mind that TTP occasionally arises as a serious complication of dermatomyositis and anyone presenting with a heliotrope rash and symptoms suggestive of TTP should be further investigated, as prompt treatment is the key to survival.

## Conclusions

The possibility of an association of TTP with dermatomyositis should always be considered especially in a person presenting with characteristic skin finding of heliotrope rash, fever, altered levels of consciousness, renal function abnormalities, anemia and thrombocytopenia.

## Additional Information

## Disclosures

**Human subjects:** Consent was obtained by all participants in this study. **Conflicts of interest:** In compliance with the ICMJE uniform disclosure form, all authors declare the following: **Payment/services info:** All authors have declared that no financial support was received from any organization for the submitted work. **Financial relationships:** All authors have declared that they have no financial relationships at present or within the previous three years with any organizations that might have an interest in the submitted work. **Other relationships:** All authors have declared that there are no other relationships or activities that could appear to have influenced the submitted work.

## References

1. Dalakas MC, Hohlfeld R: Polymyositis and dermatomyositis. *Lancet*. 2003, 362:971-82. [10.1016/S0140-6736\(03\)14368-1](#)
2. Marvi U, Chung L, Fiorentino DF: Clinical presentation and evaluation of dermatomyositis. *Indian J Dermatol*. 2012, 57:375-81. [10.4103/0019-5154.100486](#)
3. Tsai HM: Thrombotic thrombocytopenic purpura: a thrombotic disorder caused by ADAMTS13 deficiency. *Hematol Oncol Clin North Am*. 2007, 21:609-32. [10.1016/j.hoc.2007.06.003](#)
4. Lämmle B, Kremer Hovinga JA, Alberio L: Thrombotic thrombocytopenic purpura. *J Thromb Haemost*. 2005, 3:1663-75. [10.1111/j.1538-7836.2005.01425.x](#)
5. Mannucci PM, Peyvandi F: TTP and ADAMTS13 when is testing appropriate?. *Hematology Am Soc Hematol Educ Program*. 2007, 121-6. [10.1182/asheducation-2007.1.121](#)
6. McLeod BC, Wu KK, Knospe WH: Plasmapheresis in thrombotic thrombocytopenic purpura. *Arch Intern Med*. 1980, 140:1059-60. [10.1001/archinte.1980.00330190071022](#)
7. Revell P, Slater NG: Antiplatelet therapy in thrombotic thrombocytopenic purpura. *Lancet*. 1992, 340:851-2. [10.1016/0140-6736\(92\)92727-W](#)
8. Fitzgerald GA, Maas RL, Stein R, Oates JA, Roberts LJ: Intravenous prostacyclin in thrombotic thrombocytopenic purpura. *Ann Intern Med*. 1981, 95:319-22. [10.7326/0003-4819-95-3-319](#)
9. Gutterman LA, Stevenson TD: Treatment of thrombotic thrombocytopenic purpura with vincristine. *JAMA*. 1982, 247:1433-6. [10.1001/JAMA.1982.03320350037025](#)
10. Raniele DP, Opsahl JA, Kjellstrand CM: Should intravenous immunoglobulin G be first-line treatment for acute thrombotic thrombocytopenic purpura? Case report and review of the literature. *Am J Kidney Dis*. 1991, 18:264-8. [10.1016/S0272-6386\(12\)80888-2](#)
11. Hoffkes HG, Weber F, Uppenkamp M, et al.: Recovery by splenectomy in patients with relapsed thrombotic thrombocytopenic purpura and treatment failure to plasma exchange. *Semin Thromb Hemost*. 1995, 21:161-5. [10.1055/s-2007-1000391](#)
12. Miyaoka Y, Urano Y, Nameda Y, et al.: A case of dermatomyositis complicated by thrombotic thrombocytopenic purpura. *Dermatology*. 1997, 194:68-71. [10.1159/000246062](#)
13. Knox-Macaulay HH, Adil SN, Ahmed EM: Acute thrombotic thrombocytopenic purpura following doxycycline treatment of Chlamydia pneumoniae infection in a patient with dermatomyositis. *Clin Lab Haematol*. 2004, 26:147-51. [10.1111/j.1365-2257.2004.00594.x](#)
14. Goldzweig O, Nanda K, Berry S, Bukulmez H: Case of juvenile dermatomyositis (JDM), thrombotic thrombocytopenic purpura (TTP), and Purtscher retinopathy. *Pediatr Rheumatol Online J*. 2012, 10:66. Accessed: August 20, 2018: [10.1186/1546-0096-10-S1-A66](#)