

# A Switch of an Idea: Simultaneous High Tibial Osteotomy and Lateral Meniscal Allograft Transplantation

Wonchul Choi <sup>1</sup>

1. Department of Orthopaedics, CHA University, Cha Bundang Medical Center, Sunnam, KOR

✉ **Corresponding author:** Wonchul Choi, wcosdoc@gmail.com

Disclosures can be found in Additional Information at the end of the article

---

## Abstract

High tibial osteotomy (HTO) has been regarded as an effective treatment modality for isolated medial compartment knee osteoarthritis (OA) with varus deformity. However, management for relatively young active patients with both varus-aligned medial compartment knee OA and symptomatic irreparable lateral meniscus tear can be challenging. In this situation, correction of varus alignment by HTO and restoring the function of the lateral meniscus by meniscal allograft transplantation (MAT) can be a possible solution. We present the clinical result and technical considerations for a case of varus-aligned medial compartment OA combined with lateral meniscus tear treated by simultaneously performed medial open wedge HTO and lateral MAT.

---

**Categories:** Orthopedics, Transplantation

**Keywords:** lateral meniscus, meniscal allograft transplantation, high tibial osteotomy

## Introduction

High tibial osteotomy (HTO) is an established procedure for the treatment of patients with medial compartmental osteoarthritis (OA) and varus alignment of the knee, particularly in young and/or active individuals. Medial open wedge HTO has become more popular due to the improvement of surgical technique and fixation devices. Conventional HTO aims to shift the mechanical axis from medial to lateral compartment of the knee in order to decrease the loading on the arthritic medial side. However, this shift may result in increased load on lateral compartment [1, 2]. Therefore, little treatment option exists for young active patients with both varus gonarthrosis and symptomatic lateral meniscus insufficiency. If a meniscal tear is not repairable, partial or total meniscectomy is often inevitable, but the meniscectomized knee is associated with early onset of knee osteoarthritis due to a decrease in the tibiofemoral contact area and an increase in joint contact pressures, especially among people who are physically active [3, 4]. Meniscal allograft transplantation (MAT) has become an alternative treatment option for relatively young and active, but symptomatic patients, instead of subtotal or total meniscectomy [5]. However, the result after combined HTO and lateral MAT has never been reported yet.

In this case report, we present a clinical result and technical considerations in simultaneous medial open wedge HTO and lateral MAT performed on a patient with combined varus-aligned medial compartment OA and irreparable lateral meniscus tear.

## Case Presentation

### How to cite this article

Choi W (July 09, 2018) A Switch of an Idea: Simultaneous High Tibial Osteotomy and Lateral Meniscal Allograft Transplantation. Cureus 10(7): e2950. DOI 10.7759/cureus.2950

Received 06/28/2018

Review began 07/04/2018

Review ended 07/04/2018

Published 07/09/2018

© Copyright 2018

Choi. This is an open access article distributed under the terms of the Creative Commons Attribution License CC-BY 3.0., which permits unrestricted use, distribution, and reproduction in any medium, provided the original author and source are credited.

A 49-year-old female patient presented with complaints of worsening right knee pain since two years ago. The patient had pain when she walks, goes up the stairs, sits and gets up. The symptoms sustained even after three months of non-operative treatment. On physical examination, she had a full range of motion and had pain and tenderness on both lateral and medial joint line with positive McMurray test. No pain was observed during patellar grind and compression test. Mild to moderate degree of swelling and effusion were observed without significant instability. Plain radiographic examination showed Kellgren-Lawrence grade 2 medial compartment tibiofemoral osteoarthritis. Mechanical hip-knee-ankle axes were varus  $6.5^\circ$  in right knee and neutral in left knee. Posterior tibial slope angle was  $4.2^\circ$  and the Insall-Salvati ratio was 1.13 in right knee. Right knee magnetic resonance imaging (MRI) revealed a horizontal tear of the medial meniscus with grade 3 chondromalacia of medial femoral condyle and grade 2 chondromalacia of medial tibial condyle. Also, complex tear with extrusion of the lateral meniscus was observed with intact lateral femoral and tibial condyles. The patellofemoral joint had grade 2 chondromalacia (Figure 1).

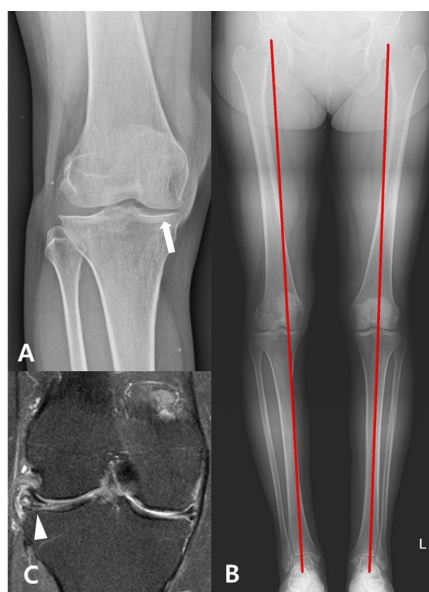

**FIGURE 1: Preoperative radiographic findings.**

(A) Standing knee anteroposterior view showed Kellgren-Lawrence grade 2 of medial compartment osteoarthritis (arrow). (B) Weight-bearing full-length radiogram showed varus alignment in right knee and neutral alignment on left knee. (C) Magnetic resonance imaging (MRI) revealed complex tear and extrusion of lateral meniscus (arrowhead) with relatively intact lateral femoral and tibial condyles.

The International Knee Documentation Committee (IKDC) score and the Western Ontario and McMaster Universities Osteoarthritis Index (WOMAC) score of the patient were 52 and 48, respectively. To address both medial compartment arthrosis and lateral meniscus tear, we planned to perform simultaneous medial open wedge HTO and lateral MAT after consulting with the patient. Knee arthroscopy was performed first, and the torn lateral meniscus was removed to within 1-2 mm of the peripheral rim, and a bleeding bed was made using a shaver. Biplanar medial open wedge HTO was performed under fluoroscopic control. Fixation of osteotomy was performed using an anatomical locking plate. After plate fixation, 5 cc of beta-tricalcium phosphate ( $\text{Ca}_3(\text{PO}_4)_2$ ) was injected into the osteotomy gap. To secure enough space for bony bridge fixation for lateral meniscal allograft in proximal tibia area, the osteotomy site and proximal screw position were made about 1.5 cm below the routine position (Figure 2).

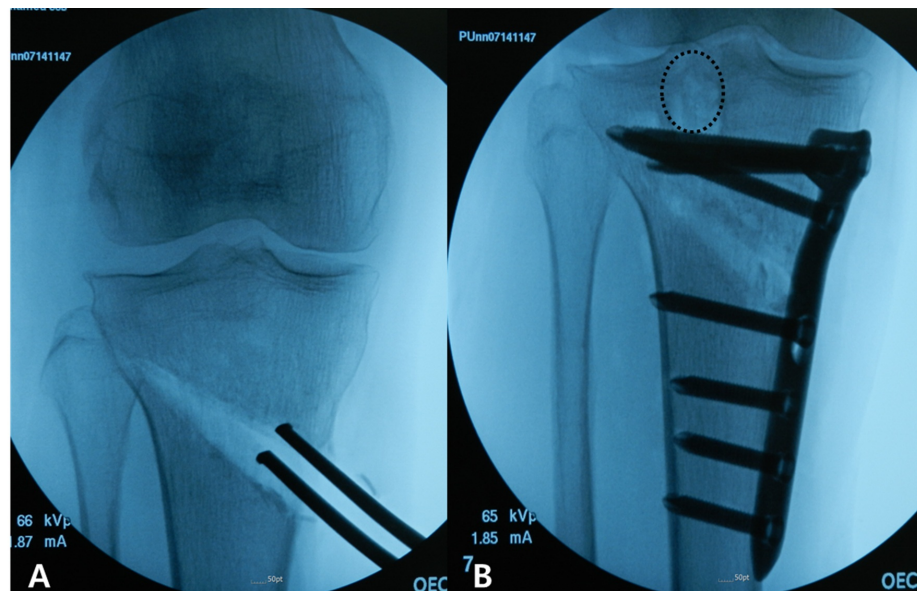

**FIGURE 2: Intraoperative fluoroscopic images.**

(A) Medial opening wedge osteotomy was done at 1.5 cm distal to conventional osteotomy level in order to ensure enough space to fix the bony bridge of lateral meniscal allograft in proximal tibia area. (B) Anatomical locking plate fixation was done with taking care not to intrude the bony bridge of lateral meniscal allograft (dotted line) by the proximal screws.

The lateral meniscus allograft was transplanted using the keyhole technique. A keyhole slot parallel to the posterior tibial slope was made just under the lateral tibial spine. After the graft was introduced into the joint through the anterior mini-arthrotomy site, inside-out meniscal suture fixations were performed at 5 mm intervals. Bony union of osteotomy site was achieved without any complication. Radiographic measurements at postoperative one-year follow-up showed valgus 2.7° of mechanical hip-knee-ankle axis, 4.9° of posterior tibial slope, and 1.07 of Insall-Salvati Ratio. Intact lateral meniscus allograft and lateral tibiofemoral cartilage were confirmed by the follow-up knee MRI taken at postoperative three months and second-look arthroscopic examination performed at postoperative 12 months (Figure 3). Clinically, the patient had full knee range of motion and the improved IKDC and WOMAC scores of 95 and 12, respectively.

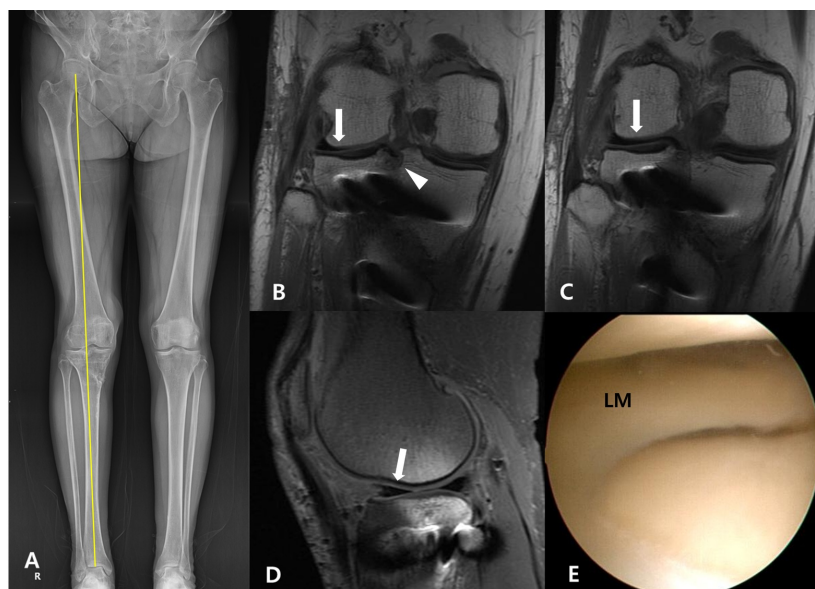

**FIGURE 3: Postoperative findings.**

(A) Postoperative weight-bearing full-length radiogram shows union of osteotomy and correction of knee alignment to slight valgus (2.7°) angle. (B-D) Magnetic resonance imaging (MRI) taken at three months after the surgery shows intact lateral meniscus allograft (arrows) and bony bridge of the graft (arrowhead) that is unviolated by the proximal screws. (E) Second look arthroscopic examination done at postoperative one-year shows intact lateral meniscus graft.

## Discussion

Uncorrected lower limb malalignment has been considered as one of the contraindications to performing MAT [6]. To address varus malalignment and medial meniscus insufficiency, combined valgus HTO and medial MAT was tried, and the favorable result has been reported [7]. However, there was no report on the result of simultaneously performed valgus HTO and lateral MAT to address the lateral meniscus insufficiency in varus knee OA.

Selection of patient is a key factor to a successful HTO. Primary or secondary medial compartment degenerative osteoarthritis is the most common indication for HTO. Lateral compartment OA is known as a relative or absolute contraindication of HTO since HTO changes the knee alignment and may increase the load on lateral compartment. The literature supports that increase in valgus angle increases the load on lateral compartment [8, 9]. Felson et al. reported that valgus alignment is a critical cause of occurrence and progression of lateral compartment OA as well as cartilage damage and lateral meniscal damage [10]. Kwon et al. evaluated the change of discoid lateral meniscus after HTO and found out that 53% of patients showed progressive degeneration of discoid lateral meniscus [11]. These findings suggest that the existing lateral meniscus problem may get worse after HTO.

In our case, medial open wedge HTO was amenable to address medial compartment OA but shifting the load by it could aggravate the combined lateral meniscus tear. Meniscectomy is often performed to address the pain related to meniscus tear; however, removing the meniscus may result in the destruction of articular cartilage and the gradual progression of knee osteoarthritis [12]. Therefore, we tried to restore the function of the lateral meniscus by MAT instead of removing it by meniscectomy.

Although the clinical result of our case was satisfactory so far, concerns remain about the survival of this procedure. An animal study in sheep has shown that standard correction with a valgus angle of 4.5° has no major detrimental effect on lateral compartment compared to 9° valgus which caused reduced cell numbers and low proliferative activities in the middle third of the vascular zone of lateral meniscus [13]. From this point of view, we tried to correct the preoperative varus alignment to only slight valgus (2.7°) angle. However, longer-term follow-up with close observation will be needed to evaluate the fate of the graft.

## Conclusions

There is a lack of treatment guidelines for the treatment of combined varus, medial compartment knee OA and symptomatic, irreparable later meniscus tear. Regarding the trustworthy outcomes and technical development of medial open wedge HTO and MAT, we suggest that simultaneous medial open wedge HTO and lateral MAT can be a viable treatment option for this troublesome situation.

## Additional Information

### Disclosures

**Human subjects:** Consent was obtained by all participants in this study. **Conflicts of interest:** In compliance with the ICMJE uniform disclosure form, all authors declare the following: **Payment/services info:** All authors have declared that no financial support was received from any organization for the submitted work. **Financial relationships:** All authors have declared that they have no financial relationships at present or within the previous three years with any organizations that might have an interest in the submitted work. **Other relationships:** All authors have declared that there are no other relationships or activities that could appear to have influenced the submitted work.

## References

1. Prakash J, Song EK, Lim HA, Shin YJ, Jin C, Seon JK: High tibial osteotomy accelerates lateral compartment osteoarthritis in discoid meniscus patients. *Knee Surg Sports Traumatol Arthrosc.* 2018, 26:1845-1850. [10.1007/s00167-017-4422-0](https://doi.org/10.1007/s00167-017-4422-0)
2. Trad Z, Barkaoui A, Chafra M, Tavares JMR: Finite element analysis of the effect of high tibial osteotomy correction angle on articular cartilage loading. *Proc Inst Mech Eng H.* 2018, 232:553-564. [10.1177/0954411918770706](https://doi.org/10.1177/0954411918770706)
3. Papalia R, Del Buono A, Osti L, Denaro V, Maffulli N: Meniscectomy as a risk factor for knee osteoarthritis: a systematic review. *Br Med Bull.* 2011, 99:89-106. [10.1093/bmb/ldq043](https://doi.org/10.1093/bmb/ldq043)
4. Salata MJ, Gibbs AE, Sekiya JK: A systematic review of clinical outcomes in patients undergoing meniscectomy. *Am J Sports Med.* 2010, 38:1907-1916. [10.1177/0363546510370196](https://doi.org/10.1177/0363546510370196)
5. Rosso F, Bisicchia S, Bonasia DE, Amendola A: Meniscal allograft transplantation: a systematic review. *Am J Sports Med.* 2015, 43:998-1007. [10.1177/0363546514536021](https://doi.org/10.1177/0363546514536021)
6. Rao AJ, Erickson BJ, Cvetanovich GL, Yanke AB, Bach BR Jr, Cole BJ: The meniscus-deficient knee: biomechanics, evaluation, and treatment options. *Orthop J Sports Med.* 2015, 3:2325967115611386. [10.1177/2325967115611386](https://doi.org/10.1177/2325967115611386)
7. Harris JD, McNeilan R, Siston RA, Flanigan DC: Survival and clinical outcome of isolated high tibial osteotomy and combined biological knee reconstruction. *Knee.* 2013, 20:154-161. [10.1016/j.knee.2012.12.012](https://doi.org/10.1016/j.knee.2012.12.012)
8. Dugdale TW, Noyes FR, Styer D: Preoperative planning for high tibial osteotomy: the effect of lateral tibiofemoral separation and tibiofemoral length. *Clin Orthop Relat Res.* 1992, 274:248-264. [10.1097/00003086-199201000-00025](https://doi.org/10.1097/00003086-199201000-00025)
9. McKellop HA, Sigtholm G, Redfern FC, Doyle B, Sarmiento A, Luck JV: The effect of simulated fracture-angulations of the tibia on cartilage pressures in the knee joint. *J Bone Joint Surg Am.* 1991, 73:1382-1391. [10.2106/00004623-199173090-00014](https://doi.org/10.2106/00004623-199173090-00014)
10. Felson DT, Niu J, Gross KD, et al.: Valgus malalignment is a risk factor for lateral knee

- osteoarthritis incidence and progression: findings from the multicenter osteoarthritis study and the osteoarthritis initiative. *Arthritis Rheum.* 2013, 65:355-362. [10.1002/art.37726](https://doi.org/10.1002/art.37726)
11. Kwon SK, Moon HK, Choi CJ, et al.: Accelerated degeneration of the discoid lateral meniscus after medial opening wedge high tibial osteotomy. *Knee Surg Sports Traumatol Arthrosc.* 2015, 23:97-103. [10.1007/s00167-012-2289-7](https://doi.org/10.1007/s00167-012-2289-7)
12. van de Graaf VA, Wolterbeek N, Mutsaerts EL, et al.: Arthroscopic partial meniscectomy or conservative treatment for nonobstructive meniscal tears: a systematic review and meta-analysis of randomized controlled trials. *Arthroscopy.* 2016, 32:1855-1865. [10.1016/j.arthro.2016.05.036](https://doi.org/10.1016/j.arthro.2016.05.036)
13. Madry H, Ziegler R, Orth P, et al.: Effect of open wedge high tibial osteotomy on the lateral compartment in sheep. Part I: analysis of the lateral meniscus. *Knee Surg Sports Traumatol Arthrosc.* 2013, 21:39-48. [10.1007/s00167-012-2176-2](https://doi.org/10.1007/s00167-012-2176-2)