

Case Series Report: Reconstruction of Chronic Achilles Tendon Rupture With Semitendinosus Autograft Combined With Vulpius Technique

Review began 11/18/2022

Review ended 12/06/2022

Published 12/08/2022

© Copyright 2022

Vuldzhev et al. This is an open access article distributed under the terms of the Creative Commons Attribution License CC-BY 4.0., which permits unrestricted use, distribution, and reproduction in any medium, provided the original author and source are credited.

Mihail Vuldzhev¹, Jerome Linkwinstar¹, Filip Koynarski¹

¹. Orthopaedic Surgery, St. Sofia General Hospital, Sofia, BGR

Corresponding author: Jerome Linkwinstar, jeromelink123@gmail.com

Abstract

We present five patients with chronic ruptures of the Achilles tendon and a defect larger than 6 cm. The average age of patients was 47 years. The interval between the rupture and treatment was between two and seven months. The size of the defects was between 6 and 12 cm, determined by magnetic resonance imaging (MRI) and/or ultrasound. All patients had an inability to step on the patient's limbs, a positive Thompson's symptom, difficulty walking and calf atrophy. Here, we evaluated the surgical results of semitendinosus autograft combined with Vulpius lengthening of the gastrocnemius in the treatment of chronic Achilles tendon rupture with a defect larger than 6 cm during medium-term follow-up.

Categories: Orthopedics, Trauma, Therapeutics

Keywords: vulpius technique, lengthening, semitendinosus graft, chronic rupture, achilles tendon

Introduction

The Achilles tendon is the largest and strongest tendon in the human body. It is made up of the fusion of the tendons of the two heads of the gastrocnemius muscle, which occupy a superficial position, and the tendon of the soleus muscle, which occupies the deep layer. The deep fibers attach to the proximal part of the calcaneus, and the superficial ones continue distally and form part of the plantar fascia [1]. Its function is related to the plantar flexion of the foot and is extremely important for proper gait. Achilles tendon ruptures are more common in young athletes and also in the elderly which are not related to sports. Chronic ruptures are extremely rare, as easy diagnosis and a clear clinical picture usually lead to timely recognition of acute ruptures [2]. If the interval between injury and treatment is more than four weeks, the rupture is defined as chronic [3]. In these cases, the calf is progressively shortened. Active single-leg heel rise is not possible on the affected side. The push-off phase of the gait is also disturbed [4].

Treating fresh tears is usually not difficult but choosing the right surgical technique for chronic ones is a challenge. They require reconstructive procedures to fill the defect. There is an increased risk of skin complications such as non-healing wounds and infection [5]. There are a number of methods, the most commonly used being V-Y tendon plasty [6], gastrocnemius fascial turnover flap [7,8], tendon transfer [9-11], allograft reconstruction [12], autograft reconstruction [10,11], synthetic graft augmentation [13,14], and biologic matrix augmentation [15]. There is no conventional therapy for chronic Achilles tendon rupture, particularly when the damage is larger than 6cm. Fibroadipose scar tissue can sometimes bridge the gap in chronic Achilles tendon rupture. Fibroadipose scar tissue is not as functional as a normal tendon and can cause ankle weakness and gait difficulties; thus, the scar tissue must be fully removed [16].

Tendon transfers have been widely used with good results, but in some patients, the loss of function of the transferred tendon may be symptomatic. After flexor hallucis longus (FHL) transfer, patients report loss of strength when flexing the first metatarsal and decreased strength when pushing off the foot. This is often not a problem for less active patients, but for those wishing to return to sports, a different approach is recommended. The use of semitendinosus reconstruction in such cases is supported by the literature. Maffulli et al. [17] administered minimally invasive reconstruction with semitendinosus in 26 patients with a mean follow-up of 8.2 years. In all, the circumference of the lower leg has increased significantly compared to preoperative. All patients returned to their previous employment with 22 returning to normal physical activity.

Our proposed algorithm for reconstruction with semitendinosus graft includes a minimally invasive inverted V-shaped gastrocnemius lengthening of the Achilles tendon - Vulpius procedure. The aim is to reduce the size of the defect as much as possible. This allows for multiple graft passes and a larger diameter of the reconstruction, similar to the native size of the Achilles tendon. From a study in the literature, we could not find a publication of that combination.

Case Presentation

How to cite this article

Vuldzhev M, Linkwinstar J, Koynarski F (December 08, 2022) Case Series Report: Reconstruction of Chronic Achilles Tendon Rupture With Semitendinosus Autograft Combined With Vulpius Technique. Cureus 14(12): e32325. DOI 10.7759/cureus.32325

Patient information and selection

In our hospital, St. Sofia General Hospital, between January 2017 and May 2022, five patients underwent semitendinosus autograft with a V-shaped gastrocnemius fascia lengthening for a chronic Achilles tendon rupture. They were between the ages of 20-60. The Thompson test was used to examine the Achilles tendon rupture and MRI and ultrasound were used to evaluate the type and size of the rupture.

All patients had given informed written consent that was in accordance with our institution's guidelines as well as the Declaration of Helsinki and Good Clinical Practice. All five patients were admitted to the hospital for a minimum of three days as this was a fixed regulation set by the national health insurance and no patients exceeded this hospital stay count.

Inclusion Criteria

This includes Achilles tendon rupture diagnosed more than four weeks after injury, patients with Achilles tendon rupture had undergone reconstruction with semitendinosus autograft with a V-shaped lengthening of the gastrocnemius fascia.

Exclusion Criteria

This includes acute Achilles tendon rupture, concurrent illnesses including local infection, and neurovascular damage.

Surgical technique

The patient was positioned prone on the surgical table under lumbar plexus sciatic nerve block anesthesia with a tourniquet. The operative field was draped so as to provide access to both the Achilles tendon and the popliteal fossa. Standard posteromedial access to the Achilles tendon was performed. After dissecting the ends of the tendon, they were refreshed and the proximal stump is temporarily sutured (Figure 1). In a blunt way, the tendon is mobilized with a finger dissection and mobility is assessed. The tendon is usually rigid and has a large residual defect.

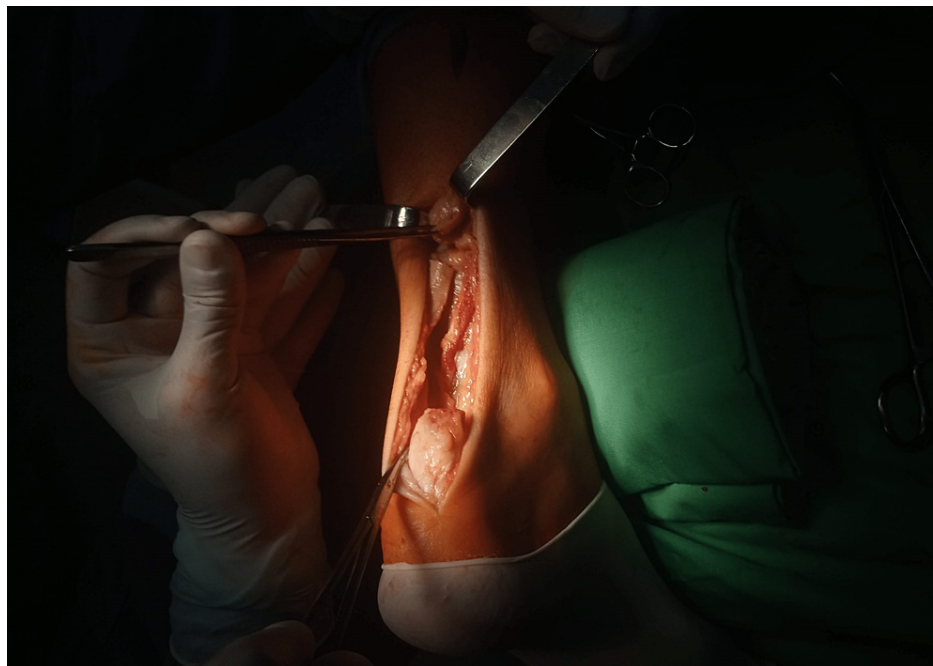

FIGURE 1: Intraoperative view after blunt dissection

With additional proximal access, an inverted V-shaped extension of the gastrocnemius aponeurosis in the musculotendinous junction was performed. Once again, mobility was assessed by pulling the traction sutures, at the same time performing plantar flexion in the ankle joint and flexion in the knee joint.

One free graft of the semitendinosus tendon was used to bridge the gap of the defect (Figure 2). Due to the fact that the patient was in a supine position, it is most convenient to take the tendon with small access in the area of the popliteal fossa. The tendons of semitendinosus and gracilis were palpated and a cross-section of about 2 cm was made on them along the flexion fold, which gives the best cosmetic result. The

semitendinosus tendon was dissected with a small swab and removed with an open stripper, first proximal, then distal. The resulting graft was sutured at both ends.



FIGURE 2: Length of semitendinosus graft

With the help of a puncture needle and a mosquito hemostat, transverse tunnels were formed in the proximal and distal stumps of the Achilles tendon. With a sufficient length of the graft, it passes four times through the defect, and its edges were sutured (Figure 3).

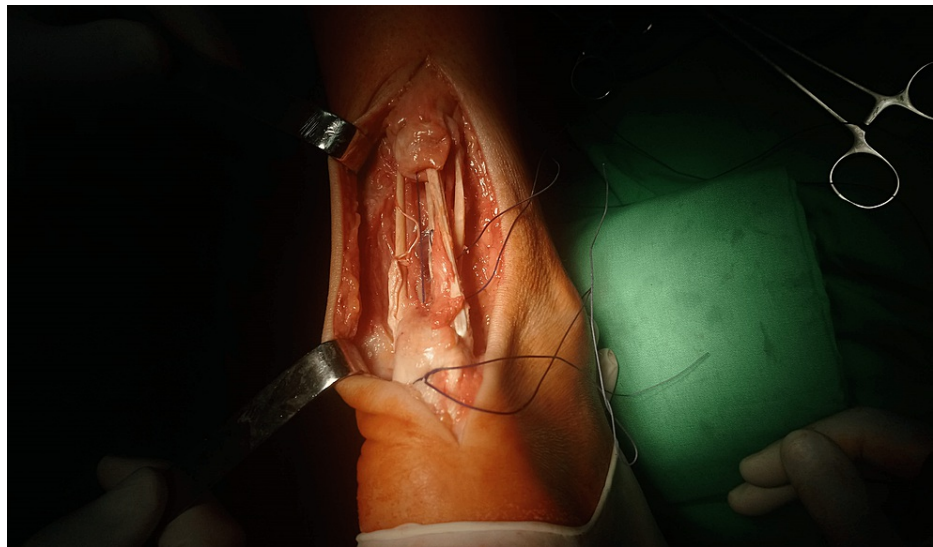

FIGURE 3: Single semitendinosus graft passed through stumps four times bridging the defect

The graft was tabulated with additional threads (Figure 4). The ankle was placed in an adjustable boot in the position of maximum plantar flexion.

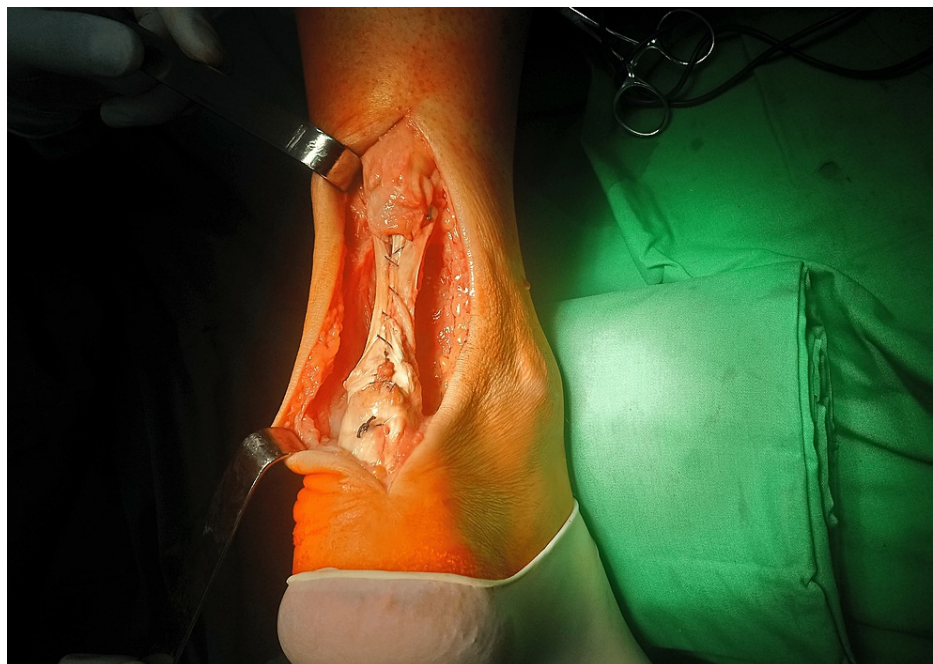

FIGURE 4: Final view of reconstruction after augmentation with Semitendinosus tendon

Postoperative treatment

The patients wore an adjustable boot for 10 weeks and walked with two crutches for six weeks. For the first four weeks, the boot was placed in the position of maximum plantar flexion. Each following week the dorsal flexion was increased by 10 degrees. After week 3, it was recommended to remove the immobilization in a controlled environment and electrical stimulation of the triceps and range of motion exercises were performed twice a week. Toe-touch weight bearing is allowed with slow progression. After six weeks, full weight bearing of the operated limb with protection from the boot is allowed. After the 10th week, the boot was removed, and the patients were encouraged to do active exercises for triceps muscle strength and ankle range of motion. Explosive activities were prohibited for six months - running, jumping, etc.

Results

The results were reported according to the Foot and Ankle Outcome Score (FAOS), which has the following five subcategories - symptoms, pain, daily activities, sports, and quality of life [18]. The mean follow-up period was 2.6 years (range, 1-5 years). The mean outcomes of the subcategories of the scale were the following: symptoms 52 to 92, pain 78 to 98, daily activities 64 to 95, sports 42 to 85, quality of life 58 to 94, all preoperatively to postoperatively, respectively (Figure 5). The range for the ruptured gap was between 6 and 12 cm with a mean of 8.2 cm. The mean FAOS increased from 58.8 preoperatively to 92.8 during the follow-up period. There was an increase in the circumference of the calf by a mean of 1.4 cm (37.4 cm preoperative mean and 38.8 cm postoperative mean) when the follow-up period was over. There was still present atrophy compared to the circumference of the contralateral side, but with significant improvement. It had decreased from 14.3% to 5.6%. Patients returned to normal activity within the range of 5-9 months with a mean of 7.2 months.

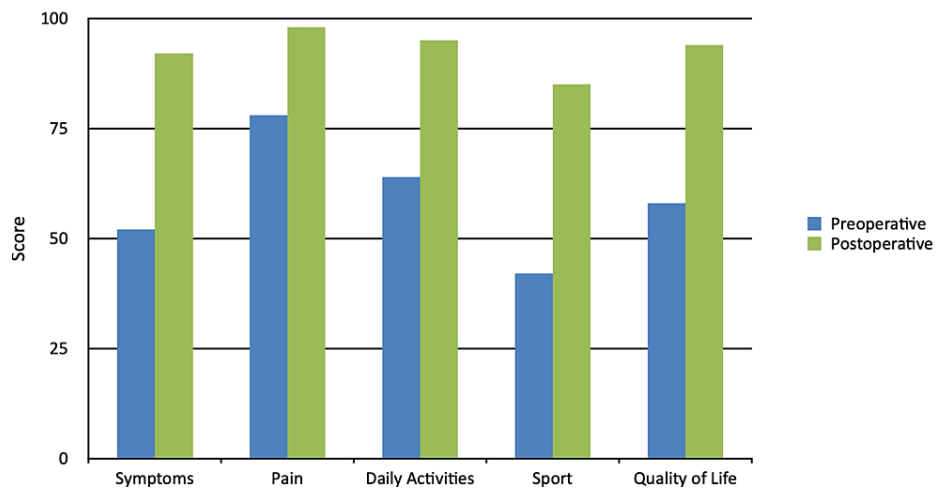

FIGURE 5: Clinical outcomes for subcategories

During the follow-up period, no patients experienced a recurrence of the Achilles tendon rupture. No major problems, such as sural nerve damage or deep vein thrombosis had occurred in any of the patients. Superficial infection was observed in one of the patients who was successfully treated topically with dressings containing silver ions for two months in an outpatient setting. The five patients returned to their previous physical activity and one of them included amateur football.

Discussion

In our real-life study, restoration of the chronic Achilles tendon ruptures using a semitendinosus autograft combined with the Vulpius technique resulted in tendon healing and satisfactory clinical and functional outcomes at a medium-term follow-up. In three months, all of our patients had resumed their regular activity levels from before their injuries. There was no functional impairment, and all patients were satisfied with the outcomes.

The most effective treatment for chronic Achilles rupture remains undecided. Although there are many [5-15], each method comes with its own benefits and drawbacks. There is no concrete guideline for treatment with a defect larger than 6 cm for a derelict Achilles tendon rupture. The semitendinosus autograft technique described by Patil et al. [19] reported satisfactory functional results. It is an economical method as suture anchors or tenodesis screws are not utilized.

The FHL transfer has evolved into an effective therapy for chronic Achilles tendon rupture. However, because this approach may impair hallux's function, it should not be used on young patients regularly. Patients who were treated by FHL transfer, according to Wegrzyn et al. [20], engaged in fewer sports than before the injury. Furthermore, the interface structure repair between bone and tendon would be a lengthy procedure. Wegrzyn et al. found that patients treated with FHL transfer were able to go back to athletic activities after an average of 10 months [20].

Because chronic Achilles tendon rupture is uncommon, our investigation was hampered by a small patient population. Future research with a greater number of cases and a longer follow-up period may give more evidence for the utility of semitendinosus autograft together with the Vulpius technique in the treatment of chronic Achilles tendon rupture.

Conclusions

The treatment of chronic Achilles tendon ruptures still remains controversial. Data from clinical trials clearly indicate better clinical outcomes in surgical treatment compared to conservative treatment. However, the ideal operational technique remains unclear. There are many techniques, each with its own advantages and disadvantages. Our preferred technique with Vulpius lengthening the gastrocnemius aponeurosis and filling the residual defect with free semitendinosus autograft gives good clinical results comparable to those in the literature for the treatment of chronic Achilles tendon. Furthermore, by employing an autograft rather than an allograft, this approach helps to reduce the additional dangers of an immune response or rejection associated with the use of allografts.

Additional Information

Disclosures

Human subjects: Consent was obtained or waived by all participants in this study. **Conflicts of interest:** In compliance with the ICMJE uniform disclosure form, all authors declare the following: **Payment/services info:** All authors have declared that no financial support was received from any organization for the submitted work. **Financial relationships:** All authors have declared that they have no financial relationships at present or within the previous three years with any organizations that might have an interest in the submitted work. **Other relationships:** All authors have declared that there are no other relationships or activities that could appear to have influenced the submitted work.

References

- O'Brien M: The anatomy of the Achilles tendon . *Foot Ankle Clin*. 2005, 10:225-38. [10.1016/j.fcl.2005.01.011](#)
- Maffulli N: Current concepts review-rupture of the Achilles tendon . *JBJS*. 1999, 81:1019-36.
- Maffulli N, Ajis A: Management of chronic ruptures of the Achilles tendon . *J Bone Joint Surg Am*. 2008, 90:1348-60. [10.2106/JBJS.G.01241](#)
- Tengman T, Riad J: Three-dimensional gait analysis following Achilles tendon rupture with nonsurgical treatment reveals long-term deficiencies in muscle strength and function. *Orthop J Sports Med*. 2013, 1:2325967113504734. [10.1177/2325967113504734](#)
- Liles J, Adams SB Jr: Management of complications of Achilles tendon surgery . *Foot Ankle Clin*. 2019, 24:447-57. [10.1016/j.fcl.2019.04.008](#)
- Lin YJ, Duan XJ, Yang L: V-Y tendon plasty for reconstruction of chronic Achilles tendon rupture: a medium-term and long-term follow-up. *Orthop Surg*. 2019, 11:109-16. [10.1111/os.12429](#)
- Lee YS, Lin CC, Chen CN, Chen SH, Liao WY, Huang CR: Reconstruction for neglected Achilles tendon rupture: the modified Bosworth technique. *Orthopedics*. 2005, 28:647-50. [10.3928/0147-7447-20050701-10](#)
- Arner O, Lindholm A: Subcutaneous rupture of the Achilles tendon; a study of 92 cases . *Acta Chir Scand Suppl*. 1959, 116:1-51.
- Wapner KL, Pavlock GS, Hecht PJ, Naselli F, Walther R: Repair of chronic Achilles tendon rupture with flexor hallucis longus tendon transfer. *Foot Ankle*. 1993, 14:443-9. [10.1177/107110079301400803](#)
- Young JS, Sayana MK, McClelland, et al.: Peroneus brevis tendon transfer for delayed Achilles tendon ruptures. *Techniques Foot Ankle Surg*. 2005, 4:143-7. [10.1097/01.btf.0000177227.37589.d2](#)
- de Cesar Netto C, Chinanuvathana A, Fonseca LF, Dein EJ, Tan EW, Schon LC: Outcomes of flexor digitorum longus (FDL) tendon transfer in the treatment of Achilles tendon disorders. *Foot Ankle Surg*. 2019, 25:303-9. [10.1016/j.fas.2017.12.003](#)
- Song YJ, Hua YH: Tendon allograft for treatment of chronic Achilles tendon rupture: a systematic review . *Foot Ankle Surg*. 2019, 25:252-7. [10.1016/j.fas.2018.02.002](#)
- Ibrahim SA: Surgical treatment of chronic Achilles tendon rupture . *J Foot Ankle Surg*. 2009, 48:340-6. [10.1053/j.jfas.2009.02.007](#)
- Shoaib A, Mishra V: Surgical repair of symptomatic chronic Achilles tendon rupture using synthetic graft augmentation. *Foot Ankle Surg*. 2017, 23:179-82. [10.1016/j.fas.2016.04.006](#)
- Anaim AA: Use of a non-crosslinked porcine dermal matrix in repair of the Achilles and other tendons of the foot. *Foot Ankle Spec*. 2018, 11:514-9. [10.1177/1938640017751189](#)
- Hartog BDD: Surgical strategies: delayed diagnosis or neglected Achilles' tendon ruptures . *Foot Ankle Int*. 2008, 29:456-63. [10.3113/FAI.2008.0456](#)
- Maffulli N, Del Buono A, Spiezia F, Maffulli GD, Longo UG, Denaro V: Less-invasive semitendinosus tendon graft augmentation for the reconstruction of chronic tears of the Achilles tendon. *Am J Sports Med*. 2013, 41:865-71. [10.1177/0363546512473819](#)
- Roos EM, Brandsson S, Karlsson J: Validation of the foot and ankle outcome score for ankle ligament reconstruction. *Foot Ankle Int*. 2001, 22:788-94. [10.1177/107110070102201004](#)
- Dumbre Patil SS, Dumbre Patil VS, Basa VR, Dombale AB: Semitendinosus tendon autograft for reconstruction of large defects in chronic Achilles tendon ruptures. *Foot Ankle Int*. 2014, 35:699-705. [10.1177/1071100714531228](#)
- Wegrzyn J, Luciani JF, Philippot R, Brunet-Guedj E, Moyen B, Besse JL: Chronic Achilles tendon rupture reconstruction using a modified flexor hallucis longus transfer. *Int Orthop*. 2010, 34:1187-92. [10.1007/s00264-009-0859-1](#)