

Review began 10/28/2022

Review ended 11/04/2022

Published 11/05/2022

© Copyright 2022

Rivera et al. This is an open access article distributed under the terms of the Creative Commons Attribution License CC-BY 4.0., which permits unrestricted use, distribution, and reproduction in any medium, provided the original author and source are credited.

Acute Hypersensitivity Reaction After Casirivimab/Imdevimab Infusion in a COVID-19-Positive Young Male: Myopericarditis or Kounis Syndrome?

Jose A. Rivera¹, Daniel Aragon¹, Jose Gomez¹, Hector Arredondo¹, Percy M. Thomas¹, Paul Dominici², Olabiyi O. Akala², Michael Menowsky³

1. Internal Medicine, Doctors Hospital at Renaissance/University of Texas Rio Grande Valley, Edinburg, USA 2. Emergency Medicine, Doctors Hospital at Renaissance/University of Texas Rio Grande Valley, Edinburg, USA 3. Emergency Medicine/Critical Care, Doctors Hospital at Renaissance/University of Texas Rio Grande Valley, Edinburg, USA

Corresponding author: Jose A. Rivera, rivera0489@yahoo.com

Abstract

Myocarditis has been a rare, but well-documented side effect of the mRNA-based vaccines against severe acute respiratory syndrome coronavirus 2 (SARS-CoV-2) as well as a complication of viral infections including SARS-CoV-2. However, myopericarditis as a complication of monoclonal antibody infusion or as a complication of allergic reaction to antibody infusions might be underreported.

We report the case of a 30-year-old man with a previous diagnosis of coronavirus disease 2019 (COVID-19) infection one week prior to presentation, unvaccinated for SARS-CoV-2, who was referred from a monoclonal infusion center where he received casirivimab/imdevimab and 15 minutes after the infusion began to complain of chills, chest pain, shortness of breath, and was hypotensive. In the infusion center, the patient received epinephrine and diphenhydramine and was directed to the ER, where the patient was febrile, tachycardic, and hypotensive. Initial troponin was 1.91 which peaked at 11.73 and CK-MB which peaked at 21.2. EKG had no ischemic changes. A two-dimensional echocardiogram showed an ejection fraction (EF) of about 45%, with a left ventricular dysfunction and trivial posterior pericardial effusion, and it was diagnosed as myopericarditis. On admission, he was started on full-dose enoxaparin, aspirin, fluid resuscitation, steroids, remdesivir, and bilevel positive airway pressure (BiPap) due to his respiratory compromise. Three days later, with clinical improvement, a repeat echocardiogram showed EF of 65%, with normal ventricular contractility and no pericardial effusion. The patient was discharged home with close cardiology follow-up.

Though this could be a simple case of viral myopericarditis with troponinemia secondary to demand-ischemia, the differential should be broadened to complication of monoclonal antibody, given the sudden symptom onset after infusion completion and/or a possible Kounis syndrome. Though there have not been any reported cases of casirivimab/imdevimab causing myopericarditis, adverse cardiac events after monoclonal therapy have been reported mainly in cancer patients receiving monoclonal infusions.

Categories: Cardiology, Internal Medicine, Infectious Disease

Keywords: unvaccinated, casirivimab and imdevimab, monoclonal antibody infusion, myopericarditis, covid-19

Introduction

Myocarditis has been a rare but well-documented side effect of the mRNA-based vaccines against severe acute respiratory syndrome coronavirus 2 (SARS-CoV-2) as well as a common complication of viral infections including SARS-CoV-2 [1,2]. However, myopericarditis as a complication of monoclonal antibody infusion or as a complication of a hypersensitivity reaction to antibody infusions (Kounis syndrome) might be an underreported adverse reaction [3]. Here, we present a case of a hypersensitivity reaction to monoclonal antibody infusion with a presumptive diagnosis of myopericarditis.

Case Presentation

A 30-year-old gentleman, unvaccinated for SARS-CoV-2, with a previous diagnosis of coronavirus disease 2019 (COVID-19) infection one week prior to presentation, was referred from a monoclonal infusion center to the ER. Approximately 15 minutes after completing a casirivimab/imdevimab infusion, the patient began to experience chills, chest pain, and shortness of breath and was found to be hypotensive. While in the infusion center, he was treated for suspected hypersensitivity reaction and received epinephrine and diphenhydramine.

In the ED, the patient was febrile (104.1 °F), tachycardic (109-132 bpm), and hypotensive (mean arterial

How to cite this article

Rivera J A, Aragon D, Gomez J, et al. (November 05, 2022) Acute Hypersensitivity Reaction After Casirivimab/Imdevimab Infusion in a COVID-19-Positive Young Male: Myopericarditis or Kounis Syndrome?. Cureus 14(11): e31125. DOI 10.7759/cureus.31125

pressure (MAP) 51-74). On initial presentation, the patient’s oxygen saturation was 99% on room air, but later required noninvasive positive pressure ventilation (NPPV) due to worsening dyspnea. Labs obtained at presentation included an arterial blood gas (ABG) test, which revealed respiratory alkalosis, complete blood count (CBC) and comprehensive metabolic panel (CMP) were grossly unremarkable, and brain natriuretic peptide (BNP), C-reactive protein (CRP), and D-dimer were noted to be elevated (Table 1). Initial troponin was 1.91 ng/ml (normal 0.00-0.04 ng/ml), which peaked at 11.73 ng/ml and began to downtrend on day 2 (Table 2). Creatine kinase-myoglobin binding (CK-MB) peaked at 21.2 ng/ml (normal 30-223 IU/L) and began to downtrend on the same day. Initial EKG had no ischemic changes or significant findings other than sinus tachycardia (Figure 1). Chest X-ray with multifocal ground-glass infiltrates greater in the left lung (Figure 2). An initial two-dimensional echocardiogram done emergently revealed an ejection fraction (EF) of approximately 45%, with left ventricular dysfunction and trivial posterior pericardial effusion (Figure 3). A presumptive diagnosis of myopericarditis was made by the treating cardiologist.

Test	Results (Normal Values)
BNP	165 pg/mL (0-100 pg/mL)
CRP	28 mg/dL (<1.0 mg/dL)
D-dimer	547 ng/mL (<500 ng/mL)
PCR SARS-CoV-2	Positive

TABLE 1: Labs on admission

BNP: brain natriuretic peptide; CRP: C-reactive protein; SARS-CoV-2: severe acute respiratory syndrome coronavirus 2; PCR: polymerase chain reaction

Time	Troponin level (normal 0.00-0.04 ng/ml)
Day 0 18:52	1.91 ng/ml
Day 1 00:50	5.73 ng/ml
Day 1 05:10	11.73 ng/ml
Day 1 12:39	4.70 ng/ml
Day 2 05:19	1.64 ng/ml
Day 3 05:20	0.74 ng/ml

TABLE 2: Troponin level throughout admission

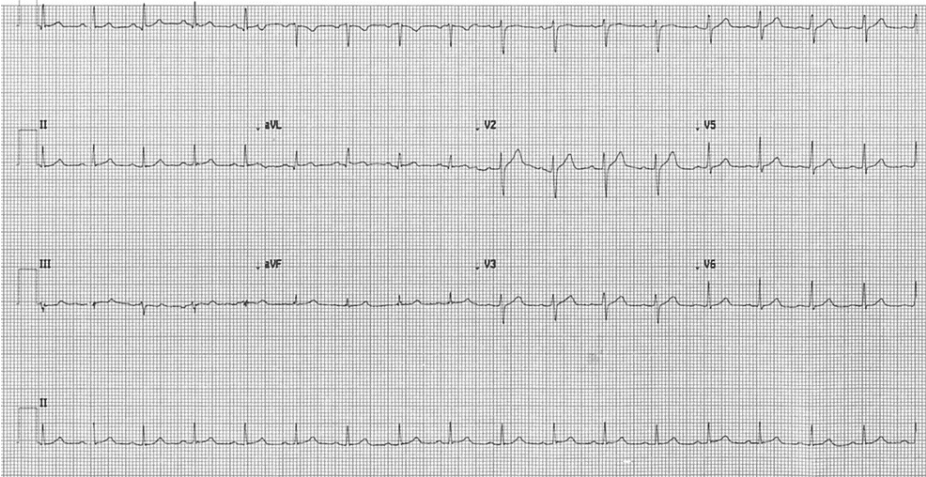

FIGURE 1: EKG on admission

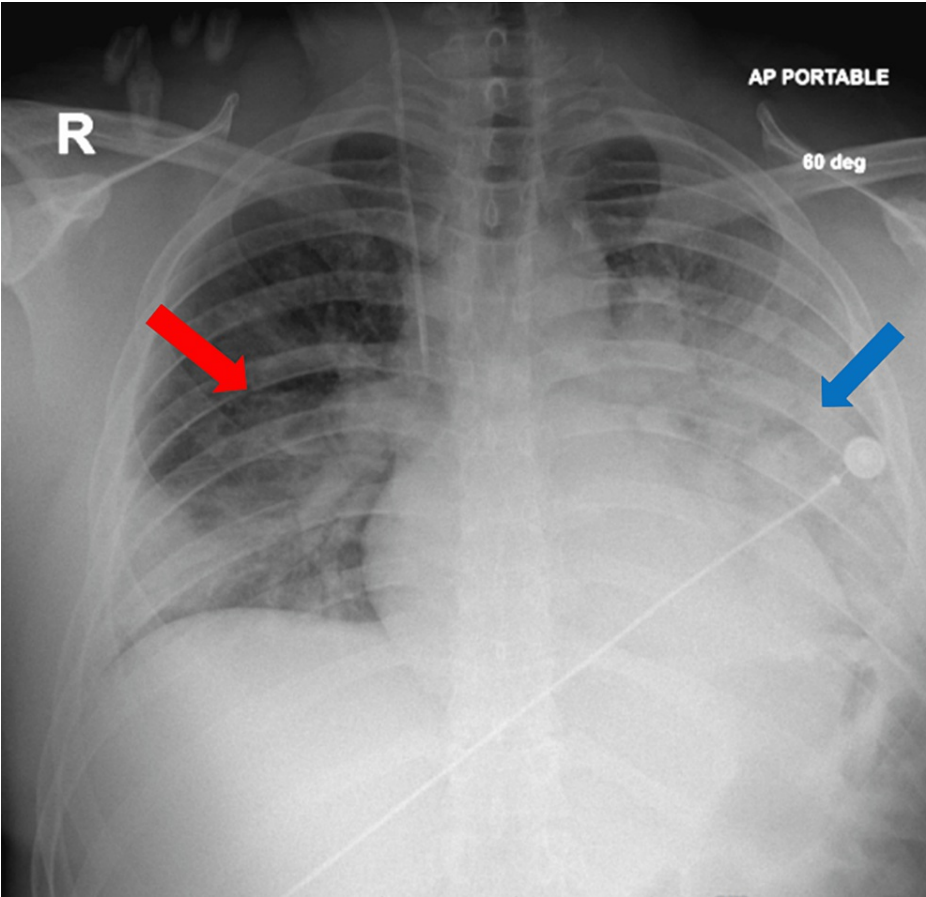

FIGURE 2: Chest x-ray

Multifocal ground-glass infiltrates noted bilaterally (red and blue arrows) greater in the left lung (blue arrow) concerning for COVID-19 pneumonia

COVID-19: coronavirus disease 2019

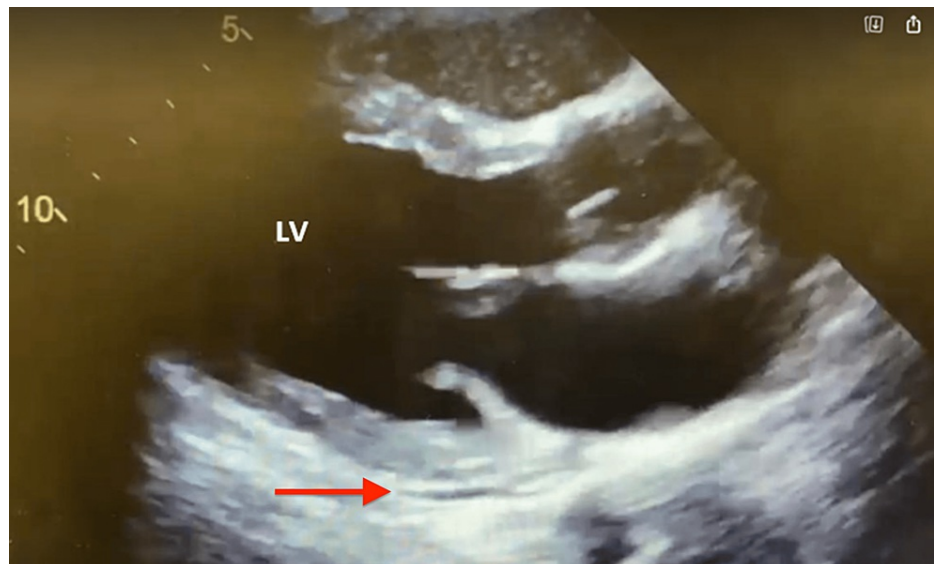

FIGURE 3: Initial echocardiogram on admission with LV EF 45-50%, mild hypokinesis, and trivial posterior pericardial effusion (red arrow)

LV EF: left ventricular ejection fraction

The patient was started on full-dose enoxaparin, aspirin, fluid resuscitation, steroids, and remdesivir. Three days later, the patient presented with clinical improvement. Oxygen saturation improved and supplemental oxygen requirements were de-escalated back to room air. A repeat two-dimensional echocardiogram, revealed EF of 65%, with normal ventricular contractility and no pericardial effusion (Figure 4). The patient was discharged home with close cardiology follow-up.

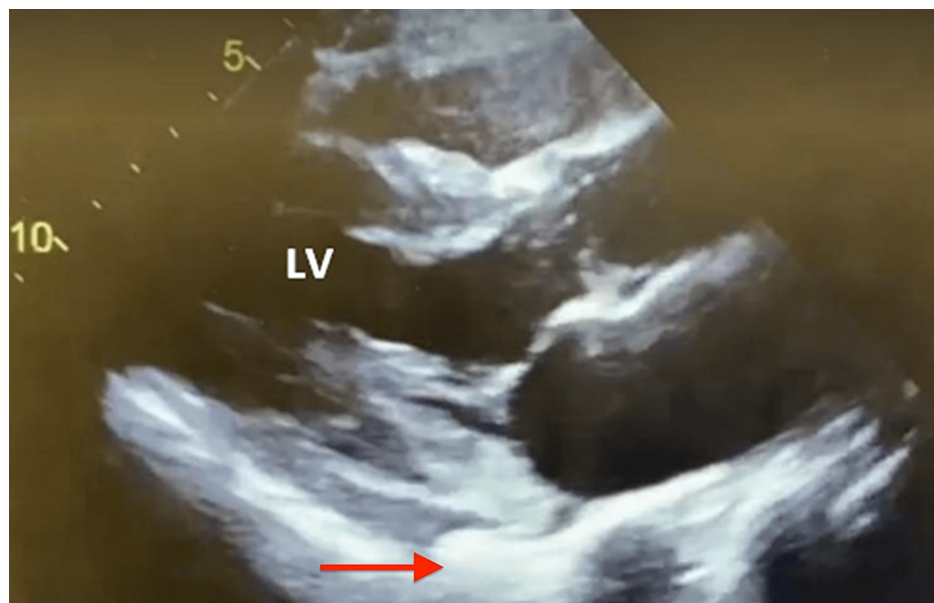

FIGURE 4: Echocardiogram three days after admission with LV EF 65%, no wall abnormalities, and no pericardial effusion (red arrow)

LV EF: left ventricular ejection fraction

Discussion

Myopericarditis is currently defined as the combination of acute pericarditis with coexistent myocarditis usually caused by viral infections, immunopathologic systemic processes, and certain drugs. Characteristics of myopericarditis include findings of elevated troponin levels, diffuse ST elevations on EKG with evidence

of myocardial dysfunction, and aspecific findings of increased brightness of the pericardium on two-dimensional echocardiography [4]. Rarely, monoclonal antibody infusions in specific cancer treatments, such as rituximab in hairy cell leukemia, have been found to develop myocarditis.

If we broaden the differential, Kounis syndrome also known as "allergic angina", has been reported as a possible complication of monoclonal infusions secondary to allergic reaction [3,5,6]. Myopericarditis was not found as a possible complication in the landmark study leading to approval for casirivimab/Imdevimab infusion in COVID-19-positive patients; however, reports of allergic reactions are a well-documented adverse event [7].

Since the patient had a positive COVID-19 result in the week prior to presentation and initially did not have severe symptoms requiring hospitalization, he qualified for the administration of casirivimab/imdevimab monoclonal infusion as an outpatient. Minutes after starting infusion therapy, the patient developed systemic symptoms consistent with allergic reactions. Given the landmark study findings, the infusion team responded appropriately by administering epinephrine and diphenhydramine and referring the patient to the ED, where further studies led to the diagnosis of acute myopericarditis.

Even though viral infections are a common cause of myopericarditis, we are unable to clearly differentiate between the infusion or the infection as the cause. The fact that the patient was asymptomatic prior to infusion, developed severe symptoms during the administration, and had rapid resolution of decreased EF and pericardial effusion increases the likelihood that it was caused by the infusion, as viral myopericarditis has a more prolonged resolution (four to six weeks).

Conclusions

As of this date, there are no reports of documented cases of casirivimab/imdevimab infusion-induced myocarditis. Common side effects of casirivimab/Imdevimab infusion are nausea, vomiting, pruritus, urticaria, chills, and flushing. However, our patient presented with chest pain, shortness of breath, hypotension, elevated troponins, and reduced EF on two-dimensional echocardiogram after the infusion. Therefore, we present a possible case of monoclonal antibody infusion-related myocarditis whether this be as a direct cause or as the allergic reaction caused by the infusion.

Additional Information

Disclosures

Human subjects: Consent was obtained or waived by all participants in this study. **Conflicts of interest:** In compliance with the ICMJE uniform disclosure form, all authors declare the following: **Payment/services info:** All authors have declared that no financial support was received from any organization for the submitted work. **Financial relationships:** All authors have declared that they have no financial relationships at present or within the previous three years with any organizations that might have an interest in the submitted work. **Other relationships:** All authors have declared that there are no other relationships or activities that could appear to have influenced the submitted work.

References

1. Mevorach D, Anis E, Cedar N, et al.: Myocarditis after BNT162b2 mRNA vaccine against covid-19 in Israel . *N Engl J Med*. 2021, 385:2140-9. [10.1056/NEJMoa2109730](https://doi.org/10.1056/NEJMoa2109730)
2. Bozkurt B, Kamat I, Hotez PJ: Myocarditis with COVID-19 mRNA vaccines . *Circulation*. 2021, 144:471-84. [10.1161/CIRCULATIONAHA.121.056135](https://doi.org/10.1161/CIRCULATIONAHA.121.056135)
3. Kounis NG, Soufras GD, Tsigkas G, Hahalis G: Adverse cardiac events to monoclonal antibodies used for cancer therapy: the risk of Kounis syndrome. *Oncoimmunology*. 2014, 3:e27987. [10.4161/onci.27987](https://doi.org/10.4161/onci.27987)
4. Imazio M, Trinchero R: Myopericarditis: etiology, management, and prognosis. *Int J Cardiol*. 2008, 127:17-26. [10.1016/j.ijcard.2007.10.053](https://doi.org/10.1016/j.ijcard.2007.10.053)
5. Bonaca MP, Olenchok BA, Salem JE, et al.: Myocarditis in the setting of cancer therapeutics: proposed case definitions for emerging clinical syndromes in cardio-oncology. *Circulation*. 2019, 140:80-91. [10.1161/CIRCULATIONAHA.118.034497](https://doi.org/10.1161/CIRCULATIONAHA.118.034497)
6. Kounis NG, Mazarakis A, Tsigkas G, Giannopoulos S, Goudevenos J: Kounis syndrome: a new twist on an old disease. *Future Cardiol*. 2011, 7:805-24. [10.2217/fca.11.63](https://doi.org/10.2217/fca.11.63)
7. Weinreich DM, Sivapalasingam S, Norton T, et al.: REGN-COV2, a neutralizing antibody cocktail, in outpatients with covid-19. *N Engl J Med*. 2021, 384:238-51. [10.1056/NEJMoa2035002](https://doi.org/10.1056/NEJMoa2035002)