

Artery of Percheron Infarct: A Rare Case of Stroke in Pregnancy

Review began 10/19/2022

Review ended 10/28/2022

Published 10/28/2022

© Copyright 2022

Abukhairat et al. This is an open access article distributed under the terms of the Creative Commons Attribution License CC-BY 4.0., which permits unrestricted use, distribution, and reproduction in any medium, provided the original author and source are credited.

Saliha M. Abukhairat ¹, Hadi S. Alyami ², Fatemah A. Alshammaa ³, Fatema A. Jamsheer ⁴, Nadeyah Y. Baeyti ¹, Maha M. Aljehani ⁵, Mohd Al Ghadeeb ⁶

1. General Practice, Jazan University, Jazan, SAU 2. General Practice, King Faisal University, Hofuf, SAU 3. General Practice, Arabian Gulf University, Manama, BHR 4. General Practice, Royal College of Surgeons in Ireland, Manama, BHR 5. General Practice, Ibn Sina National College for Medical Studies, Jeddah, SAU 6. Radiology, King Fahad Hospital, Hofuf, SAU

Corresponding author: Mohd Al Ghadeeb, mohdghadeeb2@gmail.com

Abstract

Cerebrovascular complications, including strokes, are relatively frequent during pregnancy. Artery of Percheron is an anatomic variant that supplies the paramedian thalamus. Occlusion of this artery results in bilateral thalamic infarction, which manifests clinically with altered mental status. We present the case of a 33-year-old pregnant woman who presented with drowsiness and headache. The patient was at 12 weeks of gestation. She had normal vital signs, including blood pressure, and no focal neurological deficits were noted on physical examination. Magnetic resonance imaging of the brain was performed. The scan demonstrated abnormal high signal intensity in both thalami on T2-weighted images and corresponding restricted diffusion and low apparent diffusion coefficient. Such findings were consistent with the artery of Percheron infarct. The patient received antiplatelet therapy and exhibited gradual improvement. On discharge, the patient had a near-complete resolution of symptoms. Artery of Percheron infarct is a rare type of stroke. Clinicians should be able to recognize its clinical and imaging features.

Categories: Emergency Medicine, Neurology, Radiology

Keywords: case report, computed tomography, magnetic resonance imaging, artery of percheron infarct, pregnancy, stroke

Introduction

Cardiovascular events are not uncommon during pregnancy. Certain physiological changes during pregnancy are associated with an increased risk of thromboembolic complications. These include alteration in the coagulation factors, cardiovascular hydrodynamics, and endothelial dysfunction [1]. It is estimated that the incidence of stroke in pregnant women is three times higher than in their non-pregnant counterparts [2]. Several conditions in pregnancy can predispose to strokes, such as eclampsia, posterior reversible encephalopathy syndrome, cerebral venous thrombosis, and HELLP syndrome [1]. Here, we present the case of a Percheron artery stroke in a pregnant woman, a rare type of stroke.

Case Presentation

We present the case of a 33-year-old pregnant woman who was brought to our emergency department by her husband who noticed her becoming very drowsy in the last few hours. The patient reported a history of worsening headaches and nausea for one week before the presentation. The patient had a history of hypertension and diabetes mellitus that was diagnosed at the age of 30 years. Her surgical history was remarkable for sleeve gastrectomy for weight control. Her medication history included metformin 500 mg and amlodipine 5 mg daily. The patient was pregnant at 12 weeks of gestation. There was no history of prior pregnancies or miscarriages. The family history was remarkable for migraine in her sisters. However, the patient did not experience any episodes of migraine. The patient worked as a school teacher. She never smoked or consumed alcohol.

On physical examination, the patient appeared drowsy. She was oriented to person, but not to time or place. The vital signs included a temperature of 37.1°C, a pulse rate of 82 beats per minute, a blood pressure of 105/72 mmHg, and a respiratory rate of 10 breaths per minute. There was no focal neurological deficit. A complete neurological assessment was not possible as the patient was not fully oriented. Laboratory parameters including hematological and biochemical parameters were within the normal reference range. These included the lipid profile and hemoglobin 1Ac.

The patient refused to have a computed tomography scan of the brain. Because the patient was pregnant and had sudden onset of decreased level of consciousness, magnetic resonance imaging of the brain was performed. The scan demonstrated foci of abnormally increased signal intensity in the medial margins of both thalami with associated restriction of diffusion and decreased apparent diffusion coefficient. These findings represented the diagnosis of acute infarction due to Percheron artery occlusion (Figures 1-4).

How to cite this article

Abukhairat S M, Alyami H S, Alshammaa F A, et al. (October 28, 2022) Artery of Percheron Infarct: A Rare Case of Stroke in Pregnancy. Cureus 14(10): e30798. DOI 10.7759/cureus.30798

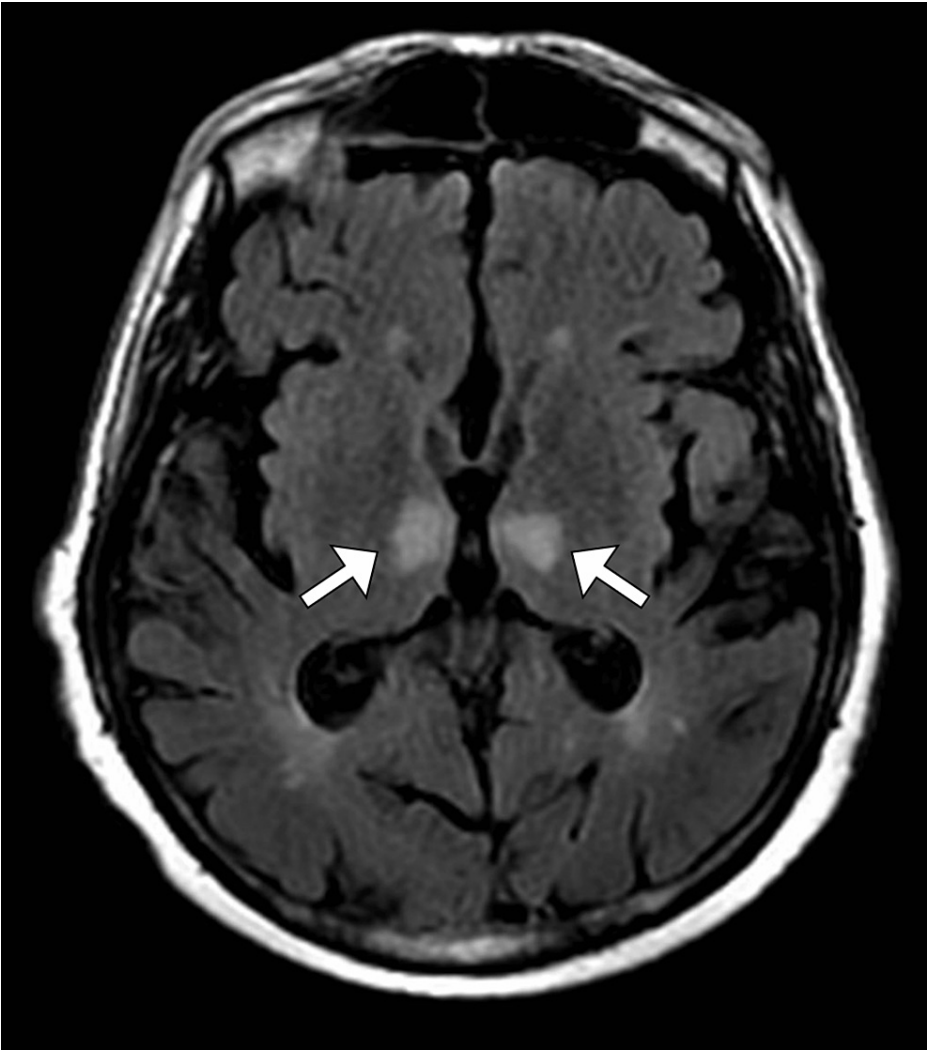

FIGURE 1: Axial FLAIR image of brain MRI shows abnormally increased signal intensity (arrows) in paramedian thalami.

FLAIR: fluid-attenuated inversion recovery; MRI: magnetic resonance imaging

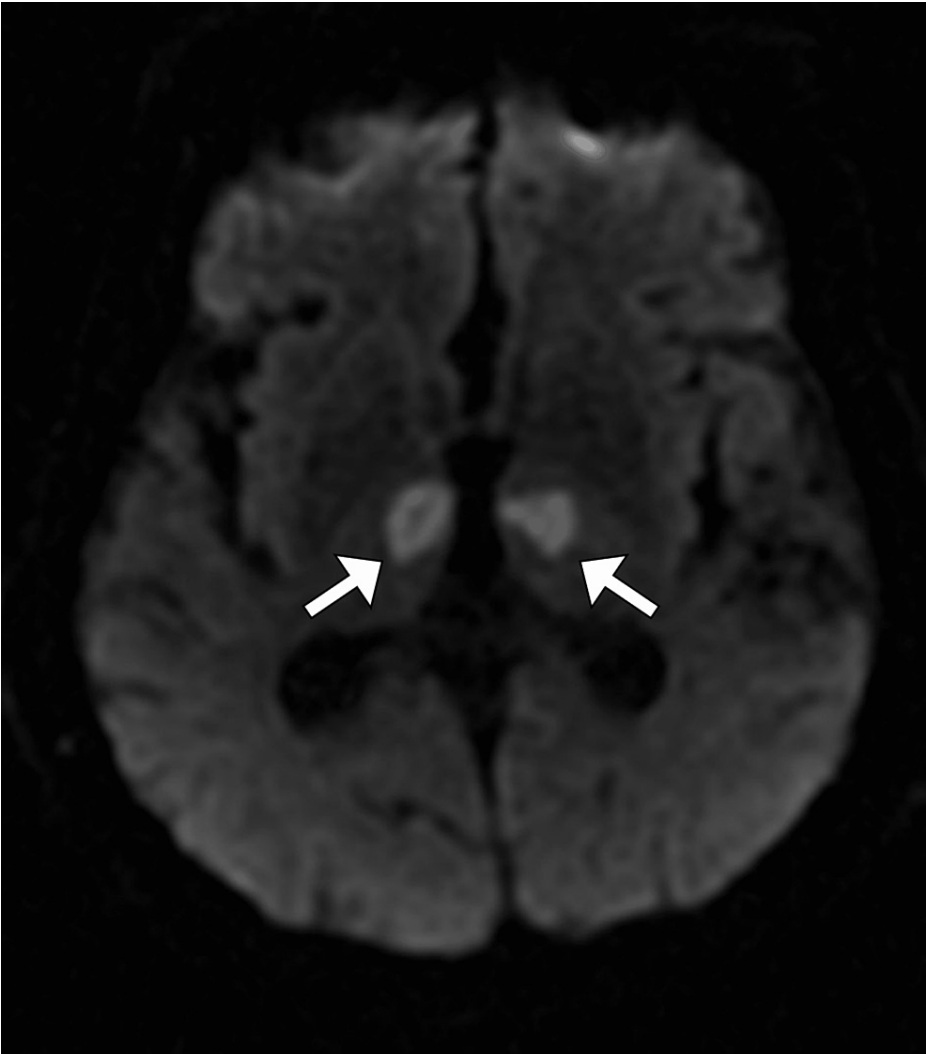

FIGURE 2: Axial DWI image of brain MRI shows areas of restricted diffusion (arrows) in paramedian thalami.

DWI: diffusion-weighted imaging; MRI: magnetic resonance imaging

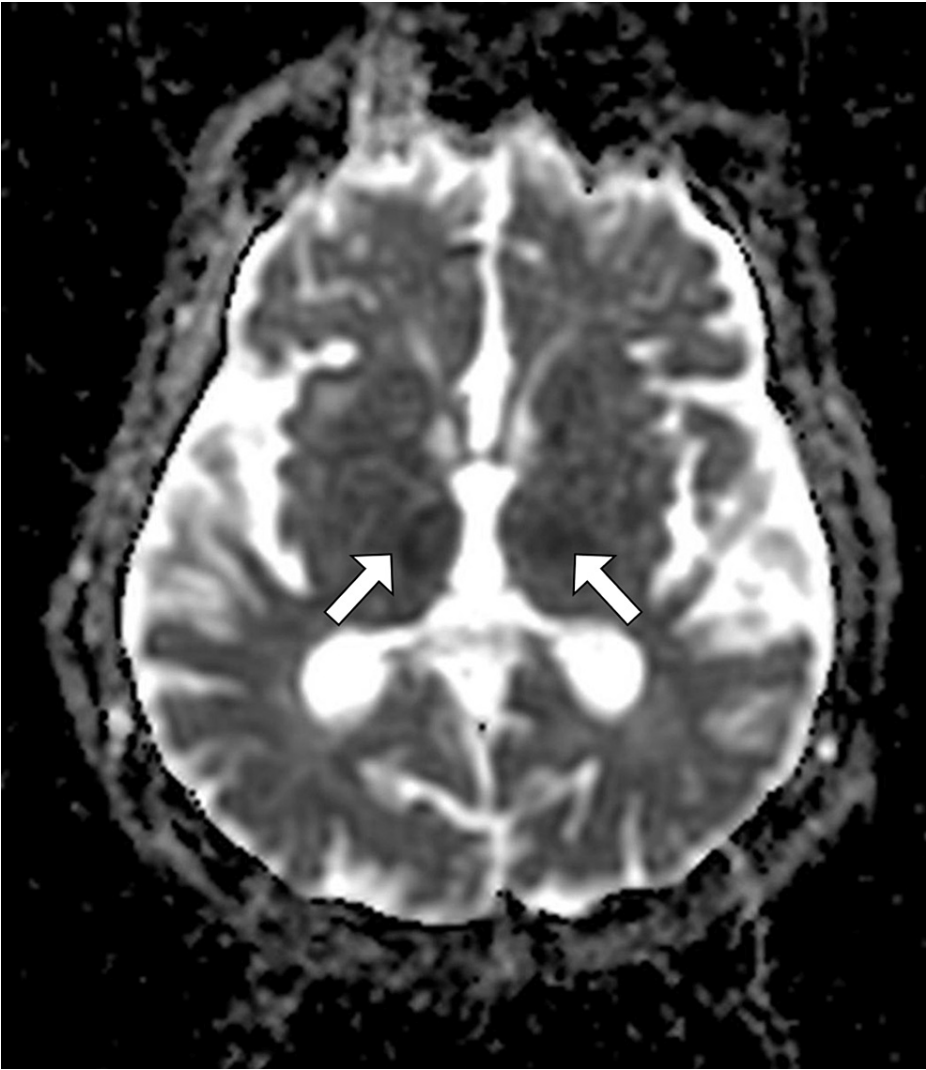

FIGURE 3: MRI ADC map image of the brain shows decreased diffusion in both thalami (arrows).

MRI: magnetic resonance image; ADC: apparent diffusion coefficient

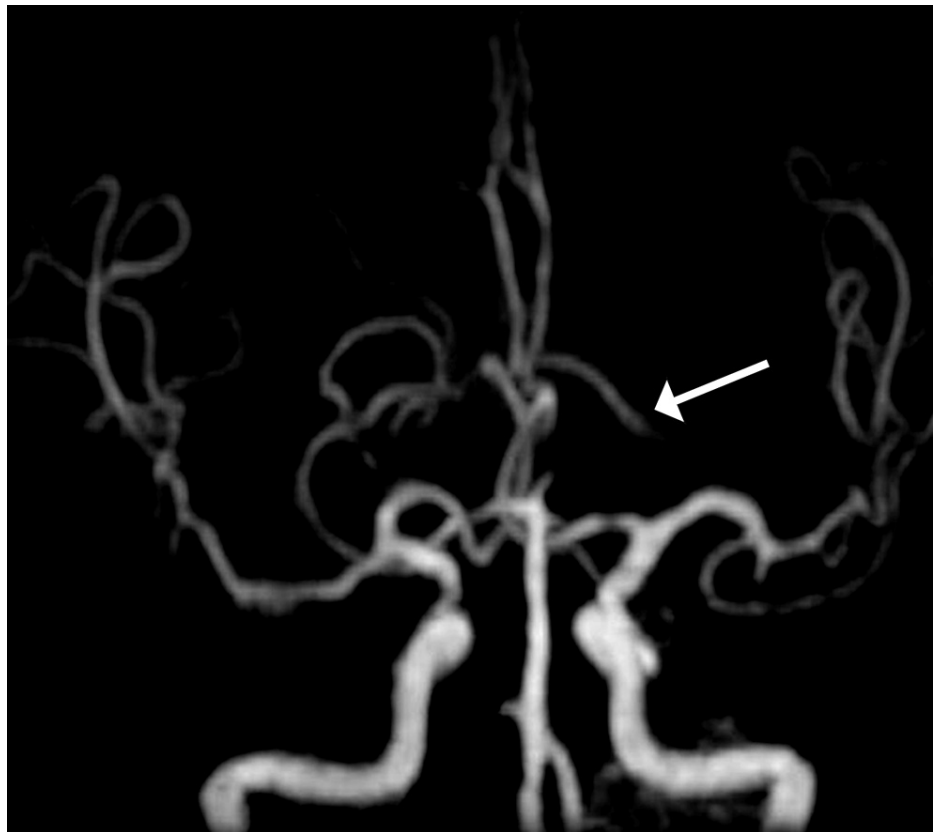

FIGURE 4: MRA image shows an abrupt cutoff of flow in an artery arising from the left posterior cerebral artery (arrow). However, there is no abnormal occlusion on the contralateral side. Hence, this finding suggests the diagnosis of an infarct due to the artery of Percheron.

MRA: magnetic resonance angiography

Subsequently, aspirin 81 mg was administered daily. The patient exhibited gradual improvement. She was discharged after one week of hospitalization. On discharge, the patient's neurological deficits had resolved. No complications occurred throughout her remaining pregnancy period. The patient had an unremarkable spontaneous vaginal delivery at term. The complete thrombophilia workup revealed normal results. The thrombophilia workup included factor V Leiden, factor II mutation, homocysteine, protein C, protein S, and antithrombin III.

Discussion

We report a rare case of artery of Percheron infarct. Four anatomic variants of the blood supply for the paramedian thalamus have been described. In type I, two paramedian arteries arise from the proximal segments of posterior cerebral arteries separately. In type IIa, two paramedian arteries arise from a single posterior cerebral artery. In type IIb, also known as the Percheron artery, a single paramedian artery arises from a single posterior cerebral artery and then bifurcates to supply both paramedian thalami. In type III, there is communication between both paramedian arteries that arise from both posterior cerebral arteries [3]. It is estimated that one-third of the population has an anatomic variant of the Percheron artery [3].

The occlusion of the Percheron artery results in an ischemic infarction of the bilateral paramedian thalami. The typical clinical manifestations of bilateral thalamic infarcts include altered mental status, vertical gaze palsy, and memory impairments. The diagnosis of a Percheron stroke might be challenging, particularly in patients with normal findings on computed tomography [4]. Magnetic resonance imaging remains the diagnostic method of choice for an accurate and reliable diagnosis as a computed tomography scan has 50% sensitivity only [5]. Because the Percheron artery has a small caliber, its occlusion might not be demonstrated on computed tomography angiography or magnetic resonance imaging angiography [6]. In the present case, however, the occlusion of the artery of Percheron was evident on the magnetic resonance angiography. However, even with the absence of abnormalities on magnetic resonance angiography, the diagnosis of artery of Percheron should be considered, particularly in patients with altered sensorium and bilateral thalamic infarcts. The differential diagnosis of Percheron stroke is limited. For example, deep

cerebral venous thrombosis can also present with headache, seizure, and neurological deficits with bilateral thalamic lesions on imaging. Wernicke's encephalopathy and osmotic myelinolysis may share similar imaging features. However, their clinical presentations are different. Lastly, West Nile encephalitis and Japanese encephalitis may have similar clinical and imaging features to that of the artery of Percheron infarct. However, these infections typically occur in certain endemic areas [4,6].

The prognosis of the artery of Percheron stroke is favorable if the diagnosis is made rapidly within the thrombosis therapeutic window [4]. However, as in our case, the diagnosis is often delayed due to non-specific clinical manifestations of this type of stroke. Despite the fact that the patient did not receive thrombolysis therapy, the outcome in the present case was very favorable as a nearly complete resolution of symptoms occurred.

Conclusions

The case demonstrated the clinical and imaging manifestations of the artery of Percheron stroke in a pregnant woman. Prompt diagnosis of this condition is facilitated by the awareness of the broad spectrum of stroke manifestations. Although it is a rare type of stroke, physicians should be familiar with the imaging features of Percheron stroke to initiate rapid treatment.

Additional Information

Disclosures

Human subjects: Consent was obtained or waived by all participants in this study. **Conflicts of interest:** In compliance with the ICMJE uniform disclosure form, all authors declare the following: **Payment/services info:** All authors have declared that no financial support was received from any organization for the submitted work. **Financial relationships:** All authors have declared that they have no financial relationships at present or within the previous three years with any organizations that might have an interest in the submitted work. **Other relationships:** All authors have declared that there are no other relationships or activities that could appear to have influenced the submitted work.

References

1. Feske SK, Singhal AB: Cerebrovascular disorders complicating pregnancy. *Continuum (Minneapolis)*. 2014, 20:80-99. [10.1212/01.CON.0000443838.95260.4b](https://doi.org/10.1212/01.CON.0000443838.95260.4b)
2. Swartz RH, Cayley ML, Foley N, et al.: The incidence of pregnancy-related stroke: a systematic review and meta-analysis. *Int J Stroke*. 2017, 12:687-97. [10.1177/1747493017723271](https://doi.org/10.1177/1747493017723271)
3. Khanni JL, Casale JA, Koek AY, Espinosa Del Pozo PH, Espinosa PS: Artery of Percheron infarct: an acute diagnostic challenge with a spectrum of clinical presentations. *Cureus*. 2018, 10:e3276. [10.7759/cureus.3276](https://doi.org/10.7759/cureus.3276)
4. Snyder HE, Ali S, Sue J, Unsal A, Fong C, Deng Z: Artery of Percheron infarction with persistent amnesia: a case report of bilateral paramedian thalamic syndrome. *BMC Neurol*. 2020, 20:370. [10.1186/s12883-020-01949-0](https://doi.org/10.1186/s12883-020-01949-0)
5. Shea YF, Lin OY, Chang RS, Luk JK: Artery of Percheron infarction. *Hong Kong Med J*. 2012, 18:446.e1-2.
6. Cassourret G, Prunet B, Sbardella F, Bordes J, Maurin O, Boret H: Ischemic stroke of the artery of Percheron with normal initial MRI: a case report. *Case Rep Med*. 2010, 2010:425734. [10.1155/2010/425734](https://doi.org/10.1155/2010/425734)