

Primary Ewing's Sarcoma of the Penis: First Reported Case in the United Kingdom

Peter Estaphanous¹, David Dickerson¹, Francesca Maggiani², Alireza Vosough³, Aditya Manjunath¹

Review began 11/13/2022

Review ended 11/16/2022

Published 11/20/2022

© Copyright 2022

Estaphanous et al. This is an open access article distributed under the terms of the Creative Commons Attribution License CC-BY 4.0., which permits unrestricted use, distribution, and reproduction in any medium, provided the original author and source are credited.

1. Urology, Bristol Urological Institute North Bristol NHS Trust, Bristol, GBR 2. Pathology, North Bristol NHS Trust, Bristol, GBR 3. Radiology, North Bristol NHS Trust, Bristol, GBR

Corresponding author: Peter Estaphanous, peterkamalfarah@yahoo.com

Abstract

Penile cancer is generally rare, and Squamous cell cancer of the penis is the most common histological type. Sarcoma of the penis has a low incidence, but they tend to grow faster than other penile cancers. One of the rarest types of penile sarcomas is Extra-Skeletal Ewing's Sarcoma (EES). The management of such cases can be challenging, and treatment guidelines do not exist for these rare cases. We present a rare case of EES that has developed in the penis of a young patient in the United Kingdom.

Categories: Pathology, Urology, Oncology

Keywords: urologic cancer, uro oncology, ewing's sarcoma, penile cancer, urology, andrology, penile tumour, extraskeletal ewing's sarcoma, sarcoma penis, extraosseous ewing's sarcoma

Introduction

Ewing's sarcoma (ES) is a rare tumor; however, it is considered the second most common bone tumor of malignant nature in children [1]. It falls among a family of tumors called Ewing's sarcoma family, with primitive neuroectodermal tumors (PNET) and Askin tumors [2]. ES commonly arises from the bone marrow cavity of the pelvis, long bones, and ribs [3]. It is known to be an aggressive and poorly differentiated tumor with a high potential to recur and metastasize due to its increased biological activity [4,5]. The spread is commonly hematogenous and rarely lymphatic. Given that ES is a chemo-sensitive and radio-sensitive tumor, the principles of ES treatment consist of combined neoadjuvant chemotherapy followed by local treatment with surgery. Radiotherapy is also considered but prefers surgical treatment over irradiation alone [6].

If ES primarily arises from soft tissue, it is called Extra-skeletal Ewing's sarcoma (EES). It represents 10-20% of ES, commonly arising from extremities, chest wall, paravertebral space, and retroperitoneum. Rare locations were also reported, such as the heart, kidneys, jejunum, larynx, and vulva [7]. Primary EES of the Penis is extremely rare, and less than 10 cases are reported worldwide [5]. We present the first case to be registered in the United Kingdom.

Case Presentation

An 18-year-old male patient, who does not have any significant past medical or family history, presented to his local hospital with a progressively enlarging painless lump at the base of the penis on the left side over three months. It has not affected his urinary or erectile function, and he did not report any other systemic symptoms such as weight loss or loss of appetite.

Clinical examination revealed a 6 cm firm mass at the penoscrotal junction, which felt attached to the underlying penile structures. Both testicles were spared and of normal size and consistency, and there was no palpable regional lymphadenopathy.

Magnetic Resonance Imaging (MRI) of the penis has been arranged. It showed a 5.5 cm enhancing mass at the base of the penis that appeared separate from the underlying corpora cavernosa (Figures 1-3). Staging Computed Tomography (CT) scan confirmed no evidence of metastatic disease.

How to cite this article

Estaphanous P, Dickerson D, Maggiani F, et al. (November 20, 2022) Primary Ewing's Sarcoma of the Penis: First Reported Case in the United Kingdom. Cureus 14(11): e31698. DOI 10.7759/cureus.31698

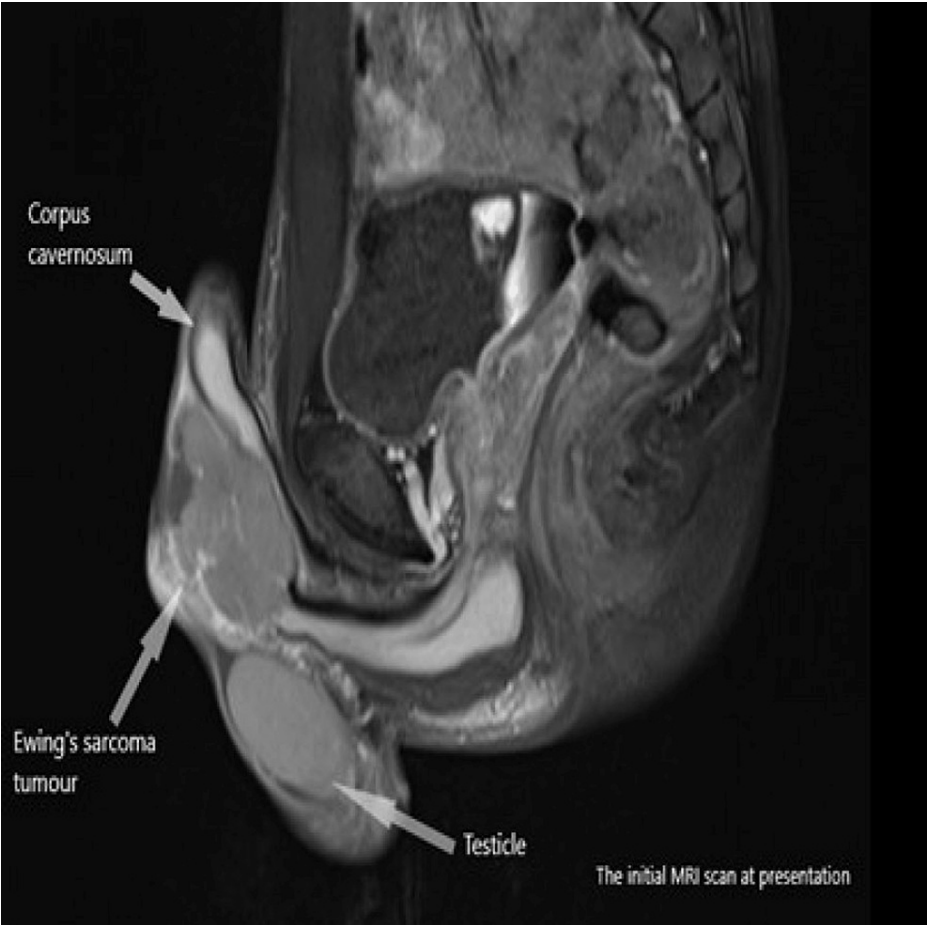

FIGURE 1: Initial Magnetic Resonance Imaging (MRI) scan at presentation (sagittal plane).

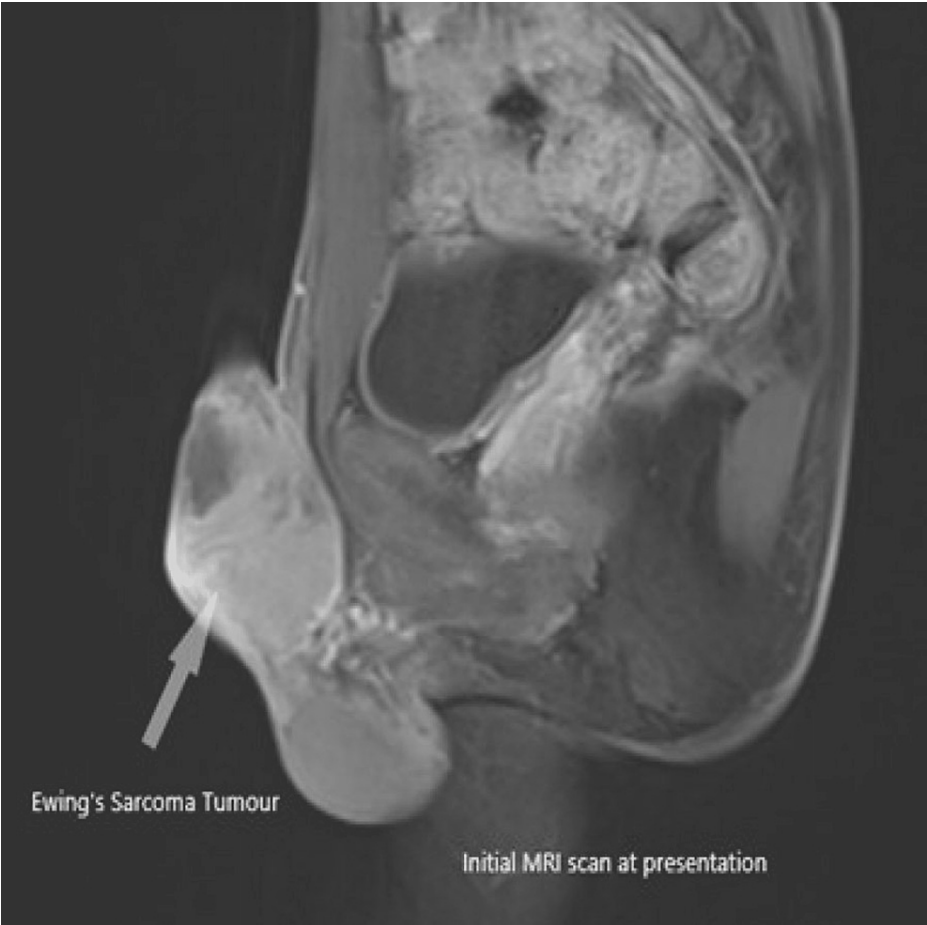

FIGURE 2: Initial MRI scan at presentation (sagittal plane).

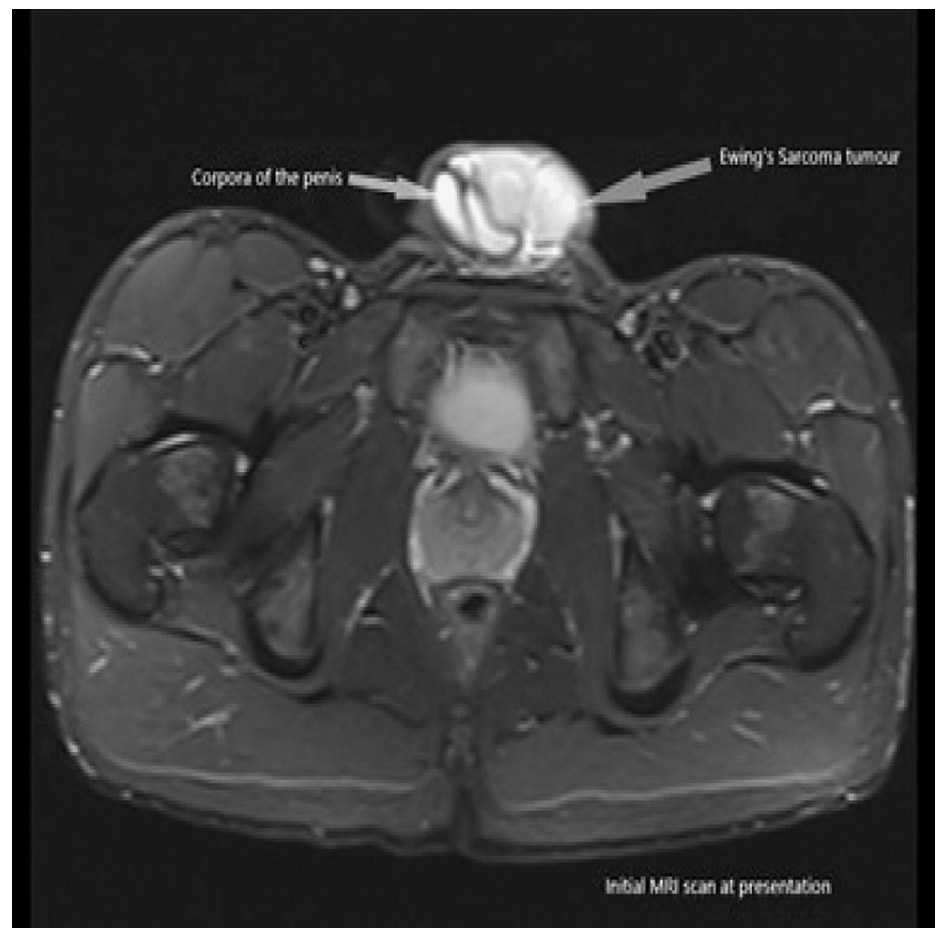

FIGURE 3: Initial MRI scan at presentation (axial plane)

An incision biopsy was performed. Immunohistochemistry revealed tumor cells that showed positivity with CD99, focal positivity with CD56, and negativity with CD45, CD20, CD3, S100, myogenin, WT1, MYO-D1, and myeloperoxidase. Scattered cells also express Epithelial Membrane Antigen (EMA). The features of a poorly differentiated round cell sarcoma were consistent with a soft tissue Ewing's sarcoma. This diagnosis has been confirmed by demonstrating a characteristic EWSR1 (22q12.2) rearrangement detected by Fluorescence In Situ Hybridisation (FISH).

Given the rarity of the case, the histopathological diagnosis was challenging. The case was sent for an expert pathologist review in a highly specialized orthopedic center, which agreed with the diagnosis of EES.

A staging fluorodeoxyglucose (FDG) Positron Emission Tomography-Computed Tomography (PET/CT) scan followed and confirmed FDG avid lesion of the penis in keeping with the known sarcoma. No FDG avid metastatic disease was demonstrated; however, some mildly prominent retroperitoneal lymph nodes were believed to be reactive rather than malignant.

The case was reviewed in the Supra-Regional Penile Cancer multi-disciplinary team meeting (MDT), which questioned the involvement of the urethra as it was not clear on the initial MRI scan. The imaging review was suspicious for tumor extension beyond the pubic symphysis. According to Ewing's sarcoma protocol, the patient received neo-adjuvant chemotherapy, which involved 11 cycles of alternating Vincristine/Doxorubicin/Cyclophosphamide and Ifosfamide/Etoposide. He was also offered sperm storage. He had an excellent response to the neo-adjuvant chemotherapy with significant downsizing of the tumor seen on serial imaging (Figures 4-6).

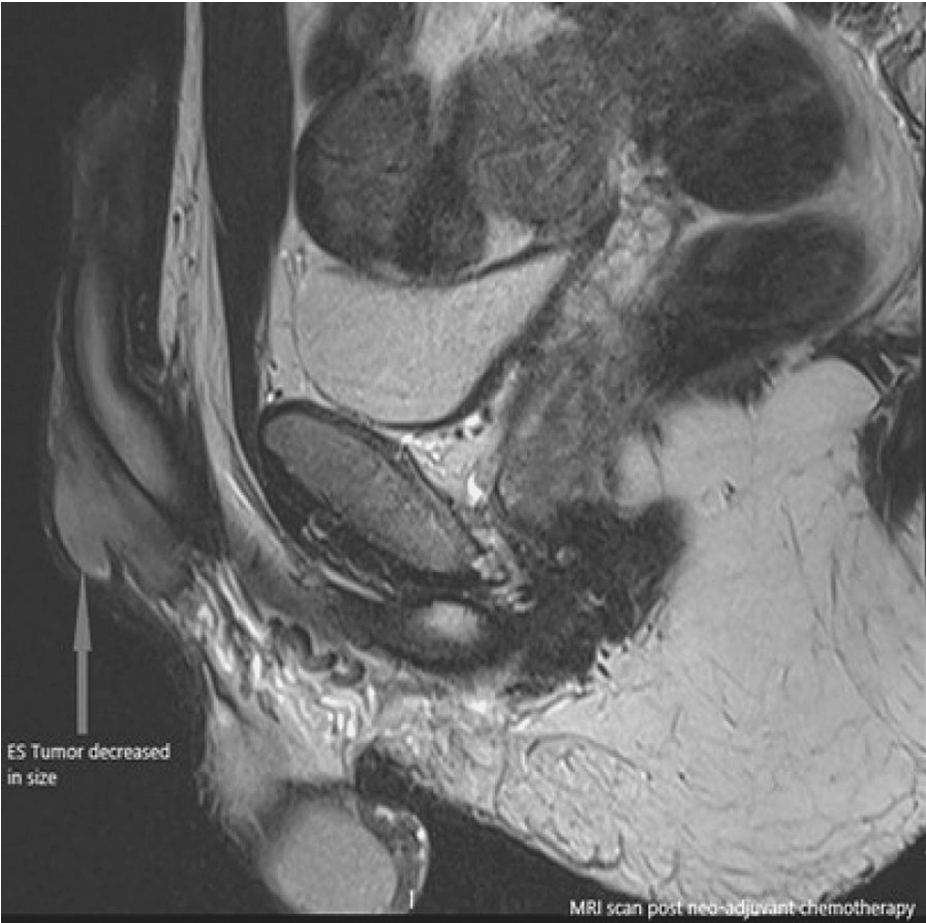

FIGURE 4: MRI scan post-neo-adjuvant chemotherapy showing interval decrease of the tumor size (sagittal plane).

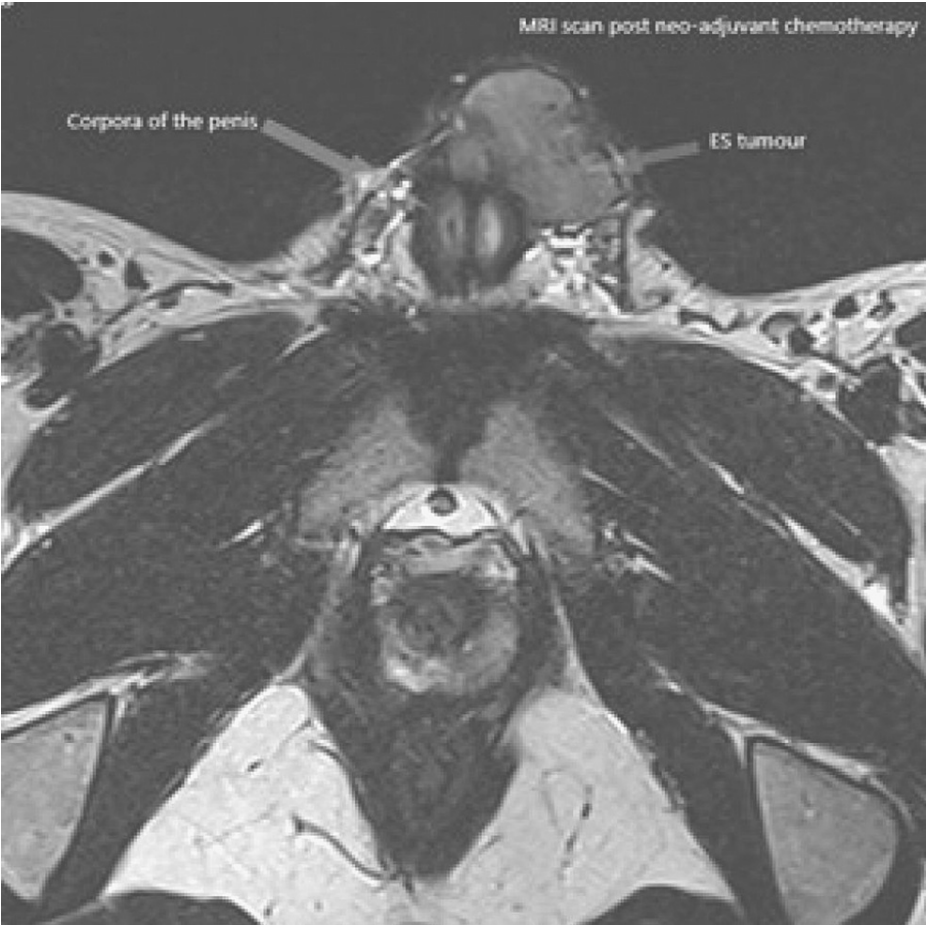

FIGURE 5: MRI scan post-neo-adjuvant chemotherapy showing interval decrease of the tumor size (axial plane).

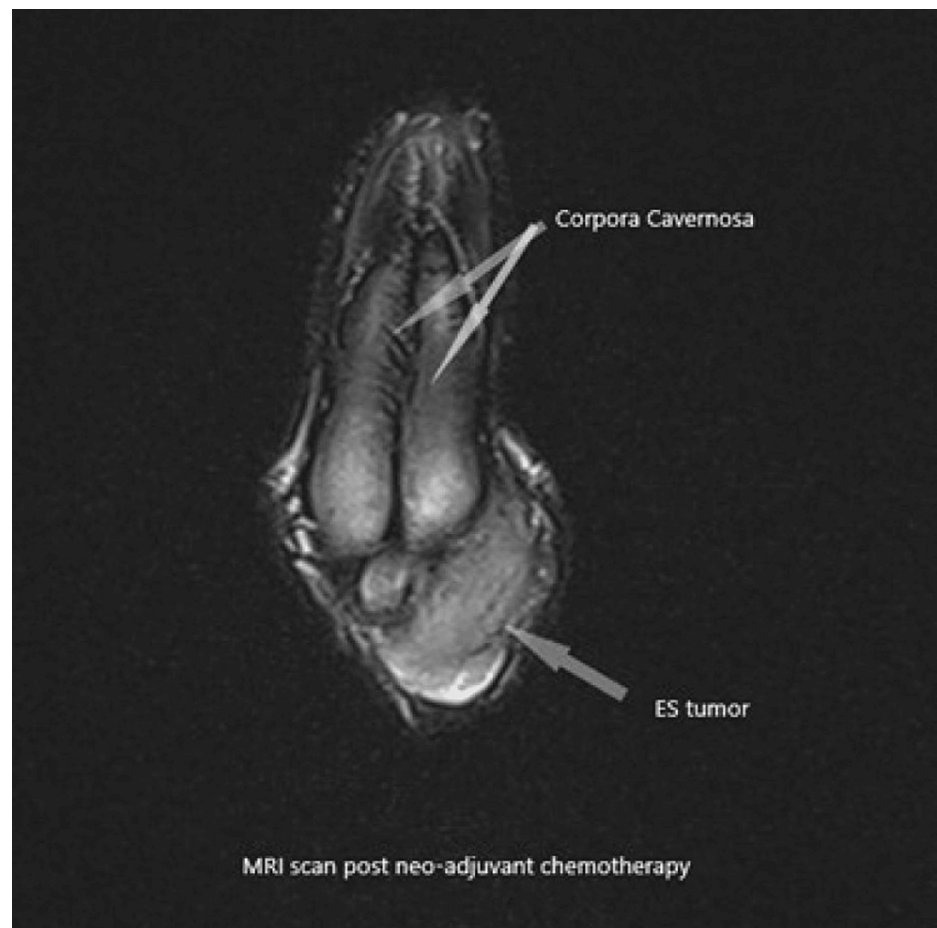

FIGURE 6: MRI scan post-neo-adjuvant chemotherapy showing interval decrease of the tumor size (coronal plane).

The patient then underwent radical total penectomy and perineal urethrostomy, which included an elliptical incision around the base of the penis, mobilization of the penis 4cm proximal to the mass, and routine hemisection of the penis and the urethra 1.5cm proximal to the mass than the creation of a perineal urethrostomy. Leaving an adequate stump for consideration of surgical reconstruction while ensuring adequate excision with clear margins is the challenge of the operation.

The specimen was sent for histopathological assessment (Figures 7-10). Postoperatively, he recovered well and received psychological support from Psychological Health Services and the Teenage and Young Adult Cancer Service (TYA). As per ES protocol, the patient received three more chemotherapy cycles of alternating Vincristine/Doxorubicin/Cyclophosphamide and Ifosfamide/Etoposide. After a period of cancer-free survival, the patient will be considered for total phallic reconstruction if he wishes.

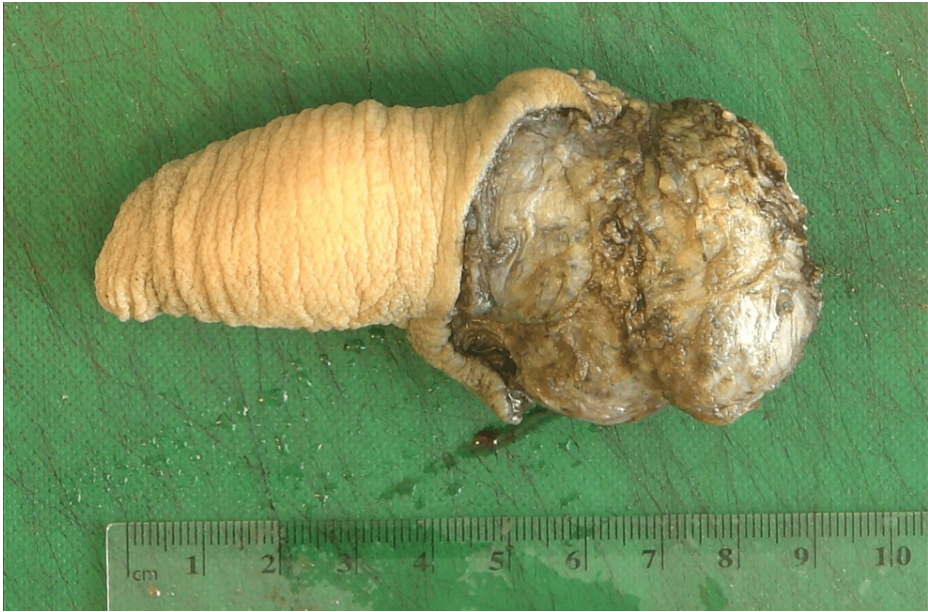

FIGURE 7: Pathological specimen showing a dorsal view of the penis and the tumor.

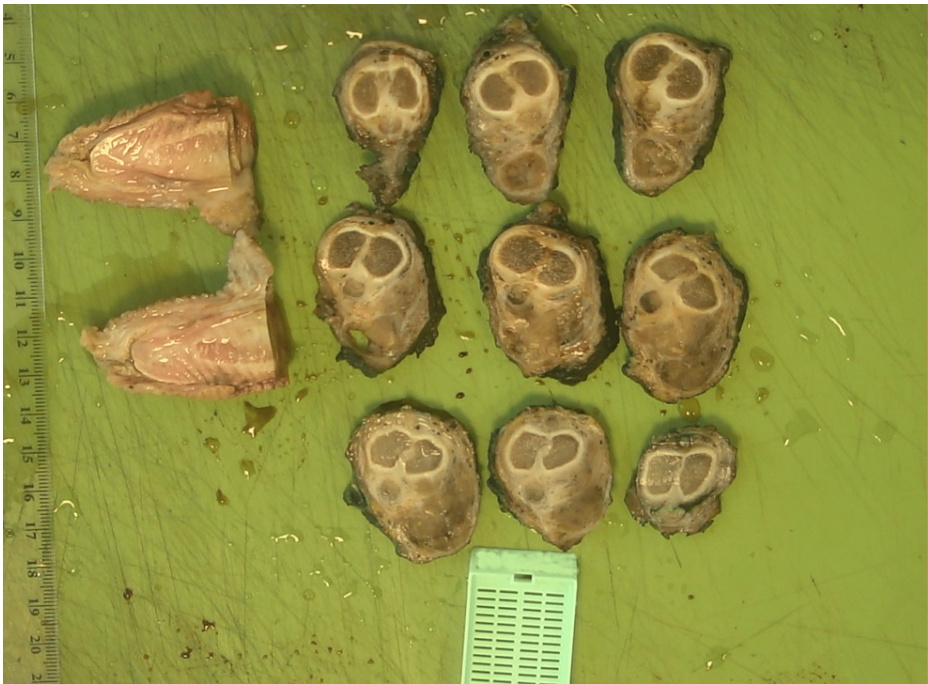

FIGURE 8: Pathological specimen showing sections through the penis and the tumor.

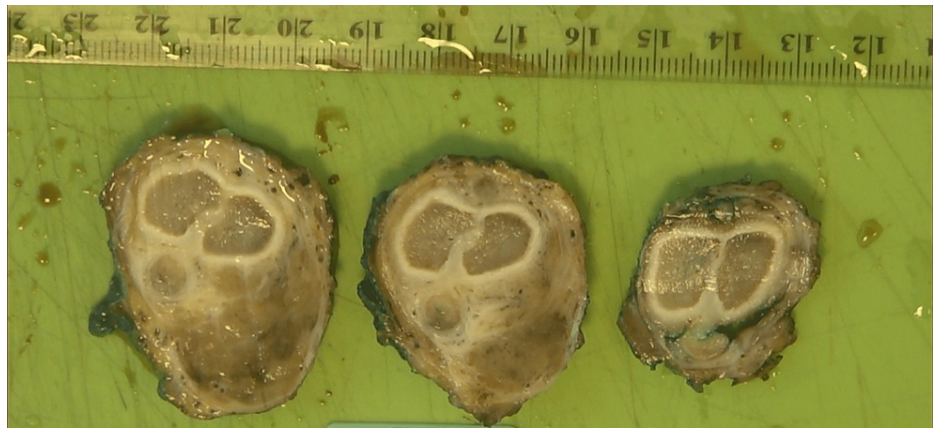

FIGURE 9: Pathological specimen showing axial sections through the penis and the tumor.

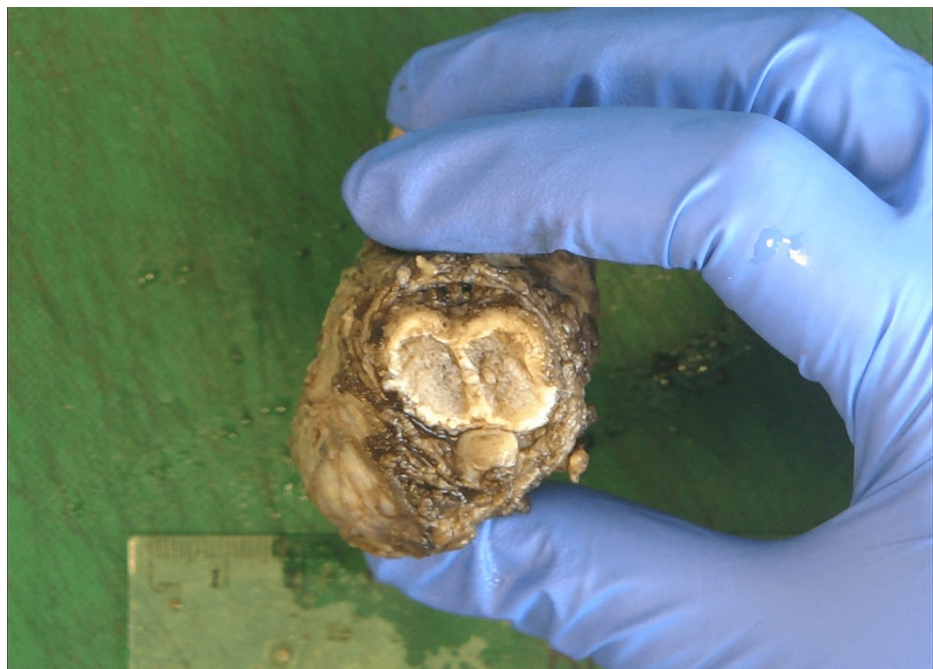

FIGURE 10: Pathological specimen showing axial sections through the penis and the tumor.

Histopathology confirmed that the morphology and immunophenotype are compatible with the original diagnosis of Ewing's sarcoma, with chemotherapy-induced fibrotic changes of the adjacent stroma. The surgical margins were confirmed to be clear. According to the protocol for follow-up of intermediate and high-grade soft tissue sarcoma, the patient will have three monthly follow-ups for one year, four monthly follow-ups until year 3, 6 monthly follow-ups until year five, then yearly follow-ups for 10 years, and then discharge can be considered. The follow-ups might include regular MRI or CT scans and chest X-rays depending on the patient's symptoms and the judgment of the oncologist or the surgeon.

Discussion

Extraskelletal occurrence of ES is rare; however, it can occur in any location [8]. Upon review of the medical literature, we identified cases reported in female and male genital organs such as the vulva, vagina, uterus, ovaries, and testicles [9,10]. Even so, the occurrence of ES in the penis is infrequent. Six cases of primary ES of the penis have been reported. Two cases in China [7,11], one in India [12], one in the United States of America (USA) [13], one in Turkey [14], and one in the Czech Republic [5]. The youngest of these cases was 12 years old, and the oldest was 32 years old [5,11].

The diagnosis is made with imaging, and a biopsy obtains a tissue diagnosis. MRI scan with prostaglandin injection to artificially induce erection is the imaging modality of choice for penile lesions [12]. MRI features include iso-intensity on T1-weighted (T1W) (Figure 11) and hypo-intensity on T2-weighted (T2W) (Figure 12).

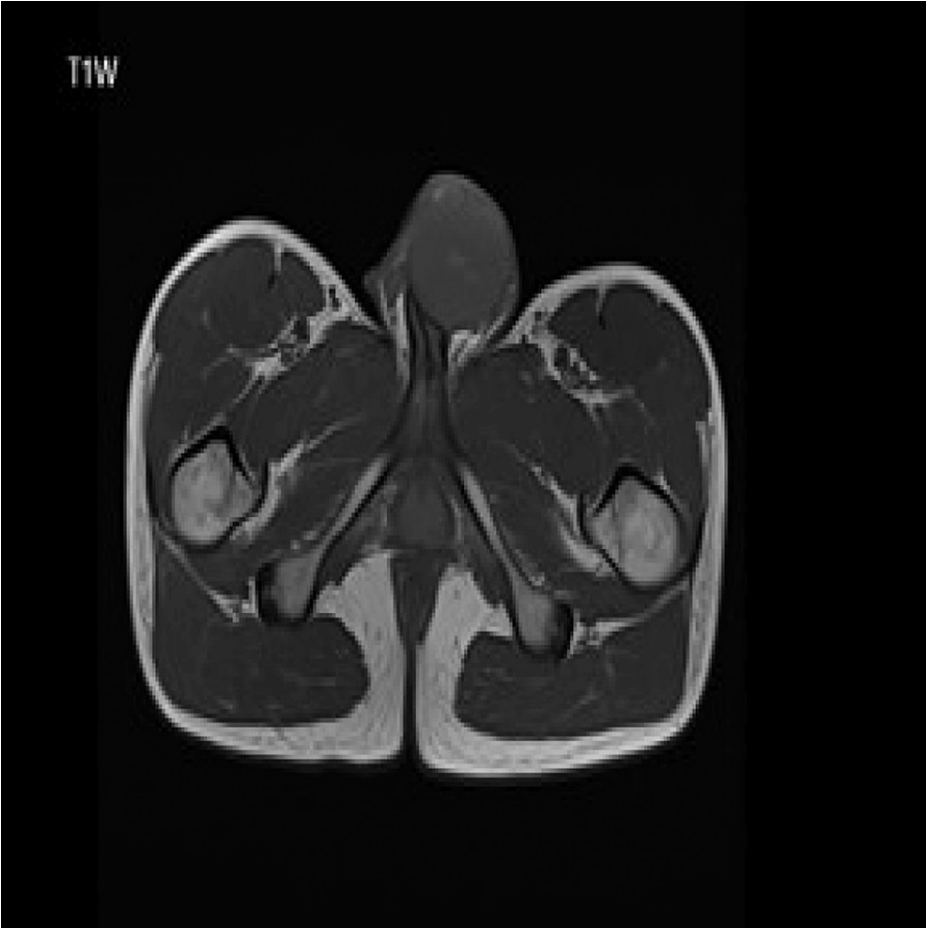

FIGURE 11: T1W image

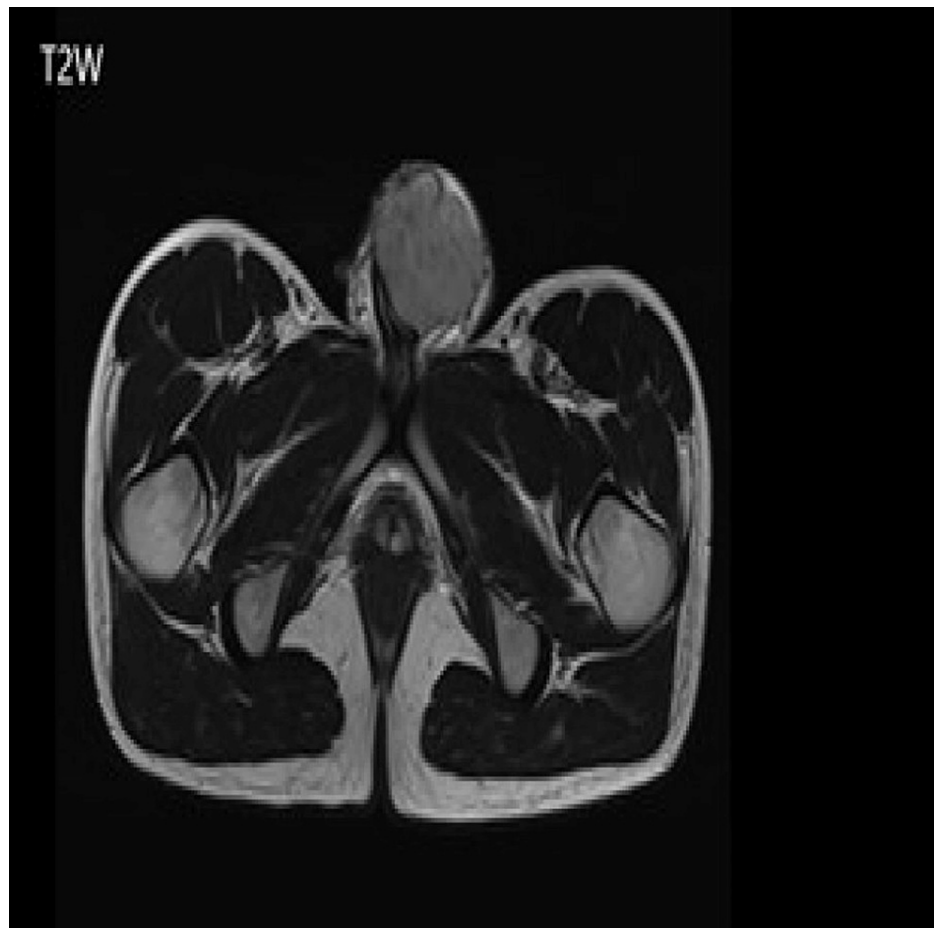

FIGURE 12: T2W image

Histologically, EES is composed of round or oval cells with round hyperchromatic nuclei separated by fibrous septa. These cells are usually rich in glycogen [15]. Immunohistochemically, EES shows positivity for CD99, CD56, and less commonly to Neuron Specific Enolase (NSE) and S-100. The FISH test is also helpful in establishing the presence of the t11:12 translocation [16].

EES is chemo and radiosensitive. Treatment is, therefore, multi-modal, neo-adjuvant chemotherapy and surgical treatment with or without adjuvant radiotherapy [6]. Psychological support is crucial, especially for young patients, and it helps with tolerating chemotherapy's debilitating side effects and in coming up with the functional and psychological effects of penile amputation. If feasible, future reconstruction should be considered, especially in a young patient, and it should be included in discussion with the patient. Surgical resection can factor in future reconstruction by leaving a small penile remnant and maintaining urethral length to facilitate phalloplasty.

Conclusions

The occurrence of primary penile EES is infrequent. Our case exemplifies how a multi-disciplinary approach in a specialized penile cancer center is essential in providing optimum oncological, functional, and psychological care and outcomes in such rare cases. As it is a rare case, no guidelines for management are available. Our case highlights the required investigations for diagnosis and the steps of management. It also emphasizes the role of psychological support, especially for young patients, and the importance of taking future reconstruction into account.

Additional Information

Disclosures

Human subjects: Consent was obtained or waived by all participants in this study. **Conflicts of interest:** In compliance with the ICMJE uniform disclosure form, all authors declare the following: **Payment/services info:** All authors have declared that no financial support was received from any organization for the submitted work. **Financial relationships:** All authors have declared that they have no financial relationships at present or within the previous three years with any organizations that might have an

interest in the submitted work. **Other relationships:** All authors have declared that there are no other relationships or activities that could appear to have influenced the submitted work.

References

1. Gorlick R, Janeway K, Lessnick S, Randall RL, Marina N: Children's Oncology Group's 2013 blueprint for research: bone tumors. *Pediatr Blood Cancer*. 2013, 60:1009-15. [10.1002/pbc.24429](#)
2. Baldini EH, Demetri GD, Fletcher CD, Foran J, Marcus KC, Singer S: Adults with Ewing's sarcoma/primitive neuroectodermal tumor: adverse effect of older age and primary extraosseous disease on outcome. *Ann Surg*. 1999, 230:79-86. [10.1097/00000658-199907000-00012](#)
3. Patnaik S, Yarlagadda J, Susarla R: Imaging features of Ewing's sarcoma: Special reference to uncommon features and rare sites of presentation. *J Cancer Res Ther*. 2018, 14:1014-22. [10.4103/jcrt.JCRT_1350_16](#)
4. Riggi N, Stamenkovic I: The biology of Ewing sarcoma. *Cancer Lett*. 2007, 254:1-10. [10.1016/j.canlet.2006.12.009](#)
5. Krakorova DA, Halamkova J, Tucek S, et al.: Penis as a primary site of an extraskeletal Ewing sarcoma: a case report. *Medicine (Baltimore)*. 2021, 100:e25074. [10.1097/MD.00000000000025074](#)
6. Ajithkumar TV, Hatcher HM: Cancers of the musculoskeletal system. *Specialist Training in Oncology E-Book*. Elsevier Health Sciences, 2011. 250-252.
7. Zheng C, Zhou Y, Luo Y, et al.: Case report: primary Ewing sarcoma of the penis with multiple metastases. *Front Pediatr*. 2021, 8:884. [10.3389/fped.2020.591257](#)
8. Bae SH, Hwang JH, Da Nam B, Kim HJ, Kim KU, Kim DW, Choi IH: Multiple Ewing sarcoma/primitive neuroectodermal tumors in the mediastinum: a case report and literature review. *Medicine (Baltimore)*. 2016, 95:e2725. [10.1097/MD.0000000000002725](#)
9. Rekhi B, Agrawal R, Shetty O, et al.: Five rare cases of Ewing sarcoma, including with epithelial differentiation, involving the female genital tract, displaying EWSR1 rearrangement: diagnostic challenge and treatment implications. *Ann Diagn Pathol*. 2019, 41:1-7. [10.1016/j.anndiagpath.2019.05.003](#)
10. Rachapudi S, Srinivasan A, Gorman B, Wilhelm AB, Eyzaguirre E, Orihuela E: Ewing's sarcoma of the male external genitalia: a case report and review of the literature. *BMC Urol*. 2022, 22:121. [10.1186/s12894-022-01072-x](#)
11. He Y, Sun N, Zhang W, et al.: Ewing sarcoma/primitive neuro-ectodermal tumor of the urogenital system in children: a retrospective observational case series. *J Pediatr Urol*. 2019, 15:556.e1-7. [10.1016/j.jpuro.2019.06.022](#)
12. Sharma P, Bakshi H, Chheda Y, Beniwal S: Primary Ewing's sarcoma of penis-a rare case report. *Indian J Surg Oncol*. 2011, 2:332-3. [10.1007/s13193-011-0112-4](#)
13. Ma Z, Brimo F, Zeizafoun N: Primary Ewing's sarcoma/primitive neuroectodermal tumor (ES/PNET) of the penis: a report of an extraordinarily unusual site and a literature review of extraskeletal Ewing's sarcoma. *Int J Surg Pathol*. 2013, 21:63-7. [10.1177/1066896912454565](#)
14. Kilicaslan I, Karayigit E, Bulut F, Basaran M, Dizdar Y, Aslay I, Uysal V: Ewing's sarcoma/primitive neuroectodermal tumor (ES/PNET) of the penis. *Int Urol Nephrol*. 2008, 40:113-5. [10.1007/s11255-007-9202-1](#)
15. Cheng Y, Bai Q, Wu B, et al.: Clinicopathologic and molecular cytogenetic analysis of 8 cases with uterine cervical Ewing sarcoma: case series with literature review. *Am J Surg Pathol*. 2021, 45:523-30. [10.1097/PAS.0000000000001674](#)
16. Gardner LJ, Ayala AG, Monforte HL, Dunphy CH: Ewing sarcoma/peripheral primitive neuroectodermal tumor: adult abdominal tumors with an Ewing sarcoma gene rearrangement demonstrated by fluorescence in situ hybridization in paraffin sections. *Appl Immunohistochem Mol Morphol*. 2004, 12:160-5. [10.1097/00129039-200406000-00011](#)