

Spontaneous Ogilvie's Syndrome in a Nonagenarian Male: A Study of a Rare Case With Literature Review

Review began 10/15/2022

Review ended 10/31/2022

Published 11/01/2022

© Copyright 2022

Hussain et al. This is an open access article distributed under the terms of the Creative Commons Attribution License CC-BY 4.0., which permits unrestricted use, distribution, and reproduction in any medium, provided the original author and source are credited.

Fahad Hussain¹, Abdul Waheed¹, Mian Hamza Hamdullah¹, Farah Ismail², Haseeb Mehmood Qadri¹, Nauman Khurshid³

1. General Surgery, Lahore General Hospital, Lahore, PAK 2. General Surgery, Mayo Hospital, Lahore, PAK 3. General Surgery, University of Lahore Teaching Hospital, Lahore, PAK

Corresponding author: Fahad Hussain, fc080066@gmail.com

Abstract

Ogilvie's syndrome, or acute colonic pseudo-obstruction (ACPO), is an occasional disorder that occurs in hospitalized patients who have undergone major surgery. It presents with the clinical features of intestinal obstruction without any definitive intrinsic or extrinsic anatomical cause. Without prompt treatment, it can lead to life-threatening complications. The risk factors of this syndrome must be sought to prevent its occurrence. We report a rare case of idiopathic, spontaneous, and non-traumatic Ogilvie's syndrome, with old age as the only present risk factor in our case. To our best knowledge, this is the first-ever case reported in English scientific literature from Pakistan.

Categories: Emergency Medicine, General Surgery, Geriatrics

Keywords: acute colonic pseudo-obstruction, laparotomy, colonic decompression, neostigmine, ogilvie's syndrome

Introduction

Acute colonic pseudo-obstruction (ACPO) is a rare functional and structural gut motility disorder resembling mechanical obstruction [1]. It was first described by Heneage Ogilvie in 1948 [2]. Worldwide, it has an incidence of 60% in males, and the mean age of its occurrence is the sixth decade of life [3]. Predisposing factors to this syndrome include non-operative trauma, infection, cardiac disease, and neurological disease, along with cardiac and orthopedic surgery [4]. Disturbance of autonomic innervation, usage of neurotropic medications, and metabolic disorders (commonly hypokalemia and uremia) are some notable pathophysiologic mechanisms involved in its causation [5]. It is also thought to be associated with diabetes, hypothyroidism, and some autoimmune disorders [5]. Clinical features include abdominal pain and distension, vomiting, constipation, and diarrhea [3,6]. A plain abdominal radiograph is the first-line screening and diagnostic investigation. But computerized tomography (CT) abdomen is the gold standard investigation as it delineates the intraluminal, intramural, and extraluminal causes of mechanical obstruction remarkably [1,3,6,7]. Its management includes conservative measures, pharmacologic therapy with intravenous neostigmine, and colonic decompression, with surgery being the most definitive and last resort option, including colonic resections and colostomies [2,3,4,5,7,8].

Case Presentation

A 90-year-old man with a body mass index (BMI) of 26.9 kg/m² was referred from District Headquarter Hospital, Kasur, Pakistan, to our tertiary care set up, Lahore General Hospital, Lahore, Pakistan, with the reason of referral of "abdominal distension of unknown cause" for the past three days in January 2022. There were failed attempts of abdominal decompression in the parent hospital; hence the patient was referred. His past medical history was significant for non-compliant hypertension and smoking, but insignificant for any medications or family history. He presented with absolute constipation and multiple episodes of nausea and vomiting for the last three days. He had no past medical or surgical history of significance. On examination, his abdomen was non-tender and distended with generalized dull pain. Bowel sounds were hyper-tympanic on auscultation with a hyper-resonant note on percussion. The rest of the clinical examination for other systems was unremarkable. A note of 450ml fecal matter was made in his nasogastric (NG) tube. Chest X-ray (CXR) was normal. The electrocardiography (ECG) of the patient revealed mildly tall and tented T waves in leads V1, V2, and V3, suggesting hyperkalemia. However, the laboratory tests on the day of presentation yielded all baseline blood and serum tests within the physiological range. A digital rectal examination (DRE) showed no fecal staining. Ultrasound abdomen and pelvis (US) showed sluggish bowel movements and a cecal diameter greater than 11 centimeters. X-rays of the abdomen, erect and supine, were performed within the first hour of presentation, revealing a distended large gut with some air-fluid levels (Figure 1). The patient was admitted on the line of sudden and spontaneous colonic obstruction of unknown cause. Initially, the patient was provided conservative management as per protocol. The findings on the X-ray abdomen, erect and supine, remained the same at the twelfth hour, despite conservative measures (i.e., glycerin suppositories) to relieve constipation. There were no findings evident of obstruction on abdominal computerized tomography (CT) scan without contrast. Since rigid or flexible sigmoidoscopy was not readily

How to cite this article

Hussain F, Waheed A, Hamza Hamdullah M, et al. (November 01, 2022) Spontaneous Ogilvie's Syndrome in a Nonagenarian Male: A Study of a Rare Case With Literature Review. Cureus 14(11): e30992. DOI 10.7759/cureus.30992

available, so definitive cause of obstruction was not established. For further evaluation, the consultant on call decided to explore the patient, owing to the three-day history of obstipation, color and quantity of nasogastric tube aspirate, an abnormally large cecal diameter, and deteriorating hemodynamic parameters.

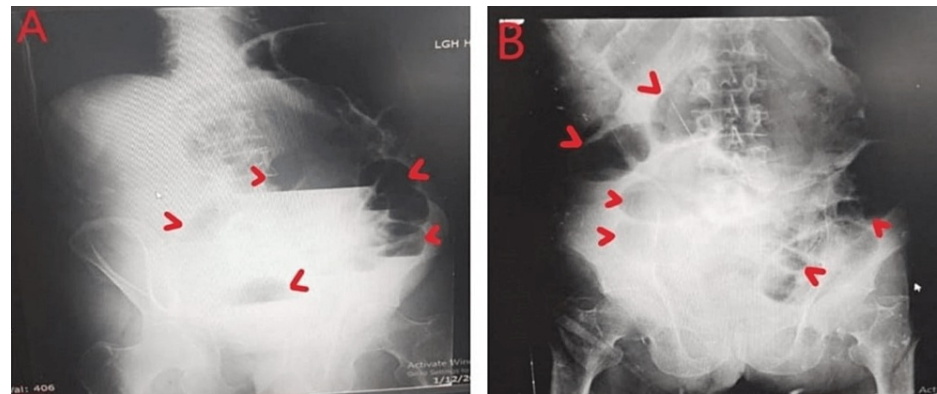

FIGURE 1: Dilated large gut can be seen with multiple air fluid levels at presentation (A); after 12 hours, the unresolved features can be appreciated (B)

After counseling and taking written consent from the patient and his attendants, the operating surgeons performed a midline, exploratory laparotomy. An abnormally dilated cecum with a diameter of 13cm, along with the whole large gut dilated throughout its length and a long mesentery were the intra-operative findings noted (Figure 2). No adhesions, strictures, or other causes of obstruction could be found. The large gut was decompressed using a 10 cc syringe, and a Faucher's rectal tube was inserted. The patient recovered smoothly from general anesthesia. There were no significant intra-operative or post-operative complications. He was shifted to ward, kept nil per oral, and started on parenteral nutrition. Intramuscular injection of neostigmine 2.5 mg twice a day and per oral tablets of pyridostigmine 60mg twice a day was initiated to start and enhance colonic motility. Serial ECGs and laboratory tests were performed after the addition of supplementary potassium to parenteral fluids. The patient passed flatus after 36 hours of presentation in emergency, and the passage of 100g of stool was documented on the third post-admission day. Due to improvement in his gut mobility after administration of neostigmine and pyridostigmine along with associated senile age, he was diagnosed as a case of senile Ogilvie's syndrome post-operatively. The nasogastric tube was removed the same evening, and the patient started on enteral nutrition with oral sips, shifting to clear fluids, semisolid food, and solid food on the later fourth to sixth post-admission days. He was discharged home later on and followed up in an outpatient clinic every week for a month, biweekly in the second month, and monthly til the sixth month. Throughout these visits, the patient gave a history of normal bowel habits. His midline abdominal wound healed normally. Our patient is living a healthy life nowadays.

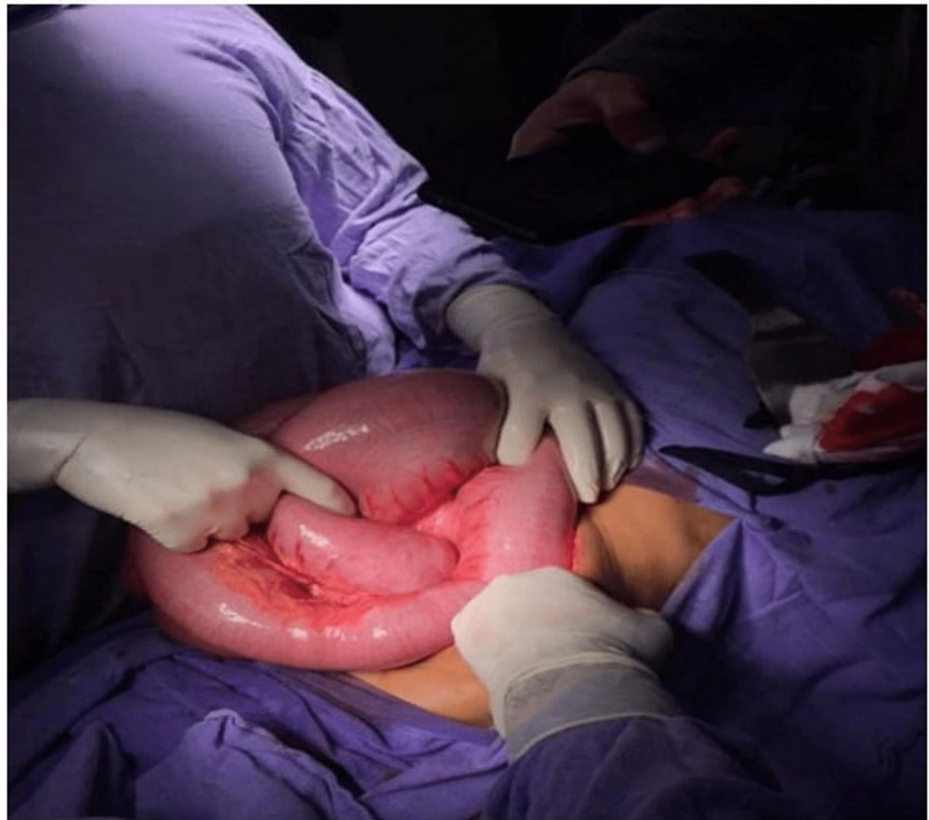

FIGURE 2: View of intra-operative dilated gut loops in situ

Discussion

Acute colonic pseudo-obstruction (ACPO) is a term used to characterize a clinical syndrome with symptoms, signs, and radiographic appearance of large bowel obstruction without any mechanical cause [3]. Here we present a unique case of idiopathic, spontaneous, non-traumatic, and non-infectious case of Ogilvie's syndrome. We point out senility to be the likely risk factor in this case study. It is commonly seen after the sixth decade of life, predominantly in males. However, the patient in our study was a male in the ninth decade of his life.

Acute colonic pseudo-obstruction (ACPO) is documented to be caused by dysautonomia, history of surgical intervention, and iatrogenic medications usually [2]. Varicella zoster viral infection has been associated with Ogilvie's syndrome in over 30 cases [9]. In contrast, our patient had no metabolic disorder, i.e., hypokalemia, and history of prior medications and surgical procedures in his life.

The clinical findings are usually dominated by marked gaseous abdominal dilatation, which is paradoxically well tolerated clinically without deterioration of the patient's condition [2]. The systemic examination in our patient also revealed a distended abdomen with hyper tympanic sounds on auscultation. Plain abdominal radiographs should be the first screening tool showing dilated bowel loops with or without fluid levels [1]. Similarly, erect and supine abdominal X-rays in our patient showed dilated cecum and abnormally distended large gut with some air-fluid levels.

Treatment is usually conservative, including nil per oral regimen, intravenous hydration, discontinuation of narcotics and sedatives, and other precipitating factors [3]. Our approach to managing the patient was analogous in this regard, with discontinuation of any kind of intake, parenteral nutrition, adequate analgesia, and a well-defined antibiotic cover. Neostigmine is the drug of choice in limiting further colonic dysmotility and dilatation as it enhances the parasympathetic action of the autonomic nervous system on the gut [10]. Similarly, the patient in our case report was treated with neostigmine along with potassium supplements.

Colonic decompression is the initial invasive procedure of choice for patients with marked cecal distension of significant duration (> three to four days), lack of improvement after 24-48 hours of supportive therapy, and those with contraindications or who fail pharmacological therapy (neostigmine) [4]. With no improvement in our patient's clinical condition and a history of greater than three days, exploratory laparotomy with colonic decompression using a 10 cc syringe was performed and a Faucher's rectal tube was

also placed. Surgery cecostomy is reserved for very ill patients or those with evidence of colonic ischemia or perforation [3]. Our patient had none of these indications, and cecostomy was not opted for.

Bowel perforation is the most serious complication, and the risk increases substantially if the colon remains distended [10]. General guidelines indicate a cecal diameter >9cm to be abnormal and >12cm to be a strong risk of perforation. The thin-walled cecum is the most common point of perforation [10]. In our case, the patient was discharged after the passage of stool and was closely followed up in outpatient for three months. He lived a healthy life with normal bowel habits and no post-operative complications.

Conclusions

As seen in this 90-year-old patient, despite his normal investigations along with the absence of a history of medication or surgery, he developed a spontaneous pseudo-obstruction which responded to promotility parasympathomimetic drugs post-operatively. Hence, the primary risk factor appears to be extreme age in this case. Further studies are essentially required to seek out the pathophysiologic mechanisms related to old age, which predisposes to Ogilvie's syndrome spontaneously.

We attempt to provide an insight to clinicians that not all cases of Ogilvie's syndrome can be identified with the usual history of metabolic derangements, medication intake, or post-surgery. We should consider these clinical manifestations and higher extremes of age as a paramount factor in labeling a patient with Ogilvie's syndrome.

Additional Information

Disclosures

Human subjects: Consent was obtained or waived by all participants in this study. Department of General Surgery, Unit-II, Lahore General Hospital issued approval SU-III/81/22/LGH. Ethical Approval was taken from departmental committee, after explaining the study design and its objectives. Written consent was taken from the patient and his guardians, after explaining the intent behind publishing this case report. There is no breach of ethics via text or images in the provided case report. **Conflicts of interest:** In compliance with the ICMJE uniform disclosure form, all authors declare the following: **Payment/services info:** All authors have declared that no financial support was received from any organization for the submitted work. **Financial relationships:** All authors have declared that they have no financial relationships at present or within the previous three years with any organizations that might have an interest in the submitted work. **Other relationships:** All authors have declared that there are no other relationships or activities that could appear to have influenced the submitted work.

Acknowledgements

The authors would like to acknowledge the contribution of the following doctors for their genuine assistance in proofreading the article and making relevant suggestions aimed at the betterment of scientific writing: 1) Dr. Muhammad Imran, Assistant Professor Histopathology, Allama Iqbal Medical College, Lahore; 2) Dr. Fahad Qayyum, Post Graduate Resident, General Surgery, Unit - I, Jinnah Hospital, Lahore; 3) Dr. Muhammad Shaheer Luqman, House Officer, Lahore General Hospital, Lahore; 4) Dr. Muhammad Awais Ahmad, House Officer, Jinnah Hospital Hospital, Lahore; and 5) Dr. Ayesha Asghar, House Officer, Lahore General Hospital, Lahore

References

1. Trimarchi R, Visalli C, Quartararo C, Lucanto MC, Nardo GD, Turiaco N, Salamone I: Radiological evaluation of a case of chronic intestinal pseudo-obstruction (CIPO). *Radiol Case Rep.* 2021, 16:651-5. [10.1016/j.radcr.2020.12.061](https://doi.org/10.1016/j.radcr.2020.12.061)
2. Pereira P, Djeudji F, Leduc P, Fanget F, Barth X: Ogilvie's syndrome-acute colonic pseudo-obstruction. *J Visc Surg.* 2015, 152:99-105. [10.1016/j.jvisurg.2015.02.004](https://doi.org/10.1016/j.jvisurg.2015.02.004)
3. Yeh TL, Hwang LC, Chang WH: Successful treatment of acute colonic pseudo-obstruction in an elderly patient. *Int J Gerontol.* 2009, 3:181-4. [10.1016/S1873-9598\(09\)70044-4](https://doi.org/10.1016/S1873-9598(09)70044-4)
4. Lin WC, Chu CH, Shih SC, et al.: Acute colonic pseudo-obstruction as a presenting feature of meningoencephalitis. *J Acute Med.* 2016, 6:70-2. [10.1016/j.jacme.2016.06.001](https://doi.org/10.1016/j.jacme.2016.06.001)
5. dos Santos AL, Braga RW, Seidler HB, et al.: Pediatric intestinal pseudo-obstruction: role of histopathology. *J Pediatr Surg Case Rep.* 2020, 57:101449. [10.1016/j.epsc.2020.101449](https://doi.org/10.1016/j.epsc.2020.101449)
6. Samuel SV, Viggewarpu S, Wilson BP, Gopinath KG: Acute colonic pseudo-obstruction in two patients admitted with severe acute respiratory syndrome-coronavirus-2 pneumonia. *IDCases.* 2021, 25:e01205. [10.1016/j.idcr.2021.e01205](https://doi.org/10.1016/j.idcr.2021.e01205)
7. Tellambura M, Cumberbatch M, Goad J: A case of acute-colonic pseudo-obstruction (Ogilvie Syndrome) post robot-assisted radical prostatectomy. *Urol Case Rep.* 2022, 40:101878. [10.1016/j.eucr.2021.101878](https://doi.org/10.1016/j.eucr.2021.101878)
8. Ibrar F, Awan AS, Fatima T, Tabassum H: Broad ligament haematoma following normal vaginal delivery. *J Ayub Med Coll Abbottabad.* 2017, 29:506-8.
9. Anaya-Prado R, Pérez-Navarro JV, Corona-Nakamura A, Anaya-Fernández MM, Anaya-Fernández R, Izaguirre-Pérez ME: Intestinal pseudo-obstruction caused by herpes zoster: case report and pathophysiology. *World J Clin Cases.* 2018, 6:132-8. [10.12998/wjcc.v6.i6.132](https://doi.org/10.12998/wjcc.v6.i6.132)

10. John AA, Anand R, Frost J, et al.: Acute colonic pseudo-obstruction: a critical complication in burn patients . Burns Open. 2022, 6:37-41. [10.1016/j.burnso.2021.11.003](https://doi.org/10.1016/j.burnso.2021.11.003)