

# A Case of Immunoglobulin G4-Related Scleritis and Pneumonia Initially Diagnosed as Eosinophilic Pneumonia

Review began 09/22/2022

Review ended 09/25/2022

Published 09/29/2022

© Copyright 2022

Fukushima et al. This is an open access article distributed under the terms of the Creative Commons Attribution License CC-BY 4.0., which permits unrestricted use, distribution, and reproduction in any medium, provided the original author and source are credited.

Atsuki Fukushima <sup>1</sup>, Hitoshi Tabuchi <sup>2</sup>

1. Ophthalmology, Tsukazaki Hospital, Himeji, JPN 2. Ophthalmology, Hiroshima University, Hiroshima, JPN

**Corresponding author:** Atsuki Fukushima, a.fukushima@tsukazaki-eye.net

## Abstract

Immunoglobulin G4 (IgG4)-positive plasma cells play a pivotal role in the pathogenesis of IgG4-related diseases, in which fibrosis is observed in various organs. Lesions often develop in the lacrimal gland and orbit; however, uveitis and scleritis are also noticed. We present the case of a 55-year-old woman who was diagnosed with eosinophilic pneumonia in November 2021 at the Department of Collagen Disease of another hospital. She was treated with 25 mg of oral prednisolone. On January 11, 2022, when the dose of prednisolone was reduced to 7.5 mg, she began complaining of conjunctival hyperemia in the left eye, and a few days later, eye pain was also reported. On January 17, she visited an ophthalmology clinic and was prescribed betamethasone and tacrolimus eye drops, and was subsequently admitted to our hospital. The blood test results showed a high IgG4 level. We consulted the collagen disease physician to evaluate her previous data. The serum IgG4 level collected on December 6, 2021, was 608 mg/dL, and a re-examination of the bronchial biopsy tissues on December 2, 2021, confirmed 48% of IgG4-positive cells. Thus, pulmonary lesions appeared to be IgG4-related pathologies. Increasing the oral prednisolone dose to 30 mg improved the scleritis. As seen in this case, the possibility of an IgG4-related disease should be considered when scleritis is observed in a patient diagnosed with eosinophilic pneumonia.

**Categories:** Ophthalmology

**Keywords:** steroid, scleritis, pneumonia, igg4-related disease, eosinophil

## Introduction

Immunoglobulin G4 (IgG4)-related diseases involve the infiltration of IgG4-positive plasma cells into various organs, including the pancreas causing organ damage due to fibrosis [1]. Lesions have been reported to occur more frequently in the lacrimal gland and orbit [2]. In Japan, IgG4-related diseases are reported as the second most common disease among orbital lymphoproliferative lesions [2]; however, they are not confined to the orbital region and may cause uveitis and scleritis [3].

Increased peripheral blood eosinophils and eosinophil infiltration in diseased tissues have been reported to be frequently observed in IgG4-related diseases [4]. Our previously reported case of IgG4-associated conjunctival mass was diagnosed and treated as eosinophilic sinusitis and eosinophilic pneumonia [5]. Although the present case was also diagnosed with eosinophilic pneumonia, IgG4-related disease was suspected when identifying the cause of scleritis, and the pulmonary lesion was found to be an IgG4-related disease. Thus, the possibility of an IgG4-related disease should be considered when scleritis is observed in a patient diagnosed with eosinophilic pneumonia.

## Case Presentation

A 55-year-old woman was diagnosed with asthma and sinusitis in 2015. Further examination led to the diagnosis of eosinophilic pneumonia and she was treated with systemic administration of 25 mg of prednisolone since November 2021. On January 11, 2022, she started to complain of conjunctival hyperemia in her left eye, and a few days later, eye pain was noted. On January 17, she visited a nearby ophthalmology clinic and was prescribed 0.1% tacrolimus eye drops twice a day and 0.1% betamethasone eye drops four times a day for the left eye; however, no improvement or changes were observed. Therefore, she was referred to our hospital on March 2. At the first visit to our hospital, the dose of systemic prednisolone was reduced to 7.5 mg because her eosinophilic pneumonia was well controlled. Visual acuity was 0.8 (0.9) and 0.6 (1.2) in the right and left eyes, respectively, and the intraocular pressure was 8 mmHg in both eyes. There were no intraocular inflammatory findings; however, nodular scleritis was observed on the left temporal side (Figure 1).

### How to cite this article

Fukushima A, Tabuchi H (September 29, 2022) A Case of Immunoglobulin G4-Related Scleritis and Pneumonia Initially Diagnosed as Eosinophilic Pneumonia. Cureus 14(9): e29725. DOI 10.7759/cureus.29725

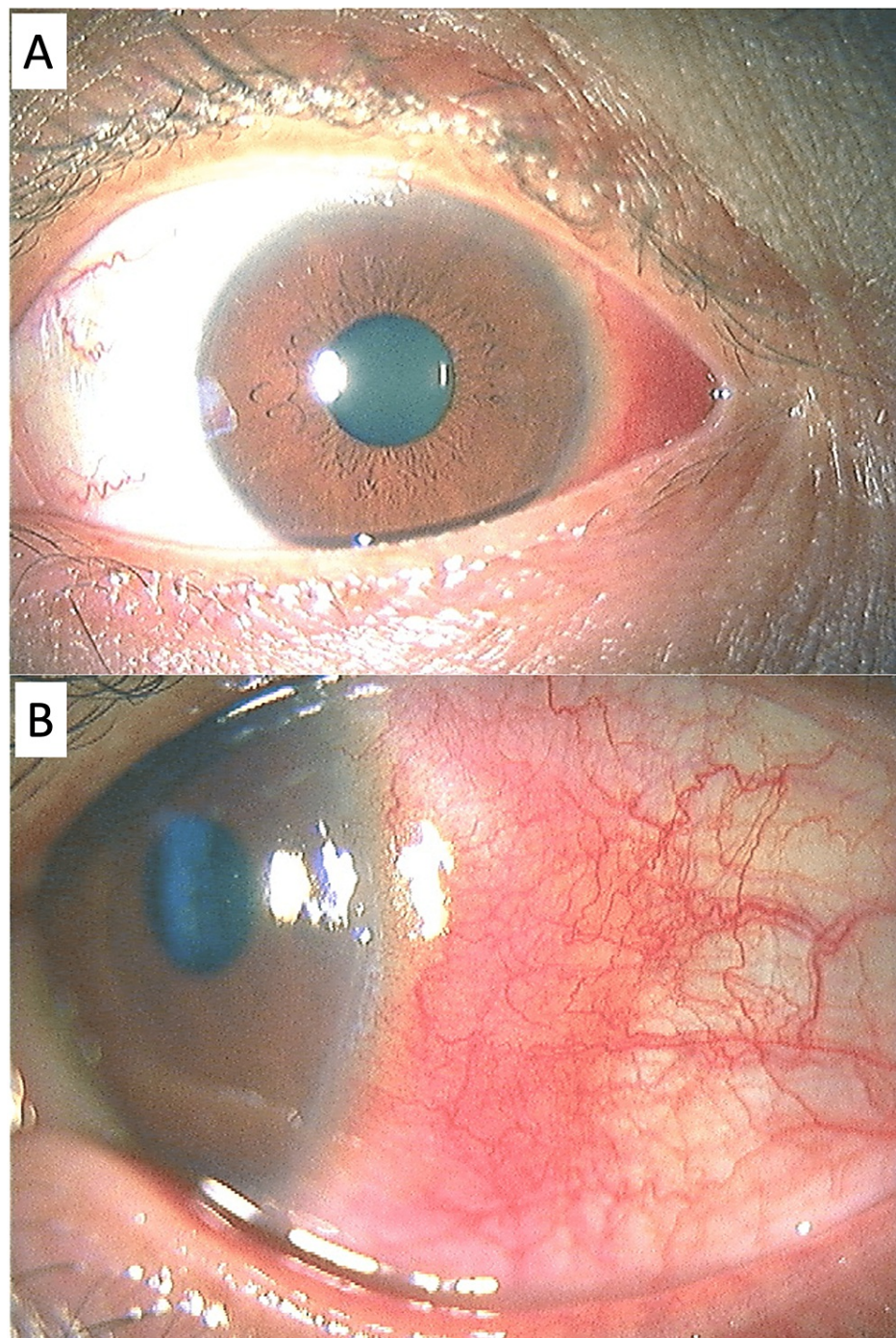

**FIGURE 1: Slit photographs at the initial visit (March 2, 2022).**

(A) Lower magnification. (B) Higher magnification of the lateral side.

The epiretinal membrane was observed in the right macular region, whereas no particular abnormality was observed in the left fundus. Subsequently, 0.1% tacrolimus eye drops were continued twice a day, and 0.1% betamethasone eye drops were increased to six times a day; however, her signs and symptoms did not improve. A blood test performed at the first visit demonstrated an elevated IgG4 level of 193 mg/dL (normal range: 11-121 mg/dL), and she was referred to the Department of Collagen Disease of another hospital where she was treated for eosinophilic pneumonia. When retested using the previously collected samples in the Department of Collagen Disease, the serum IgG4 level assessed on December 6, 2021, was 608 mg/dL, and the bronchial biopsy tissue on December 2, 2021, showed 48% IgG4-positive cells. Based on these findings, the collagen disease physician diagnosed the patient with IgG4-related lung disease instead of eosinophilic pneumonia (April 28, 2022). A 30 mg of prednisolone dosage was started orally on the same day. On May 15, 2022, computed tomography of the neck, chest, and abdomen was performed, which showed no abnormal findings, except for the remission of pulmonary lesions. Systemic administration of prednisolone improved



conjunctival hyperemia and eye pain in the left eye (Figure 2).

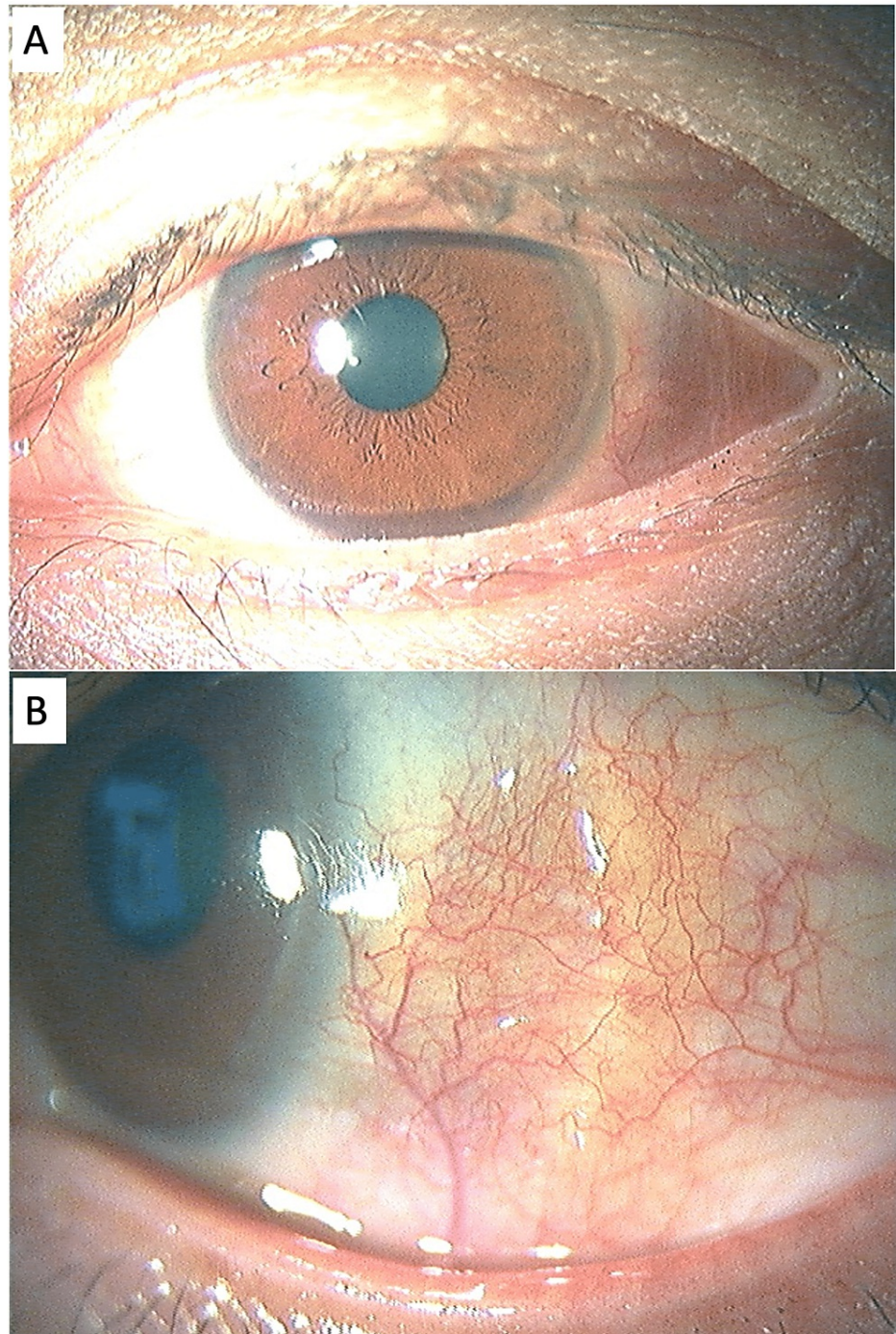

**FIGURE 2: Slit photographs nine days after starting 30 mg of oral prednisolone (May 6, 2022).**

(A) Lower magnification. (B) Higher magnification of the lateral side.

She was given 0.1% tacrolimus eye drops twice a day, and 0.1% betamethasone four times a day was continuously administered. Her oral prednisolone dosage was reduced to 17.5 mg, and checkups were continued (Figure 3).



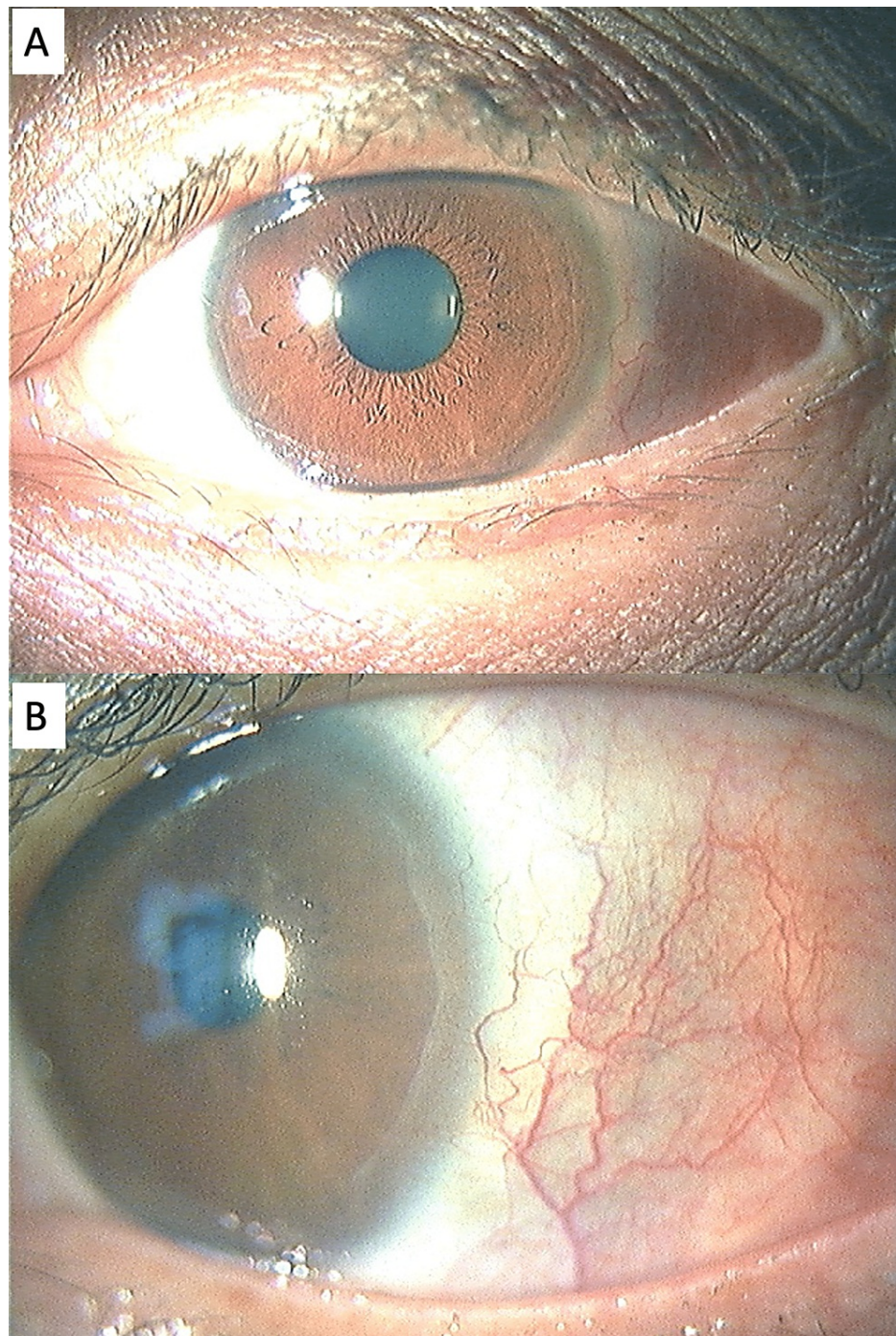

**FIGURE 3: Slit photographs eight weeks after starting 30 mg of oral prednisolone (July 20, 2022).**

(A) Lower magnification. (B) Higher magnification of the lateral side.

## Discussion

IgG4-related diseases are typically characterized by fibrotic and sclerotic changes observed in multiple organs due to the infiltration of lymphocytes and plasma cells [1]. In the field of ophthalmology, lacrimal gland inflammation and orbital masses have been reportedly associated with IgG4-related diseases [2]. Scleritis as an IgG4-related disease was first reported in 2012 [6]. In most cases, scleritis was found to be an IgG4-related disease after performing blood sampling for a detailed examination. Characteristically, it is often unilateral and does not involve other organs [7-14].

In the present case, a patient who was treated for eosinophilic pneumonia developed scleritis, and during follow-up, the pulmonary lesions were found to be an IgG4-related disease. Similarly, we reported a case of a

conjunctival mass in a patient who was treated for eosinophilic pneumonia and eosinophilic sinusitis and was finally diagnosed to be an IgG4-related disease [4]. Thus, IgG4-related diseases should be considered even in patients diagnosed and treated with eosinophilic diseases in other departments.

Based on the results of previous prospective studies, the percentage of peripheral blood eosinophils increases by 9% and 38% in healthy subjects and in those with IgG4-related diseases, respectively [15]. Moreover, 86% of patients with IgG4-related diseases have eosinophil infiltration in tissues, such as the pancreas [15]. Although the role of eosinophils in IgG4-related diseases remains unclear, they have been reported to be involved in the survival and maintenance of plasma cells, involvement in T-cell infiltration and activation, and activation of macrophages and fibroblasts [4]. These reactions are consistent with the findings observed in the diseased tissues in IgG4-related diseases. Steroids are currently the main treatment; however, appropriate treatment methods for IgG4-related diseases should be developed to suppress the infiltration of eosinophils and plasma cells.

## Conclusions

When scleritis is present in patients who were diagnosed with eosinophilic pneumonia, IgG4-related disease should be considered because of the increased number of eosinophils in peripheral blood in patients with IgG4-related diseases.

## Additional Information

### Disclosures

**Human subjects:** Consent was obtained or waived by all participants in this study. **Conflicts of interest:** In compliance with the ICMJE uniform disclosure form, all authors declare the following: **Payment/services info:** All authors have declared that no financial support was received from any organization for the submitted work. **Financial relationships:** All authors have declared that they have no financial relationships at present or within the previous three years with any organizations that might have an interest in the submitted work. **Other relationships:** All authors have declared that there are no other relationships or activities that could appear to have influenced the submitted work.

## References

- Bledsoe JR, Della-Torre E, Rovati L, Deshpande V: IgG4-related disease: review of the histopathologic features, differential diagnosis, and therapeutic approach. *APMIS*. 2018, 126:459-76. [10.1111/apm.12845](https://doi.org/10.1111/apm.12845)
- Goto H, Ueda SI, Nemoto R, et al.: Clinical features and symptoms of IgG4-related ophthalmic disease: a multicenter study. *Jpn J Ophthalmol*. 2021, 65:651-6. [10.1007/s10384-021-00847-3](https://doi.org/10.1007/s10384-021-00847-3)
- Derzko-Dzulynski L: IgG4-related disease in the eye and ocular adnexa. *Curr Opin Ophthalmol*. 2017, 28:617-22. [10.1097/ICU.0000000000000427](https://doi.org/10.1097/ICU.0000000000000427)
- Ming B, Zhong J, Dong L: Role of eosinophilia in IgG4-related disease. *Clin Exp Rheumatol*. 2022, 40:1038-44. [10.55563/clinexprheumatol/17se2n](https://doi.org/10.55563/clinexprheumatol/17se2n)
- Fukushima A, Maruoka S, Tabuchi H: A case of IgG4-related conjunctival tumor with severe systemic allergy treated with antibodies against cytokine receptors. *Am J Ophthalmol Case Rep*. 2022, 26:101469. [10.1016/j.ajoc.2022.101469](https://doi.org/10.1016/j.ajoc.2022.101469)
- Paulus YM, Cockerham KP, Cockerham GC, Gratzinger D: IgG4-positive sclerosing orbital inflammation involving the conjunctiva: a case report. *Ocul Immunol Inflamm*. 2012, 20:375-7. [10.3109/09273948.2012.709574](https://doi.org/10.3109/09273948.2012.709574)
- Philippakis E, Cassoux N, Charlotte F, LeHoang P, Bodaghi B, Bloch-Queyrat C, Touitou V: IgG4-related disease masquerading as recurrent scleritis and chronic conjunctivitis. *Ocul Immunol Inflamm*. 2015, 23:168-72. [10.3109/09273948.2014.985384](https://doi.org/10.3109/09273948.2014.985384)
- Lee CS, Harocopos GJ, Kraus CL, Lee AY, Van Stavern GP, Couch SM, Rao PK: IgG4-associated orbital and ocular inflammation. *J Ophthalmic Inflamm Infect*. 2015, 5:15. [10.1186/s12348-015-0047-y](https://doi.org/10.1186/s12348-015-0047-y)
- Reynolds GL, Norris JH, Aslam S, Sharma S: IgG4-related disease presenting as posterior scleritis and vitritis, progressing to multifocal orbital involvement. *BMJ Case Rep*. 2017, 2017: [10.1136/bcr-2017-219568](https://doi.org/10.1136/bcr-2017-219568)
- Das D, Deka P, Verma G, et al.: IgG4-related intraocular inflammation masquerading as ciliary body melanoma in a young girl. *Indian J Ophthalmol*. 2016, 64:601-3. [10.4103/0301-4738.191510](https://doi.org/10.4103/0301-4738.191510)
- Prayson RA: Immunoglobulin G4-related ophthalmic disease presenting as uveitis. *J Clin Neurosci*. 2015, 22:1848-9. [10.1016/j.jocn.2015.04.007](https://doi.org/10.1016/j.jocn.2015.04.007)
- Ohno K, Sato Y, Ohshima K, et al.: IgG4-related disease involving the sclera. *Mod Rheumatol*. 2014, 24:195-8. [10.3109/14397595.2013.852842](https://doi.org/10.3109/14397595.2013.852842)
- Berkowitz E, Arnon E, Yaakobi A, Cohen Y, Tiosano B: IgG4-related disease presenting as isolated scleritis. *Case Rep Ophthalmol Med*. 2017, 2017:4876587. [10.1155/2017/4876587](https://doi.org/10.1155/2017/4876587)
- Caso F, Fiocco U, Costa L, Sfriso P, Punzi L, Doria A: Successful use of rituximab in a young patient with immunoglobulin G4-related disease and refractory scleritis. *Joint Bone Spine*. 2014, 81:190-2. [10.1016/j.jbspin.2013.07.011](https://doi.org/10.1016/j.jbspin.2013.07.011)
- Culver EL, Sadler R, Bateman AC, et al.: Increases in IgE, eosinophils, and mast cells can be used in diagnosis and to predict relapse of IgG4-related disease. *Clin Gastroenterol Hepatol*. 2017, 15:1444-52.e6. [10.1016/j.cgh.2017.02.007](https://doi.org/10.1016/j.cgh.2017.02.007)