

Transcatheter Uterine Artery Embolisation in Treating Secondary Haemorrhage Post Hysterectomy: A Life-Saving Approach

Received 09/14/2022
Review began 09/24/2022
Review ended 10/13/2022
Published 10/13/2022

© Copyright 2022

Patel et al. This is an open access article distributed under the terms of the Creative Commons Attribution License CC-BY 4.0., which permits unrestricted use, distribution, and reproduction in any medium, provided the original author and source are credited.

Nidhi A. Patel¹, Neema Acharya¹, Kiran Borkar¹

¹. Department of Obstetrics and Gynaecology, Jawaharlal Nehru Medical College, Datta Meghe Institute of Medical Sciences, Wardha, IND

Corresponding author: Nidhi A. Patel, nap_9626@yahoo.co.in

Abstract

Hysterectomy, which is a surgical procedure to remove all or a part of the uterus, is one of the most commonly done procedures by a gynaecologist. However, it may be associated with a number of complications. Haemorrhage following hysterectomy is a life-threatening complication. One of the most common complications is haemorrhage, whether primary or secondary. The various options to treat secondary haemorrhage post hysterectomy are uterine artery embolization (UAE) or surgical re-exploration. Here, we present a case of secondary haemorrhage post hysterectomy treated with uterine artery embolization and describe the numerous advantages of UAE as a novel approach to stop bleeding post hysterectomy over the traditional surgical re-exploration method.

Categories: Obstetrics/Gynecology, Radiology

Keywords: hemorrhagic shock, transcatheter angiographic embolization, uterine artery embolization (uae), haemorrhage, hysterectomy

Introduction

Hysterectomy, which is a surgical procedure to remove all or a part of the uterus, is one of the most commonly done procedures by a gynaecologist. It can be done via various approaches, including abdominal, vaginal or the recently advocated technique of assistance with laparoscopy. Hysterectomy can be total hysterectomy, subtotal hysterectomy, total hysterectomy and bilateral salpingo-oophorectomy (BSO), subtotal hysterectomy and BSO, or Radical/Wertheim's hysterectomy. [1].

There are numerous Indications for performing abdominal hysterectomy like abnormal uterine bleeding, adenomyosis, endometriosis, neoplasia, etc. [2]. However, hysterectomy, like any other surgical procedure, is not without complications and can lead to sepsis, haemorrhage, venous thromboembolism, injury to the gastrointestinal tract or genito-urinary system, nerve injury and vaginal cuff dehiscence [3].

Haemorrhage is defined as a copious or heavy discharge of blood from a damaged blood vessel [4]. Postoperative haemorrhage can be primary, reactive, or secondary bleeding. Primary haemorrhage is defined as the one occurring at the time of surgery intraoperatively during dissection due to injury to a blood vessel or immediate postoperatively, while reactionary haemorrhage is the one occurring within 6-24 hours of surgery due to slippage of ligature, dislodgement of clot or cessation of reflex vasospasm. Secondary haemorrhage refers to bleeding occurring within 7-14 days after the operation due to sloughing out of blood vessels due to various reasons like infection, pressure necrosis or malignancy [5].

Case Presentation

Here we present a case of a 47-year-old married female who came to the emergency casualty department of our hospital with an obstetric score of P2L2A1. She was a housewife by occupation and came with complain of bleeding per vaginum (p/v) for 6 hours. Vitally, her blood pressure was 100/60 mmHg and was tachycardiac at 108 bpm and her SpO2 was 95% on room air. Examination of the cardiovascular and respiratory systems did not reveal any abnormalities. On per abdomen examination, the abdomen was soft but there was a swelling palpable in the right iliac fossa and hypogastrium of about 5 x 4 cm size. A lower transverse scar of total abdominal hysterectomy was visible over the anterior abdomen; however, there was no tenderness, guarding or rigidity and there was no evidence of any organomegaly. On per speculum examination, acute spontaneous oozing of blood through the vault of the vagina was present with plenty of blood clots in the vaginal canal. Per vaginal examination could not be performed due to excessive bleeding. The patient was stabilized with oxygen supplementation and IV crystalloid fluid support. Blood products including one packed red cell and one fresh frozen plasma were transfused to the patient. Vaginal packing was done in the casualty department to control bleeding as a temporary measure. On stabilization of the patient, her history was confirmed.

The patient had undergone total abdominal hysterectomy + bilateral salpingo-oophorectomy in view of

How to cite this article

Patel N A, Acharya N, Borkar K (October 13, 2022) Transcatheter Uterine Artery Embolisation in Treating Secondary Haemorrhage Post Hysterectomy: A Life-Saving Approach. Cureus 14(10): e30249. DOI 10.7759/cureus.30249

symptomatic uterine fibroids at a private hospital. On postoperative day 2 of the surgery, she experienced massive bleeding per vaginum for which exploratory laparotomy was done and bleeding controlled. The patient was then discharged on day 4 of total abdominal hysterectomy + bilateral salpingo-oophorectomy and day 2 of exploratory laparotomy. 15 days after the discharge from the hospital, the patient again suffered bleeding p/v and was referred to a tertiary care centre in view of possible blood coagulation disorder. It revealed anaemia with leukocytosis and a normal coagulation profile with normal liver and renal function tests (Table 1).

Investigations	Values
CBC	
Hb	5.4 gm/dl
MCV	75 fl
TLC	16,600/dl
Plt	3.31 lakhs/dl
Coagulation profile	
PT	13.7
INR	1.09
APTT	30.7
KFT	
Urea	17 mg/dl
Creatinine	0.5 mg/dl
Sodium	137 mmol/dl
Potassium	4.1 mmol/dl
LFT	
Total protein	5.9 gm/dl
Albumin	2.7 gm/dl
Globulin	3.2 gm/dl
Aspartate aminotransferase	28 units/dl
Alanine aminotransferase	16 units/dl
Alkaline phosphatase	62 IU/l
Total bilirubin	0.5 mg/dl

TABLE 1: Patient's laboratory investigations on admission

CBC: complete blood count; Hb: haemoglobin; MCV: mean corpuscular volume; TLC- total leukocyte count; Plt: platelets; PT: prothrombin time; INR: international normalised ratio; APTT: activated prothrombin time; KFT: kidney function test; LFT: liver function test

CT angiography of the right internal iliac artery was done which revealed a spilling of dye from the branches of the right uterine artery and a small aneurysm found in one of the branches (Figure 1). On the basis of angiography findings, right-sided uterine artery embolization under local anaesthesia was done using polyvinyl alcohol foam (Figure 2). Post embolization, there was no spillage of dye through the uterine artery branches (Figure 3).

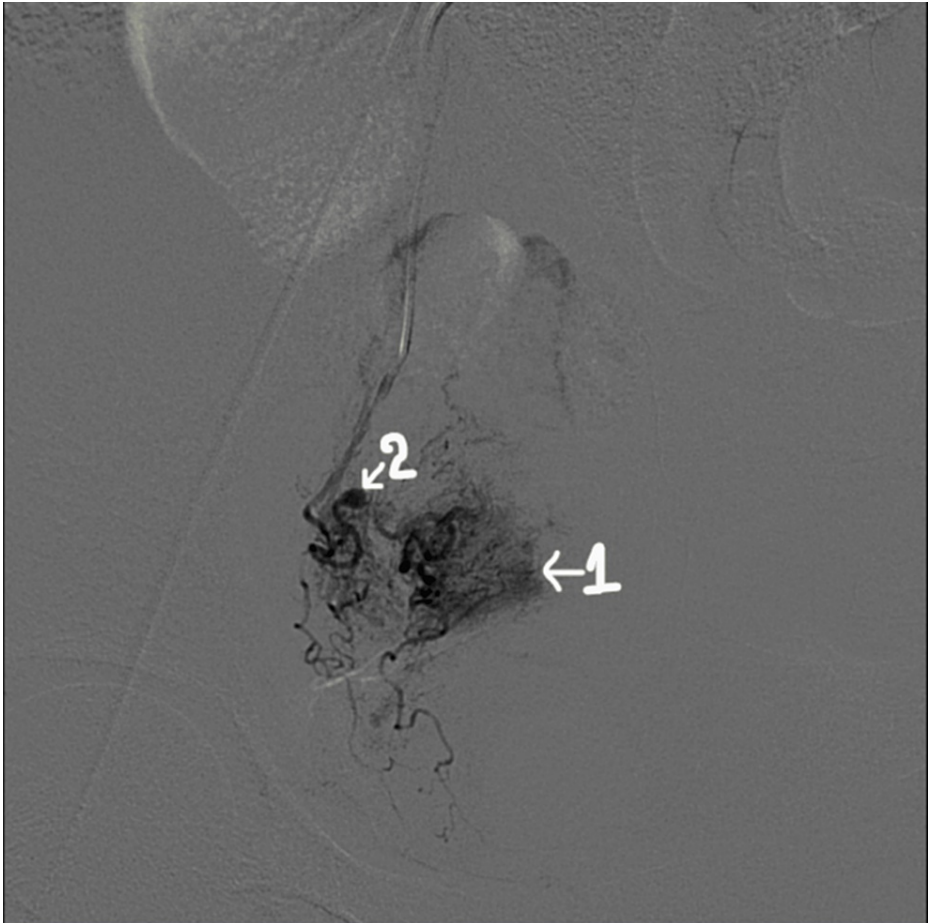

FIGURE 1: Pre-embolization spillage of dye (arrow 1) through right uterine artery branches and a small aneurysm in one of its branches (arrow 2)

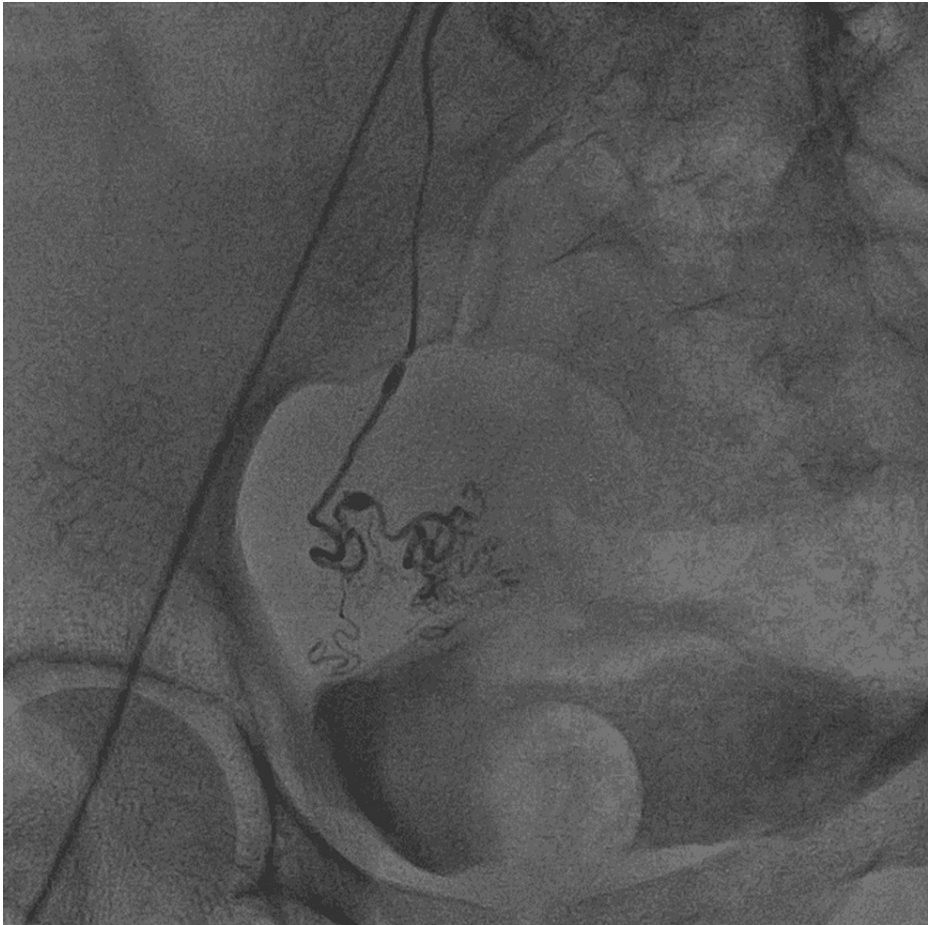

FIGURE 2: Embolization of the right uterine artery branch done using polyvinyl alcohol

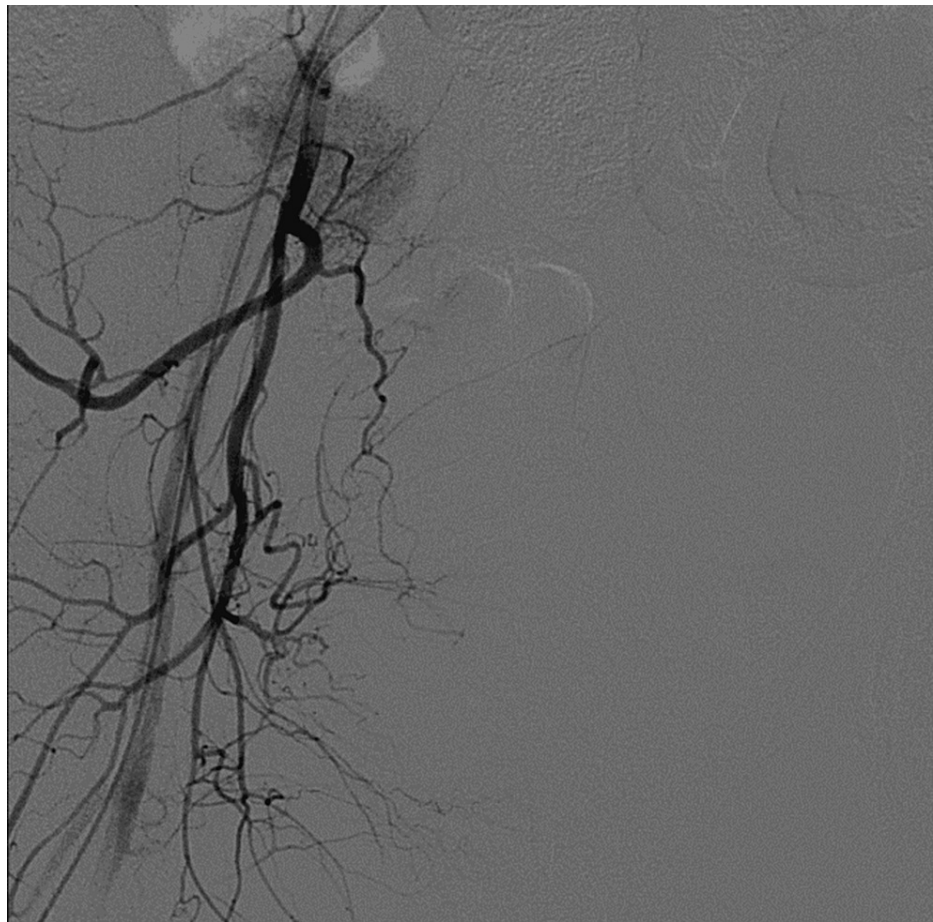

FIGURE 3: No spillage of dye post embolization of right uterine artery branch

Postoperatively, the patient was vitally stable and her vitals one hour following embolization were: BP 110/72 mmHg with a pulse rate of 98 bpm and SpO₂ of 100% on room air. On per vaginal examination, she had no evidence of bleeding. The postoperative course was uneventful and the patient was discharged on day 4 of UAE without any complications. On discharge, her anaemia and leukocytosis were resolved.

Discussion

Postoperative haemorrhage occurring after any surgery is one of the most common complications causing morbidity and overall mortality in hospitals. Moreover, it also increases the duration of hospital stay and the overall cost of healthcare.

Abdominal hysterectomy is one of the most commonly done procedures in obstetric surgery. However, all surgical procedures are associated with related risks and complications. Abdominal hysterectomy may be associated with various perioperative and postoperative adverse outcomes like haemorrhage, urinary incontinence [6], decreased sexual function [7], early onset of menopause, keloid formation, etc.

The common causes of postoperative bleeding include improperly ligated vessels, dislodgement of clots, hypertension, improper surgical technique, pressure necrosis, subacute infection and coagulation disorders [8]. Surgical re-exploration was traditionally used to control secondary postoperative haemorrhage. However, it was often associated with surgical complications like infection, bleeding, ureter injury and the pertinent surgical and anaesthetic risks associated with emergency operations. Haemodynamically unstable patients had relatively more chances of anaesthetic complications. During surgical exploration, bleeding vessels were identified and ligated. Since the pelvis is supplied by extensive anastomosis of blood vessels, the chances of successful control of bleeding were limited if the bleeding sites were extensive or unidentifiable or if there is anatomical inaccessibility of bleeding vessels. Inflammatory reactions including pelvic adhesions are also responsible for the failure of surgical explorations.

Transcatheter arterial embolization used in our patient to treat secondary postoperative bleeding is emerging as an effective percutaneous technique to control peritoneal and genital bleed in various obstetric

and gynaecological procedures with minimal surgical trauma and morbidity. Pelvic digital subtraction angiography has very high sensitivity in detecting bleeding sites. Angiography gives the advantage of therapeutic embolization along with precise identification and localisation of bleeding vessels. [9]

However, as with every surgical procedure, transarterial embolization may be associated with complications like pelvic pain, low-grade fever, nausea, vomiting, loss of appetite, post-embolization syndrome, etc. Rare complications include iliac thrombosis, ischemic neuropathy, bladder gangrene, uterine necrosis, leg ischemia, and buttock necrosis [10], and the operating surgeon needs to be aware and cautious of these possible complications.

Conclusions

To conclude, angiography-assisted transcatheter arterial embolization is a safe and minimally invasive option to manage patients with postoperative haemorrhage as observed in our case of postoperative secondary haemorrhage following hysterectomy.

Additional Information

Disclosures

Human subjects: Consent was obtained or waived by all participants in this study. **Conflicts of interest:** In compliance with the ICMJE uniform disclosure form, all authors declare the following: **Payment/services info:** All authors have declared that no financial support was received from any organization for the submitted work. **Financial relationships:** All authors have declared that they have no financial relationships at present or within the previous three years with any organizations that might have an interest in the submitted work. **Other relationships:** All authors have declared that there are no other relationships or activities that could appear to have influenced the submitted work.

References

1. Walsgrove H: Hysterectomy. *Nurs Stand*. 2001, 15:47-53; quiz 54-5. [10.7748/ns2001.04.15.29.47.c3007](#)
2. Baggish MS: Total and subtotal abdominal hysterectomy. *Best Pract Res Clin Obstet Gynaecol*. 2005, 19:333-56. [10.1016/j.bpobgyn.2004.12.002](#)
3. Clarke-Pearson DL, Geller EJ: Complications of hysterectomy. *Obstet Gynecol*. 2013, 121:654-73. [10.1097/AOG.0b013e3182841594](#)
4. Johnson AB, Burns B: Hemorrhage. StatPearls [Internet]. StatPearls Publishing, Treasure Island; 2022 Jan-.
5. Baskett PJ: ABC of major trauma. Management of hypovolaemic shock. *BMJ*. 1990, 300:1453-7. [10.1136/bmj.300.6737.1453](#)
6. Altman D, Granath F, Cnattingius S, Falconer C: Hysterectomy and risk of stress-urinary-incontinence surgery: nationwide cohort study. *Lancet Lond Engl*. 2007, 27:1494-9. [10.1016/S0140-6736\(07\)61635-3](#)
7. Dragisic KG, Milad MP: Sexual functioning and patient expectations of sexual functioning after hysterectomy. *Am J Obstet Gynecol*. 2004, 190:1416-8. [10.1016/j.ajog.2004.01.070](#)
8. Broome JD, Lamaro VP, Vancaillie TG: Changes in hemostatic mechanisms associated with operative laparoscopy. *J Am Assoc Gynecol Laparosc*. 2000, 7:149-53. [10.1016/s1074-3804\(00\)80027-4](#)
9. Chen C, Chu HH, Shin JH, Li HL, Ko HK, Kim JW, Yoon HK: Inferior mesenteric artery embolization for persistent postpartum hemorrhage after sufficient bilateral iliac arteries embolization: safety and efficacy in eight patients. *Br J Radiol*. 2019, 92:20180896. [10.1259/bjr.20180896](#)
10. Rajan DK, Beecroft JR, Clark TW, et al.: Risk of intrauterine infectious complications after uterine artery embolization. *J Vasc Interv Radiol*. 2004, 15:1415-21. [10.1097/01.RVI.0000141337.52684.C4](#)