

# Ocular Adverse Effects of Gefitinib: A Case Report

Sandhya Jeria<sup>1</sup>, Archana R. Thool<sup>1</sup>, Sachin Daigavane<sup>1</sup>, Samyak Ganjre<sup>2</sup>

Received 09/07/2022

Review began 09/08/2022

Review ended 09/20/2022

Published 09/26/2022

© Copyright 2022

Jeria et al. This is an open access article distributed under the terms of the Creative Commons Attribution License CC-BY 4.0., which permits unrestricted use, distribution, and reproduction in any medium, provided the original author and source are credited.

1. Department of Ophthalmology, Jawaharlal Nehru Medical College, Datta Meghe Institute of Medical Sciences, Wardha, IND 2. Department of Dermatology, Jawaharlal Nehru Medical College, Datta Meghe Institute of Medical Sciences, Wardha, IND

**Corresponding author:** Sandhya Jeria, sandhya.june5@gmail.com

---

## Abstract

Gefitinib is a selective epidermal growth factor receptor (EGFR) tyrosine kinase inhibitor. It is used for treating locally advanced or metastatic non-small cell lung carcinoma and is well tolerated systemically. However, sight-threatening ocular adverse effects, like corneal ulcer and perforation, can occur due to the expression of EGFR on limbal and conjunctival epithelia. In this report, we describe a case of a 36-year-old female who presented with loss of eyebrow hair and eyelashes of both eyes and blurring of vision in the right eye. On ocular examination, the patient had anterior blepharitis, madarosis, punctate epithelial erosions and reduced corneal sensation in both eyes, and corneal thinning in the right eye. On specular microscopy, there was decreased central corneal thickness in both eyes. Treatment with topical antibiotics and lubricating drops led to the resolution of blepharitis and punctate epithelial erosions. This case report aims to create awareness among ophthalmologists and oncologists about the early detection of gefitinib-related ocular adverse effects and timely intervention in patients.

---

**Categories:** Ophthalmology

**Keywords:** epidermal growth factor receptor, punctate epithelial erosions, non-small cell lung carcinoma, gefitinib, corneal thinning

## Introduction

Gefitinib is an orally active selective epidermal growth factor receptor (EGFR) tyrosine kinase inhibitor for treating locally advanced or metastatic non-small cell lung cancer with confirmed EGFR tyrosine kinase mutation [1]. Although gefitinib is used against anomalies in cancer cells, it is associated with certain ocular side effects due to EGFR expression in the eye and its adnexa [2]. In this report, we aim to highlight the ocular adverse effects of gefitinib and its management.

## Case Presentation

A 36-year-old female presented to the hospital with a history of loss of eyelashes and eyebrow hair in both eyes and blurring of vision in the right eye for the past month. There was associated itching over the eyelid skin and eyebrows. In the right eye, blurring of vision had been gradual in onset and progressive in nature. No history of associated pain, redness, discharge, colored halos, or discomfort with light or ocular trauma was present. The patient had been diagnosed with non-small cell adenocarcinoma of the lung two years ago. Real-time polymerase chain reaction (RT-PCR) had been suggestive of EGFR exon-19 mutation in the tumor. She had been started on gefitinib tablet 250 mg once daily at the time of diagnosis. In addition, she had received nine cycles of chemotherapy with injections of pemetrexed and carboplatin. On general examination, the patient had healed acneiform scars all over the body. On ocular examination, unaided visual acuity was 6/9p in the right eye and 6/6 in the left eye. The best-corrected visual acuity of the right eye was 6/6p with a 0.5 diopter concave lens and that of the left eye was 6/6. Near vision was N/6 and color vision was normal. Acneiform eruptions were present between the eyebrows. Madarosis was present on the medial one-third of both eyebrows. Xerosis was present over both eyelids (Figure 1).

### How to cite this article

Jeria S, Thool A R, Daigavane S, et al. (September 26, 2022) Ocular Adverse Effects of Gefitinib: A Case Report. Cureus 14(9): e29600. DOI 10.7759/cureus.29600

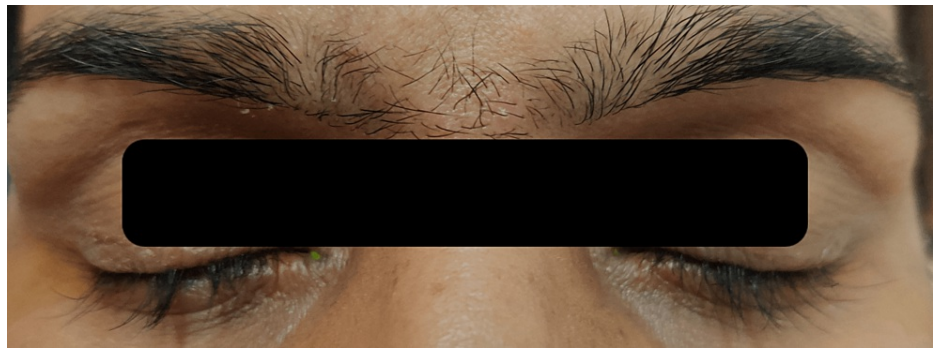

**FIGURE 1: Showing madarosis of eyebrows and eyelashes, and acne between eyebrows**

Slit-lamp examination revealed scales and debris along the eyelashes suggestive of anterior blepharitis. There was no conjunctival congestion. Punctate epithelial erosions were present in both eyes, which stained positive with fluorescein (Figure 2).

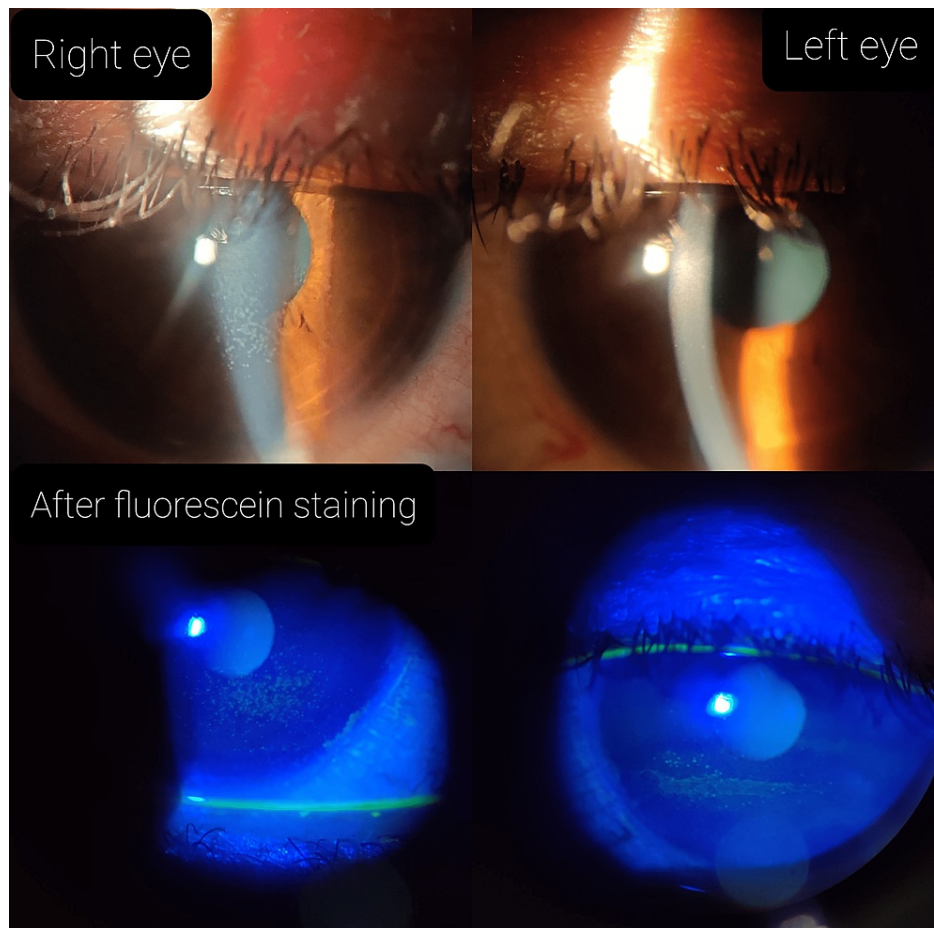

**FIGURE 2: Showing fluorescein stain-positive punctate corneal erosions on the cornea in both eyes**

There was corneal thinning inferiorly in the right eye. Corneal sensation was elicited using cotton wisp and was found to be decreased in both eyes. The anterior chamber, iris, pupil, lens, and fundus were normal in both eyes. Tear film break-up time in the right eye was nine seconds and it was 10 seconds in the left eye. Schirmer's I test revealed normal tear production. Specular microscopy revealed a central corneal thickness of 485 microns in the right eye and 490 microns in the left eye. Endothelial cell count on specular microscopy in the right eye was 2773 cells/mm<sup>2</sup> and it was 2747 cells/mm<sup>2</sup> in the left eye (Figure 3).



**FIGURE 3: Showing decreased central corneal thickness in both eyes on specular microscopy**

The patient was advised to do lid-scrub with baby shampoo and warm water and apply eye ointment azithromycin 1% and eye drop moxifloxacin (0.5%) four times a day and eye drop carboxymethylcellulose (0.5%) six times a day. She was followed up every week for three weeks and showed improvement in blepharitis and punctate corneal erosions (Figure 4). For acneiform eruptions, she was referred to the dermatology department.



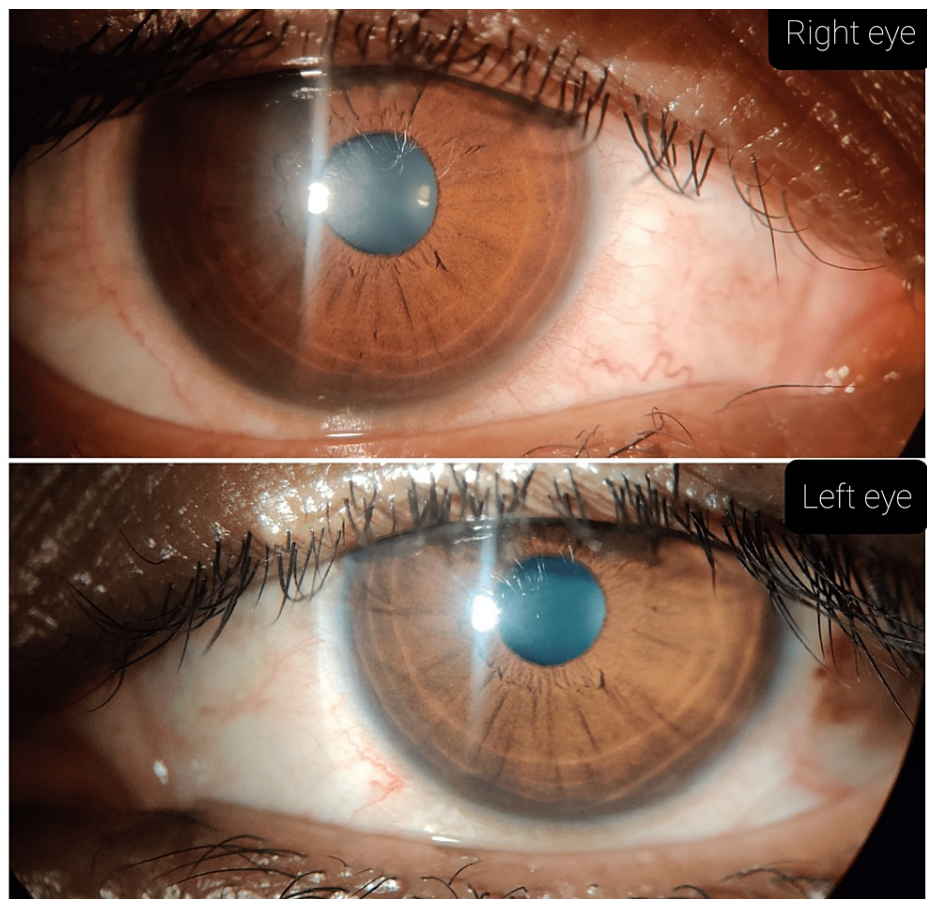

**FIGURE 4: Showing clear cornea in both eyes after three weeks of treatment**

## Discussion

This paper describes a patient who developed blepharitis and punctate corneal erosions while on gefitinib for non-small cell carcinoma of the lung with confirmed exon-19 mutation. On evaluation, she was also found to have corneal thinning and reduced corneal sensation.

EGFR is expressed in the basal cells of limbal and conjunctival epithelia. EGF stimulates the proliferation and migration of epithelial cells, resulting in corneal epithelial healing. It is produced by the lacrimal glands when the corneal epithelium is injured. Elevated levels of EGF are present in tears, which help in maintaining normal ocular surface homeostasis [3]. Thus, ocular toxicity related to gefitinib can be explained by the inhibition of the proliferation and migration of conjunctival and limbal epithelial cells [4,5].

Adverse effects of gefitinib at a dose of 250 mg/day on cornea and tear film are dry eyes, superficial punctate keratopathy, and corneal erosions [3]. However, our patient also had corneal thinning and reduced corneal sensation. There was no evidence of dry eye in our patient as suggested by normal tear film function tests.

There are previous case reports in which patients of higher age groups presented with corneal ulceration and thinning within three months of gefitinib therapy [6,7]. This case differs in that a young female on gefitinib for two years presented with only mild ocular symptoms. Other ocular adverse effects of gefitinib at a dose of 250 mg/day are eye pain, visual disturbance, hyperlacrimation, diplopia, trichiasis, conjunctivitis, cataract, anisocoria, and bilateral macular edema [3].

The cutaneous adverse effects of EGFR inhibitors observed are papulopustular eruptions, xerosis, hair growth abnormalities, mucositis, paronychia, and pyogenic granuloma [8]. Skin eruptions are seen in areas with an abundant number of sebaceous glands like the face [9]. In our patient, acneiform eruptions were present on the face and around the eyebrows leading to madarosis.

The patient had shown a good systemic response to gefitinib with no active tumor activity on the positron emission tomography scan. However, she had developed corneal thinning and reduced corneal sensation. Hence, an oncology consultation was done in order to reconsider whether gefitinib was to be continued. Her

oncologist had decided to continue gefitinib with strict monthly ophthalmology follow-up.

## Conclusions

Gefitinib is a well-tolerated anticancer drug with fewer systemic side effects. However, its ocular side effects can be sight-threatening if not detected early. Therefore, the oncologist and the ophthalmologist should work in tandem for an optimal visual outcome to prevent ocular complications. Oncologists should send patients on gefitinib therapy for periodic ophthalmologic evaluation so that ocular adverse effects can be detected at an early stage.

## Additional Information

### Disclosures

**Human subjects:** Consent was obtained or waived by all participants in this study. **Conflicts of interest:** In compliance with the ICMJE uniform disclosure form, all authors declare the following: **Payment/services info:** All authors have declared that no financial support was received from any organization for the submitted work. **Financial relationships:** All authors have declared that they have no financial relationships at present or within the previous three years with any organizations that might have an interest in the submitted work. **Other relationships:** All authors have declared that there are no other relationships or activities that could appear to have influenced the submitted work.

## References

1. Brown T, Boland A, Bagust A, et al.: Gefitinib for the first-line treatment of locally advanced or metastatic non-small cell lung cancer. *Health Technol Assess*. 2010, 14:71-9. [10.3310/hta14suppl2/10](#)
2. Agustoni F, Platania M, Vitali M, et al.: Emerging toxicities in the treatment of non-small cell lung cancer: ocular disorders. *Cancer Treat Rev*. 2014, 40:197-203. [10.1016/j.ctrv.2013.05.005](#)
3. Tullo AB, Esmali B, Murray PI, Bristow E, Forsythe BJ, Faulkner K: Ocular findings in patients with solid tumours treated with the epidermal growth factor receptor tyrosine kinase inhibitor gefitinib ('Iressa', ZD1839) in Phase I and II clinical trials. *Eye (Lond)*. 2005, 19:729-38. [10.1038/sj.eye.6701630](#)
4. Johnson KS, Levin F, Chu DS: Persistent corneal epithelial defect associated with erlotinib treatment. *Cornea*. 2009, 28:706-7. [10.1097/ICO.0b013e31818fdb66](#)
5. Ho WL, Wong H, Yau T: The ophthalmological complications of targeted agents in cancer therapy: what do we need to know as ophthalmologists?. *Acta Ophthalmol*. 2013, 91:604-9. [10.1111/j.1755-3768.2012.02518.x](#)
6. Ibrahim E, Dean WH, Price N, Gomaa A, Ayre G, Guglani S, Sallam A: Perforating corneal ulceration in a patient with lung metastatic adenocarcinoma treated with gefitinib: a case report. *Case Rep Ophthalmol Med*. 2012, 2012:379132. [10.1155/2012/379132](#)
7. Gozzi F, Tiseo M, Facchinetti F, Gandolfi S, Rubino P: Bilateral severe corneal ulcer in a patient with lung adenocarcinoma treated with gefitinib. *Case Rep Ophthalmol*. 2021, 12:288-92. [10.1159/000514696](#)
8. Saraswat N, Sood A, Kumar D, Verma R, Sushil K: Clinical profile of cutaneous adverse effects of epidermal growth factor receptor inhibitors: a prospective observational study of 76 cases. *Indian Dermatol Online J*. 2019, 10:251-5. [10.4103/idoj.IDOJ\\_325\\_18](#)
9. Lacouture ME, Anadkat MJ, Bensadoun RJ, et al.: Clinical practice guidelines for the prevention and treatment of EGFR inhibitor-associated dermatologic toxicities. *Support Care Cancer*. 2011, 19:1079-95. [10.1007/s00520-011-1197-6](#)