

A Case of Malignant Pleural Effusion Secondary to Endometrial Cancer After One Year of Hysterectomy

Review began 08/23/2022

Review ended 09/04/2022

Published 09/07/2022

© Copyright 2022

Khaja et al. This is an open access article distributed under the terms of the Creative Commons Attribution License CC-BY 4.0., which permits unrestricted use, distribution, and reproduction in any medium, provided the original author and source are credited.

Misbahuddin Khaja¹, Laura Yapor¹, Asim Haider², Muhammad Yasir Anwar², Diana M. Ronderos¹, Dongmin Shin²

1. Internal Medicine/Pulmonary Critical Care, Icahn School of Medicine at Mount Sinai/BronxCare Health System, New York City, USA 2. Internal Medicine, BronxCare Health System, New York City, USA

Corresponding author: Asim Haider, asim.haider164@gmail.com

Abstract

Endometrial cancer is the most common malignant tumor of the female genital tract. It can rarely metastasize to the lung, presenting as a pulmonary nodule and pleural effusion. Here we present a case of a 76-year-old female with a history of endometrial cancer who underwent a total abdominal hysterectomy and came one year later for evaluation of shortness of breath. She was found to have pleural effusion. Diagnostic and therapeutic thoracentesis was positive for malignant cells originating from endometrial cancer. The patient could not tolerate chemotherapy due to poor functional status, and a tunnel pleural catheter was placed for symptomatic relief. In conclusion, it is a rare finding of malignant pleural effusion to have an origin as endometrial cancer. Pleura is the rare distant site of involvement from endometrial cancer.

Categories: Internal Medicine, Oncology, Pulmonology

Keywords: malignancy, hysterectomy, metastasis, pleural effusion, endometrial carcinoma

Introduction

Endometrial carcinoma is the most common gynecological neoplasm. It is estimated that 3.6% of patients with endometrial carcinoma develop lung metastases [1]. Out of all gynecologic malignancies, endometrial carcinoma has the highest frequency of pulmonary metastases. Metastatic endometrial carcinoma to the lungs most commonly presents with pulmonary nodules [2]. A malignant effusion is less commonly found in metastatic endometrial carcinoma of the lungs [1,2]. Uterine cancer most frequently spreads to para-aortic and pelvic lymph nodes. The spread to the pleura or lung is hematogenous. The other less common sites of metastasis from endometrial cancer are paranasal sinuses, heart, brain, and scalp [3].

Case Presentation

A 76-year-old female patient presented to the hospital for evaluation of shortness of breath and was found to have bilateral pleural effusions seen in a CT scan of the chest. Her comorbidities included asthma, hyperlipidemia, neuropathy, and stage IA endometrial papillary serous adenocarcinoma (treated by total hysterectomy with bilateral salpingo-oophorectomy one year before this presentation). On presentation, her vital signs included a blood pressure of 130/89 mmHg, pulse rate of 92 beats per minute, respiratory rate of 22 per minute, a temperature of 98 degrees Fahrenheit, and oxygen saturation of 92% on room air. She was in no acute distress and was able to speak in complete sentences. However, she had decreased breath sounds in the bilateral lower lung field on physical examination. On presentation, chest X-ray (Figure 1) showed bilateral pleural effusion, and CT chest (Figure 2) revealed moderate to large right and moderate left pleural effusion.

How to cite this article

Khaja M, Yapor L, Haider A, et al. (September 07, 2022) A Case of Malignant Pleural Effusion Secondary to Endometrial Cancer After One Year of Hysterectomy. Cureus 14(9): e28907. DOI 10.7759/cureus.28907

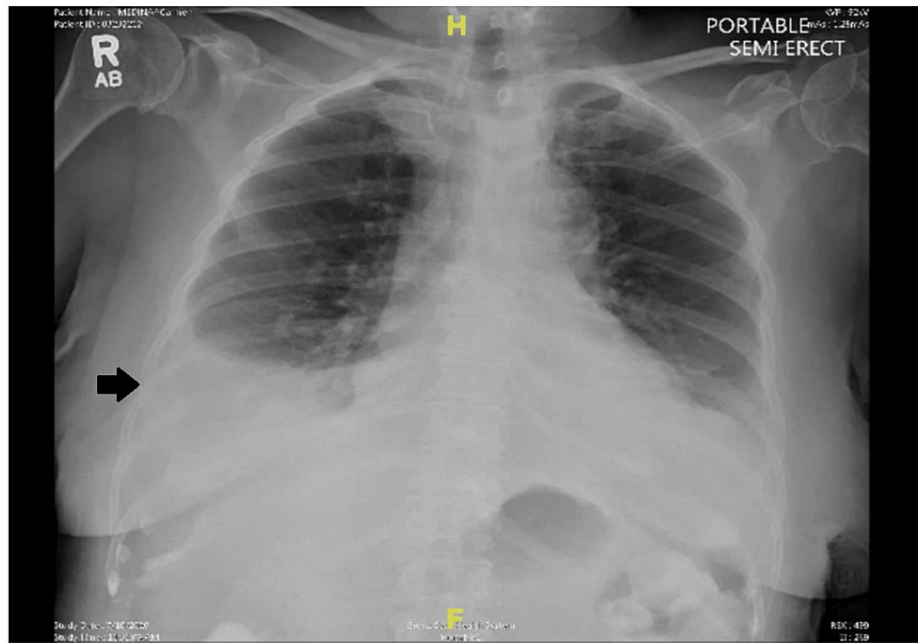

FIGURE 1: Chest radiograph showing right pleural effusion (black arrow).

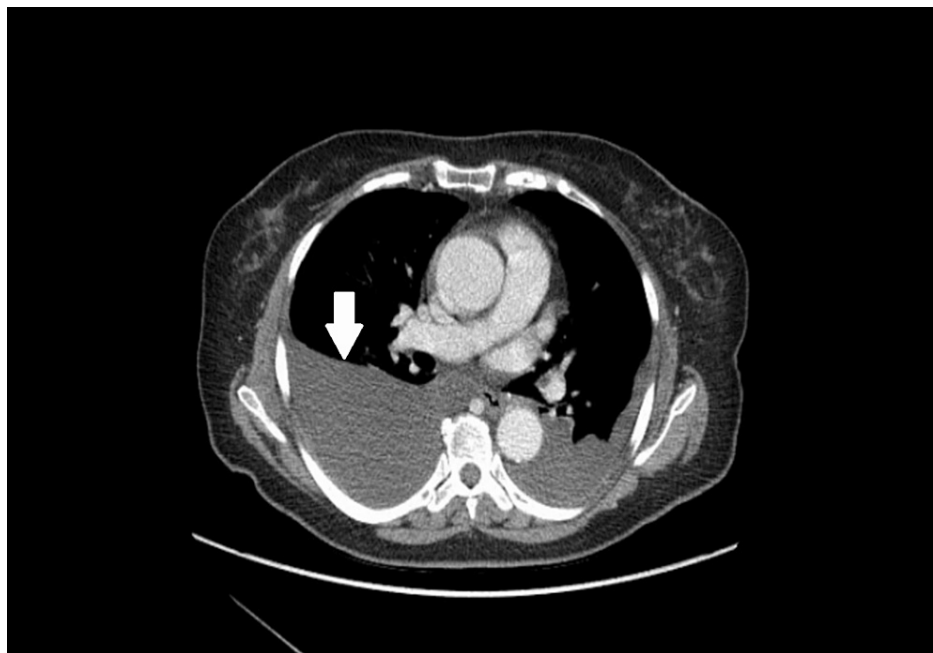

FIGURE 2: CT scan of the chest: axial view showing right pleural effusion greater (white arrow) than left.

A bedside ultrasound (Figure 3A) was performed; a large pleural effusion was seen. Her complete blood count, basic metabolic panel, liver function tests, and coagulation profile were within normal limits. Thoracentesis under sonographic guidance was performed, and 900 ml of serosanguinous fluid was drained (Figure 3B).

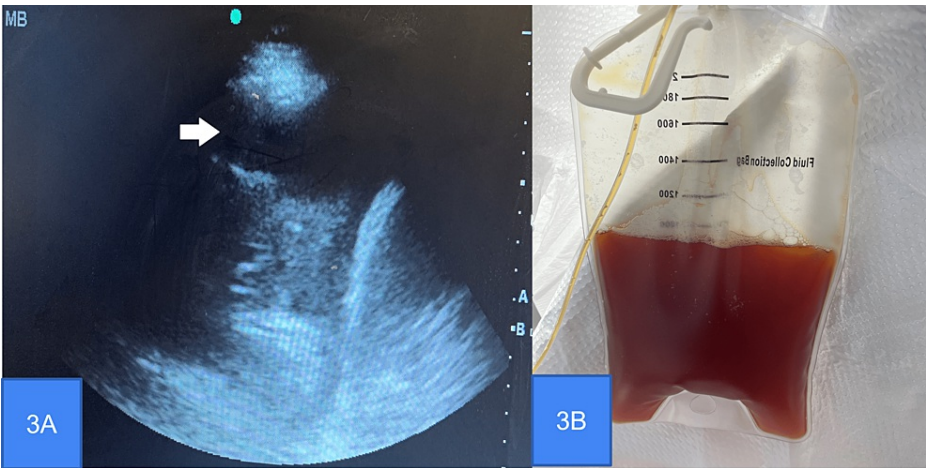

FIGURE 3: (A) Ultrasound image showing pleural effusion (white arrow); (B) Pleural drainage post thoracentesis showing serosanguineous pleural effusion.

The aerobic and anaerobic pleural fluid cultures, as well as mycobacterial pleural fluid cultures, were negative. The cytology of the pleural fluid reported single groups of malignant cells with papillary configurations, consistent with the endometrial primary. Following the cytology report, cell block pathology was done, reporting malignant cells consistent with serous carcinoma. Immunohistochemical stains were positive for estrogen and negative for progesterone (Figure 4).

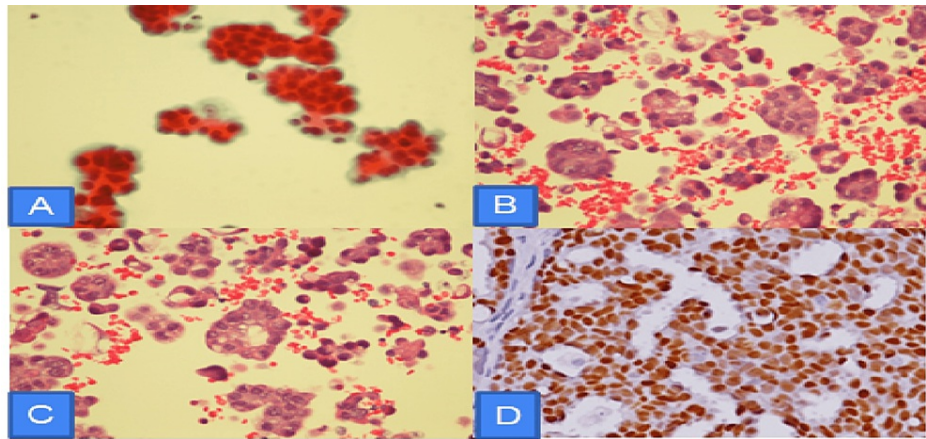

FIGURE 4: (A) Pleural fluid cell block showing cluster of single and group of atypical malignant cells with papillary configuration, consistent with endometrial adenocarcinoma as primary; (B, C) H&E x400 malignant cells with papillary serous endometrial carcinoma; (D) Immunohistochemical stain positive for estrogen receptors.

The patient was later discharged home with a permanent indwelling pleural catheter with an oncology follow-up appointment.

Discussion

The pleura produces approximately 0.26 ml/kg/day of body weight of pleural fluid [4]. An imbalance of production and absorption can occur in metastatic disease with carcinosis, which leads to increased production of abnormal pleural fluid [1,2]. Endometrial carcinoma is the most common malignant tumor of the female genital tract and the fourth most common tumor in women, with dissemination occurring in 2-4% of cases [4].

In serous papillary endometrial carcinoma, distal metastases usually spread hematogenously. Uterine

malignancies most commonly spread to pelvic and paraaortic nodes, whereas distant spread to thoracic metastasis usually spreads via a hematogenous system [5,6]. Additionally, pleural effusion has a higher association with squamous cell carcinoma and a lower association with adenocarcinoma. It is rare for endometrial cancer to present with pleural effusions, and few studies have discussed the incidence of pleural metastasis from gynecologic malignancies [7].

The parietal pleura is more involved in the pleural fluid exchange than the visceral pleura, most likely due to its closeness to microvessels and lymphatics, where malignancies can spread [8]. In addition, metastatic malignant pleural effusions are exacerbated by carcinosis, which creates direct irritation and subsequently increases pleural fluid production [9].

In cases of metastatic disease, malignant cells of the visceral and parietal pleura incite the production of abnormal pleural fluid, with lung metastases common in the later stages of malignant disease and producing a poor prognosis. A total of 15% of malignant neoplasms lead to pleural effusions [2]. The cytopathologic diagnosis of pleural fluid by Johnston WW reported that female genital tract-induced malignant pleural effusions, such as adenocarcinoma of endometrium and ovary, are the most common. Endometrium accounted for eight of the 38 metastatic tumors of the female genital tract, and the ovary was 29 [10].

The characteristics of metastatic pleural effusions include exudative, bloody, and lymphocytic effusions, with additional pleural fluid cytology, which usually confirms malignant cells [7]. To determine if endometrial cancer has metastasized to the pleura or lung, it must be differentiated from mesothelioma via immunohistochemistry [1]. Branscheid D et al. found that 2.2% of pleural effusions stemmed from uterine/ovarian cancers in 414 patients [11].

Treatment involves surgical cytoreduction followed by systemic therapy for patients with metastatic endometrial cancer [12]. Patients who are surgical candidates and undergo cytoreduction should get adjuvant chemotherapy with carboplatin and paclitaxel. Nonsurgical candidates should get medical therapy. Those patients have a five-year survival of less than 20% [12]. In a study by Albright BB et al., which included 3600 patients with advanced endometrial cancer who underwent cytoreduction surgery, complete cytoreduction with no residual disease was seen in 52% of patients, while residual disease of less than one centimeter was seen in 75% [13].

Patients with estrogen receptor-positive cancer who have progressed on chemotherapy or immunotherapy and want to avoid chemotherapy toxicities may use endocrine therapy as alternative first or second-line therapy [14]. The options for treatment of malignant pleural effusion include simple drainage, tunnel pleural catheter, pleurodesis, and pleurectomy [15].

Conclusions

Pleura is a rare site of metastasis for endometrial carcinoma. Therefore, physicians should consider the possibility of endometrial carcinoma in females presenting with pleural effusion. Cytopathological examination of the pleural fluid for the presence of malignant cells is an essential diagnostic tool in this regard. In addition, moderate-to-severe pleural effusions in patients with gynecological malignancies should raise suspicion of metastatic pleural disease.

Additional Information

Disclosures

Human subjects: Consent was obtained or waived by all participants in this study. **Conflicts of interest:** In compliance with the ICMJE uniform disclosure form, all authors declare the following: **Payment/services info:** All authors have declared that no financial support was received from any organization for the submitted work. **Financial relationships:** All authors have declared that they have no financial relationships at present or within the previous three years with any organizations that might have an interest in the submitted work. **Other relationships:** All authors have declared that there are no other relationships or activities that could appear to have influenced the submitted work.

References

1. Kishore M, Kaushal M, Ahuja A: Endometrial carcinoma with pleural fluid metastasis: a rare phenomenon . *Cytojournal*. 2018, 15:25. [10.4103/cytojournal.cytojournal_28_18](https://doi.org/10.4103/cytojournal.cytojournal_28_18)
2. Rovelo-Lima JE, Gomez-Portugal EP, Riera Sala FE, et al.: Unilateral malignant pleural effusion without pleural carcinosis in endometrial carcinoma - an unusual presentation. *Clin Case Rep Int*. 2020, 4:1-3.
3. Avdalovic M, Chan A: Thoracic manifestations of common nonpulmonary malignancies of women . *Clin Chest Med*. 2004, 25:379-390. [10.1016/j.ccm.2004.01.009](https://doi.org/10.1016/j.ccm.2004.01.009)
4. Dilek ON, Gür EÖ, Acar T, Aydoğmuş S: Chest wall metastasis of endometrial cancer: case report and review of the literature. *Acta Chir Belg*. 2019, 119:243-247. [10.1080/00015458.2018.1438557](https://doi.org/10.1080/00015458.2018.1438557)
5. Semczuk A, Skomra D, Rybojad P, Jeczeń R, Rechberger T: Endometrial carcinoma with pleural metastasis: a case report. *Acta Cytol*. 2006, 50:697-700. [10.1159/000326045](https://doi.org/10.1159/000326045)
6. Martínez-Jiménez S, Rosado-de-Christenson ML, Walker CM, Kunin JR, Betancourt SL, Shoup BL, Pettavel

- PP: Imaging features of thoracic metastases from gynecologic neoplasms . Radiographics. 2014, 34:1742-1754. [10.1148/rg.346140052](https://doi.org/10.1148/rg.346140052)
7. Shital P, Mirza M, Kadam M: Thoracic manifestations of gynecological tumors: airway and lung parenchymal involvement commoner in endometrial and ovarian cancers while pleural and interstitial involvement is predominant in cervix malignancies. Eur J Gen Med. 2018, 15:16-26. [10.29333/ejgm/81728](https://doi.org/10.29333/ejgm/81728)
 8. Migliore M, Milosevic M, Koledin B: Pleural carcinosis caused by extrathoracic malignancies . AME Med J. 2021, 6:27.
 9. Kurra V, Krajewski KM, Jagannathan J, Giardino A, Berlin S, Ramaiya N: Typical and atypical metastatic sites of recurrent endometrial carcinoma. Cancer Imaging. 2013, 13:113-122. [10.1102/1470-7330.2013.0011](https://doi.org/10.1102/1470-7330.2013.0011)
 10. Johnston WW: The malignant pleural effusion. A review of cytopathologic diagnoses of 584 specimens from 472 consecutive patients. Cancer. 1985, 56:905-909. [10.1002/1097-0142\(19850815\)56:4<905::aid-cncr2820560435>3.0.co;2-u](https://doi.org/10.1002/1097-0142(19850815)56:4<905::aid-cncr2820560435>3.0.co;2-u)
 11. Branscheid D, Bischoff H, Branscheid C, Vogt-Moykopf I: Behandlung der Pleurametastasen im interdisziplinären Konzept [Treatment of pleural metastases in an interdisciplinary concept] [Article in German]. Langenbecks Arch Chir Suppl II Verh Dtsch Ges Chir. 1990, 789-793.
 12. Tobias CJ, Chen L, Melamed A, et al.: Association of neoadjuvant chemotherapy with overall survival in women with metastatic endometrial cancer. JAMA Netw Open. 2020, 3:e2028612. [10.1001/jamanetworkopen.2020.28612](https://doi.org/10.1001/jamanetworkopen.2020.28612)
 13. Albright BB, Monuszko KA, Kaplan SJ, et al.: Primary cytoreductive surgery for advanced stage endometrial cancer: a systematic review and meta-analysis. Am J Obstet Gynecol. 2021, 225:237.e1-237.e24. [10.1016/j.ajog.2021.04.254](https://doi.org/10.1016/j.ajog.2021.04.254)
 14. Decruze SB, Green JA: Hormone therapy in advanced and recurrent endometrial cancer: a systematic review . Int J Gynecol Cancer. 2007, 17:964-978. [10.1111/j.1525-1438.2007.00897.x](https://doi.org/10.1111/j.1525-1438.2007.00897.x)
 15. Baskaran V, Pugh L, Berg RJ, Anderson J: Endobronchial metastasis of mixed Mullerian tumour of the uterus. BMJ Case Rep. 2017, 28:2017222219. [10.1136/bcr-2017-222219](https://doi.org/10.1136/bcr-2017-222219)