

Neurofibroma Within a Nevus Sebaceous: A Case Report

Dylan Maldonado¹, Frances Hanson², Heather Layher¹, Michelle Tarbox¹

Review began 08/09/2022

Review ended 08/26/2022

Published 08/31/2022

© Copyright 2022

Maldonado et al. This is an open access article distributed under the terms of the Creative Commons Attribution License CC-BY 4.0., which permits unrestricted use, distribution, and reproduction in any medium, provided the original author and source are credited.

1. Department of Dermatology, Texas Tech University Health Sciences Center, Lubbock, USA 2. Medicine, Texas Tech University Health Sciences Center Paul L. Foster School of Medicine, Lubbock, USA

Corresponding author: Frances Hanson, frances.hanson@ttuhsc.edu

Abstract

Nevus sebaceus most commonly presents as a yellow, alopecic plaque on the head or neck in childhood and evolves into a verrucous plaque at puberty. Numerous secondary tumors may arise within nevus sebaceus lesions. Tumors of mesenchymal origin have been rarely documented. We present a unique case of a patient who presented with a nevus sebaceus on the scalp. Excision of the tumor and subsequent histopathology of the lesion revealed a nevus sebaceus with a desmoplastic trichilemmoma, a tumor of follicular infundibulum, and a neurofibroma. This case highlights a rare finding of a mesenchymal tumor, and the first reported neurofibroma, arising in association with a nevus sebaceus.

Categories: Dermatology, Genetics, Pathology

Keywords: ras gene mutations, k-ras, -dermatopathology, solitary neurofibroma, nevus sebaceus

Introduction

Nevus sebaceus is a hamartoma of the skin, and it comprises multiple skin elements including the epidermis, hair follicles, sebaceous units, apocrine units, and eccrine units, as well as mesenchymal components [1]. Nevus sebaceus most commonly presents as a yellow, alopecic plaque, predominately on the face and scalp, and evolves into a velvety, mamillated, verrucous plaque, most often during puberty [1,2]. Secondary tumors developing within nevus sebaceus lesions are associated with advanced age, with the vast majority occurring in adulthood [3]. The most prevalent secondary benign neoplasm arising from nevus sebaceus is trichoblastoma, whereas basal cell carcinoma is the most common secondary malignant neoplasm [2-3]. The rare finding of multiple distinct tumors arising within nevus sebaceus may offer insights into the mechanisms and cell lineages involved in secondary transformations arising from nevus sebaceus. We present a case of a neurofibroma arising in association with a nevus sebaceus along with a tumor of the follicular infundibulum and desmoplastic trichilemmoma.

Case Presentation

A 46-year-old male presented to the dermatology clinic with a lesion on the scalp. The patient reported that this lesion had been present since he was a child and had not undergone any recent change. Physical examination revealed a 30 x 15-millimeter, linear, mamillated, tan-to-pink plaque consistent with the diagnosis of nevus sebaceus (Figure 1).

How to cite this article

Maldonado D, Hanson F, Layher H, et al. (August 31, 2022) Neurofibroma Within a Nevus Sebaceous: A Case Report. Cureus 14(8): e28645. DOI 10.7759/cureus.28645

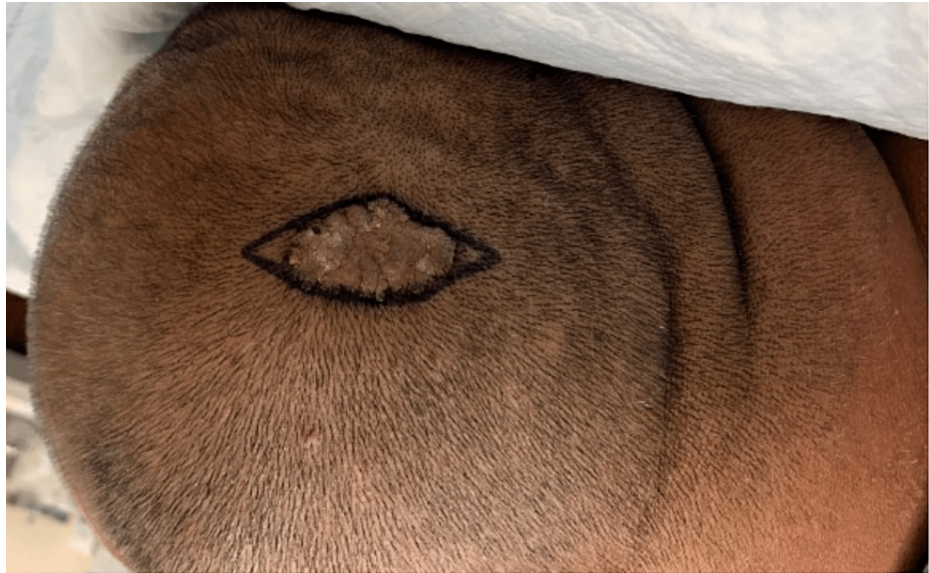

FIGURE 1: 30 x 15-mm mamillated pink plaque on the patient's left vertex scalp with demarcated incisional margin

Complete elliptical excision was performed at a subsequent visit with narrow margins. The histopathology of the lesion displayed epidermal papillomatosis with numerous large sebaceous glands directly attached to the overlying acanthotic epidermis consistent with a nevus sebaceus (Figure 2).

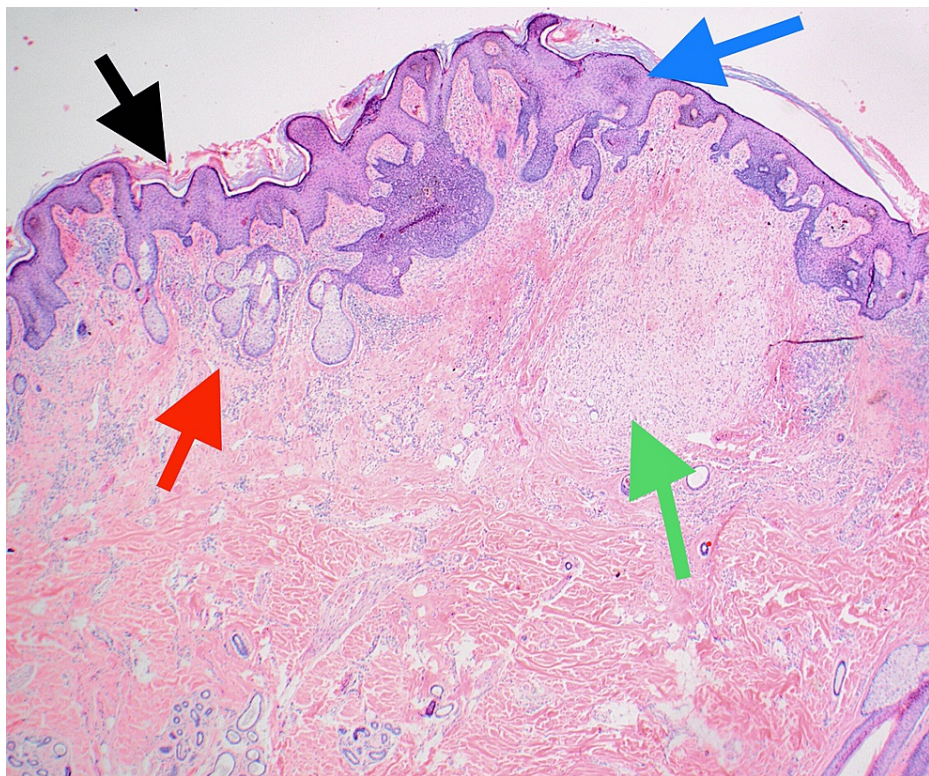

FIGURE 2: This image shows epidermal papillomatosis (black arrow) with numerous large sebaceous glands (red arrow) directly attached to the overlying acanthotic epidermis (blue arrow) consistent with a nevus sebaceus. Neurofibroma is seen (green arrow)

Hematoxylin and eosin (H&E) staining, 20x magnification

A proliferation of bland-appearing spindled cells within the dermis surrounded by loose collagenous stroma and admixed mast cells was identified, consistent with a neurofibroma (Figures 3, 4).

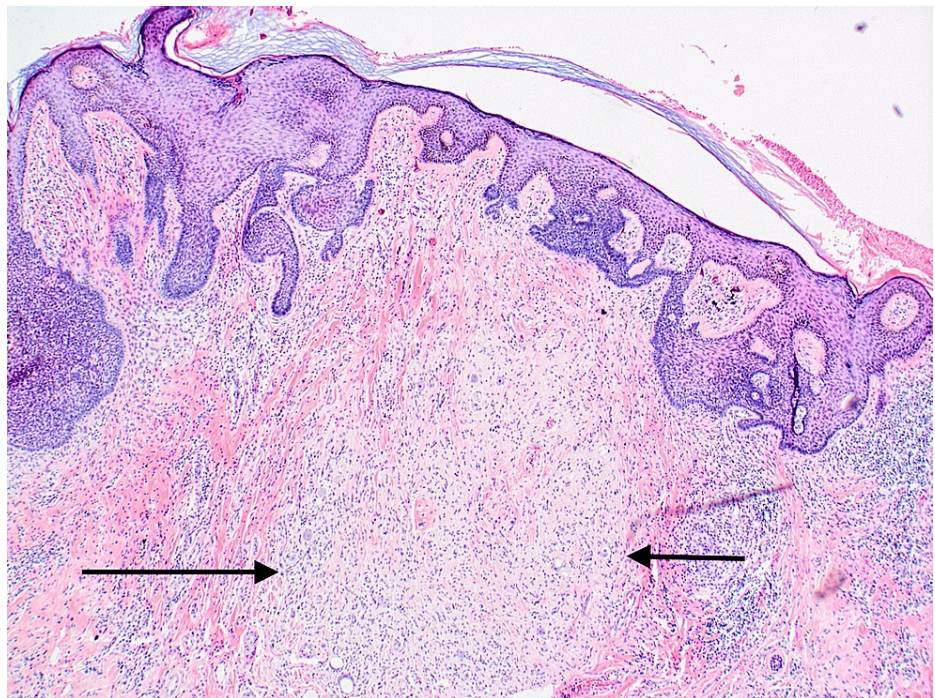

FIGURE 3: A proliferation of bland-appearing spindled cells within the dermis surrounded by loose collagenous stroma is noted, consistent with neurofibroma (black arrows) in conjunction with the nevus sebaceus

H&E staining, 40x magnification

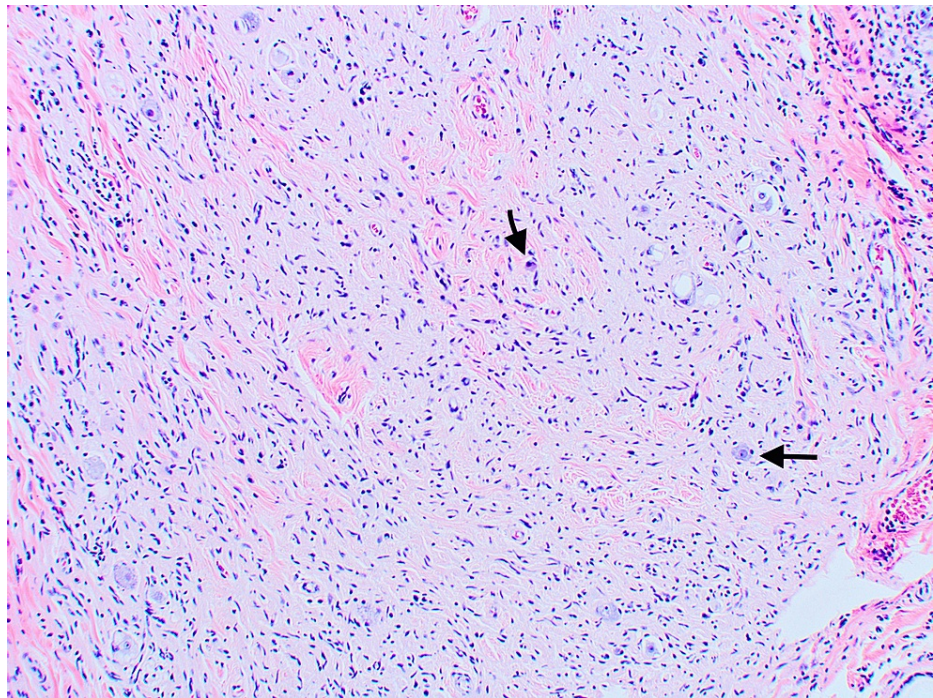

FIGURE 4: Higher power view of the bland-appearing spindled cells within the dermis surrounded by loose collagenous stroma and admixed mast cells (noted by arrows) was identified, consistent with a neurofibroma

H&E staining, 100x magnification

Of note, a desmoplastic trichilemmoma was noted to include a peripheral palisade of nuclei surrounded by a hyaline basement membrane with areas of desmoplasia. Finally, a follicular neoplasm composed of inter-anastomosing strands of the basaloid epithelium was found emerging from the underside of the epidermis, consistent with a tumor of the follicular infundibulum. The pathologic diagnosis for the lesion was a nevus sebaceus with a neurofibroma, a tumor of the follicular infundibulum (Figure 5), and a desmoplastic trichilemmoma (Figure 6). There was no evidence of recurrence of the nevus sebaceus at the follow-up visit one year later.

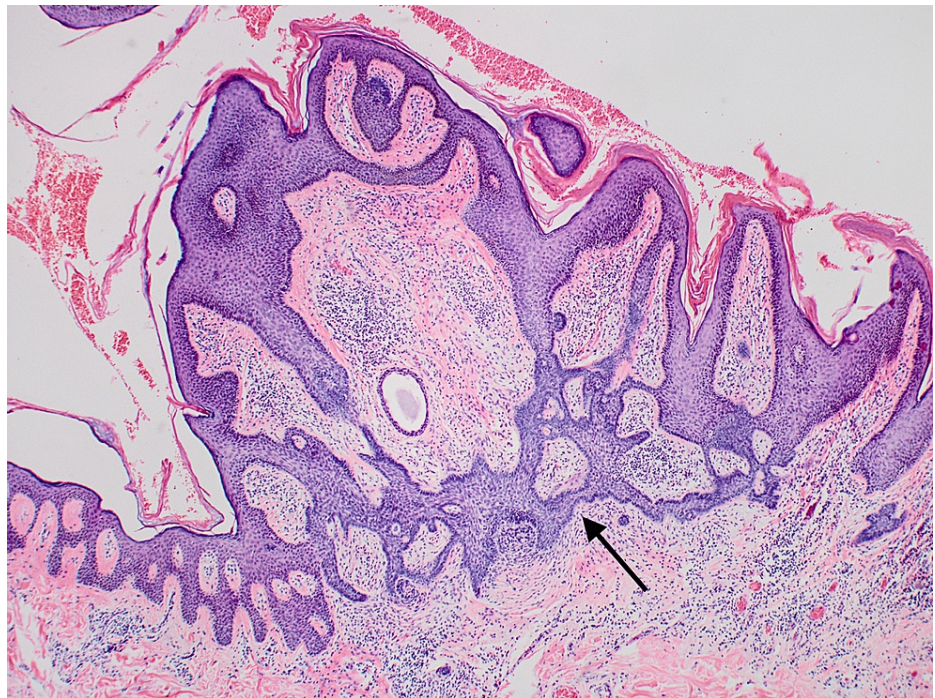

FIGURE 5: Tumor of follicular infundibulum demonstrating inter-anastomosing strands of the basaloid epithelium (arrow) emerging from the underside of the epidermis

H&E staining, 40x magnification

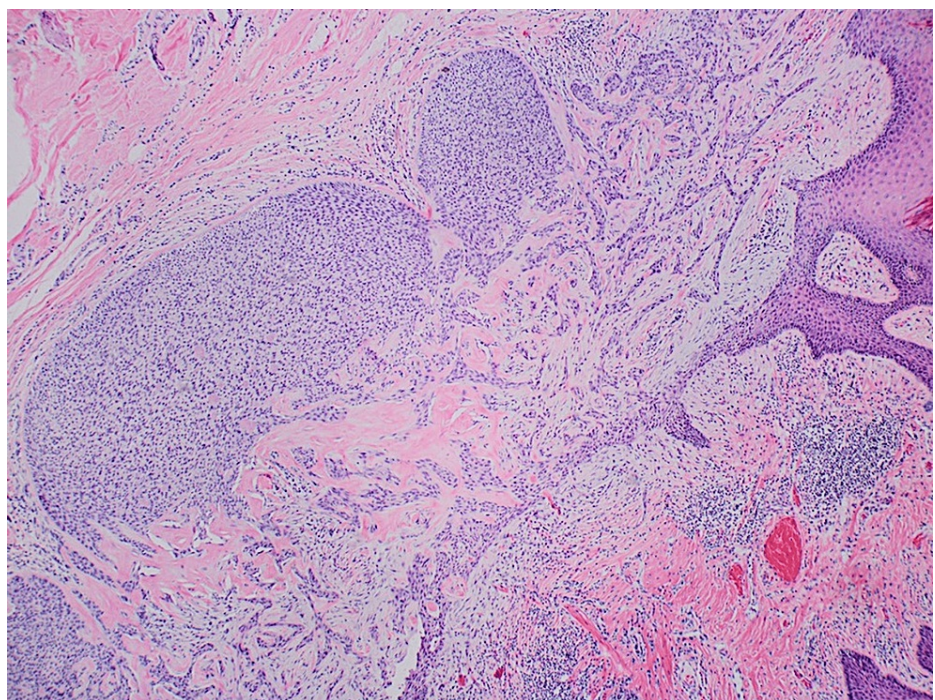

FIGURE 6: Desmoplastic trichilemmoma demonstrating peripheral palisade of nuclei surrounded by a hyaline cuticle with areas of desmoplasia

H&E staining, 40x magnification

Discussion

Nevus sebaceous lesions develop as the result of disorderly organization in epidermal, follicular, sebaceous, and apocrine structures. The neoplastic potential of nevus sebaceous can be explained by the pluripotency of the primary epithelial germ cells, which give rise to these distinct epithelial, sebaceous, and apocrine structures [4]. As such, multiple tumors are capable of developing within a nevus sebaceous due to the proliferation of pluripotent epithelial germ cells that each follow distinct lineages [4]. The development of nevus sebaceous has been related to mosaic mutations in "Harvey rat sarcoma virus", more commonly referred to as HRAS, and "Kristen rat sarcoma virus" or KRAS [5]. These mutations lead to the activation of mitogen-activated protein kinase and the phosphoinositide 3-kinase pathway and increased cellular proliferation [5-6]. The resulting "RASopathy" explains the potential for cellular proliferation within nevus sebaceous lesions and the development of secondary neoplasms [7]. Even accounting for pluripotency and mosaic RAS (rat sarcoma) mutations, which can promote a variety of cell lineages to proliferate, the occurrence of multiple benign and malignant tumors arising within the same nevus sebaceous remains a rare finding.

Tumors of mesenchymal origin are rarely associated with nevus sebaceous. There are rare reports of a piloleiomyoma, leiomyosarcoma, and adenomyoepithelioma arising within or in association with nevus sebaceous [2,8-9]. The authors could not find any reported cases of neurofibromas in association with nevus sebaceous. However, there is a reported case of segmental neurofibromatosis with a nevus sebaceous within the same distribution [10]. Nevus sebaceous lesions have also been associated with neurocutaneous syndromes leading some authors to hypothesize that neurofibromatosis and nevus sebaceous, at some point in their development, share similar tissues of neural origin [11]. As noted above, HRAS and KRAS mutations have been identified and nevus sebaceous has been classified as a "RASopathy" [6]. Similarly, neurofibromatosis 1 has been classified as a "RASopathy" [10]. Whether the neurofibroma in our case had an underlying molecular alteration, similar to that of a nevus sebaceous, leading to its presence, or whether it was an incidental finding remains uncertain but is an important association to consider.

Conclusions

We presented a rare finding of a neurofibroma, a tumor of mesenchymal origin, arising in association with a nevus sebaceous along with a tumor of the follicular infundibulum and desmoplastic trichilemmoma. This is a unique finding and could help further characterize the development of secondary tumors in nevus sebaceous neoplasms.

Additional Information

Disclosures

Human subjects: Consent was obtained or waived by all participants in this study. **Conflicts of interest:** In compliance with the ICMJE uniform disclosure form, all authors declare the following: **Payment/services info:** All authors have declared that no financial support was received from any organization for the submitted work. **Financial relationships:** Michelle Tarbox declare(s) a grant from Castle Biosciences. Primary Investigator. **Other relationships:** All authors have declared that there are no other relationships or activities that could appear to have influenced the submitted work.

References

1. Takata M, Tojo M, Hatta N, Ohara K, Yamada M, Takehara K: No evidence of deregulated patched-hedgehog signaling pathway in trichoblastomas and other tumors arising within nevus sebaceous. *J Invest Dermatol*. 2001, 117:1666-70. [10.1046/j.0022-202x.2001.01581.x](https://doi.org/10.1046/j.0022-202x.2001.01581.x)
2. Idriss MH, Elston DM: Secondary neoplasms associated with nevus sebaceous of Jadassohn: a study of 707 cases. *J Am Acad Dermatol*. 2014, 70:332-7. [10.1016/j.jaad.2013.10.004](https://doi.org/10.1016/j.jaad.2013.10.004)
3. Kamyab-Hesari K, Seirafi H, Jahan S, Aghazadeh N, Hejazi P, Azizpour A, Goodarzi A: Nevus sebaceous: a clinicopathological study of 168 cases and review of the literature. *Int J Dermatol*. 2016, 55:193-200. [10.1111/ijd.12845](https://doi.org/10.1111/ijd.12845)
4. Liu Y, Valdebran M, Chen J, Elbendary A, Wu F, Xu M: Nevus sebaceous of Jadassohn with eight secondary tumors of follicular, sebaceous, and sweat gland differentiation. *Am J Dermatopathol*. 2016, 38:861-6. [10.1097/DAD.0000000000000603](https://doi.org/10.1097/DAD.0000000000000603)
5. Hsu MC, Liao JY, Hong JL, et al.: Secondary neoplasms arising from nevus sebaceous: a retrospective study of 450 cases in Taiwan. *J Dermatol*. 2016, 43:175-80. [10.1111/1346-8138.13070](https://doi.org/10.1111/1346-8138.13070)
6. Aslam A, Salam A, Griffiths CE, McGrath JA: Naevus sebaceous: a mosaic RASopathy. *Clin Exp Dermatol*. 2014, 39:1-6. [10.1111/ced.12209](https://doi.org/10.1111/ced.12209)
7. Goel P, Wolfswinkel EM, Fahradyan A, et al.: Sebaceous nevus of the scalp. *J Craniofac Surg*. 2020, 31:257-60. [10.1097/SCS.0000000000000607](https://doi.org/10.1097/SCS.0000000000000607)
8. Burden PA, Gentry RH, Fitzpatrick JE: Piloleiomyoma arising in an organoid nevus: a case report and review of the literature. *J Dermatol Surg Oncol*. 1987, 13:1215-8. [10.1111/j.1524-4725.1987.tb02433.x](https://doi.org/10.1111/j.1524-4725.1987.tb02433.x)
9. Premalata CS, Kumar RV, Malathi M, Shenoy AM, Nanjundappa N: Cutaneous leiomyosarcoma, trichoblastoma, and syringocystadenoma papilliferum arising from nevus sebaceous. *Int J Dermatol*. 2007, 46:306-8. [10.1111/j.1365-4632.2007.03151.x](https://doi.org/10.1111/j.1365-4632.2007.03151.x)
10. Rauen KA, Huson SM, Burkitt-Wright E, et al.: Recent developments in neurofibromatosis and RASopathies: management, diagnosis and current and future therapeutic avenues. *Am J Med Genet A*. 2015, 167A:1-10. [10.1002/ajmg.a.36793](https://doi.org/10.1002/ajmg.a.36793)

11. Lupton JR, Elgart ML, Sulica VI: Segmental neurofibromatosis in association with nevus sebaceus of Jadassohn. *J Am Acad Dermatol.* 2000, 43:895-7. [10.1067/mjd.2000.101881](https://doi.org/10.1067/mjd.2000.101881)